ULDIS ZARINS  
WITH  
SANDIS KONDRATS

# ANATOMY FOR SCULPTORS

UNDERSTANDING THE HUMAN FIGURE



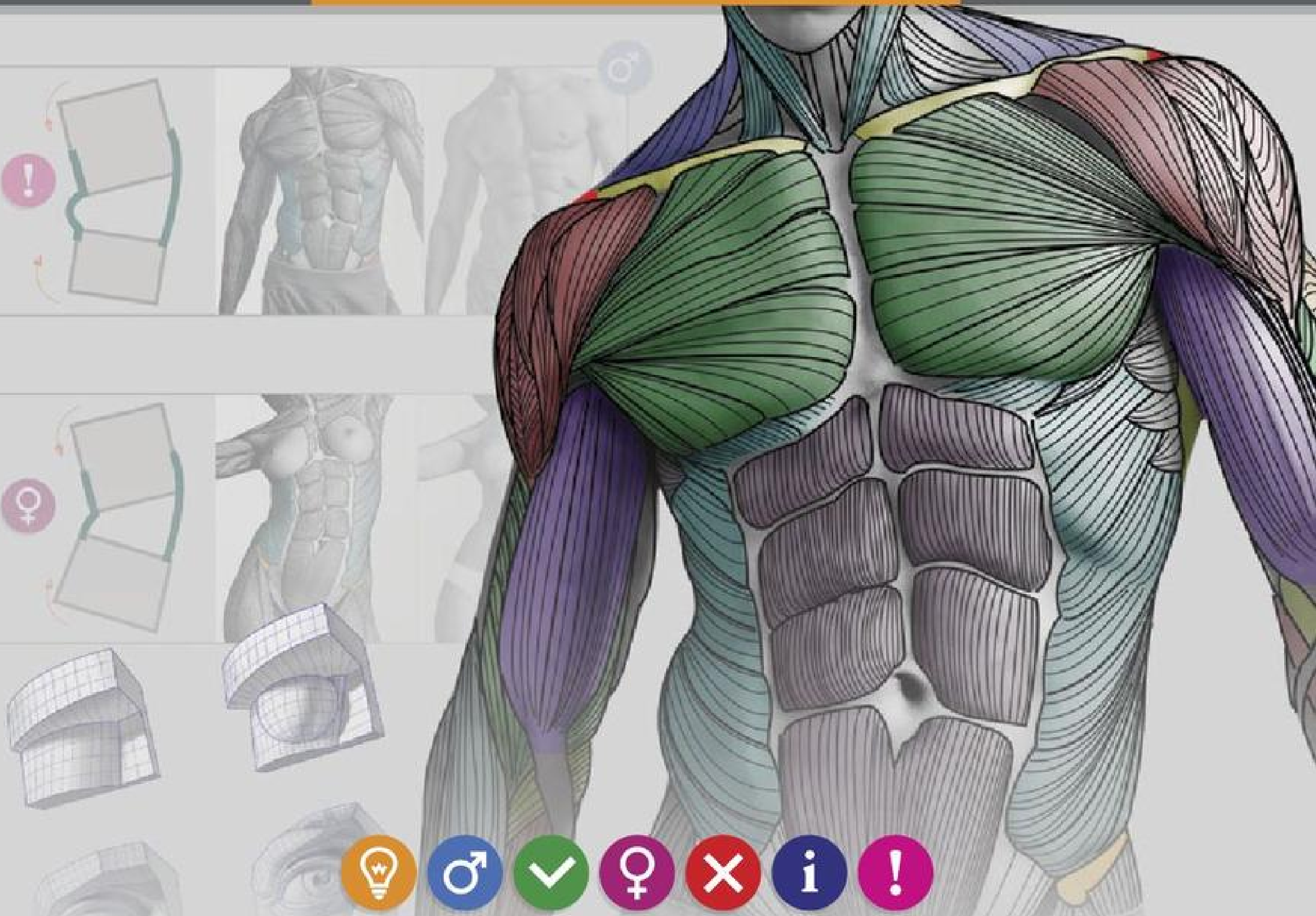

FOR PERSONAL USE ONLY OF GOMESH KARNCHANAPAYAP, 10/56 TOWNPLUS RAMA 9 KRUNGTHAP KREETHA, BANGKOK 10240  
ALL RIGHTS RESERVED BY EXONICUS LLC

ULDIS ZARINS  
WITH  
SANDIS KONDRATS

# ANATOMY<sub>FOR</sub> SCULPTORS

UNDERSTANDING THE HUMAN FIGURE

2014

Author and Designer: Uldis Zarins  
Project Director: Sandis Kondrats  
Layout and Graphic Designer: Edgars Vegners  
Photography: Sabina Grams  
Editor: Johannah Larsen  
Proofreading and Editing: Monika Hanley  
3D scanning: Chris Rawlinson (3dscanstore.com)  
3D sculpting: Sergio Alessandro Servillo (page 99)

**Copyright 2014 EXONICUS, LLC**

All rights reserved. This book is protected by copyright.  
No part of this book may be reproduced in any form or by any means, including photocopying, or utilized by any information storage and retrieval system without written permission from the copyright owner.

Printed in USA

First Edition, 2014

The publishers have made every effort to trace the copyright holders for borrowed material. If they have inadvertently overlooked any, they will be pleased to make the necessary arrangements at the first opportunity.

To purchase additional copies of this book,  
call our customer service department at (310) 869-9952  
Visit [anatomy4sculptors.com](http://anatomy4sculptors.com)

# ABOUT, HISTORY, BACKGROUND

## High Hopes

At the beginning of the 1990s, on the ruins of the USSR, in the newly formed Latvian nation, a young person, named Uldis Zarins, full of ideals and hopes, dreamed of becoming a sculptor. In 1994, he was accepted to the Art College of Riga. Studies were difficult and competition was fierce, but they resulted in satisfaction. Every day he replicated famous classical Greek portraits, busts, and figures in clay. The outlook prevailed, that frequent replication of antique sculptures would facilitate the understanding of form creation. After only half a year, Uldis understood that eyes, of course, adapt, and hands become more agile; however, understanding of the form did not materialize.

## The Cheek of the Amazon

One day, when replicating the head of the Amazon portrait of famous sculptor Polykleitos, he ran into a problem: How to construct a cheek? It was clear that the form was not just a sphere, but several complicated forms combined. He thought: "It would be great to understand what these forms are and how they go together!" Teachers only discouraged, saying: "Study, research, measure!" – But what to measure, when there aren't even any corners, nor facets!? A teacher answered: "Study anatomy, maybe you'll get by somehow."

## First Anatomy Studies

A modeling teacher told Uldis: "If you want to understand everything, here is a human skull and anatomy book. Study and create an écorché for us!" Uldis decided to create a bust with shoulders. All of its muscles were in place; however, the sculpture looked bad. The main thing was that his understanding of the form had not increased one bit! In the place of the form, he had studied muscles. In digging through a mountain of anatomy books, Uldis realized that they were all meant for painters and drawers. He found that all of these books were equally boring, with scant, chaotic drawings. "No one, it turns out, has thought about sculptors!" Uldis found only one anatomy book, which only slightly touched on the form – Gottfried Bammes' *Der nackte Mensch*. Then he asked himself the question: "Why are there so few pictures in the books and so much text!"

## Academy Studies

After college, Uldis enrolled in the Art Academy of Latvia (Latvijas Maksīas Akadēmija). There, same as in college, emphasis was placed on exercises, not on the understanding of how to create the form. Each time Uldis created a new sculpture, he made preparations, not only to arrange the frame and the edge, but also drew a small paper sketch where he could analyze the form in an understandable way.

Over the course of several years, drawings, sketches, anatomy books and successful photographs were accrued. Uldis began to notice, that the sketches he had created, as well as images, were in high demand among colleagues. He often heard the suggestion that he should collect them all and publish a book, which would be a composite of form analysis, as well as fundamental information about anatomy that sculptors would need to know. This was how Uldis came up with the idea for the creation of the book.

## Kickstarter

Years went by and Uldis created the website [anatomy4sculptors.com](http://anatomy4sculptors.com), a proportion calculator, and Facebook page, where he publishes anatomy reference images and his drawings. On the Facebook page, Uldis engaged in conversations and tested the ways of explaining the human anatomy. In the spring of 2013, with the help of friend Sandis Kondrats, a Kickstarter campaign was organized, creating an international team, with whose help Uldis realized his dream of publishing the book, *Anatomy for Sculptors*. During the project development phase, Sandis and Uldis were joined by friends from Latvia, Sabina Grams and Edgars Vegners, who contributed with their expertise in Graphic Design and Photography. With much help from Sandis' brother Janis Kondrats, we were able to create a unique subscription system on the website to engage and test the book's content with the project supporters. As English is a second language for Uldis and Sandis, the assistance of editors and proofreaders, Monika Hanley and Johannah Larsen, was indispensable. Friendships, created through the project with Chris Rawlinson and Sergio Alessandro Servillo, filled in the blanks with 3D scans and sculpt reference materials. The Shutterstock service, which supplied Uldis with a lot of great artwork to build on the book's content, was also a great help. Thanks to the friends of the international sand sculpting community, with whom Uldis and Sandis had conversations about the book during their travels over the course of the year, which was a great help in the book's development process. The support of the Seattle Latvian community was very special while working on the project. Also, without the support and understanding of the families and friends of Uldis and Sandis, this project would not have been possible.

Finally, the book has come into physical form after hard and passionate work over the course of 20 years, since Uldis came up with the dream of creating such a book. It took him 11 years of classical art studies, over 200 international sculpting festivals, symposiums and exhibitions in 9 years and the past 4 years spent on reading books, researching human anatomy, and creating illustrations for this book to come to life.



## SUMMARY

|                                         |           |                                        |            |
|-----------------------------------------|-----------|----------------------------------------|------------|
| <b>FIGURE &amp; TORSO</b>               | <b>7</b>  | <b>UPPER LIMB</b>                      | <b>143</b> |
| SKELETON                                | 8-12      | HAND AND WRIST MUSCLES                 | 144-145    |
| MALE VS FEMALE SHAPES                   | 13-14     | HAND AND WRIST BONES                   | 146        |
| SILHOUETTE                              | 15        | MUSCLES OF UPPER LIMB                  | 147        |
| CONTRAPPOSTO                            | 16        | SUPINATION AND PRONATION               | 148-153    |
| LAZY "S"                                | 17        | PARTIALLY FLEXED ARM                   | 154        |
| MOVABLE MASSES                          | 18-19     | BICEPS AND TRICEPS                     | 155-159    |
| REALISTIC TO SIMPLIFIED                 | 20-21     | BRACHIALIS AND CORACOBRAHIALIS         | 160-161    |
| ANGULAR RELATIONSHIP                    | 22        | BRACHIORADIALIS AND EXTENSOR CARPI     |            |
| HORIZONTAL CROSS SECTIONS               | 23        | RADIALIS LONGUS                        | 162-163    |
| ÉCORCHÉ AND REAL                        | 24-25     | ANCONEUS, EXTENSOR CARPI ULNARIS,      |            |
| MUSCLES AND LANDMARK POINTS             | 26-27     | EXTENSOR DIGITI MINIMI AND EXTENSOR    |            |
| ABDOMINAL MUSCLES                       | 28-29     | DIGITORUM                              | 164        |
| MOST IMPORTANT MUSCLES                  | 30-32     | SUPINATION AND PRONATION               | 165        |
| CLAVICLE                                | 33        | FLEXOR MUSCLES                         | 166-168    |
| CHEST MUSCLES                           | 34-36     | ABDUCTOR POLLICIS LONGUS AND EXTENSOR  |            |
| FEMALE BREAST                           | 37-40     | POLLICIS BREVIS                        | 169        |
| SHOULDER MUSCLE                         | 41-45     | ULNA                                   | 170        |
| TRAPEZIUS MUSCLE                        | 46-47     | ARMS CONNECTION                        | 171        |
| SERRATUS ANTERIOR                       | 48-49     | BLOCKING OUT ARM                       | 172-173    |
| BROADEST MUSCLE OF THE BACK             | 50-51     | HANDY TIPS                             | 174-175    |
| GREAT ROUND MUSCLE, LITTLE ROUND MUSCLE |           | FINGERS                                | 176        |
| AND INFRASPINATUS MUSCLE                | 52        | PROPORTIONS                            | 177        |
| ABDOMINAL EXTERNAL OBLIQUE MUSCLE       | 53        | HAND                                   | 178        |
| HIPS                                    | 54        | SHAPING HAND AND FINGERS               | 179        |
| BUTT                                    | 55        | HAND MOVEMENTS                         | 180        |
| SUBCUTANEOUS FAT PADS                   | 56-59     | WRIST POSITIONS                        | 181        |
| OBESE PROPORTIONAL CHANGES              | 60-61     | FINGERS                                | 182        |
| FAT ACCUMULATION                        | 62        | AGING HANDS                            | 184        |
| 3D SCAN                                 | 63-71     |                                        |            |
| ARMS REFERENCE                          | 72-88     | <b>LOWER LIMB</b>                      | <b>185</b> |
| SHOULDER BLADES                         | 89        | BONES                                  | 186-187    |
| PROPORTIONS                             | 90-92     | MUSCLES                                | 188-189    |
|                                         |           | 3D SCAN                                | 190-191    |
| <b>HEAD &amp; NECK</b>                  | <b>93</b> | BONY LANDMARKS                         | 192-194    |
| SKULL BONES                             | 94        | MALE LEG SHAPES                        | 195        |
| MUSCLES                                 | 95-97     | QUADS                                  | 196        |
| SKULL                                   | 98-99     | SARTORIUS MUSCLE                       | 197        |
| HEAD SHAPE AND MASSES                   | 100       | ADDUCTOR MUSCLES OF THE HIP            | 198        |
| BABY HEAD                               | 101       | FLEXORS OF THE THIGH                   | 199        |
| HEAD SHAPE                              | 102       | CALVES                                 | 200-201    |
| EYES                                    | 103-109   | EXTENSOR DIGITORUM LONGUS AND TIBIALIS |            |
| JAW                                     | 110       | ANTERIOR MUSCLES                       | 202        |
| MOUTH                                   | 111-116   | PERONEUS BREVIS AND PERONEUS LONGUS    |            |
| PLATYSMA MUSCLE                         | 117       | MUSCLES                                | 203        |
| STERNOCLEIDOMASTOID MUSCLE              | 118       | TIPS                                   | 204        |
| NECK MUSCLES                            | 119-120   | CROSS SECTION                          | 205        |
| EAR                                     | 121       | KNEE MECHANICS                         | 206        |
| NOSE                                    | 122-123   | THE KNEE                               | 207        |
| FACIAL MUSCLES                          | 124       | 3D SCAN                                | 208-210    |
| WRINKLES                                | 125       | FEMALE LEGS                            | 211        |
| PROPORTIONS                             | 126-130   | LEG SHAPES                             | 212        |
| GENDER DIFFERENCES                      | 131       | 3D SCAN                                | 213        |
| EMOTIONS                                | 132-142   | TRAVERSING                             | 214        |
|                                         |           | ADDITIONAL SHAPES                      | 215        |
|                                         |           | FOOT MUSCLES                           | 216        |
|                                         |           | FOOT SHAPES                            | 217-219    |
|                                         |           | 3D SCAN                                | 220-221    |
|                                         |           | BABY FEET                              | 222        |

THANKS TO  
**KICKSTARTER**  
AND 384 SUPPORTERS FROM ALL OVER THE WORLD!

## SPECIAL THANK YOU:

Aiman Akhtar  
Alexander Jack Ware  
Amazin' Walter  
Amy Medford and Leonid Siveriver  
Andrew Plumb  
Barbara C Brown  
Bassanimation  
Bert Adams  
Brent Baxter  
Carlos NCT  
Damon Langlois  
Digital Double  
Dominic Qwek  
Douglas Heitz  
Dr. Patricia Beckmann Wells and Petey  
Electric Geisha LLC  
Elisabeth  
Frost Holliman  
Gerhard Schellert  
Hasan Bajramovic  
J. Quincy  
Jason Hill  
Jeanne Young  
Jeff Strong  
Jerome Ranft  
Jessica Dru  
Jino van Bruinessen  
Josh Ruiz  
Karen Jean Fralich  
Kasper Appel  
Kirk Rademaker  
Kristopher Vita  
Kurt Papstein  
Lee Hutt FNSS  
Martijn Rijerse and Hanneke Supply  
Martin de Zoete  
Miguel Guerrero  
Nick Sho Ito and zbrushhangout community  
Peet Lee  
Peter Redmond  
Pucheu-planté cédric  
Rachel M. Brown  
Raffaele Pisoni  
Rob Macko  
Roger Geraedts  
Rusty Croft  
Saitou Takeshi  
Sandi "Castle" Stirling  
Scott  
Solomon Temowo  
Steven R. Berkshire  
Thomas Stanton  
Toban Magee  
Warren Marshall  
www.Stijgerart.nl  
Wyeth Johnson



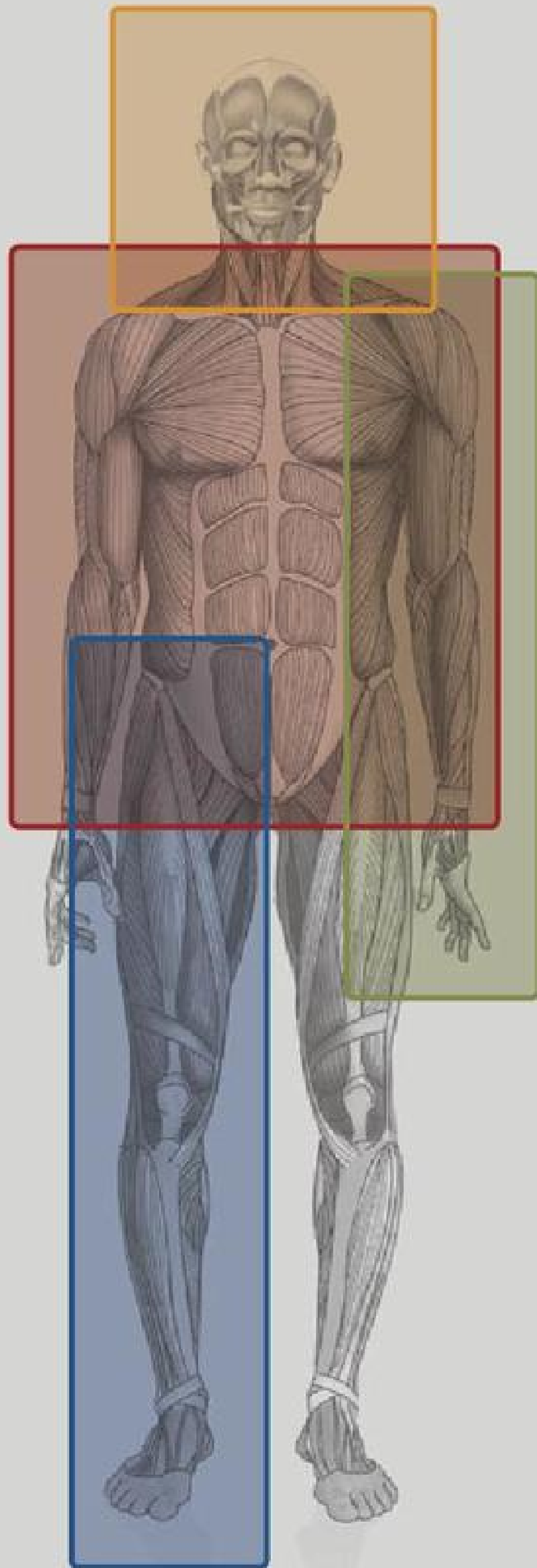

## FIGURE & TORSO

7



## HEAD & NECK

93



## UPPER LIMB

143



## LOWER LIMB

185



## HUMAN SKELETON

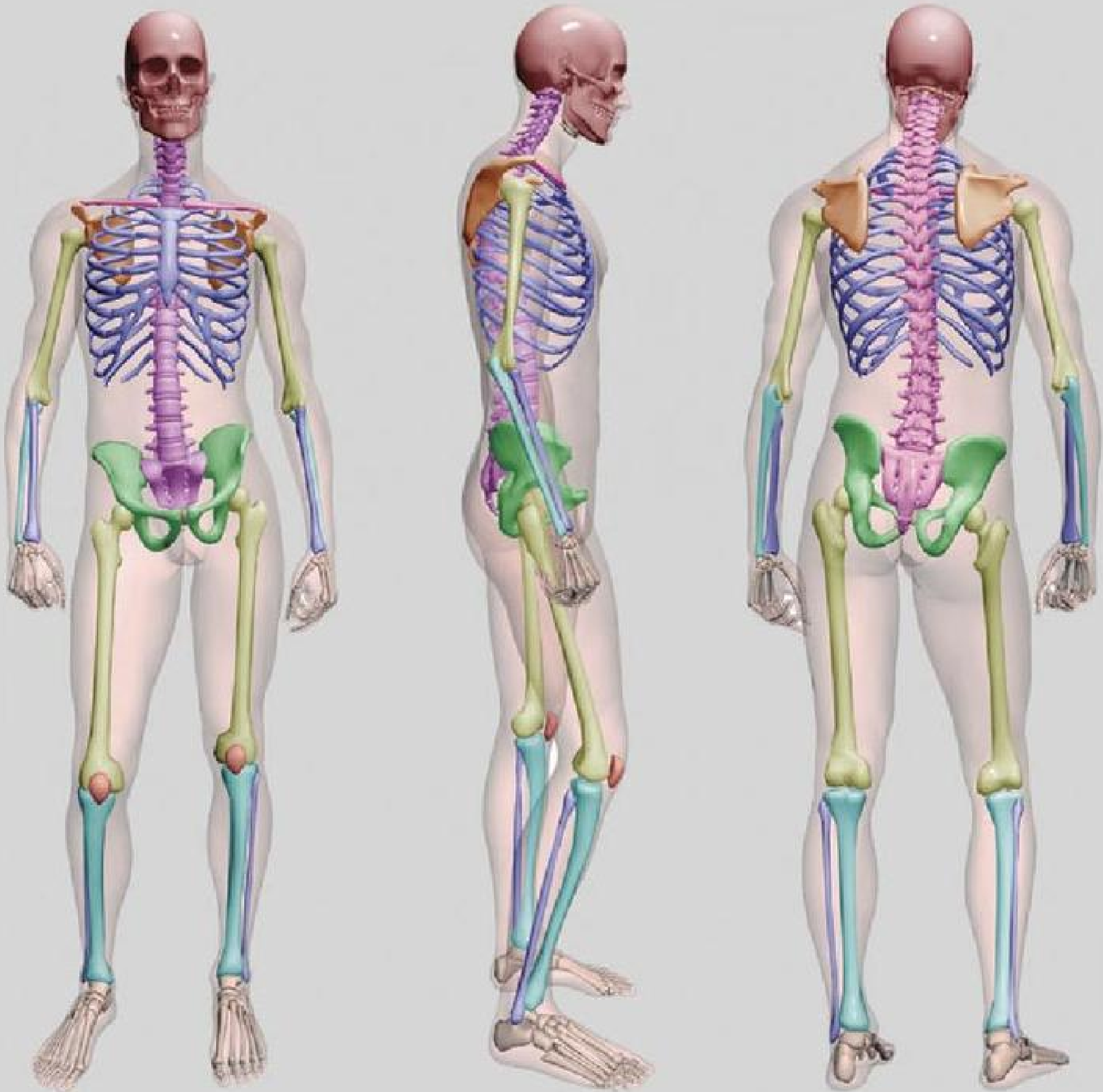

## IMPORTANT LANDMARKS OF TORSO

i

**PROMINENT SUBCUTANEOUS PROTRUSIONS – GENERALLY POINTS OF BONE, THOUGH SOME TIMES FORMED BY ENTIRE BONES, ARE CALLED BONY LANDMARKS OR SIMPLY LANDMARKS. THEY MAY SERVE AS IMPORTANT PROPORTIONAL MEASURING POINTS OF THE BODY. LANDMARKS ARE THE KEY TO UNDERSTANDING THE EXACT POSITION OF THE ENTIRE SKELETON, WHICH FOR THE MOST PART IS EMBEDDED IN THE SOFT TISSUES OF THE BODY.**



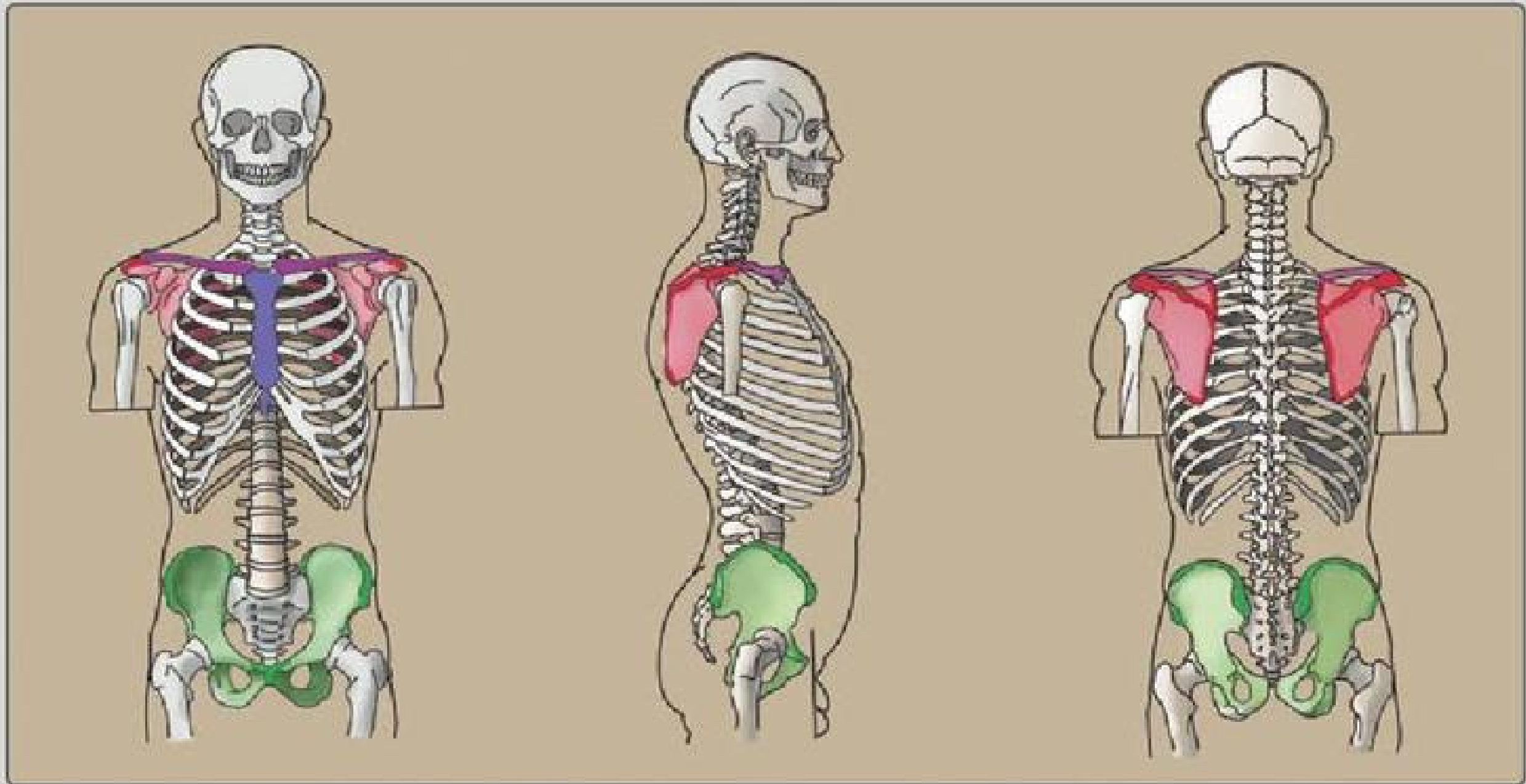

SHOULDER BLADE (SCAPULA)



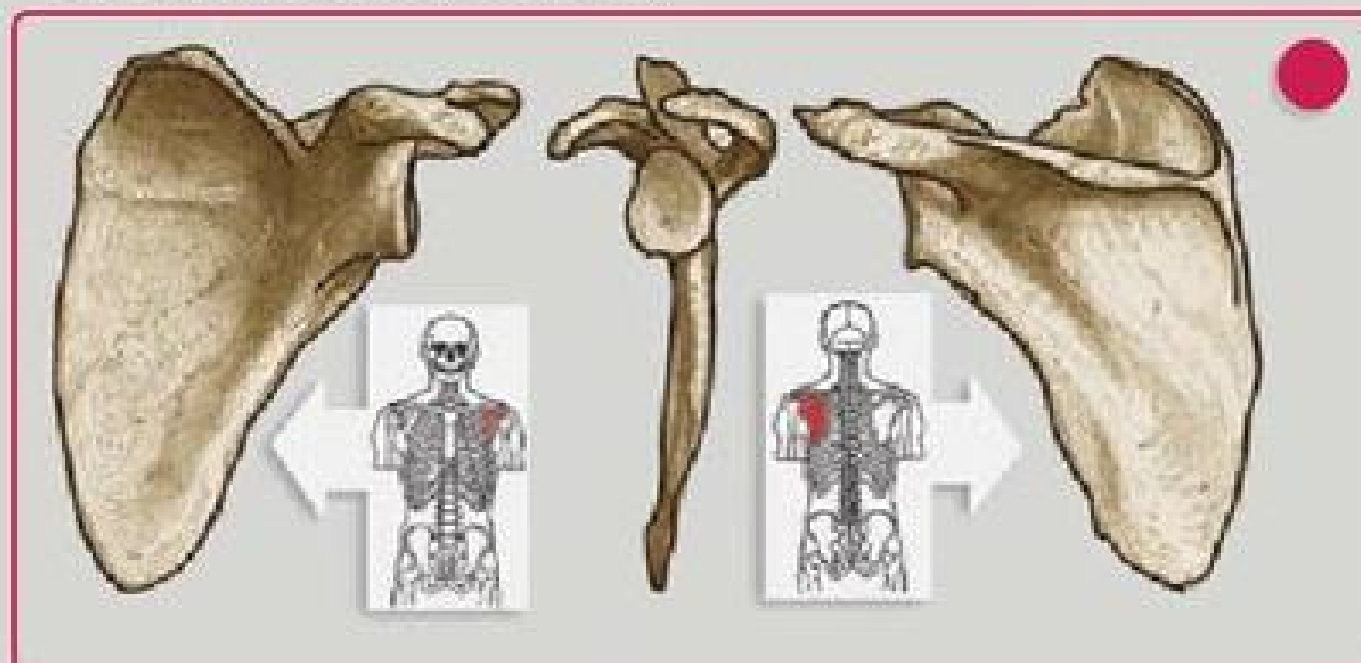

CHEST BONE (STERNUM)



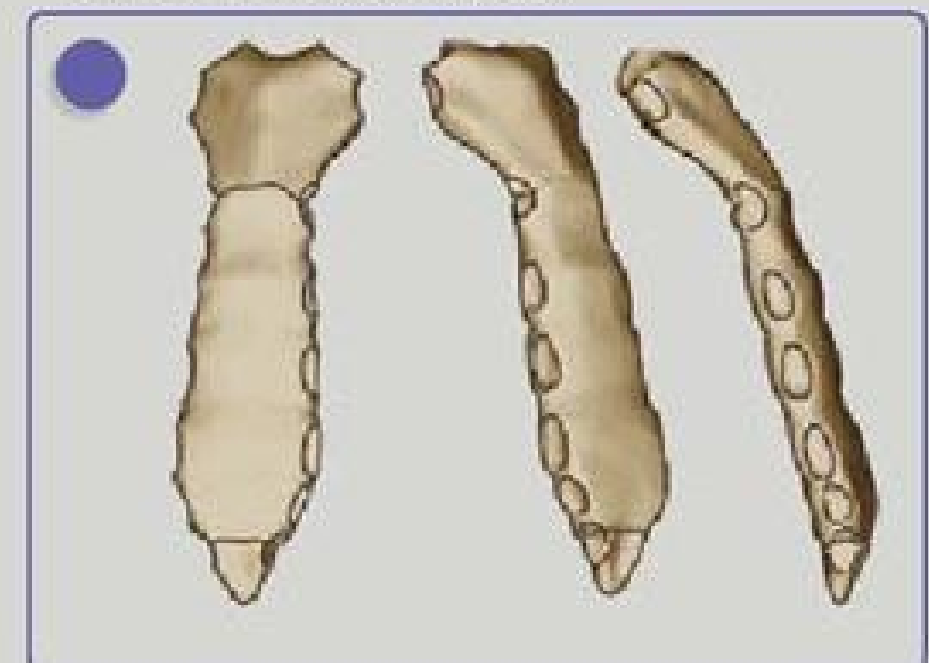

PELVIS

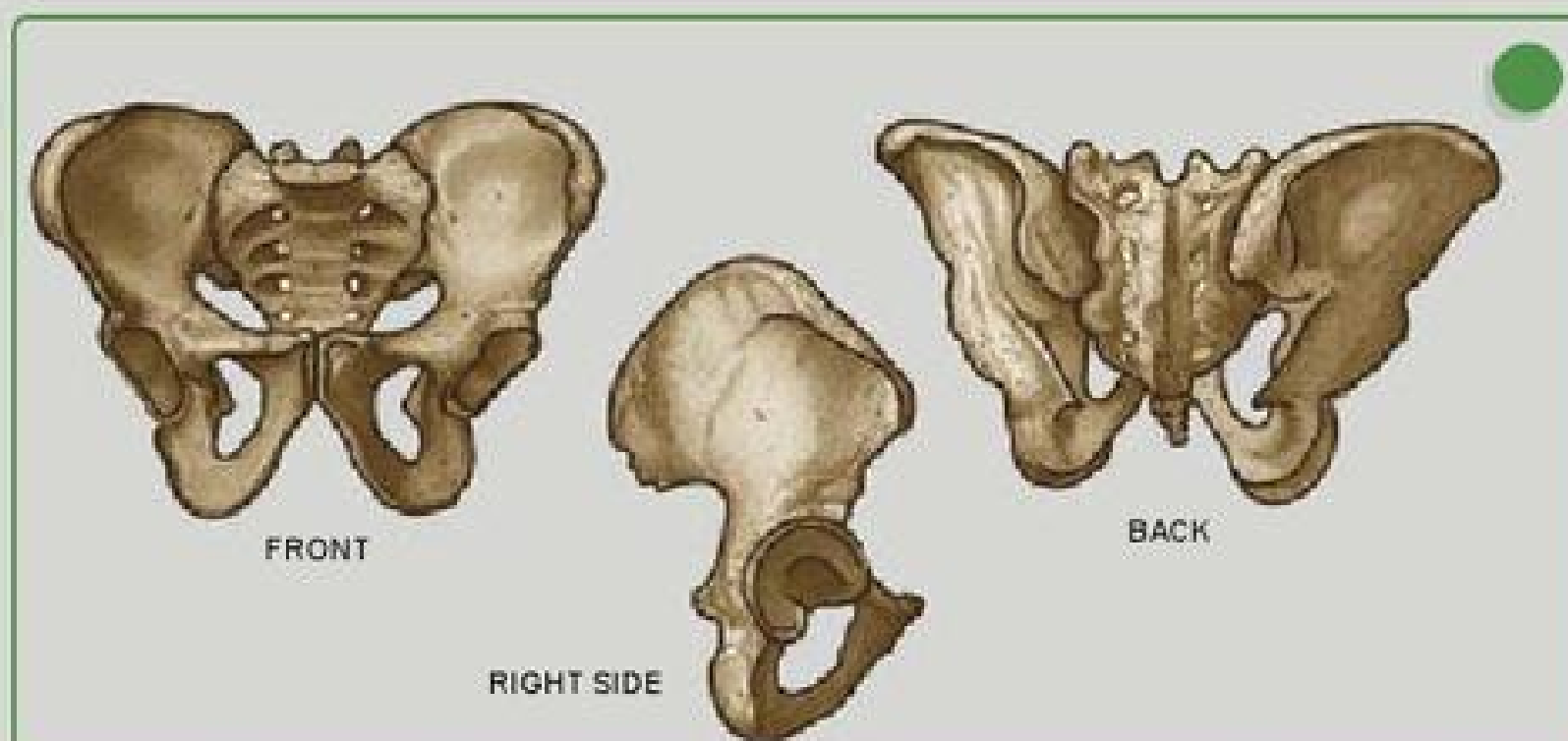

CLAVICLE



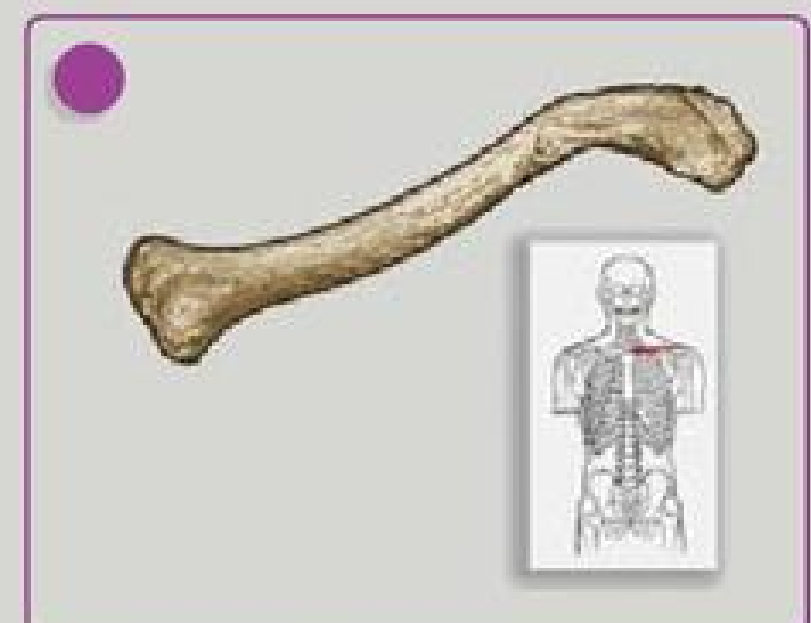

## MAIN LANDMARKS OF BACK OF THE TORSO

i



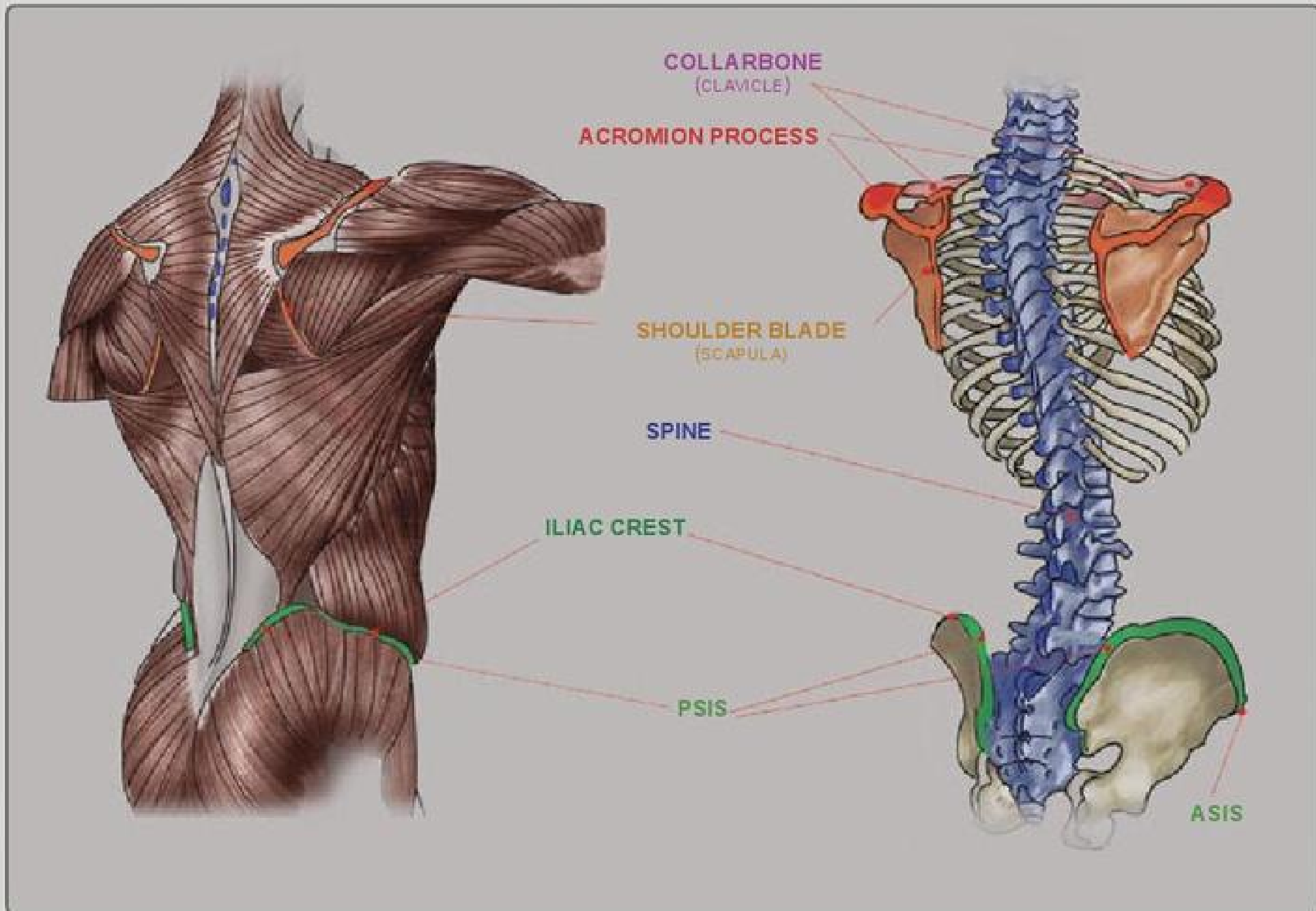

THE MALE'S **SHOULDER BLADE** IS COVERED BY A THICK LAYER OF MUSCLES AND IS HARDER TO LOCATE THAN A FEMALE'S.



PAY ATTENTION TO POSITION OF **SHOULDER BLADE** DURING ARM MOVEMENTS!



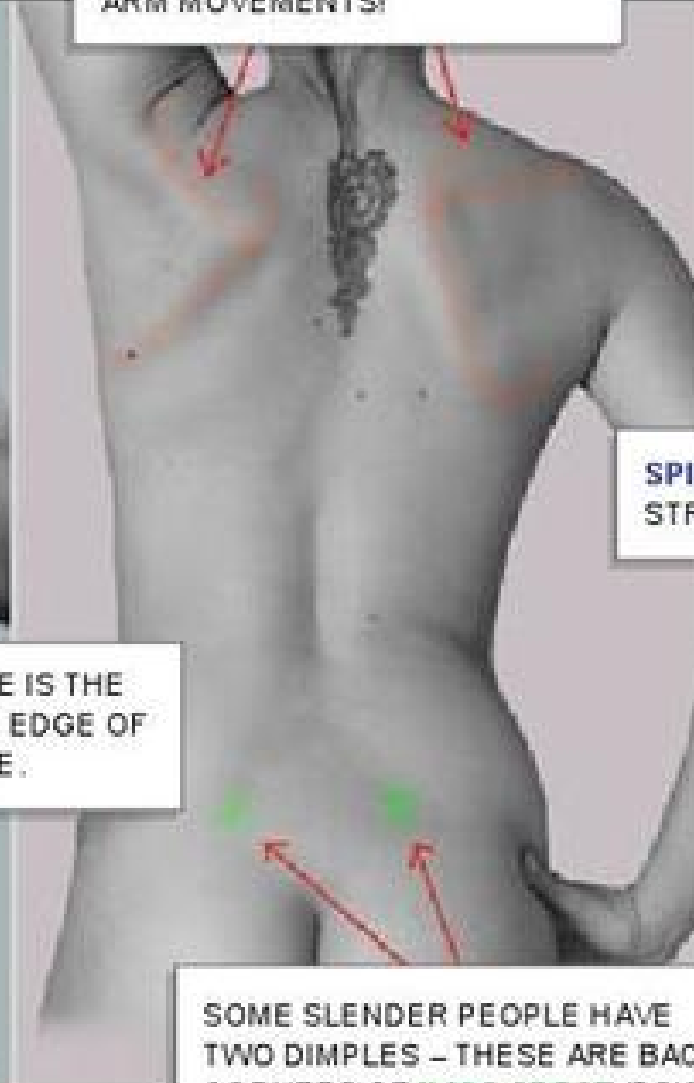

AC JOINT IS WHERE **CLAVICLE** MEETS **ACROMION**.

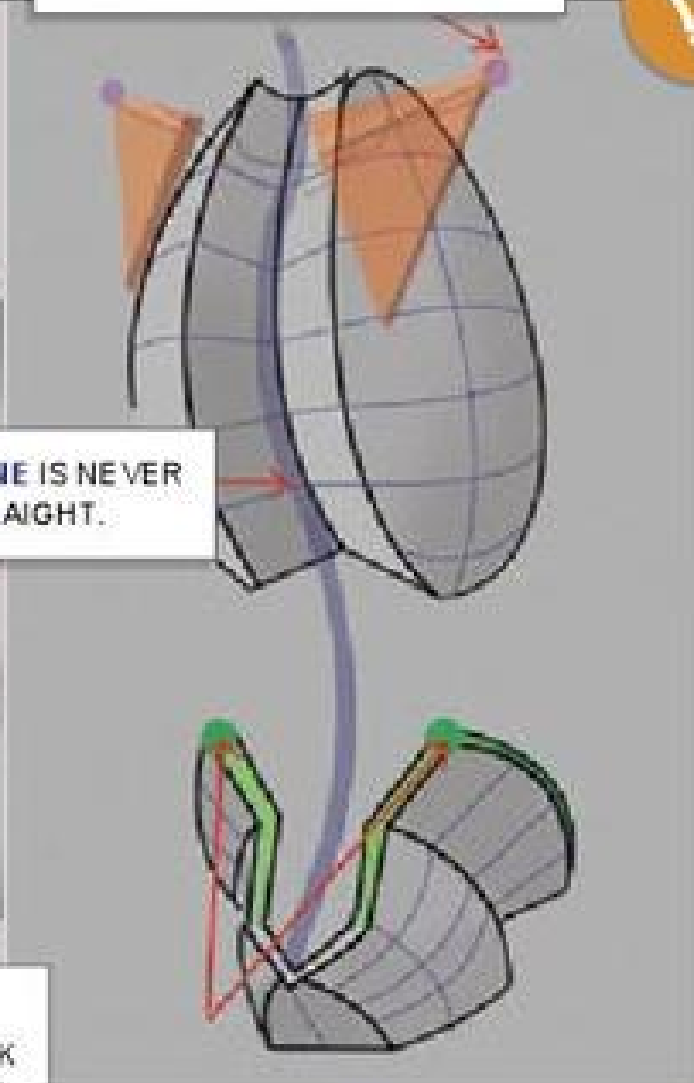

**SPINE IS NEVER STRAIGHT.**

THIS LINE IS THE BOTTOM EDGE OF RIB CAGE.

SOME SLENDER PEOPLE HAVE TWO DIMPLES – THESE ARE BACK CORNERS OF **ILIAC CREST (PSIS)**.

## MAIN LANDMARKS OF FRONTAL TORSO

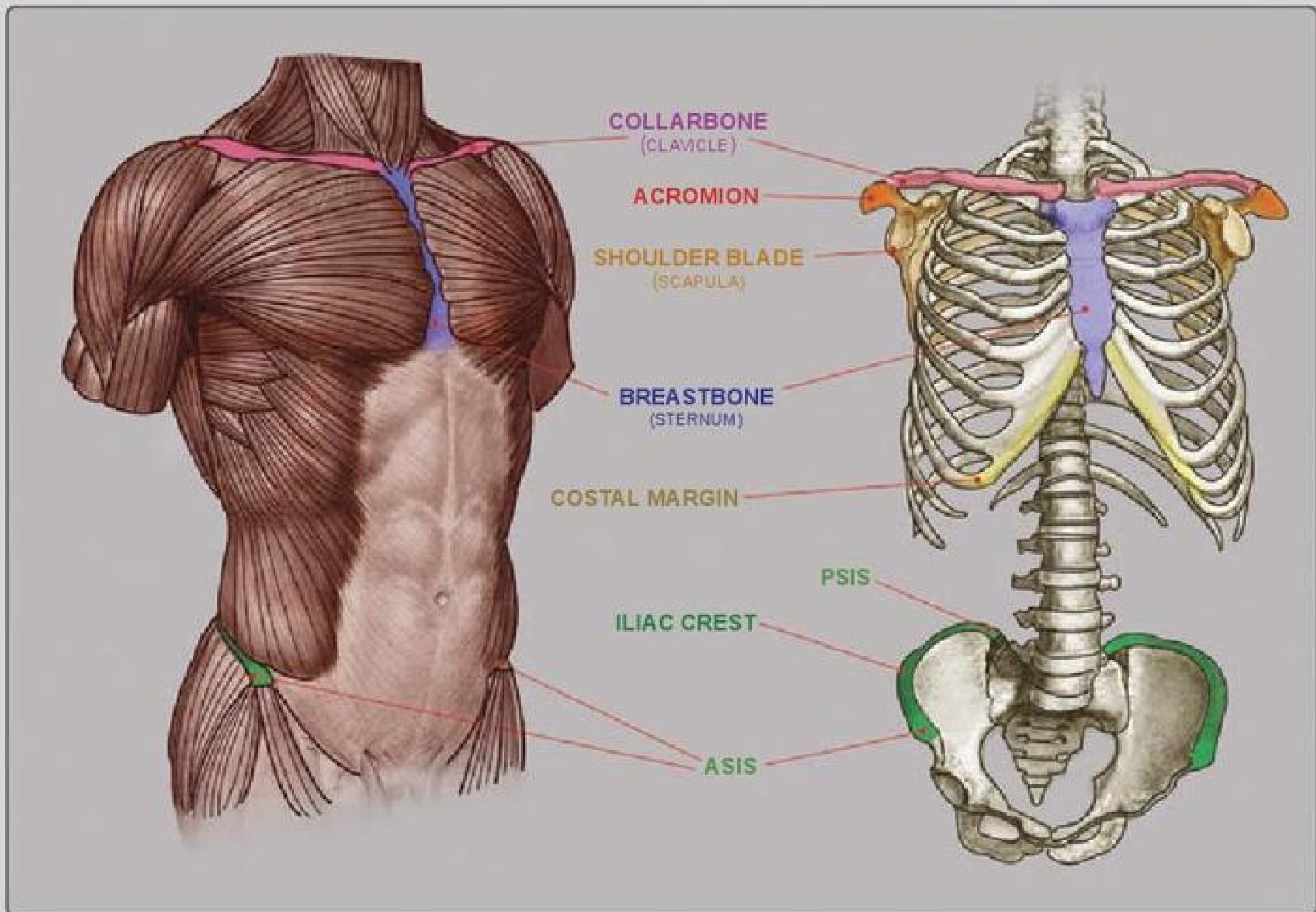

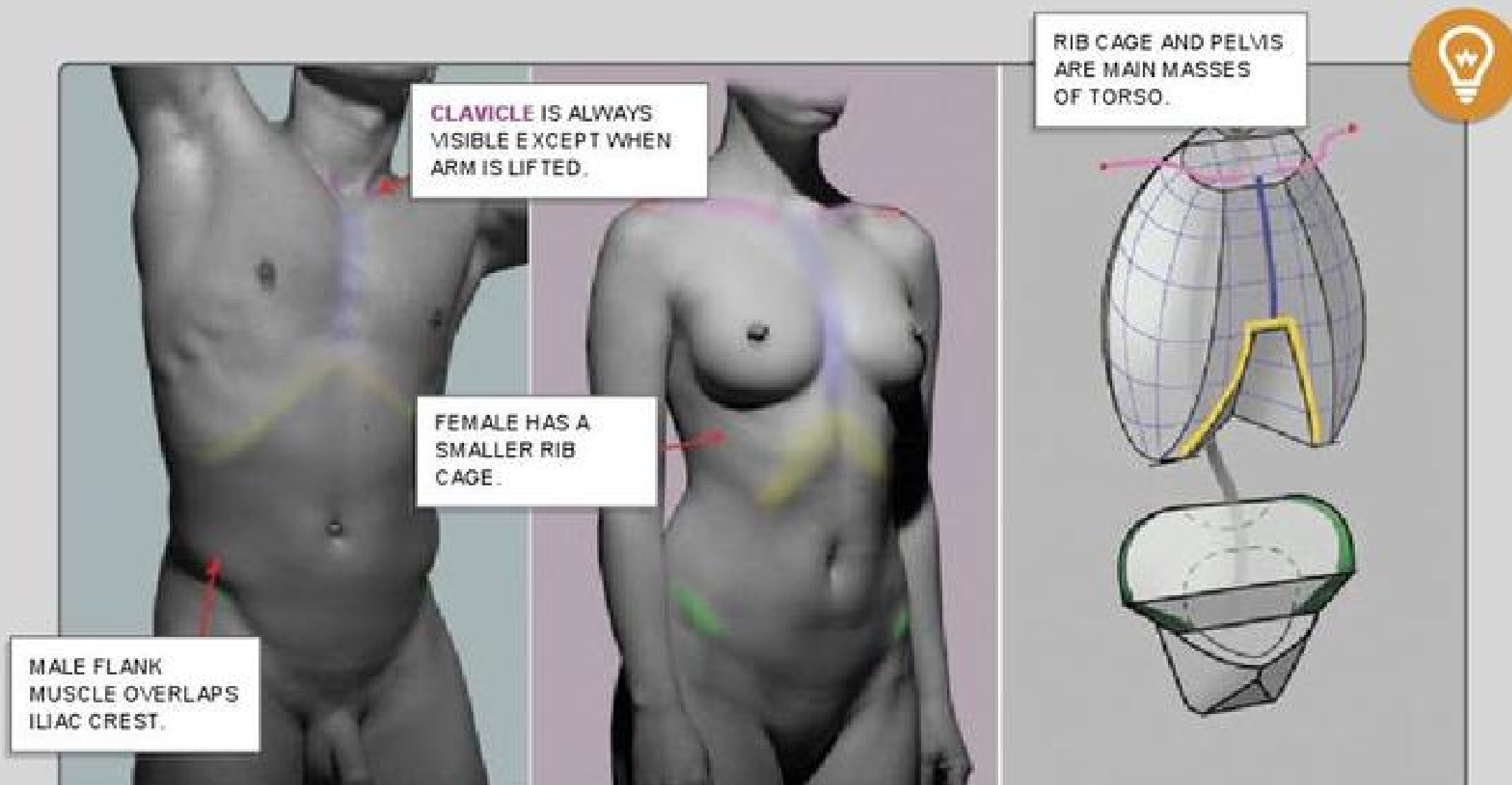

## MAIN DIFFERENCES BETWEEN MALE AND FEMALE SKELETONS



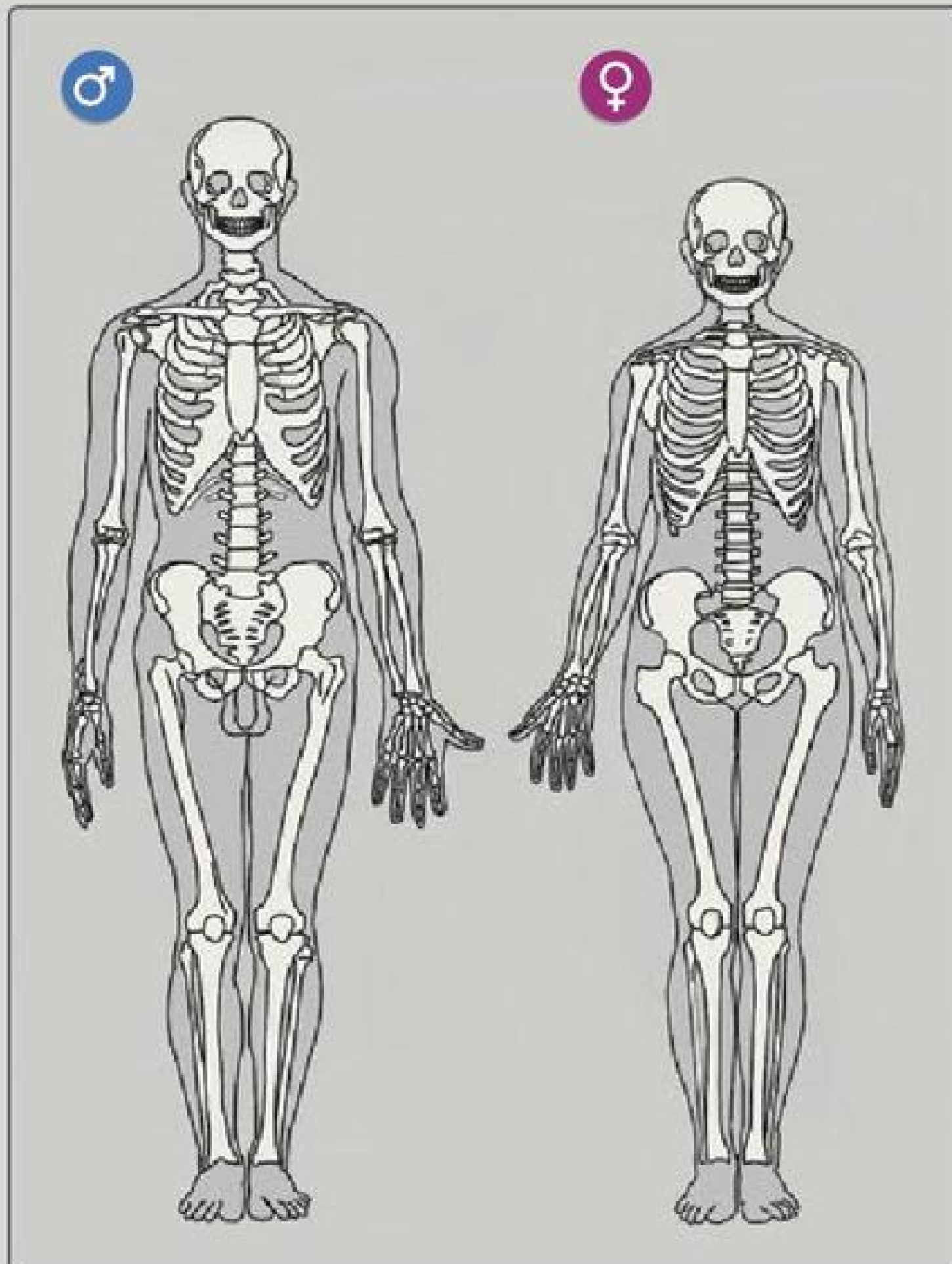

SKULL



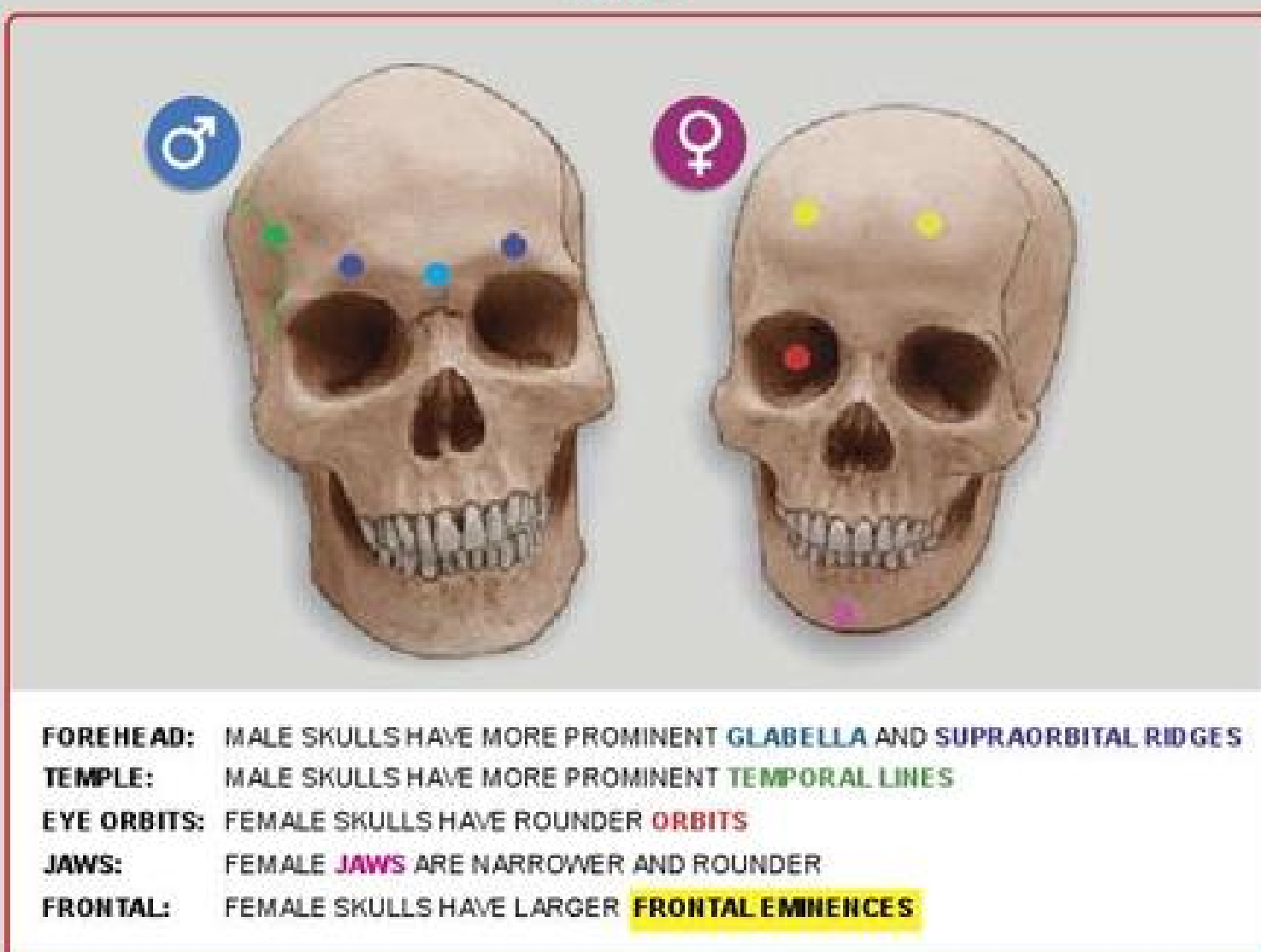

PELVIS



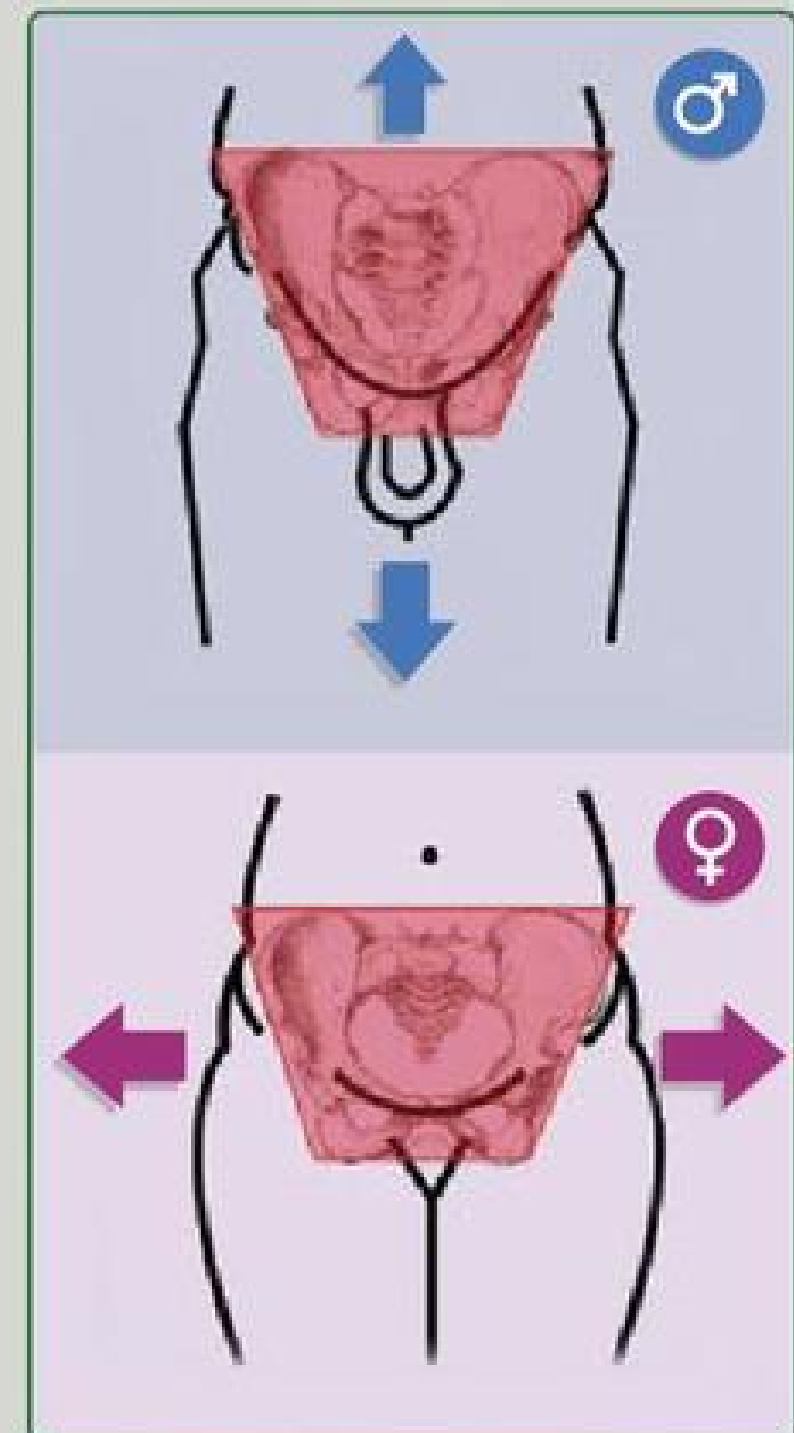

RIB CAGE



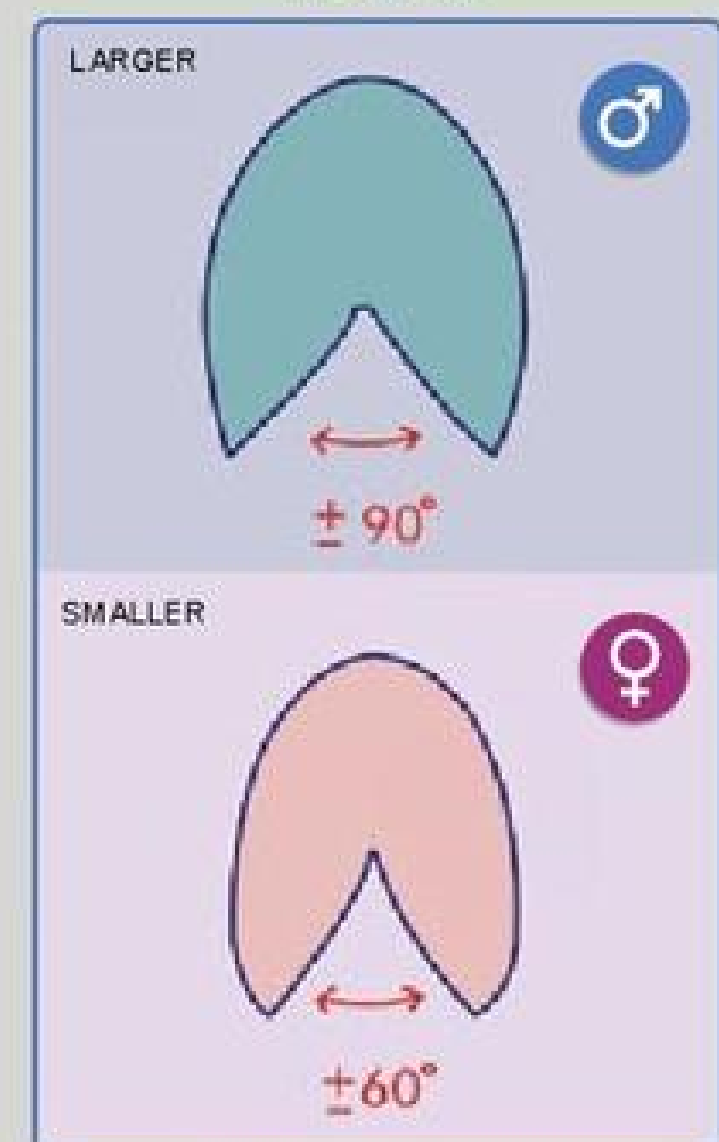

# MOST IMPORTANT DIFFERENCES BETWEEN MALE AND FEMALE BODY SHAPES

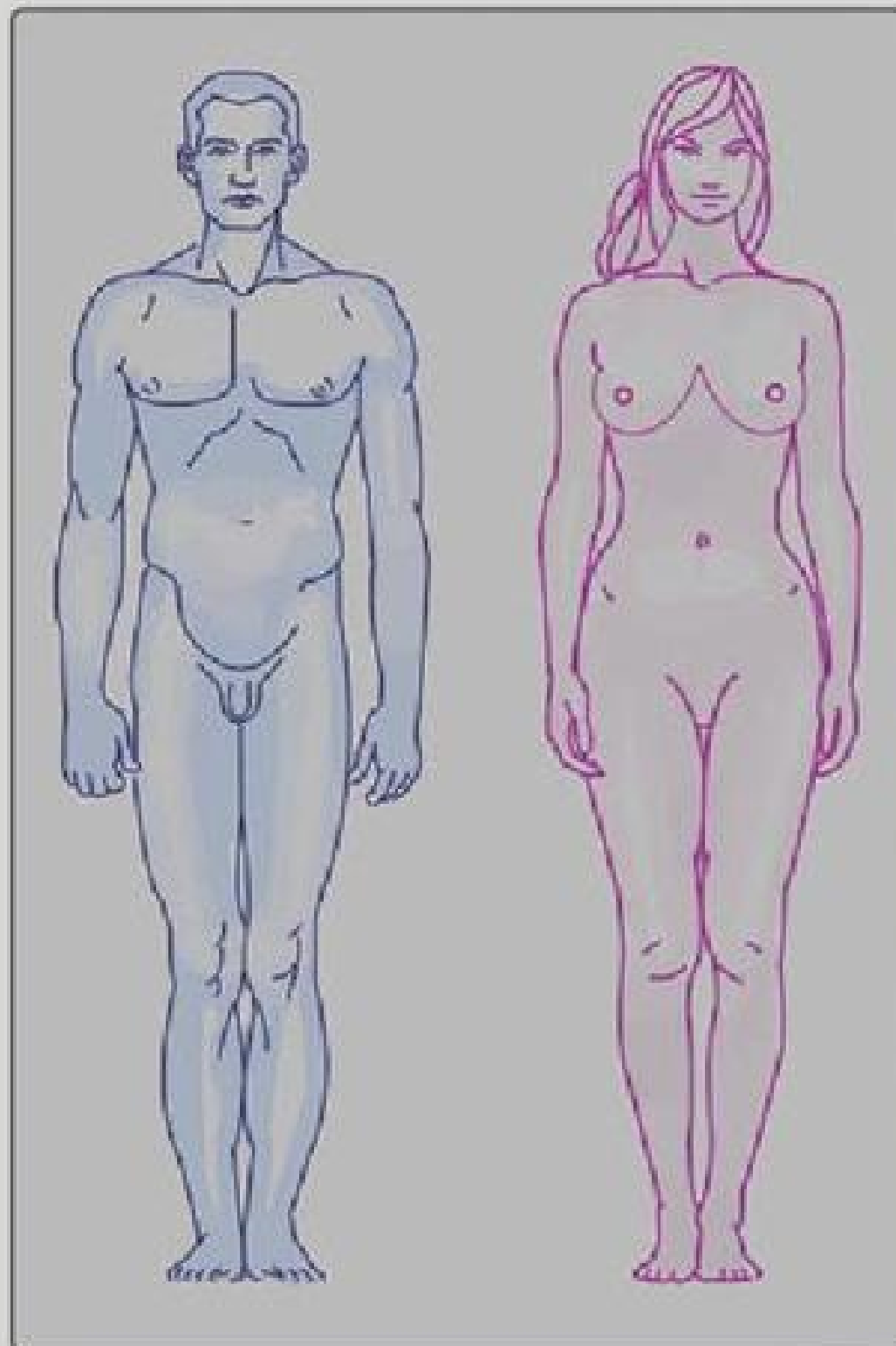

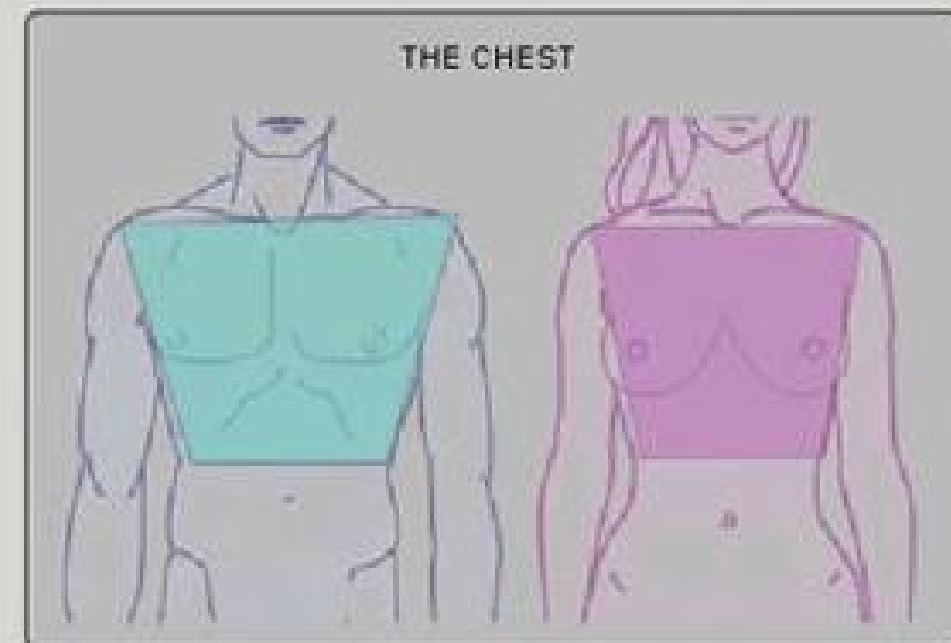

**NOTE:**  
DIFFERENCE IN  
SILHOUETTE  
AT SHOULDERS  
AND HIPS.



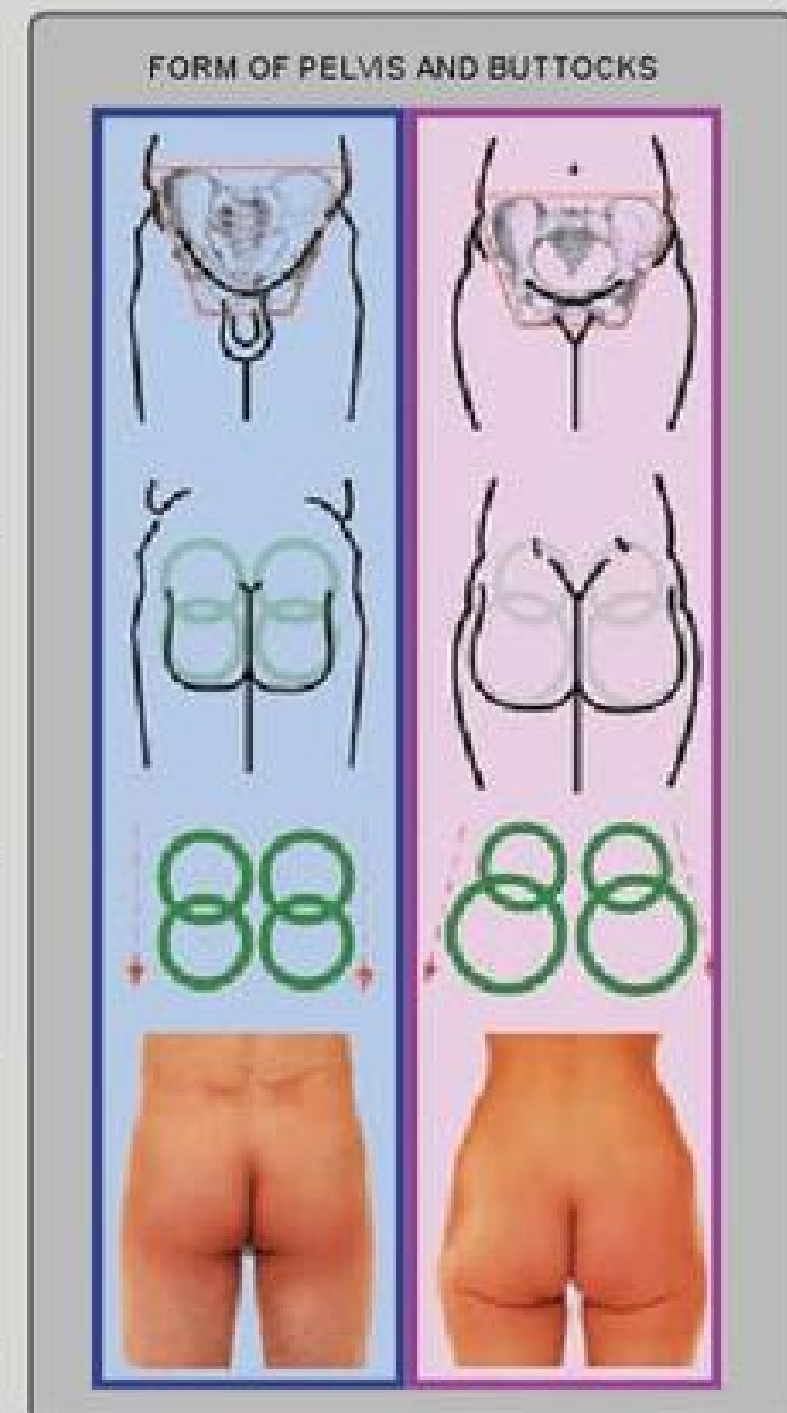

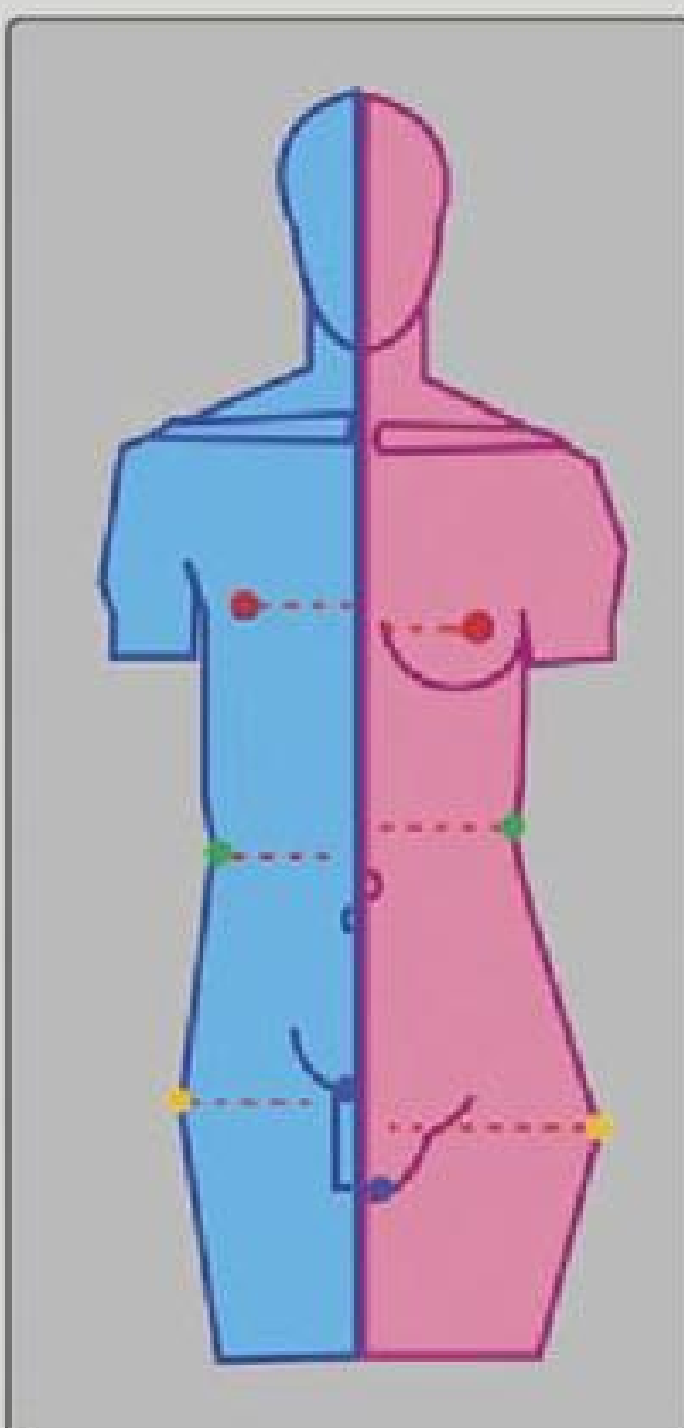

FEMALE FORMS ARE  
SOFTER AND CURVILINEAR.  
MALE FORMS ARE MORE  
ANGULAR.

FEMALE HAS SLIGHTLY  
THICKER SUBCUTANEOUS  
FAT THAN MALE.

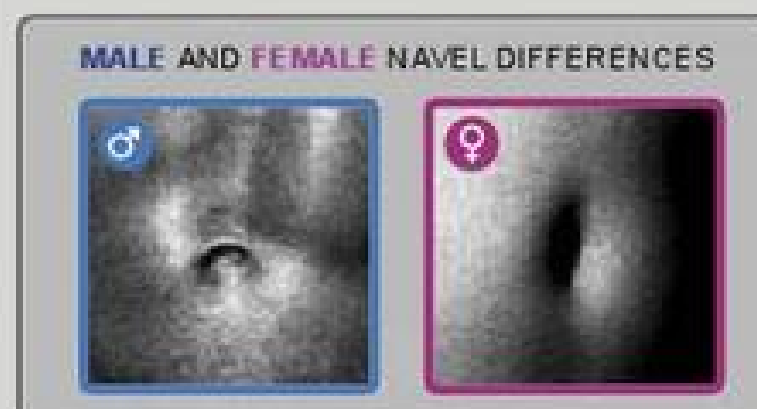

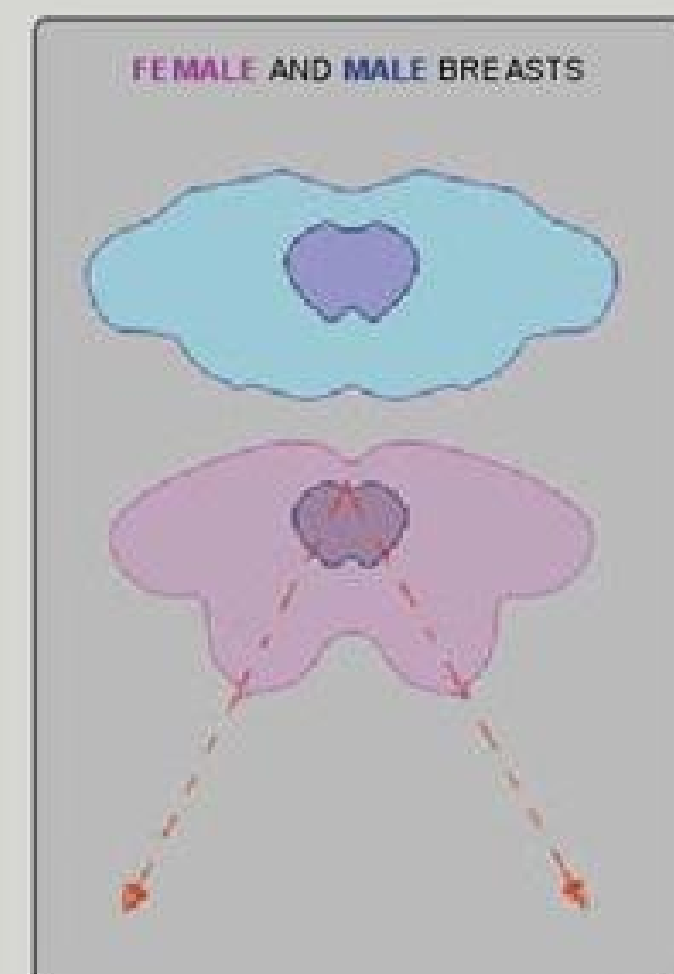

## HOW TO MAKE A FIGURE MORE ATTRACTIVE



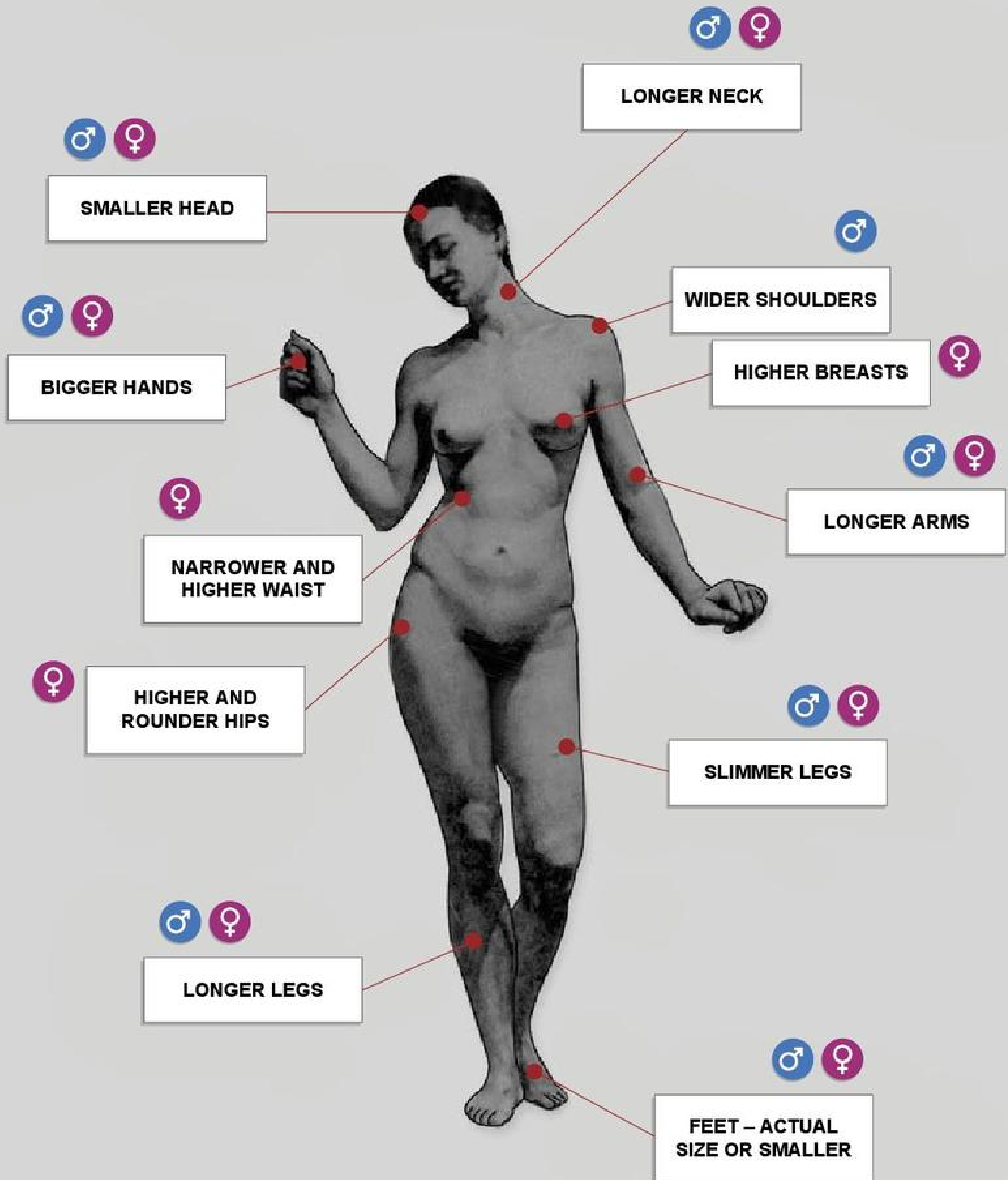

## SILENT KILLER



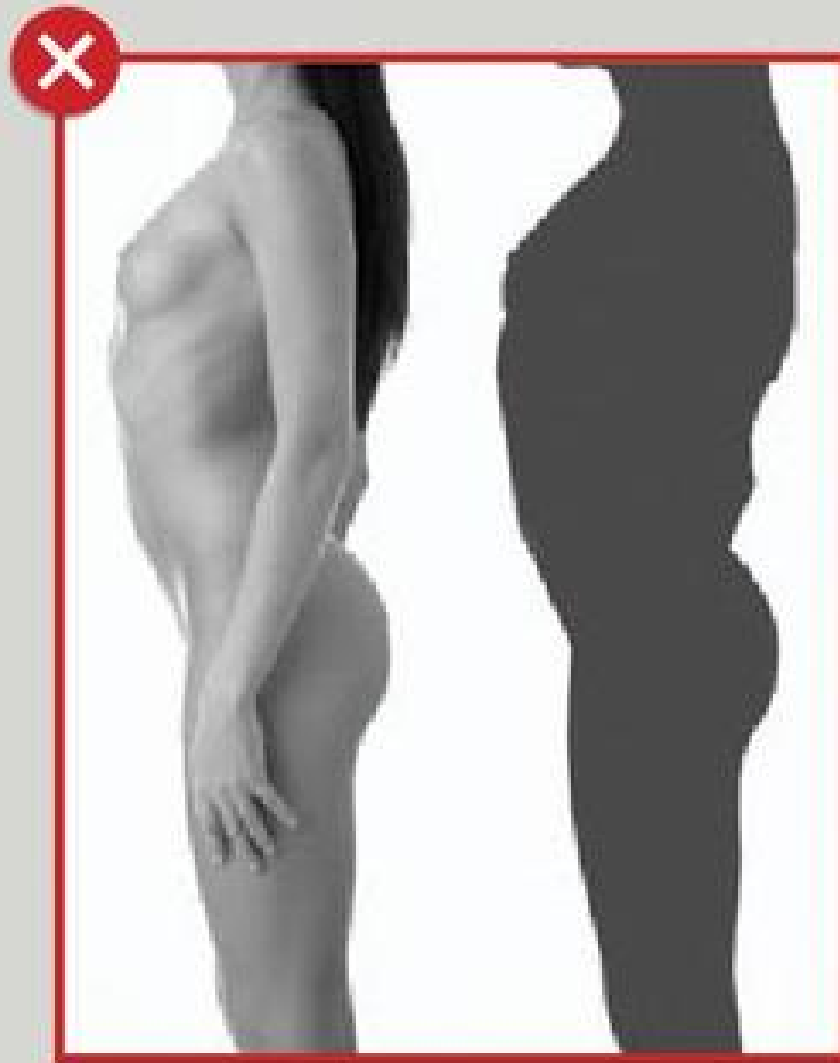

THE MOST ESSENTIAL ELEMENTS IN FIGURE SCULPTURE NEED TO BE FAR ENOUGH FROM THE BODY. IF YOU CAN'T EASILY DISTINGUISH YOUR CHARACTER BY SILHOUETTE ALONE, THEN RECONSIDER THE COMPOSITION! AN UNCLEAR SILHOUETTE IS THE "SILENT KILLER" OF DESIGN!



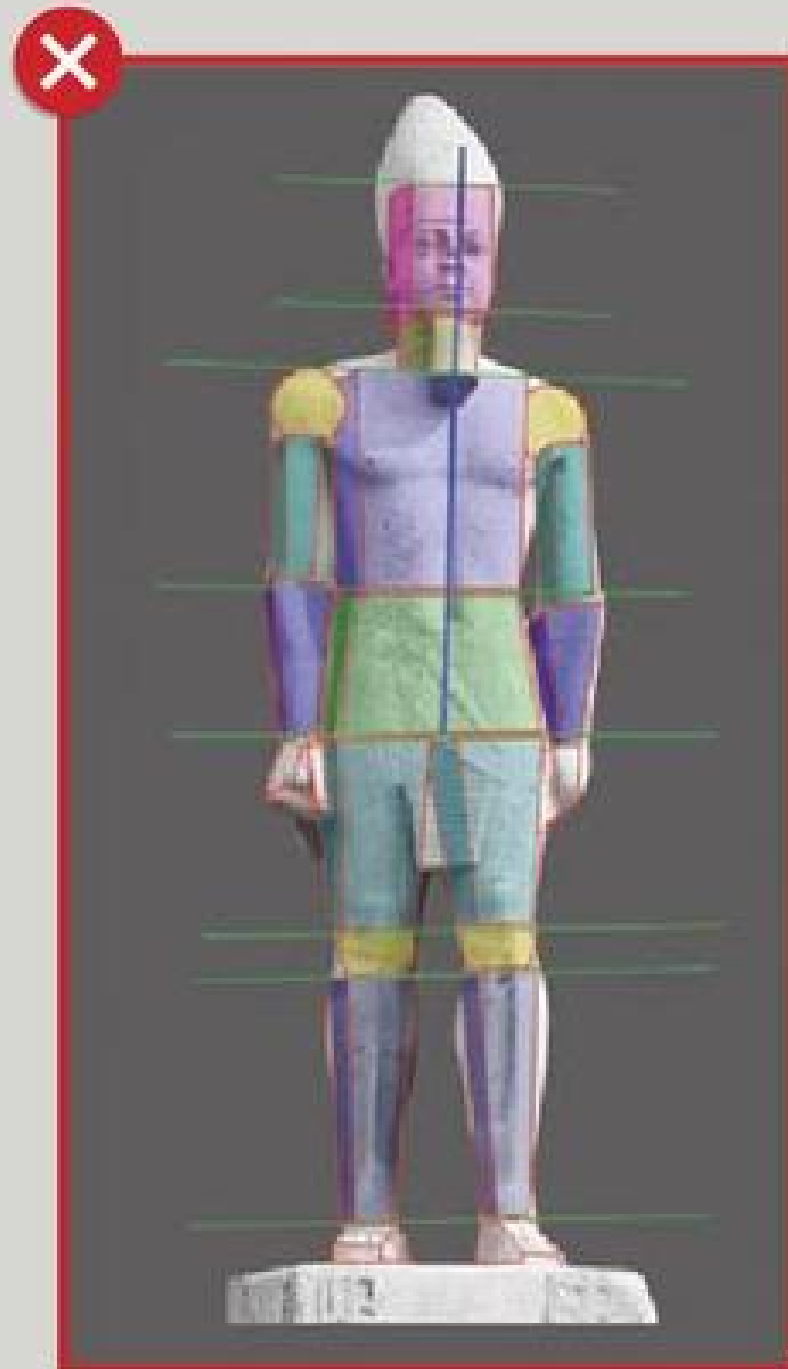

ANOTHER KILLER IS **SYMMETRY**! SYMMETRICAL FIGURE SEEMS LIFELESS AND BORING.

## CONTRAPPOSTO

THIS TERM DESCRIBES THE POSITION OF A FIGURE IN WHICH THE HIPS AND LEGS ARE TURNED IN A DIFFERENT DIRECTION FROM THAT OF THE SHOULDERS AND HEAD; THE FIGURE TWISTS ON ITS OWN VERTICAL AXIS. THE FIGURE'S BODY AND POSTURE IS DEPICTED AS A SINUOUS OR SERPENTINE "S" SHAPE.



# LAZY "S"



**DRAW IMAGINARY S-SHAPED LINES AND BY FOLLOWING THEM, YOU CAN EASILY CONSTRUCT THE CURVES OF THE BODY.**



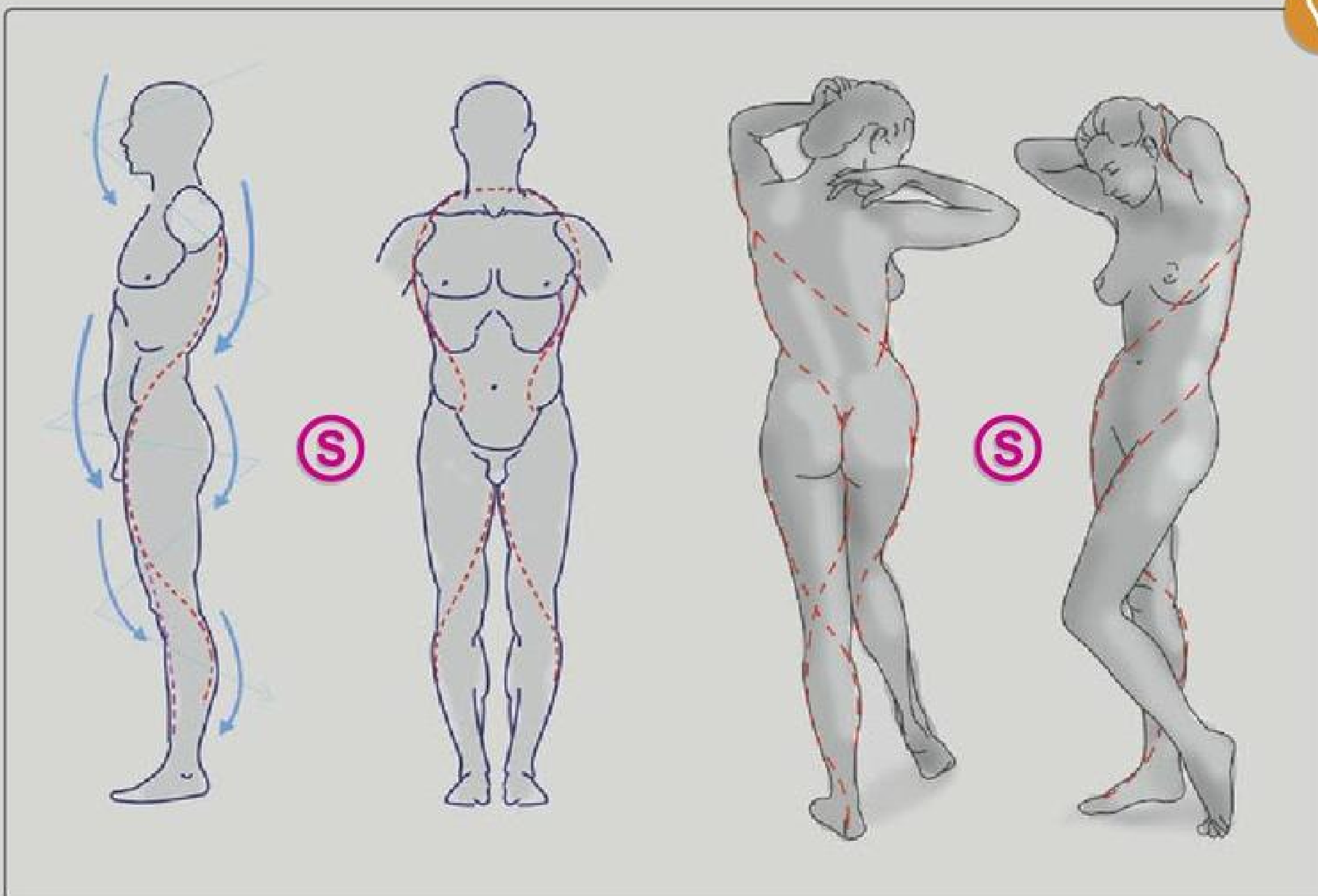

## 5 POSITION COMBINATIONS OF MOVABLE MASSES

i

ERECT



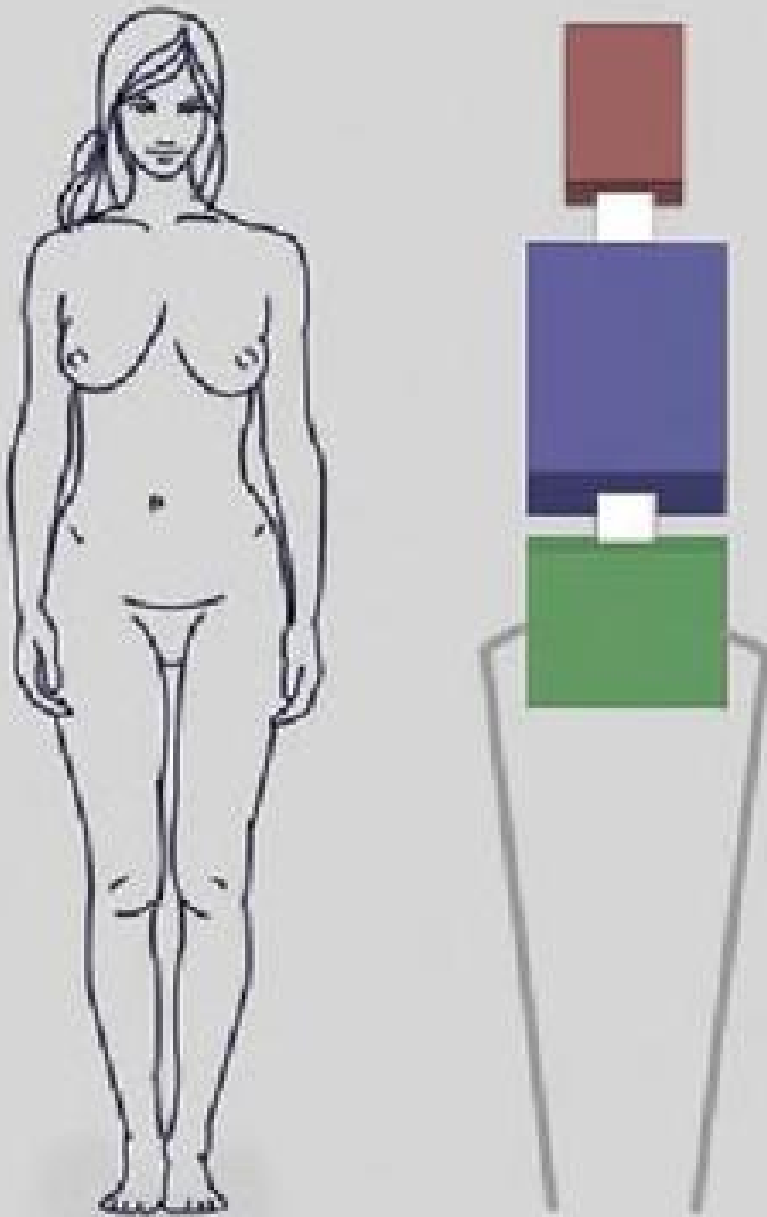

TIPPED BACK



COMBINATION



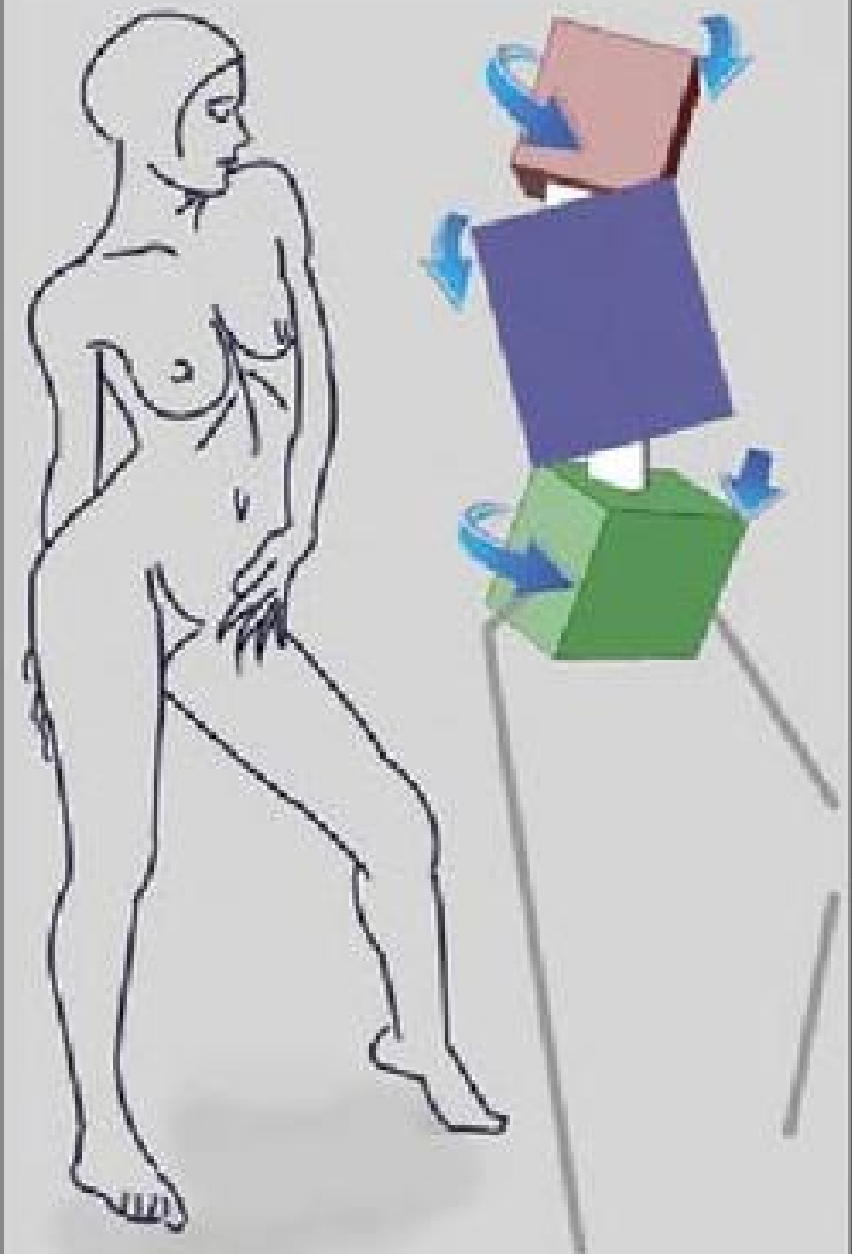

ROTATED

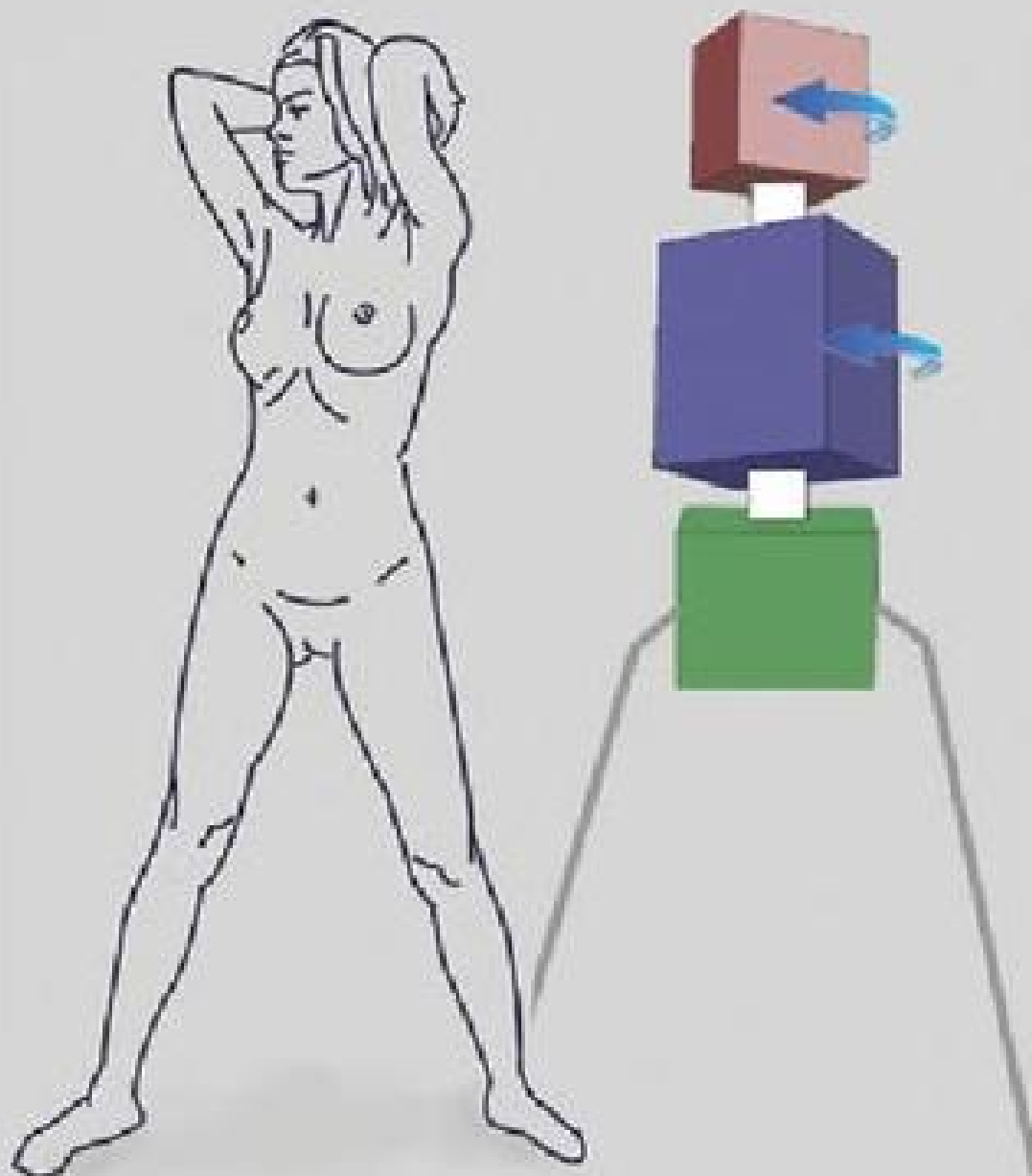

TILTED

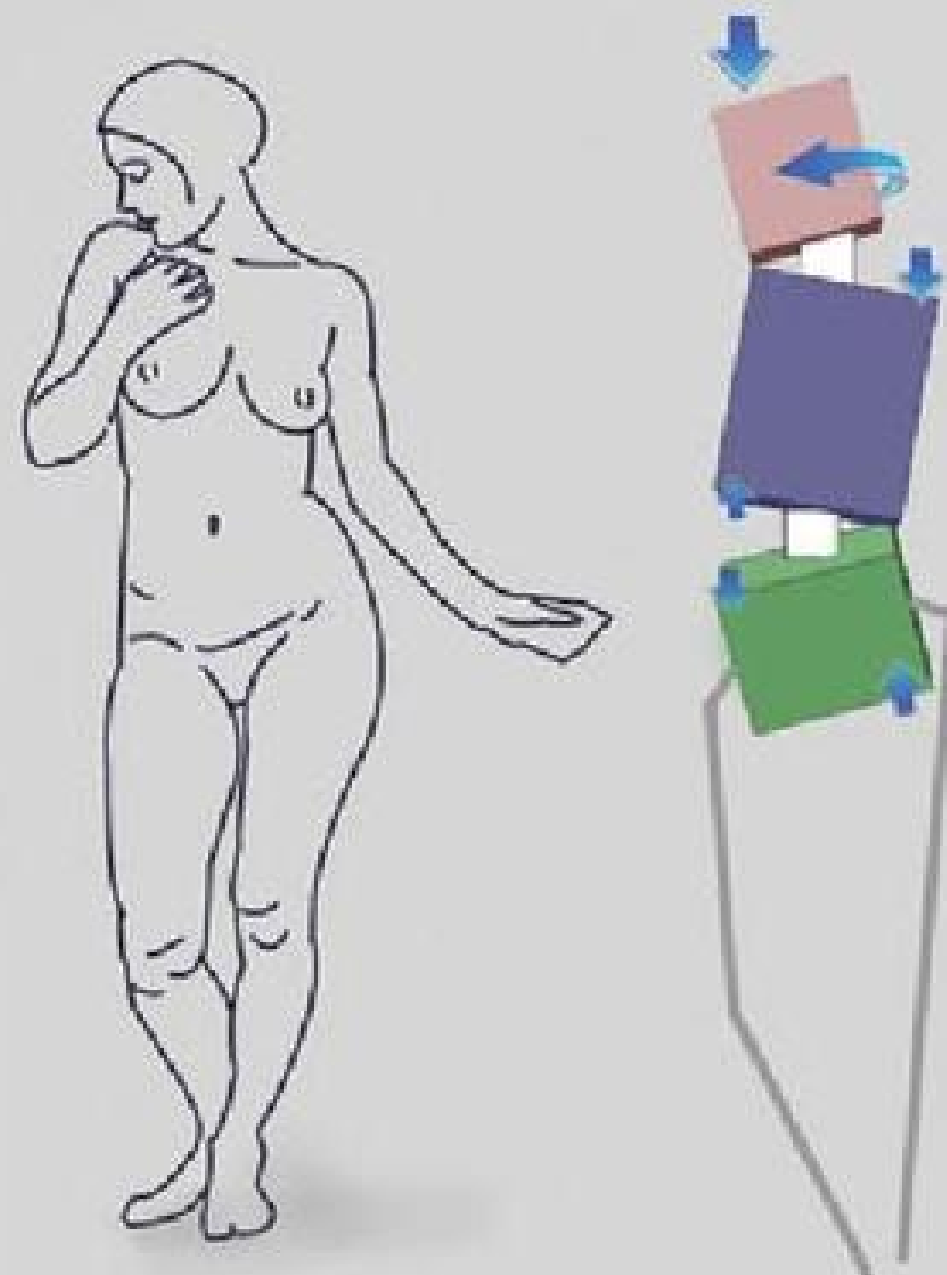

# PROPORTIONS IN HEAD UNITS OF MOVABLE MASSES



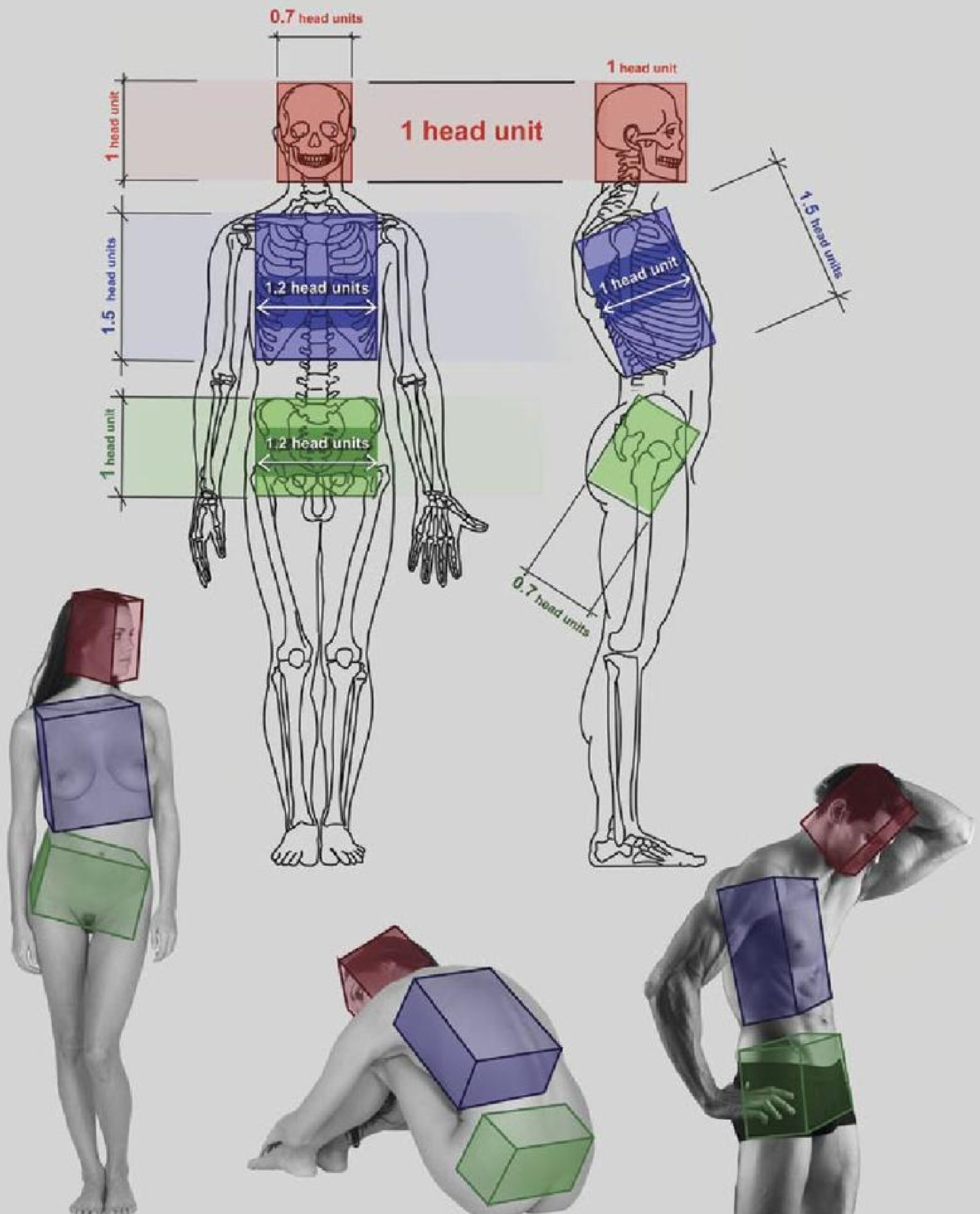

## FEMALE TORSO FROM REALISTIC TO SIMPLIFIED

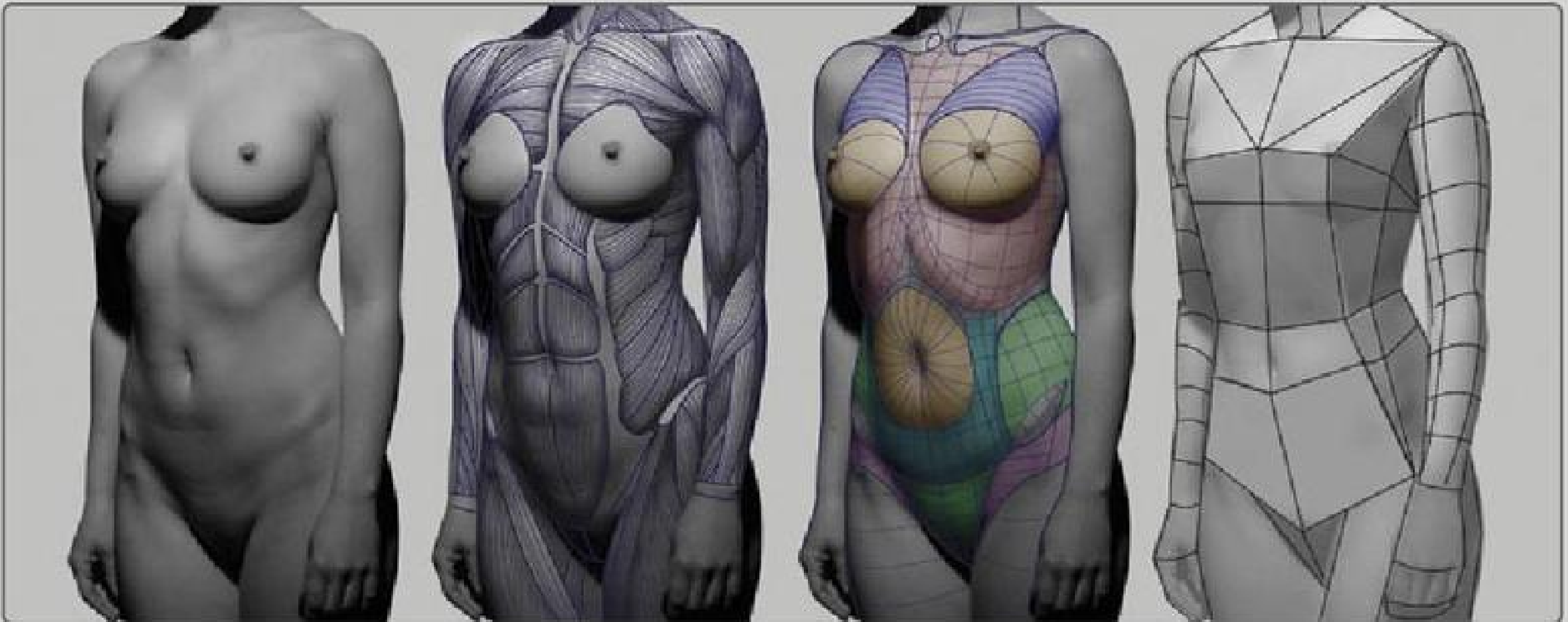

REAL

MUSCLES

SHAPES

BLOCK-OUT



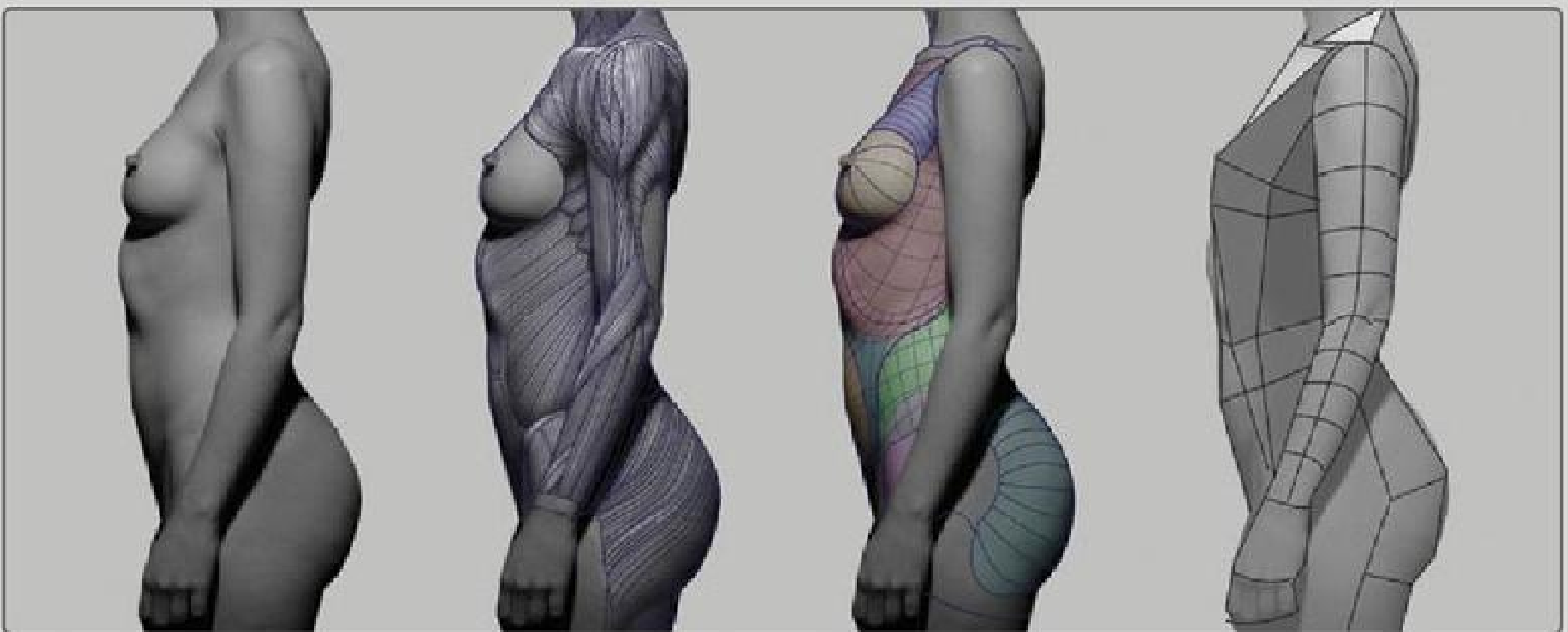

# MALE TORSO FROM REALISTIC TO SIMPLIFIED

i

MASSES



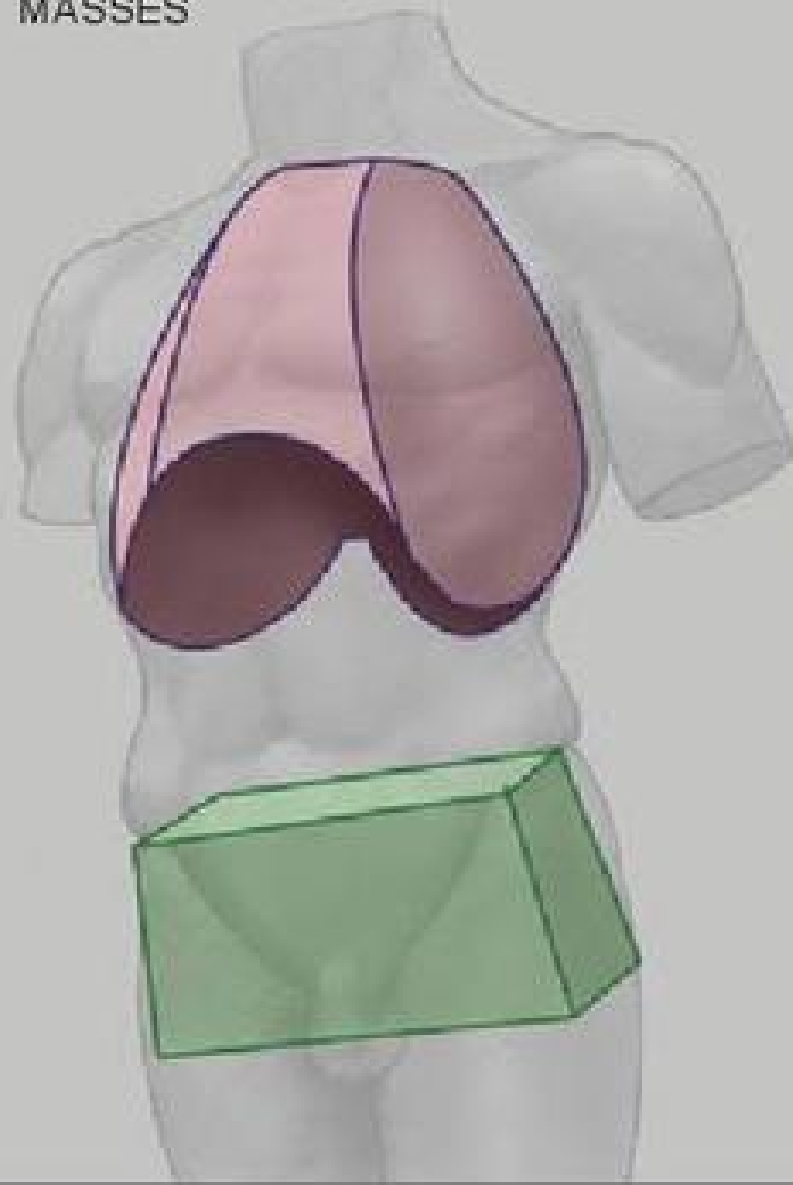

BLOCK-OUT



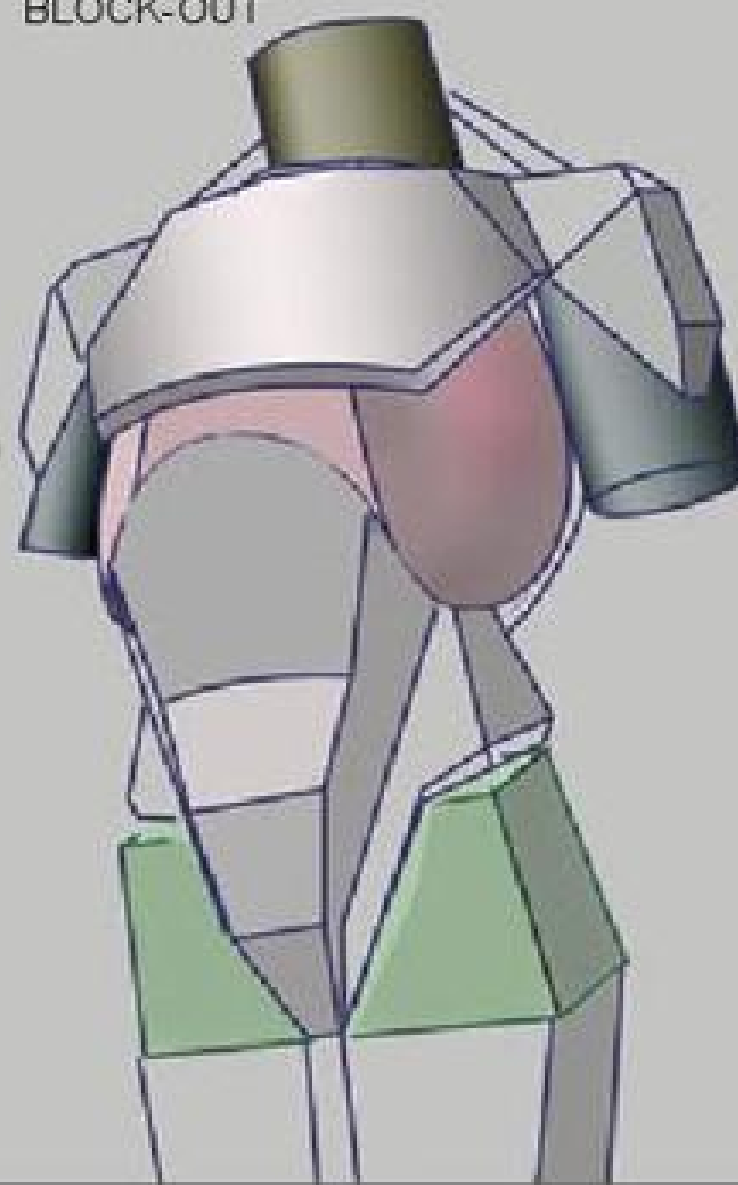

MESH



BONES



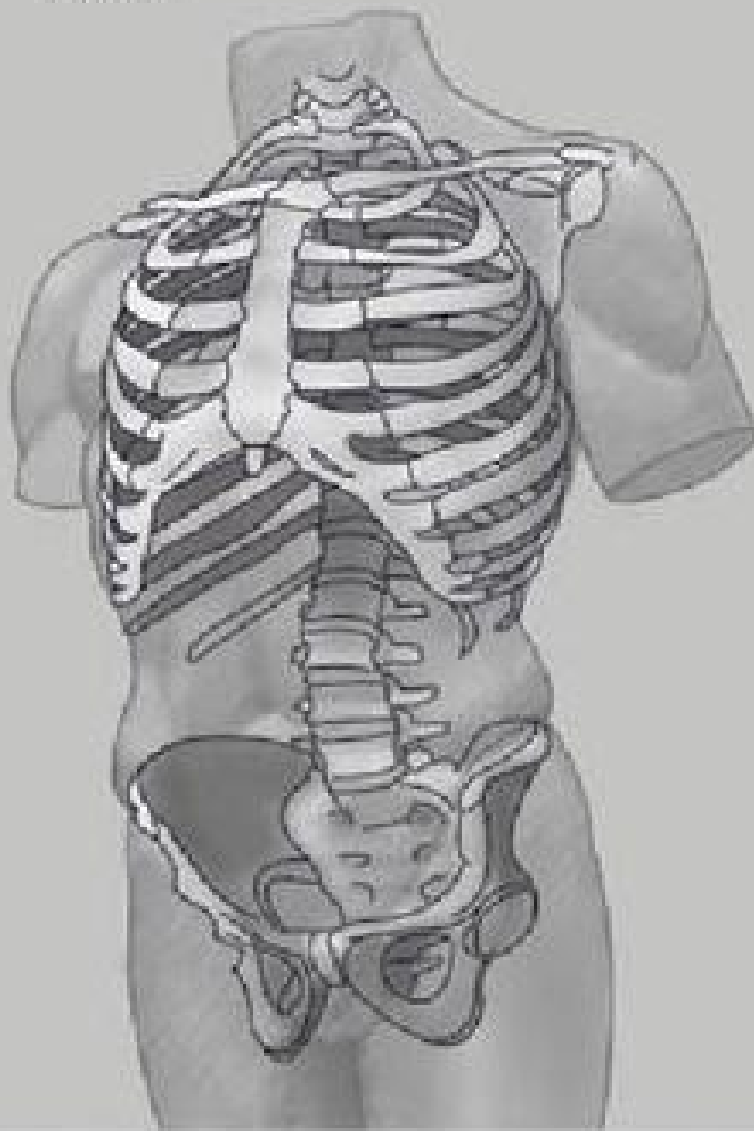

MUSCLES



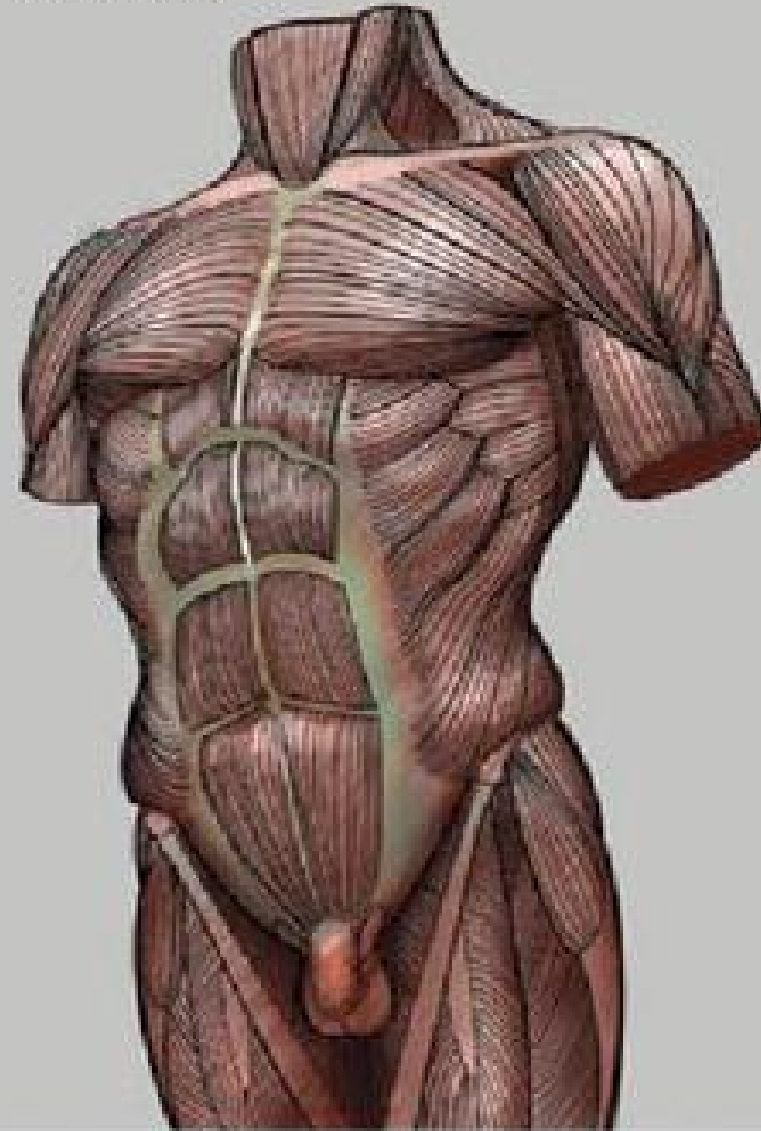

REALISTIC



## ANGULAR RELATIONSHIP OF MOVABLE MASSES OF TORSO





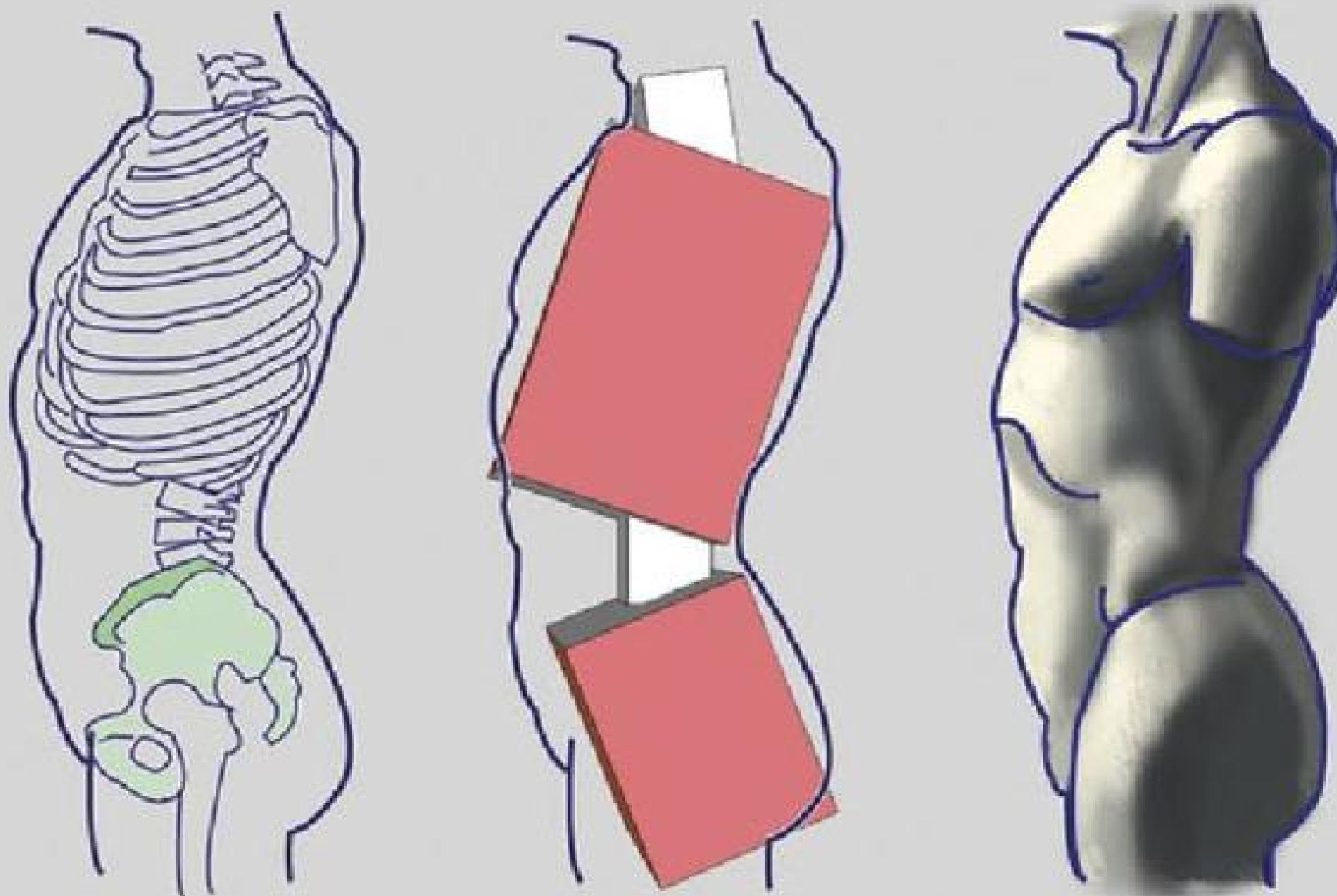

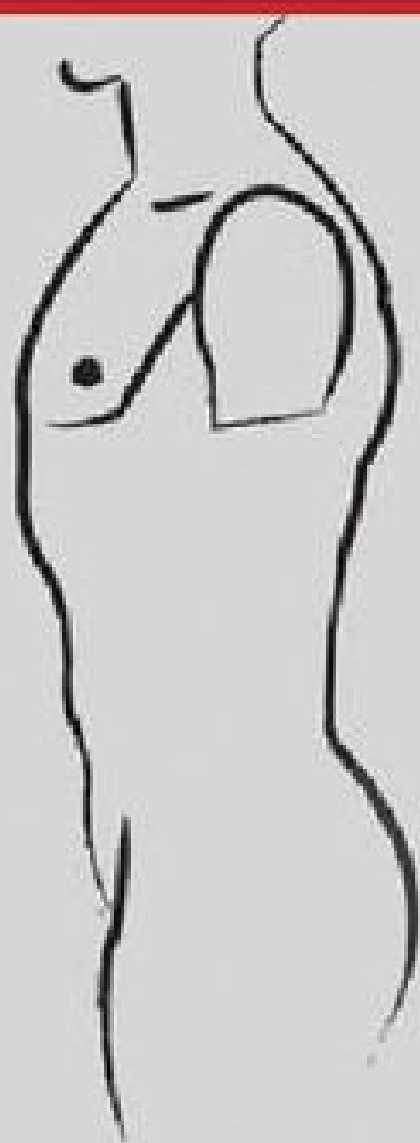

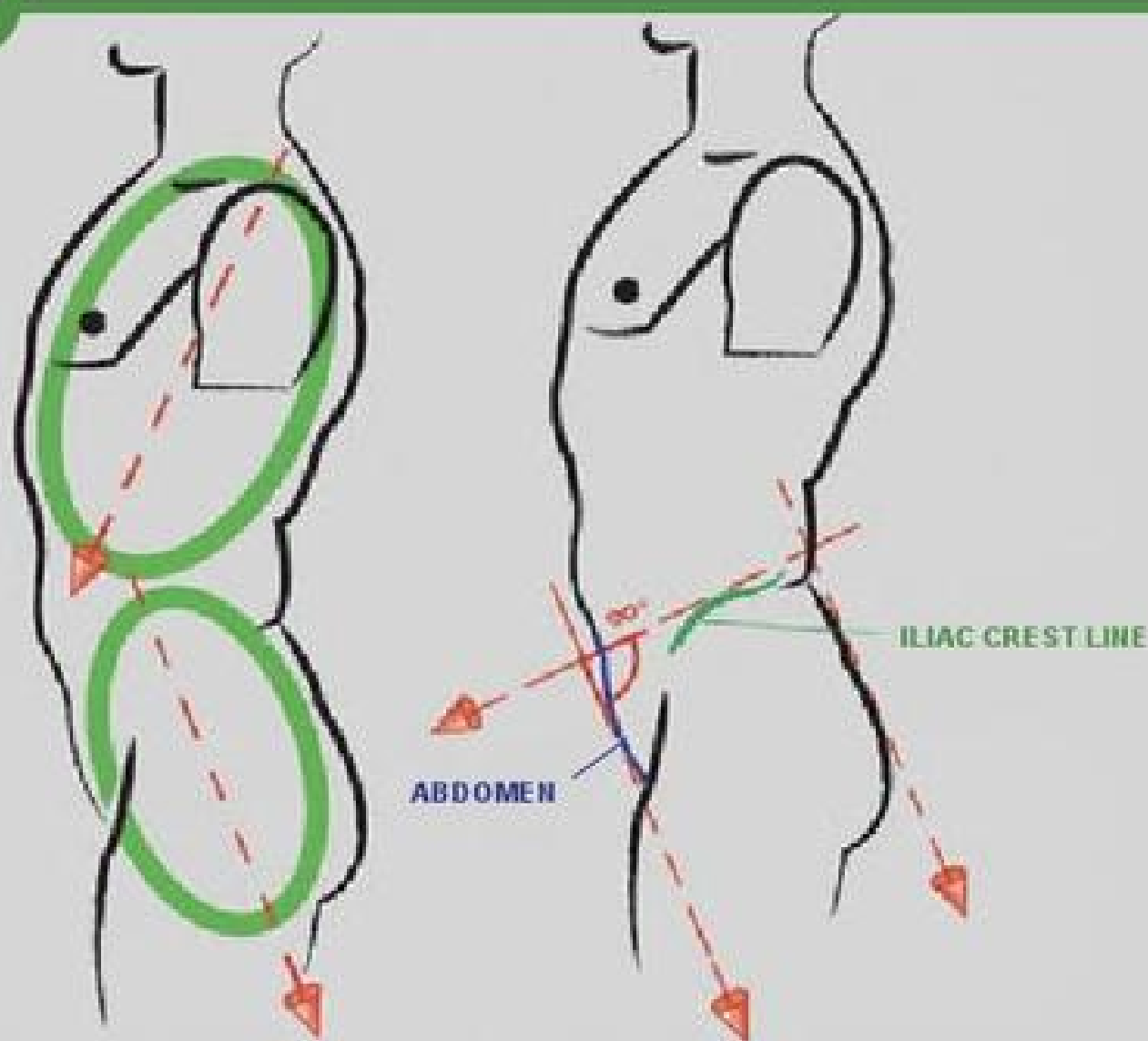

## HORIZONTAL CROSS SECTIONS OF TORSO

i





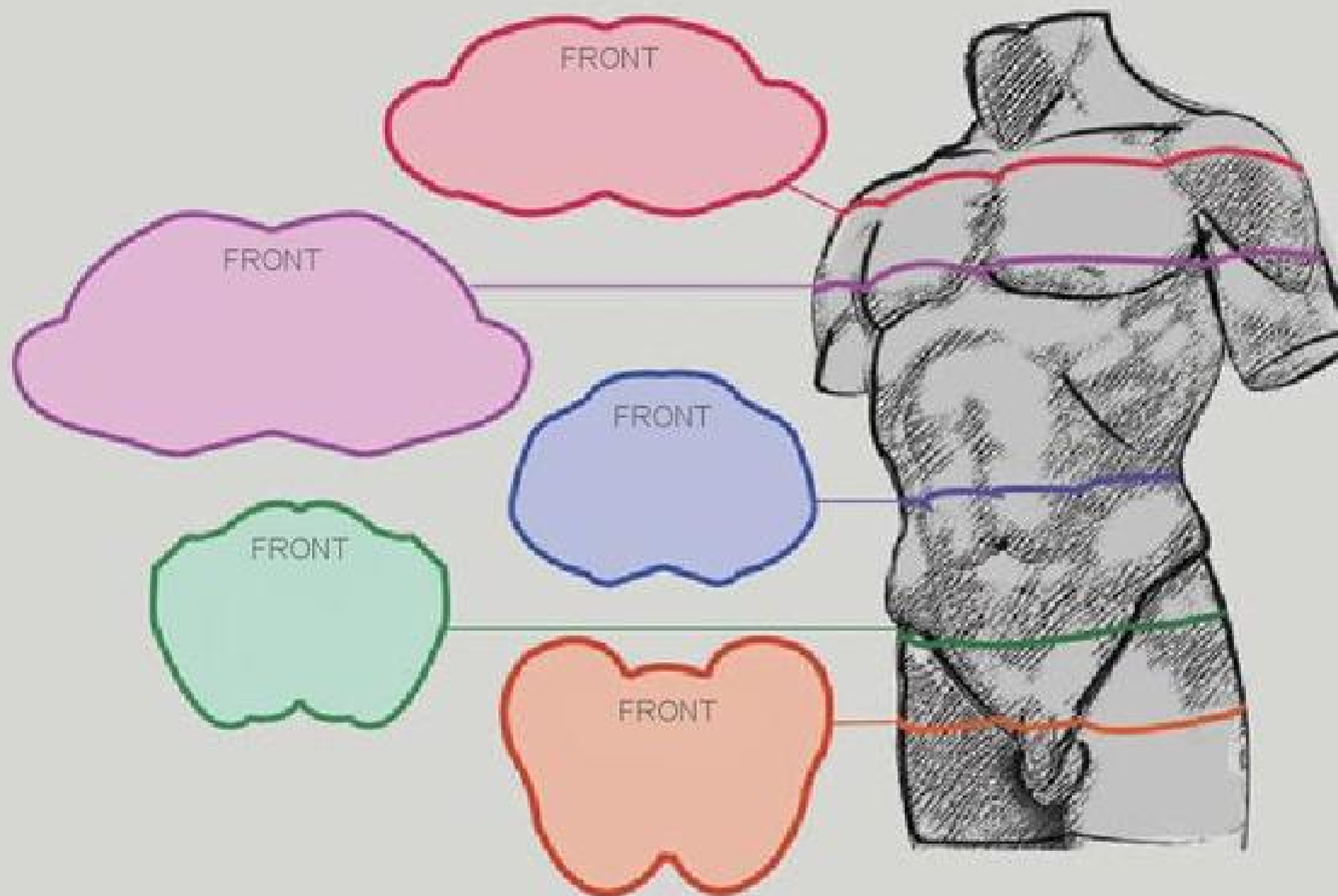

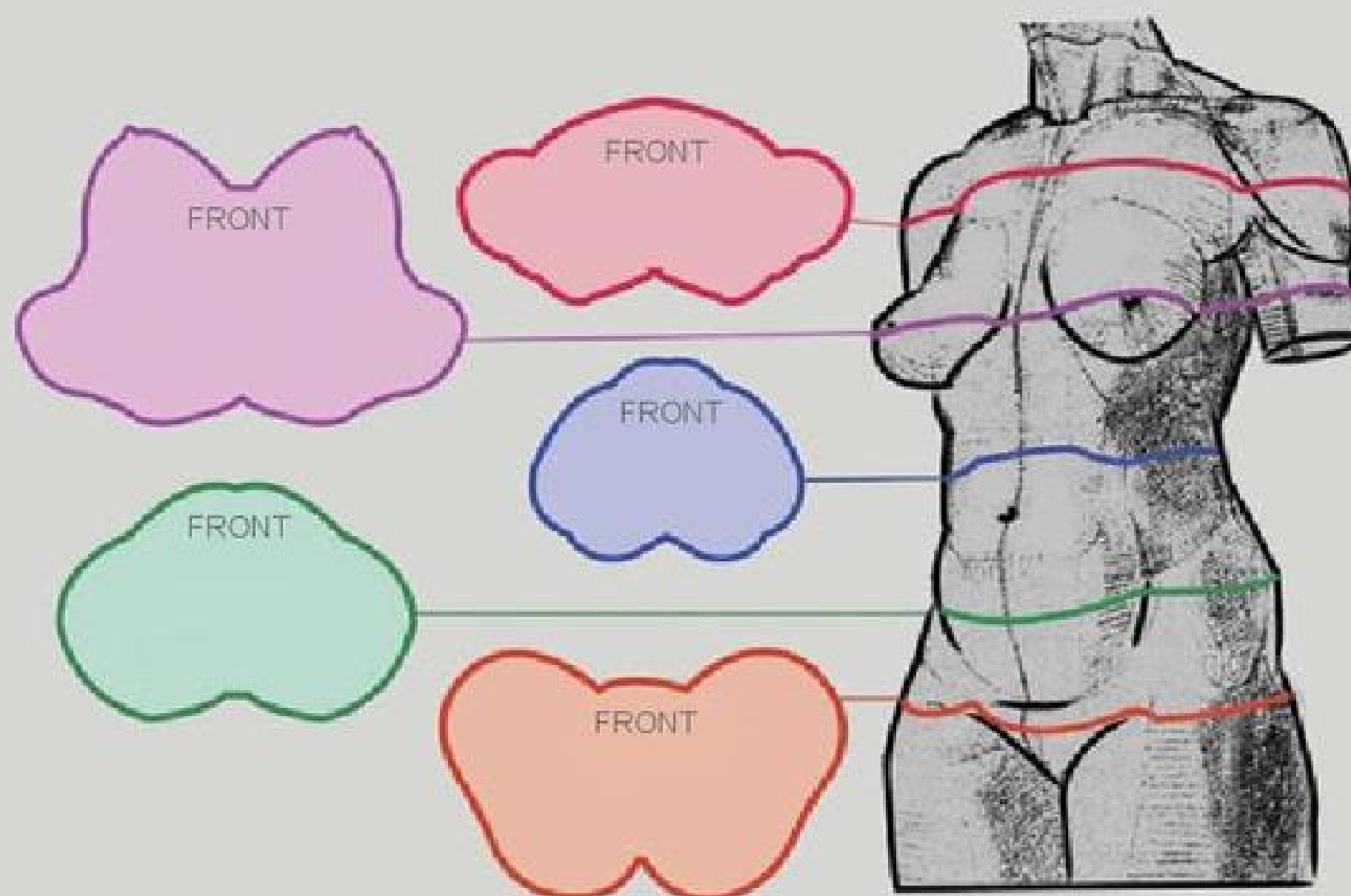

## ÉCORCHÉ



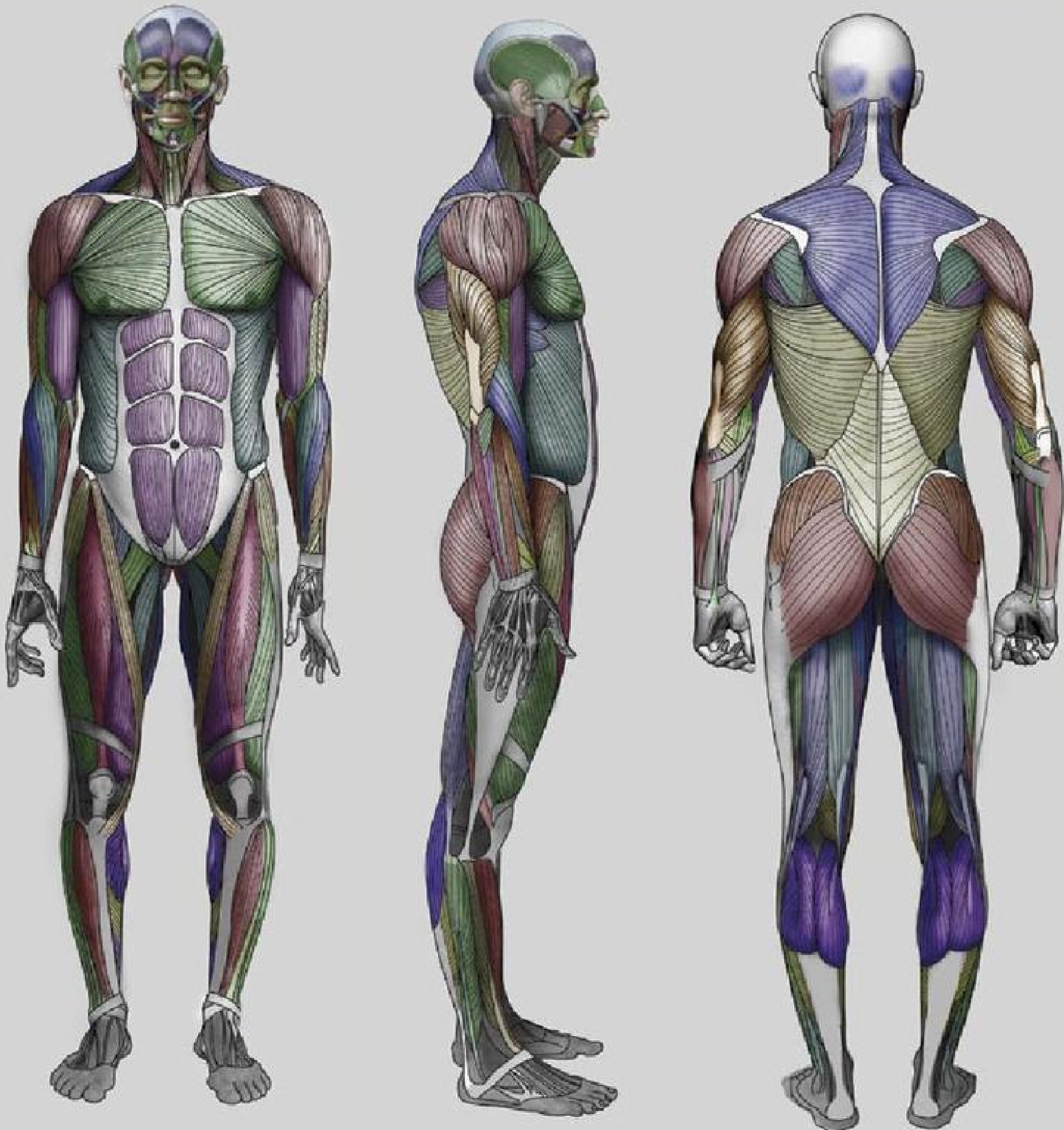

## MALE FIGURE



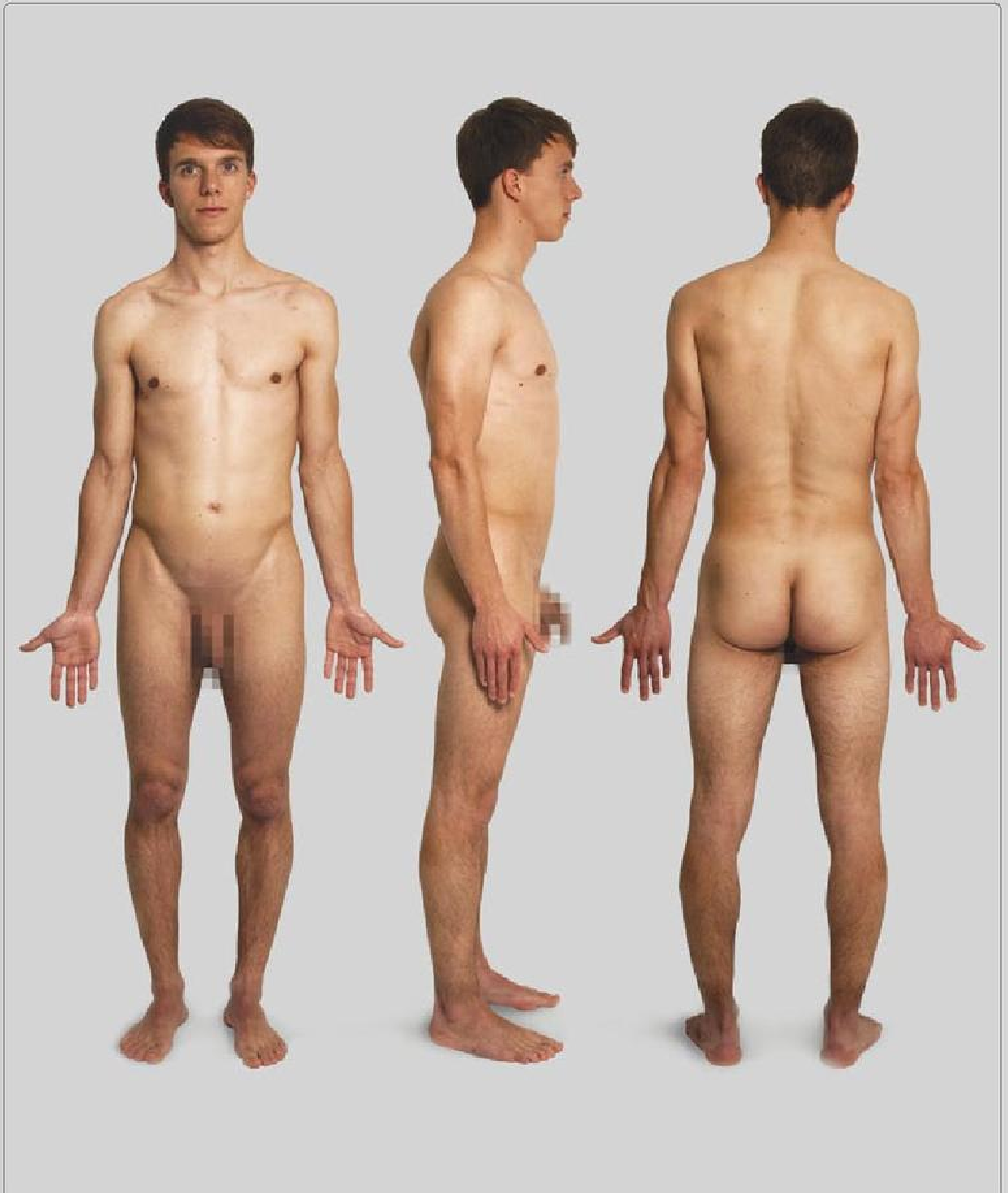

## MAIN MUSCLES AND LANDMARK POINTS OF FRONTAL TORSO

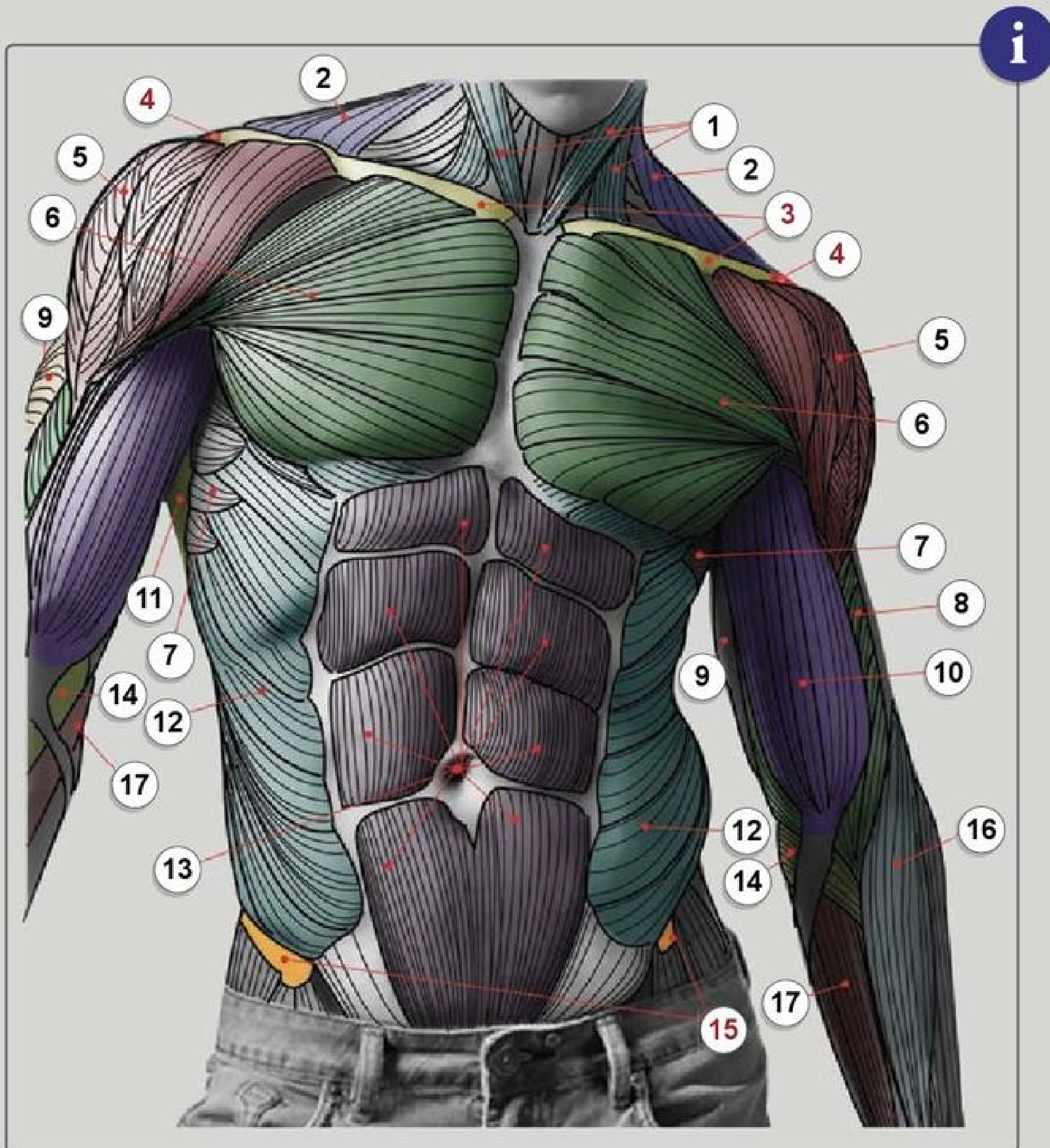

- |                       |                     |                                  |
|-----------------------|---------------------|----------------------------------|
| 1 STERNOCLEIDOMASTOID | 7 SERRATUS ANTERIOR | 13 RECTUS ABDOMINIS              |
| 2 TRAPEZIUS           | 8 BRACHIALIS        | 14 PRONATOR TERES                |
| 3 CLAVICLE            | 9 TRICEPS BRACHII   | 15 ANTERIOR SUPERIOR ILIAC SPINE |
| 4 SHOULDER BLADE      | 10 BICEPS BRACHII   | 16 BRACHIORADIALIS               |
| 5 DELTOID             | 11 LATISSIMUS DORSI | 17 FLEXOR CARPI RADIALIS         |
| 6 PECTORALIS          | 12 EXTERNAL OBLIQUE |                                  |



## MAIN MUSCLES AND BONES OF THE BACK

i



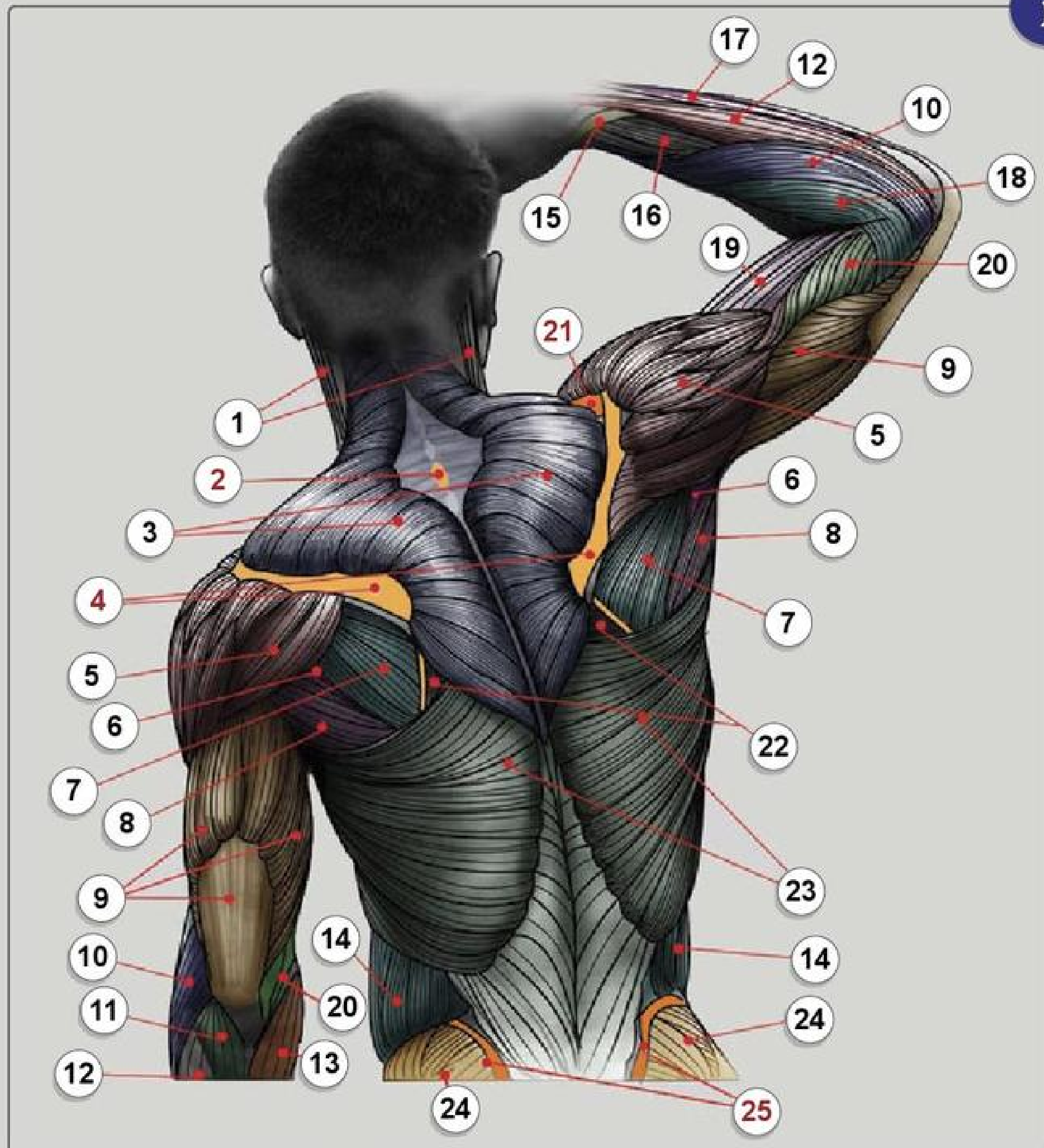

- |                       |                                   |                                   |
|-----------------------|-----------------------------------|-----------------------------------|
| 1 STERNOCLEIDOMASTOID | 10 EXTENSOR CARPI RADIALIS LONGUS | 19 BICEPS BRACHII                 |
| 2 7TH VERTEBRAE       | 11 ANCONEUS                       | 20 BRACHIALIS                     |
| 3 TRAPEZIUS           | 12 EXTENSOR DIGITORUM             | 21 CLAVICLE                       |
| 4 SPINE OF SCAPULA    | 13 FLEXOR CARPI ULNARIS           | 22 RHOMBOID MAJOR                 |
| 5 DELTOID             | 14 EXTERNAL OBLIQUE               | 23 LATISSIMUS DORSI               |
| 6 TERES MINOR         | 15 ABDUCTOR POLLICIS LONGUS       | 24 GLUTEUS MAXIMUS                |
| 7 INFRASPINATUS       | 16 EXTENSOR CARPI RADIALIS BREVIS | 25 POSTERIOR SUPERIOR ILIAC SPINE |
| 8 TERES MAJOR         | 17 EXTENSOR CARPI ULNARIS         |                                   |
| 9 TRICEPS BRACHII     | 18 BRACHIORADIALIS                |                                   |



## ABDOMINAL MUSCLES



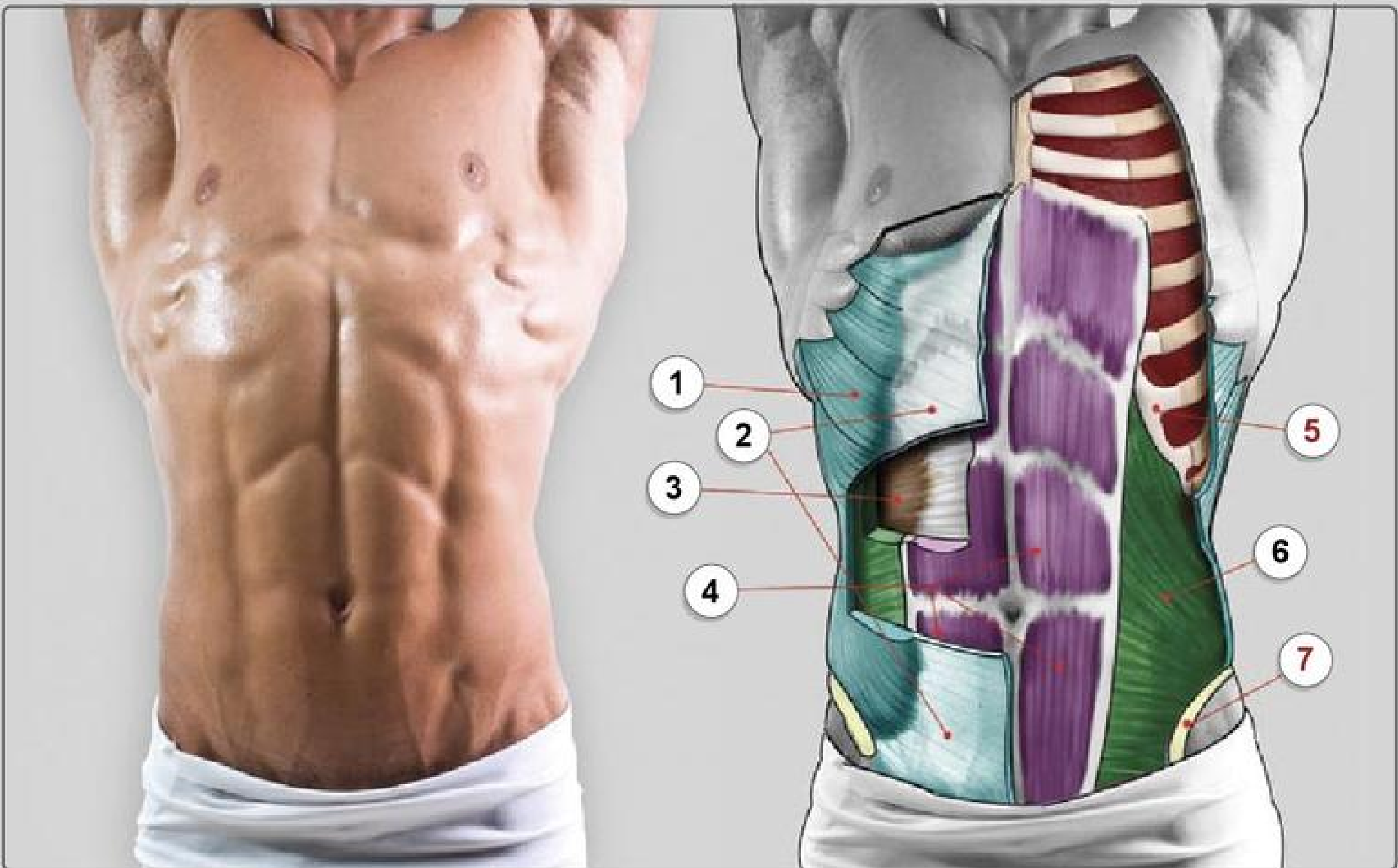

i

- 1 **EXTERNAL OBLIQUE:** LOCATED ON SIDE AND FRONT OF ABDOMEN
- 2 **APONEUROSIS OF EXTERNAL OBLIQUE:**  
BROAD, FLAT, TENDINOUS PORTION OF **EXTERNAL OBLIQUE** MUSCLE
- 3 **TRANSVERSUS ABDOMINIS:** LOCATED UNDER **OBLIQUES**, IT IS THE DEEPEST OF ABDOMINAL MUSCLES AND WRAPS AROUND SPINE FOR PROTECTION AND STABILITY
- 4 **RECTUS ABDOMINIS:** ALSO KNOWN AS “**ABS**” OR **SIX-PACK** – LOCATED ALONG FRONT OF THE ABDOMEN. THIS IS THE MOST WELL-KNOWN ABDOMINAL MUSCLE
- 5 **RIB CAGE** (THORACIC CAGE OR THORAX)
- 6 **INTERNAL ABDOMINAL OBLIQUE:** LOCATED UNDER **EXTERNAL OBLIQUES** AND RUNS IN THE OPPOSITE DIRECTION
- 7 **WING OF ILIUM** – COMMONLY CALLED “**HIP BONE**” (ILIAC CREST)

## IS A “SIX-PACK” REALLY AN “EIGHT-PACK”?



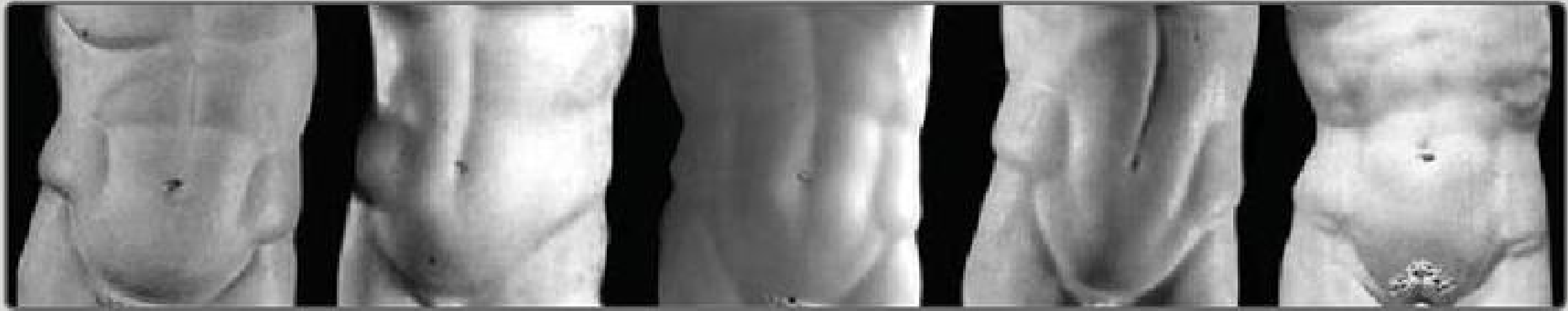

CLASSIC SCULPTURE



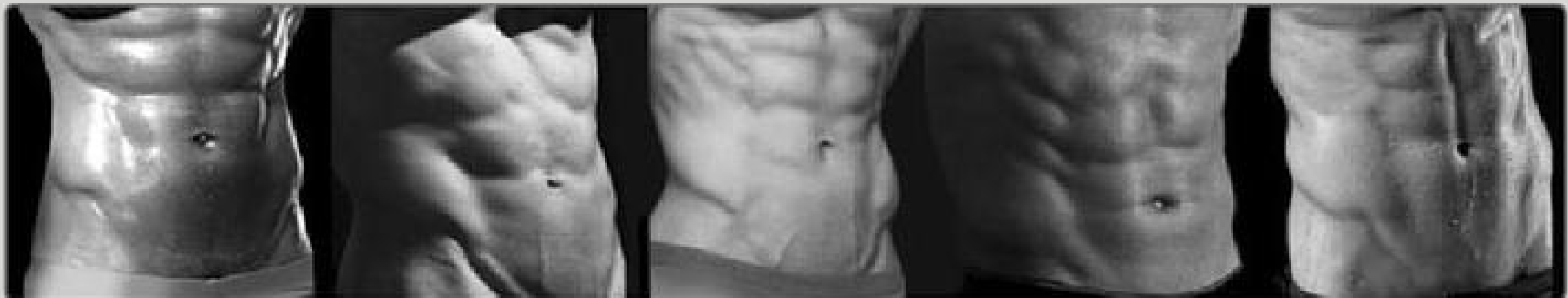

FITNESS



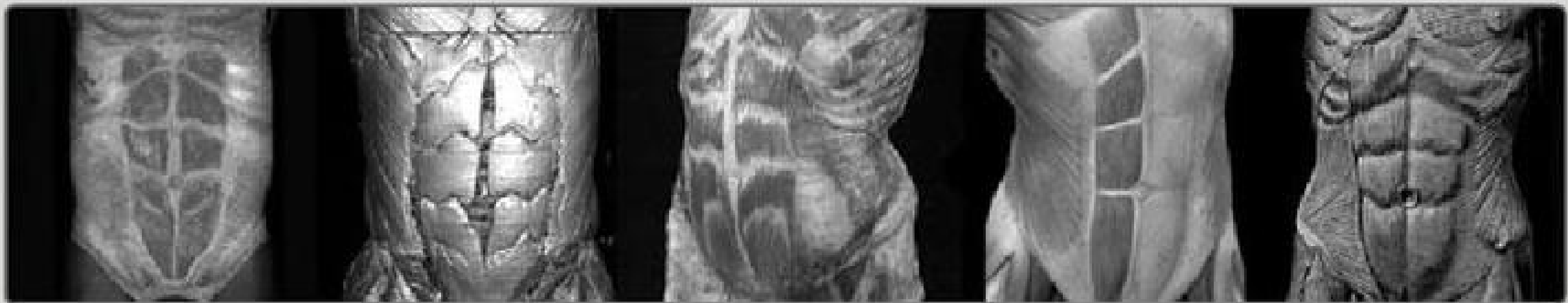

SKINLESS

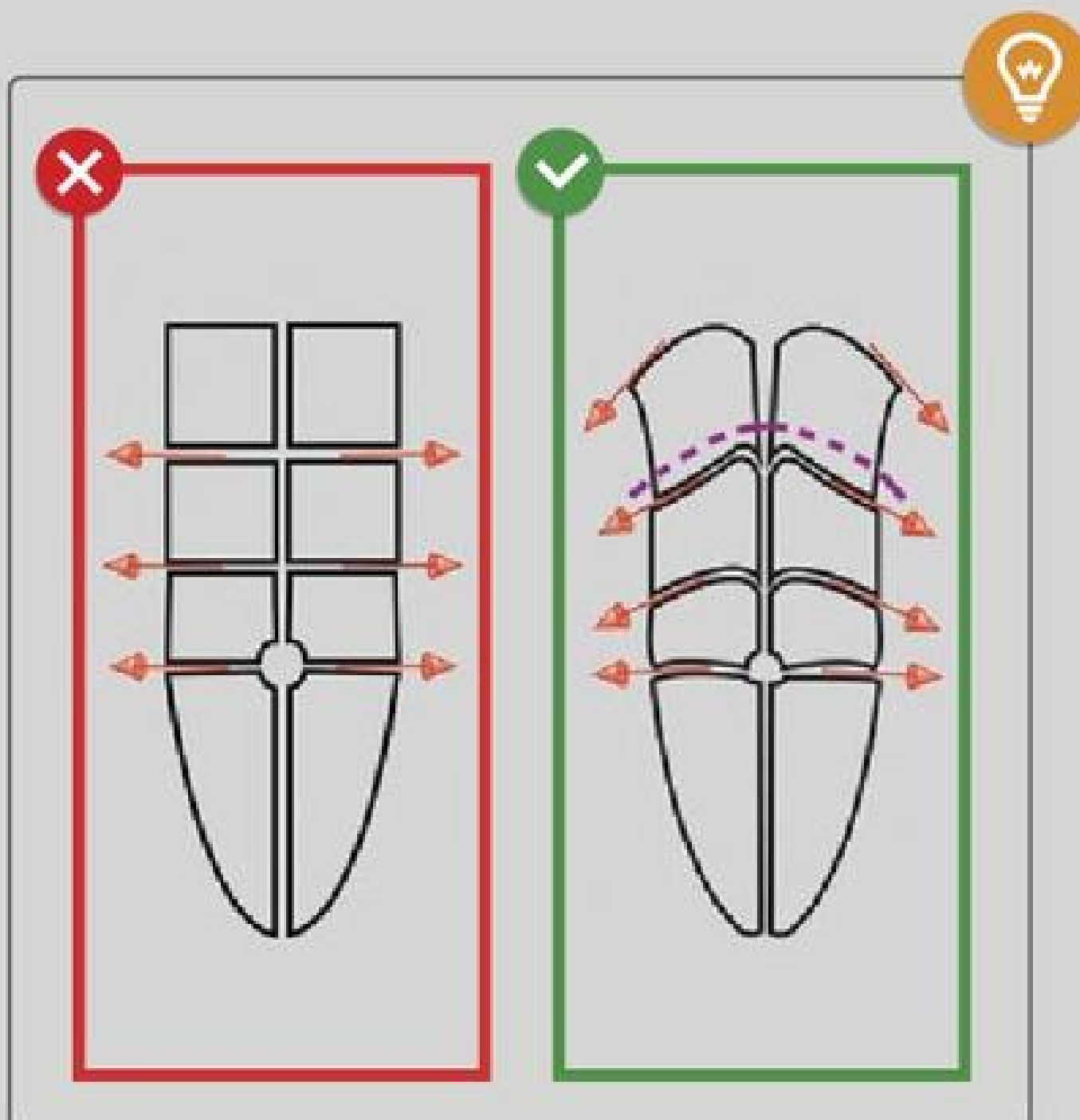

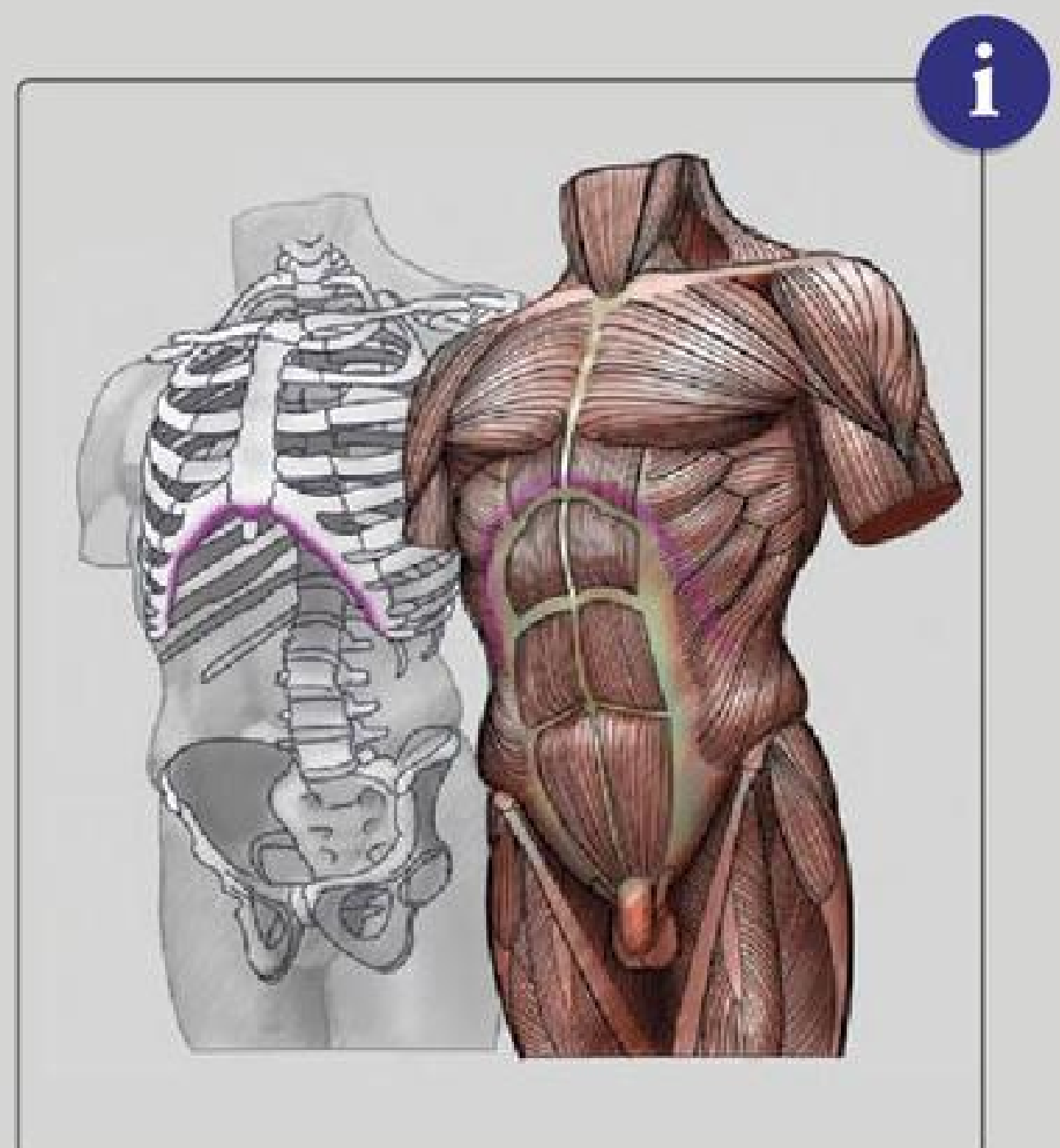

## MOST IMPORTANT MUSCLES OF FRONTAL TORSO (LAYER BY LAYER)



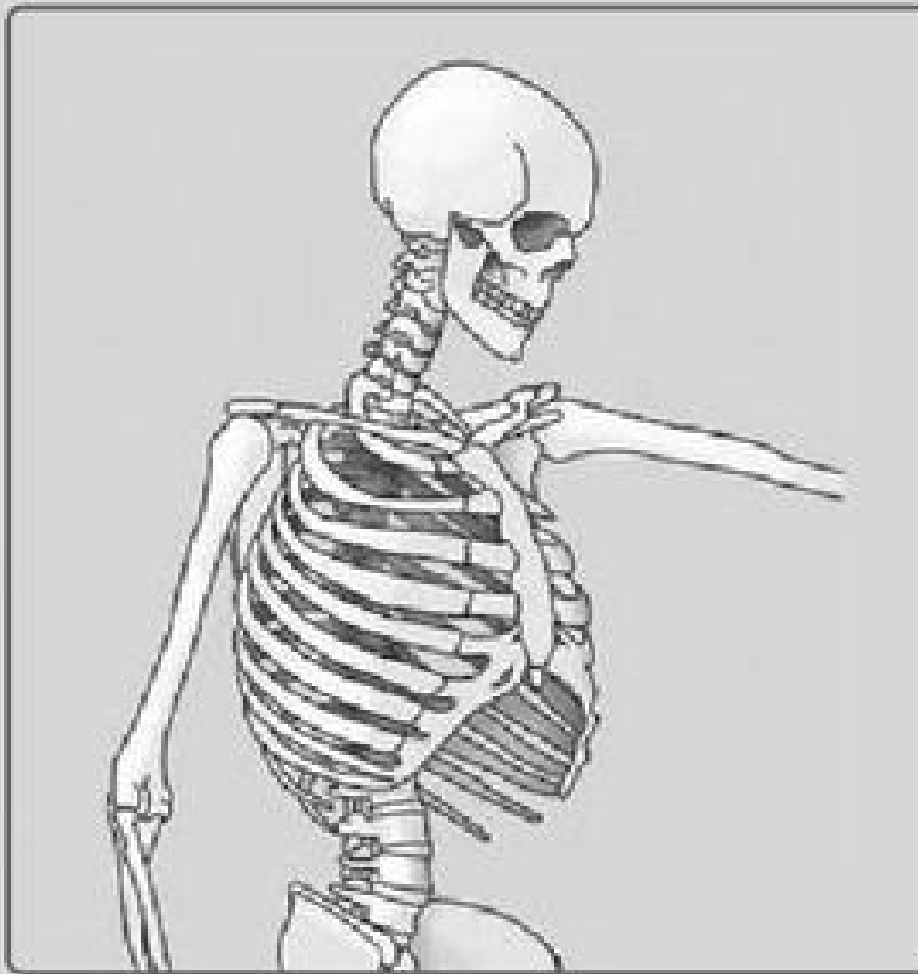

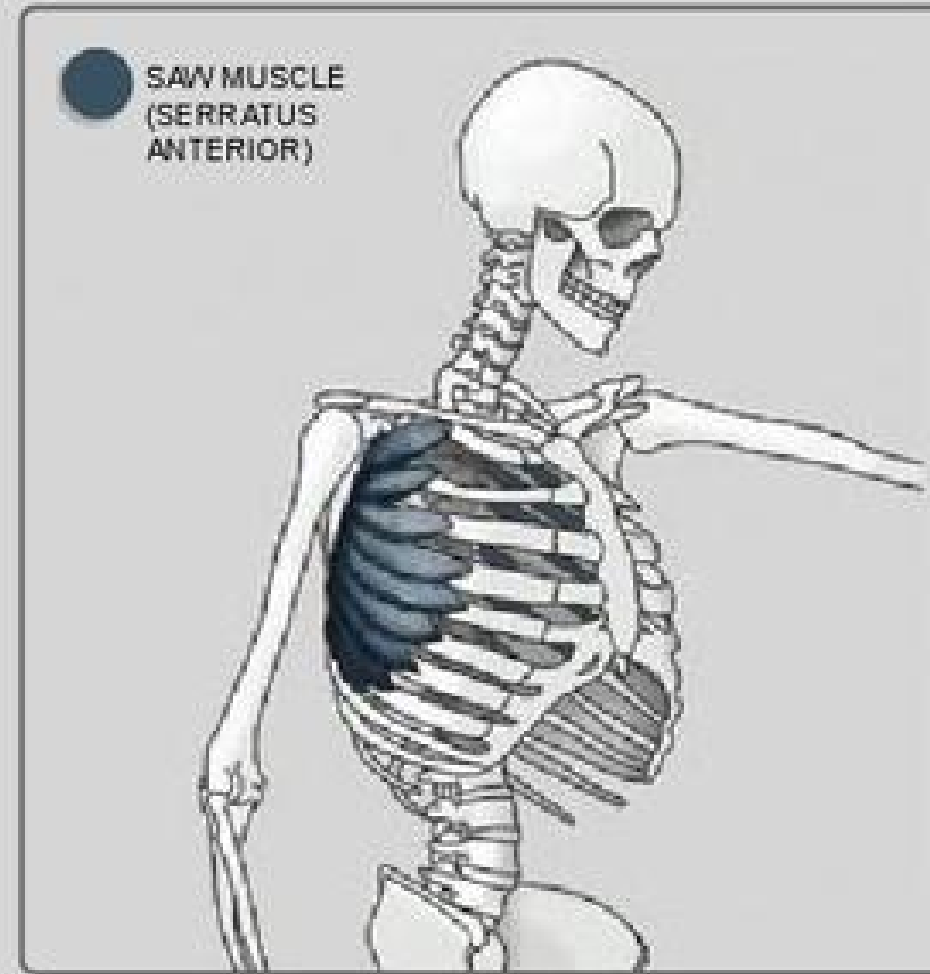

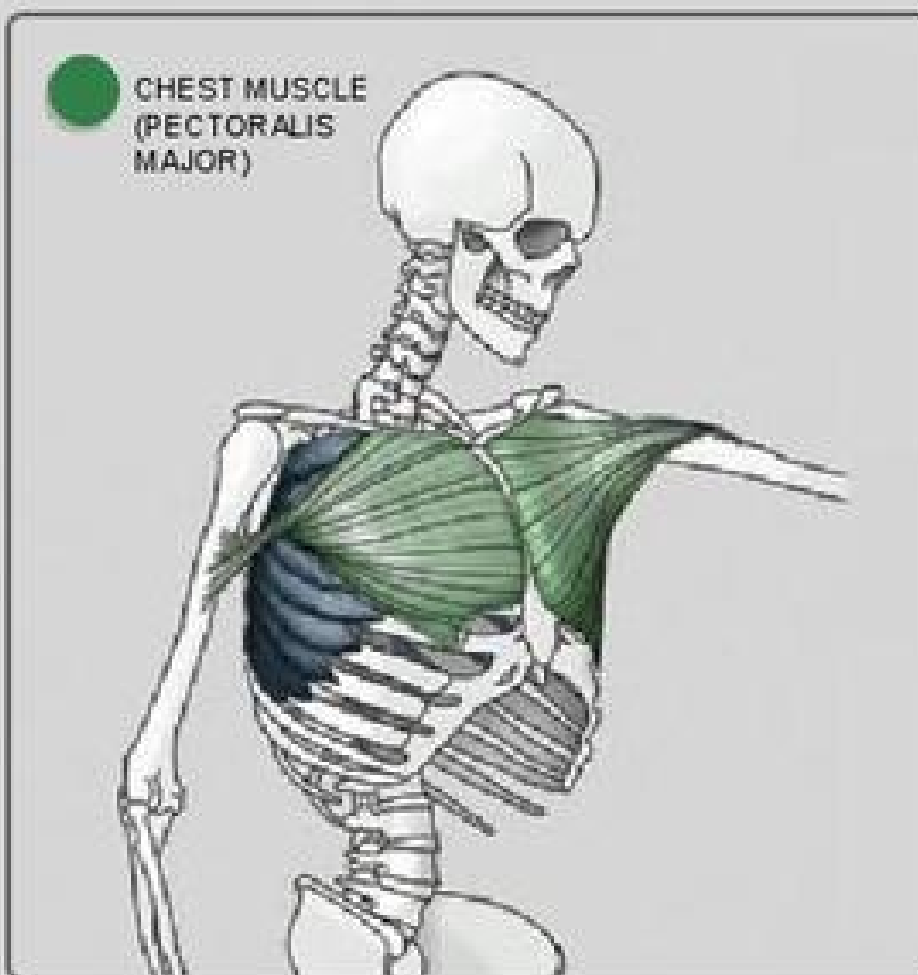

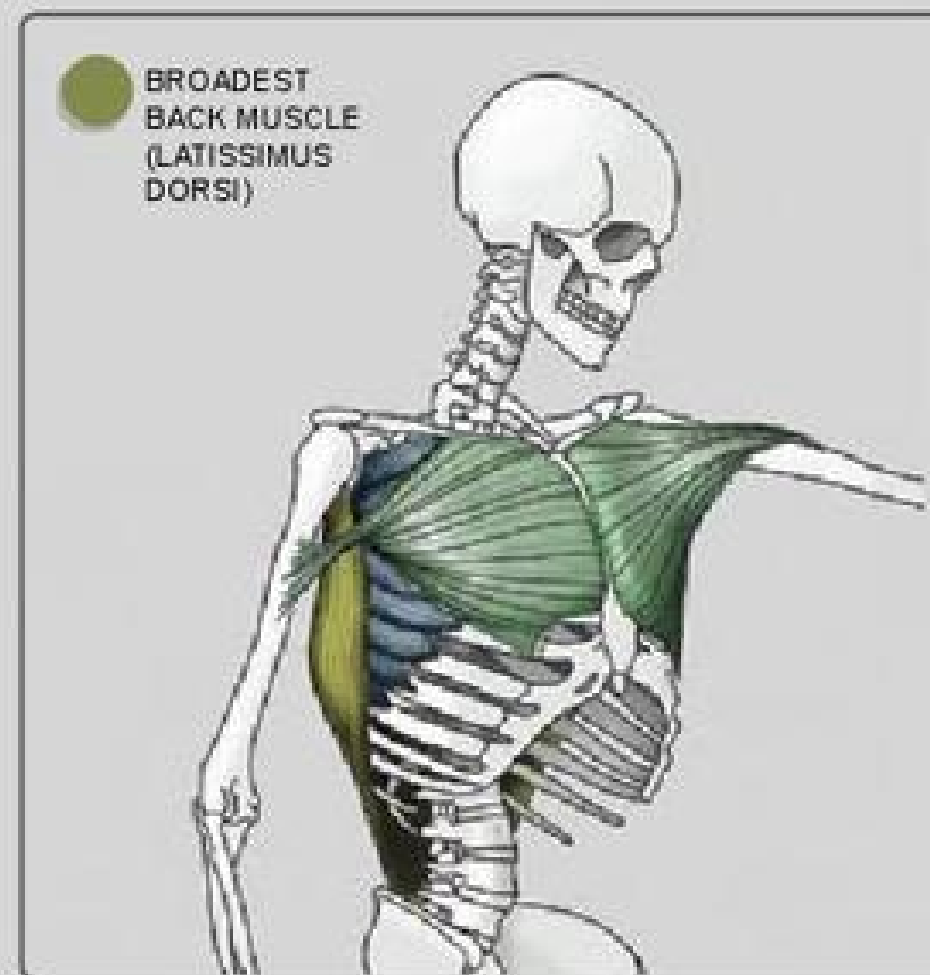

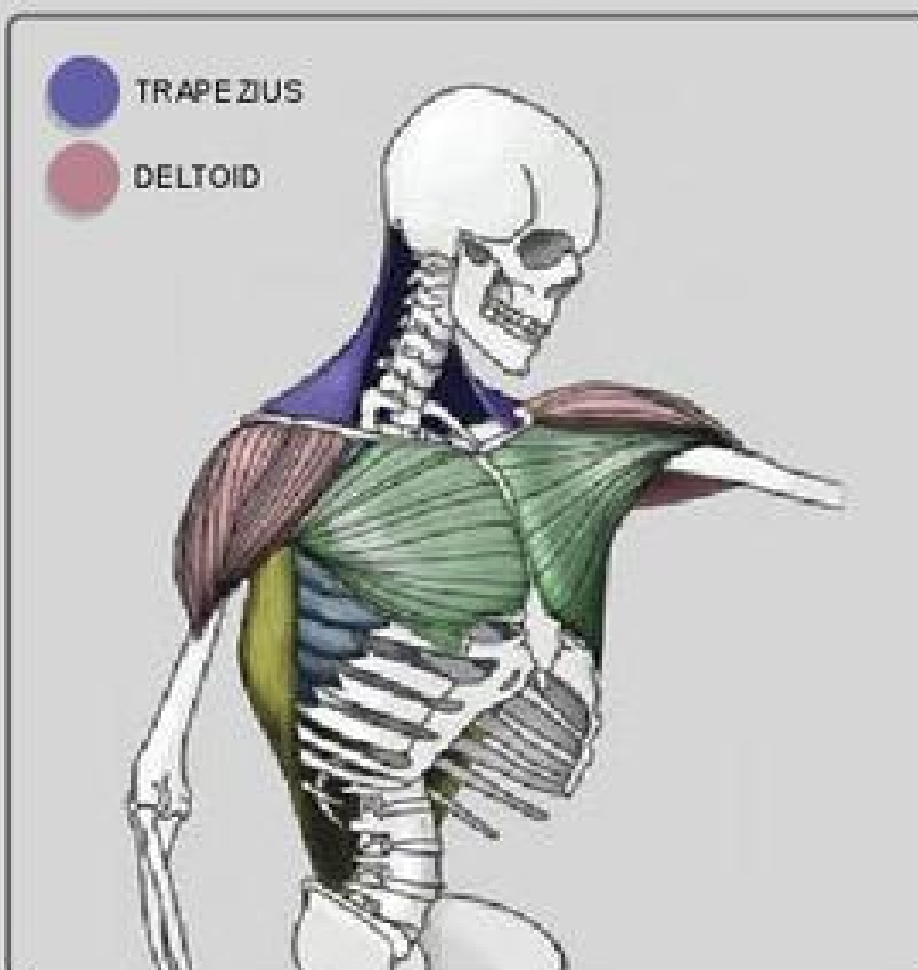

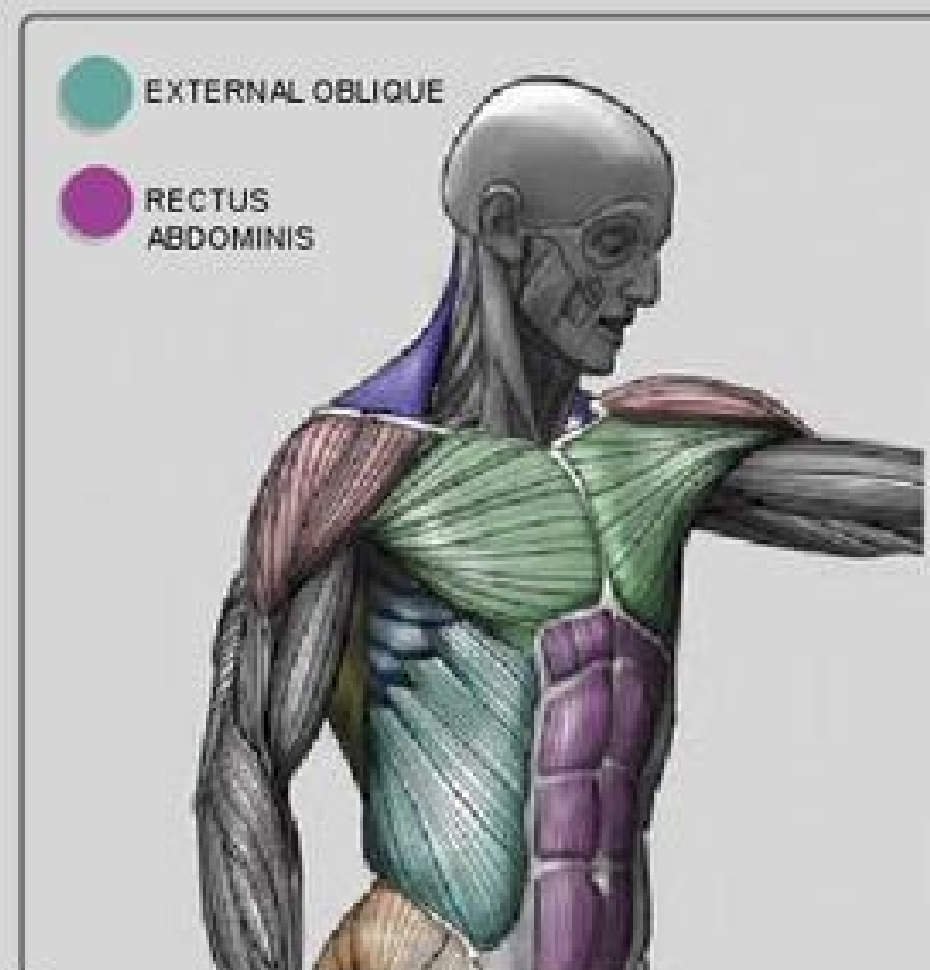

## MOST IMPORTANT BACK MUSCLES

(LAYER BY LAYER)





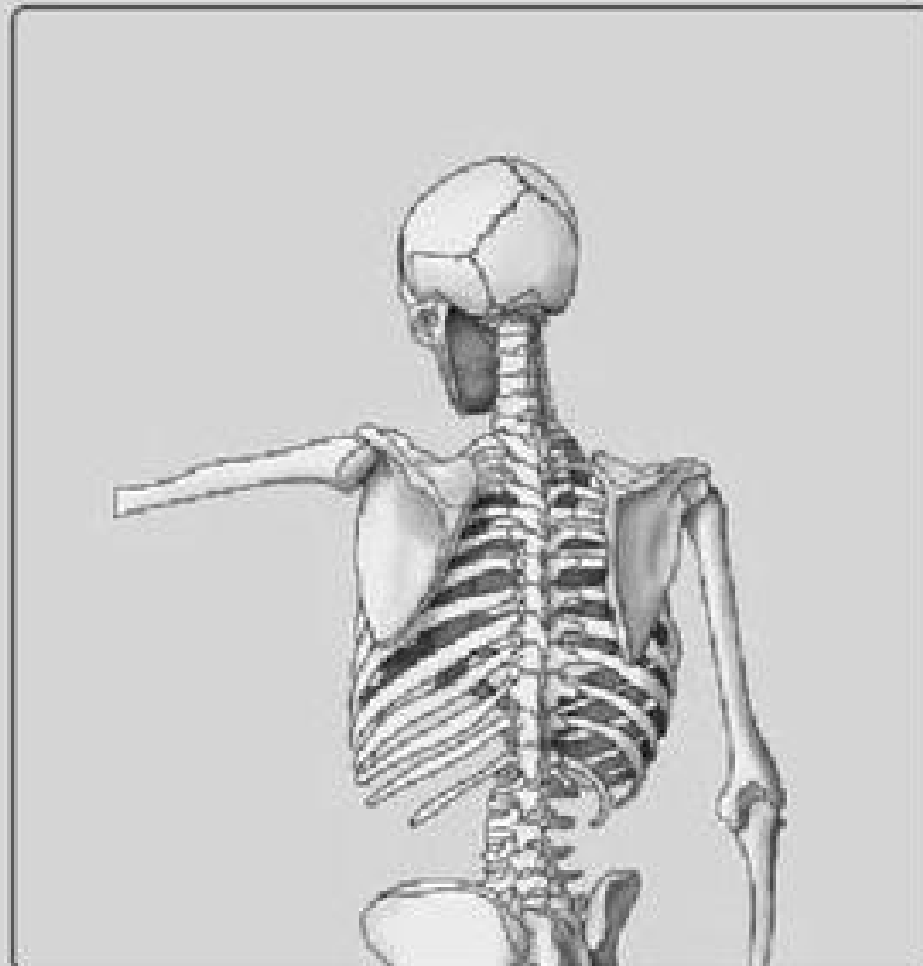

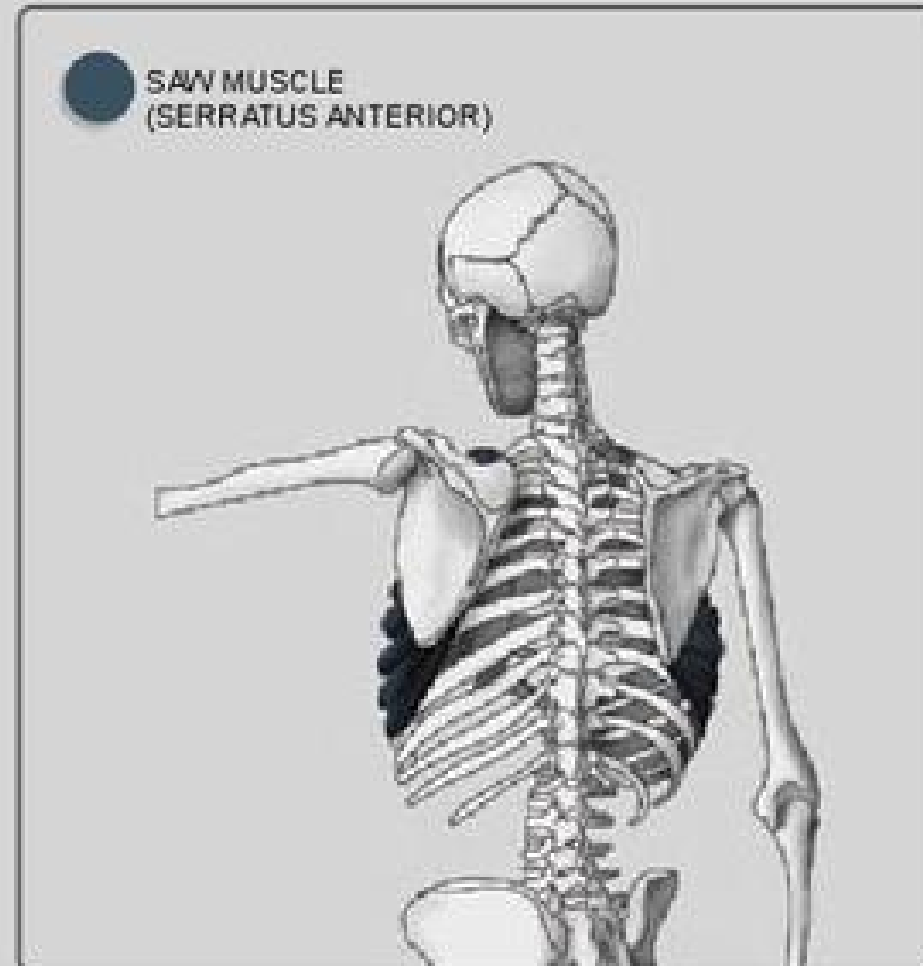

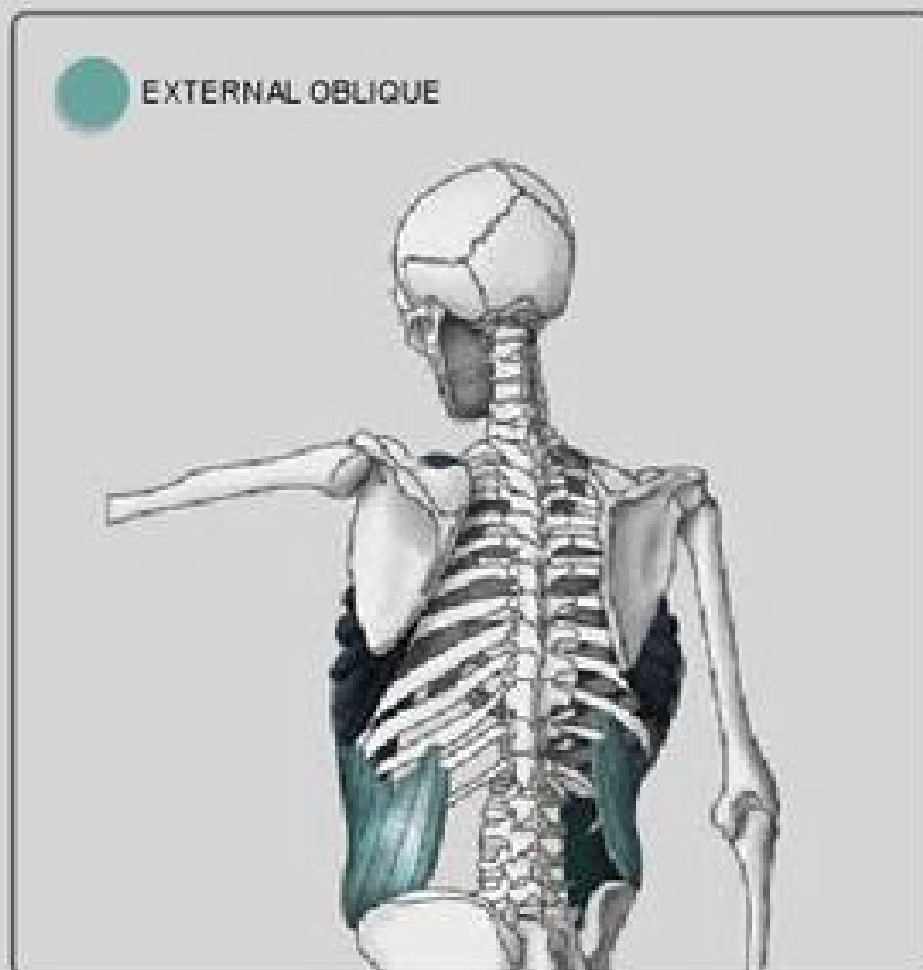

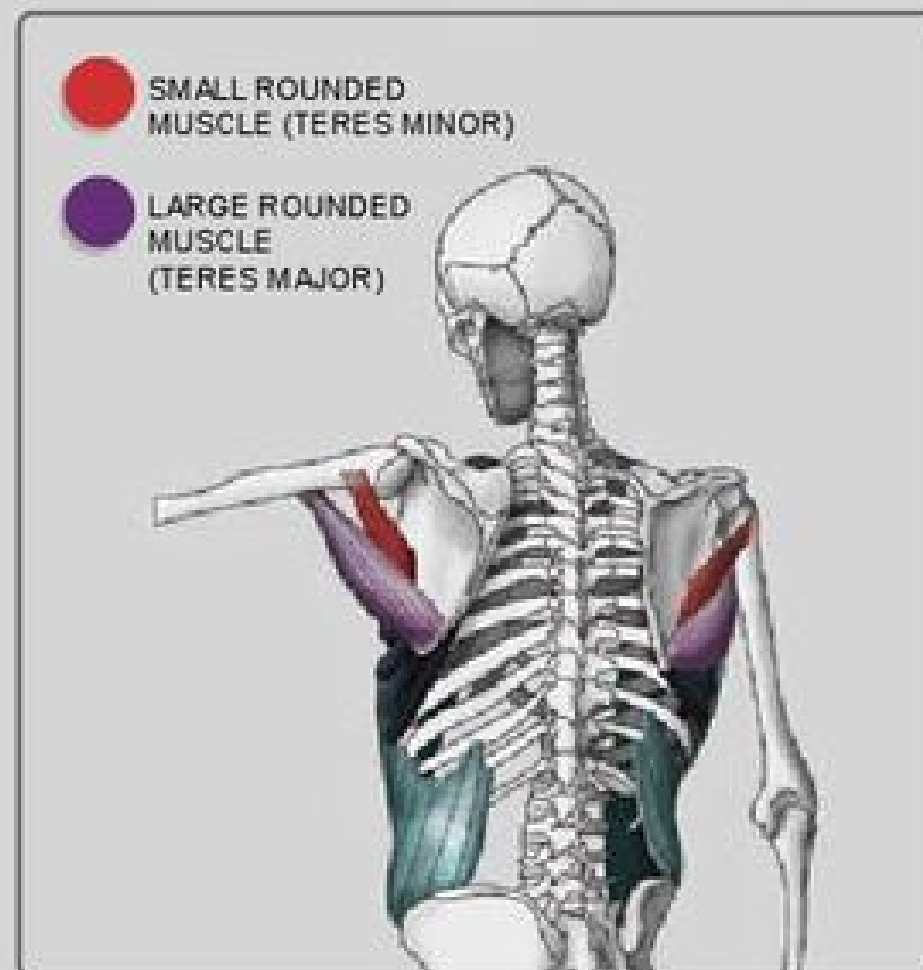

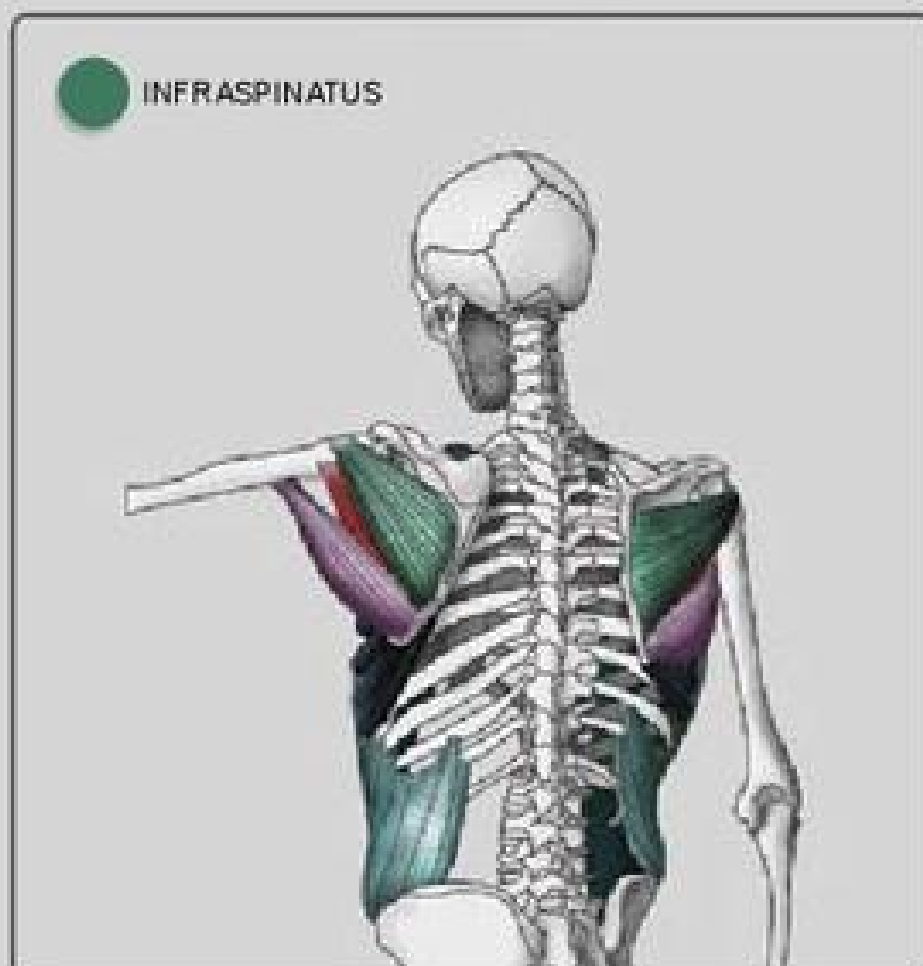

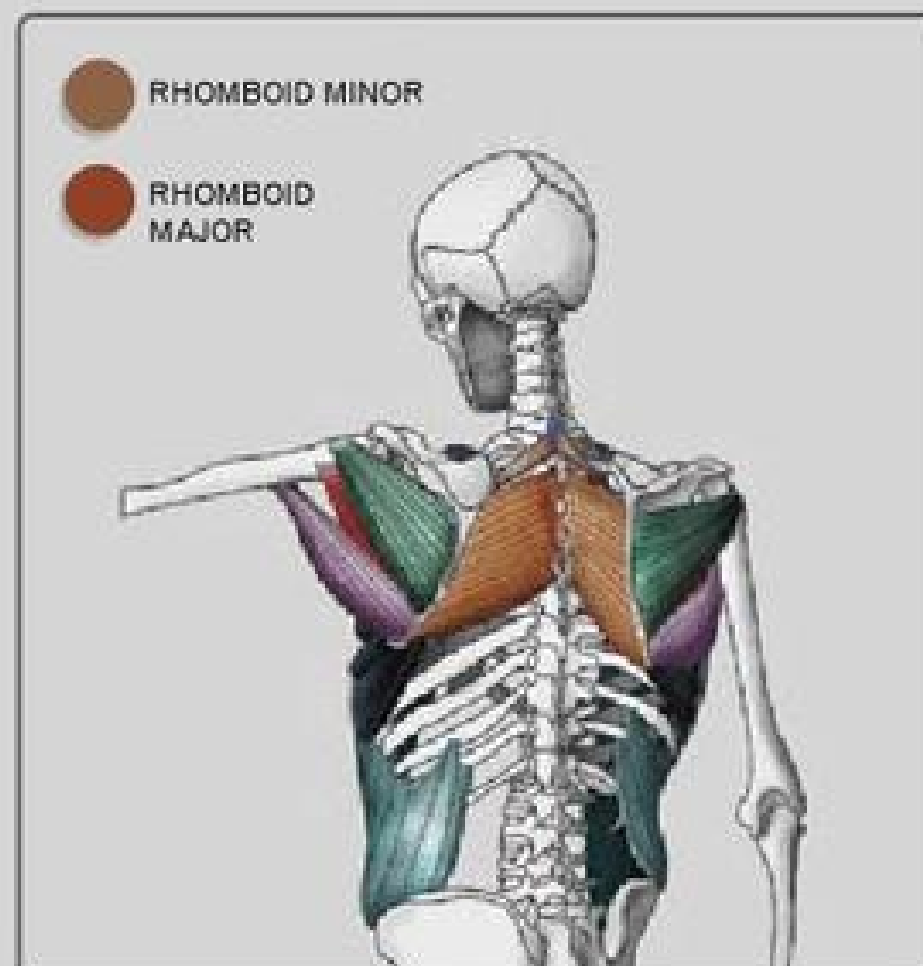

## MOST IMPORTANT BACK MUSCLES

(LAYER BY LAYER)



**BROADEST  
BACK MUSCLE  
(LATISSIMUS DORSI)**



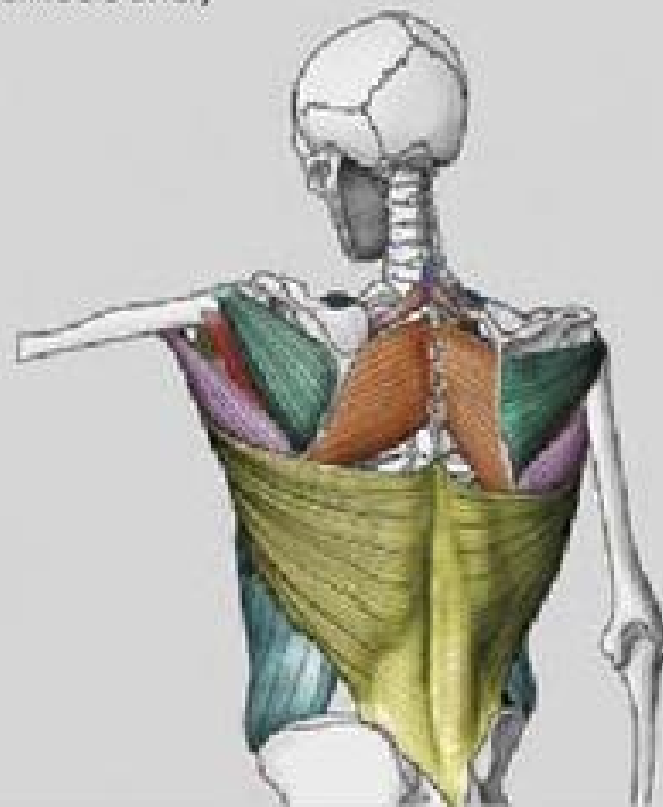

**TRAPEZIUS**



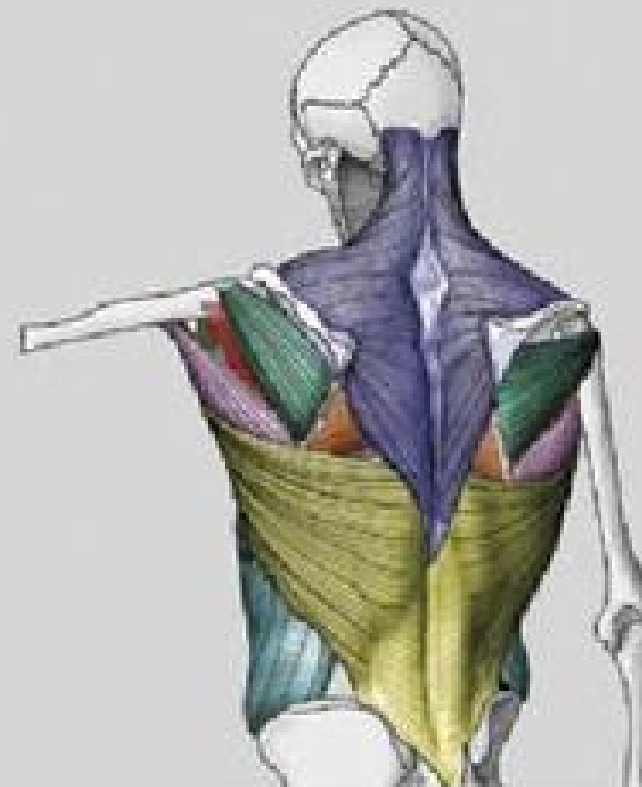

**DELTOID**



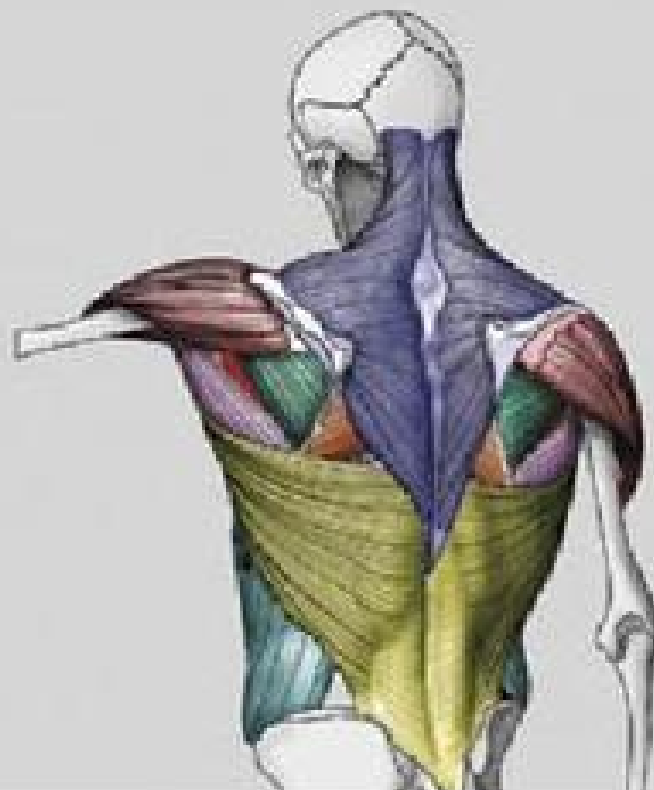

**BUTTOCKS  
(GLUTEUS MAXIMUS)**

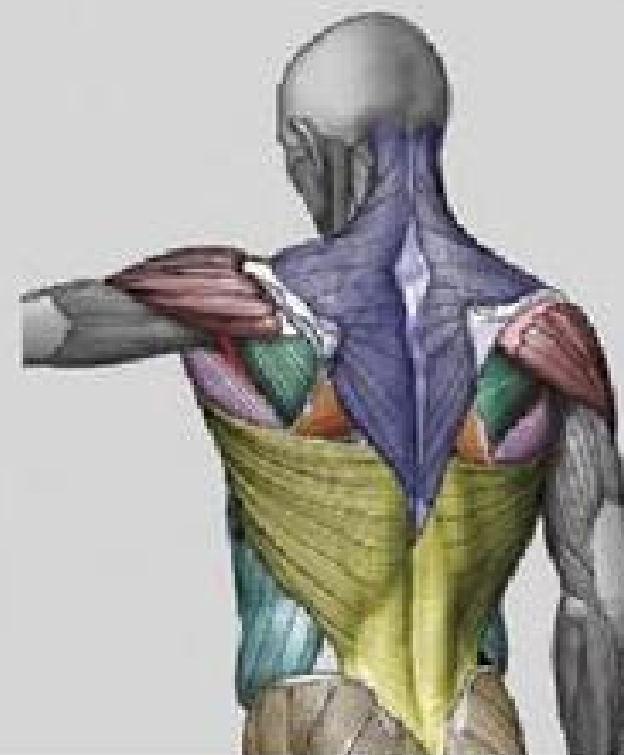

**TRICEPS ATTACHMENT TO SHOULDER**

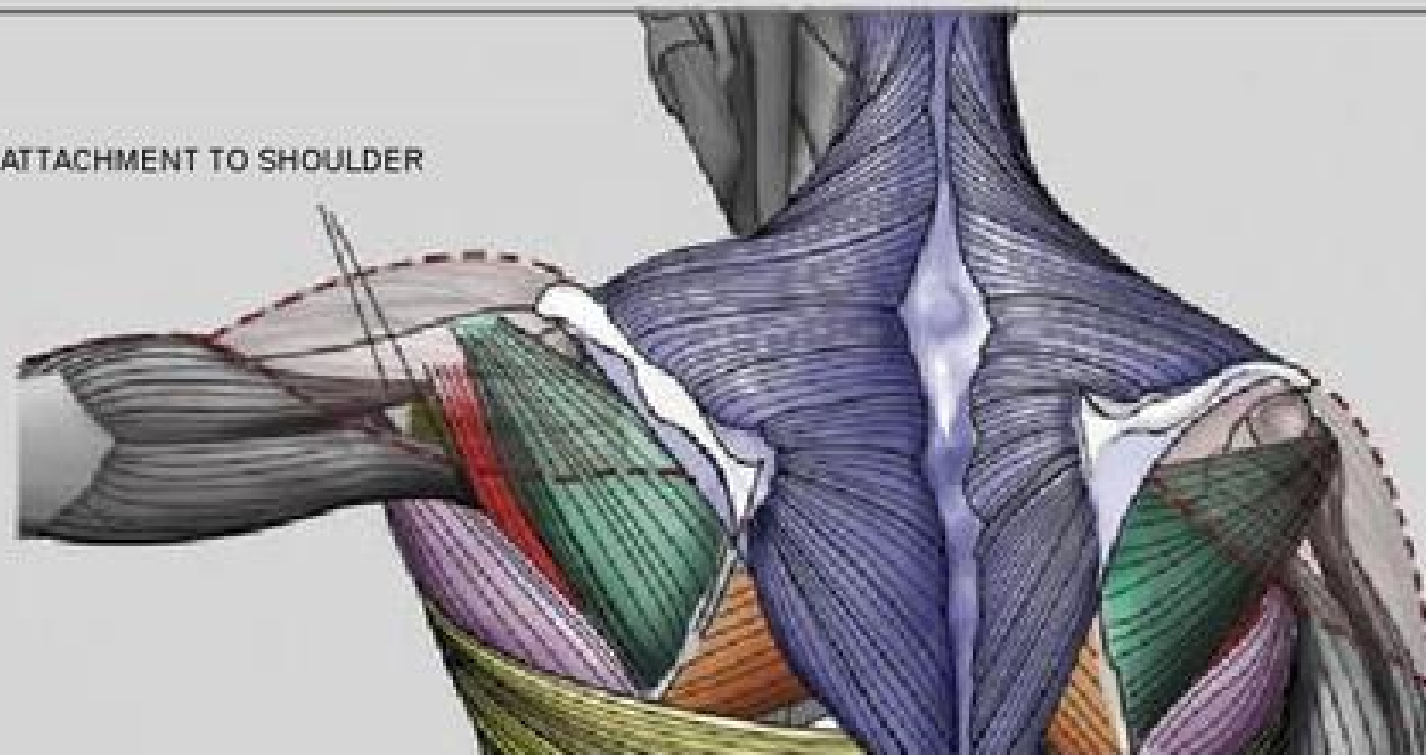

## CLAVICLE – SHAPE AND CONNECTIONS

i



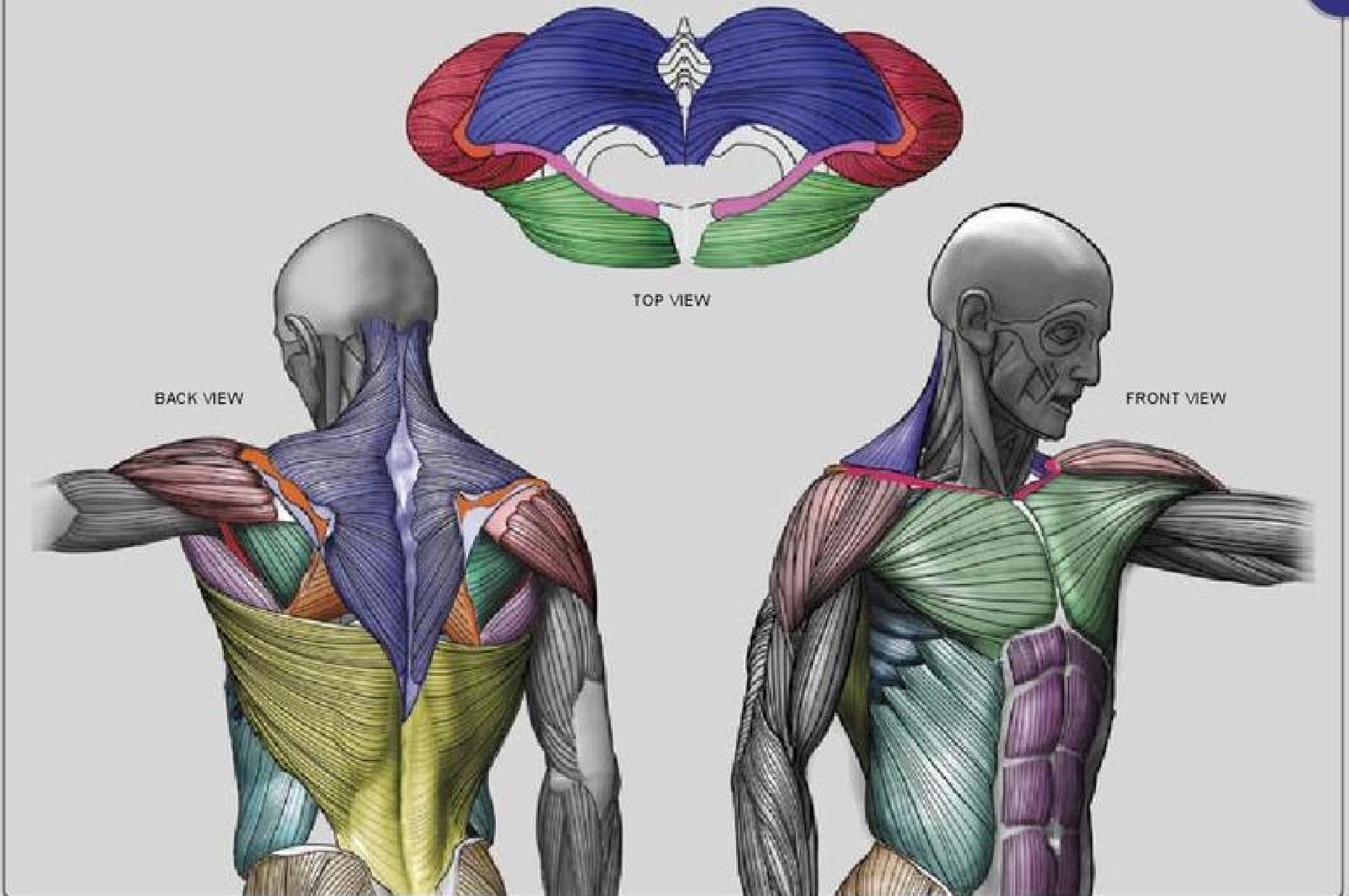

IF YOU LOOK AT THE **CLAVICLE** FROM ABOVE, YOU CAN SEE IT'S AN "S" SHAPE.

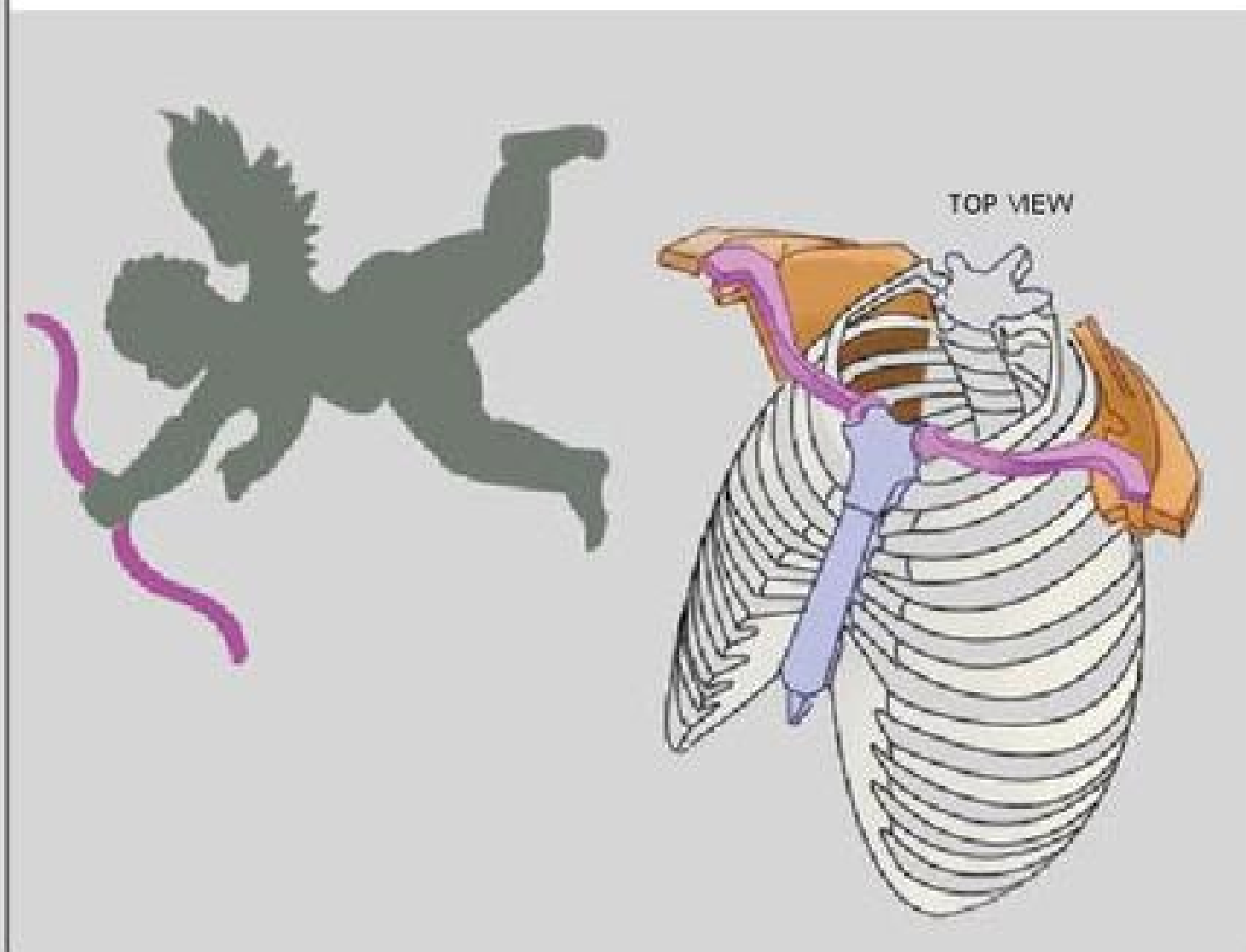

BOTH, **(D)** AND **(T)** CONNECT ON THE LATERAL THIRD OF THE **CLAVICLE**.



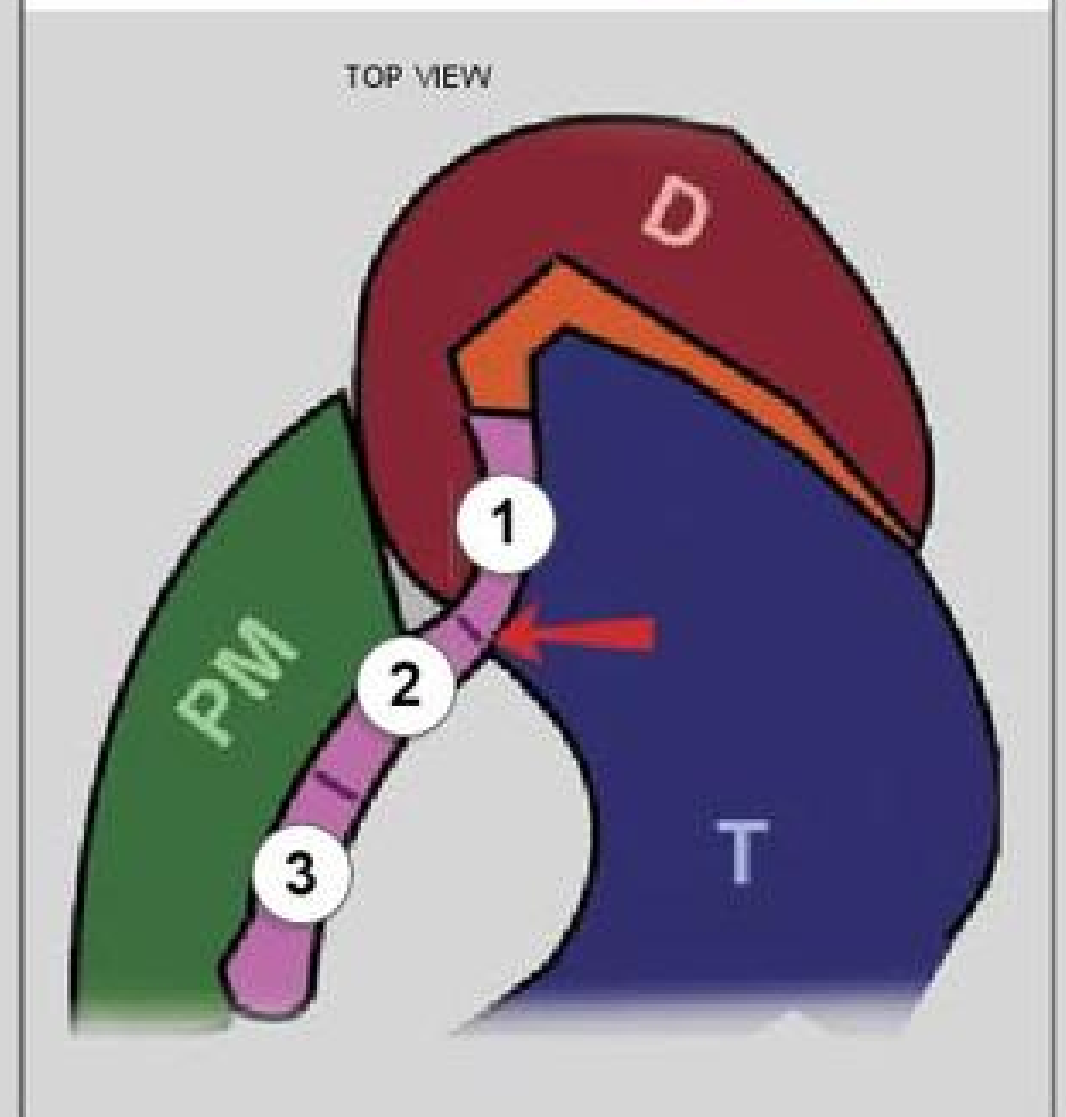

i

## GREAT CHEST MUSCLE (PECTORALIS MAJOR)



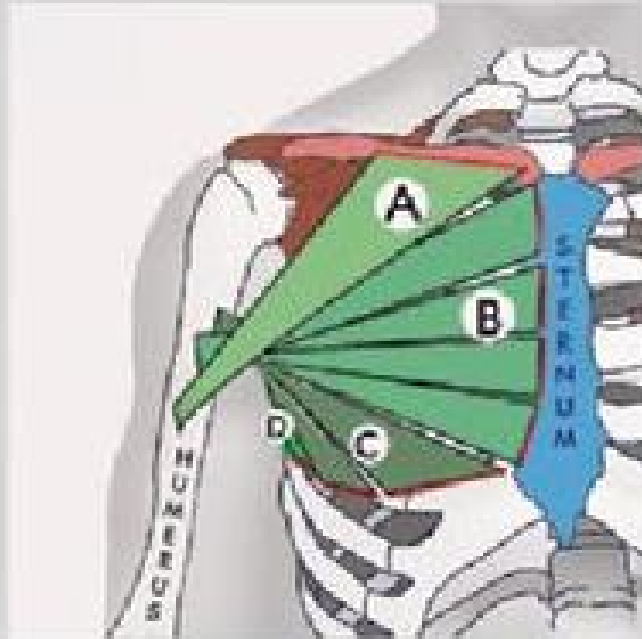

ONE END OF **PM** IS CONNECTED TO THE HUMERUS AND OTHER END CONNECTS:

- A:** TO 3/5 OF **CLAVICLE**
- B:** TO **STERNUM** BONE
- C:** TO **RIBS**
- D:** LYING ON ABDOMINAL MUSCLES

**A:** THIS PORTION IS OFTEN VISIBLE AS SEPARATE PART OF **PM**.

i

HOLLOW AREA BETWEEN **PM** AND **DELTOID** IS ALWAYS VISIBLE!



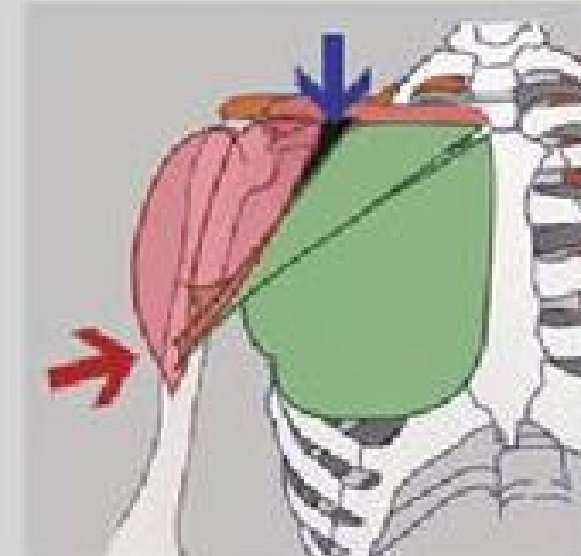

**PM** IS PARTIALLY COVERED BY **DELTOID** MUSCLE.

i

i



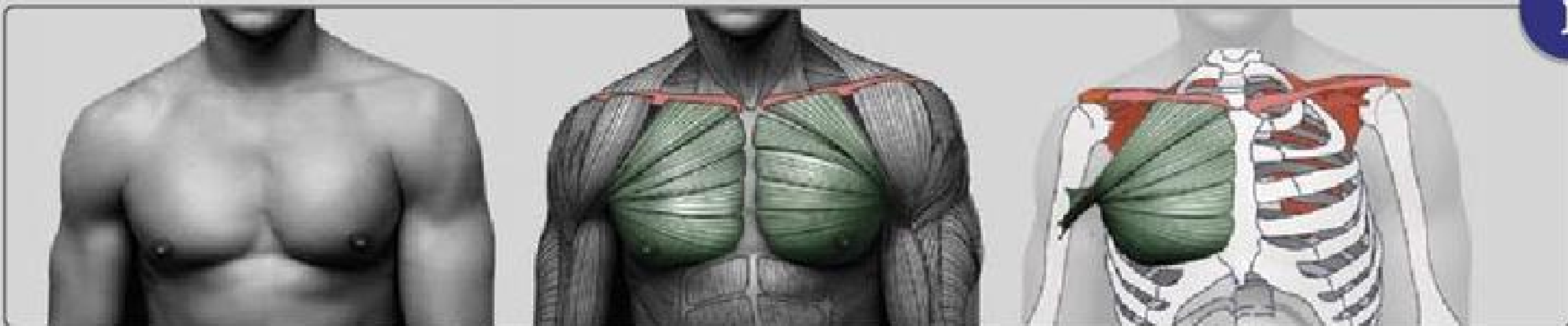

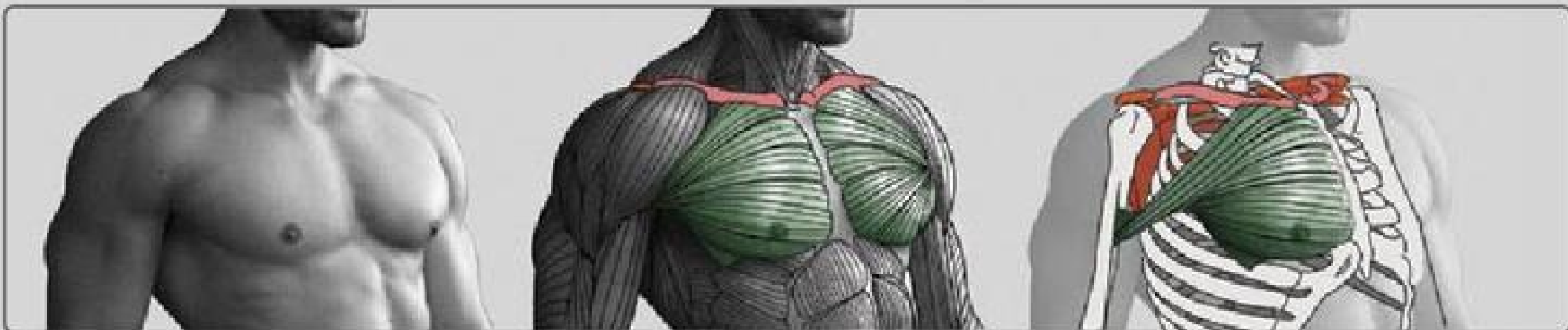

## WHAT IS THIS BULGE?



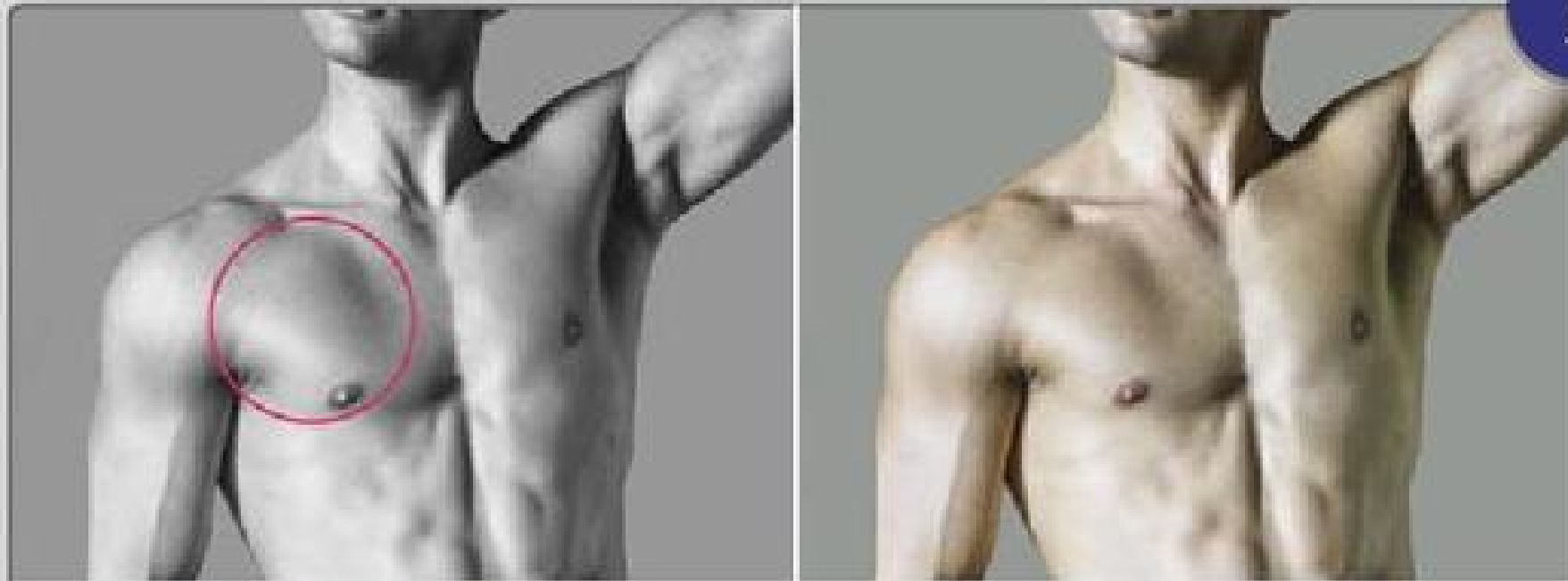

THE **PECTORALIS MINOR** MUSCLE PUSHING **PECTORALIS MAJOR** OUTWARD FROM UNDERNEATH.



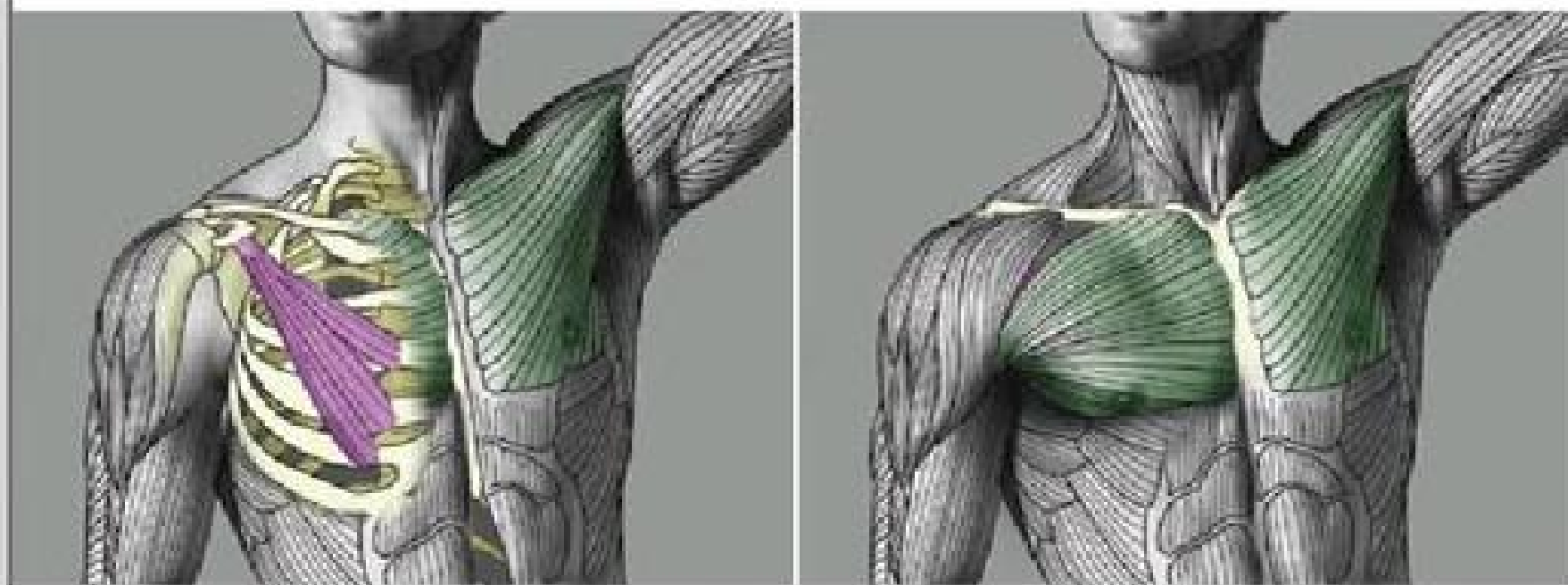

**ORIGIN:** STERNUM ENDS AT 3-5 RIBS  
**INSERTION:** CORACOID PROCESS OF SCAPULA  
**ACTION:** MOVES SHOULDER BLADE FORWARD AND DOWNWARD



AS **CHEST MUSCLES** BECOME MORE DEVELOPED, LESS **COLLAR BONE (CLAVICLE)** IS VISIBLE.

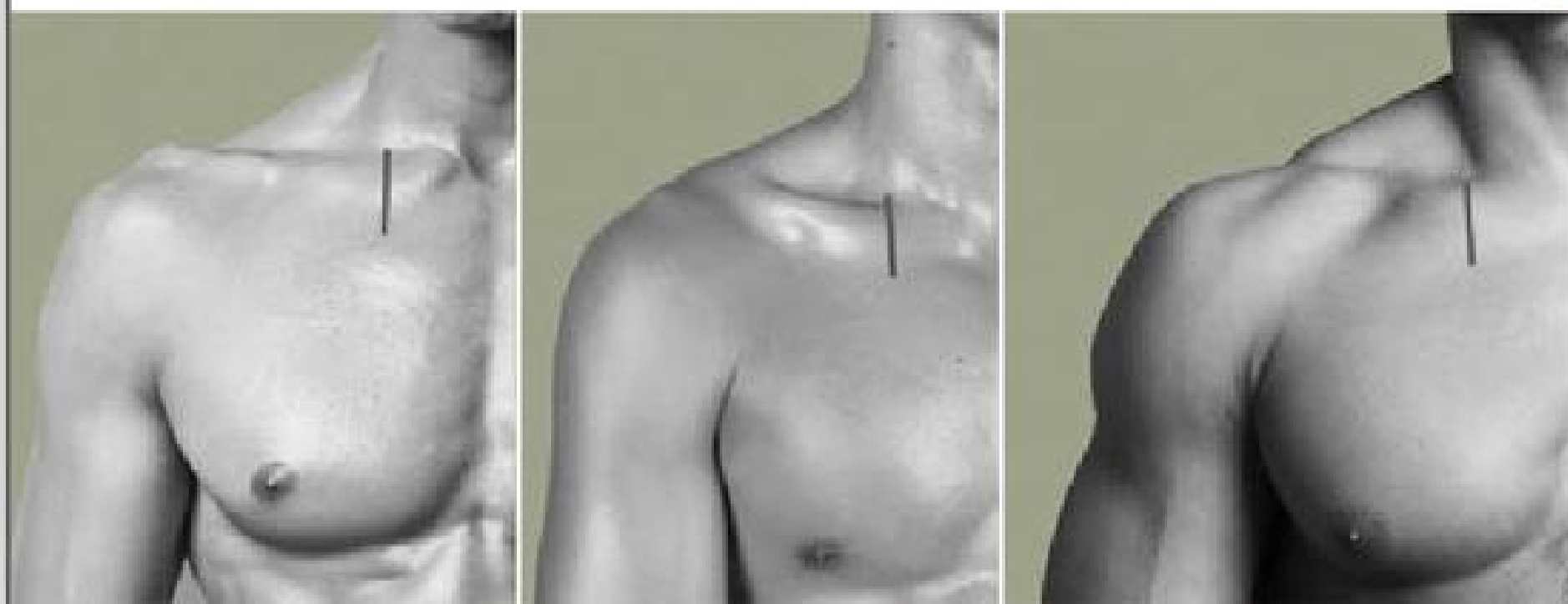

CROSS SECTION OF **COLLAR BONE (CLAVICLE)** AND **CHEST MUSCLE (PECTORALIS MAJOR)**.





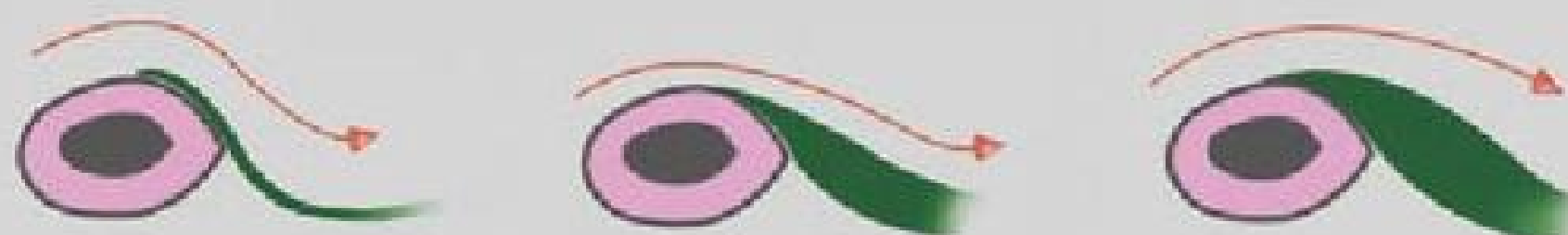

## CHEST AND SHOULDER FEATURES

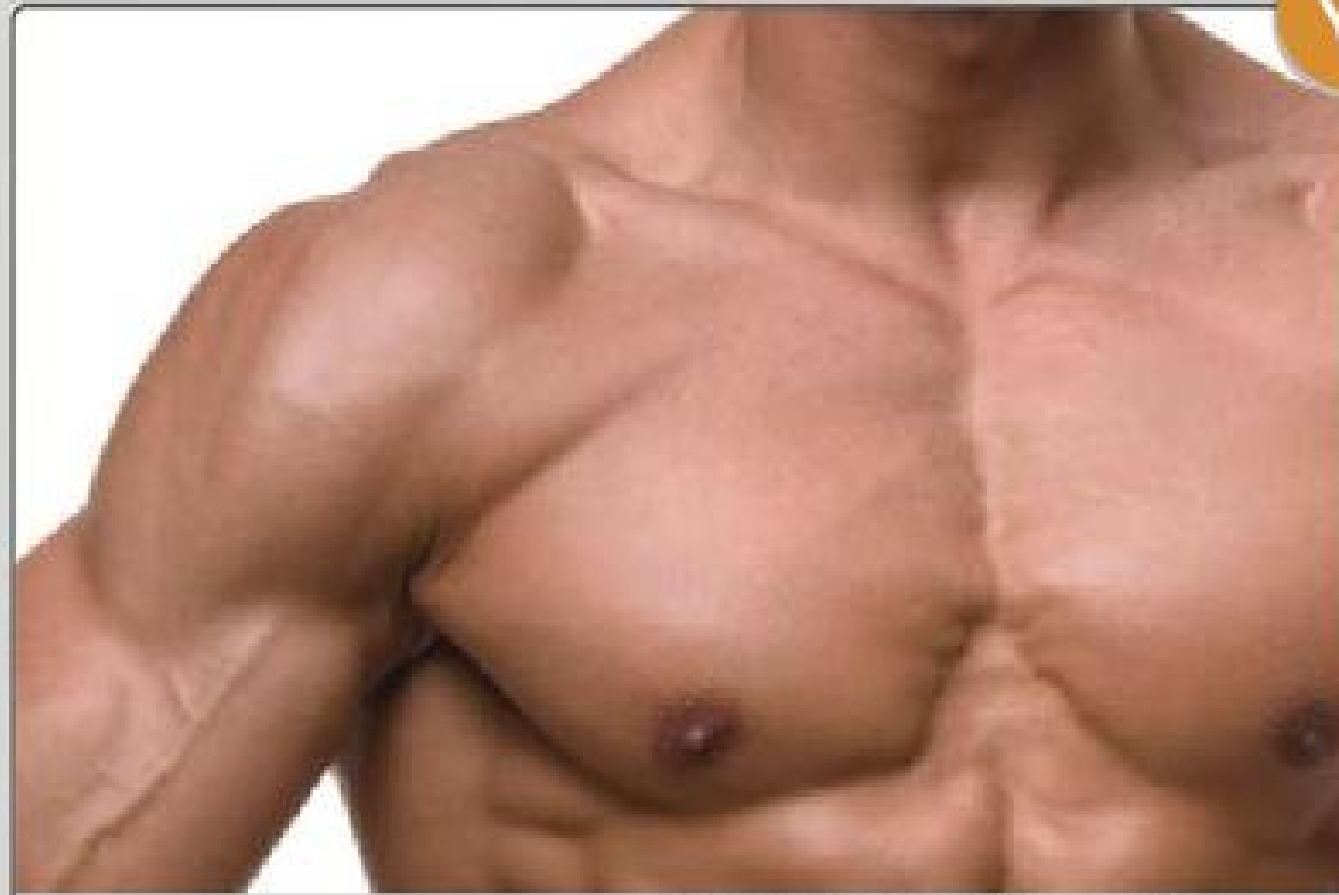

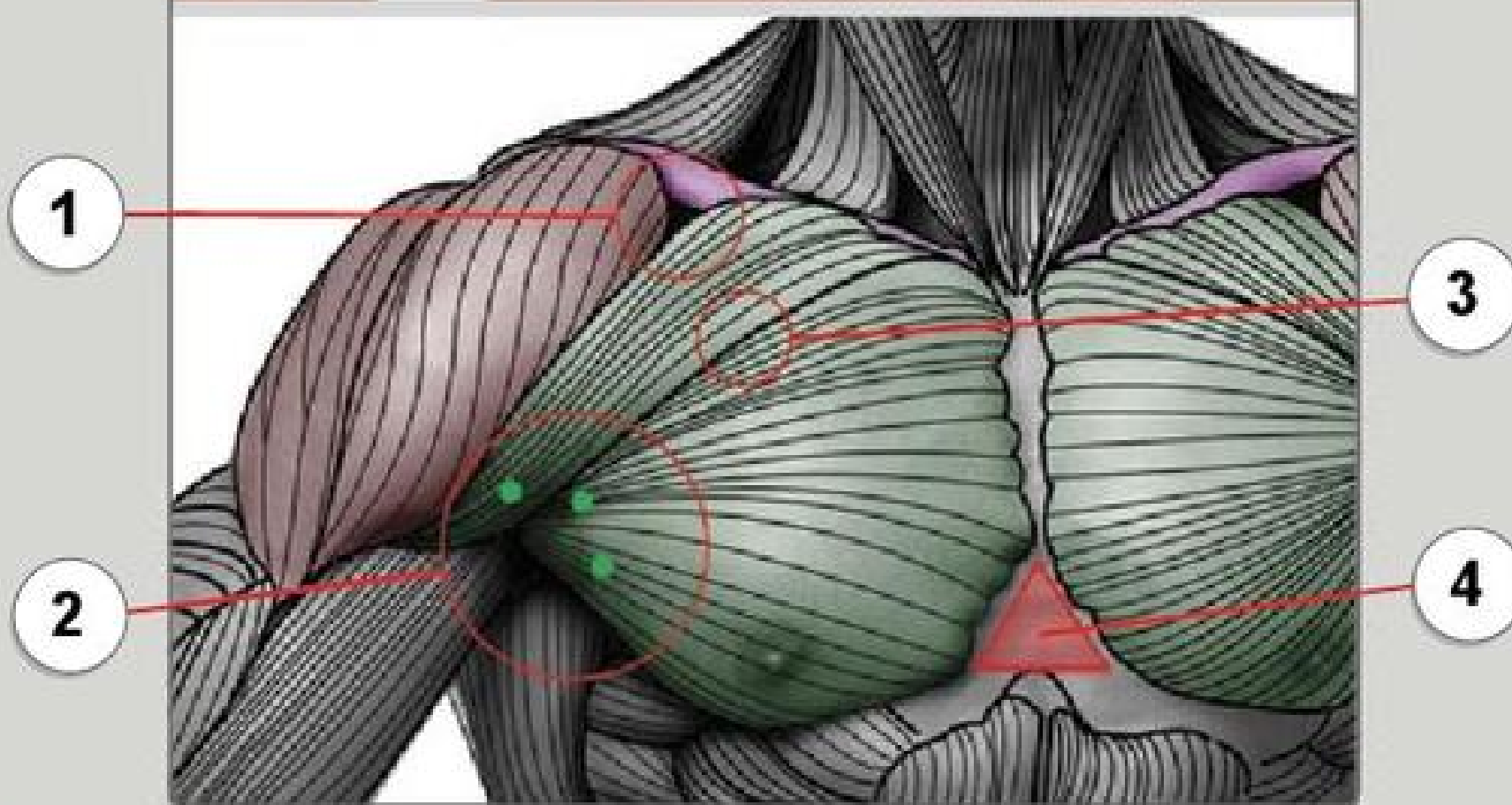

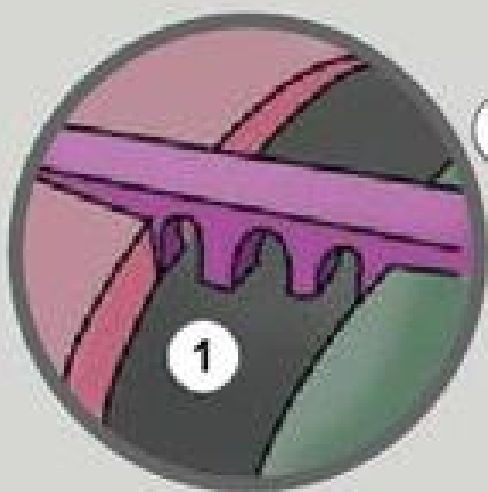

- 1 **CLAVARBONE (CLAVICLE)** IS LIKE A BRIDGE OVER A VALLEY. UNDERNEATH THE CLAVARBONE IS THE **INFRACLAVICULAR TRIANGLE (INFRACLAVICULAR FOSSA)**, WHICH IS A PIT BETWEEN THE **CHEST MUSCLE (PECTORALIS MAJOR)** AND **SHOULDER MUSCLE (DELTOID)**. THE **CLAVARBONE (CLAVICLE)** IS ALWAYS VISIBLE.

- 2 EACH BODY   OF THE **CHEST MUSCLE (PECTORALIS MAJOR)** HAS DIFFERENT INSERTIONS ON **THE HUMERUS**. FIBERS CHANGE DIRECTIONS, CROSSING OVER EACH OTHER AND CREATING **MULTIPLE MASSES ON THE EDGE OF THE ARMPIT**.

- 3 SOMETIMES IN VERY MUSCULAR INDIVIDUALS, YOU CAN SEE A SEPARATION BETWEEN THE **CLAVICULAR SECTION** AND **STERNAL SECTION** OF THE **CHEST MUSCLE (PECTORALIS MAJOR)**.

- 4 **BONY TRIANGLE** BETWEEN **CHEST MUSCLES** AND **ABDOMINAL SIX-PACK**.

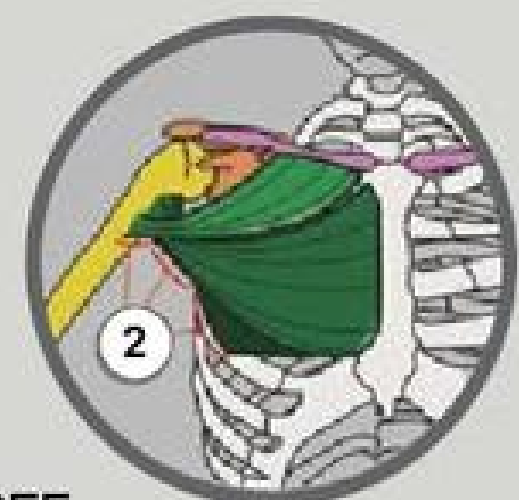

## FEMALE BREAST

IMAGINING THE SEPARATION BETWEEN **BREASTS** AND **PECTORAL MUSCLES** MAY HELP YOU SCULPT THEM CORRECTLY.



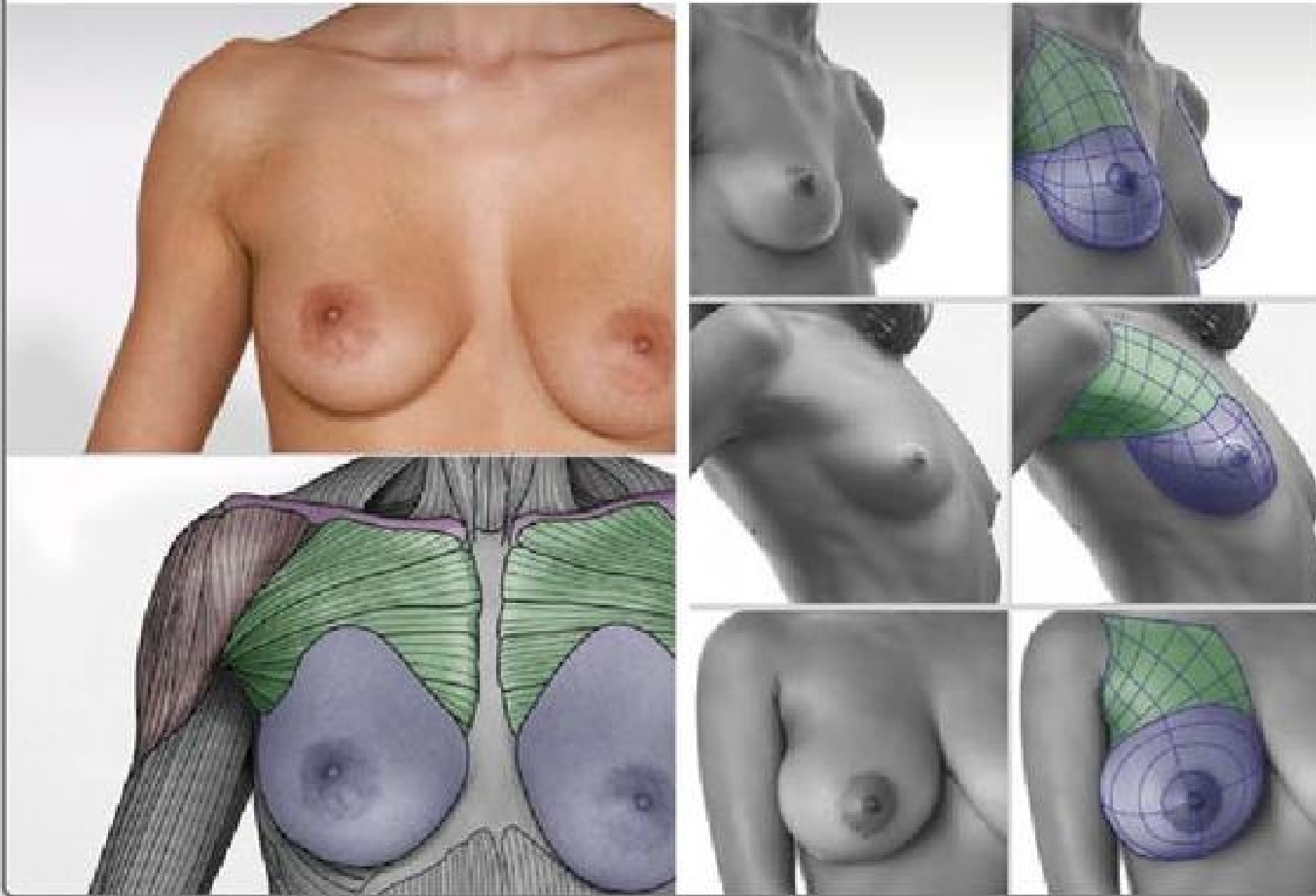

- |   |                      |
|---|----------------------|
| 1 | SUBCUTANEOUS FAT PAD |
| 2 | LOBULES              |
| 3 | AREOLA               |
| 4 | NIPPLE               |
| 5 | PECTORAL FAT PAD     |
| 6 | SKIN                 |
| 7 | RIBS                 |
| 8 | PECTORALIS MAJOR     |
| 9 | PECTORALIS MINOR     |



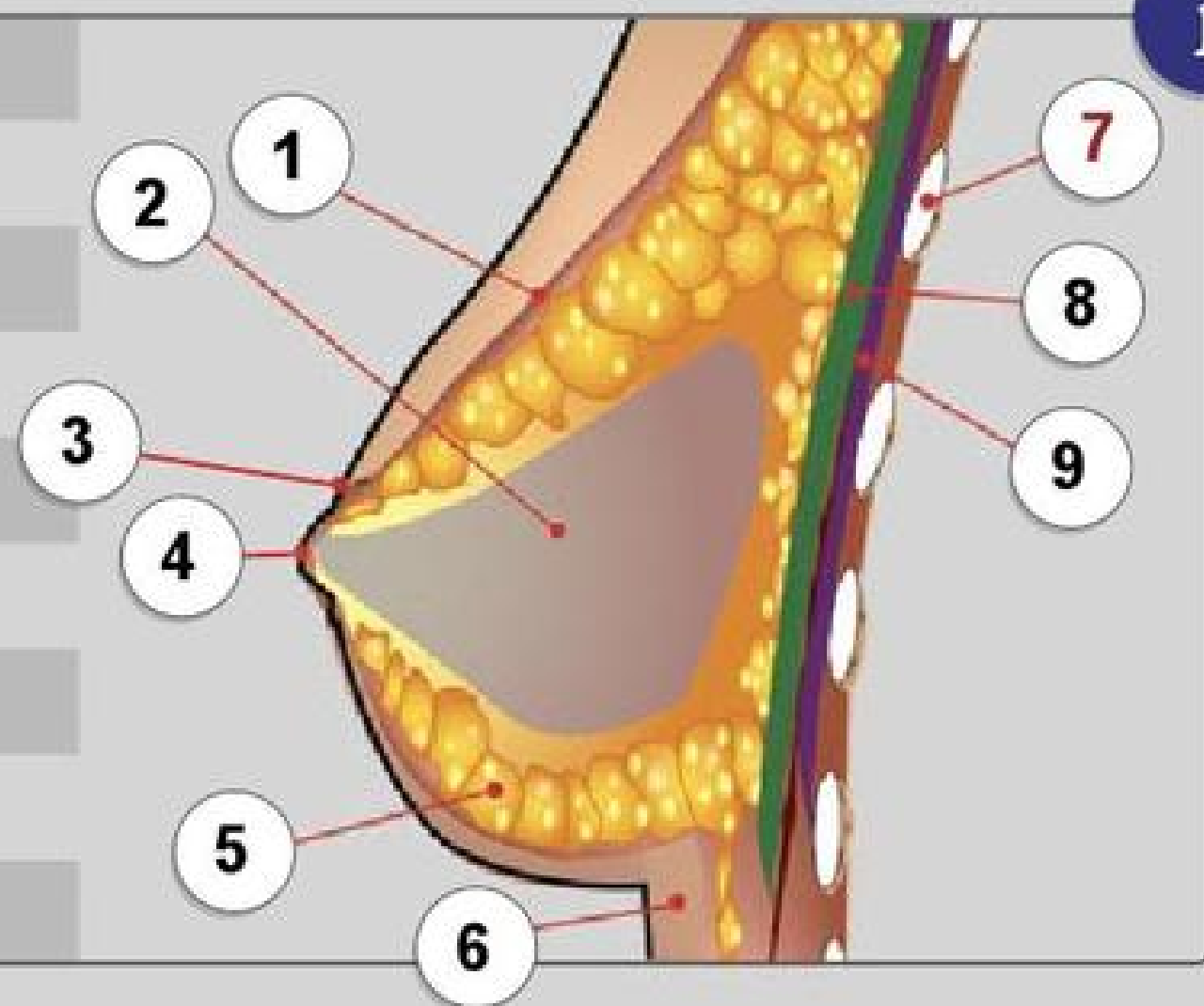

i

## FEMALE BREAST ANGLES VARY DEPENDING ON SHAPE AND SIZE

i



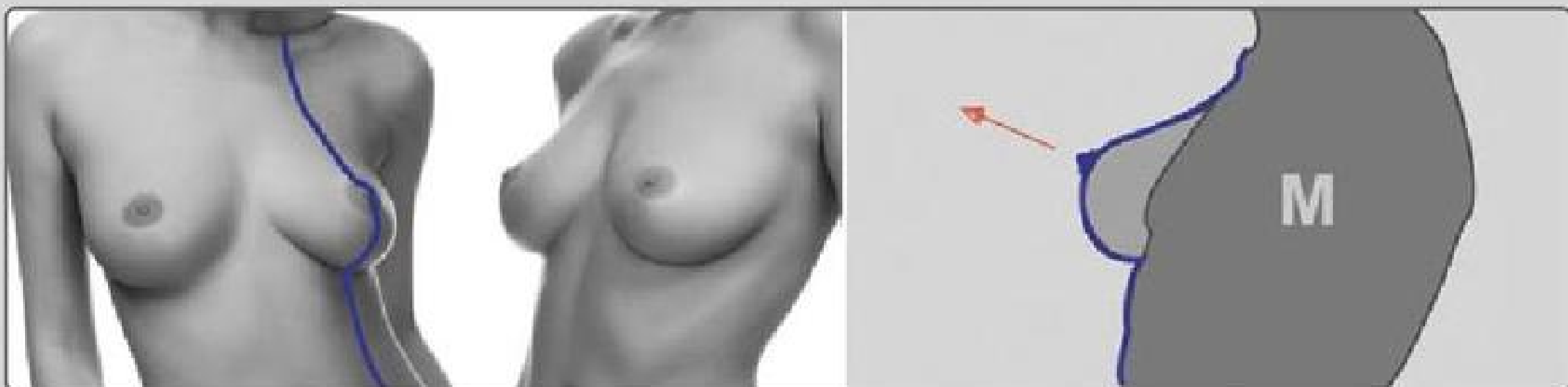

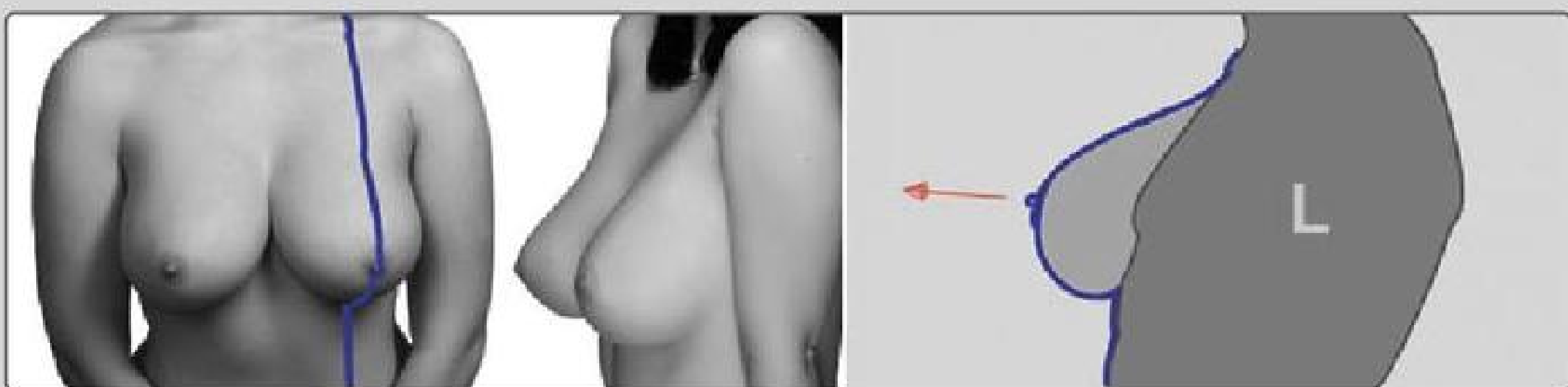

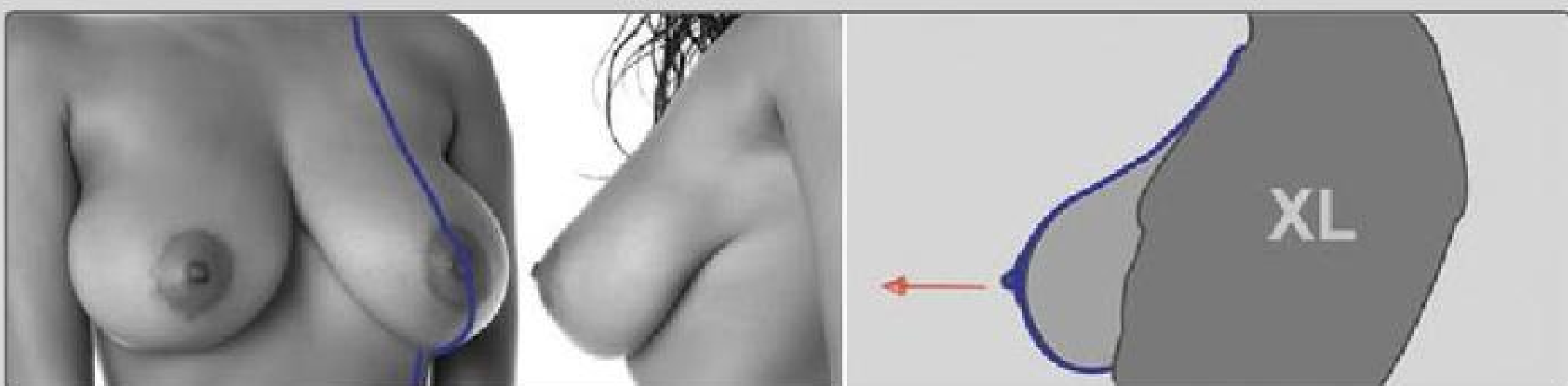

## BREAST VOLUME AND POSITIONING

ALTHOUGH THE SHAPE CHANGES, VOLUME REMAINS CONSTANT.



i

THE LARGER THE BREASTS, THE MORE THEY ARE SHAPED BY GRAVITY WHEN A WOMAN IS LYING ON HER BACK.



💡

3 TIPS ON HOW TO MAKE FEMALE BREASTS LOOK YOUTHFUL.



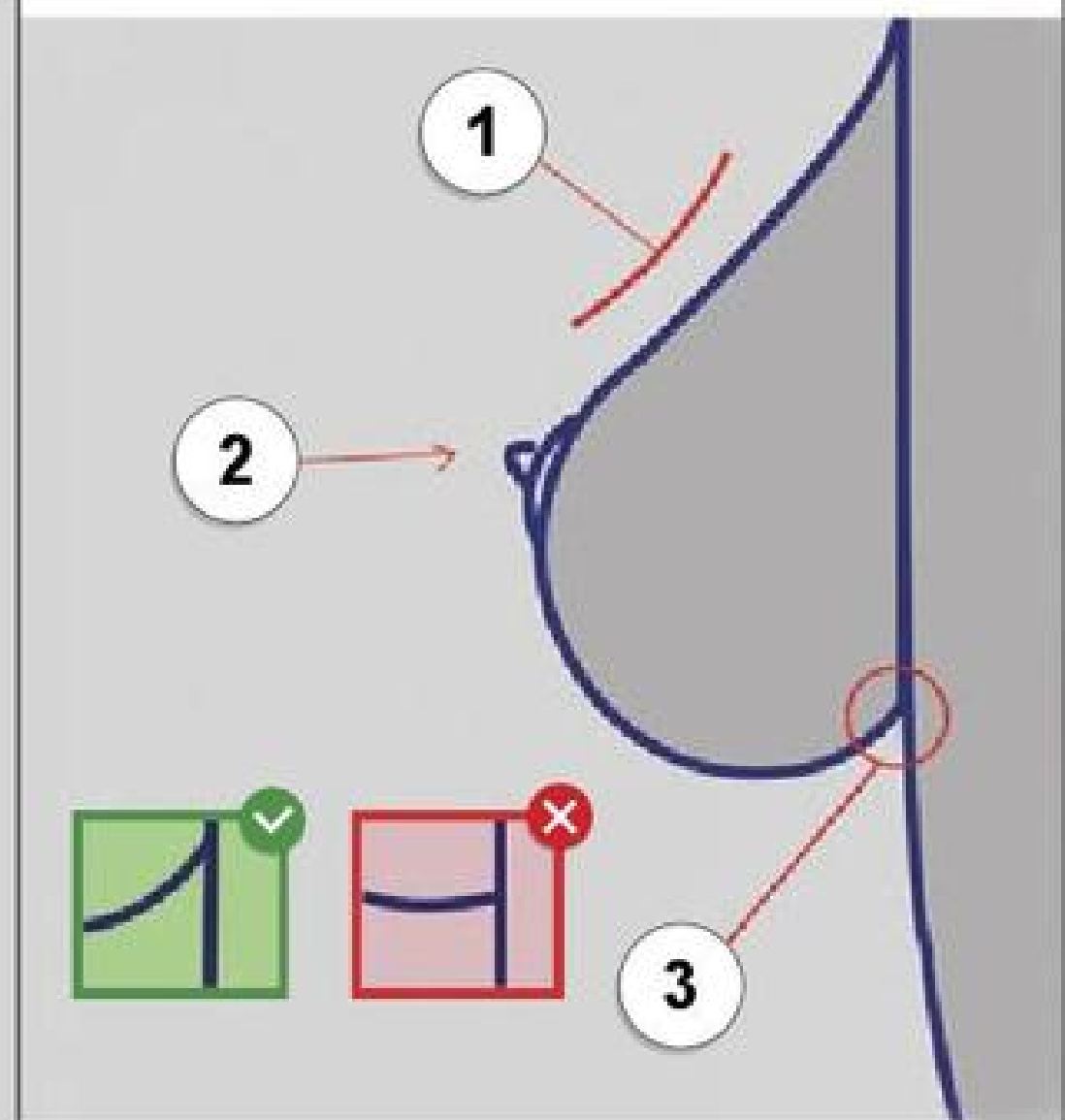

- 1 TOP SIDE: STRAIGHT OR CONCAVE, BUT NEVER CONVEX
- 2 NIPPLE POINTS UPWARD
- 3 LIFT LOWER BORDER WHERE BREAST CONNECTS TO CHEST WALL

💡

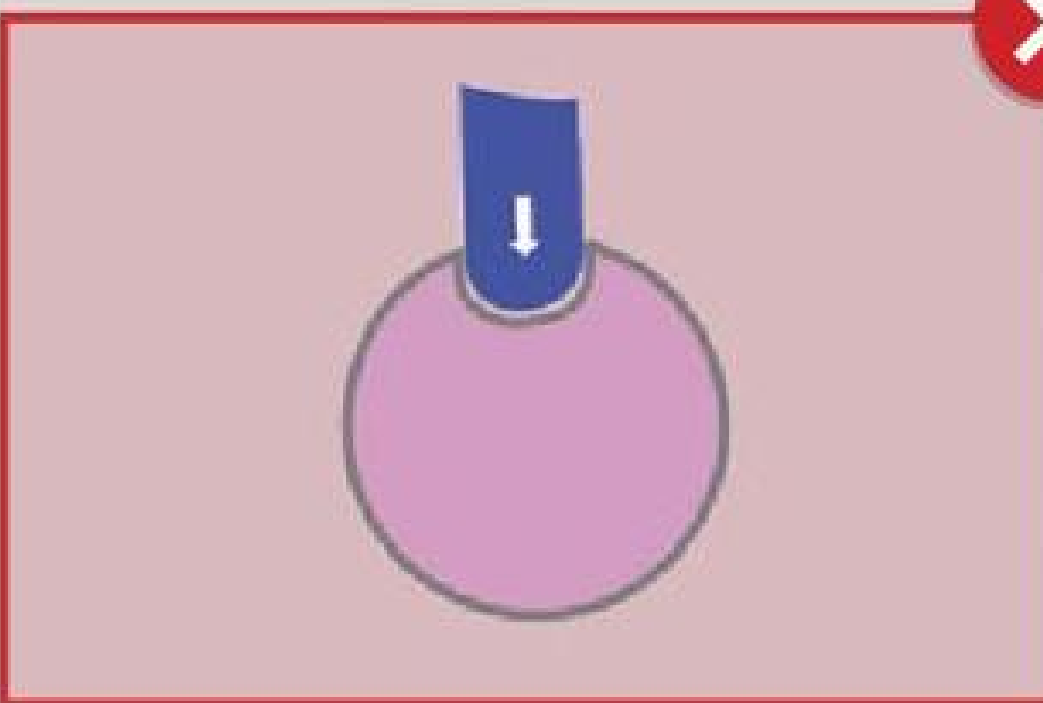

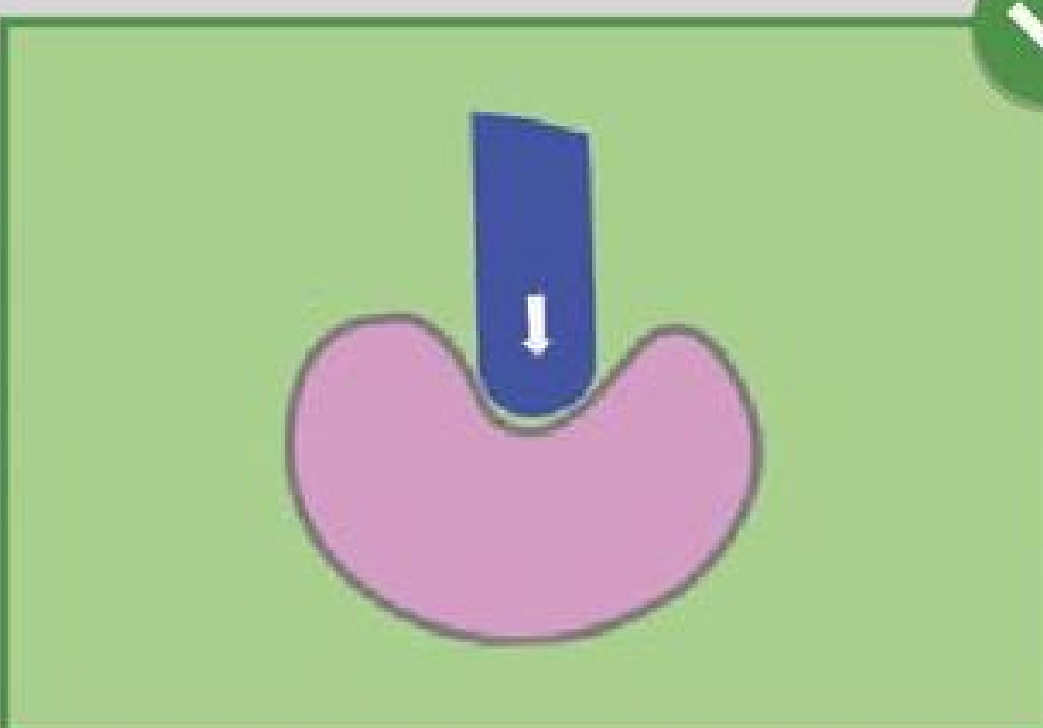

## WEIGHT AND MASS DISTRIBUTION OF FEMALE BREAST



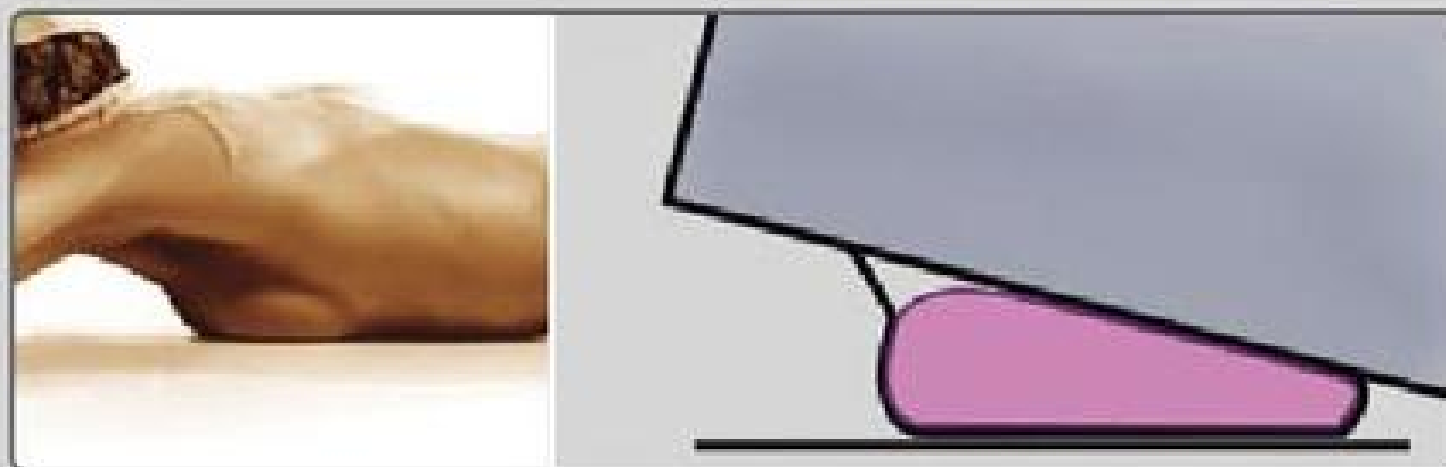

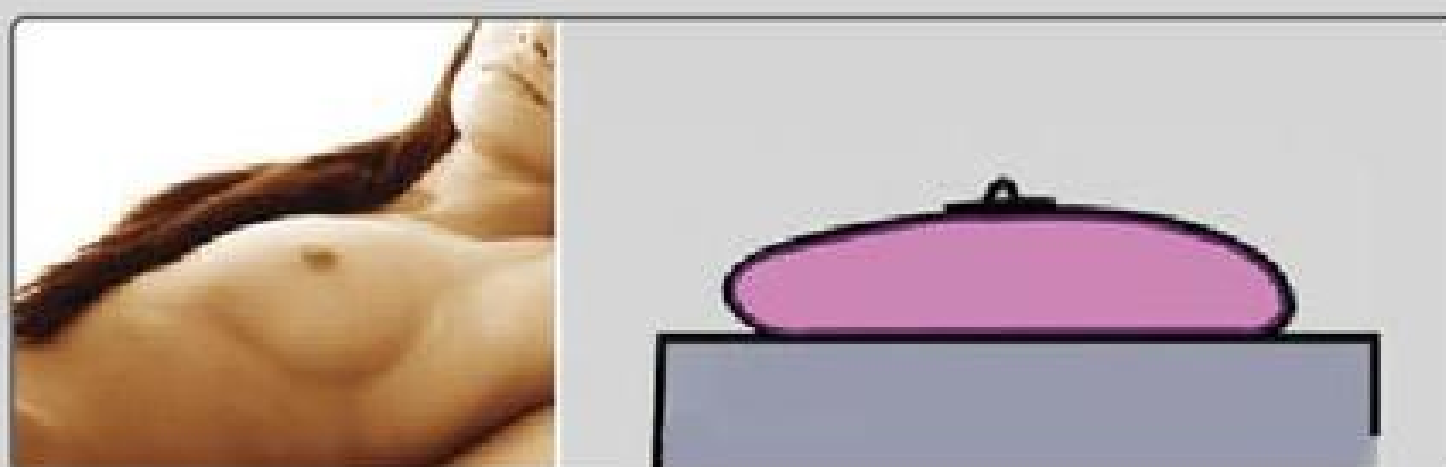

## WHAT CREATES A SHOULDER'S SILHOUETTE?



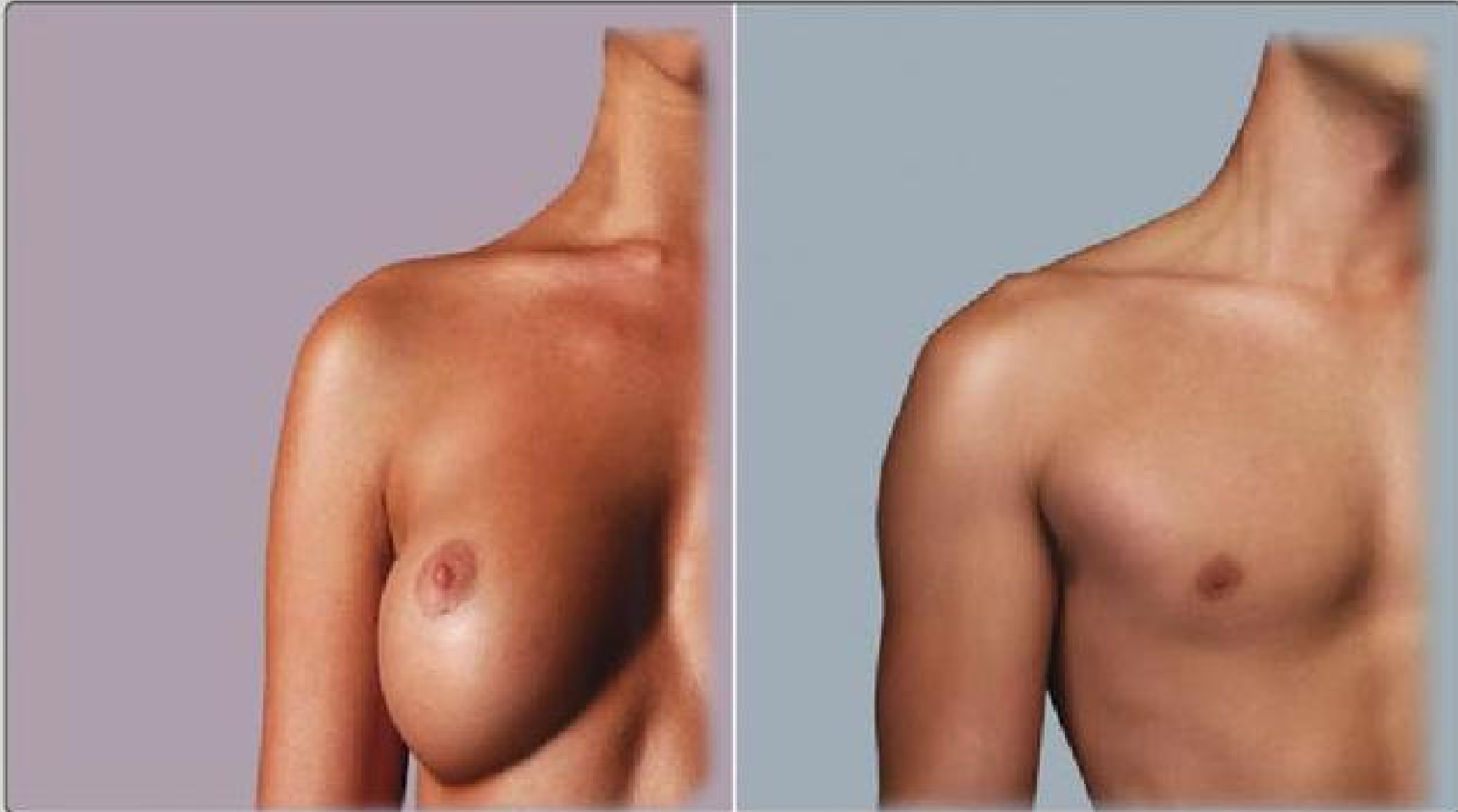

### BONES

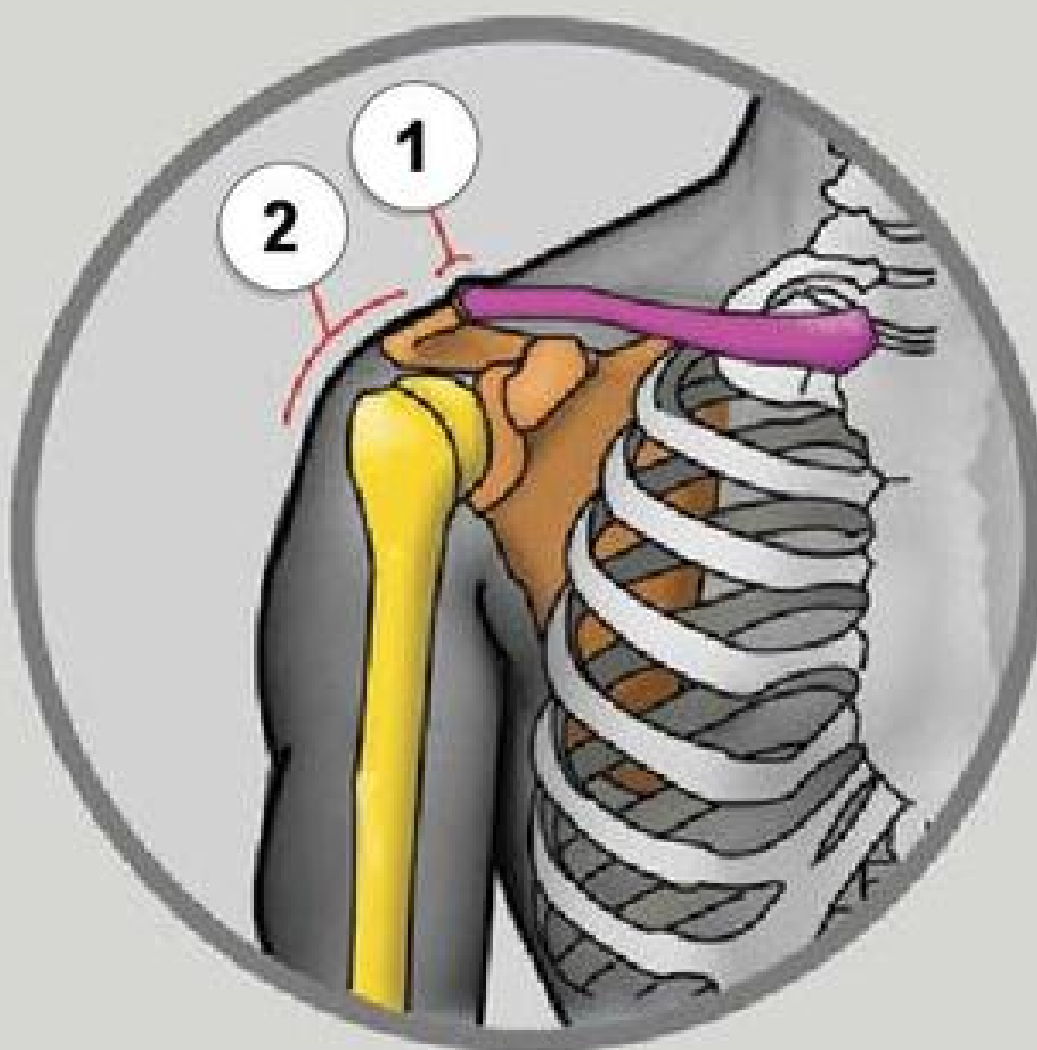

### MUSCLES



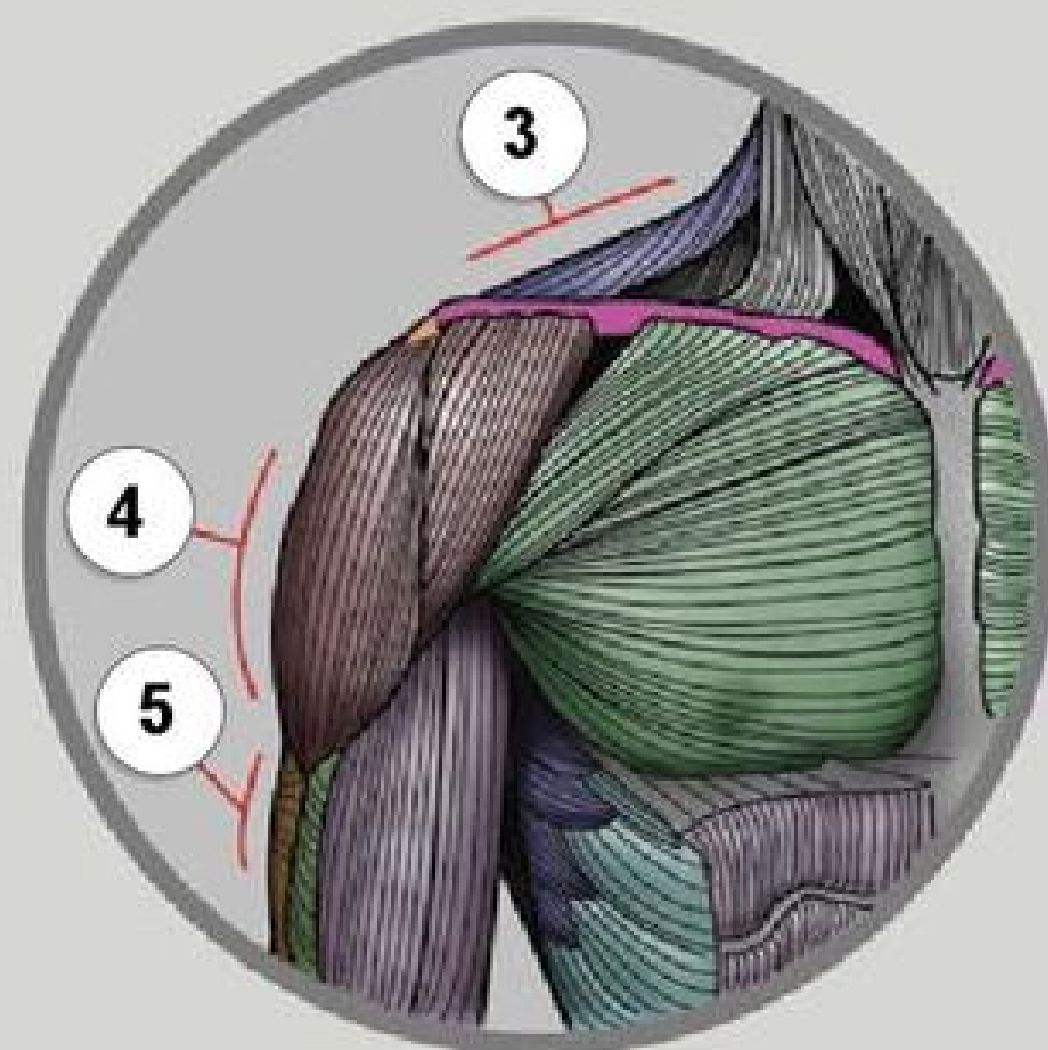

- ① LATERAL END OF **CLAVICLE**
- ② HEAD OF **HUMERUS** PUSHES **SHOULDER MUSCLE (DELTOID)** OUTWARD.
- ③ **TRAPEZIUS**
- ④ LATERAL HEAD OF **SHOULDER MUSCLE (DELTOID)**
- ⑤ LATERAL HEAD OF **TRICEPS**

## SHOULDER MUSCLE (DELTOID)



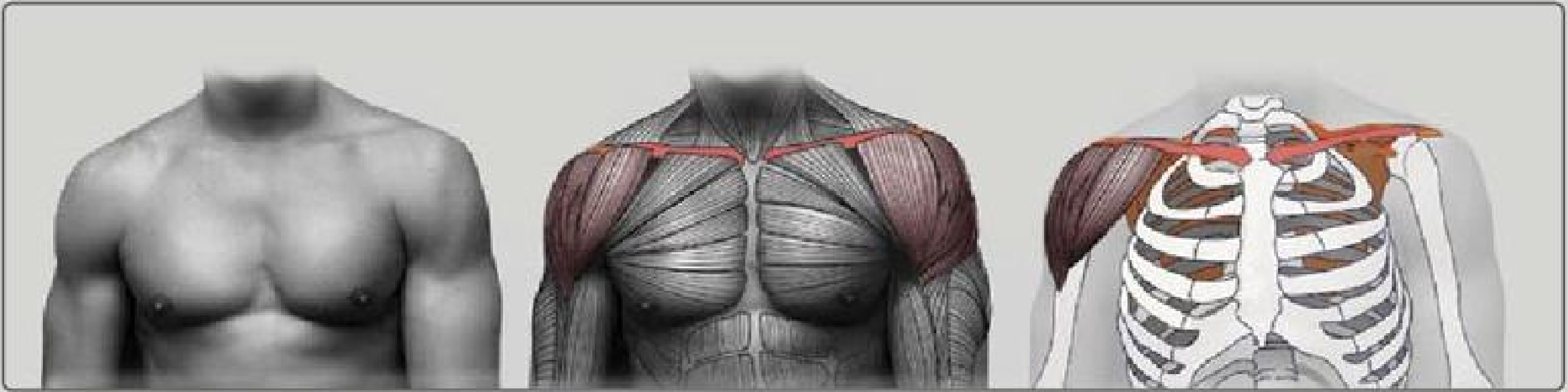

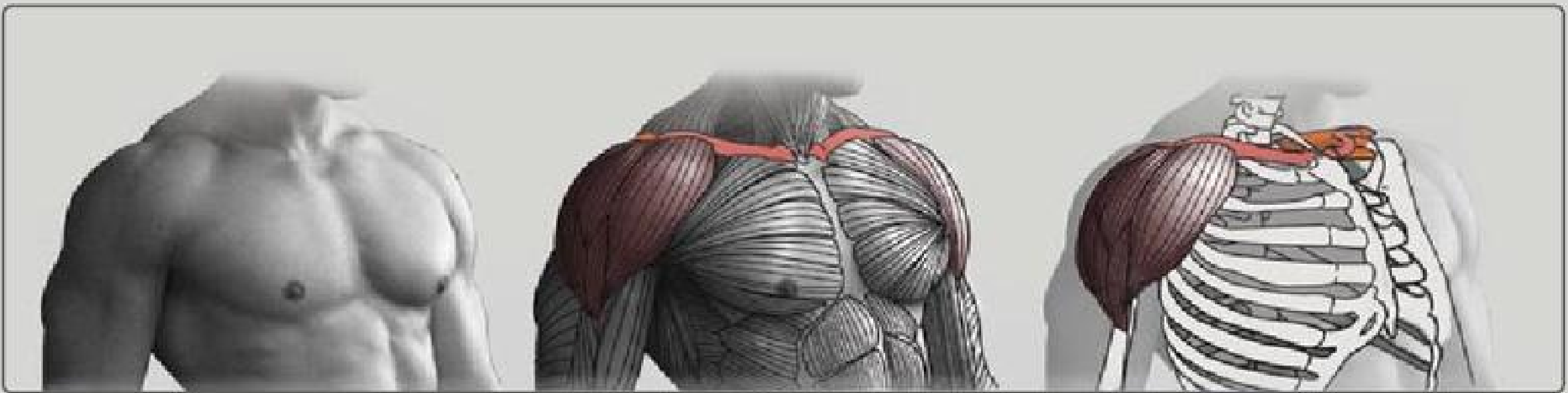

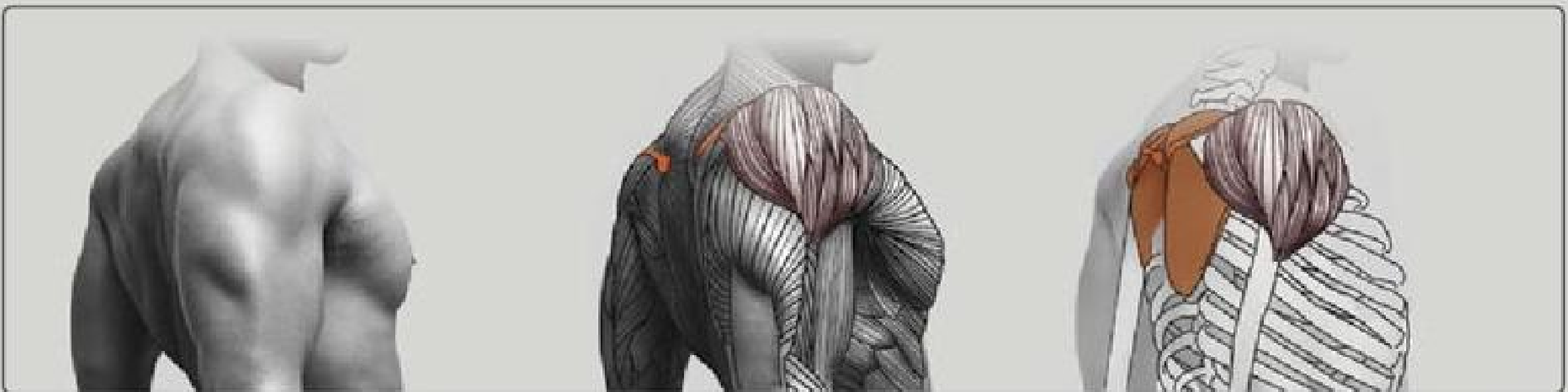

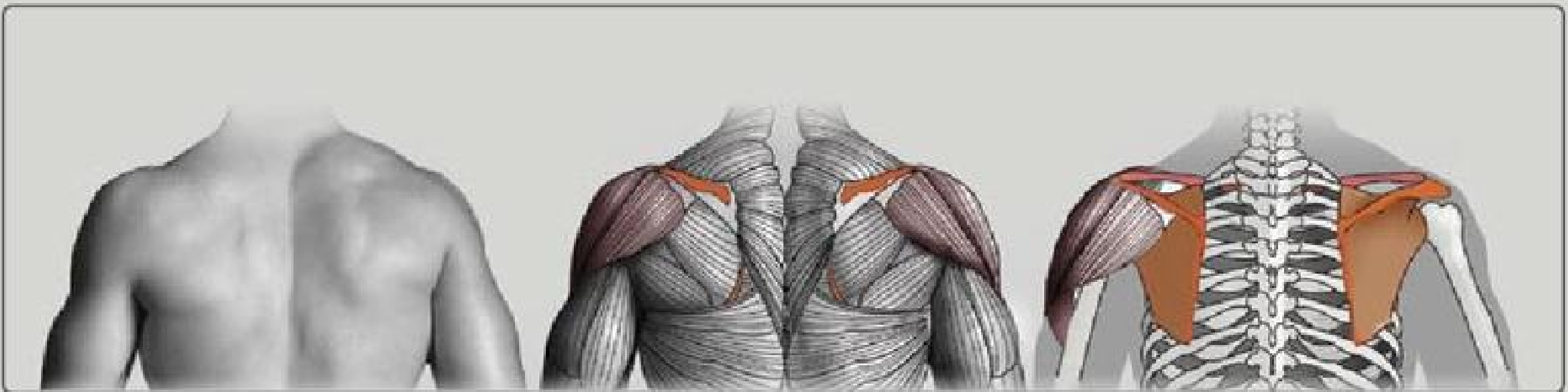

## SHOULDER MUSCLE (DELTOID) HAS 3 SECTIONS:

FRONT (ANTERIOR PART), MEDIAL (LATERAL PART) AND BACK (POSTERIOR PART)





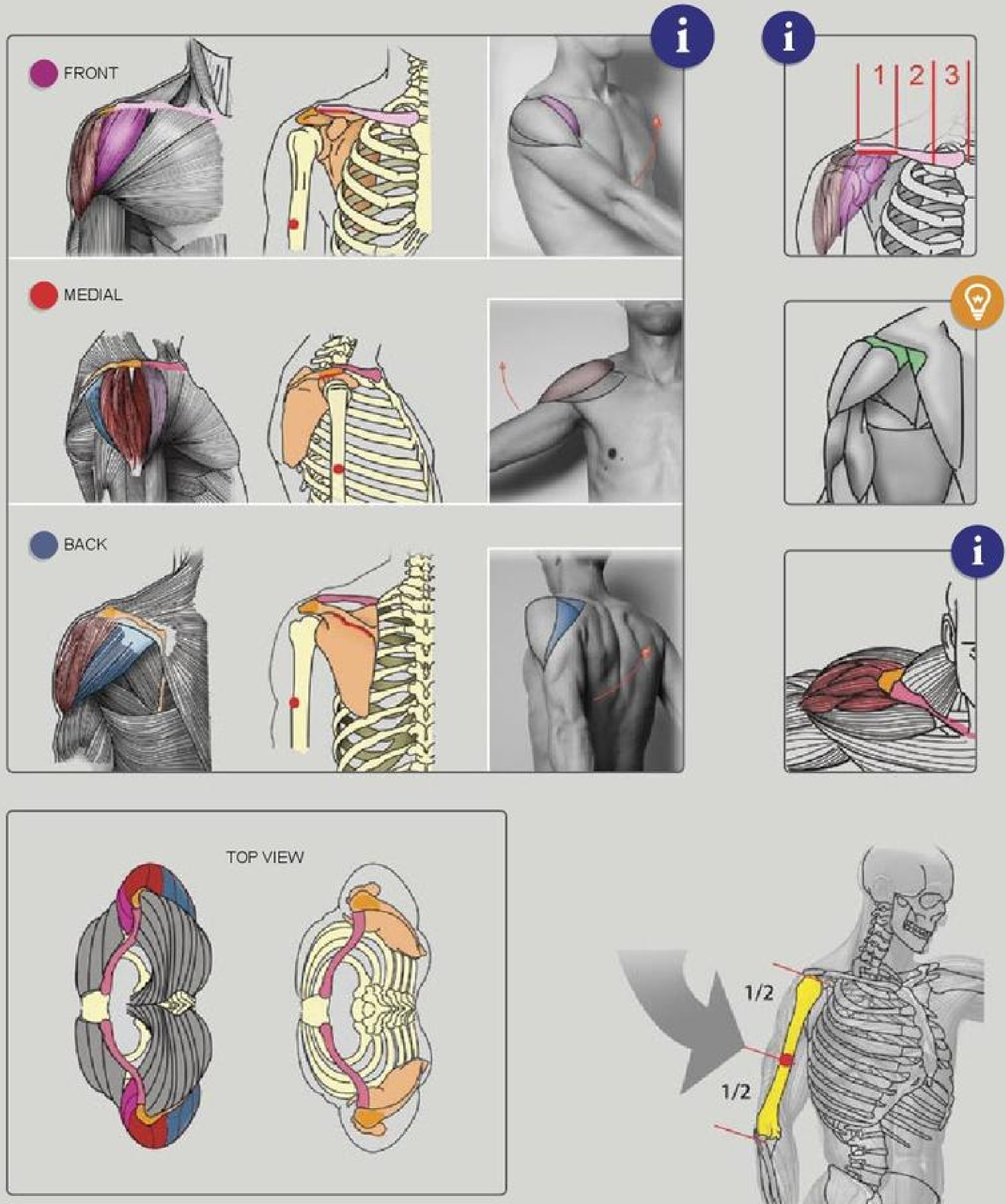

WHICHEVER WAY YOU TURN YOUR ARM, **THE DELTOID'S LOWER, TAPERED END** IS ALWAYS ON THE **"B" SURFACE!**

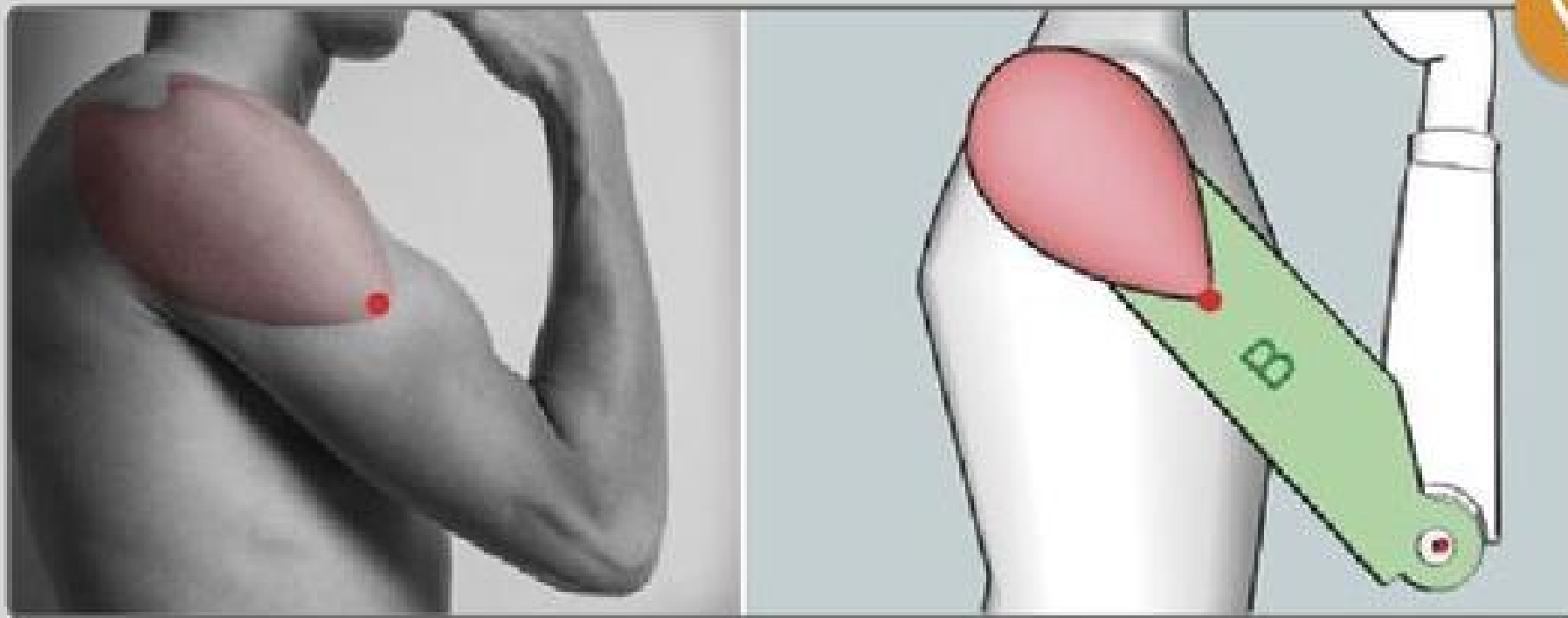

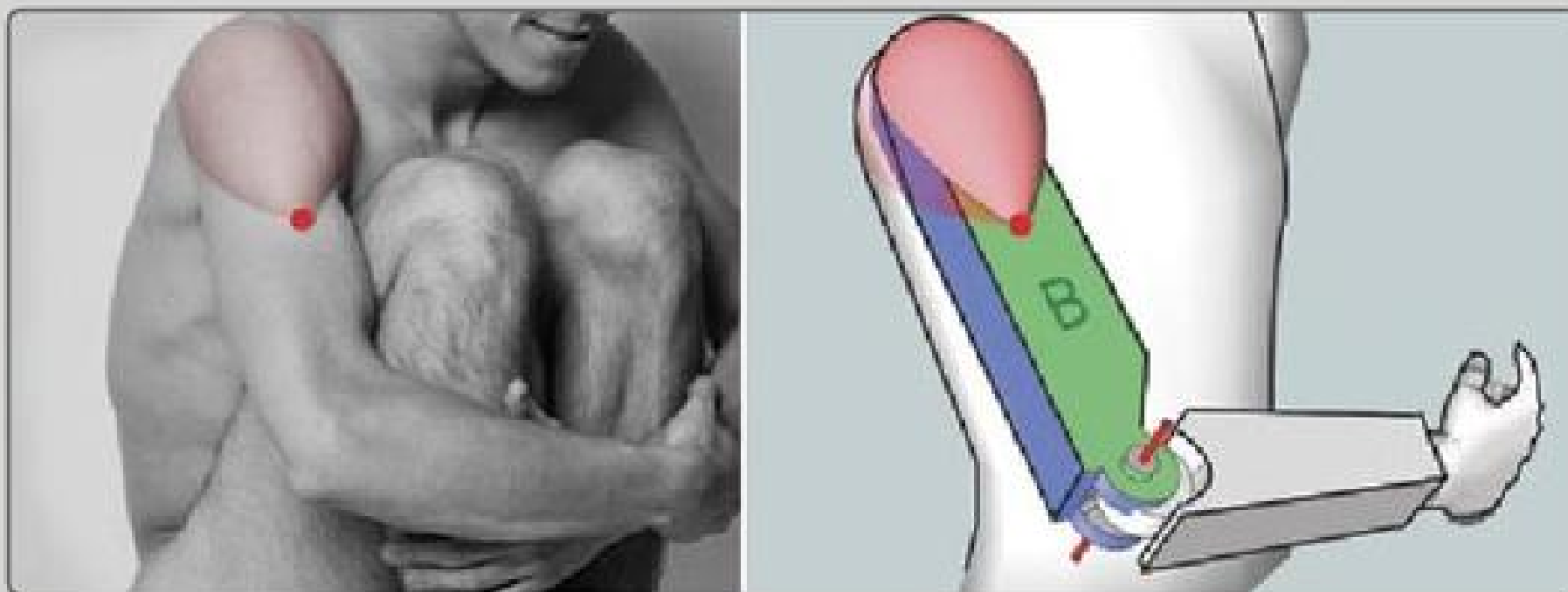

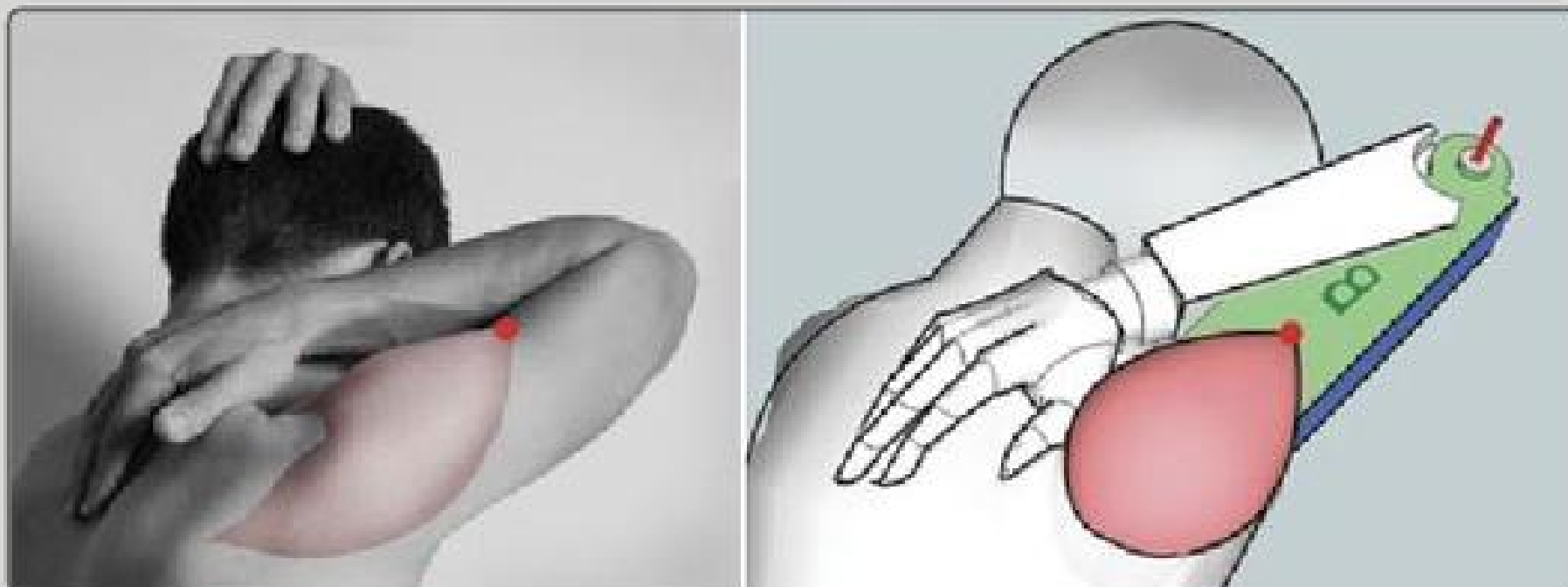

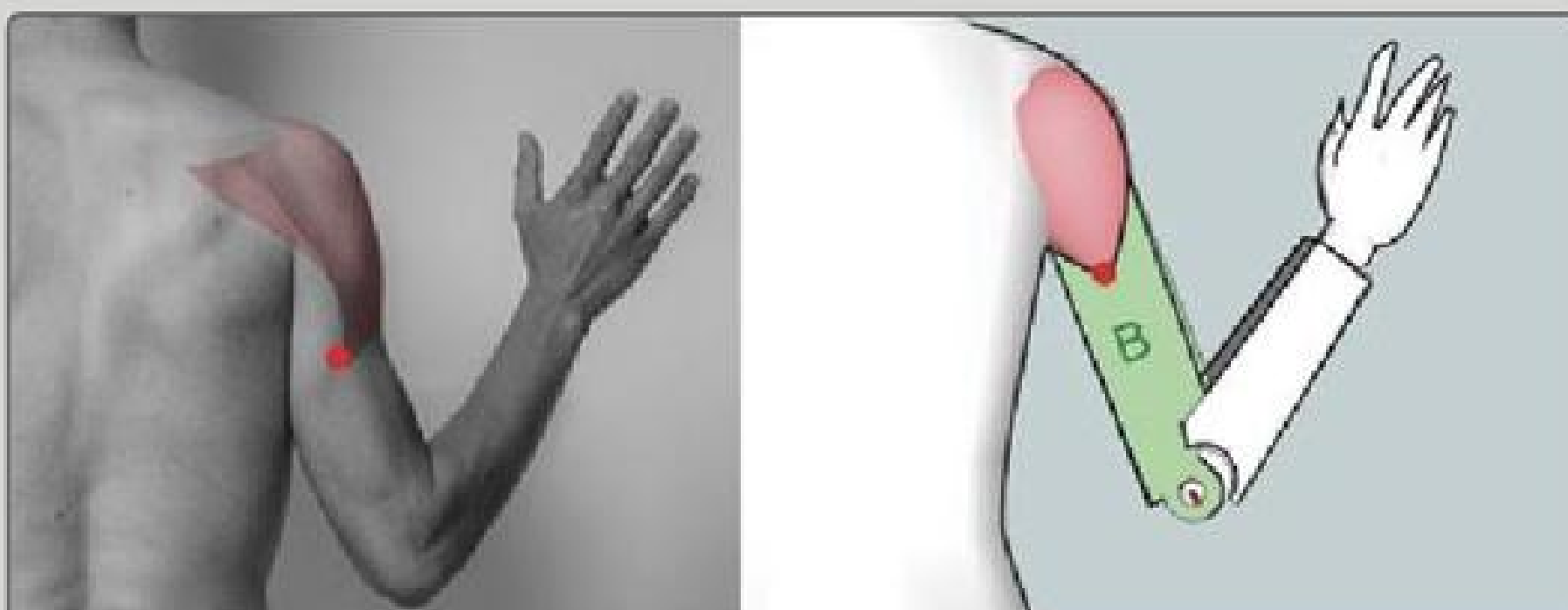

## WHERE DOES IT GO?



WHERE DOES **THE SHOULDER MUSCLE (DELTOID)** DISAPPEAR TO WHEN THE ARM IS LIFTED UP? IT JUST TURNS TOWARD THE BACK AND YOU WILL SEE IT IF YOU LOOK FROM THE OTHER SIDE.

**THE CLAVICLE** IS ONLY COVERED BY SKIN. IT IS ALWAYS VISIBLE EXCEPT WHEN ARMS ARE LIFTED. THEN, **THE CLAVICLE** IS HIDDEN BEHIND **THE GREAT CHEST MUSCLE (PECTORALIS MAJOR)**.



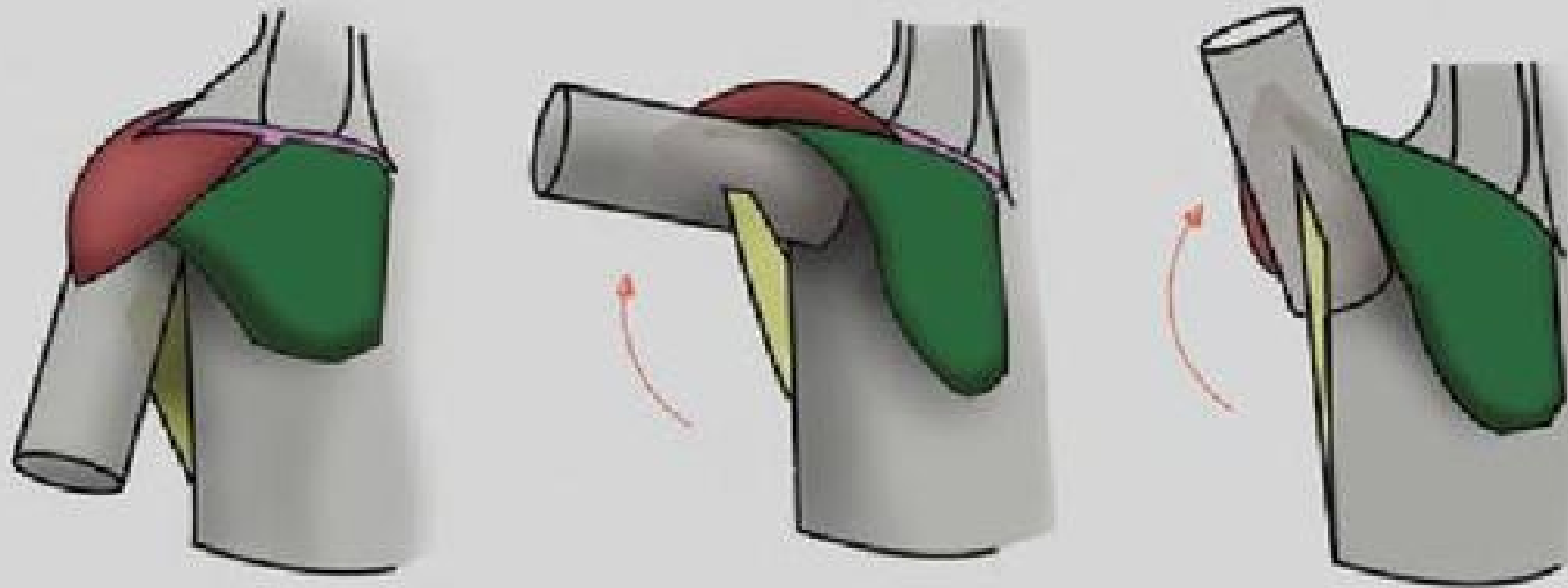

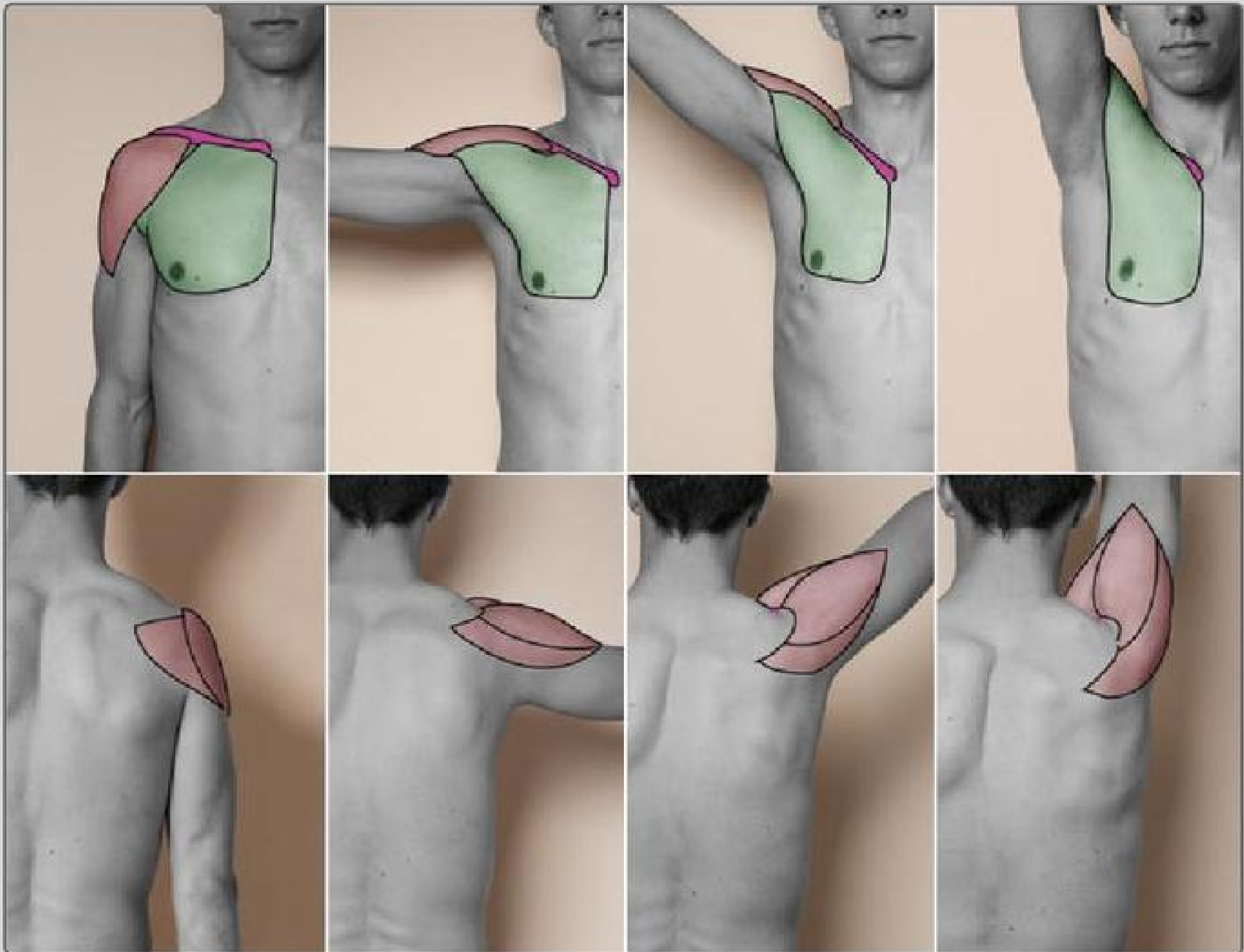

## TRAPEZIUS MUSCLE

i



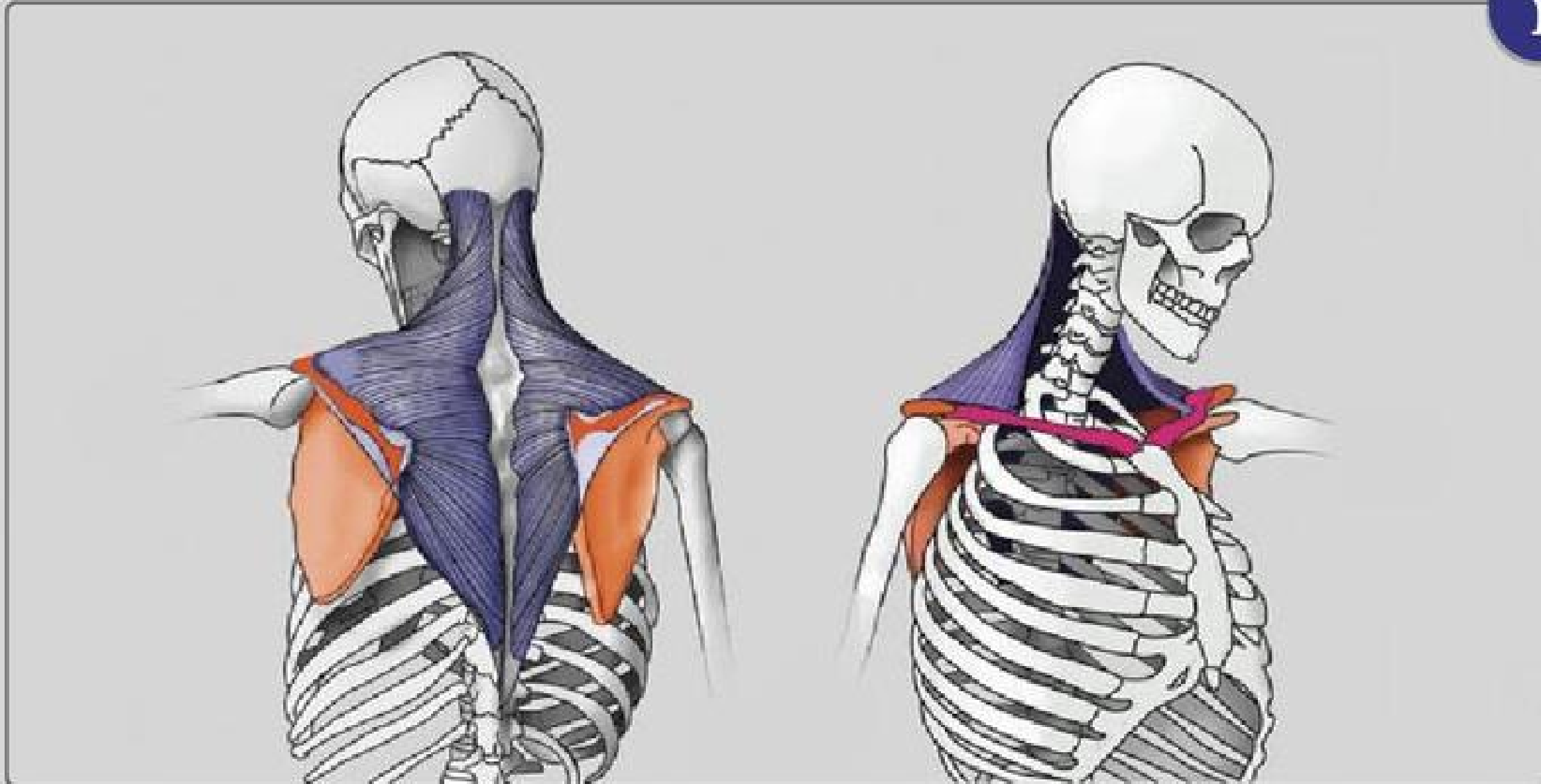

**ORIGIN:** MEDIAL SUPERIOR NUCHAL LINE & EXTERNAL PROTUBERANCE OF THE SKULL

**INSERTION:** LATERAL CLAVICLE, ACROMION AND SPINE OF SCAPULA

**ACTIONS:**

**UPPER FIBERS:** ELEVATE AND UPWARDLY ROTATE SCAPULA; EXTEND NECK

**MIDDLE FIBERS:** ADDUCT (RETRACT) SCAPULA

**LOWER FIBERS:** DEPRESS AND HELP UPPER FIBERS UPWARDLY ROTATE SCAPULA

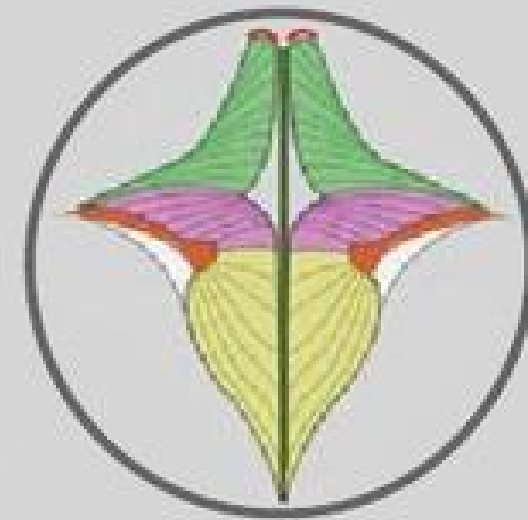

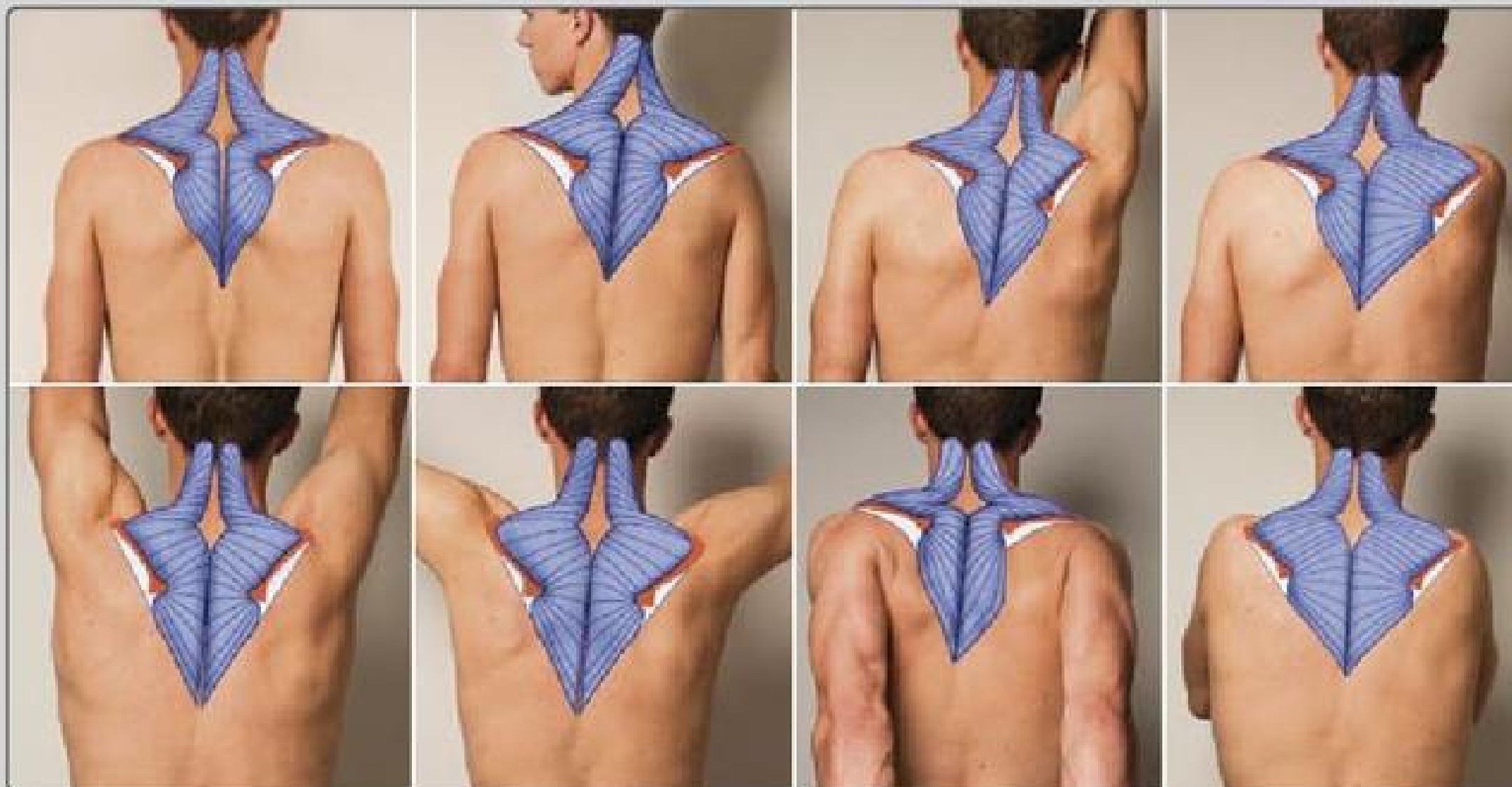

## TRAPEZIUS MUSCLE

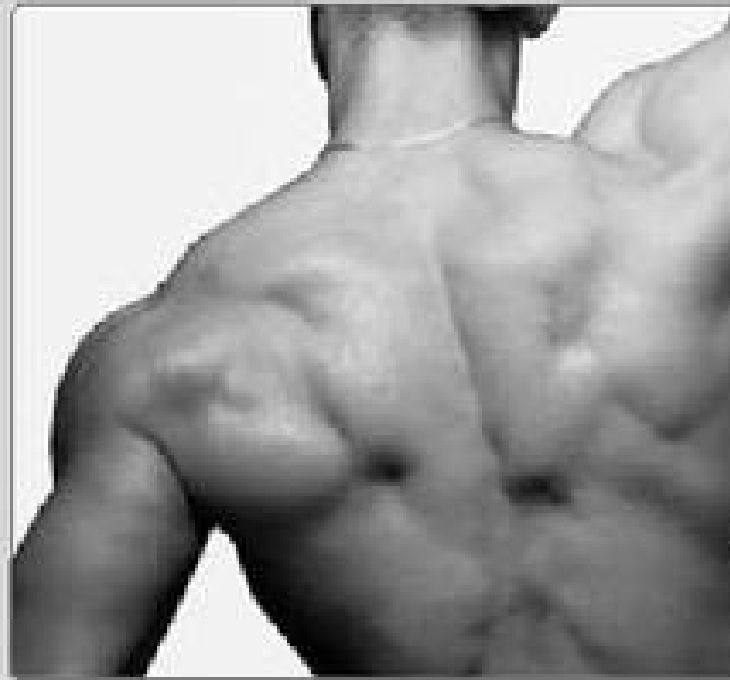

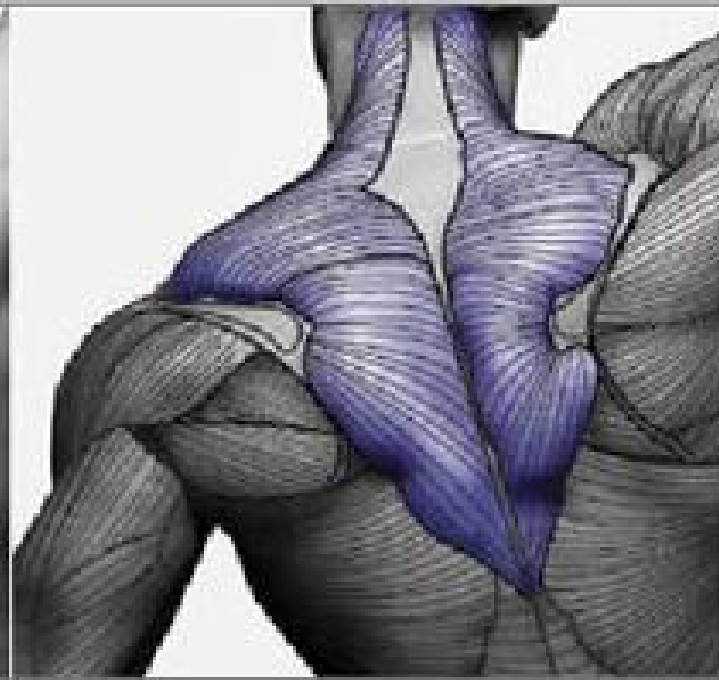

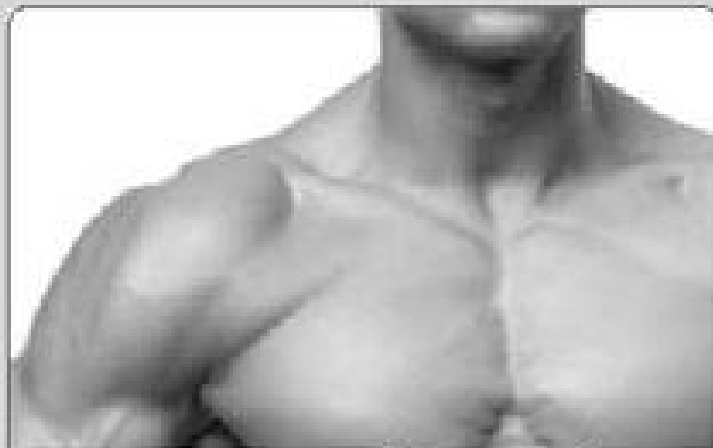

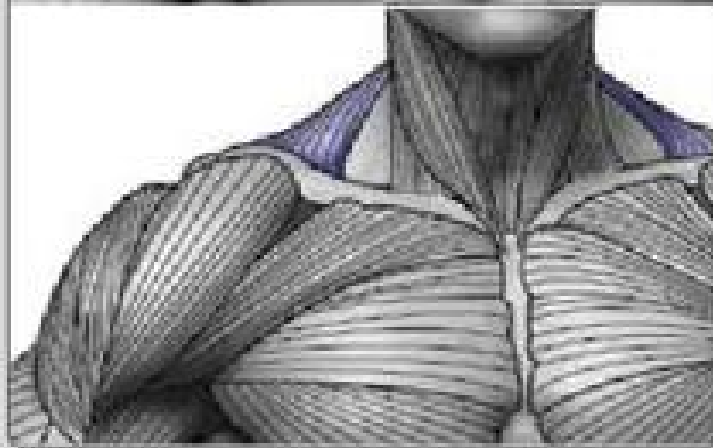

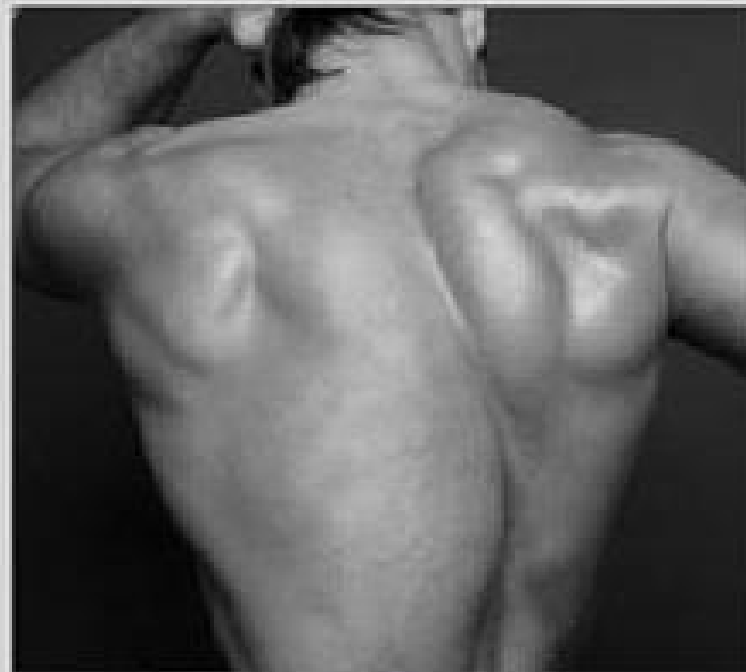

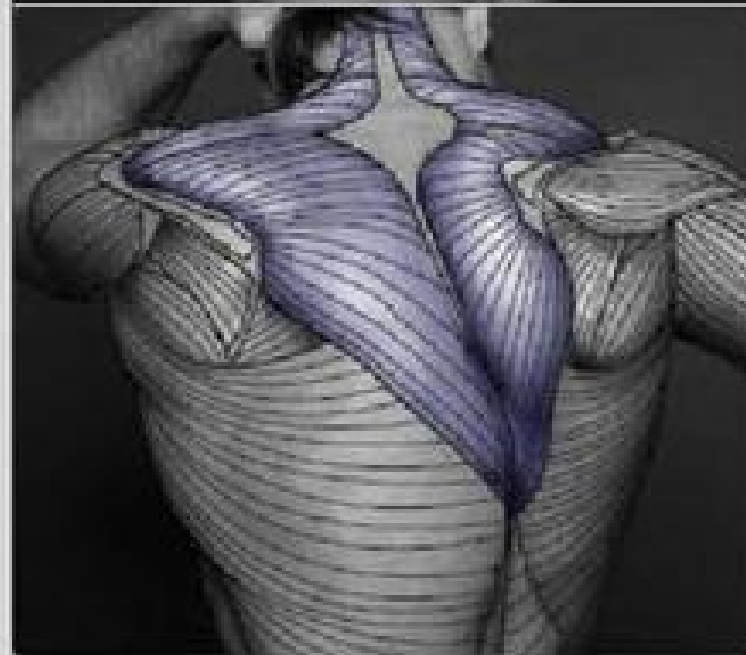

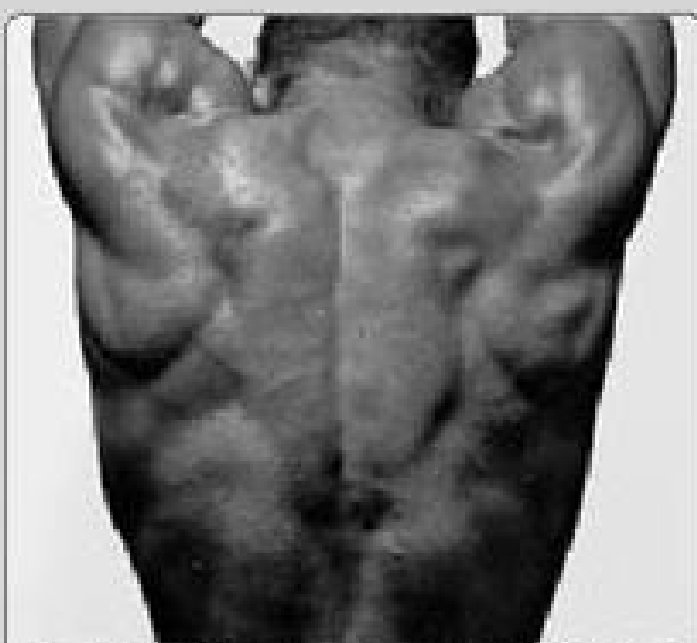

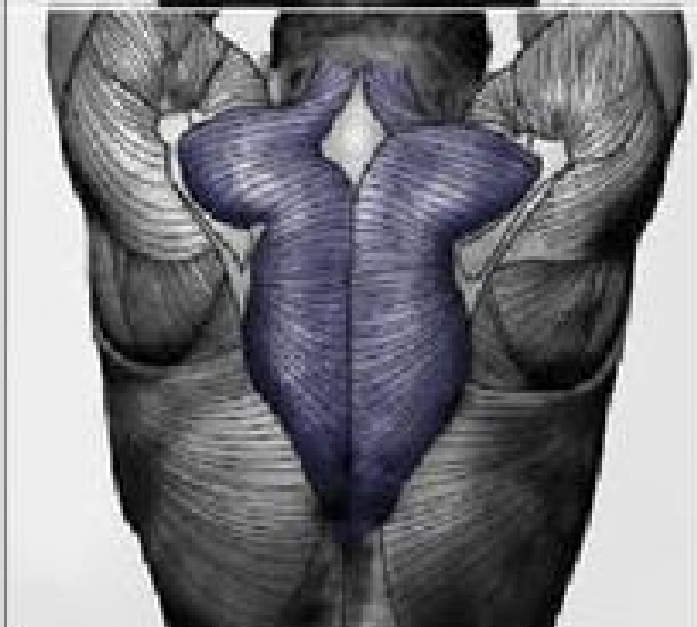

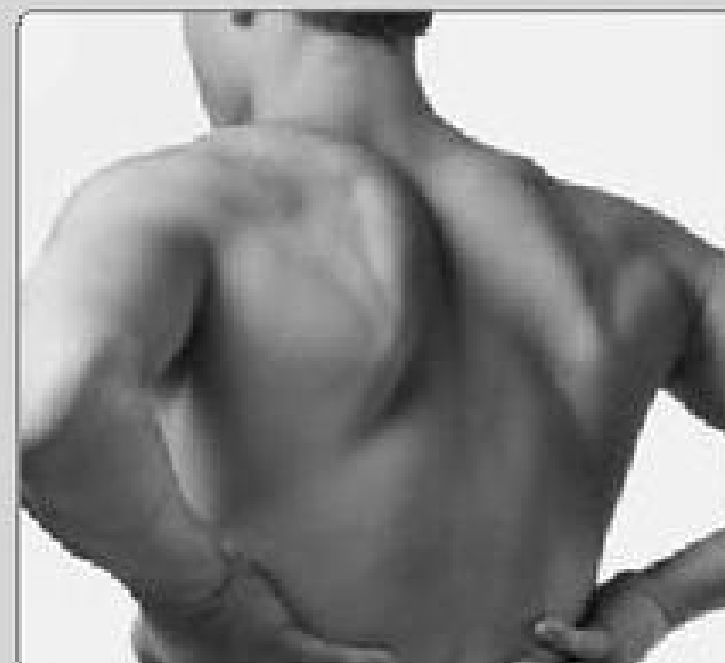

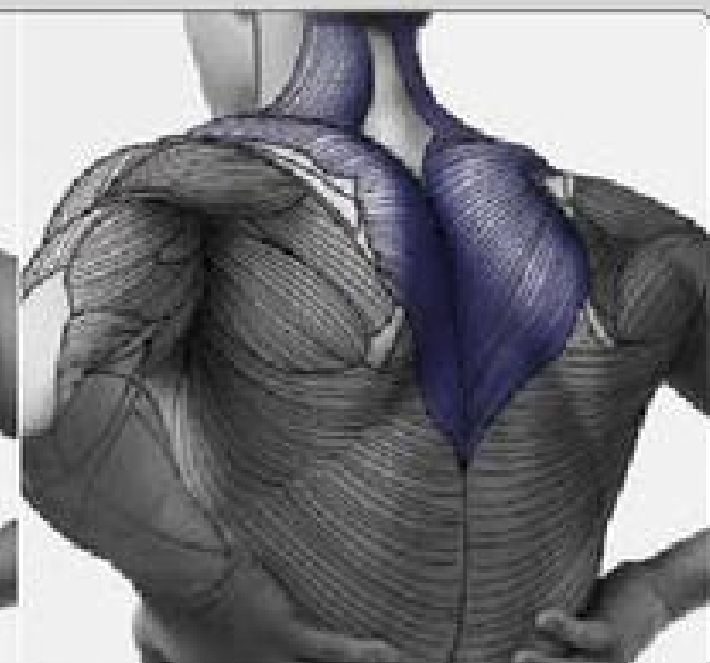

## ARE THESE RIBS?



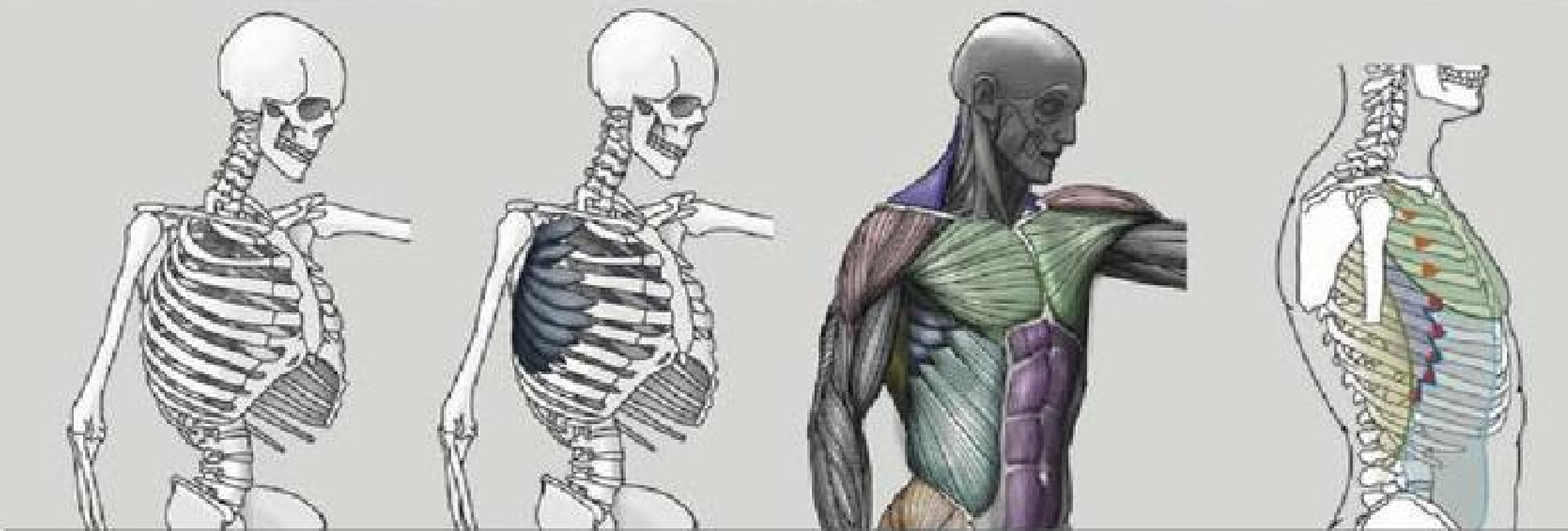

THIS IS A MUSCLE, CALLED **SERRATUS ANTERIOR**

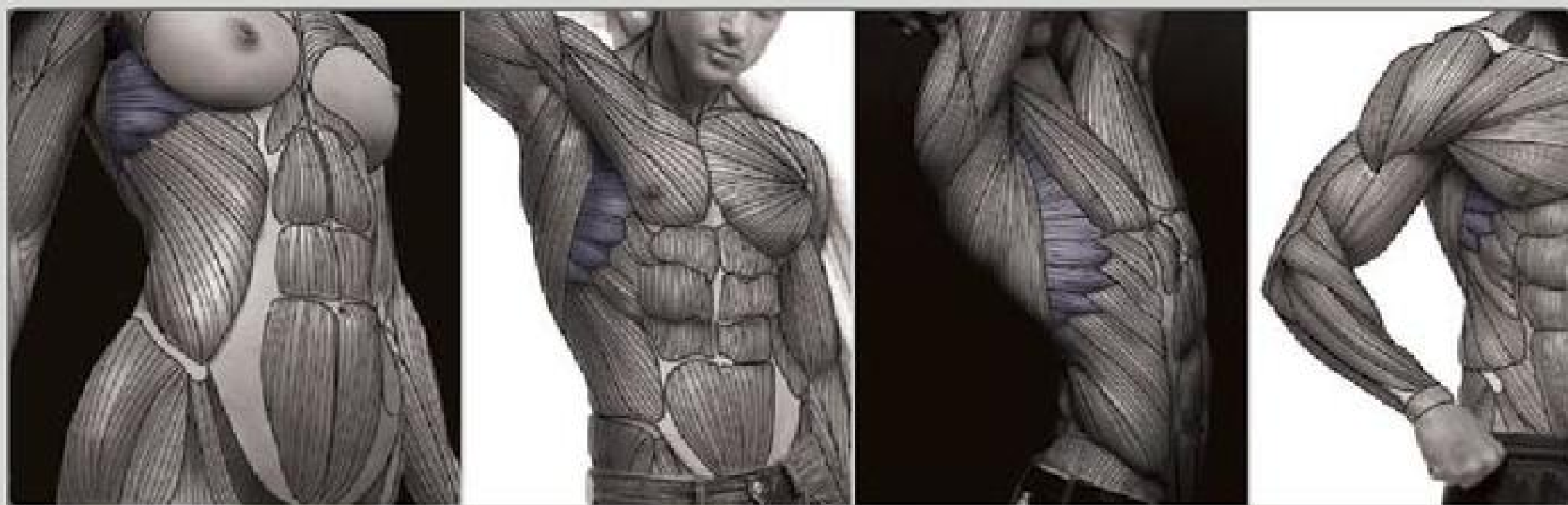

IF PERSON IS SKINNY,  
THEN **SERRATUS** IS TOO  
FLAT TO BE VISIBLE.



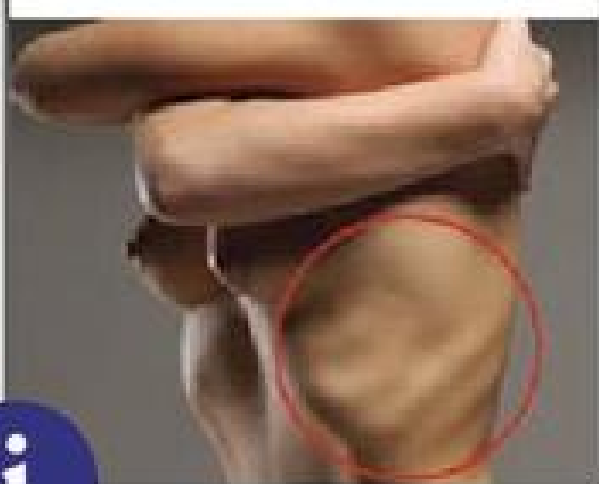

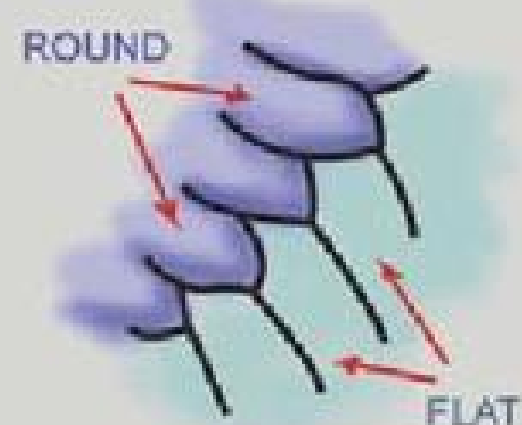

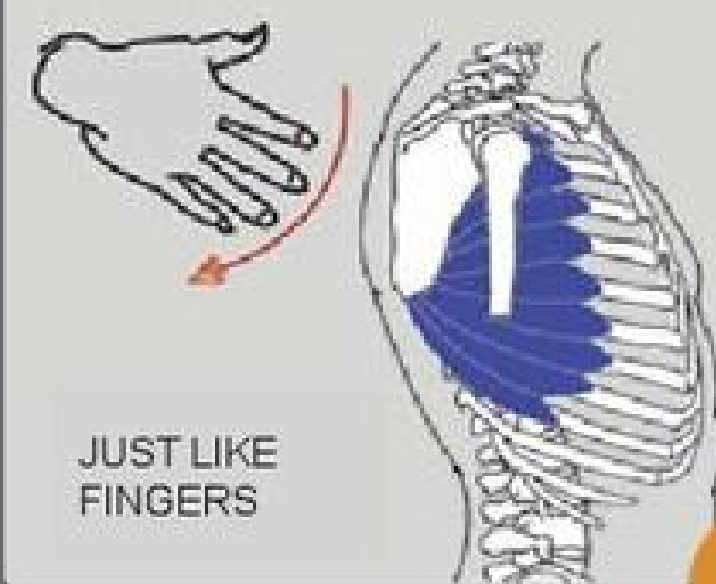

JUST LIKE  
FINGERS

## WHAT IS THIS BULGE UNDER THE SHOULDER BLADE?

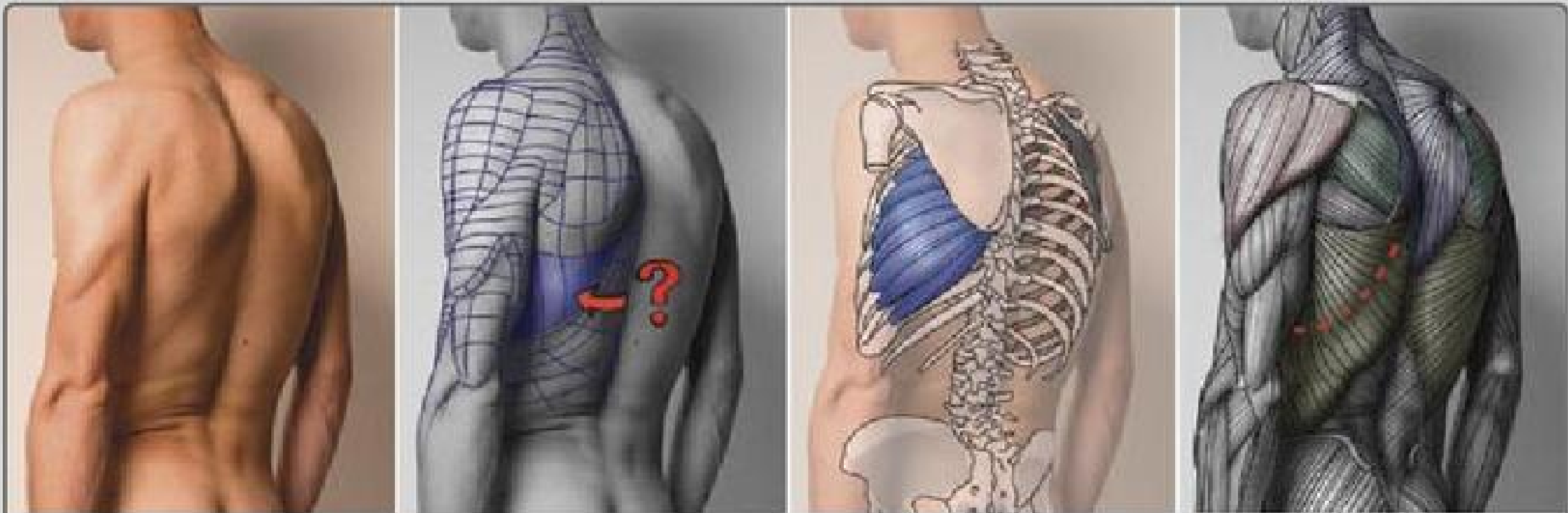

IT IS THE **SERRATUS ANTERIOR** MUSCLE, PUSHING THE **LATISSIMUS DORSI** OUTWARD FROM BENEATH.

i

**SERRATUS ANTERIOR** IS A MUSCLE THAT ORIGINATES ON THE SURFACES OF THE **1ST TO 8TH** RIBS ON THE LATERAL CHEST AND INSERTS ALONG THE ENTIRE ANTERIOR LENGTH OF THE MEDIAL BORDER OF THE SCAPULA.

1/4 AND SIDE VIEW



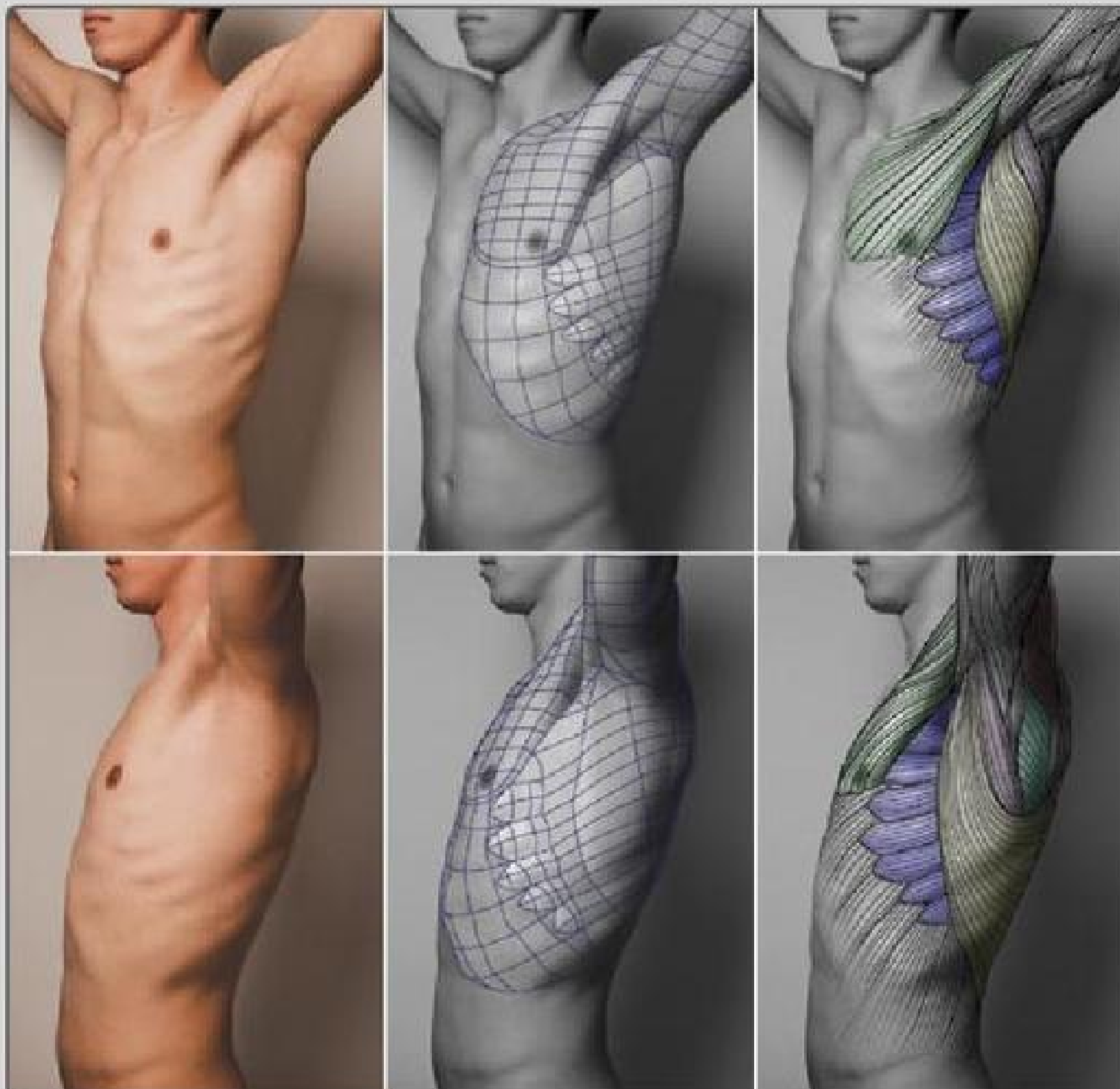

## BROADEST MUSCLE OF THE BACK (LATISSIMUS DORSI – LD)

i



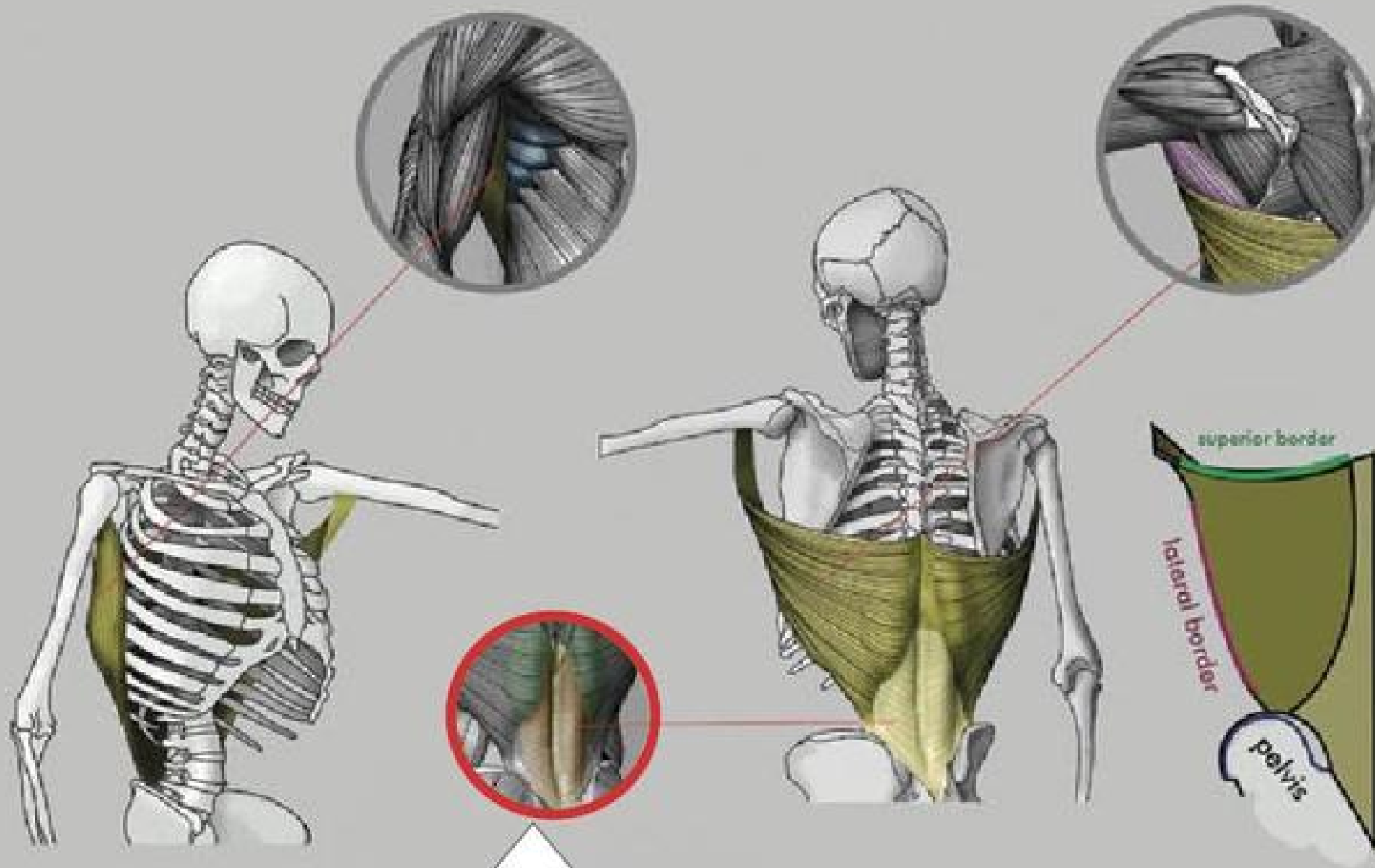

**NOTE:** THESE TWO SAUSAGES ARE NOT LD. THESE SHAPES ARE CREATED BY THE **ERECTOR SPINAE** PUSHING UP THE LD FROM BELOW.



**TERES MAJOR** COVERED WITH **LATISSIMUS DORSI** CREATES THE TRIANGULAR SHAPE OF A MALE TORSO.



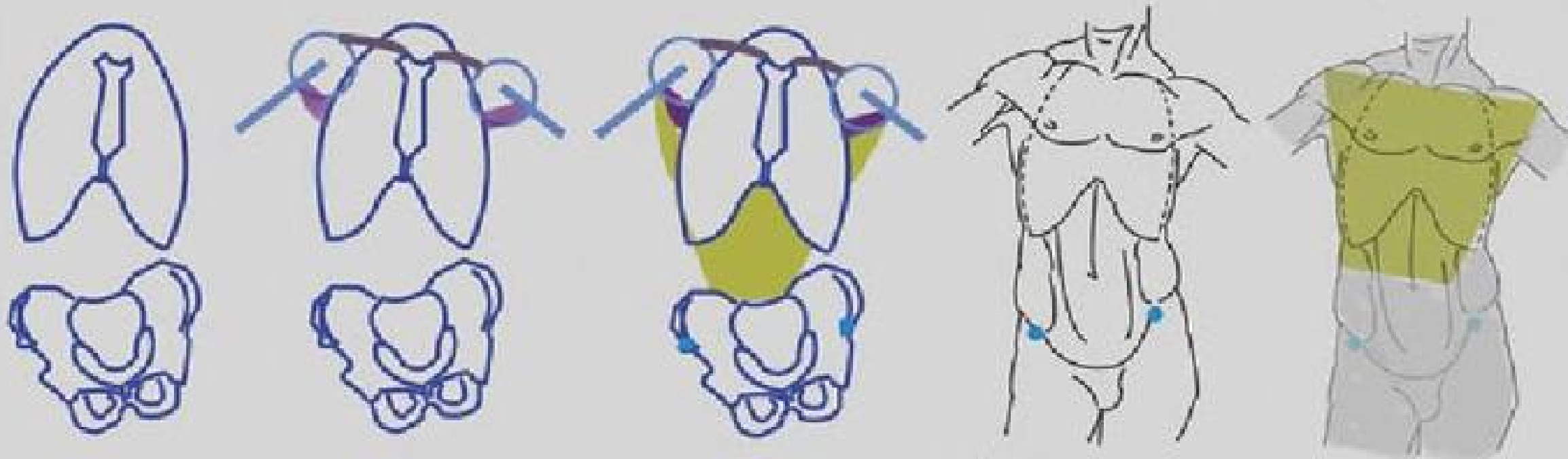

## IDENTIFY THE BROADEST MUSCLE OF THE BACK! (LATISSIMUS DORSI)





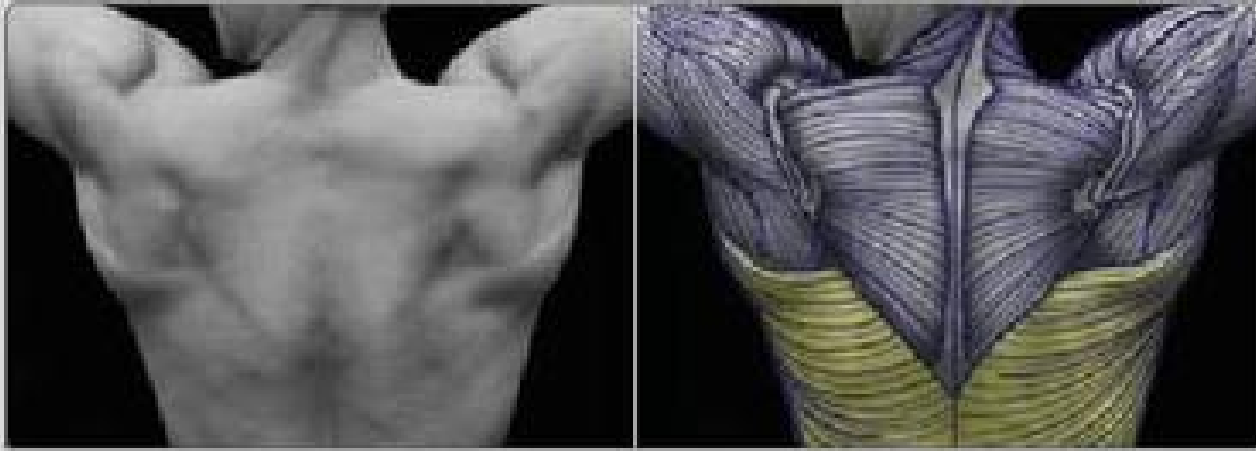

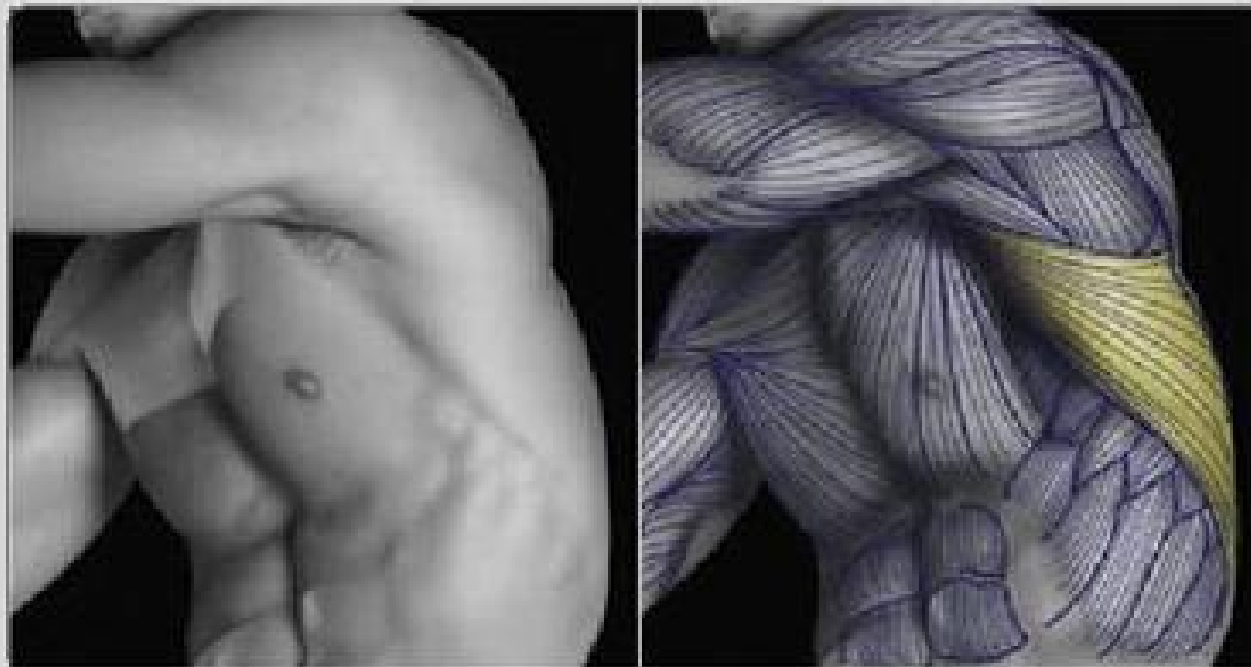

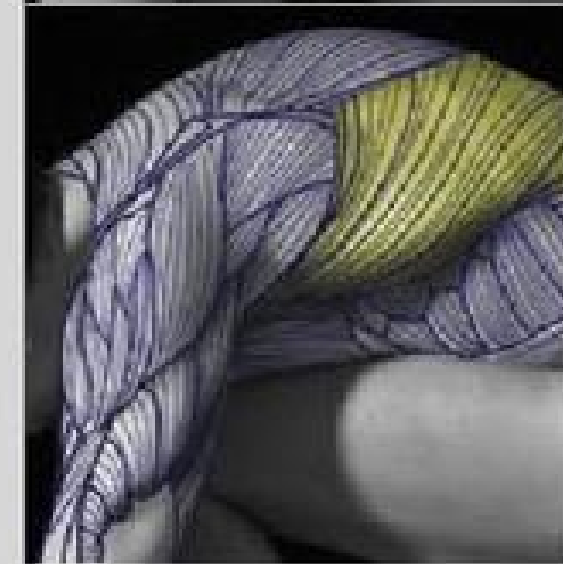

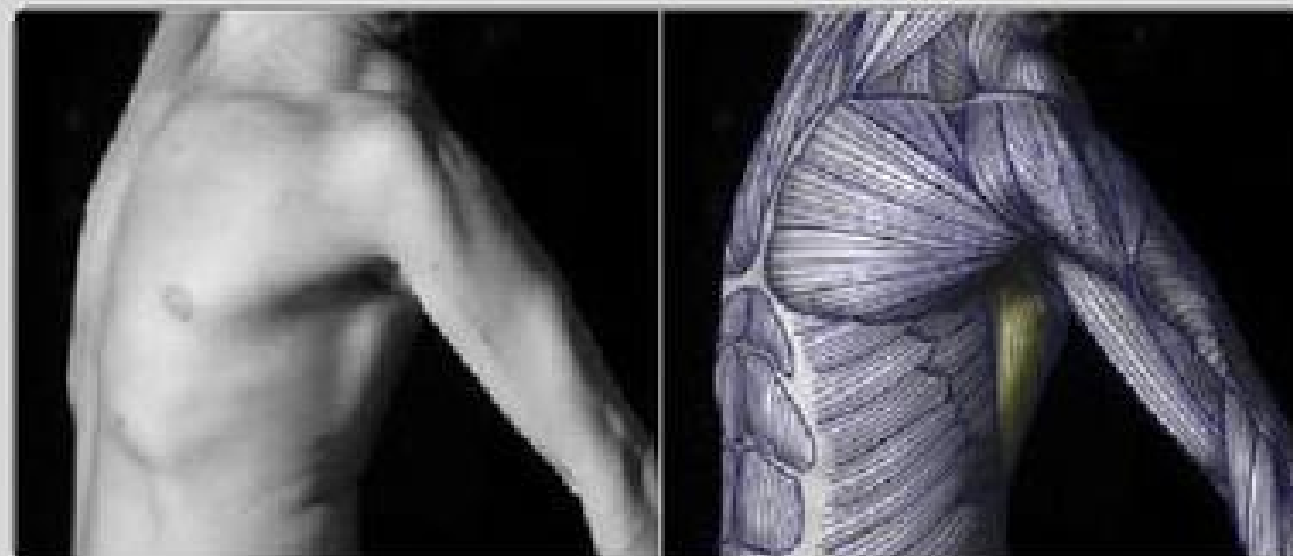

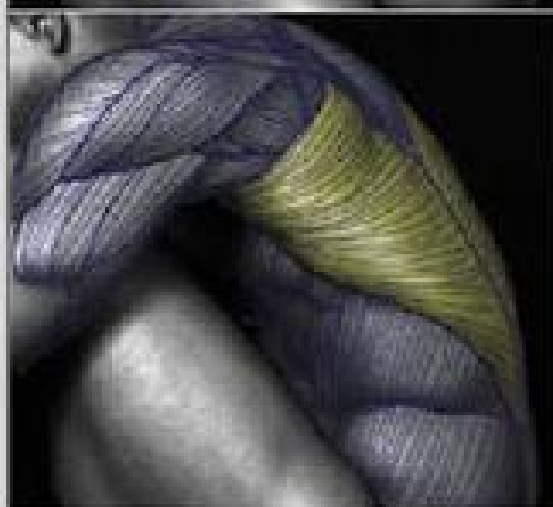

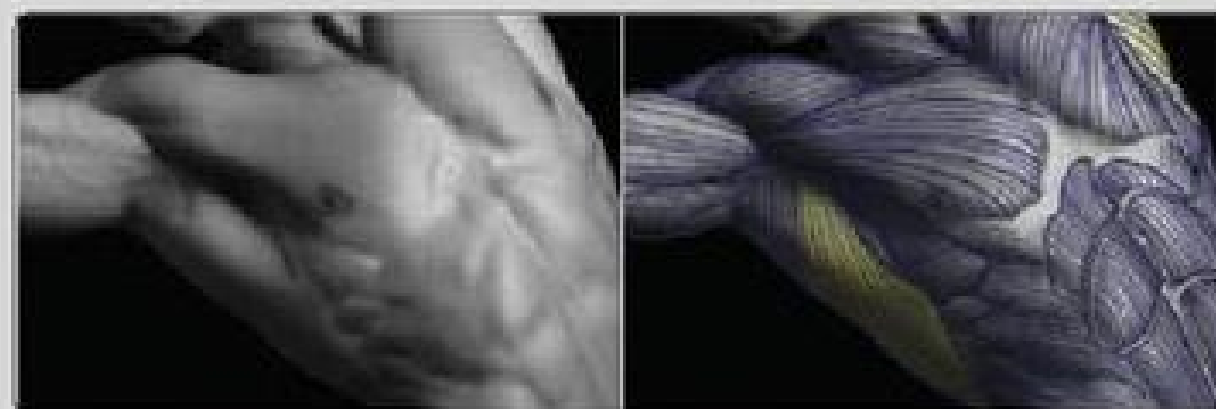

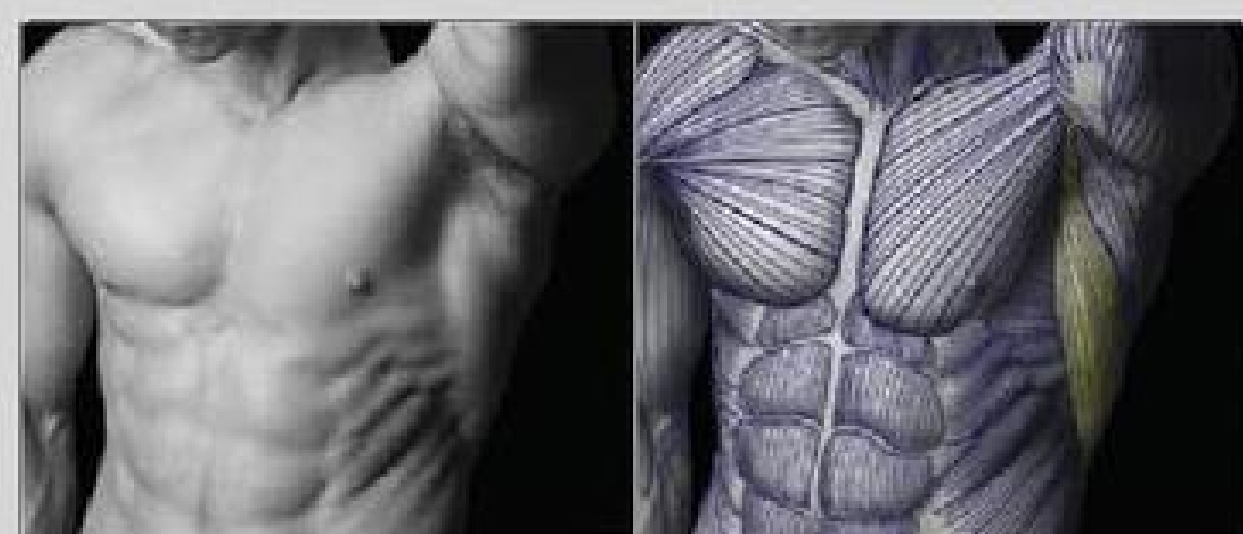

## GREAT ROUND MUSCLE (TERES MAJOR TMA), LITTLE ROUND MUSCLE (TERES MINOR TMI) AND INFRASPINATUS MUSCLE (IS)

i

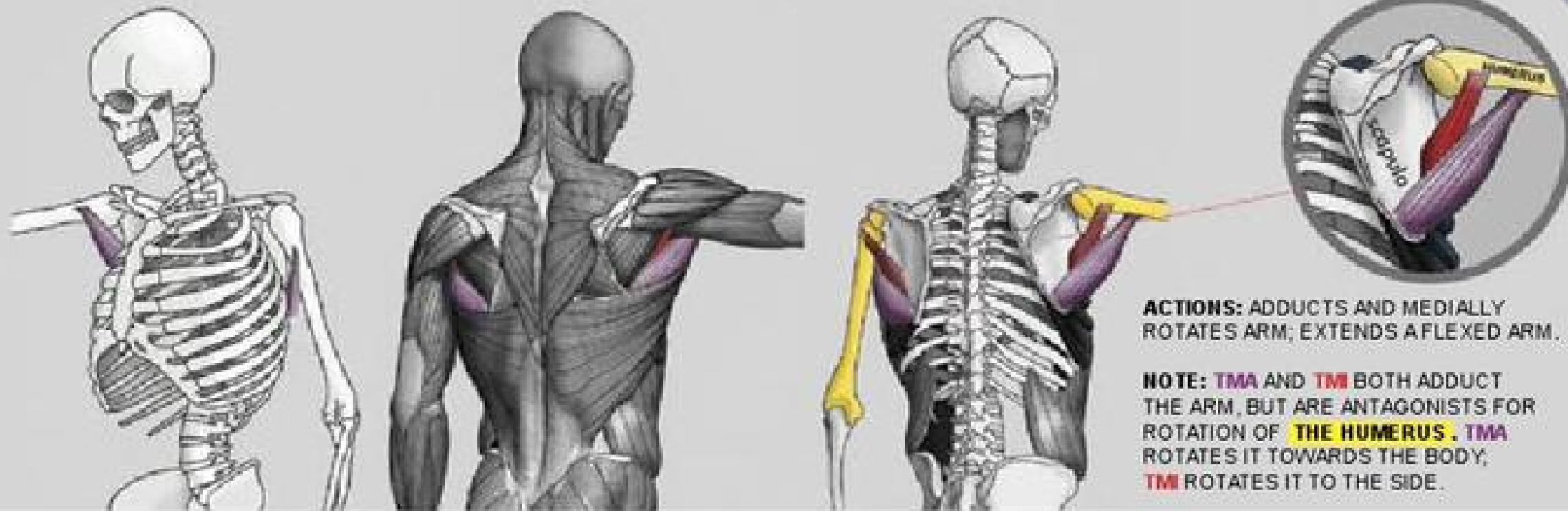

i

i



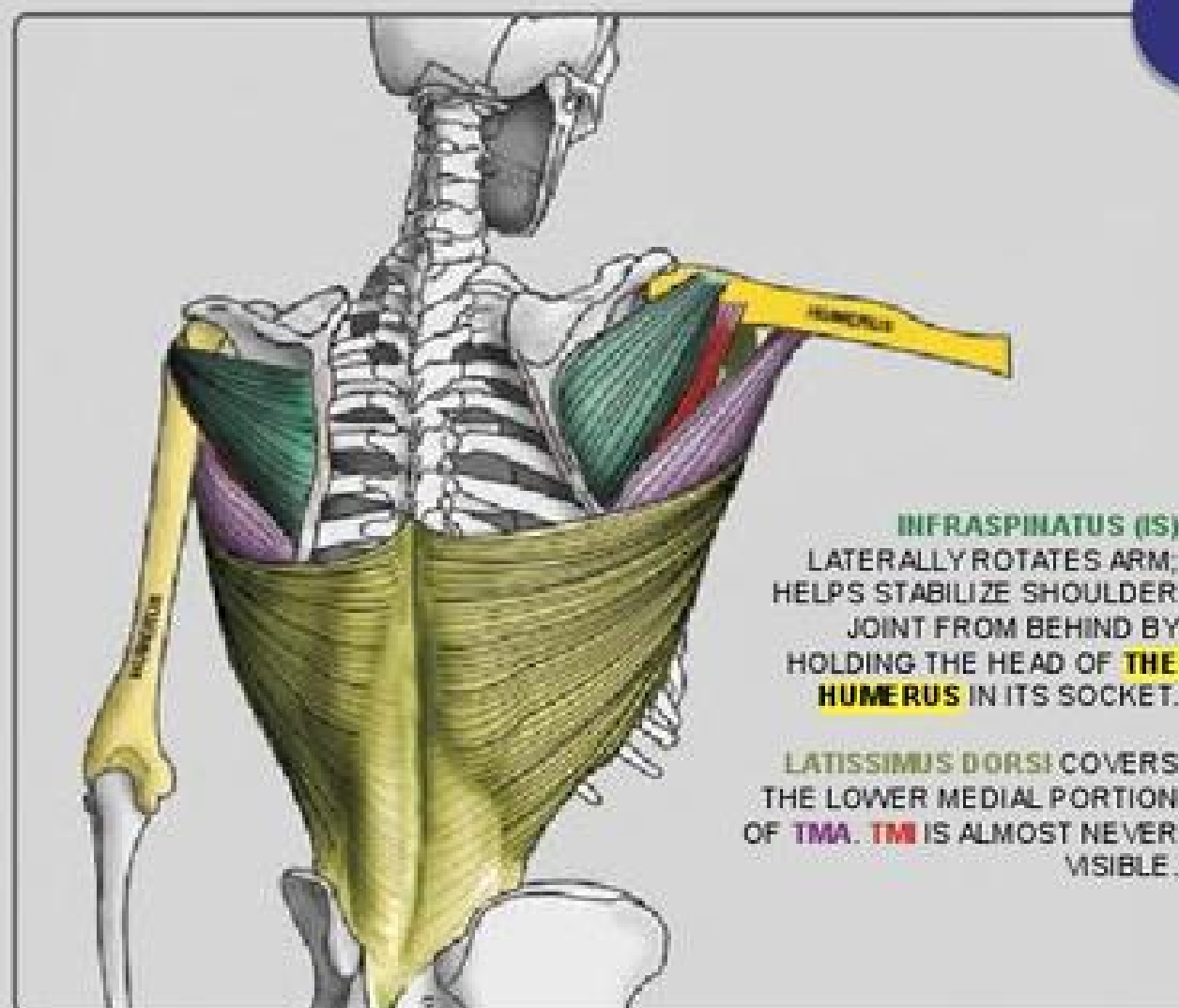

**TMI** IS ALMOST NEVER VISIBLE.

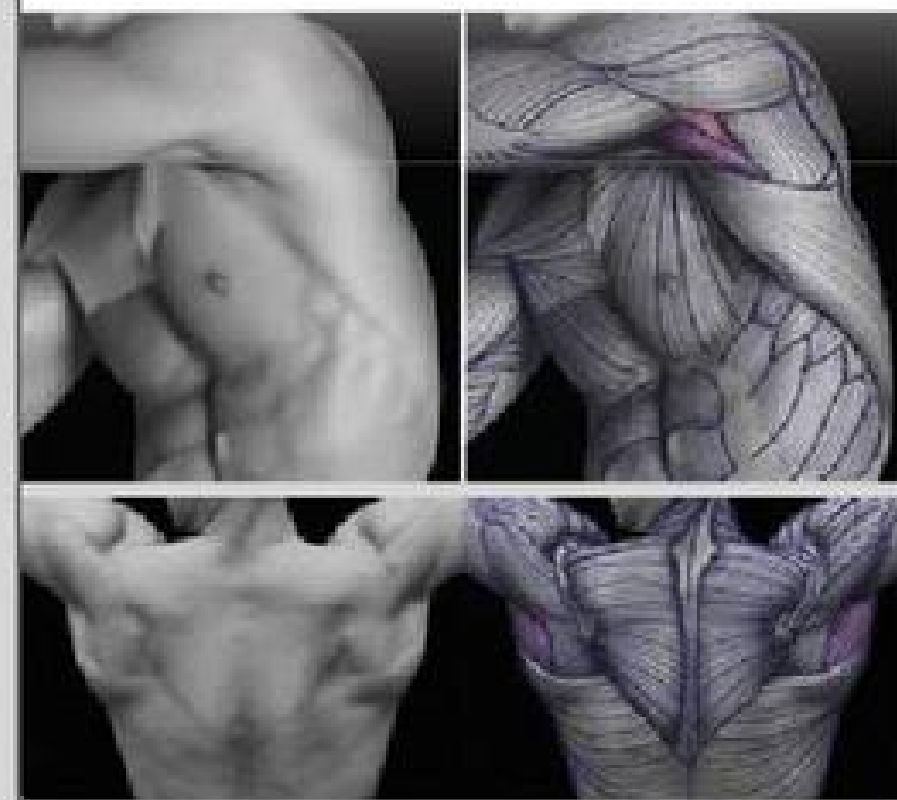

i

**GREAT ROUND MUSCLE (TERES MAJOR)** BECOMES PRONOUNCED WHEN ARMS ARE HELD BEHIND THE TORSO.



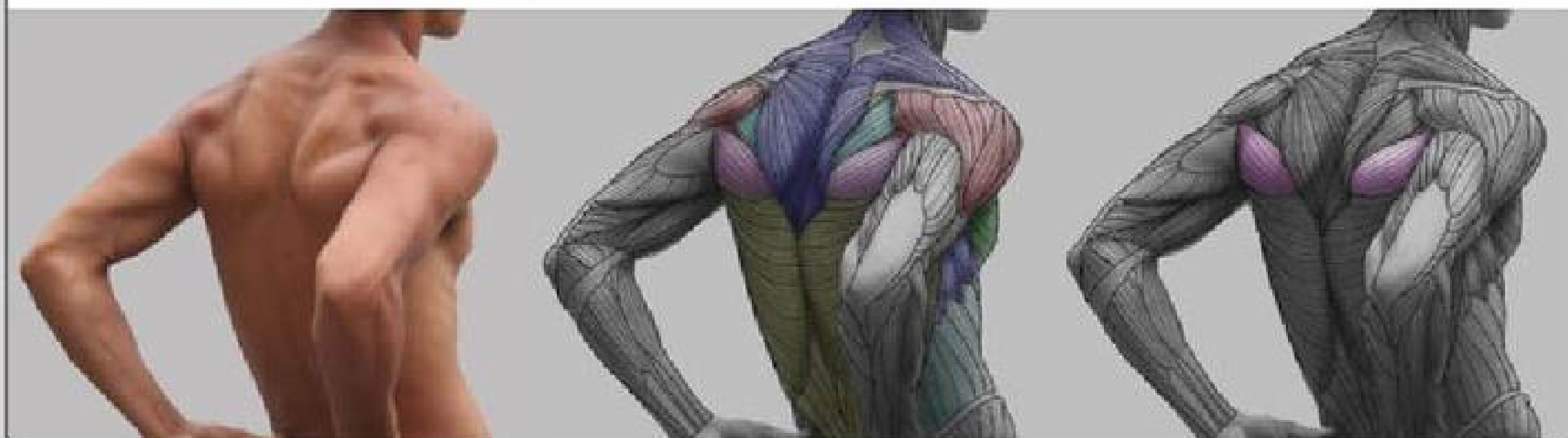

## ABDOMINAL EXTERNAL OBLIQUE MUSCLE (EO)



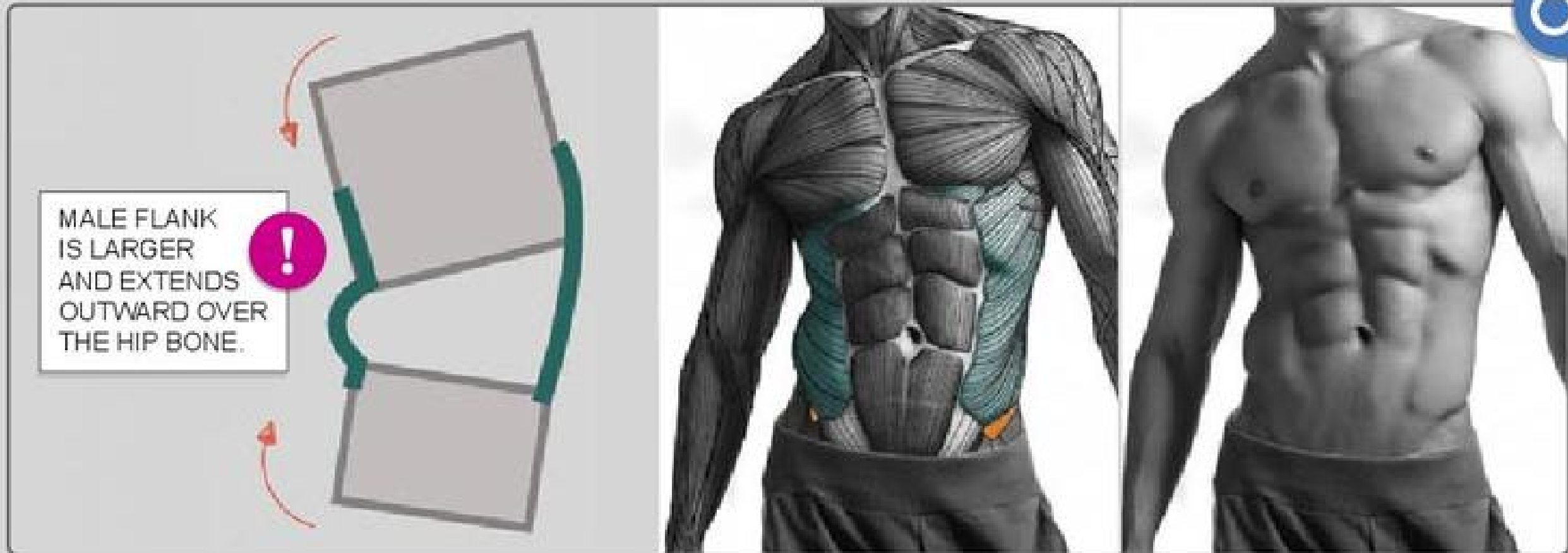

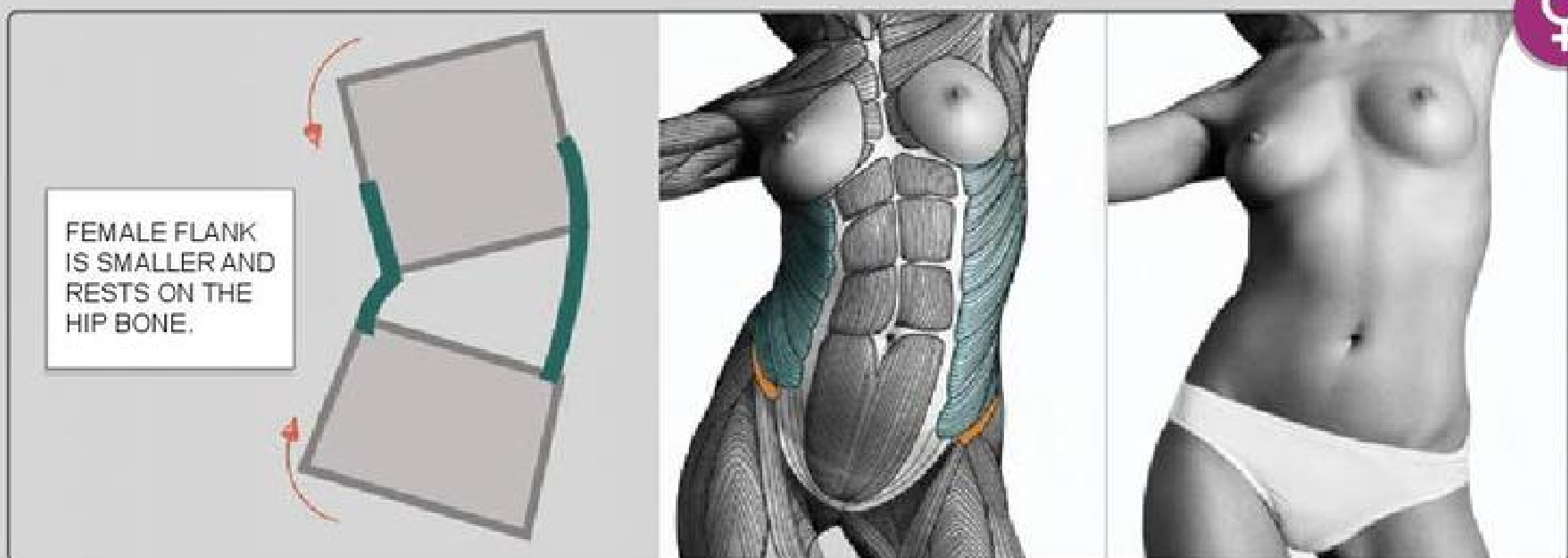

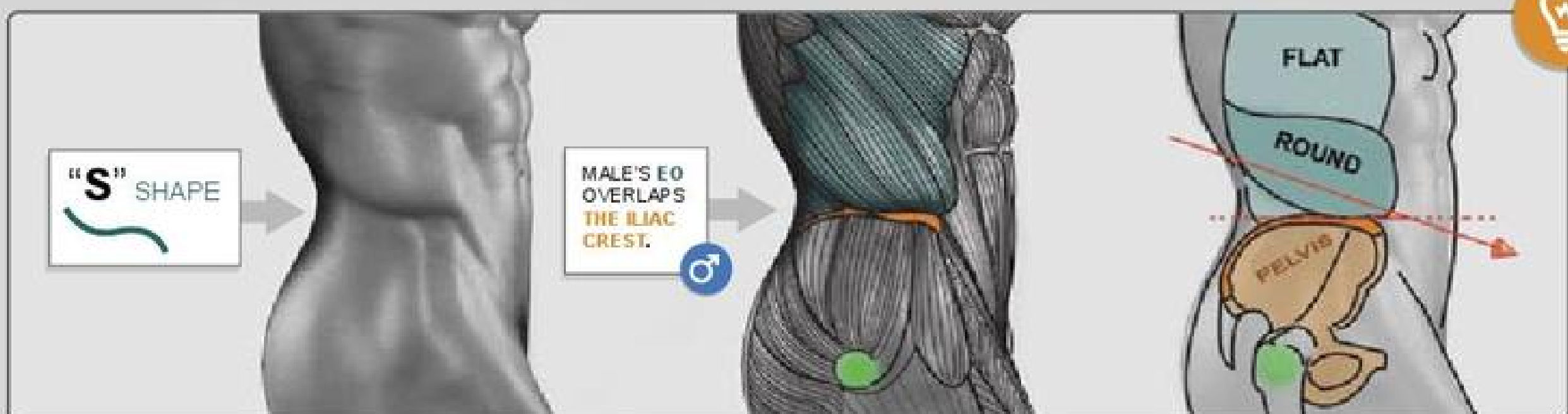

## MALE AND FEMALE HIPs



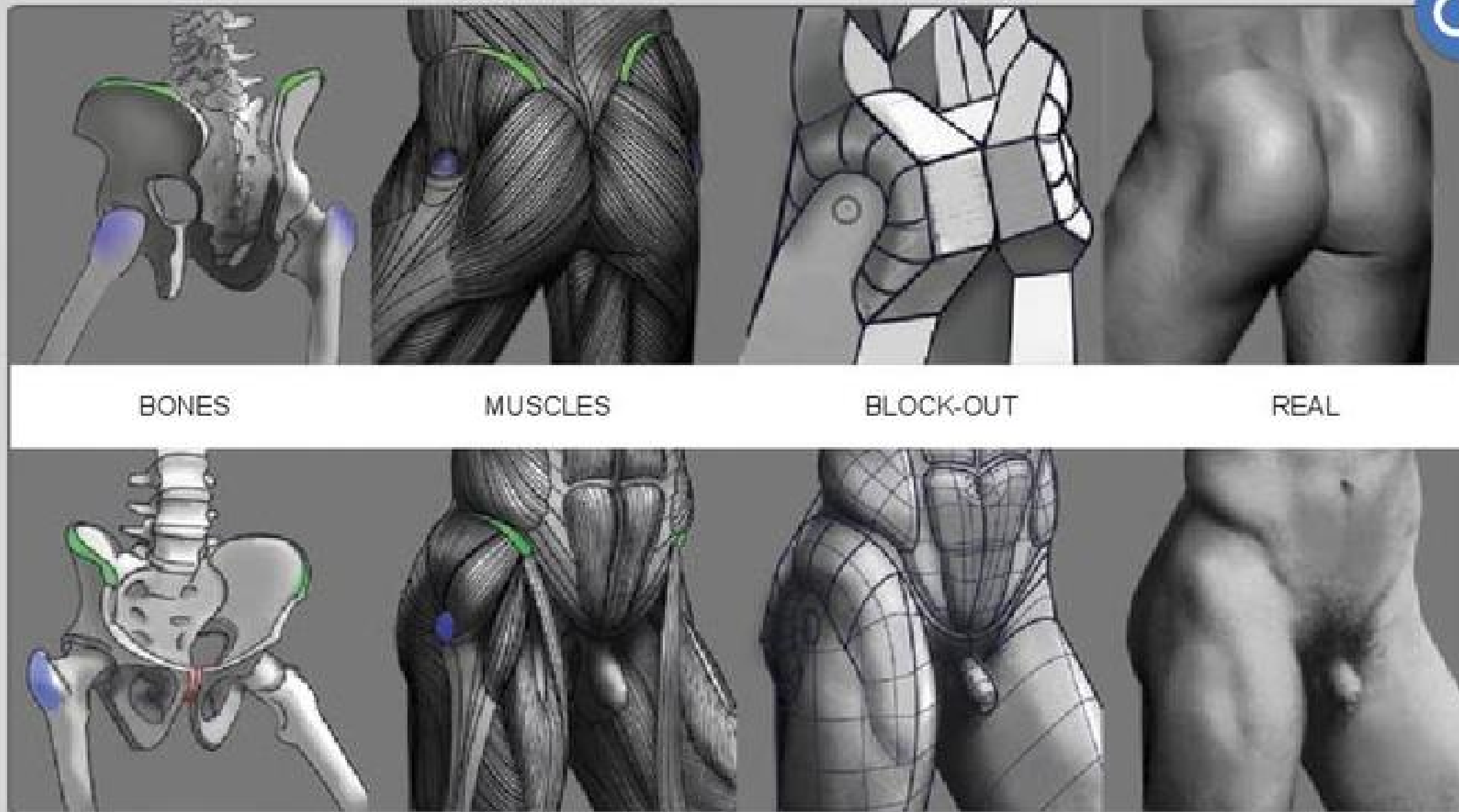

BONES

MUSCLES

BLOCK-OUT

REAL



GREATER TROCHANTER



ILIAC CREST



PUBIC SYMPHYSIS



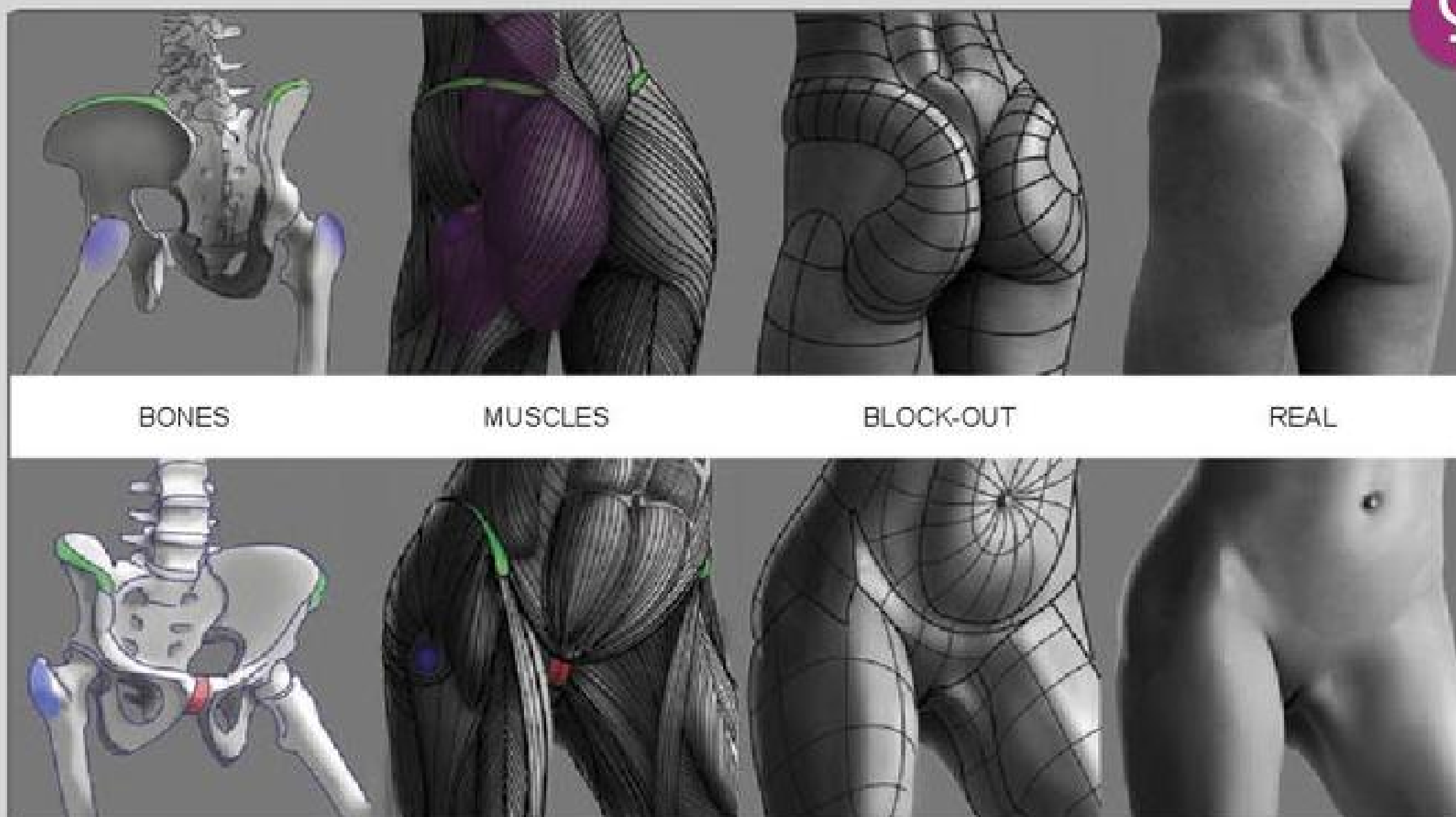

BONES

MUSCLES

BLOCK-OUT

REAL

SUBCUTANEOUS **FAT PADS** UNDER THE SKIN GIVE FEMALE HIPs THEIR CURVY SHAPE.

## ALL ABOUT “BACKSIDES”



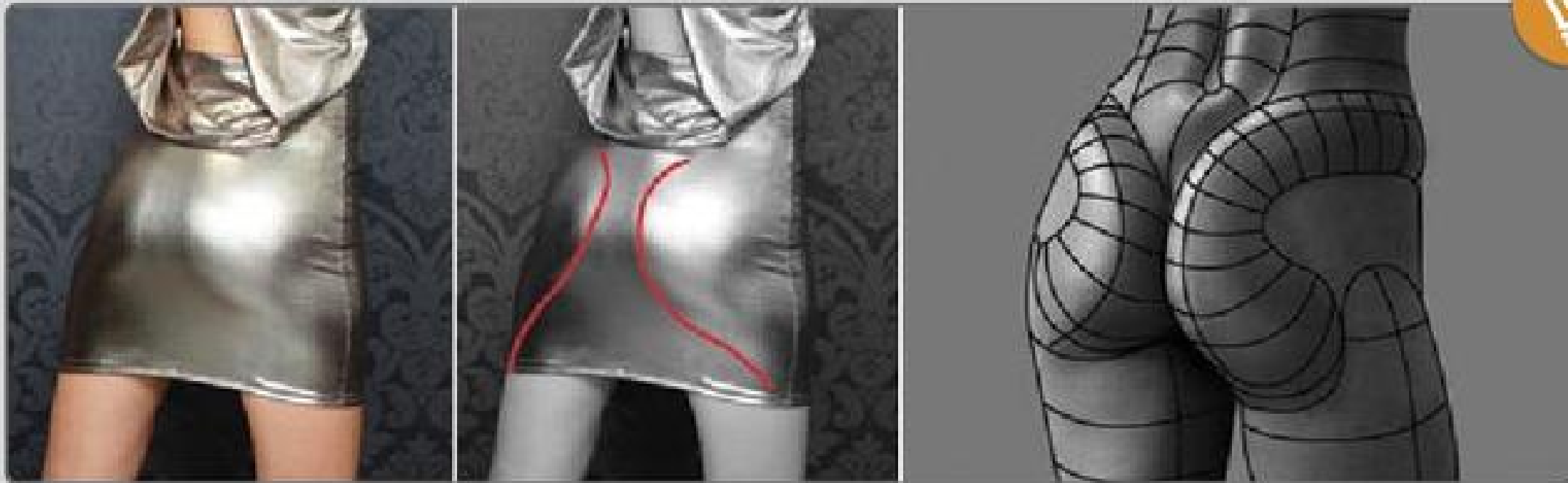

THE “RHOMBUS OF MICHAELIS” IS A FAT PAD THAT IS SOMETIMES VISIBLE ON THE LOWER BACK OF FEMALES.

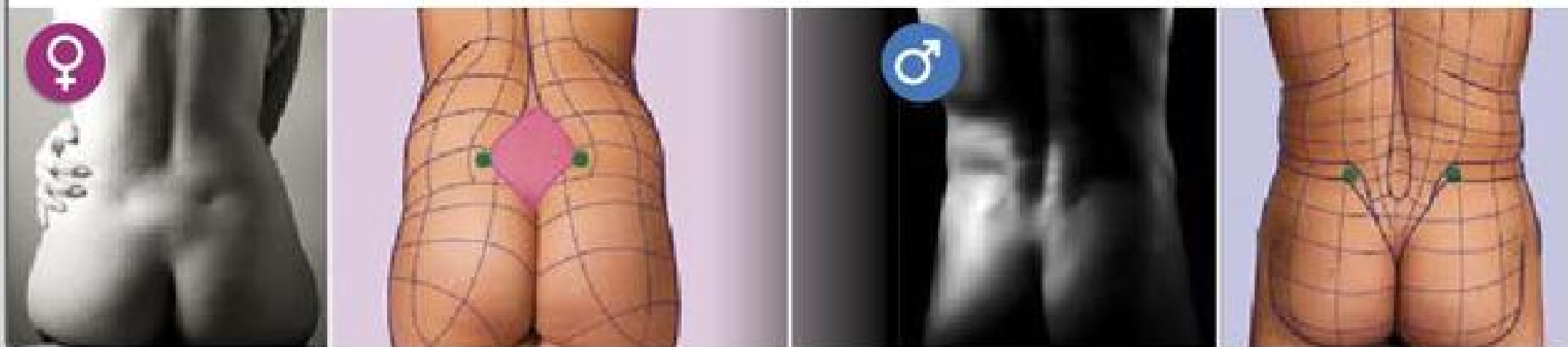

HORIZONTAL CROSS SECTIONS OF MALE AND FEMALE PELVIS.

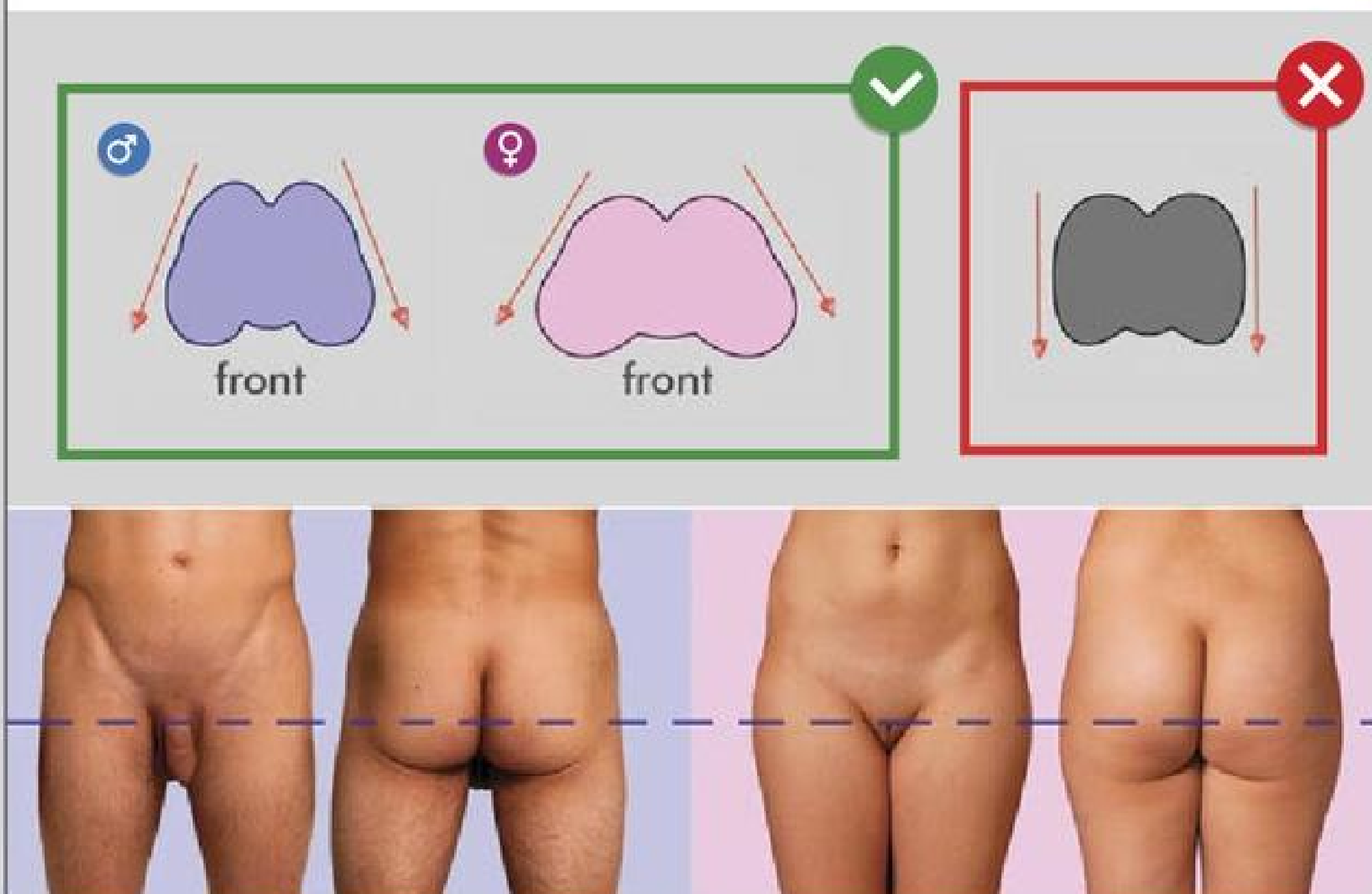

## MALE SUBCUTANEOUS FAT PADS

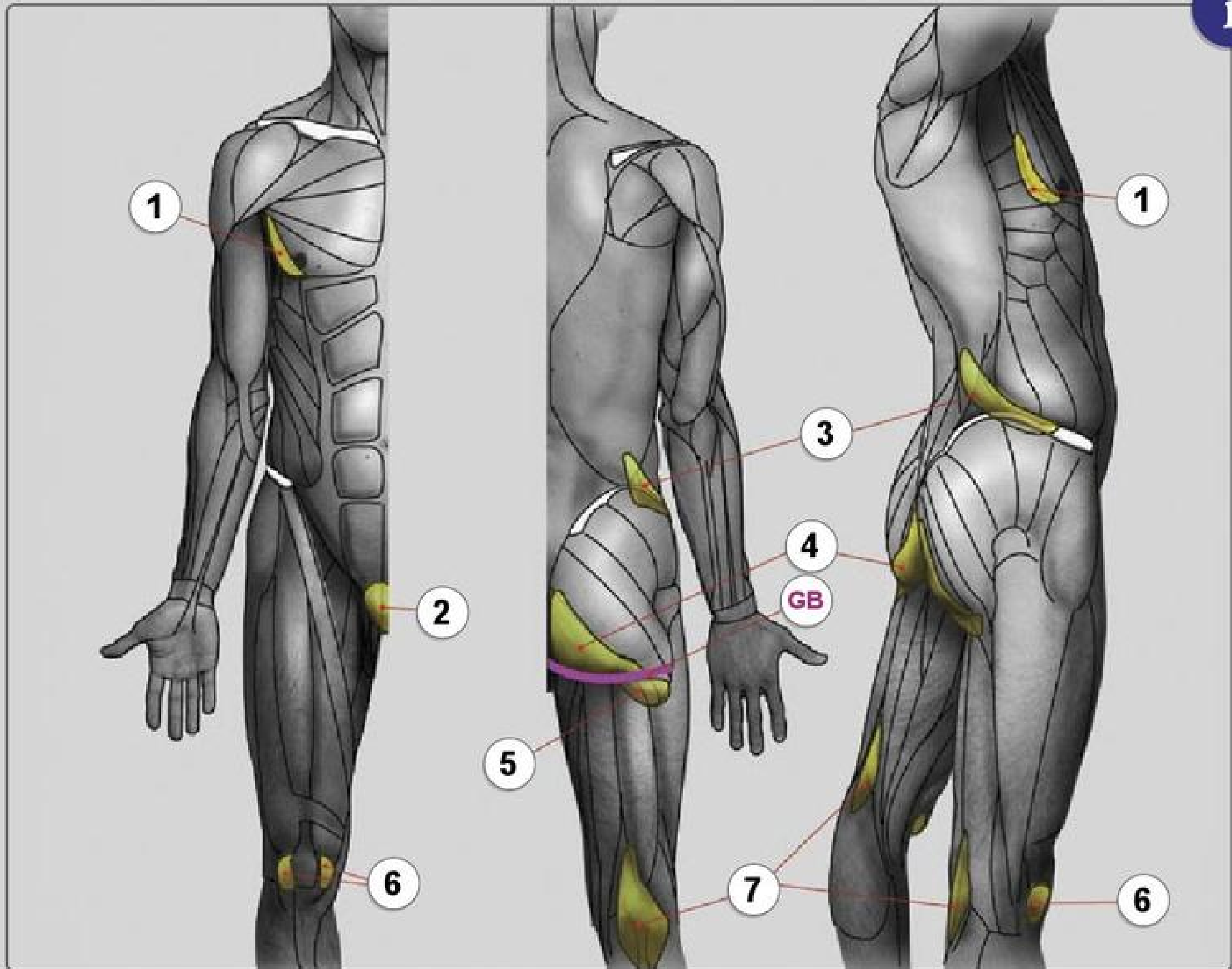

- |                    |                                  |                                                                                      |
|--------------------|----------------------------------|--------------------------------------------------------------------------------------|
| 1 PECTORAL FAT PAD | 4 LATERAL GLUTEAL FAT PAD        | 7 POPLITEAL FAT PAD                                                                  |
| 2 PUBIC FAT PAD    | 5 INFERIOR GLUTEAL FAT EXTENSION | GB GLUTEAL BAND – CREATES SKIN FOLD. WHEN THE THIGH FLEXES, GLUTEAL FOLD DISAPPEARS. |
| 3 FLANK FAT PAD    | 6 INFRAPATELLAR FAT PAD          |                                                                                      |

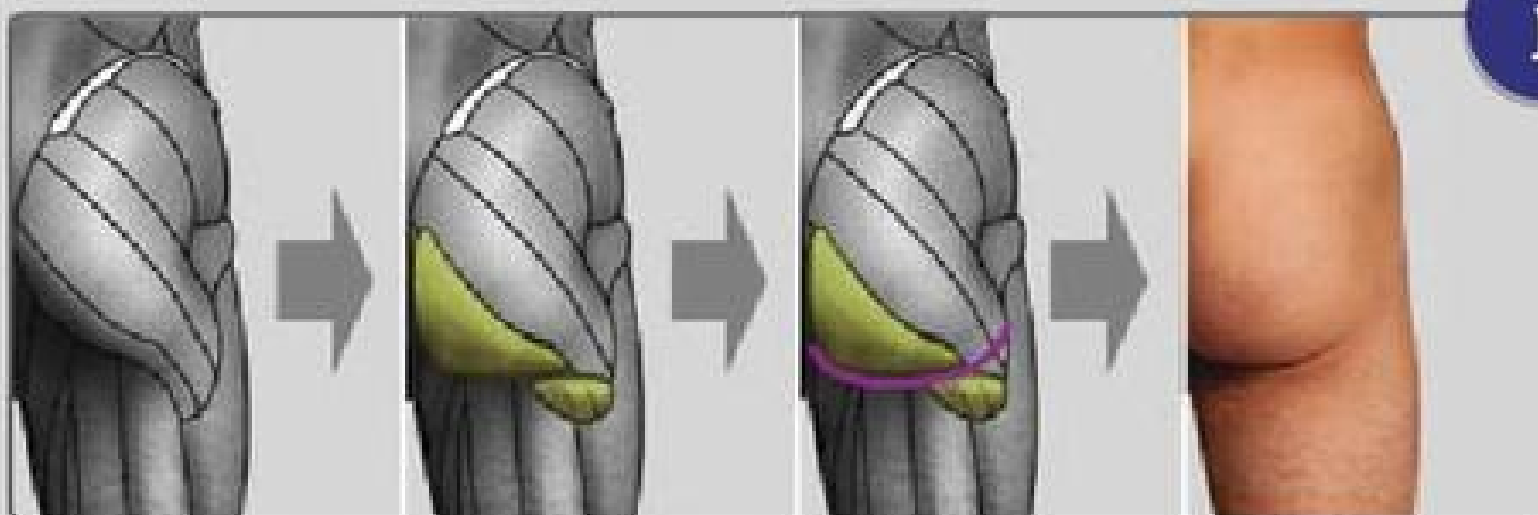

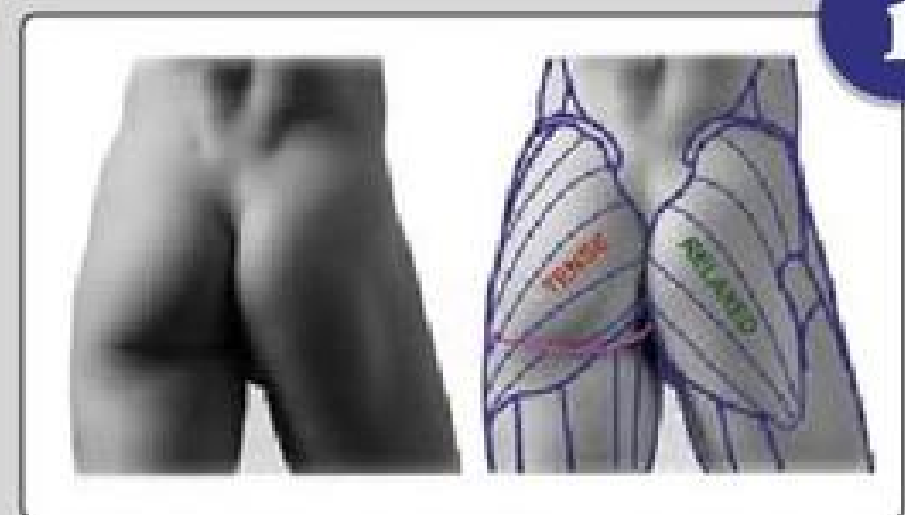

## FEMALE SUBCUTANEOUS FAT PADS (FRONT VIEW)

i

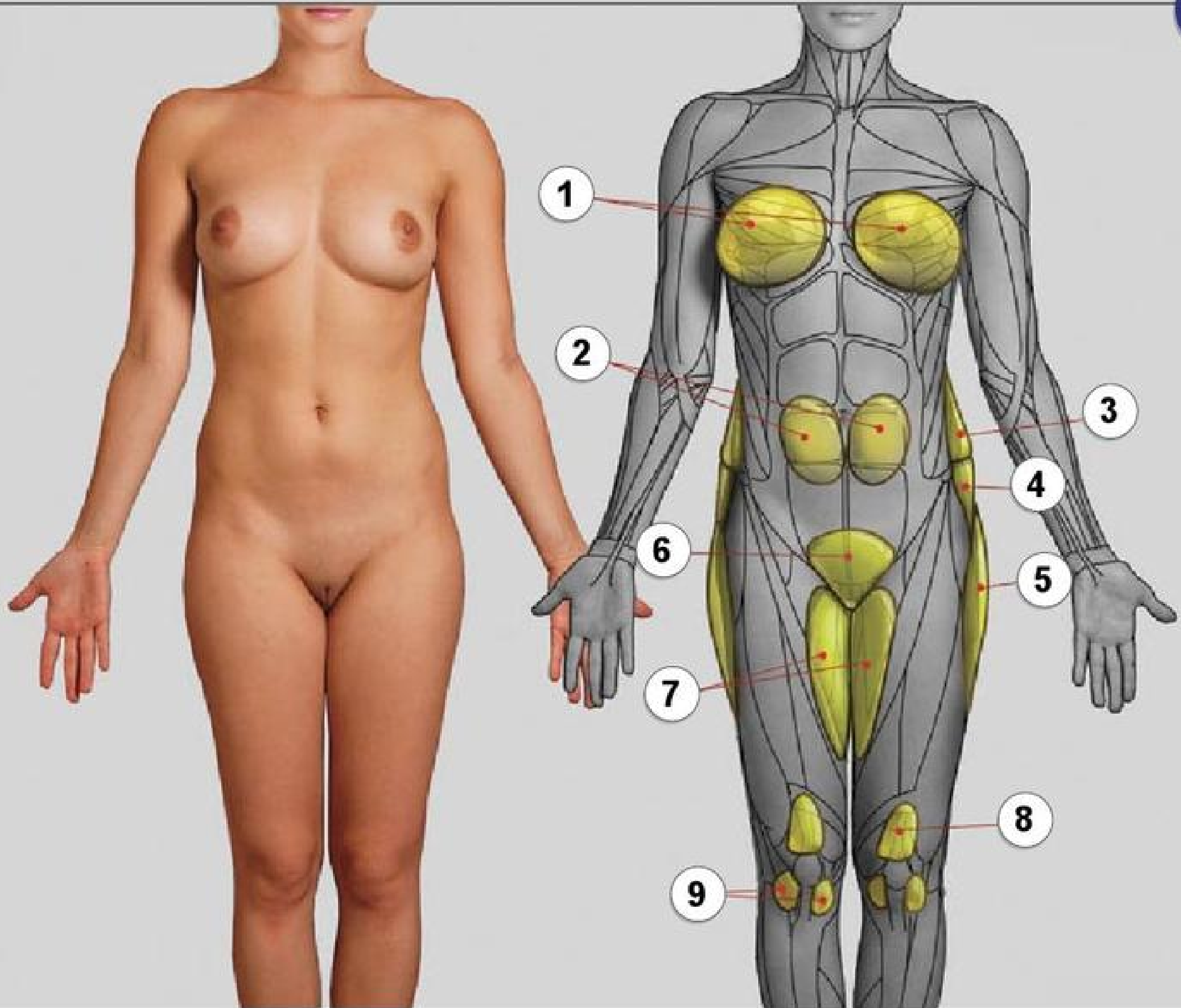

- |                          |                           |                                |
|--------------------------|---------------------------|--------------------------------|
| 1 BREAST FAT             | 4 LATERAL GLUTEAL FAT PAD | 6 PUBIC FAT PAD                |
| 2 ABDOMINAL WALL FAT PAD | 5 OUTER THIGH FAT PAD     | 7 INNER THIGH FAT PAD          |
| 3 FLANK FAT PAD          |                           | 8 LOWER ANTERIOR THIGH FAT PAD |
|                          |                           | 9 INFRAPATELLAR FAT PAD        |



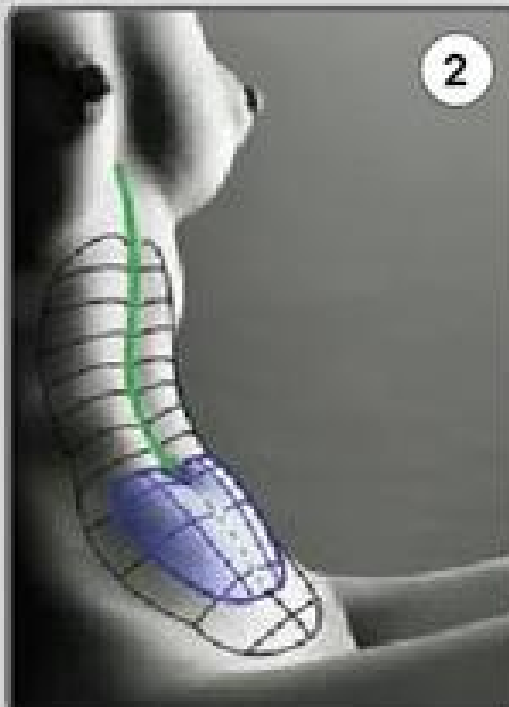

2

AS ABDOMINAL WALL FAT PADS (AWFP) GET LARGER, THAT PART OF THE LINEA ALBA WHICH CONTINUES UNDER THE NAVEL, WILL BE LESS PRONOUNCED, BECAUSE ARE COVERED BY A THICKER LAYER OF FAT. WHEN THERE IS SOME EXCESS BELLY FAT, THE AWFP APPEARS "APPLE" SHAPED.



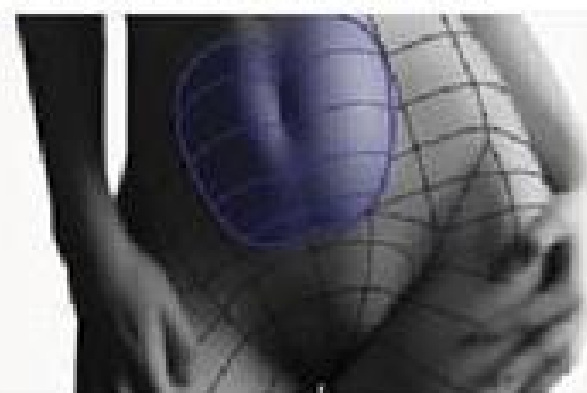

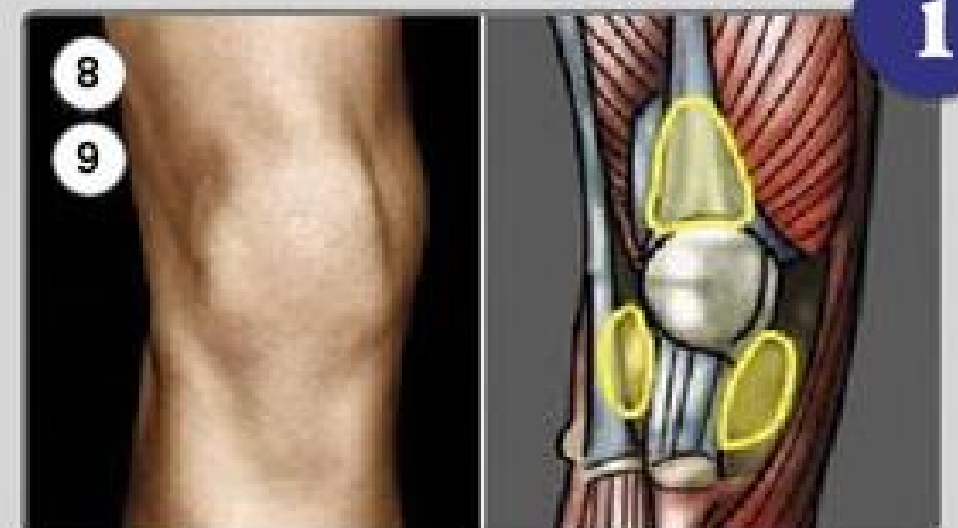

8

9

RIGHT KNEE

i

## FEMALE SUBCUTANEOUS FAT PADS (SIDE VIEW)

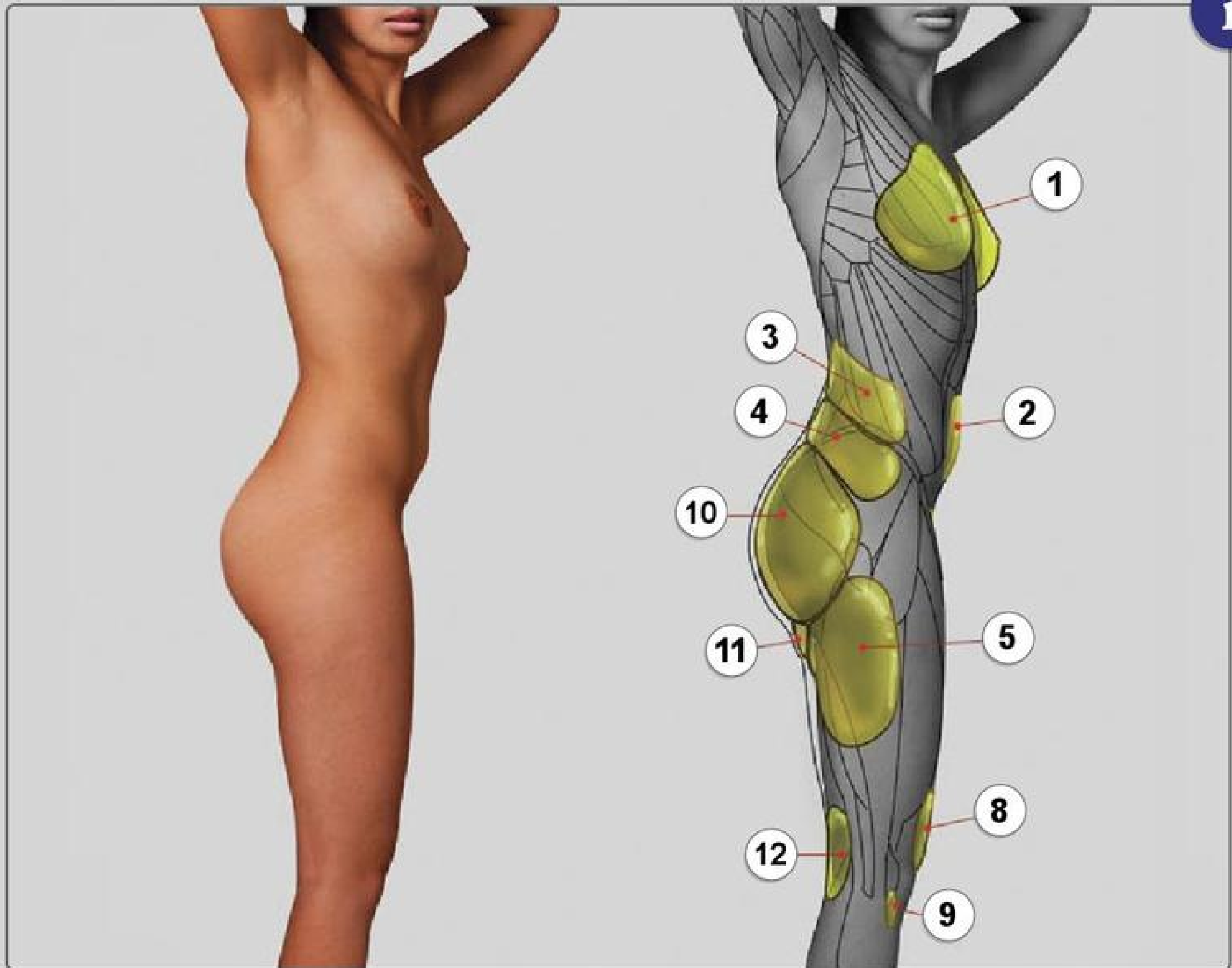

- |                           |                                |                                   |
|---------------------------|--------------------------------|-----------------------------------|
| 1 BREAST FAT              | 5 OUTER THIGH FAT PAD          | 11 INFERIOR GLUTEAL FAT EXTENSION |
| 2 ABDOMINAL FAT PAD       | 8 LOWER ANTERIOR THIGH FAT PAD |                                   |
| 3 FLANK FAT PAD           | 9 INFRAPATELLAR FAT PAD        | 12 POPLITEAL FAT PAD              |
| 4 LATERAL GLUTEAL FAT PAD | 10 POSTERIOR GLUTEAL FAT PAD   |                                   |



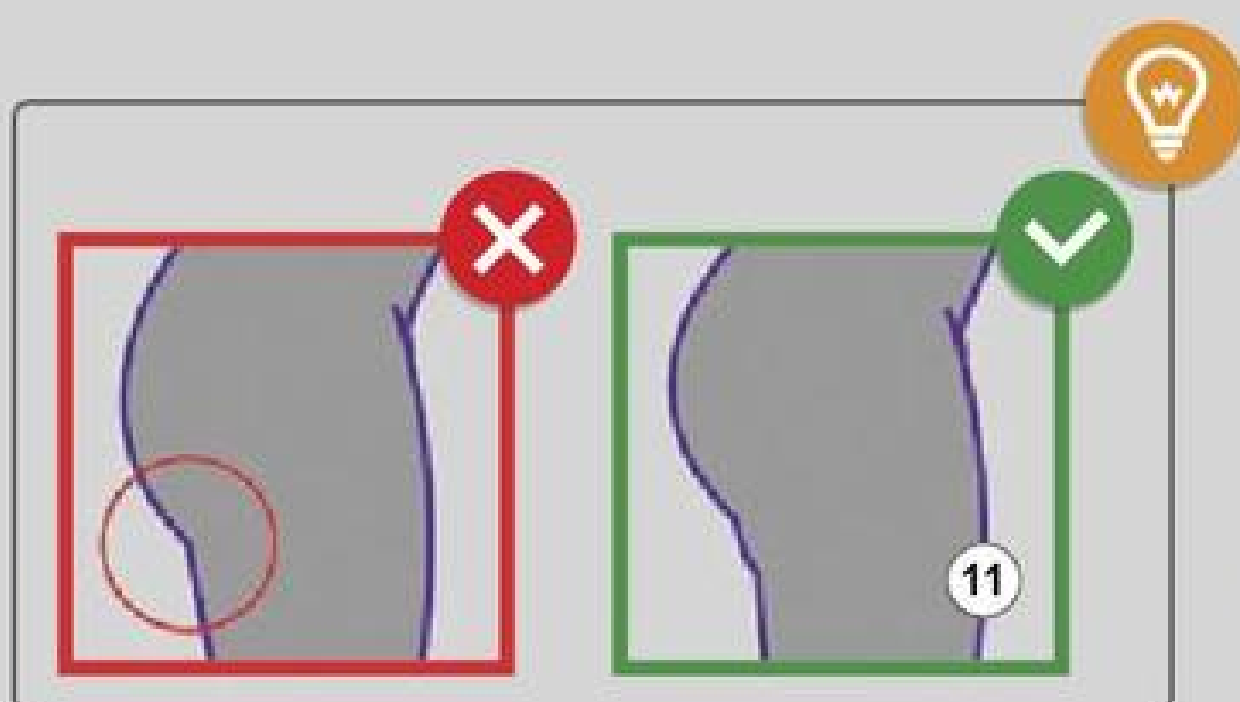

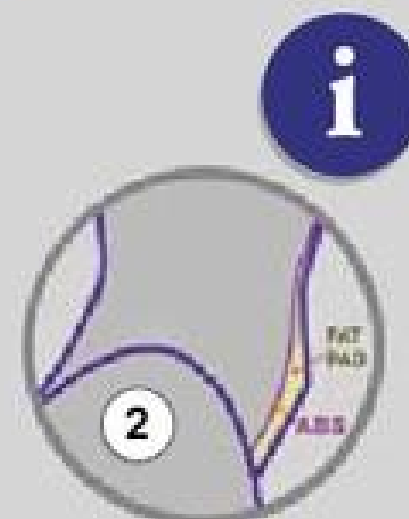

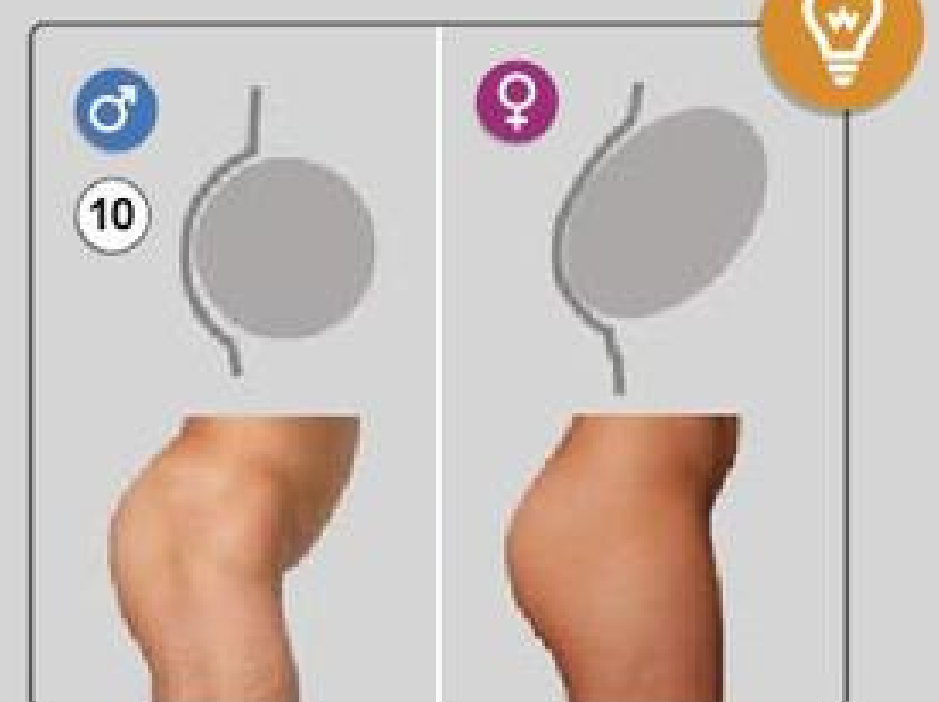

## FEMALE SUBCUTANEOUS FAT PADS (BACK VIEW)

i



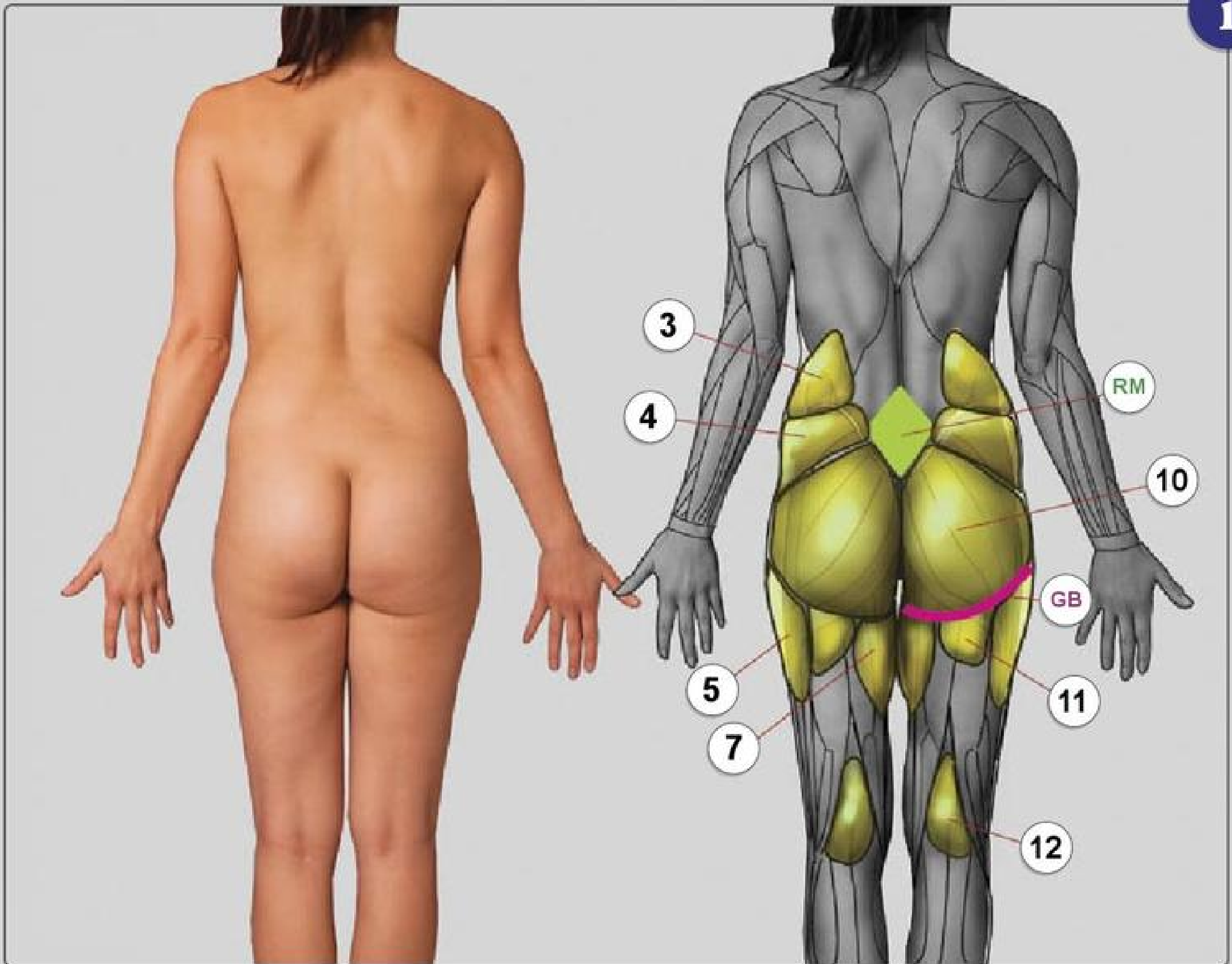

- |                           |                           |                                                                                        |
|---------------------------|---------------------------|----------------------------------------------------------------------------------------|
| 3 FLANK FAT PAD           | 5 OUTER THIGH FAT PAD     | 10 POSTERIOR GLUTEAL FAT PAD                                                           |
| 4 LATERAL GLUTEAL FAT PAD | 7 INNER THIGH FAT PAD     | 11 INFERIOR GLUTEAL FAT EXTENSION                                                      |
| 12 POPLITEAL FAT PAD      | RM "RHOMBUS OF MICHAELIS" | GB GLUTEAL BAND – CREATES SKIN FOLD. WHEN THE THIGH IS FLEXED, GLUTEAL FOLD DISAPPEARS |

FEMALES HAVE MORE AND MUCH THICKER SUBCUTANEOUS FAT PADS THAN MALES. THIS IS WHY "TYPICAL FEMALE CURVES" APPEAR.



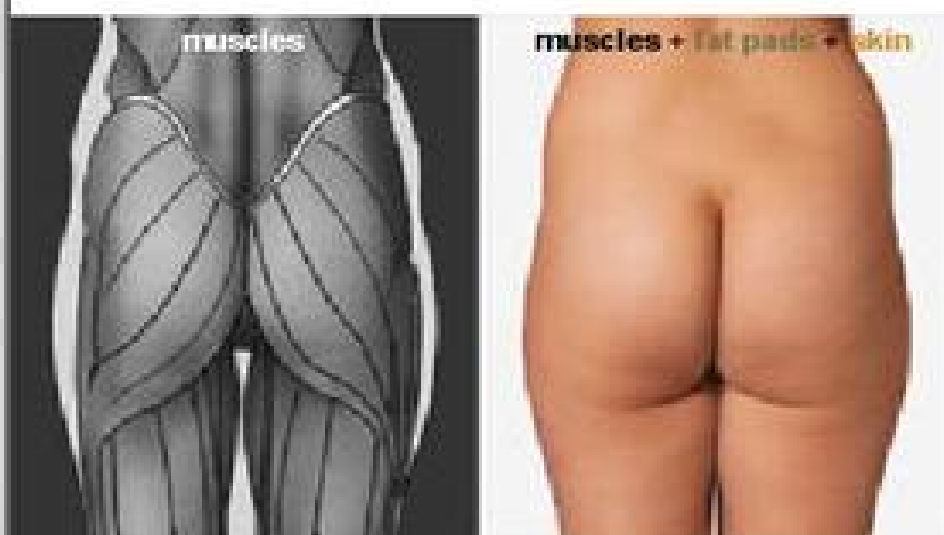

WHEN THE LEG IS STRAIGHT, POPLITEAL FAT PAD POPS OUT!

EXTREMELY FATLESS (DRY) BODY CASE.



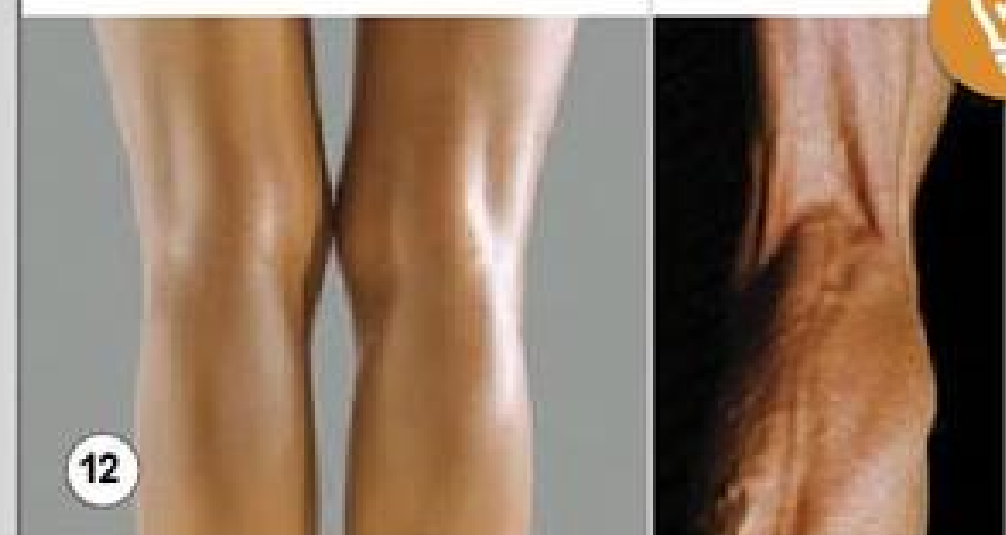

## PROPORTIONAL CHANGES OF AN OBESE MALE: 7.5 HEAD UNITS

i



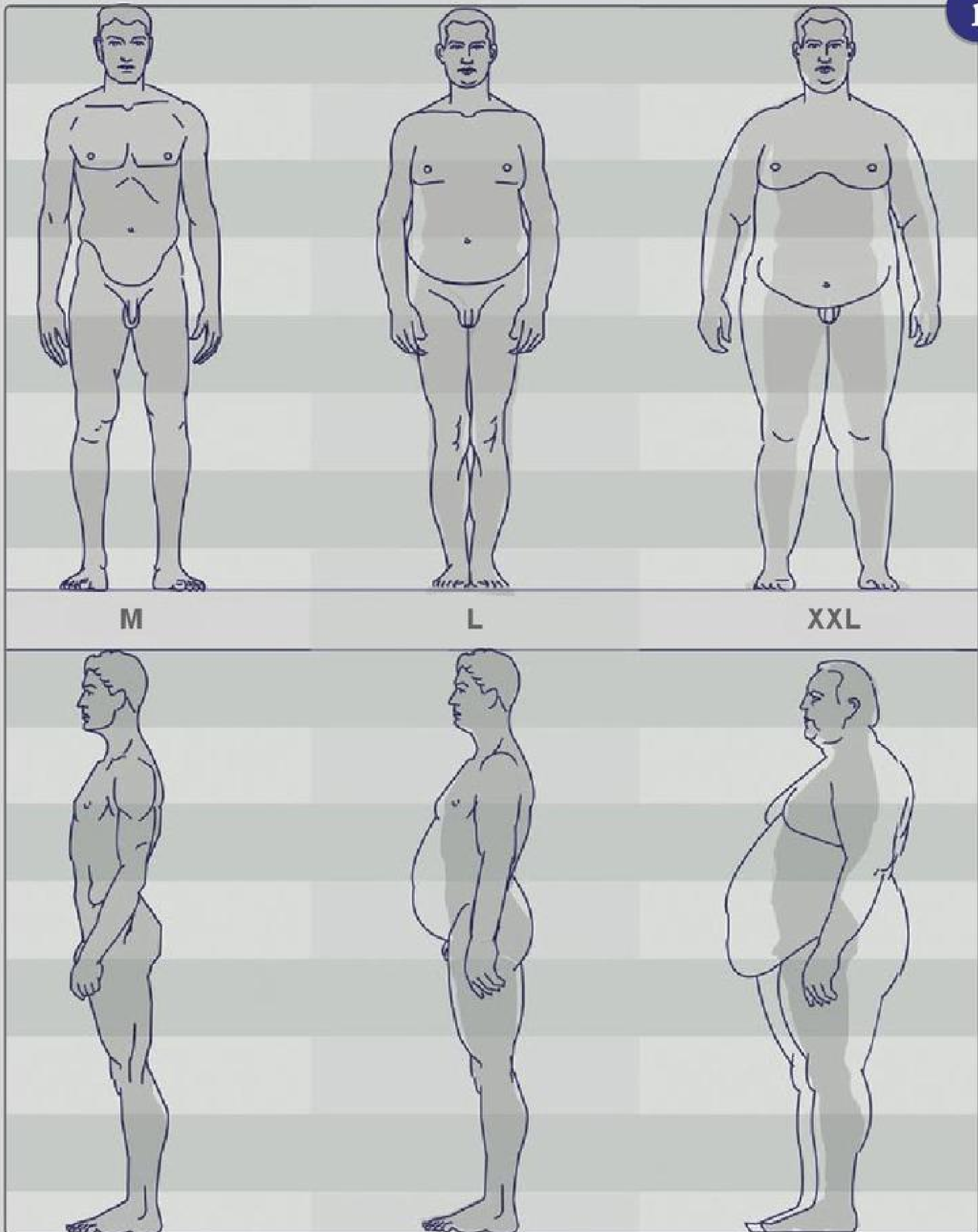

## PROPORTIONAL CHANGES OF AN OBESE FEMALE: 7.5 HEAD UNITS



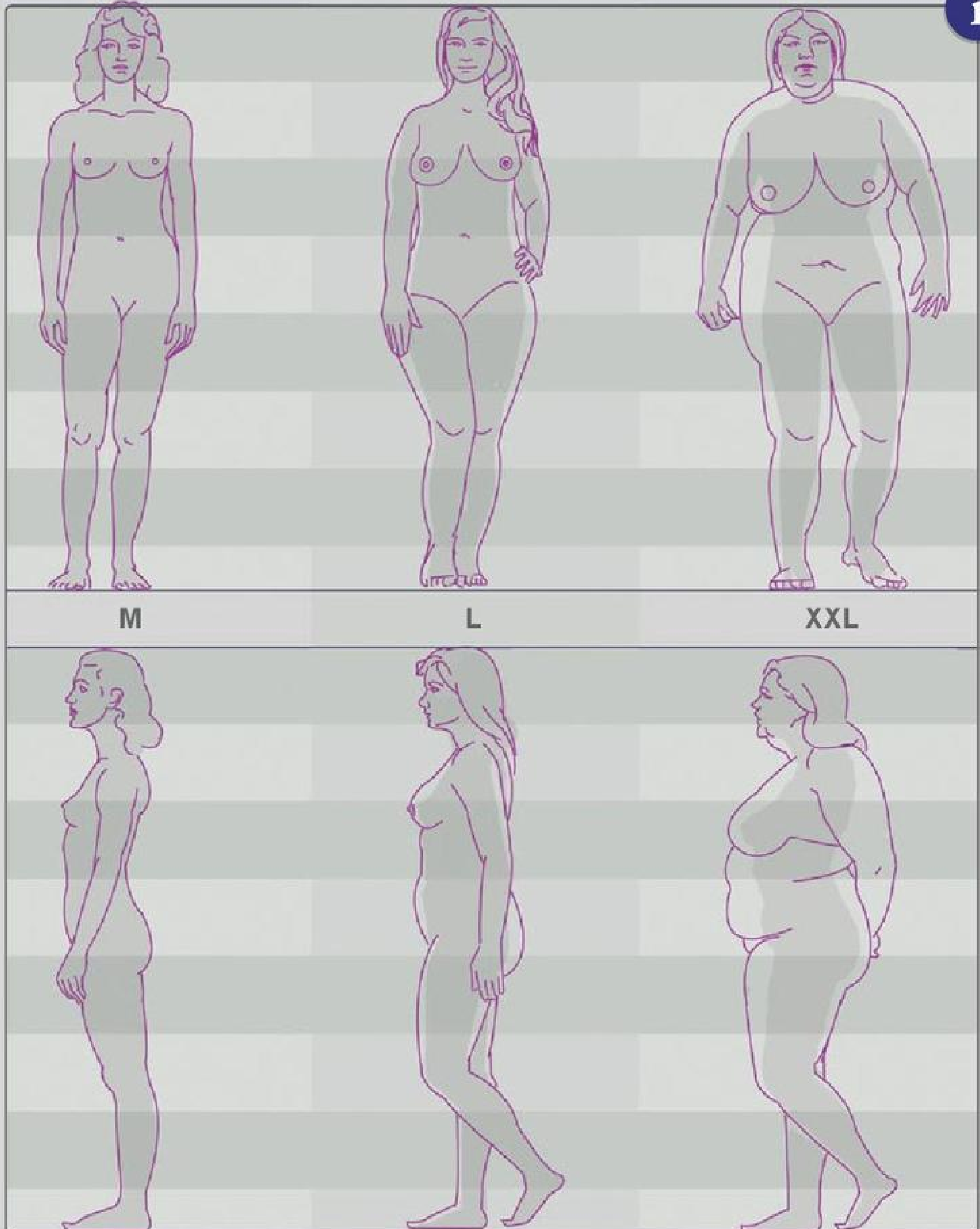

## AREAS OF THE BODY THAT ARE LESS AFFECTED BY FAT ACCUMULATION



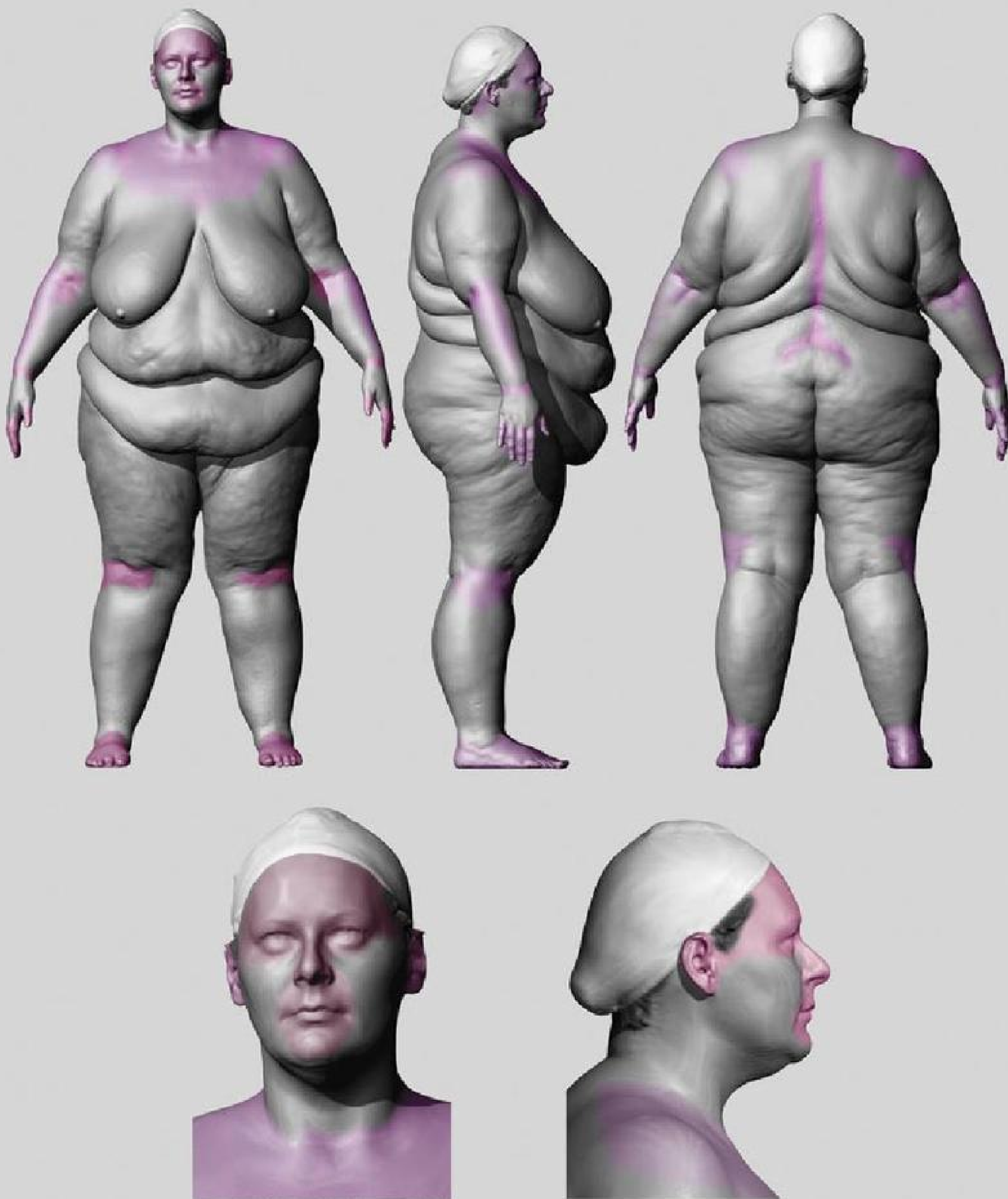

## 3D SCAN OF MIDDLE-AGED WOMAN

## 3D SCAN OF YOUNG FEMALE



## 3D SCAN OF YOUNG FEMALE



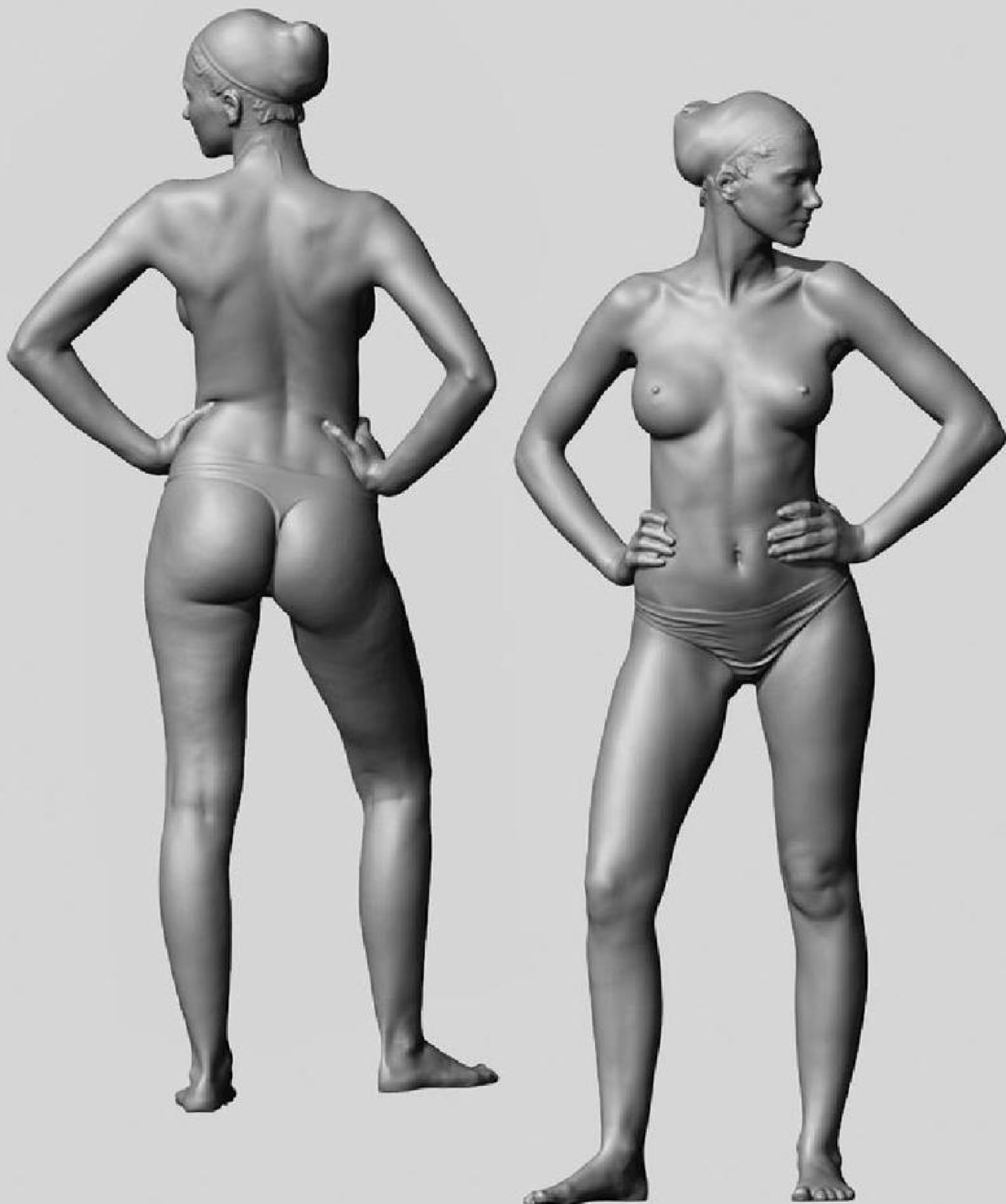

## 3D SCAN OF YOUNG MAN



## 3D SCAN OF MIDDLE-AGED MAN





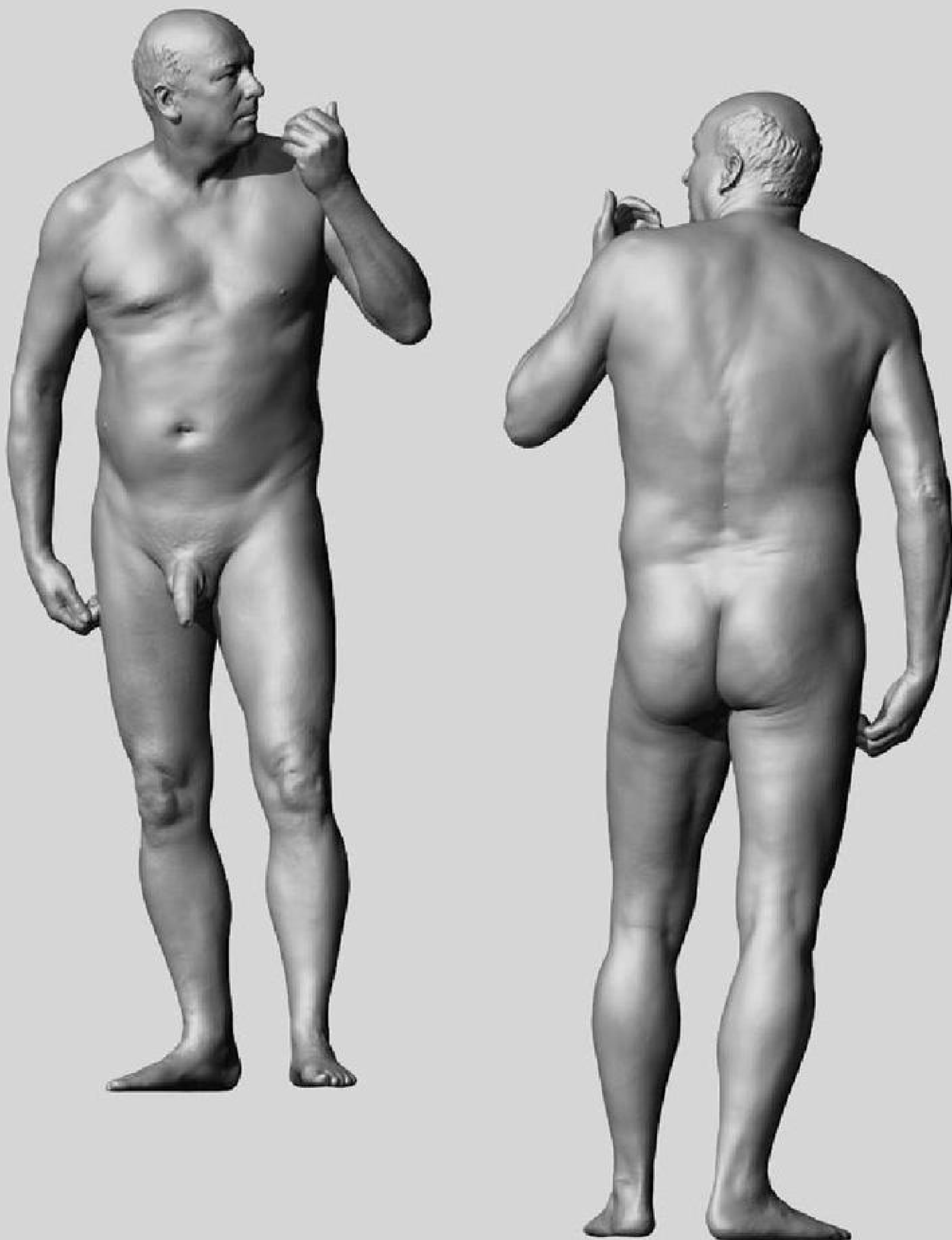

## ARMS REACHING BEHIND BODY



3/4



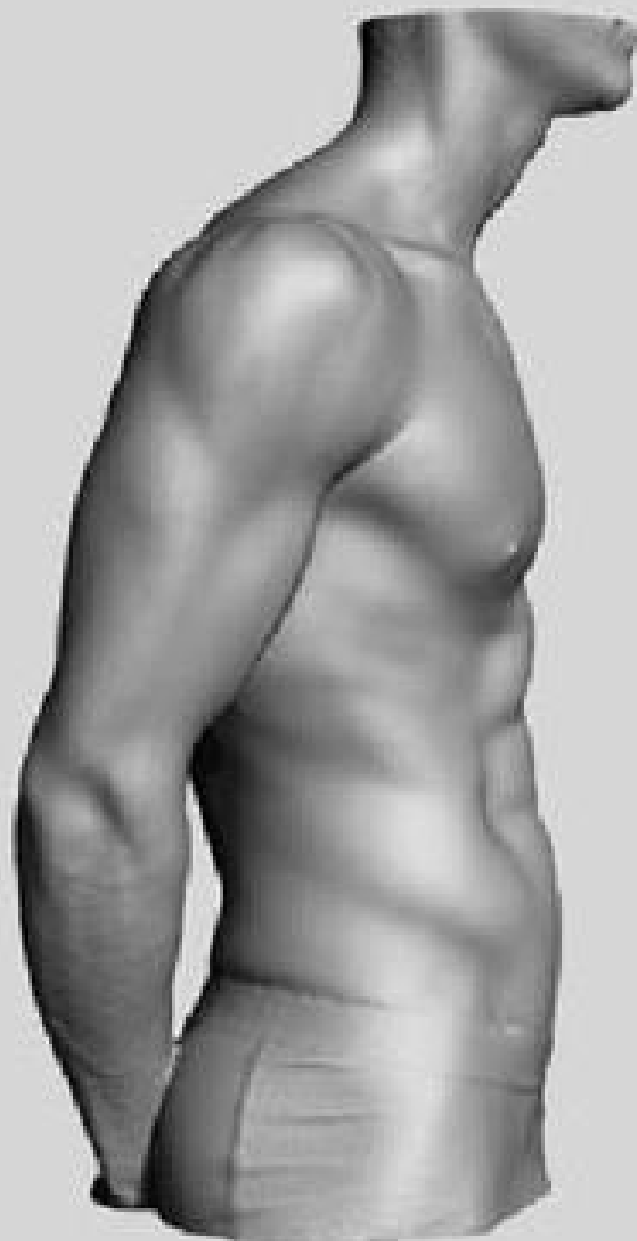

RIGHT SIDE



3/4



FRONT



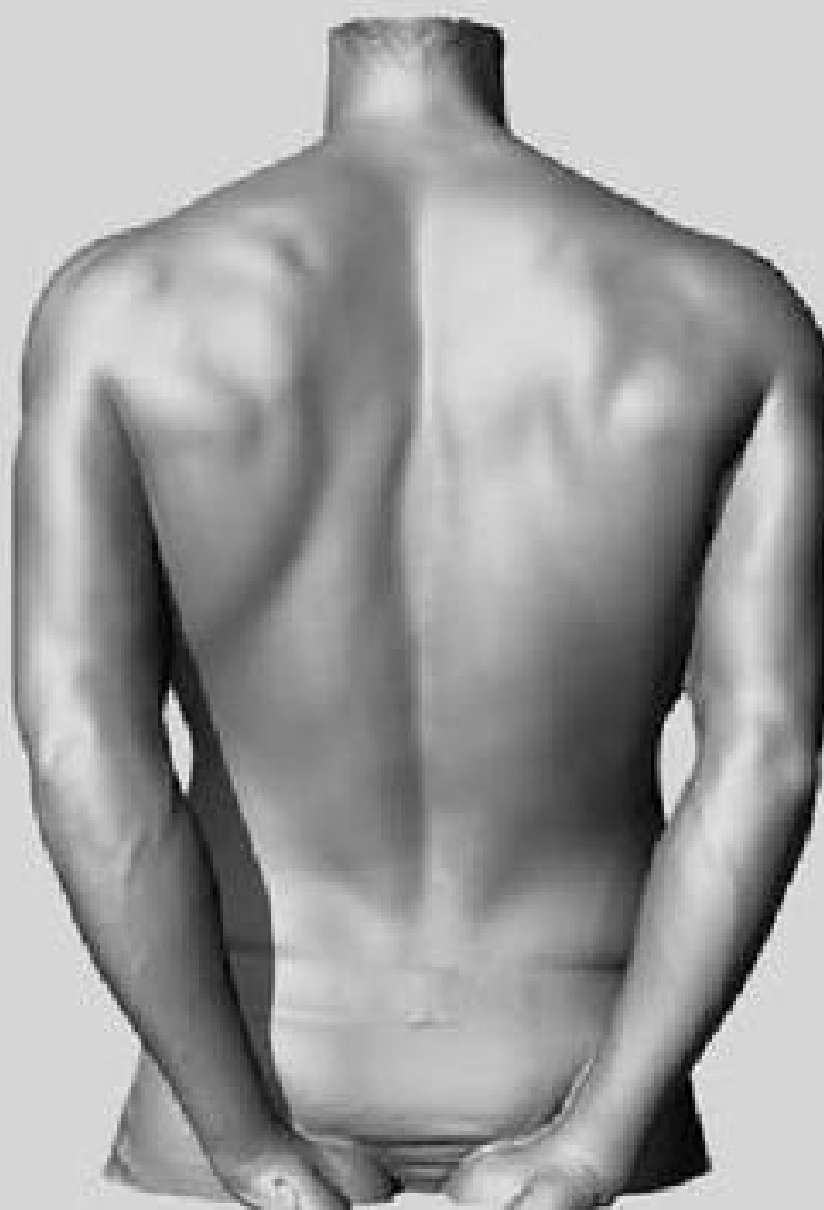

BACK



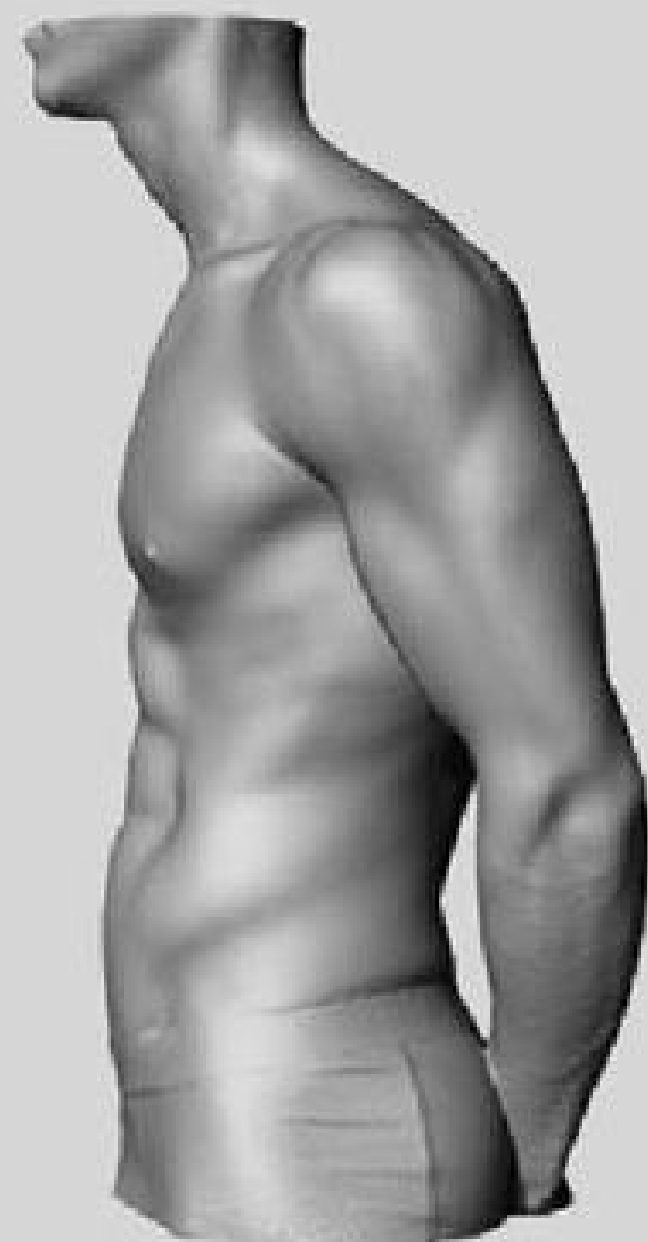

LEFT SIDE

## ARMS AT SIDES



3/4



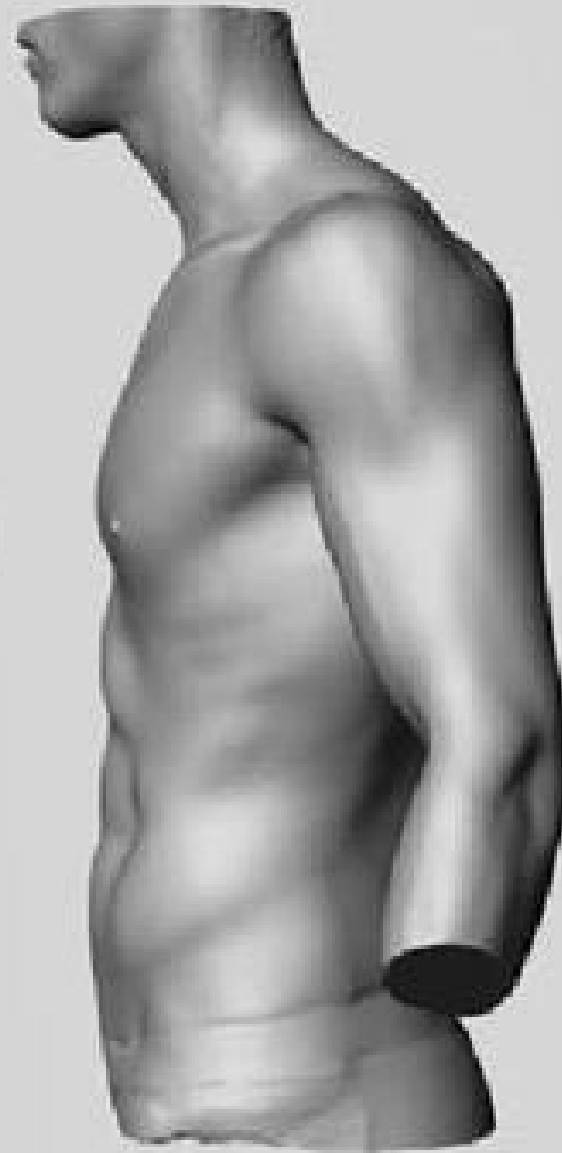

LEFT SIDE



3/4



FRONT



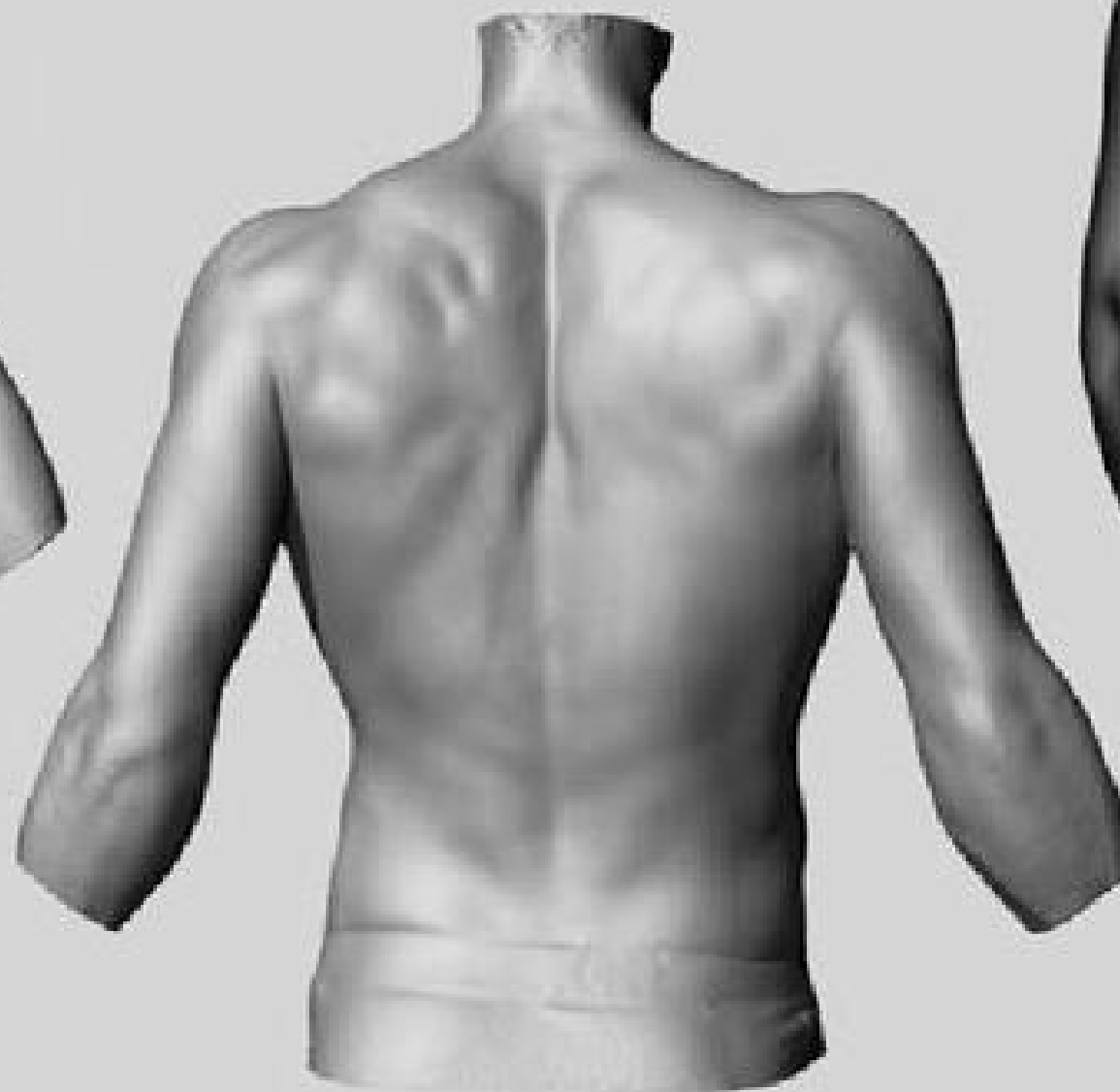

BACK



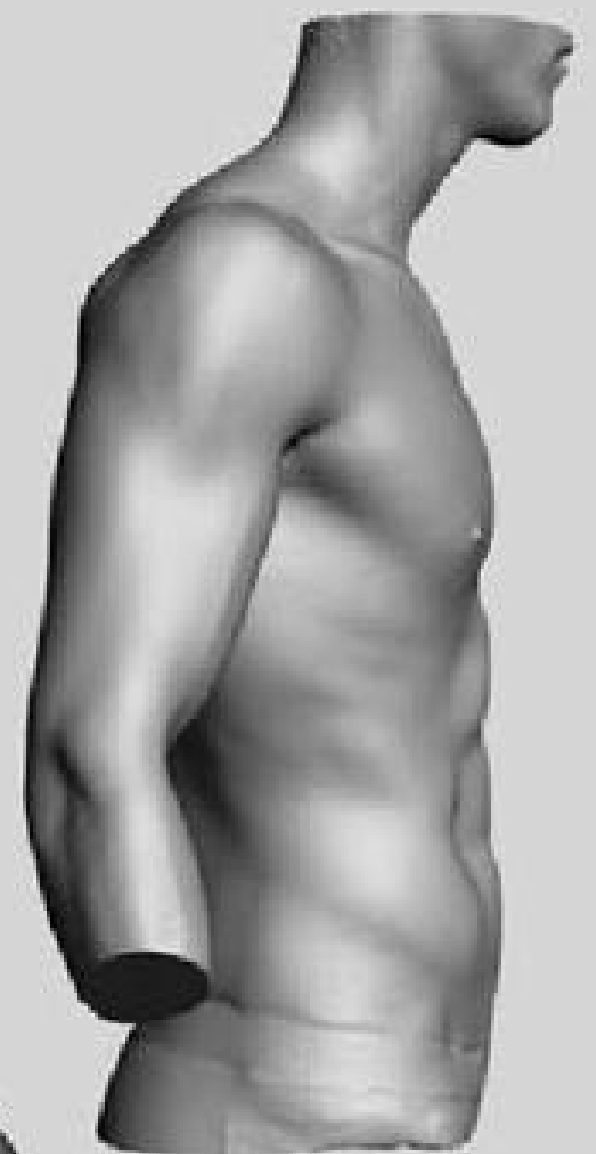

RIGHT SIDE

## ARMS HELD STRAIGHT OUT TO SIDES



3/4



LEFT SIDE



3/4



FRONT



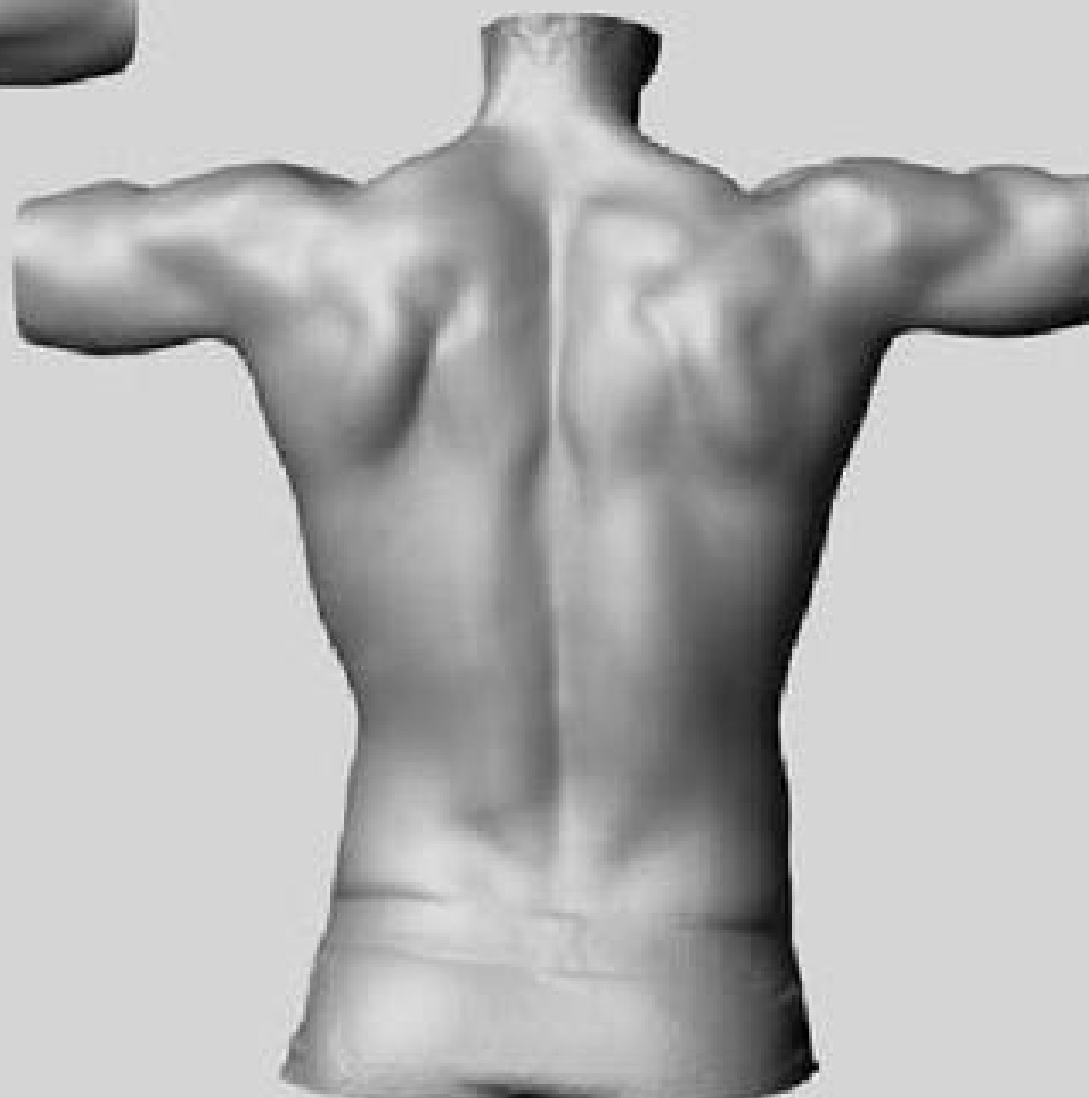

BACK



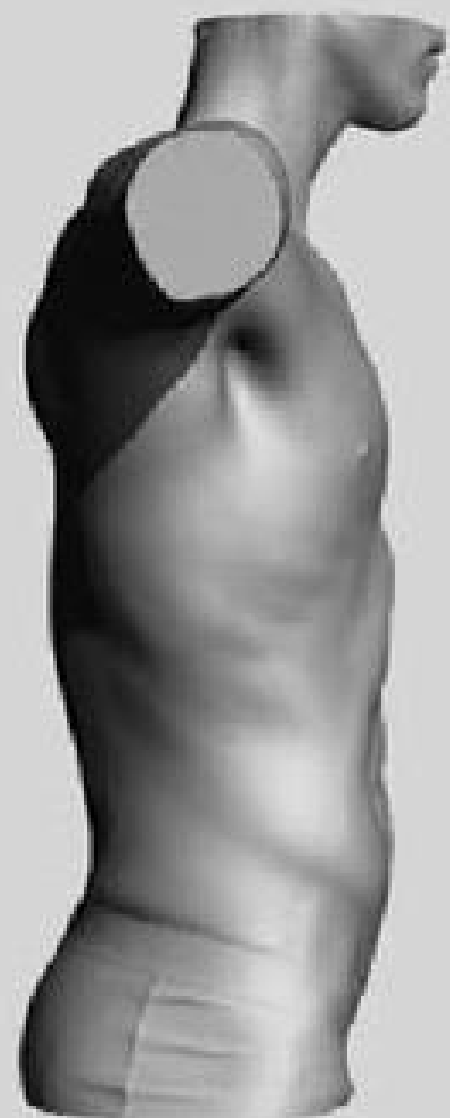

RIGHT SIDE

## ARMS IN A “Y” POSITION



3/4



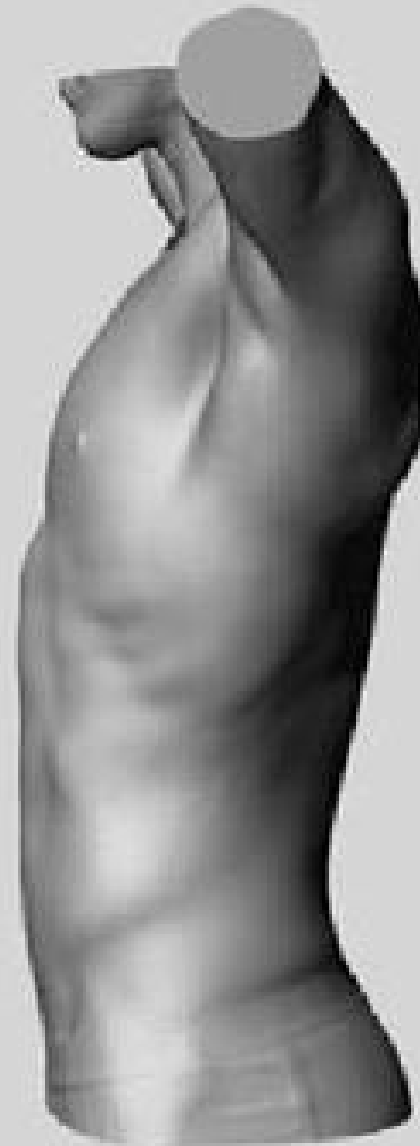

LEFT SIDE



3/4



FRONT



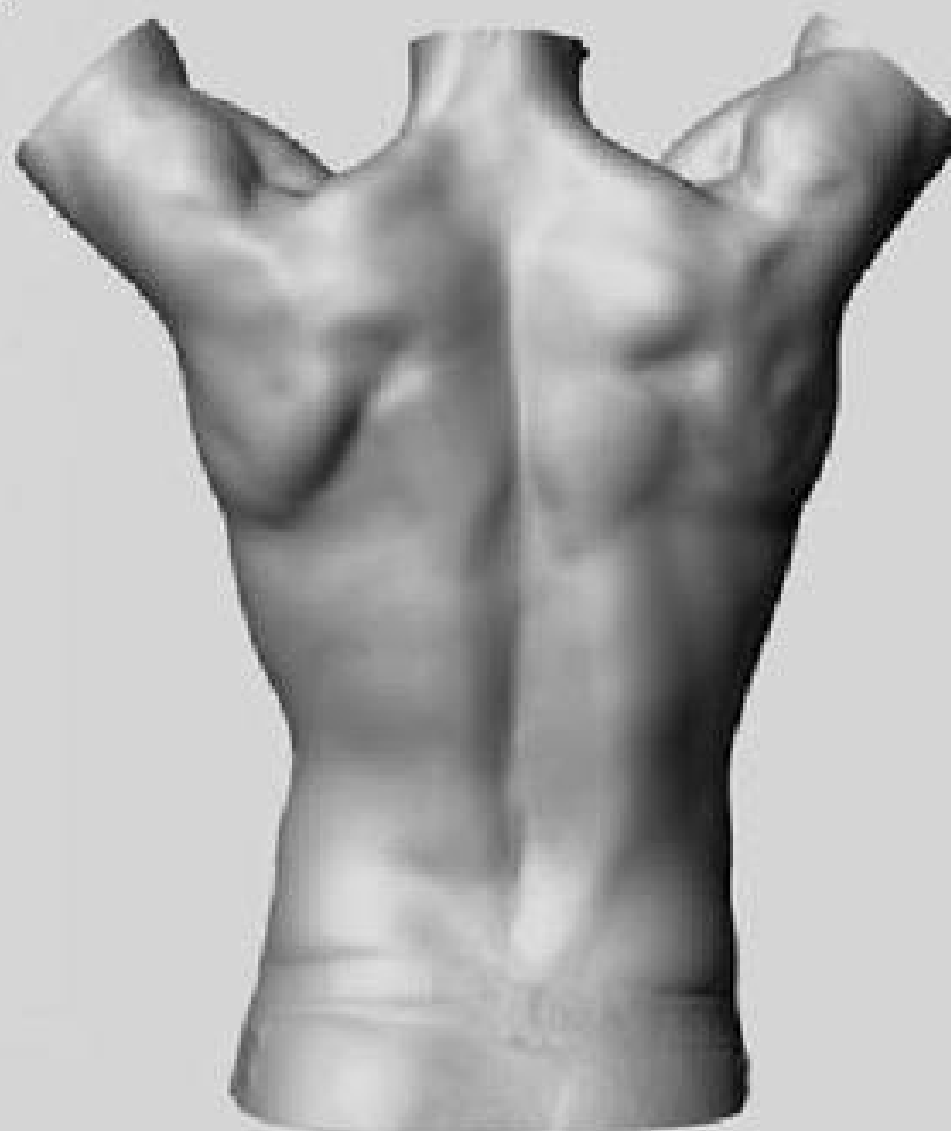

BACK



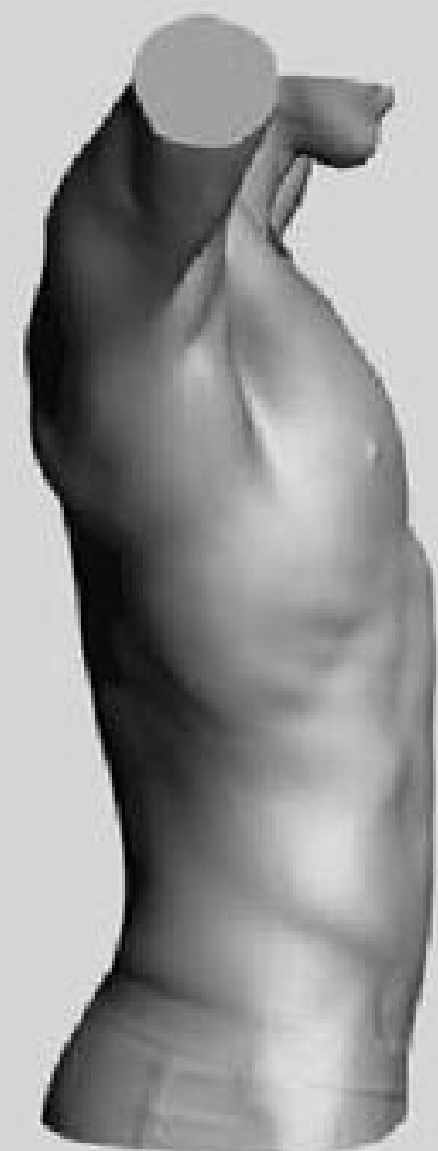

RIGHT SIDE



## ARMS HANGING NATURALLY – MALE



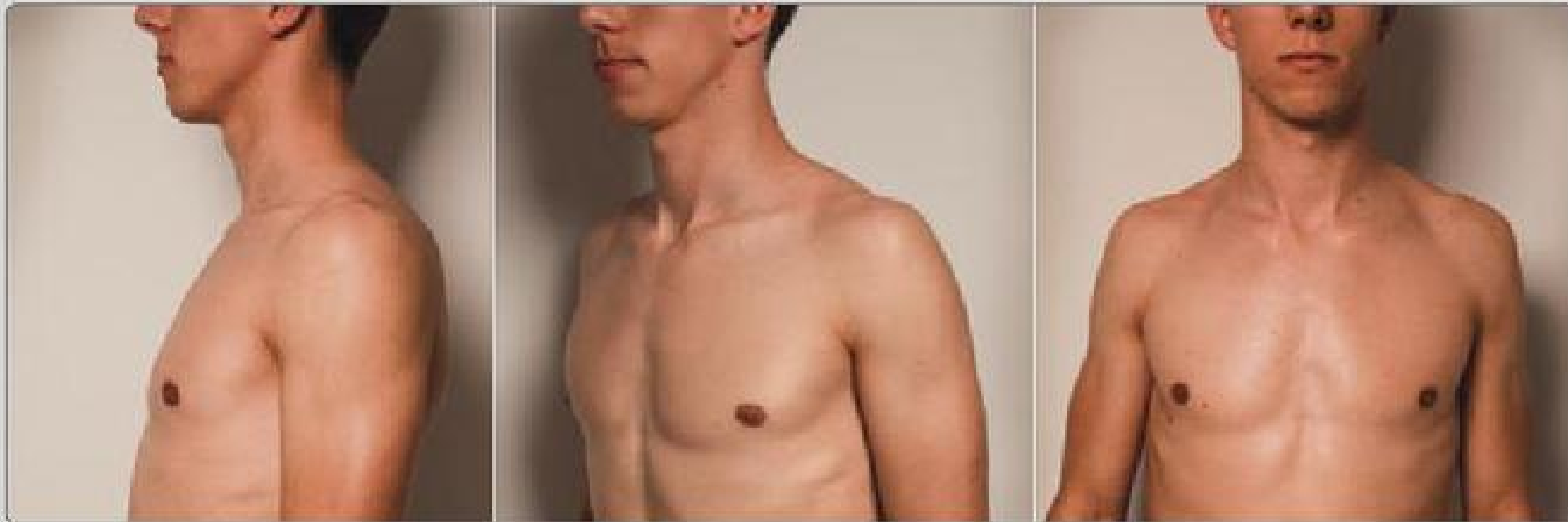

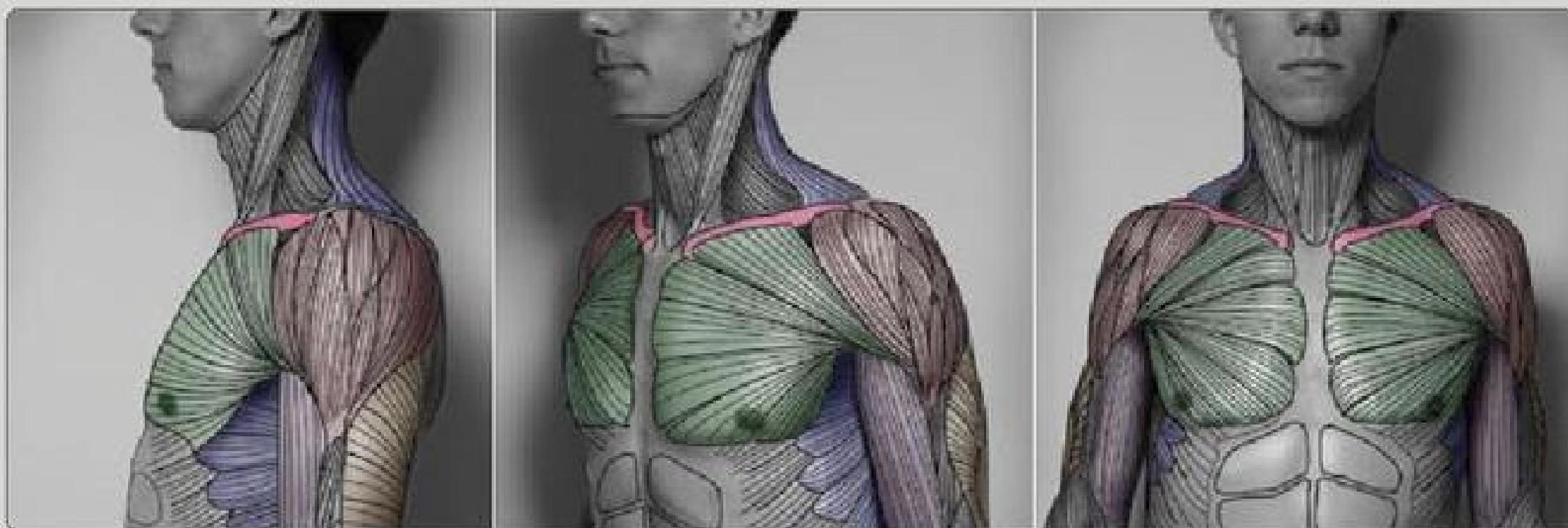

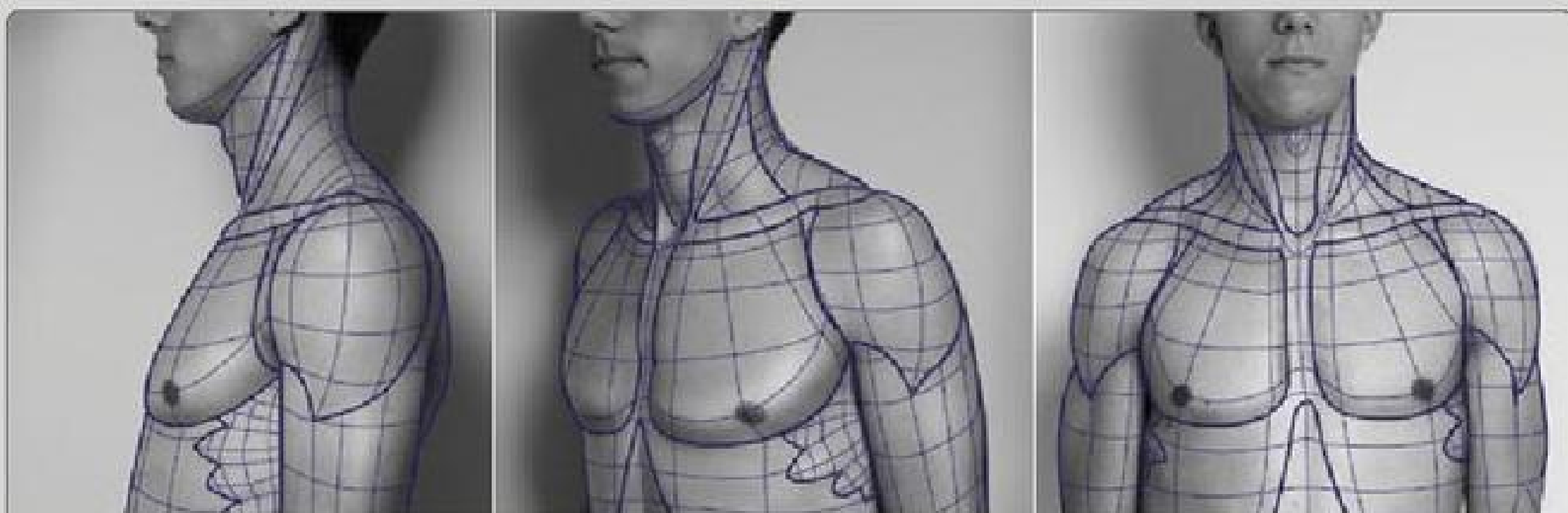

## ARMS HANGING NATURALLY – FEMALE



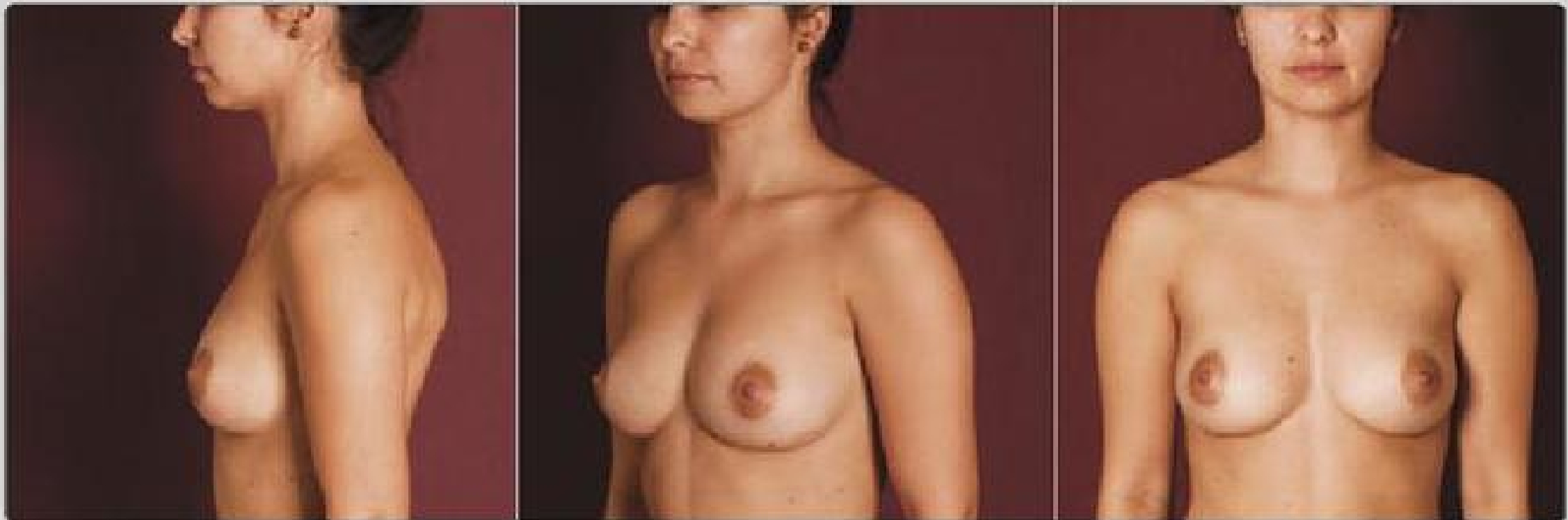

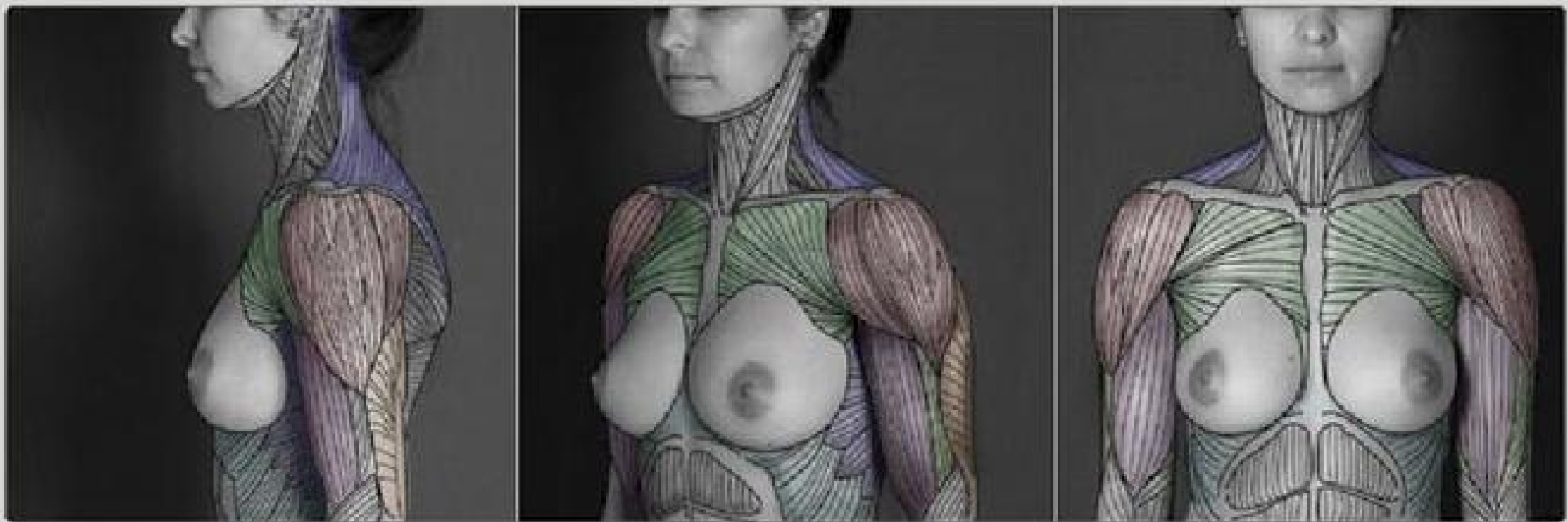

## ARMS HELD STRAIGHT OUT TO SIDES – MALE

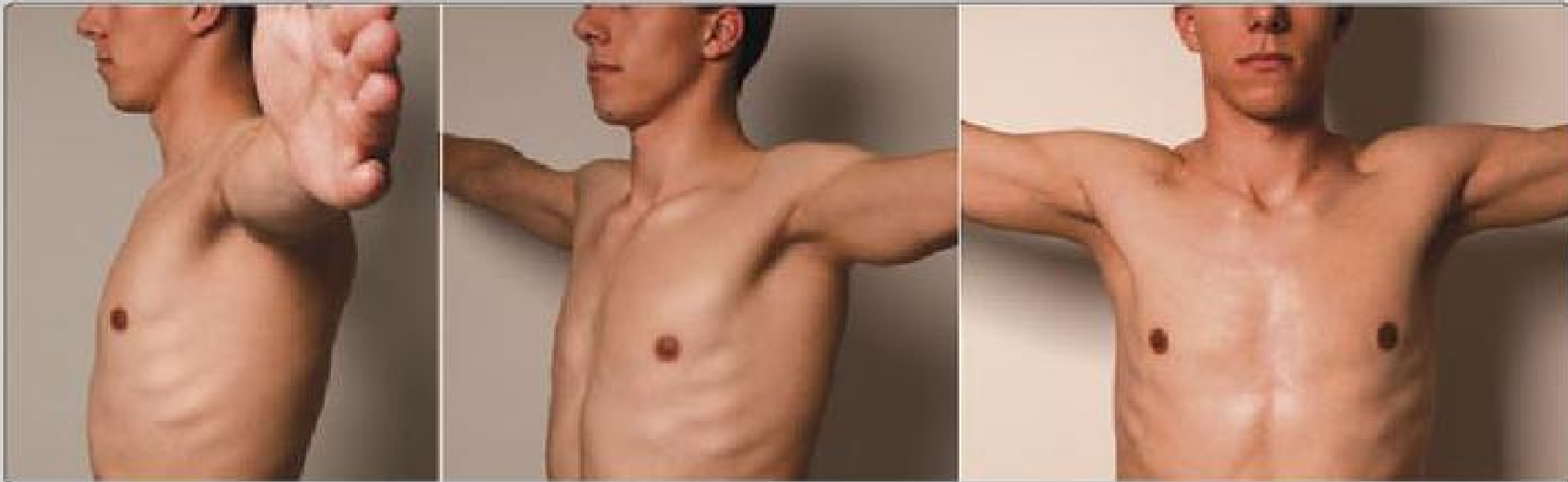

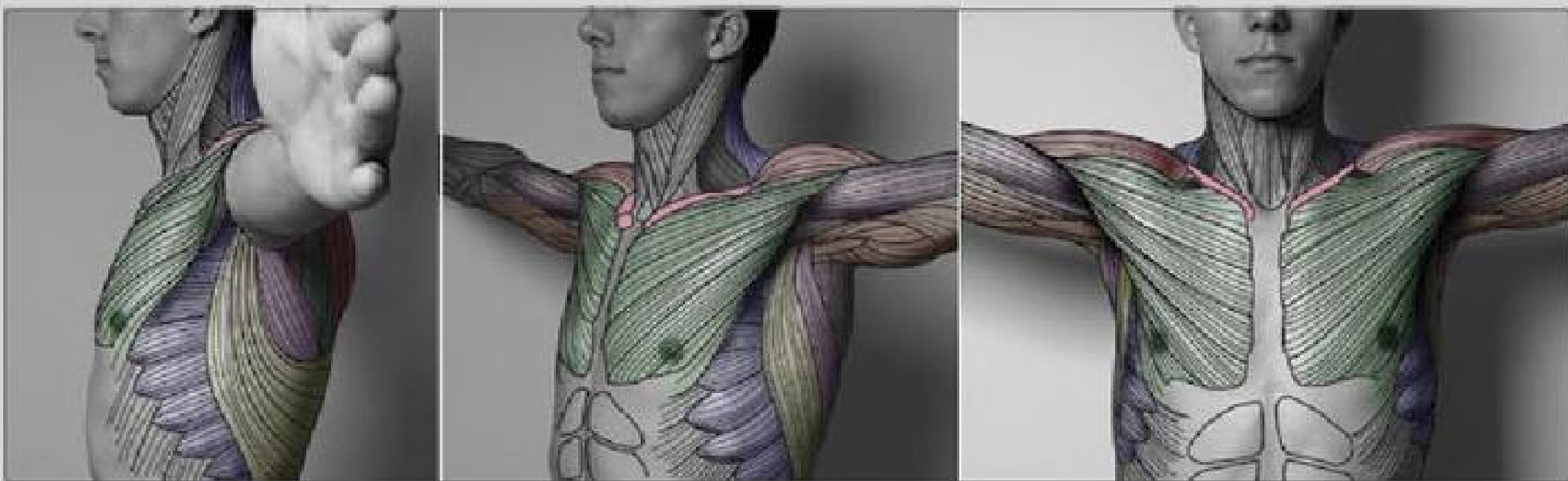

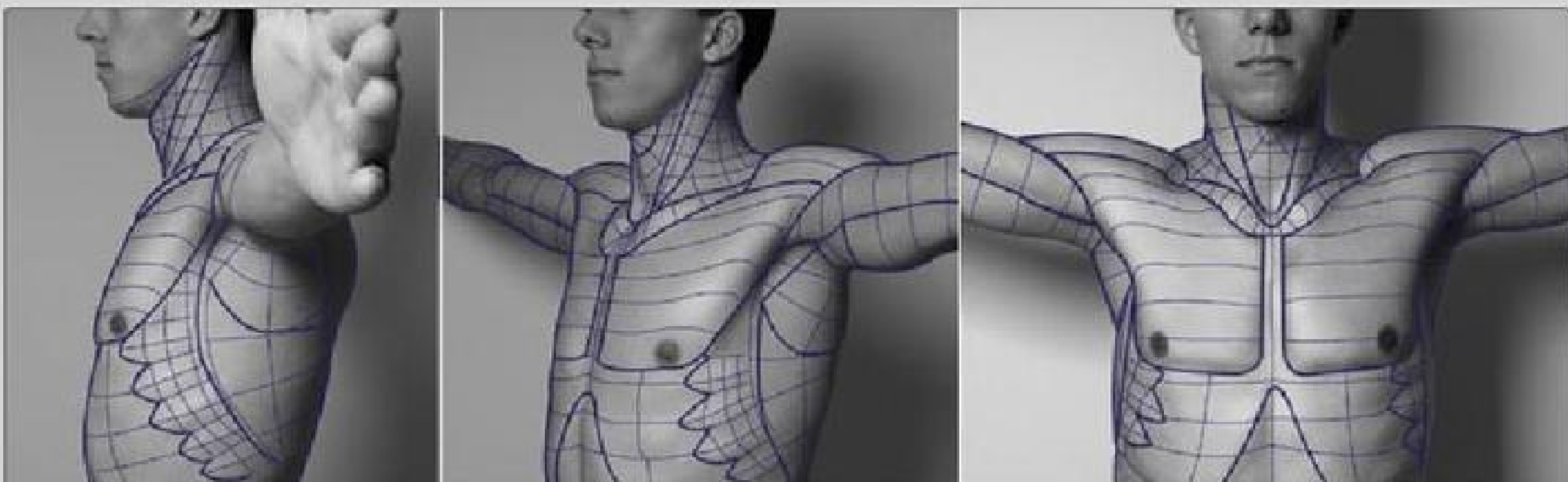

## ARMS HELD STRAIGHT OUT TO SIDES – FEMALE

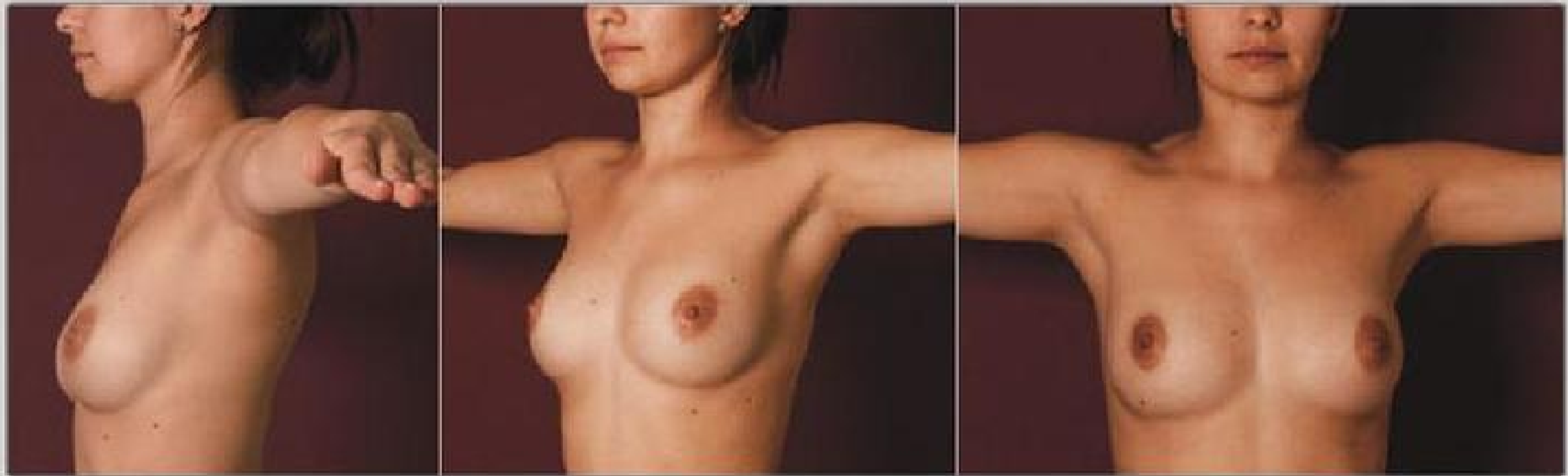

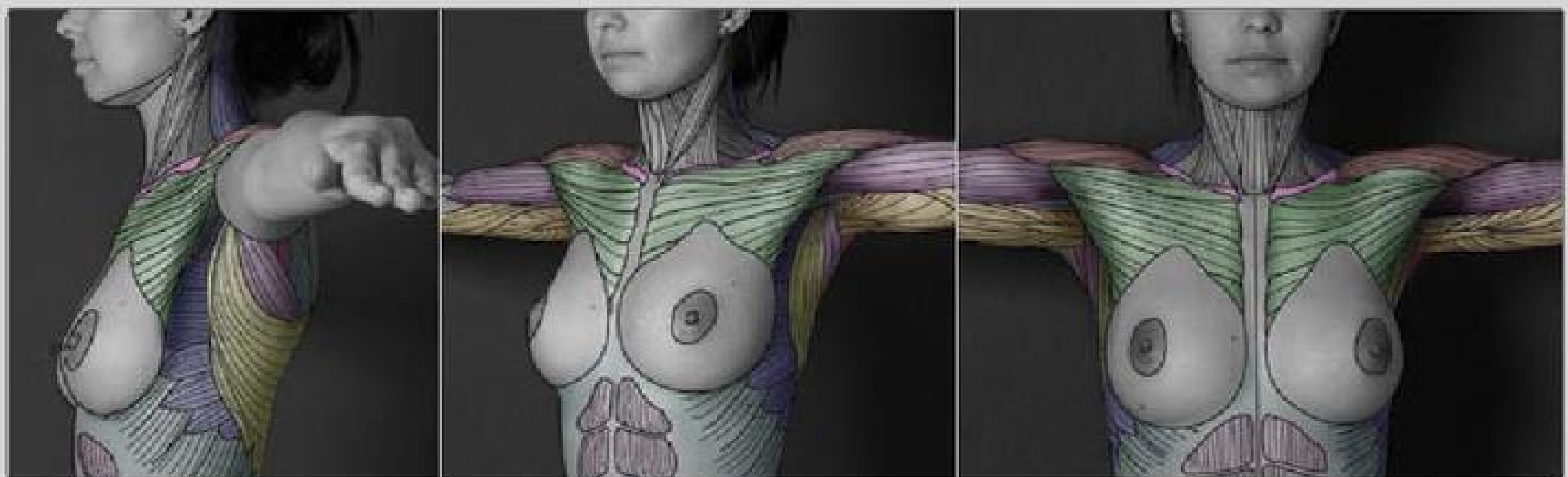

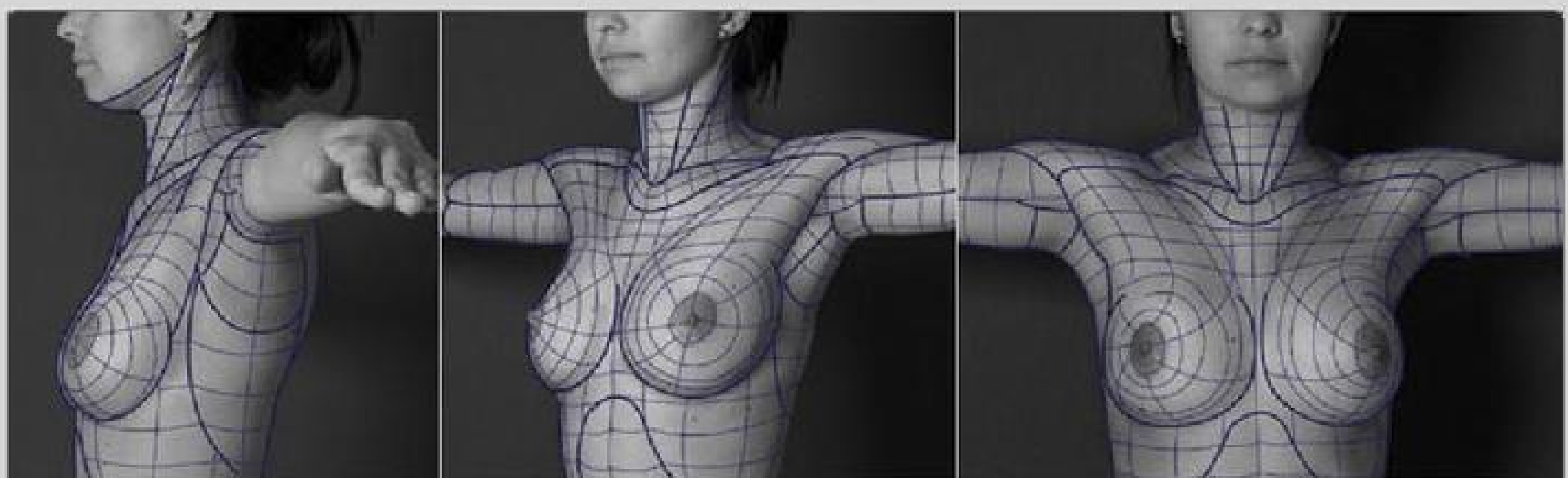

## ARMS IN A “Y” POSITION – MALE



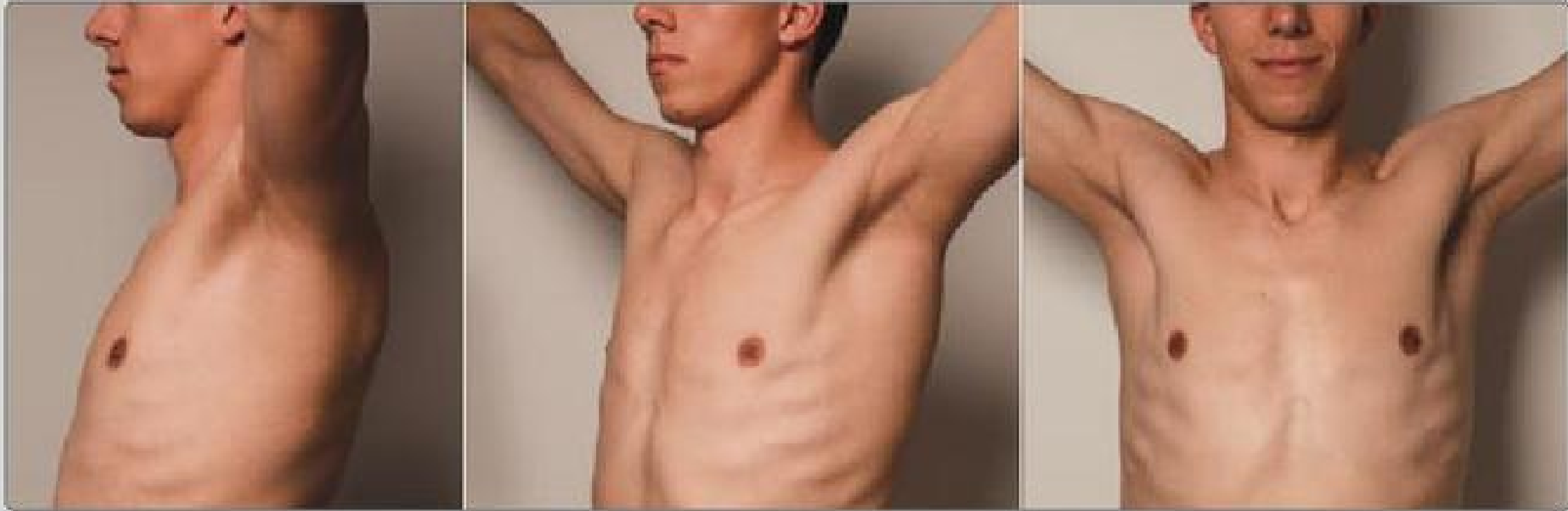

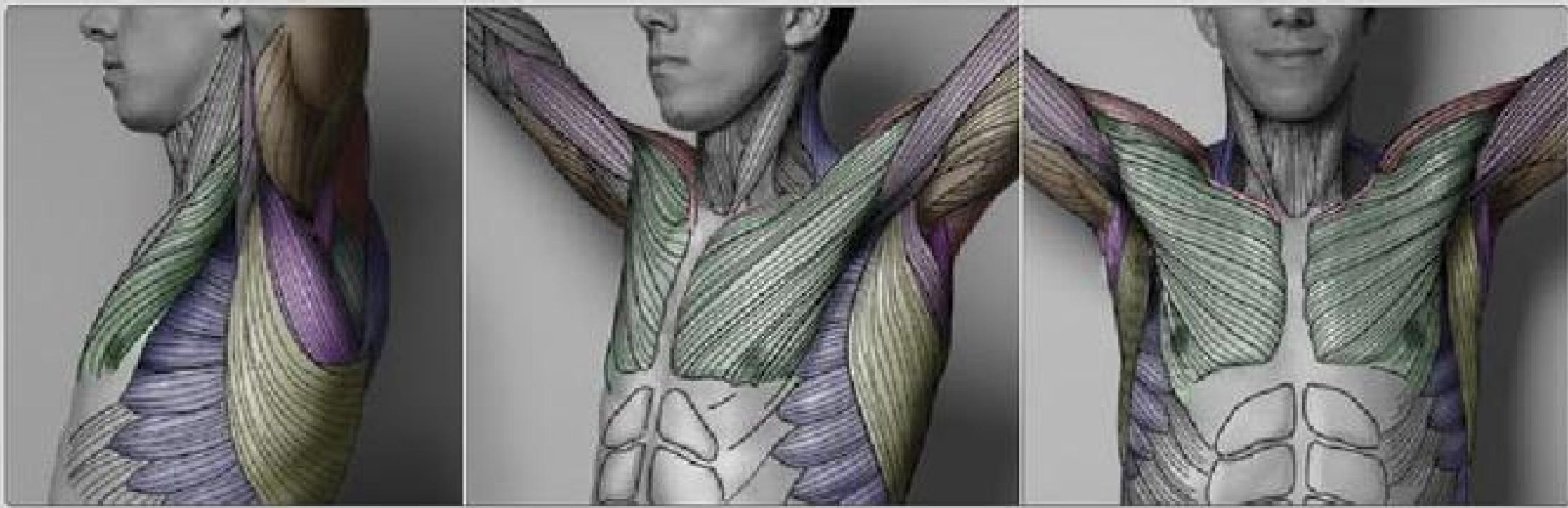

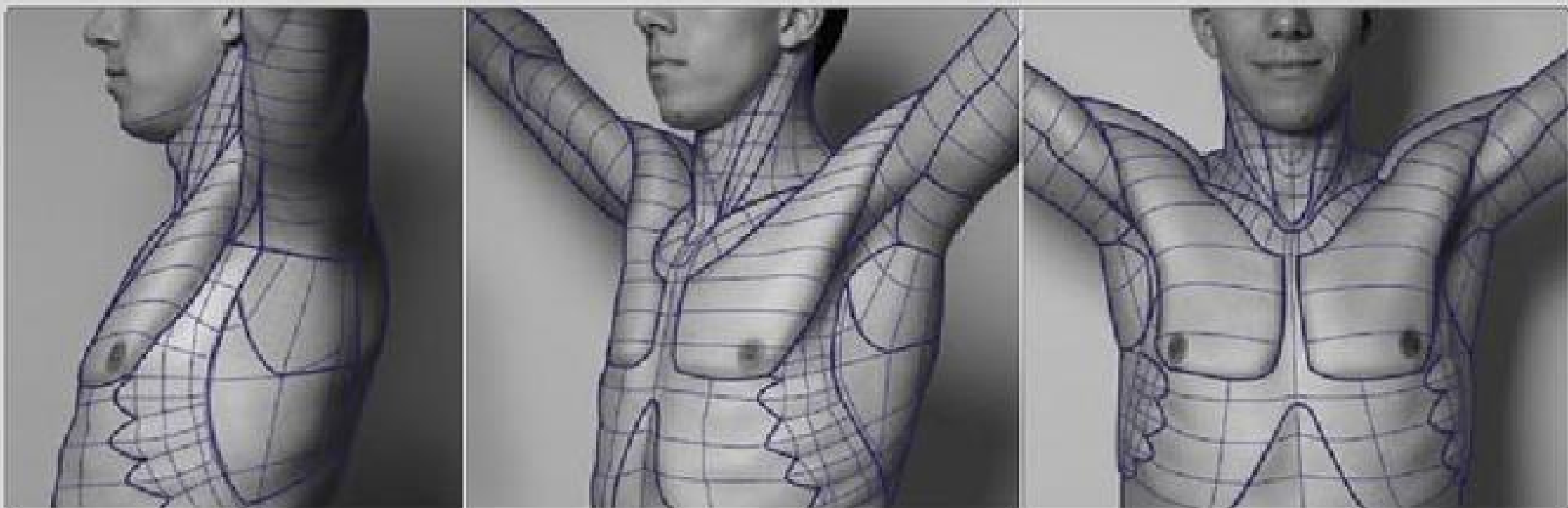

## ARMS IN A “Y” POSITION – FEMALE



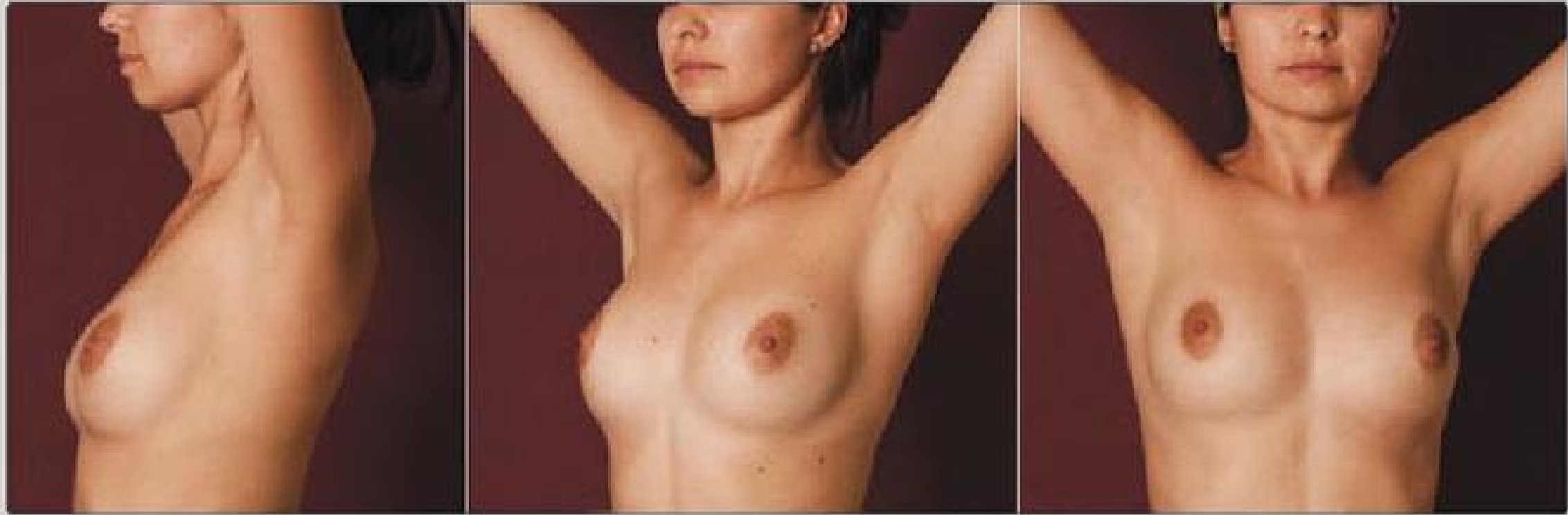

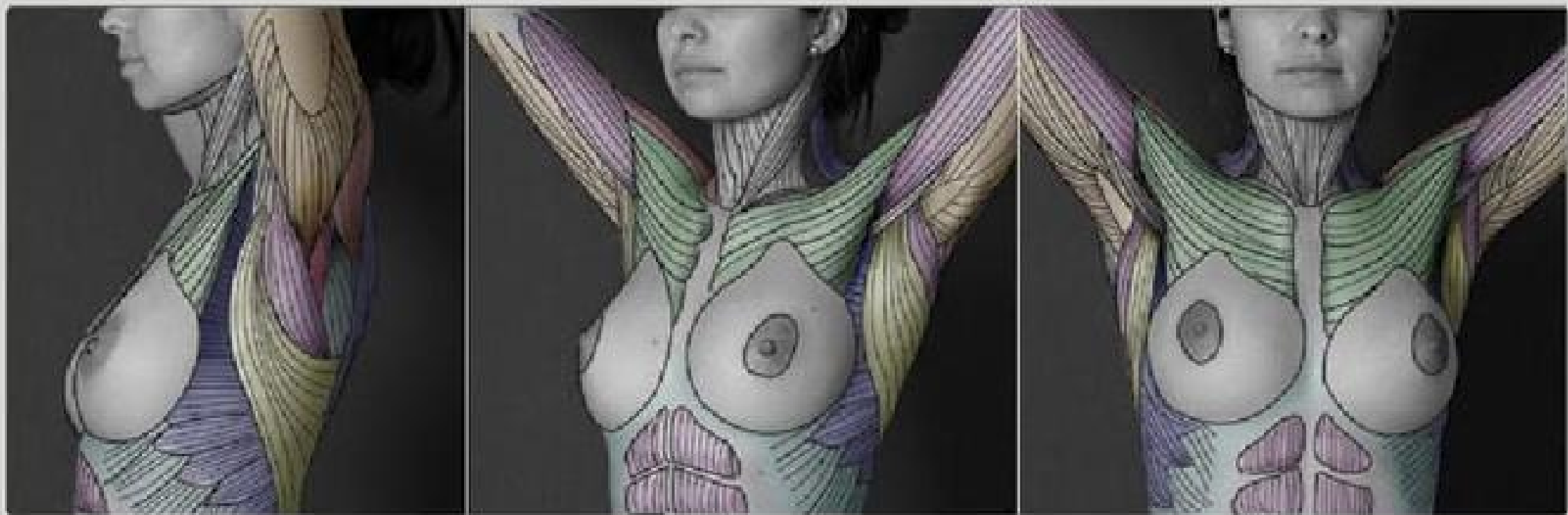

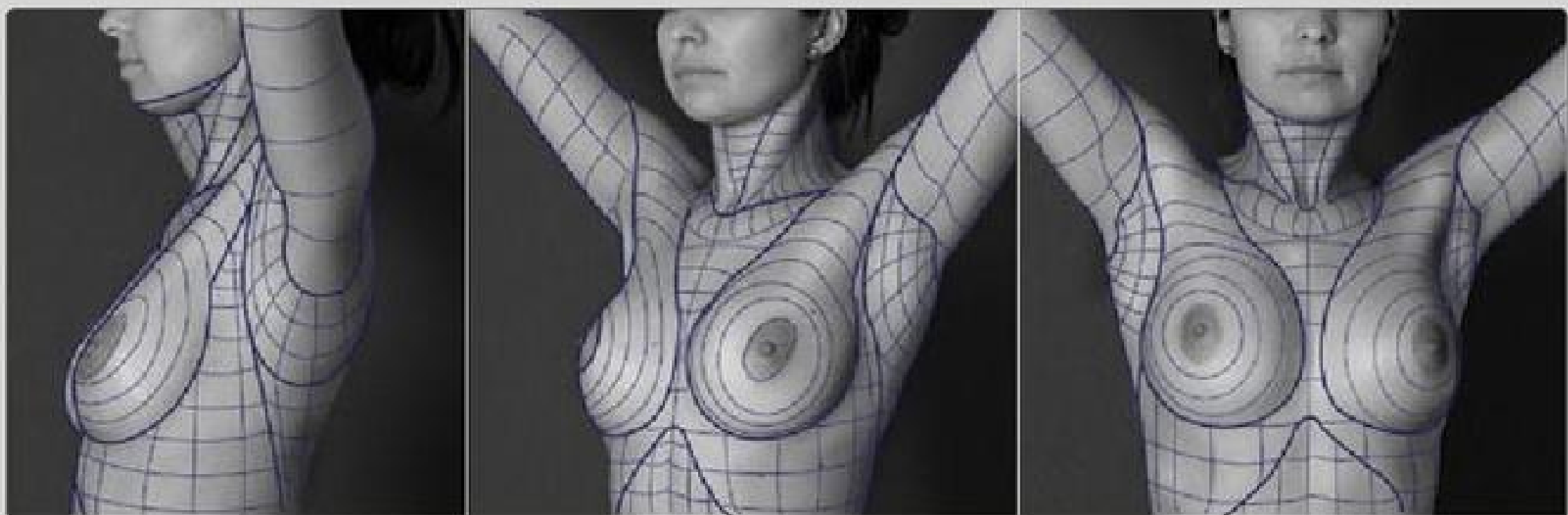

## ARMS STRAIGHT UP – MALE

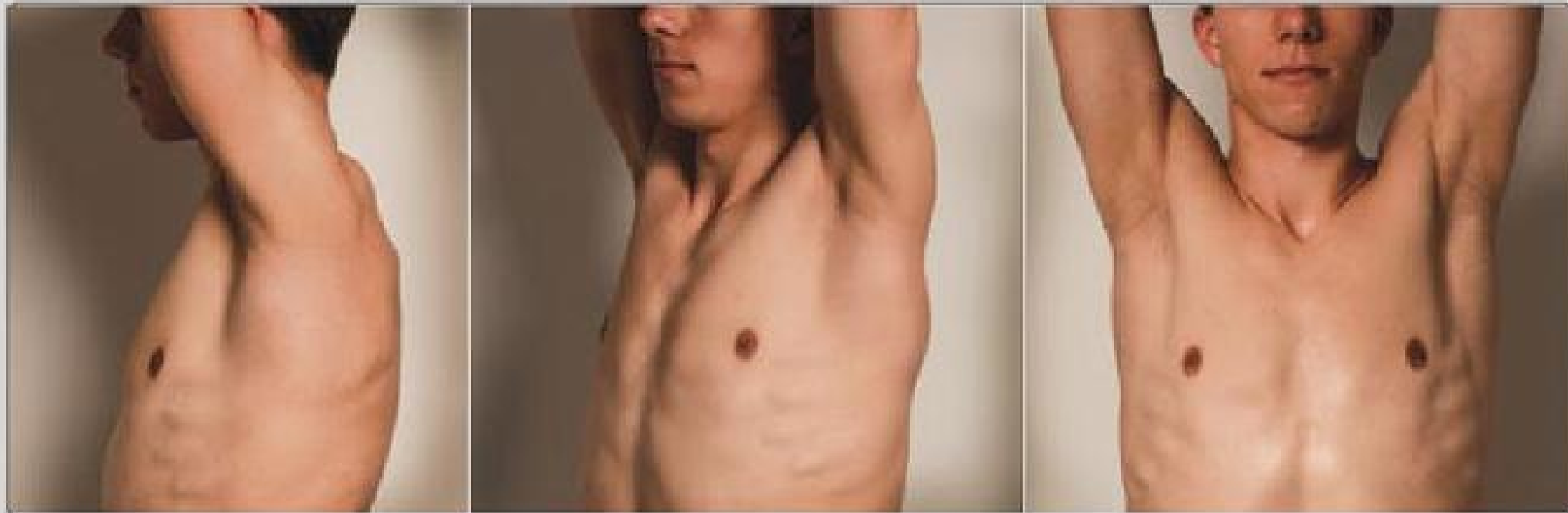

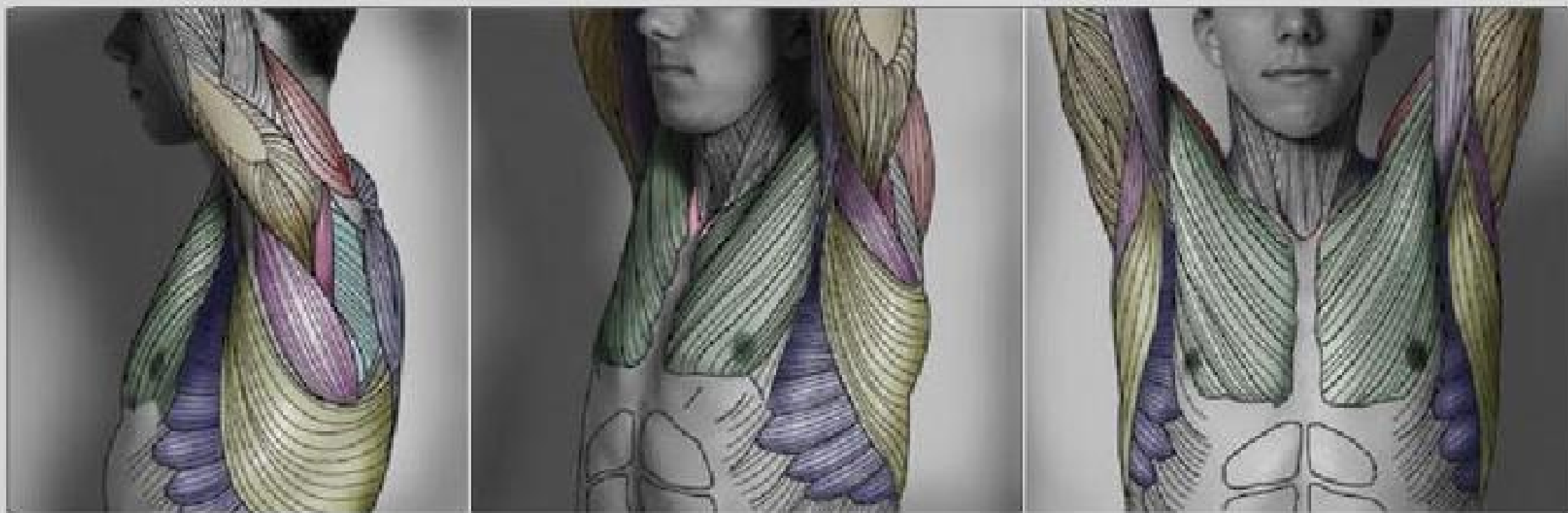

## ARMS STRAIGHT UP – FEMALE

## ARM REACHING UP AND FORWARD



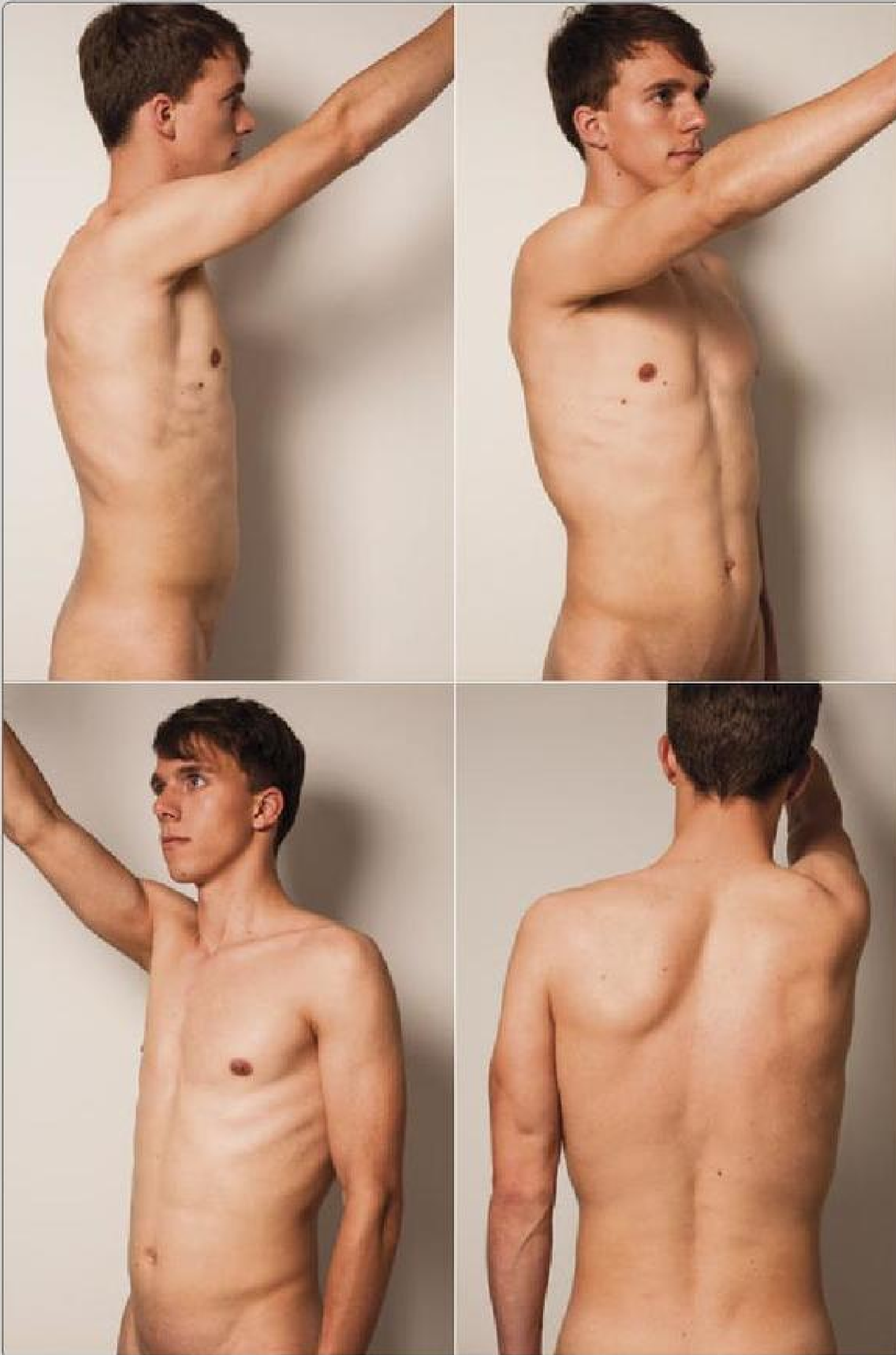

## ARM REACHING UP AND FORWARD



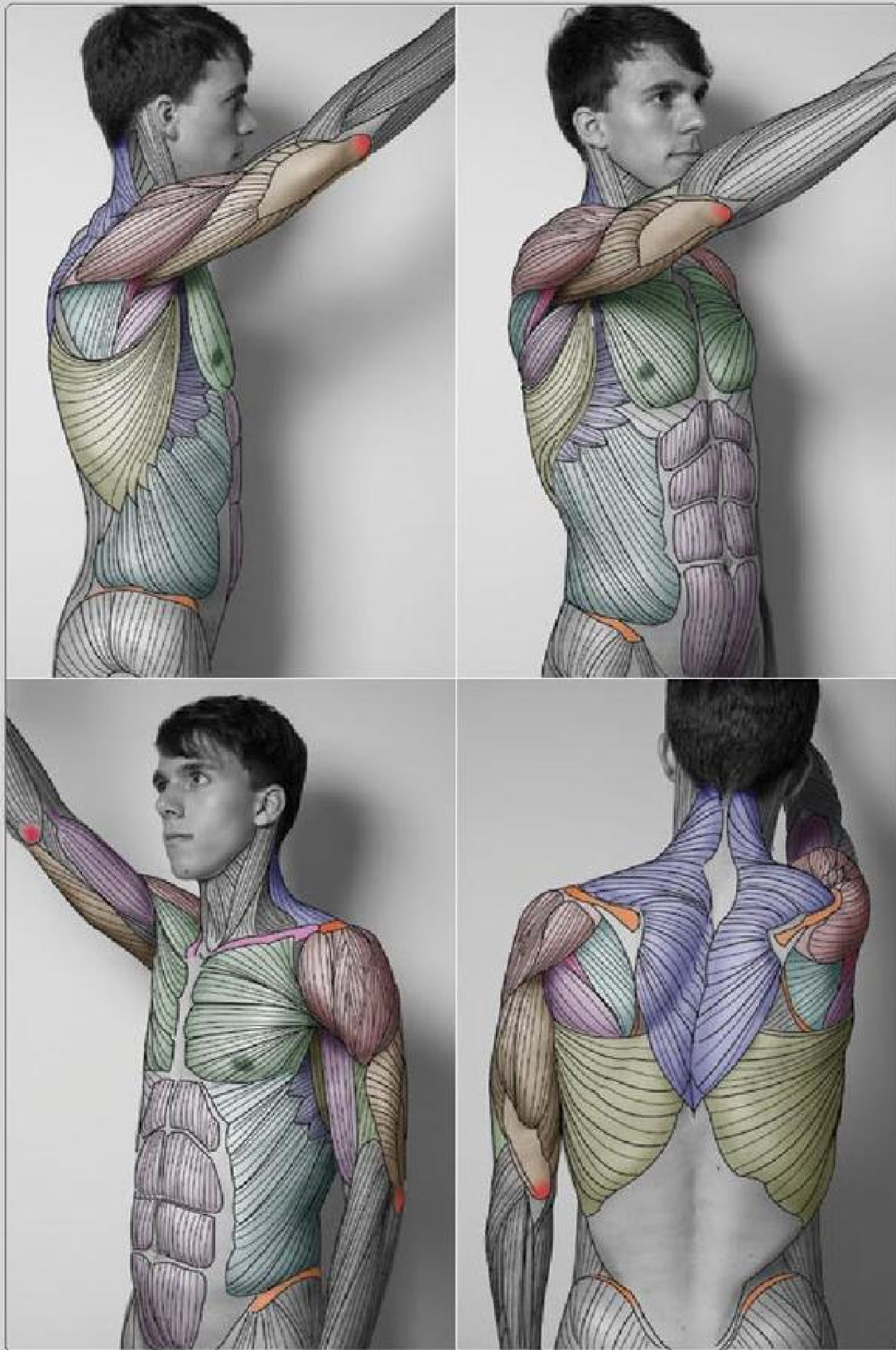

## ARM REACHING UP AND FORWARD



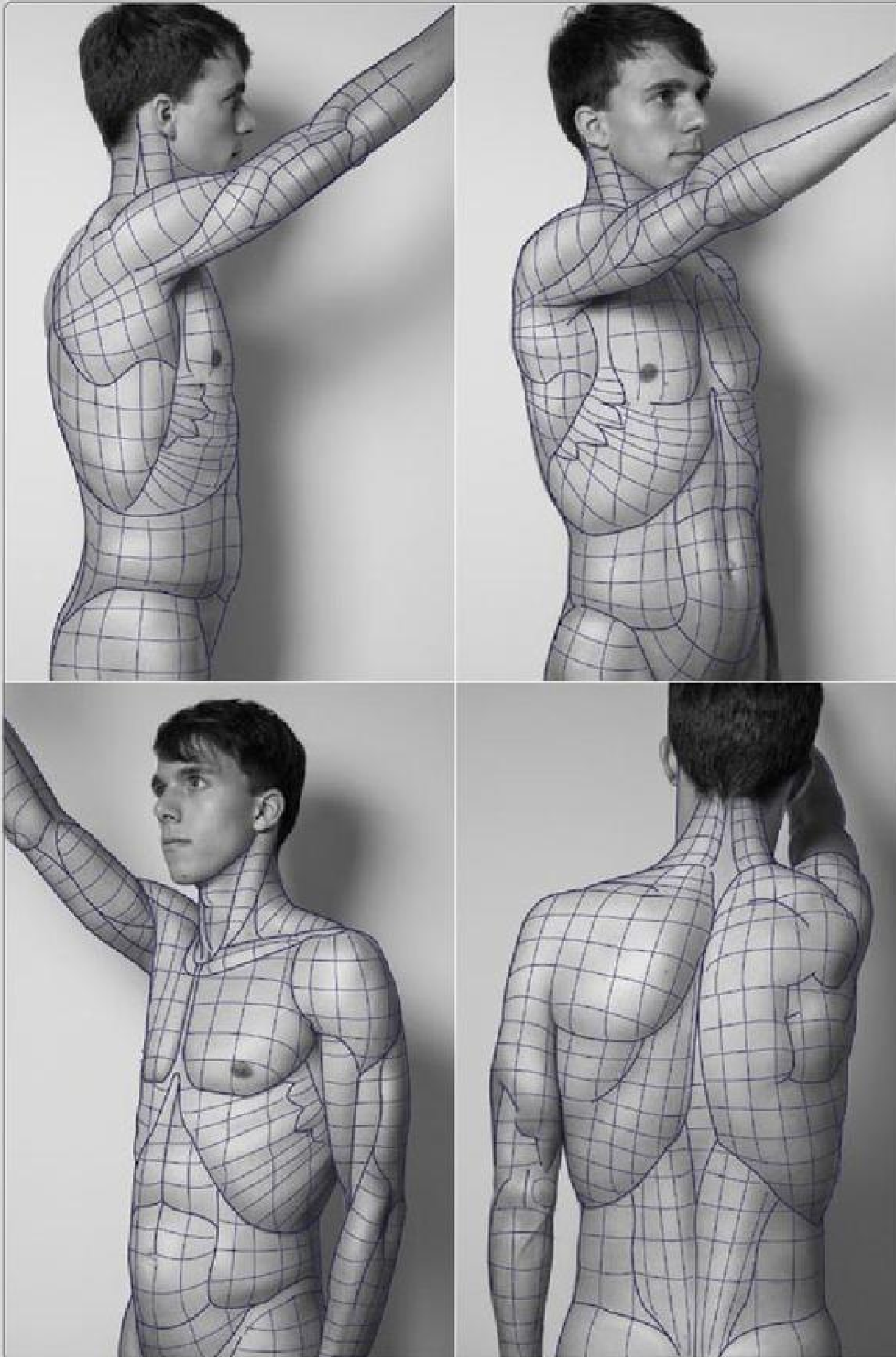

## REACHING BACK

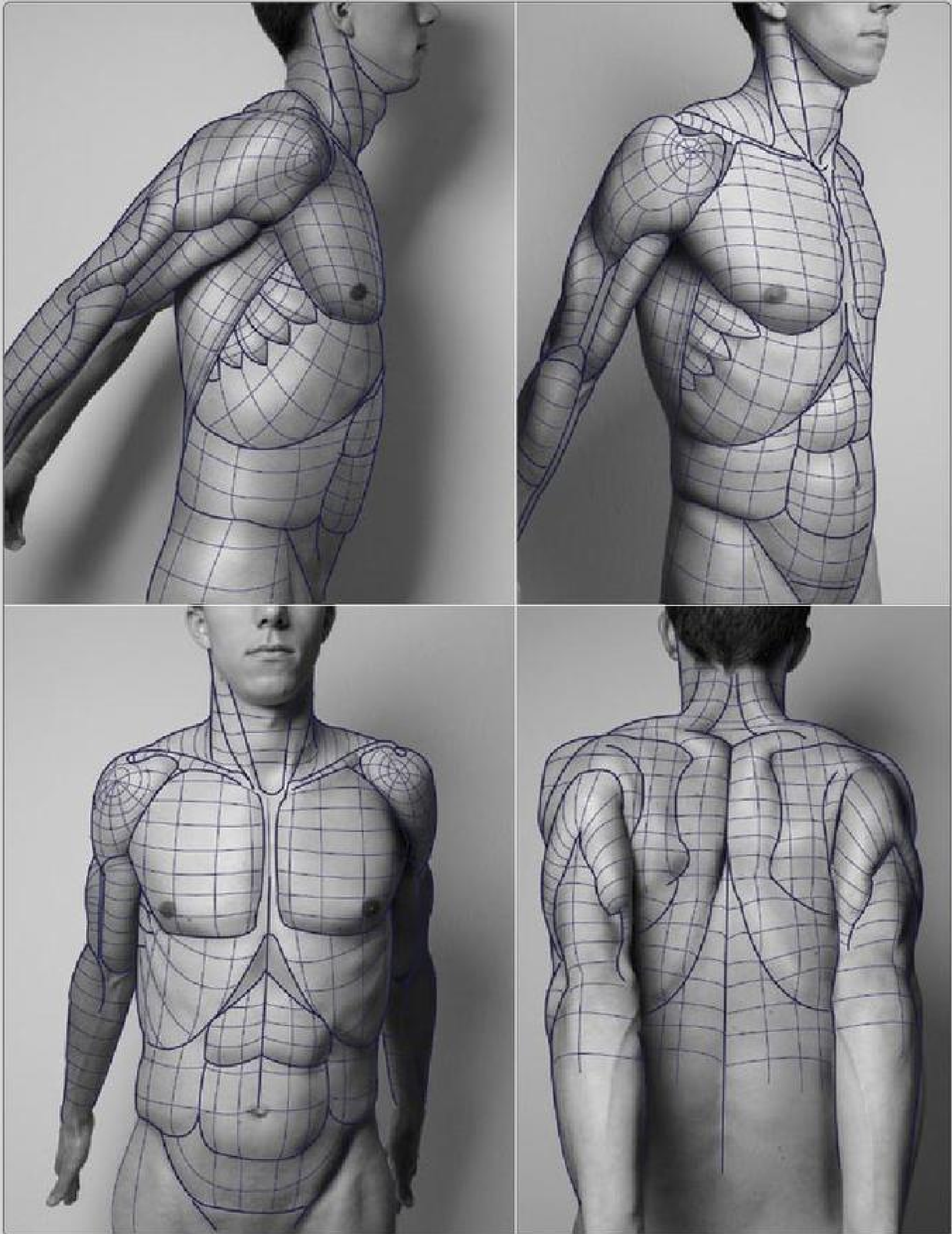

## REACHING BACK



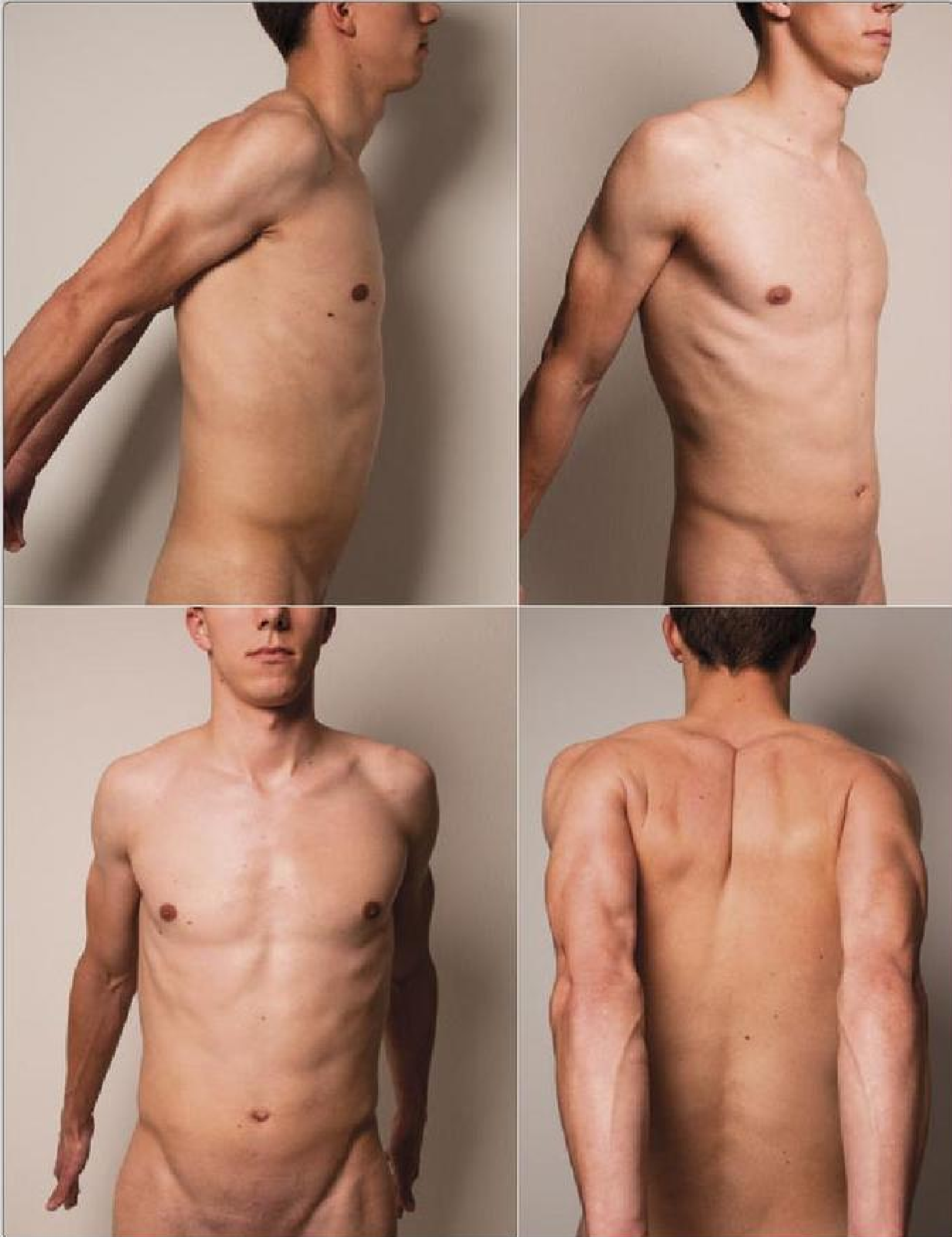

## REACHING BACK

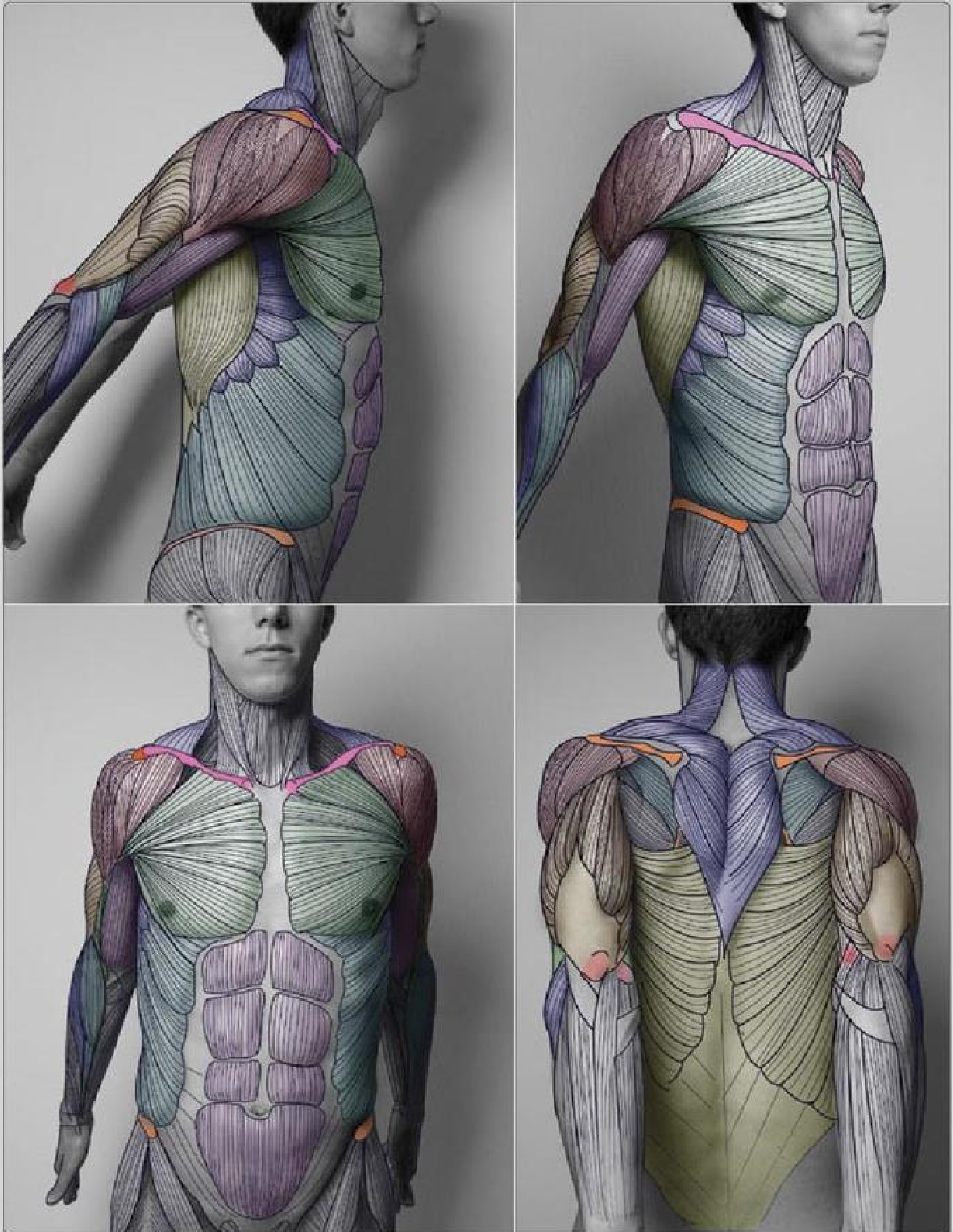

## ONE ARM BEHIND BACK



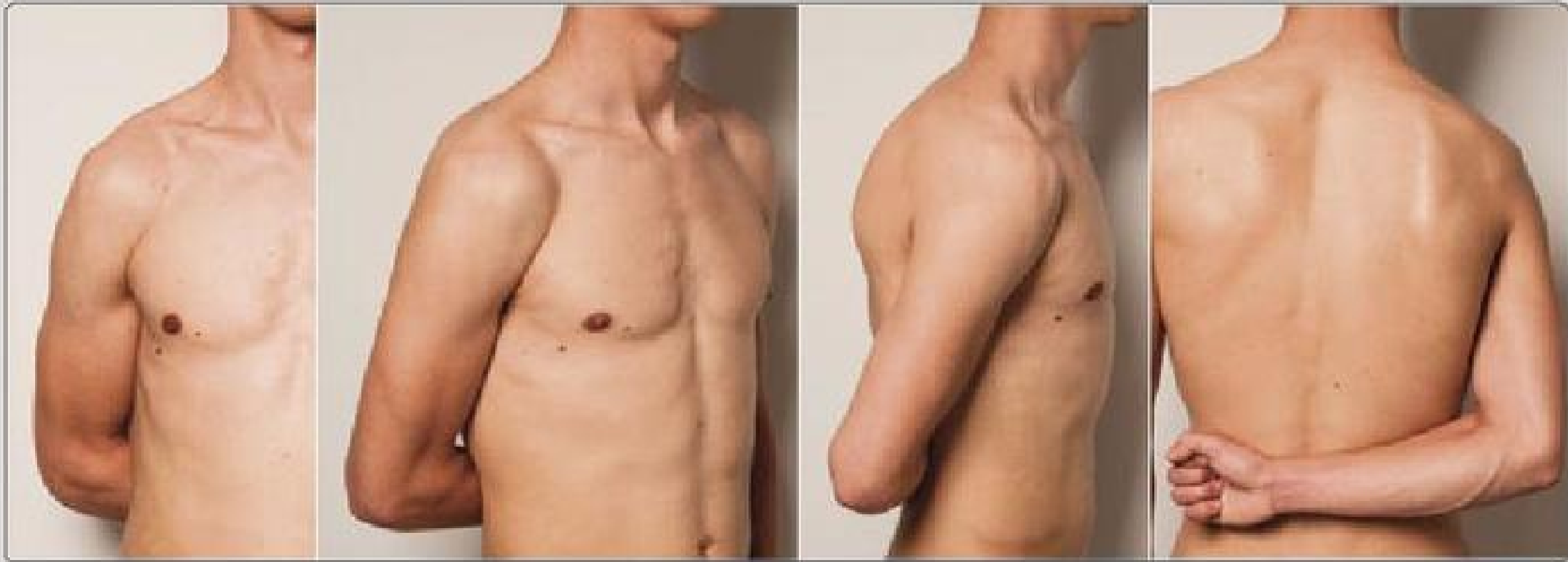

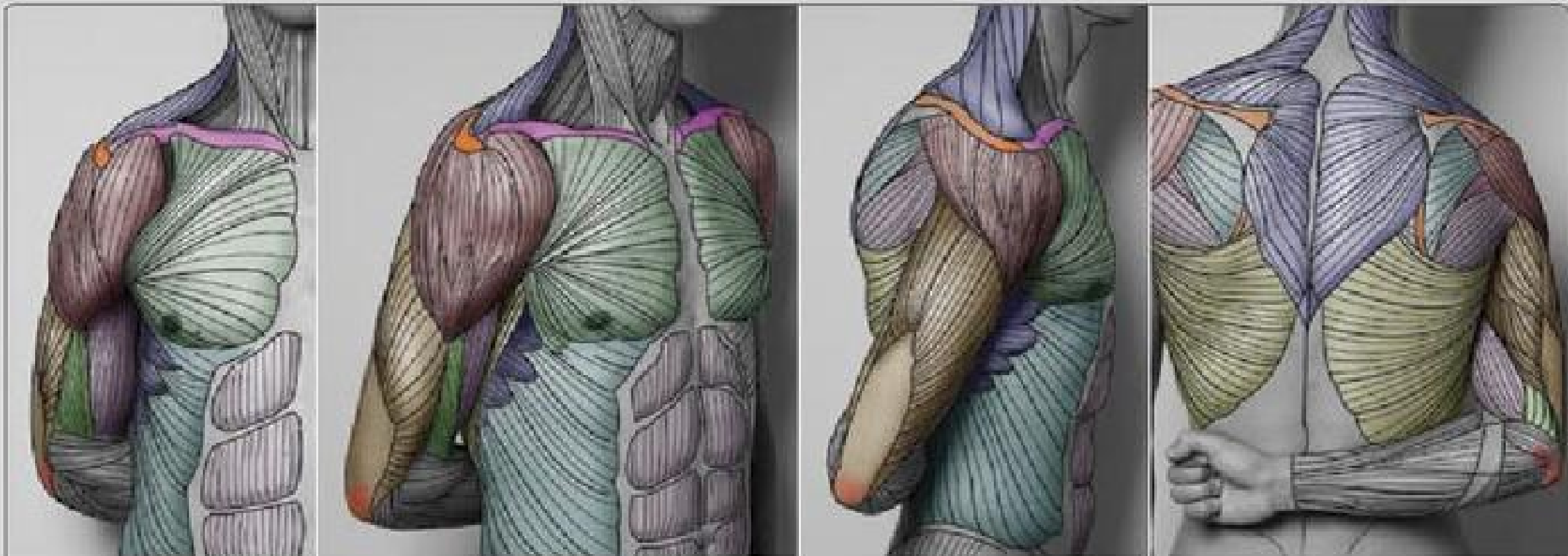

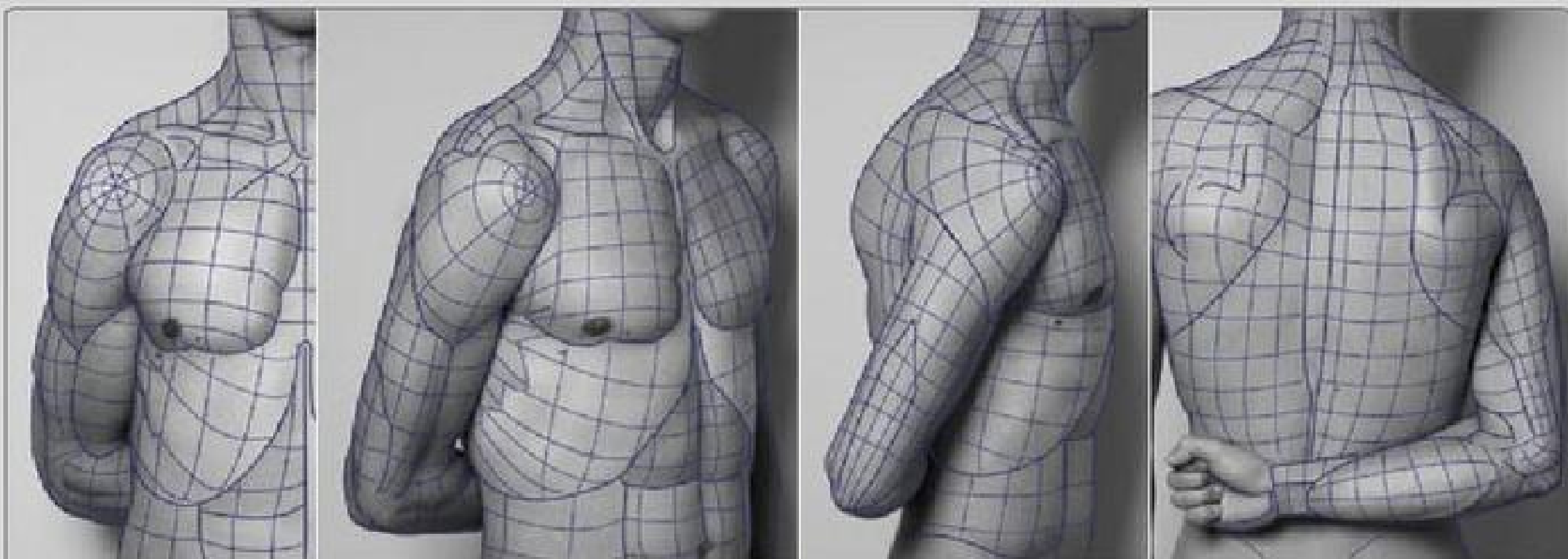

## LIFTING ARM HIGHER AND HIGHER





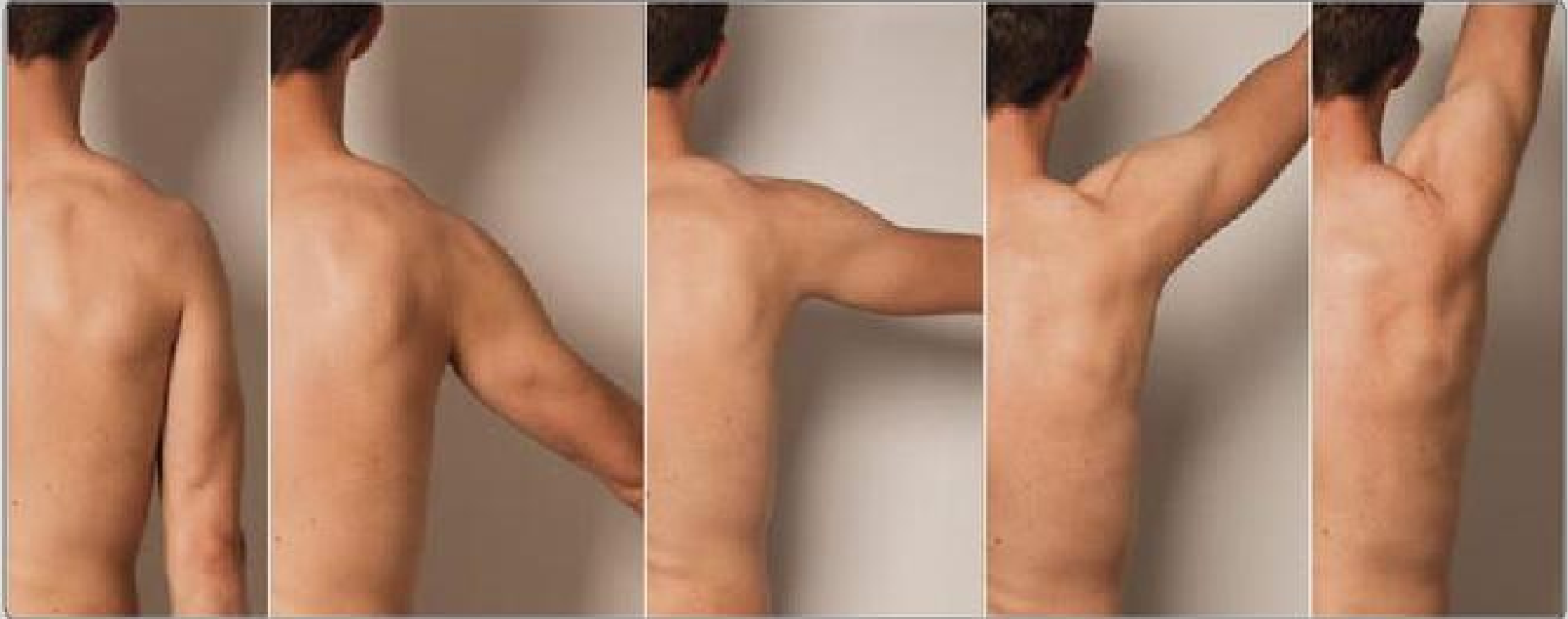

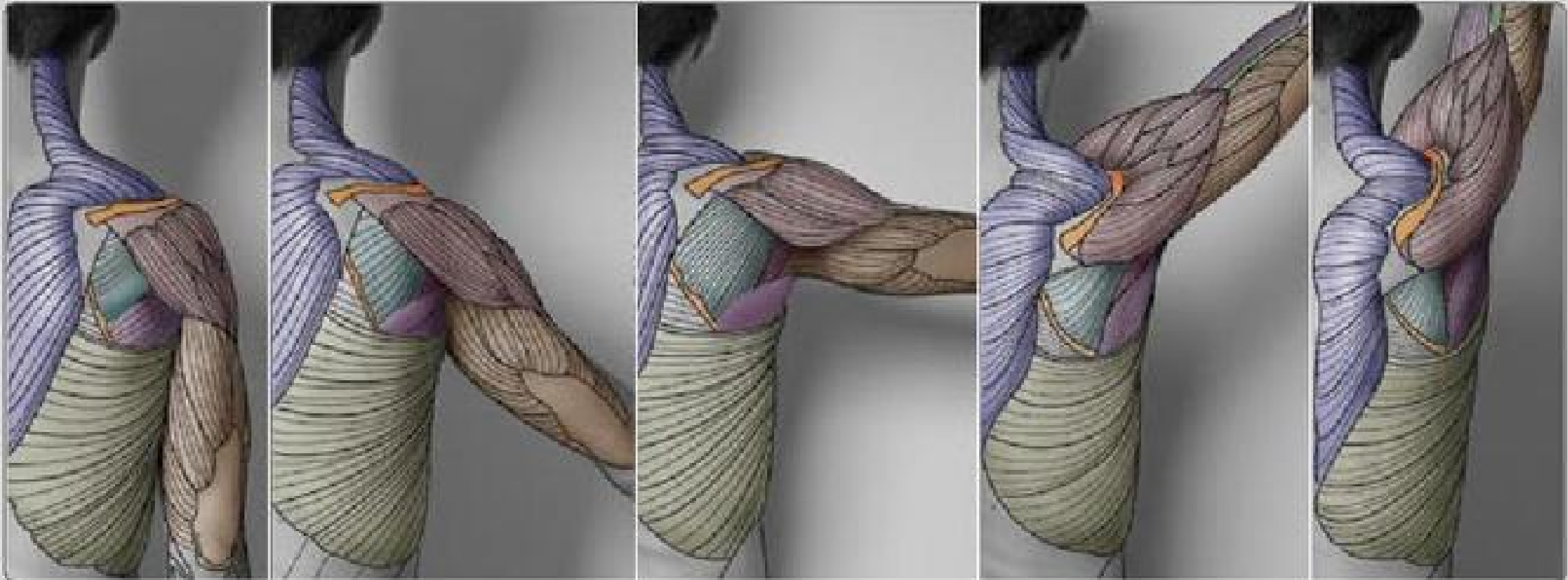

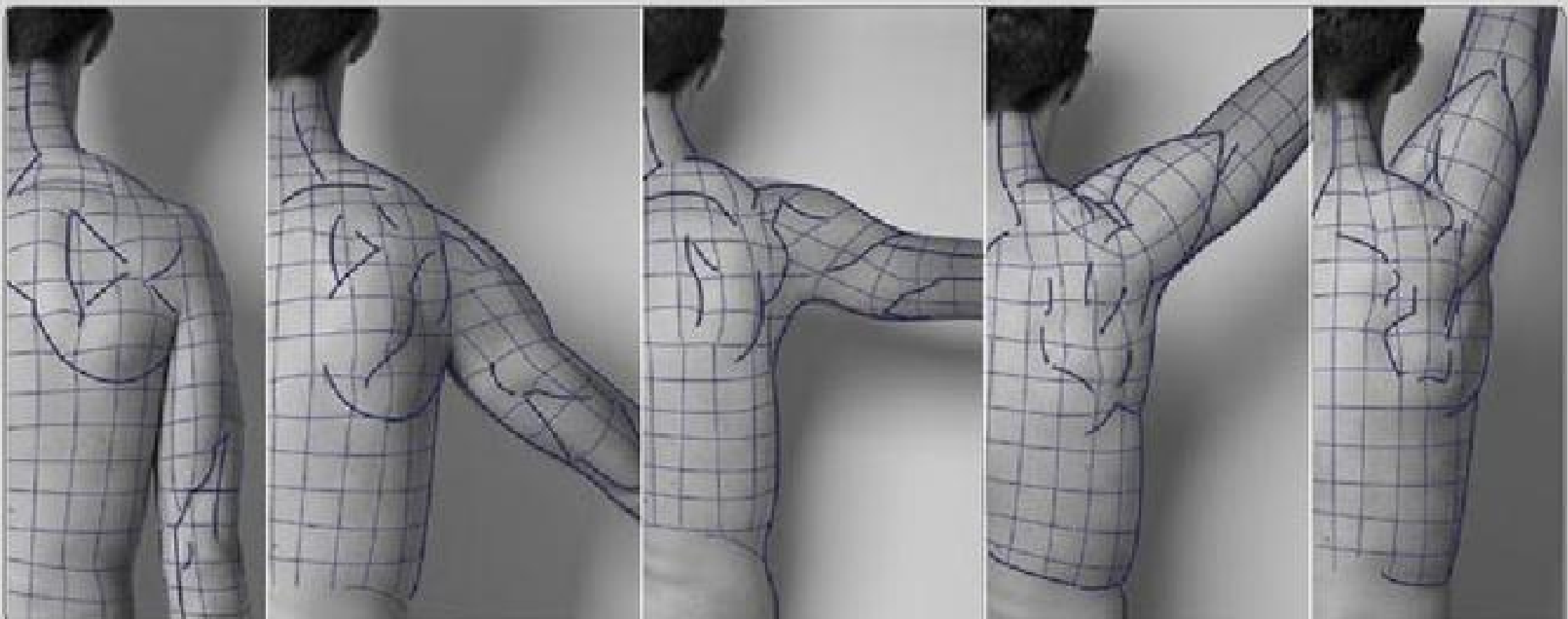

## HAND HOLDING OPPOSITE SHOULDER



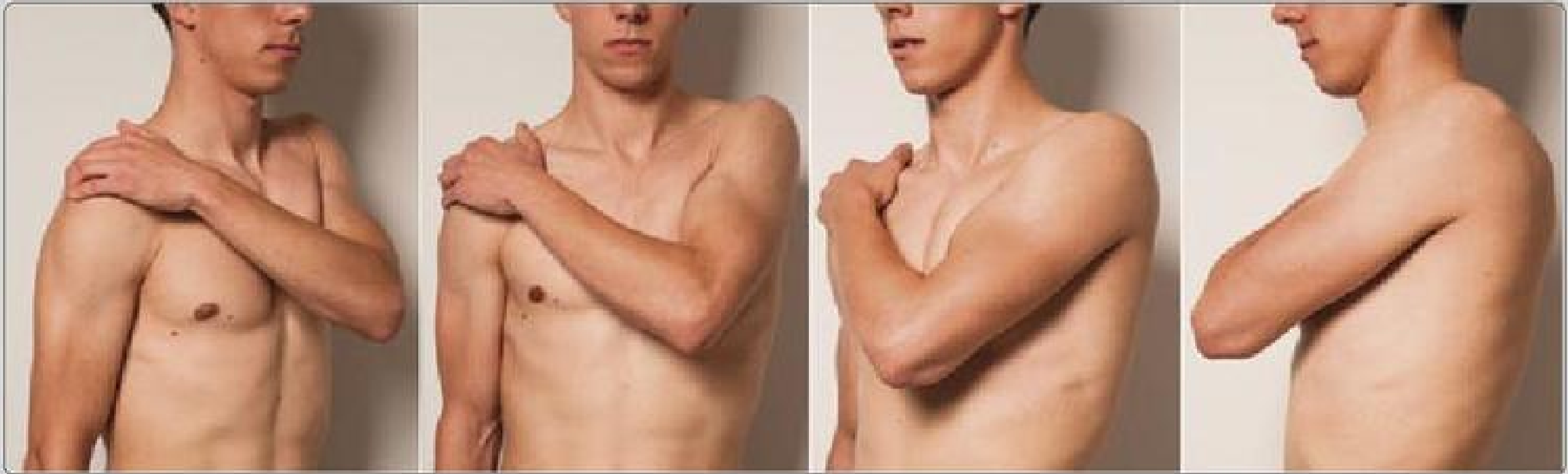

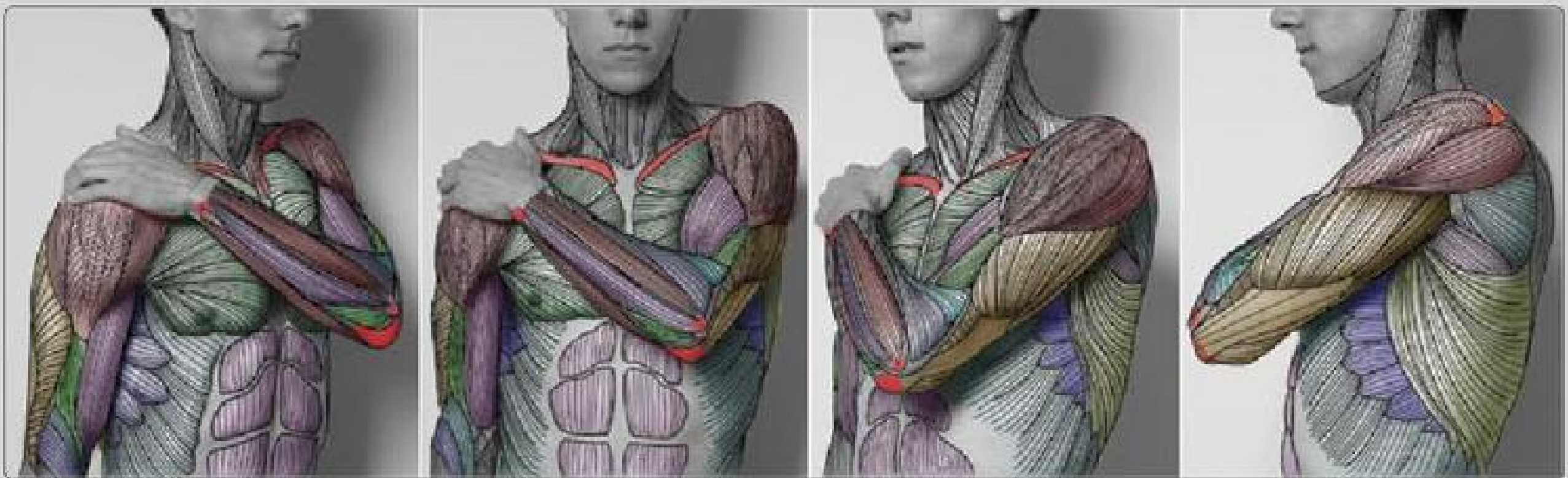

## LET'S FIND SHOULDER BLADES (SCAPULA)!

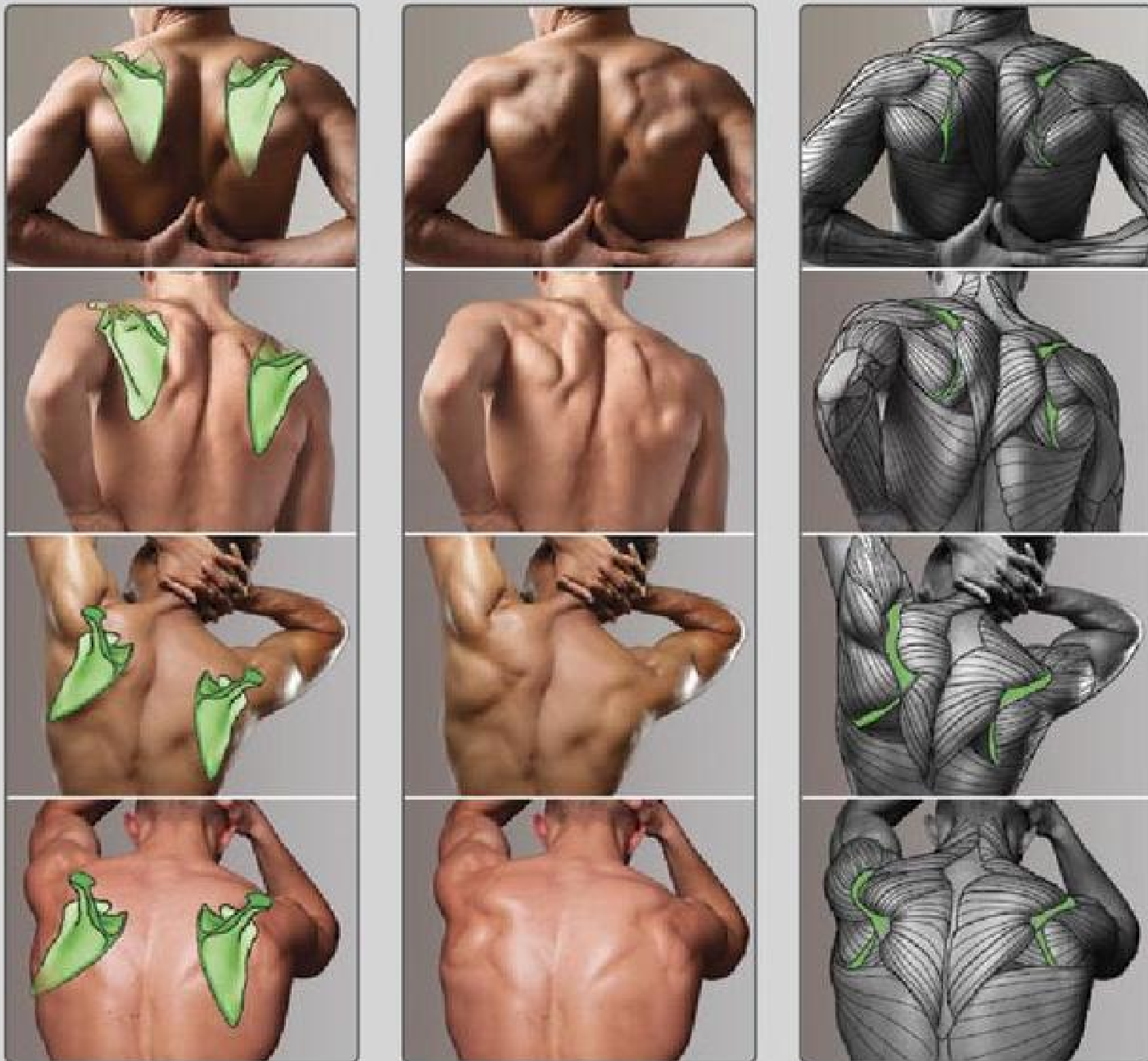

## ROTATION OF THE SHOULDER BLADE

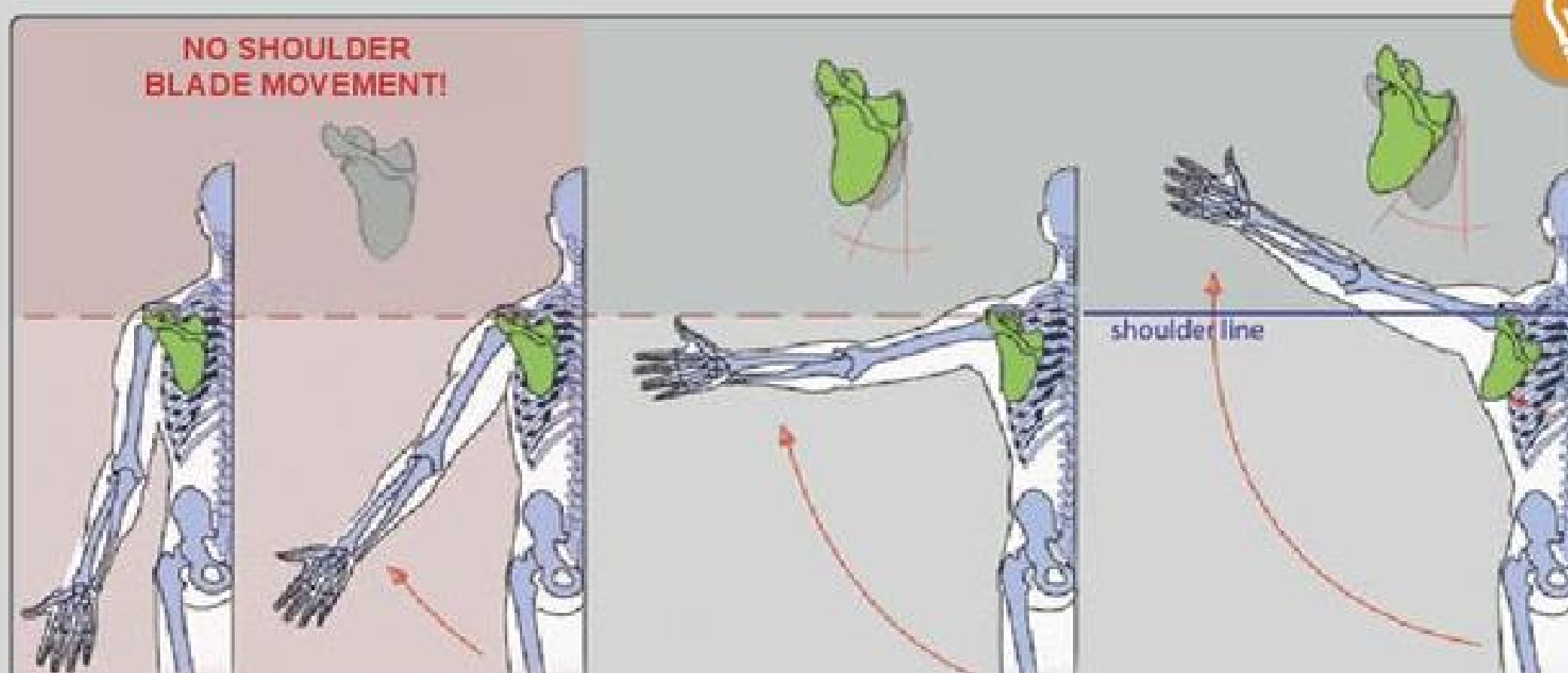

## PROPORTIONS OF TEENAGER AND CHILD

TEENAGER PROPORTIONS - 7 HEAD UNITS



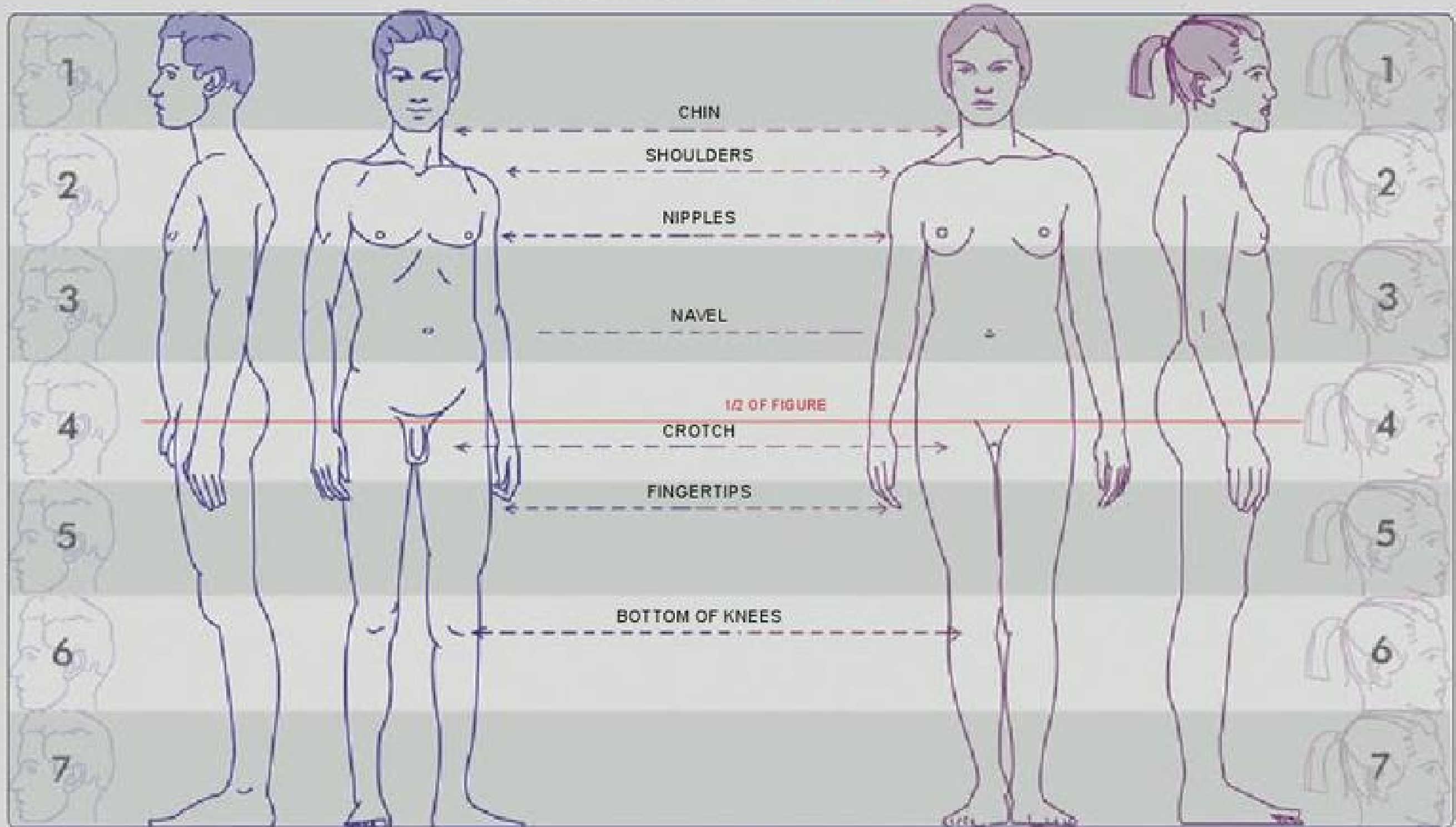

CHILD PROPORTIONS (AGES 8 - 12) - 6 HEAD UNITS



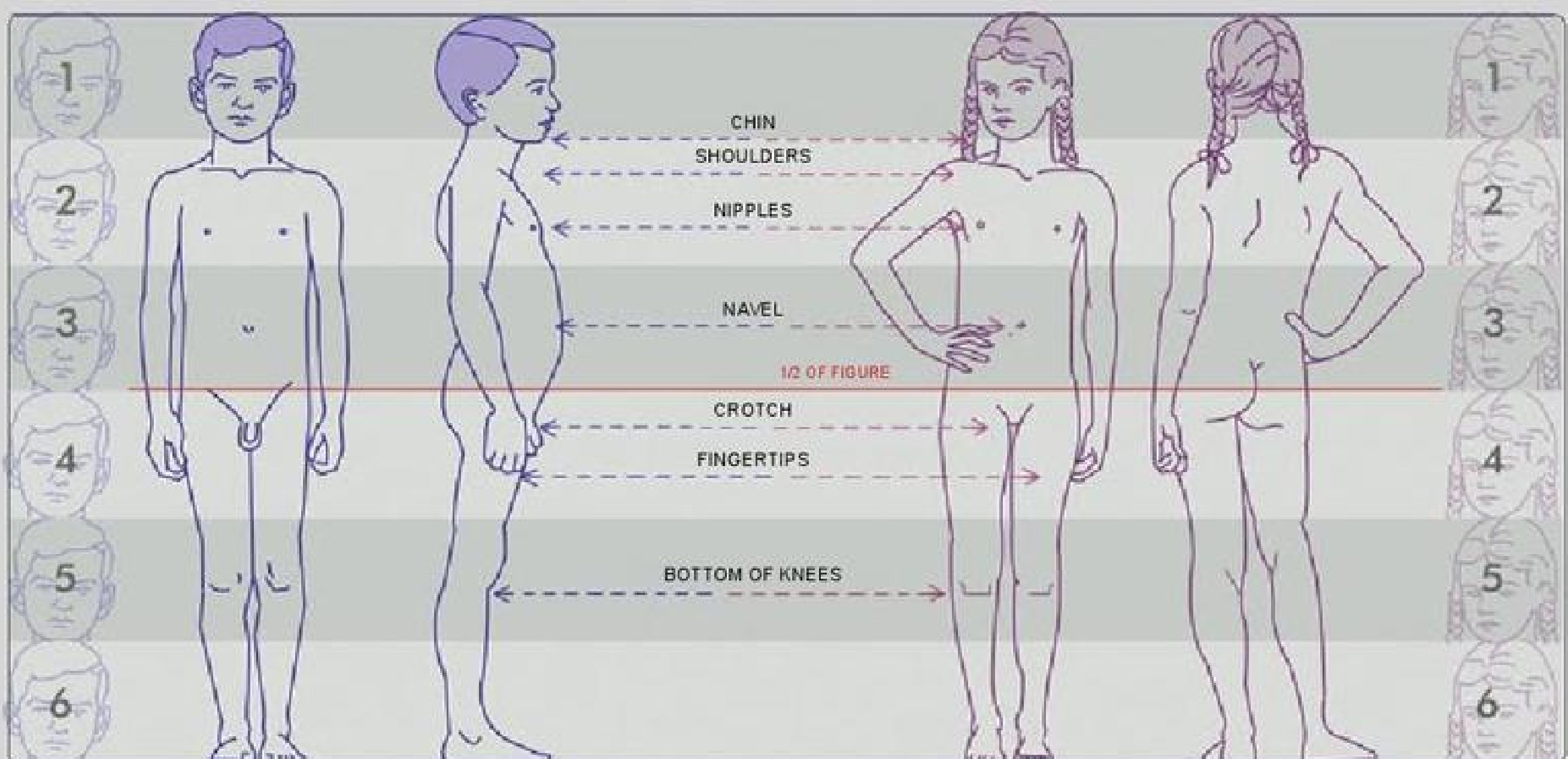

# PROPORTIONS OF ADULT MALE AND FEMALE

IDEALIZED ADULT PROPORTIONS - 8 HEAD UNITS



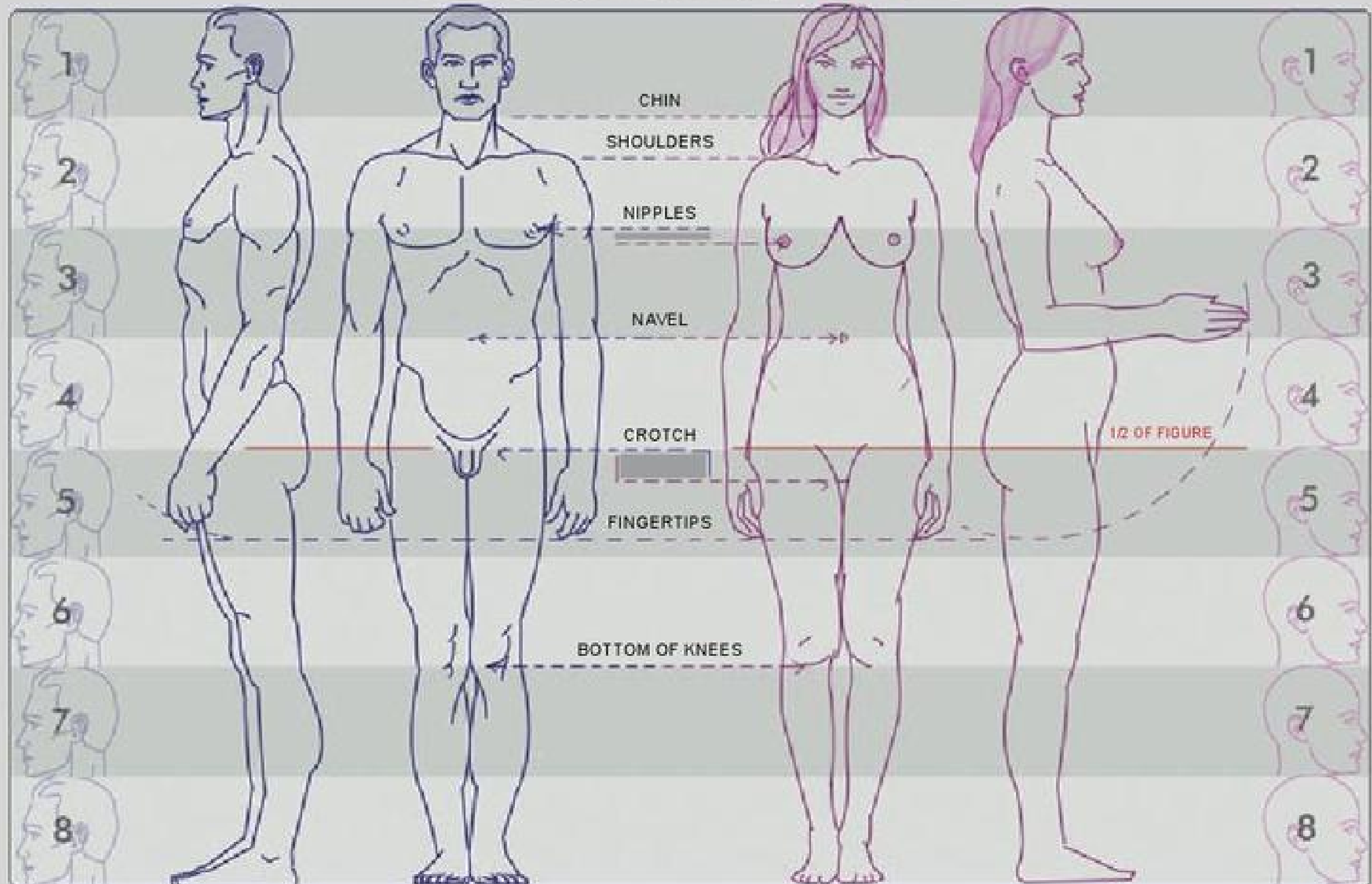

REALISTIC ADULT PROPORTIONS - 7.5 HEAD UNITS



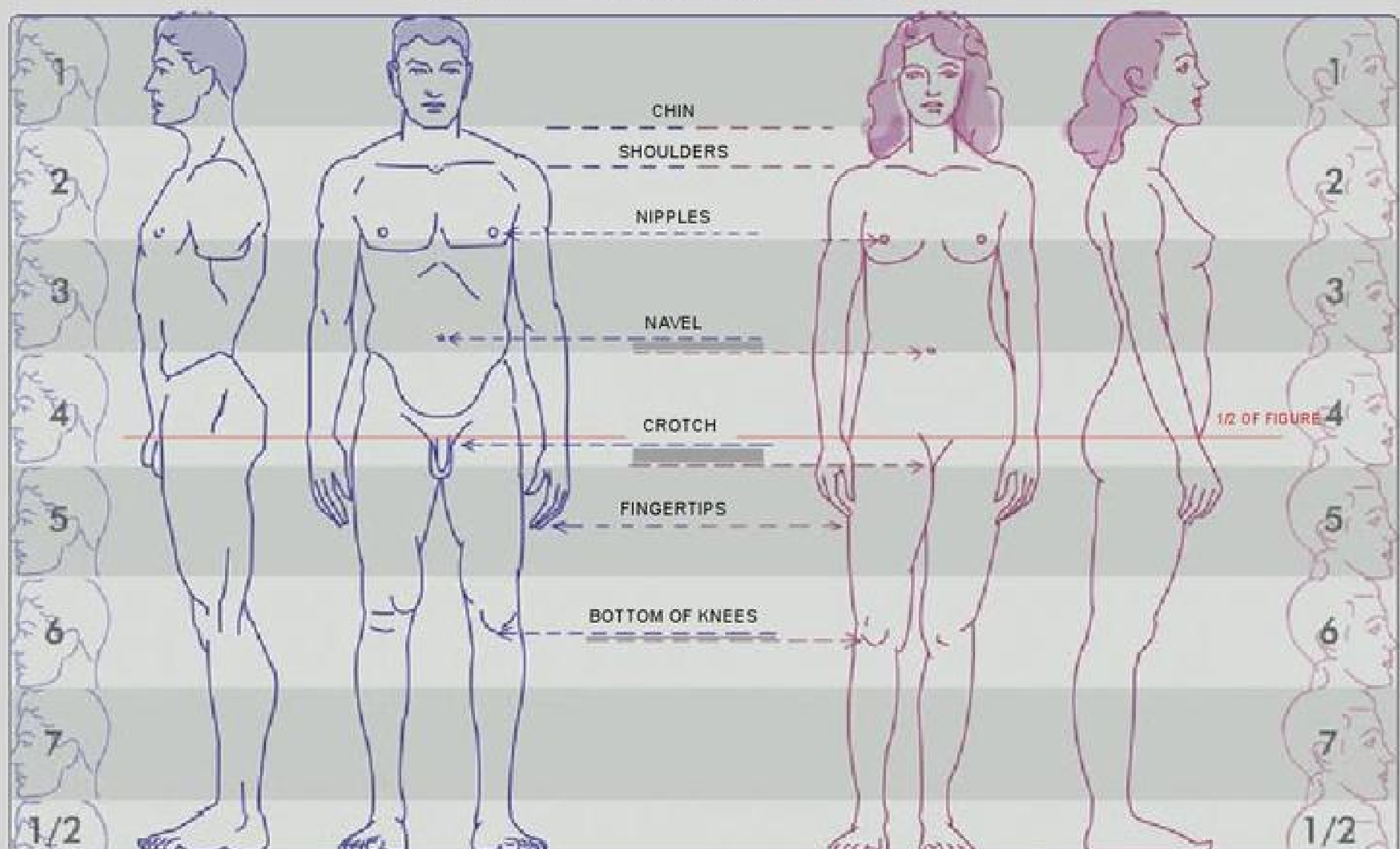

## PROPORTIONS OF CHILD, TODDLER, NEWBORN AND SENIOR

CHILD: **5.5 HEAD** UNITS



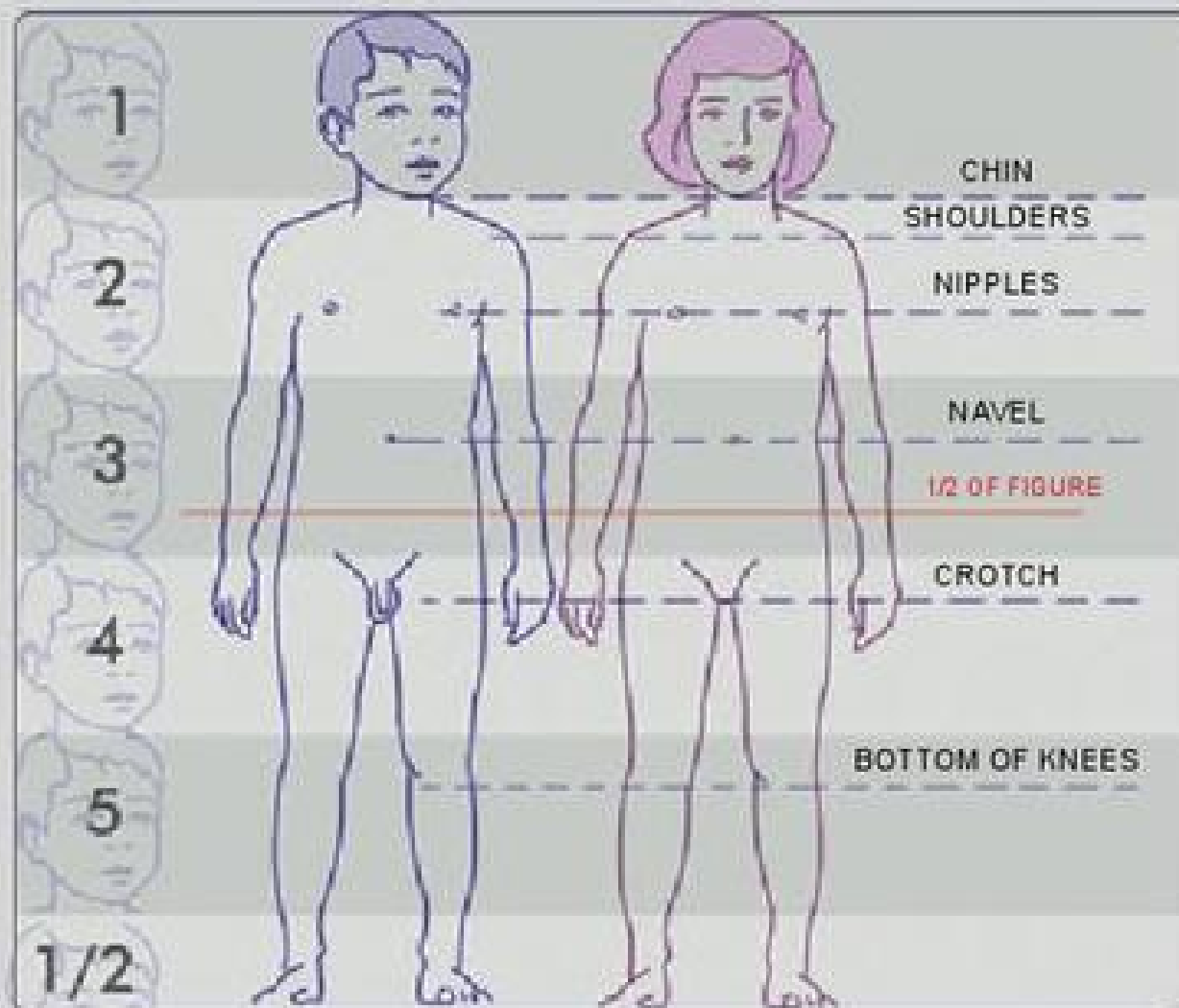

TODDLER: **5 HEAD** UNITS



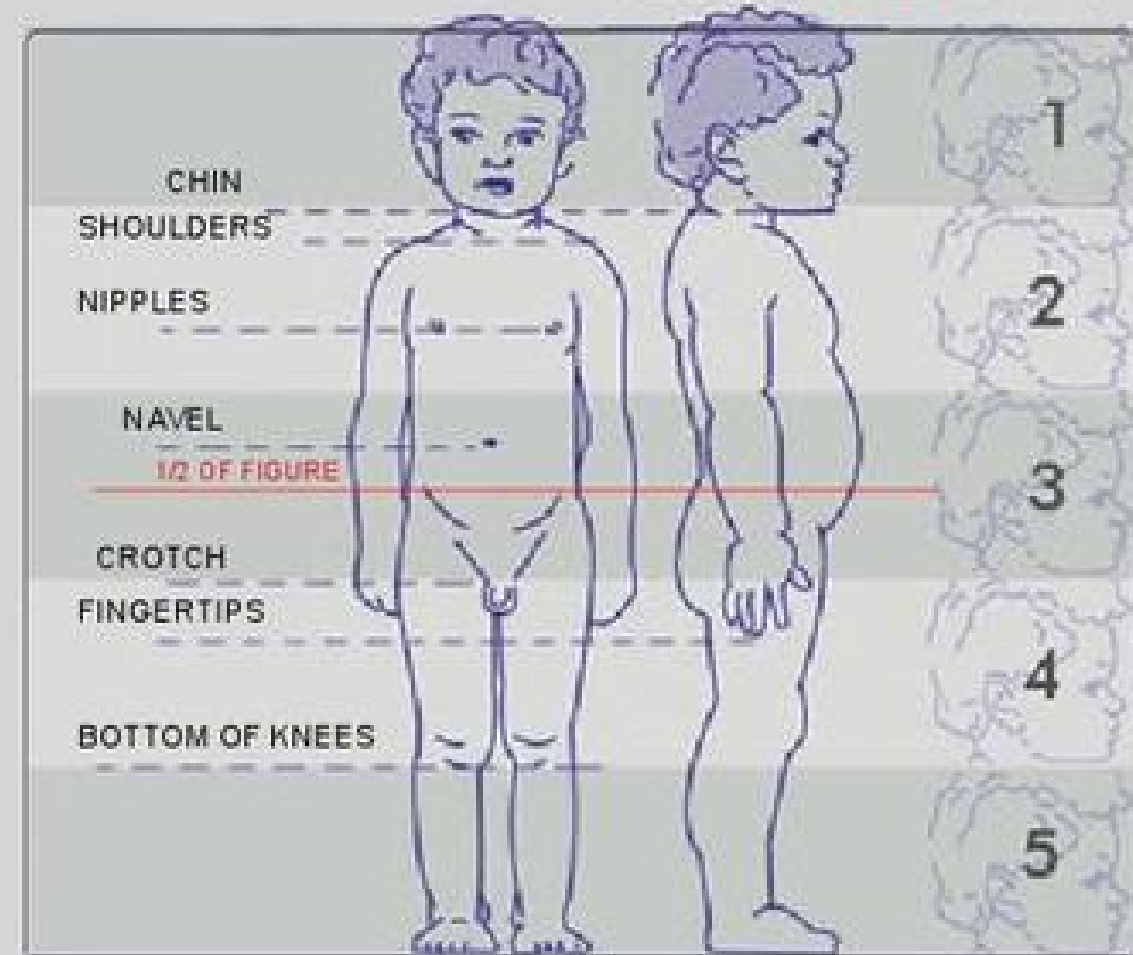

NEWBORN: **4 HEAD** UNITS

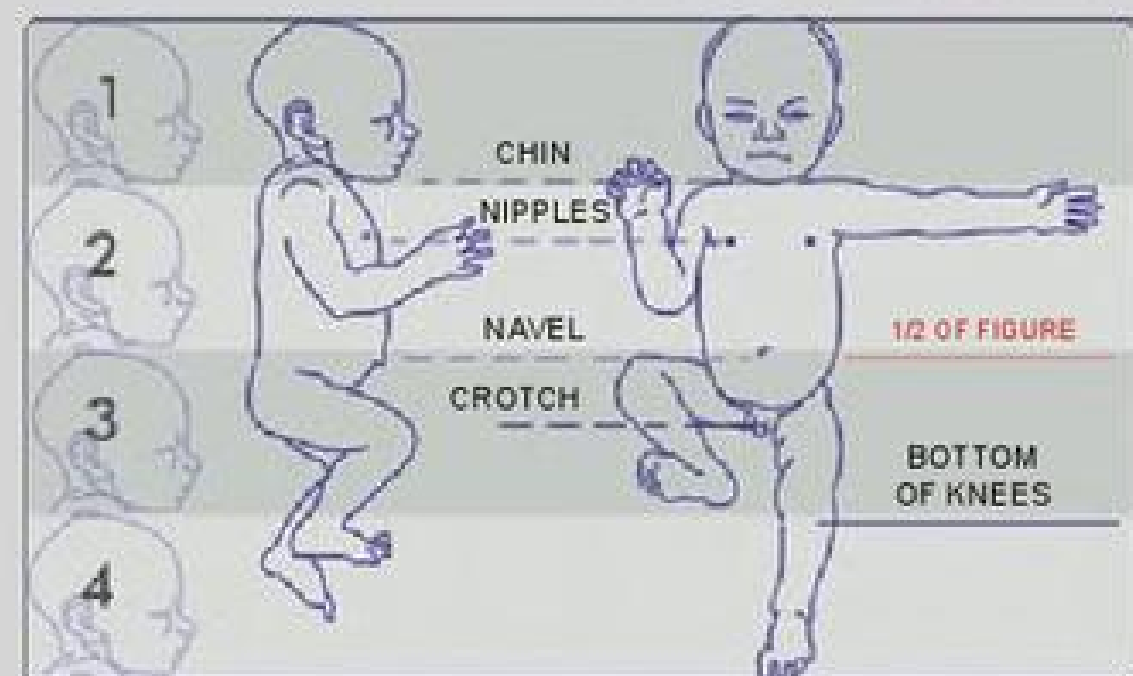

SENIOR: **7 HEAD** UNITS





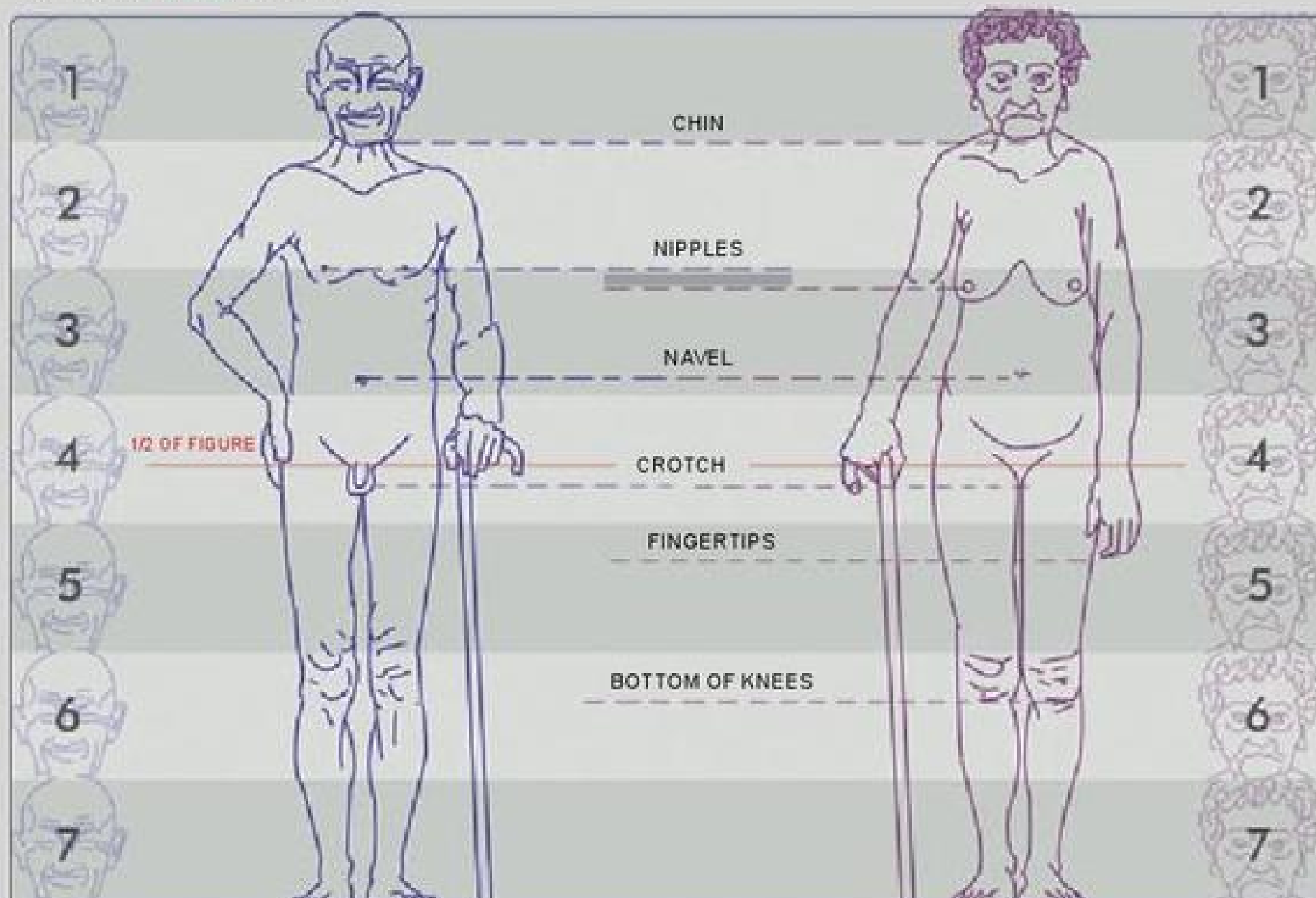

## MAJOR SKULL BONES



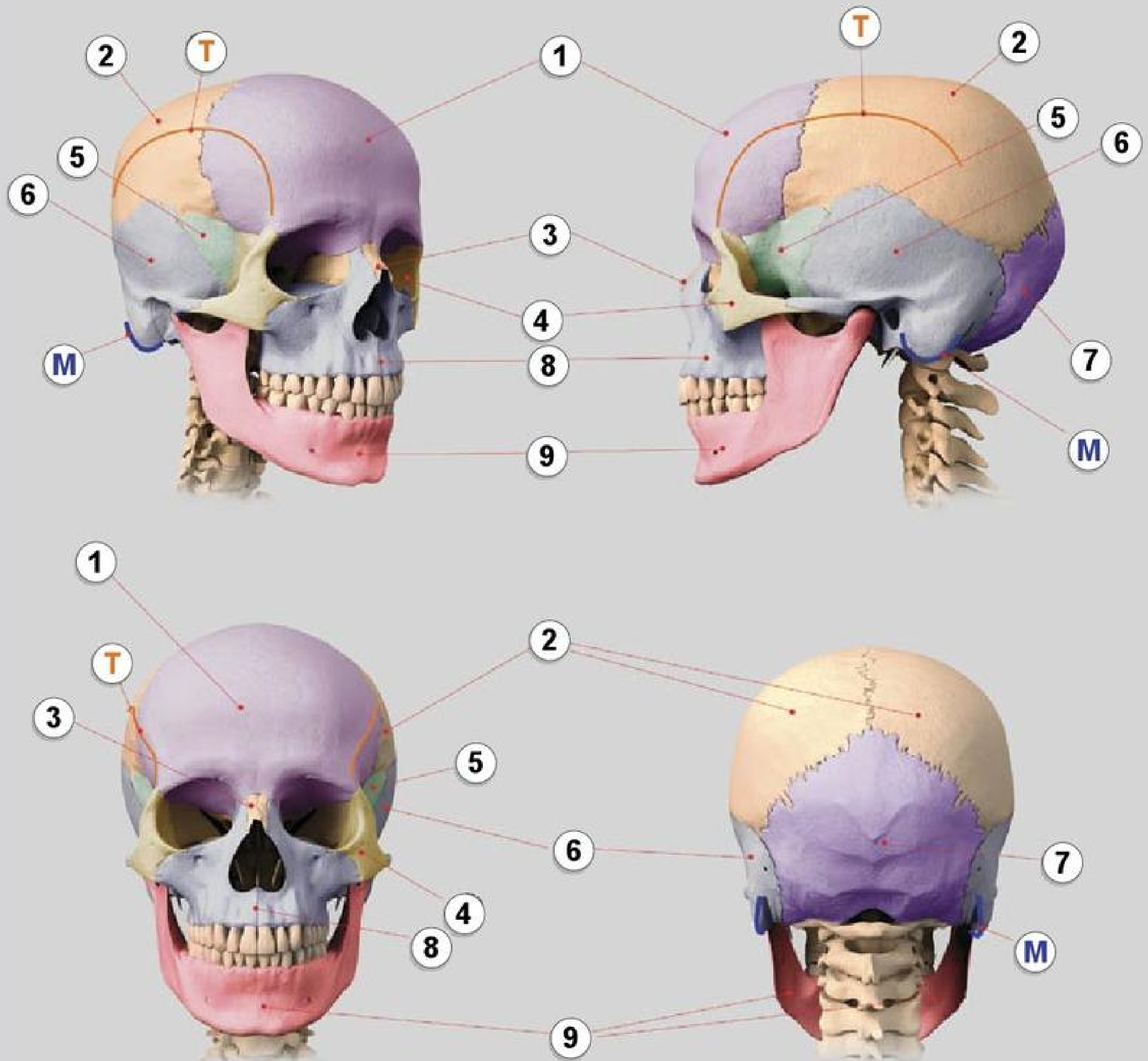

|          |               |          |                 |          |                |
|----------|---------------|----------|-----------------|----------|----------------|
| <b>1</b> | FRONTAL BONE  | <b>4</b> | ZYGOMATIC BONE  | <b>7</b> | OCCIPITAL BONE |
| <b>2</b> | PARIETAL BONE | <b>5</b> | SPHENOID BONE   | <b>8</b> | MAXILLA BONE   |
| <b>3</b> | NASAL BONE    | <b>6</b> | TEMPORAL BONE   | <b>9</b> | MANDIBLE BONE  |
| <b>T</b> | TEMPORAL LINE | <b>M</b> | MASTOID PROCESS |          |                |

## MAJOR HEAD MUSCLES

i



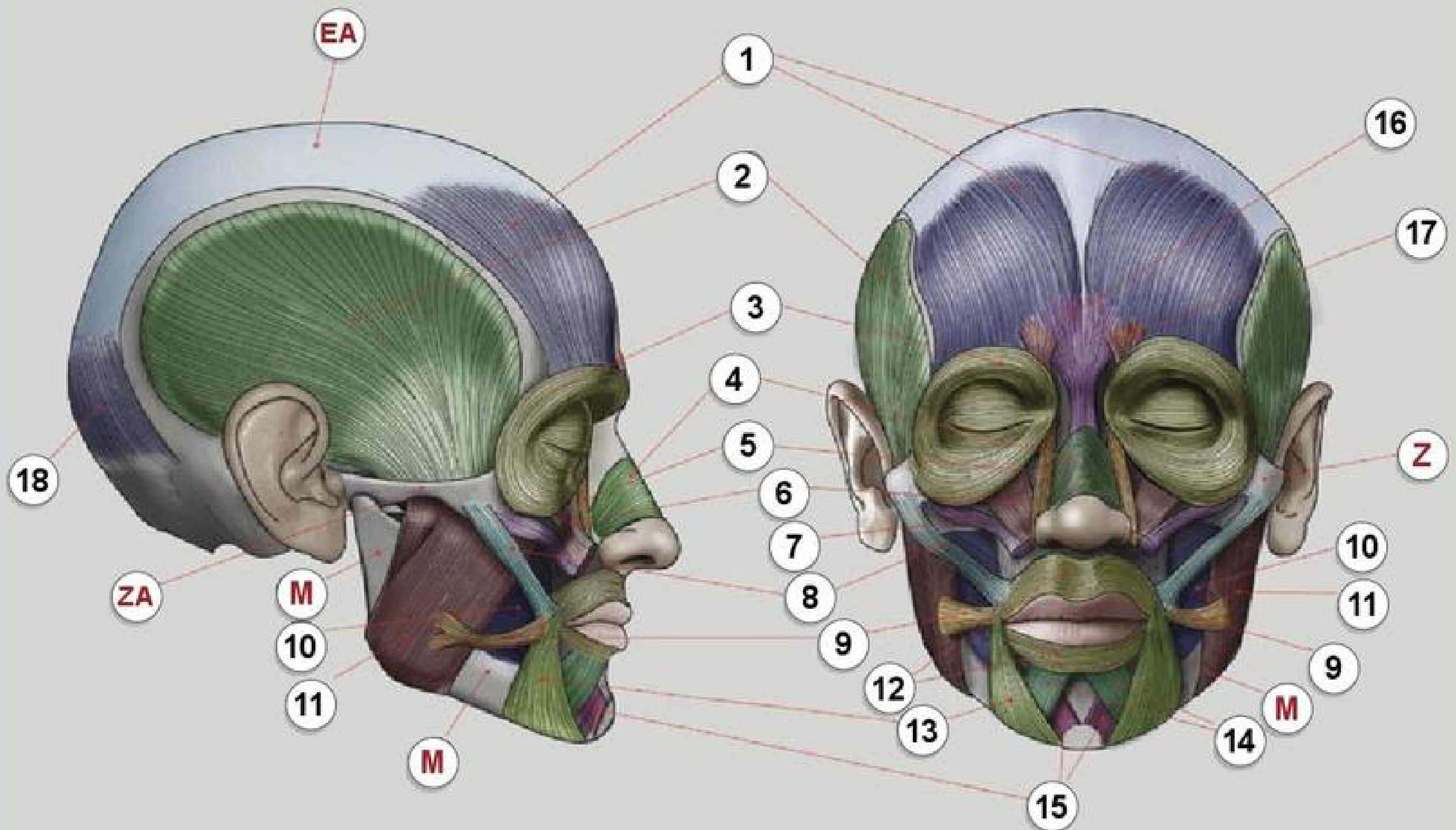

1 FRONTALIS MUSCLE

2 TEMPORAL MUSCLE

3 ORBICULARIS OCULI MUSCLE

4 NASALIS MUSCLE

5 OTTO'S MUSCLE

6 LEVATOR LABII SUPERIORIS MUSCLE

7 ZYGOMATICUS MINOR MUSCLE

8 ZYGOMATICUS MAJOR MUSCLE

9 RISORII MUSCLE

10 BUCCINATOR MUSCLE

M MANDIBLE (LOWER JAW)

11 MASSETER MUSCLE

12 ORBICULARIS ORIS MUSCLE

13 DEPRESSOR ANGULI ORIS MUSCLE

14 DEPRESSOR LABII INFERIORIS MUSCLE

15 MENTALIS MUSCLE

16 PROCERUS MUSCLE

17 CORRUGATOR MUSCLE

18 OCCIPITALIS MUSCLE

Z ZYGOMATIC BONE

ZA ZYGOMATIC ARCH

EA EPICRANIAL APONEUROSIS

## MAIN NECK MUSCLES



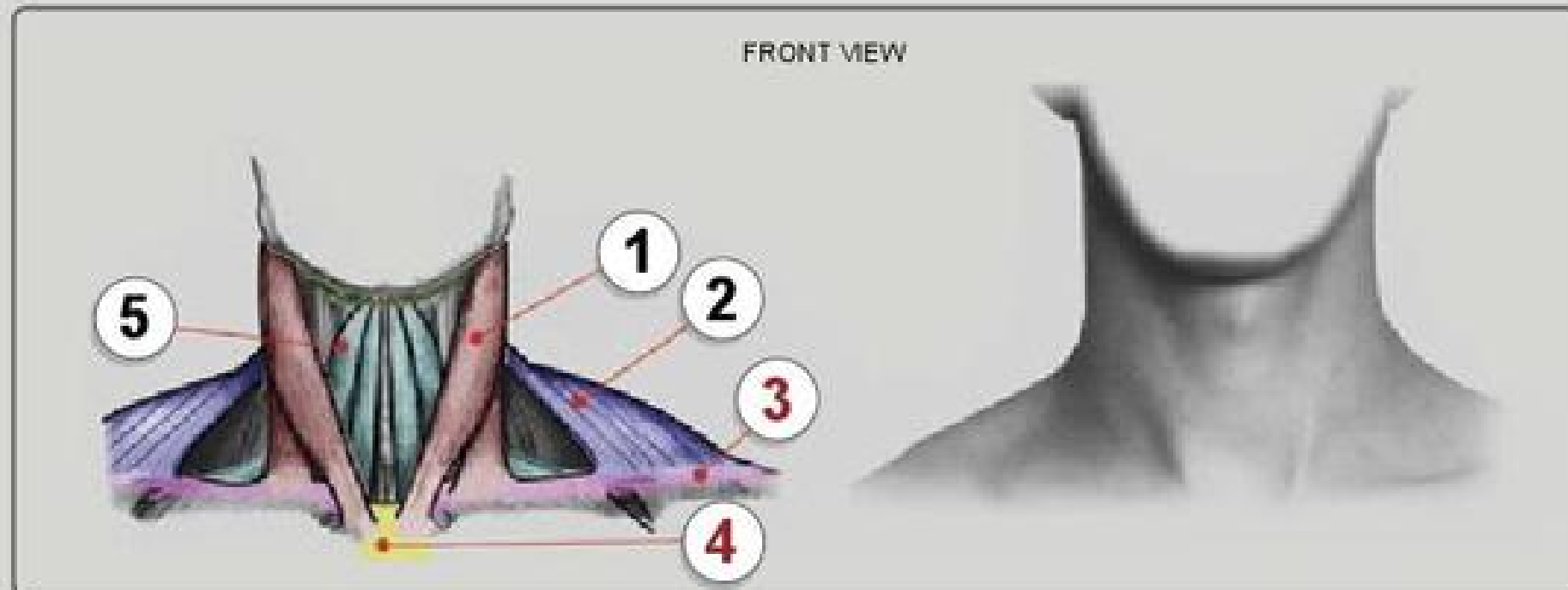

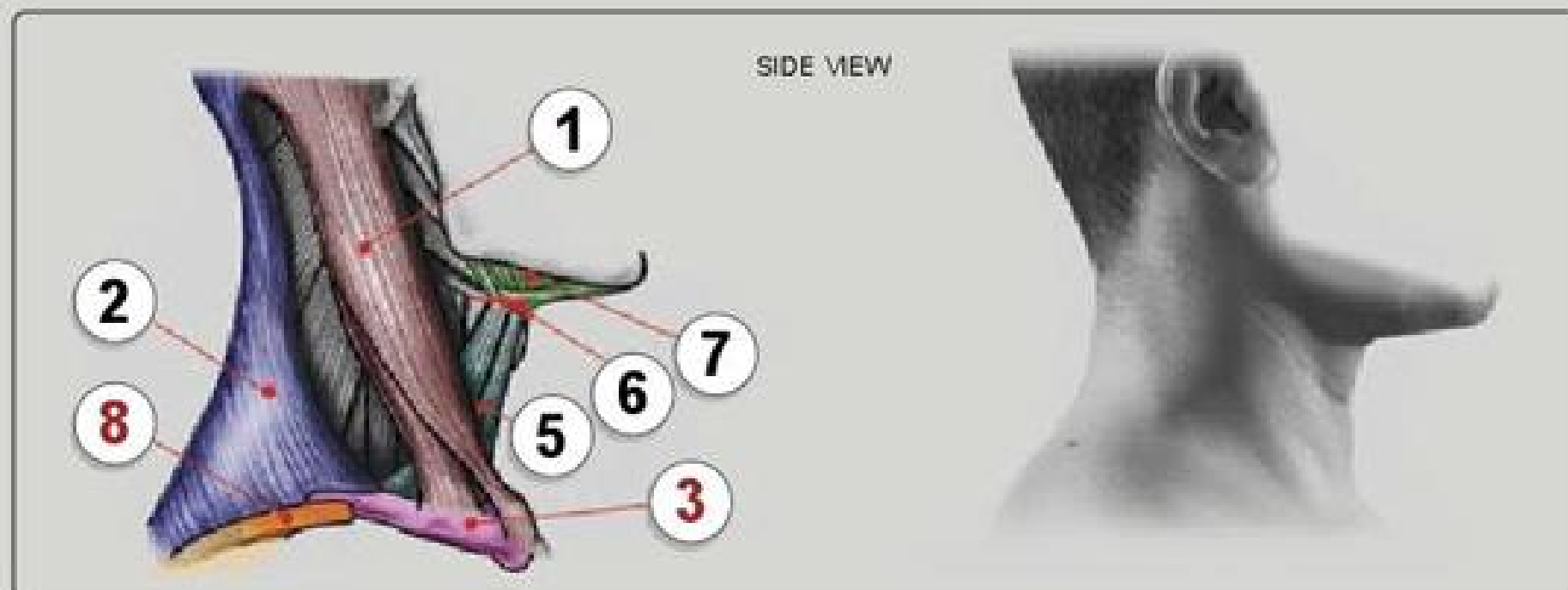

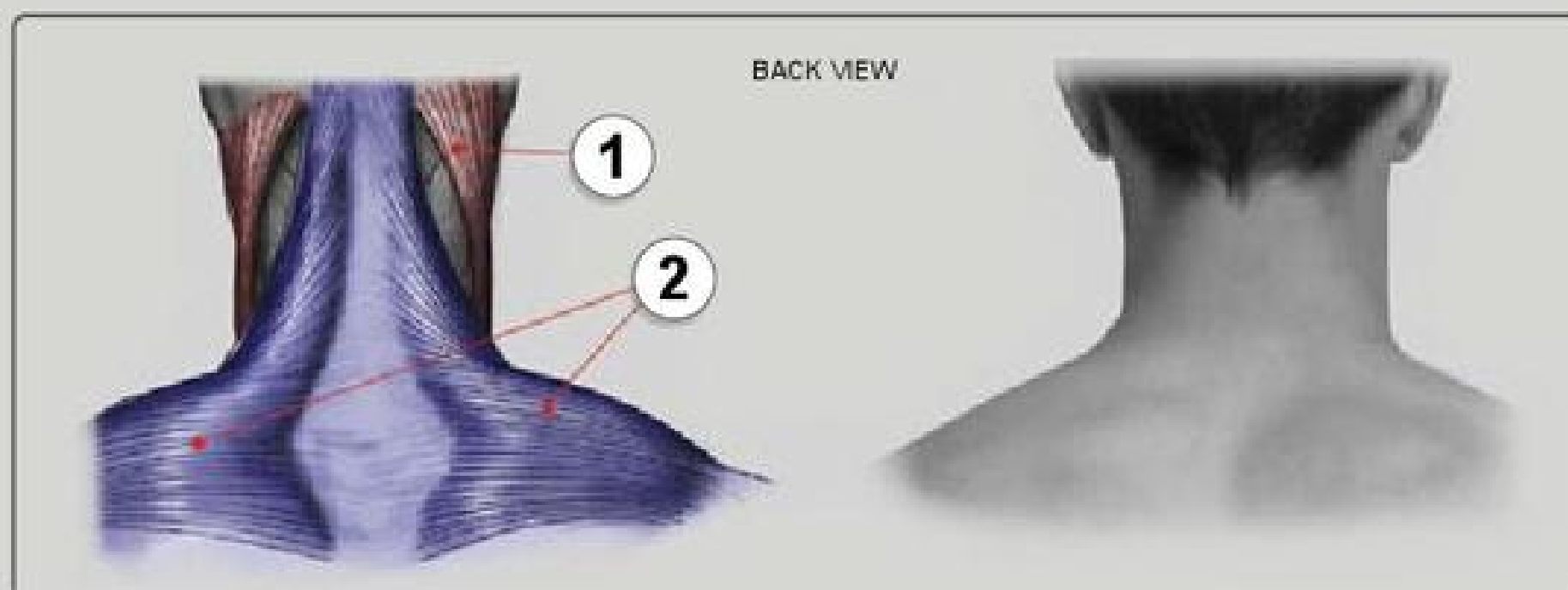

- |                                 |                               |                                   |
|---------------------------------|-------------------------------|-----------------------------------|
| <b>1</b> STERNOCLEIDOMASTOID    | <b>4</b> CHEST BONE (STERNUM) | <b>7</b> SUPRAHYOID MUSCLES       |
| <b>2</b> TRAPEZIUS              | <b>5</b> INFRAHYOID MUSCLES   | <b>8</b> SHOULDER BLADE (SCAPULA) |
| <b>3</b> COLLAR BONE (CLAVICLE) | <b>6</b> HYOID BONE           |                                   |

## MAIN NECK MUSCLES



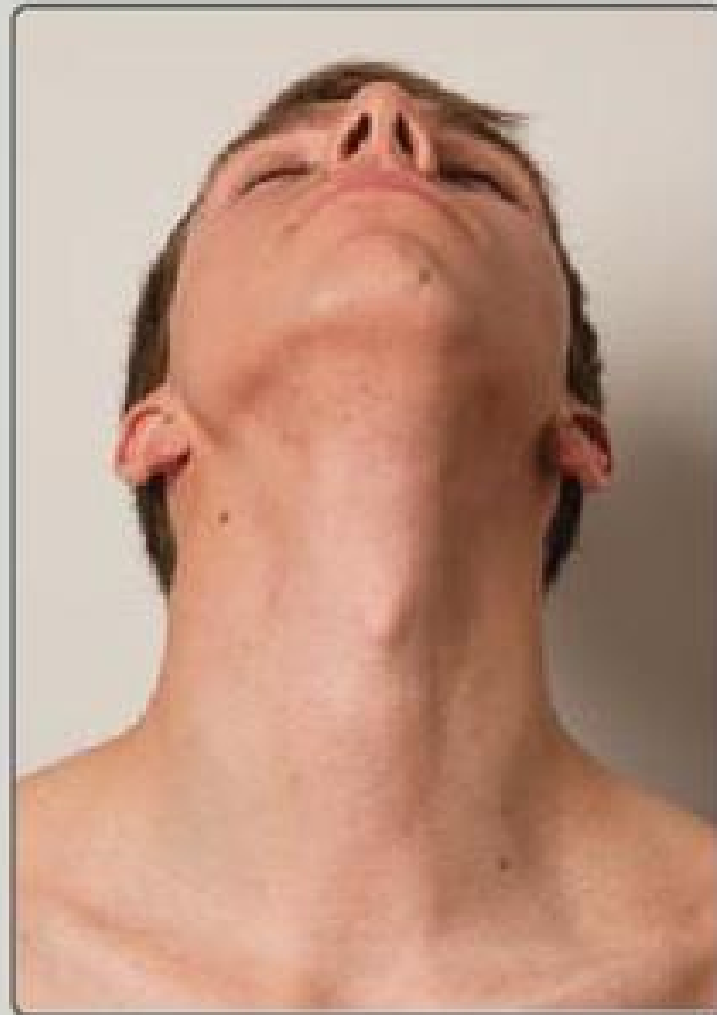

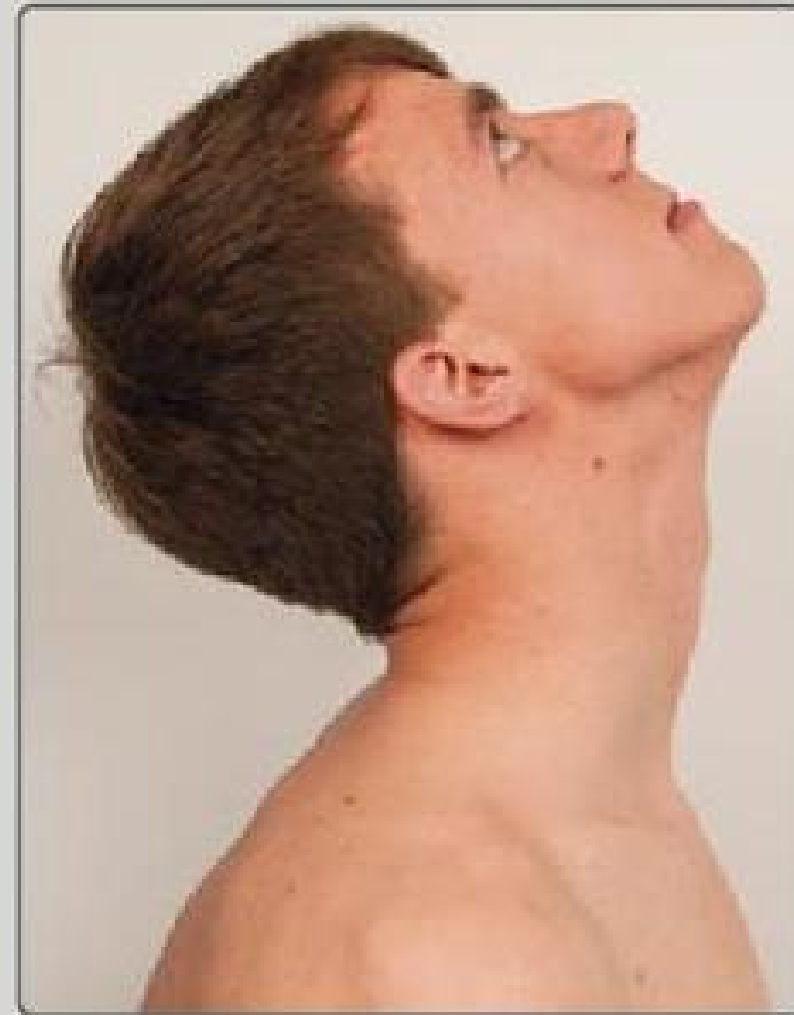

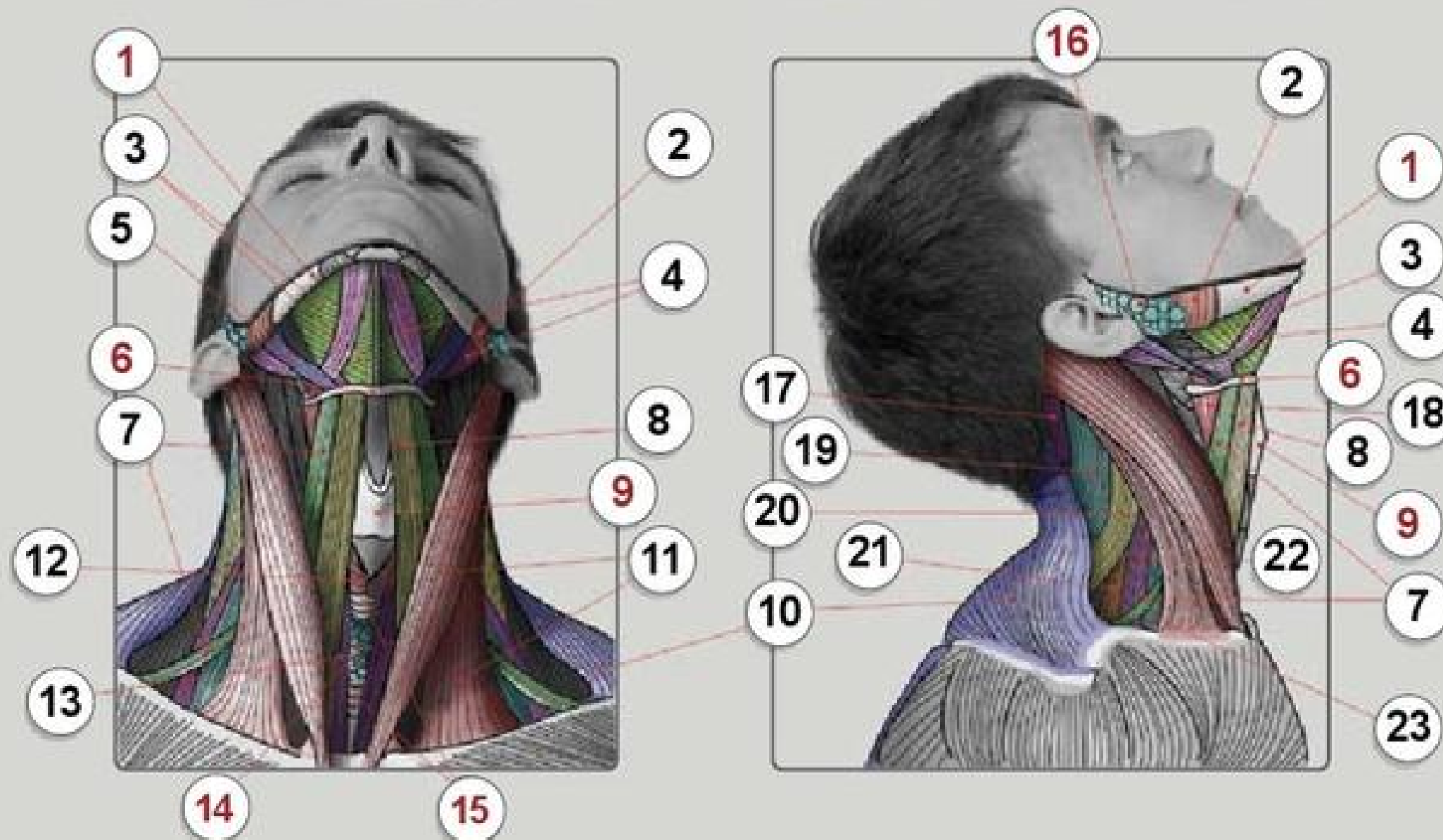

**1** LOWER JAW (MANDIBLE)

**2** MASSETER

**3** MYLOHYOID

**4** DIGASTRIC

**5** STYLOHYOID

**6** HYOID BONE

**7** OMOHYOID

**8** STERNOHYOID

**9** ADAM'S APPLE (LARYNGEAL PROMINENCE)

**10** TRAPEZIUS

**11** STERNOCLEIDOMASTOID

**12** CRICOTHYROID

**13** STERNOTHYROID

**14** THYROID GLAND

**15** TRACHEA

**16** PAROTID GLAND

**17** SEMISPINALIS CAPITIS

**18** HYOGLOSSUS

**19** SPLENIUS CAPITIS

**20** LEVATOR SCAPULAE

**21** SCALENUS POSTERIOR

**22** SCALENUS MEDIUS

**23** SCALENUS ANTERIOR

## SHAPES THAT FORM A SKULL

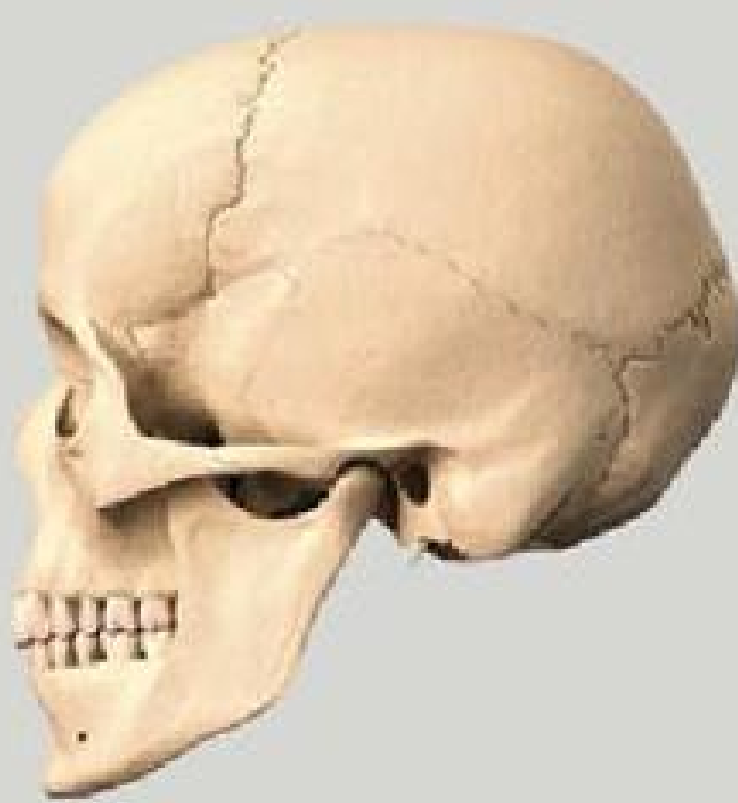

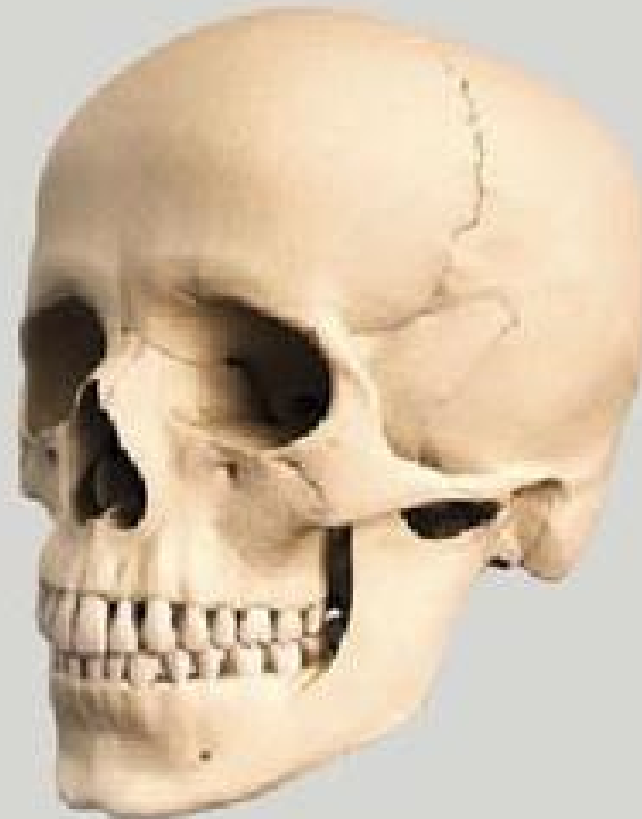

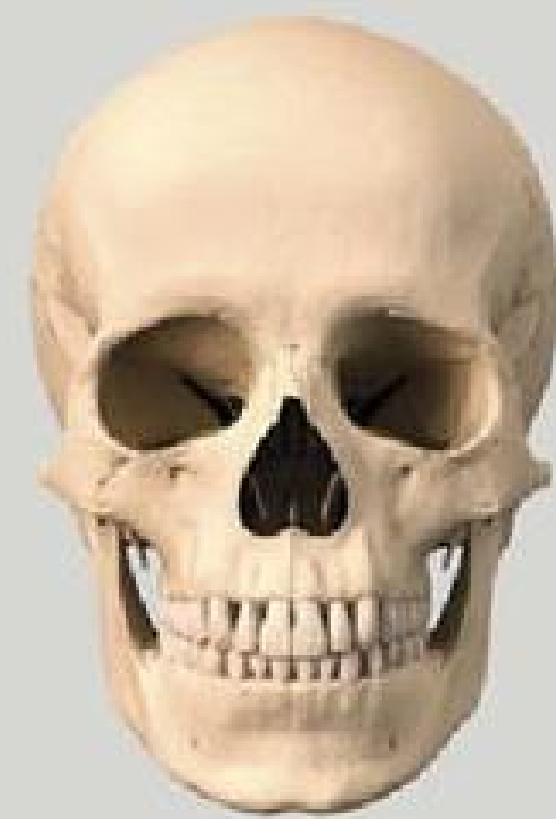

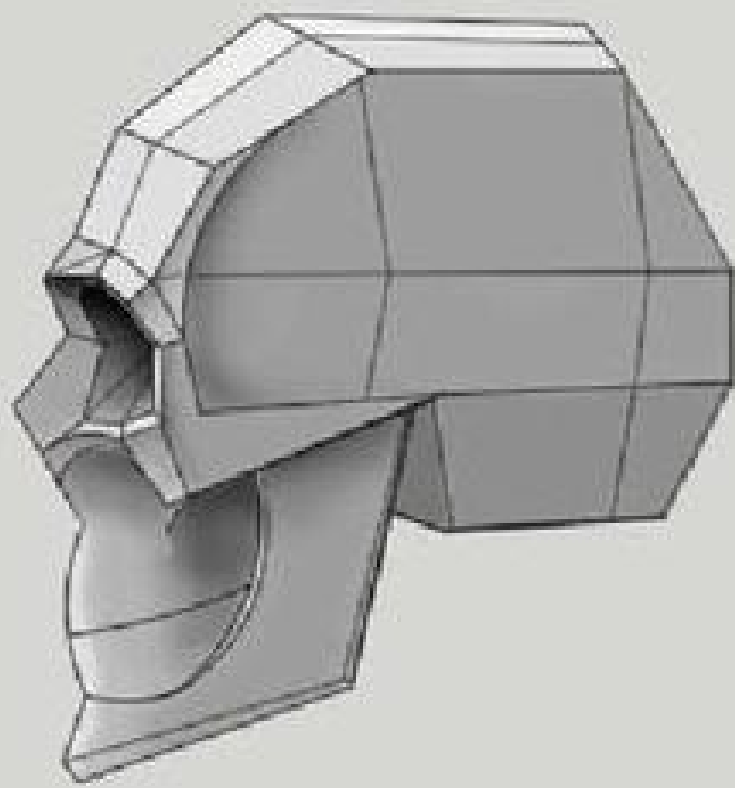

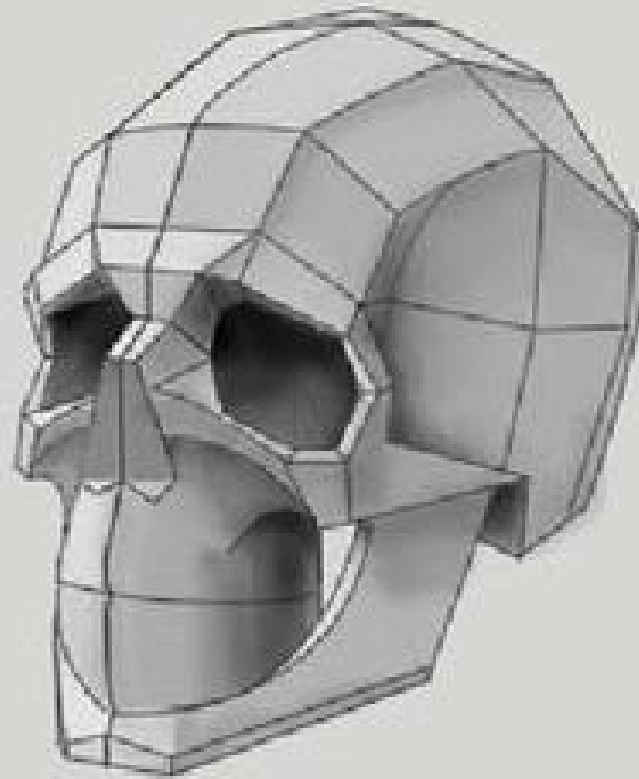

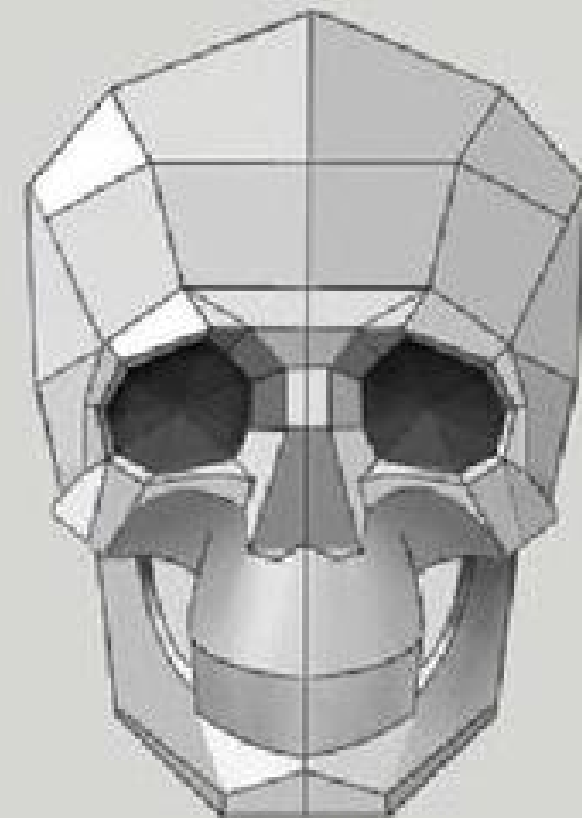

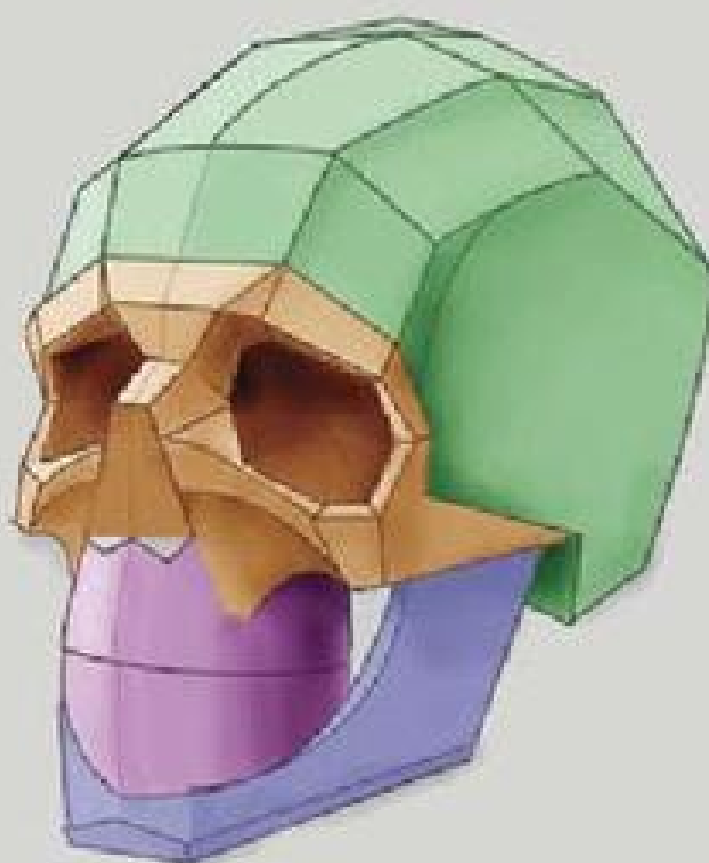

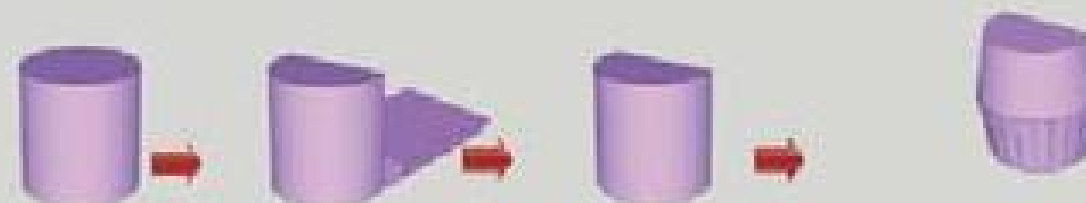

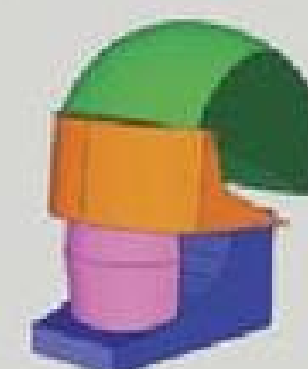

## MODELING A 3D SKULL

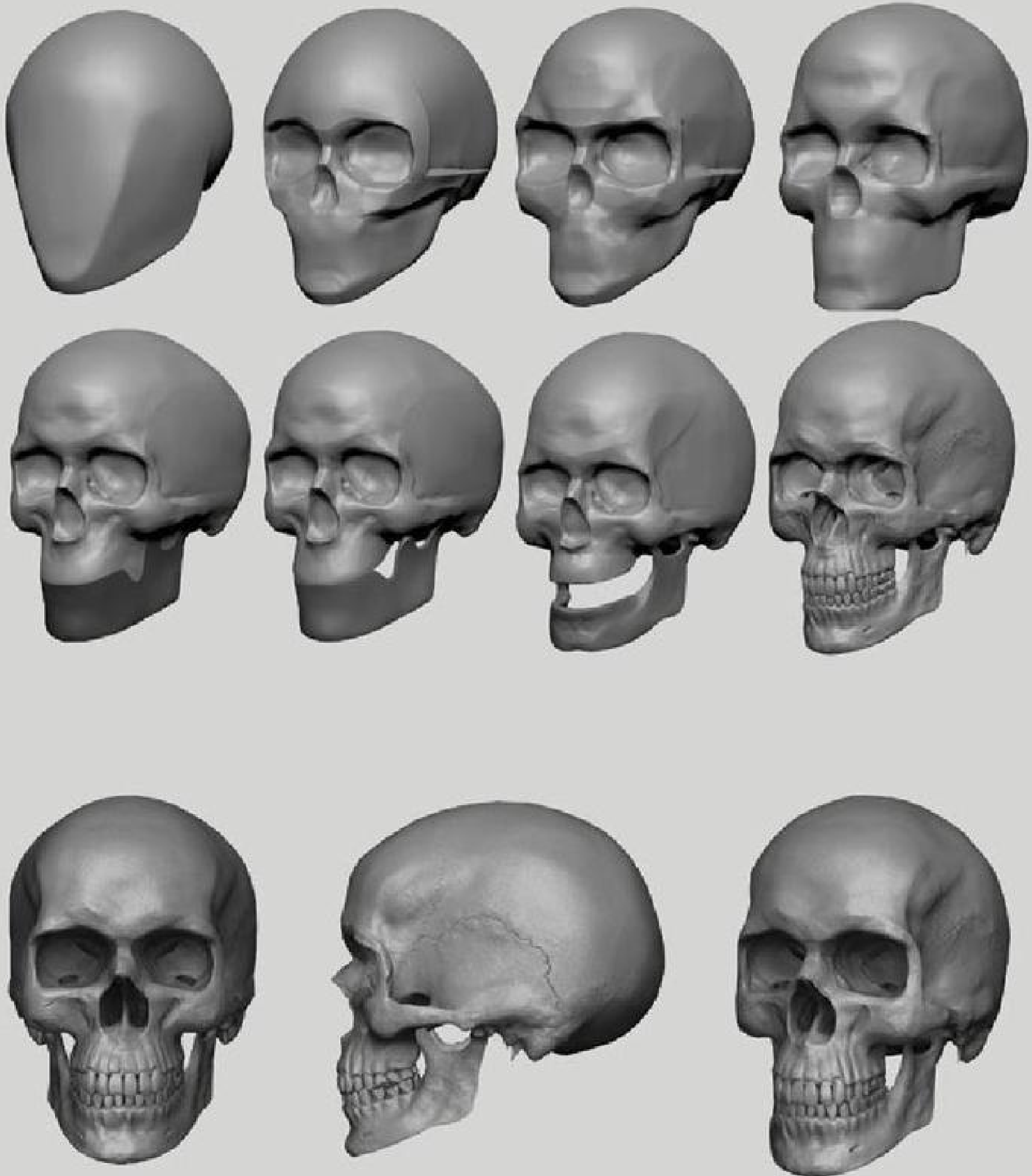

## HEAD SHAPE AND MASSES



FRONT VIEW



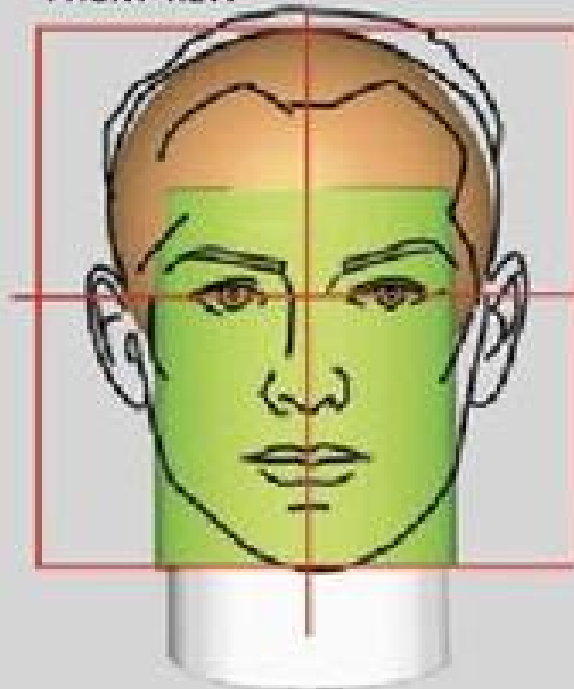

SIDE VIEW



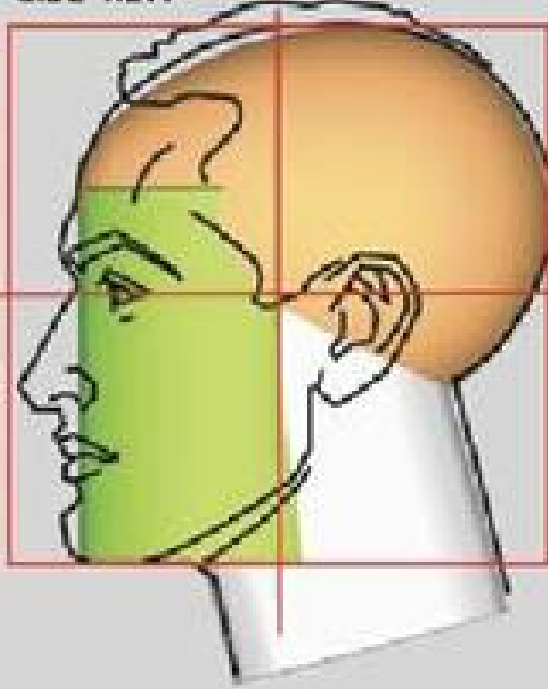

TOP VIEW

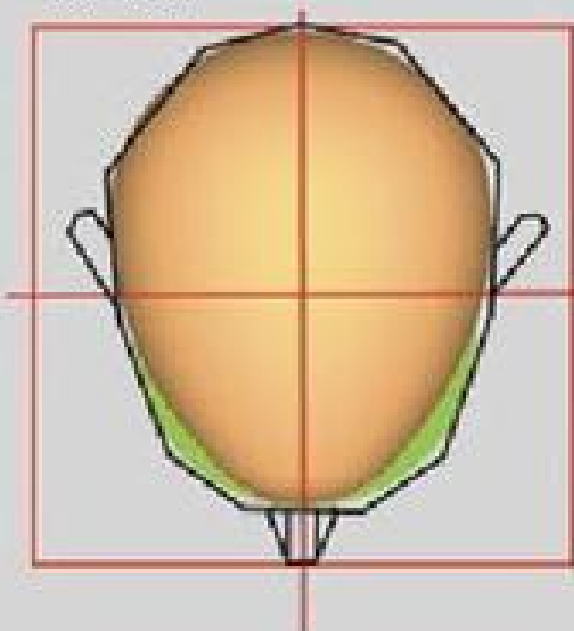

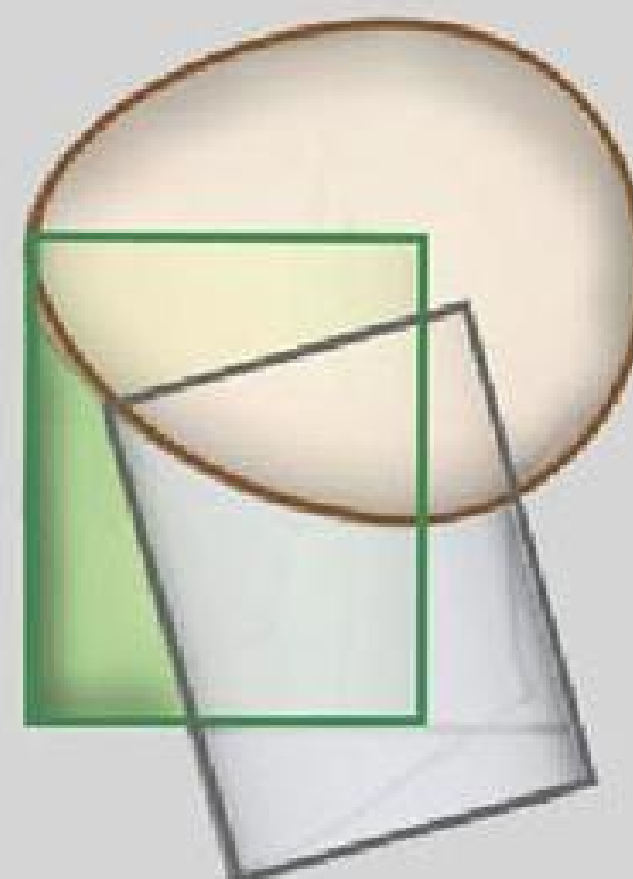

## BABY HEAD

REAL



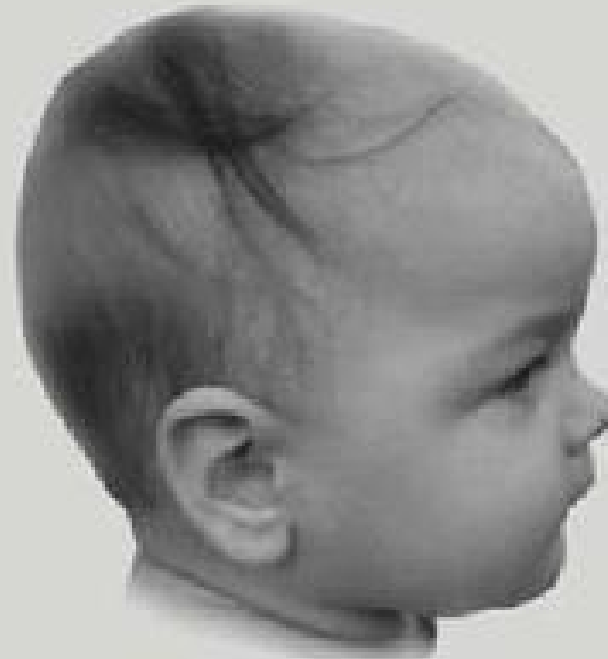

MESH



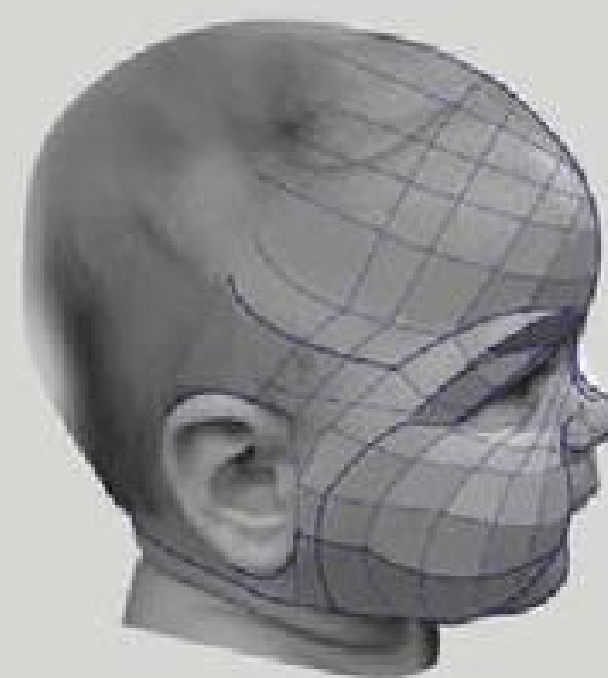

BLOCK-OUT

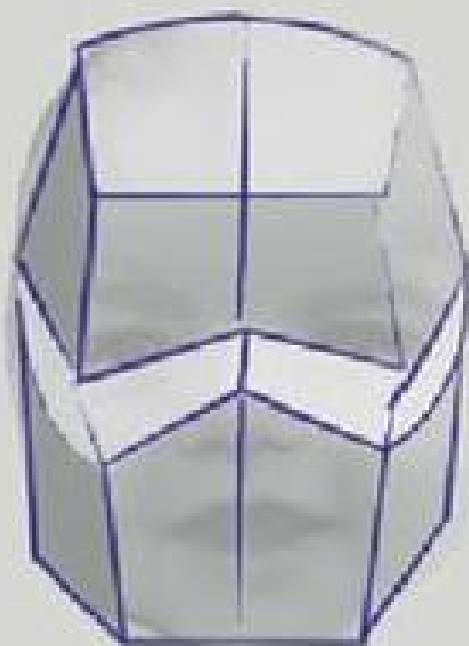

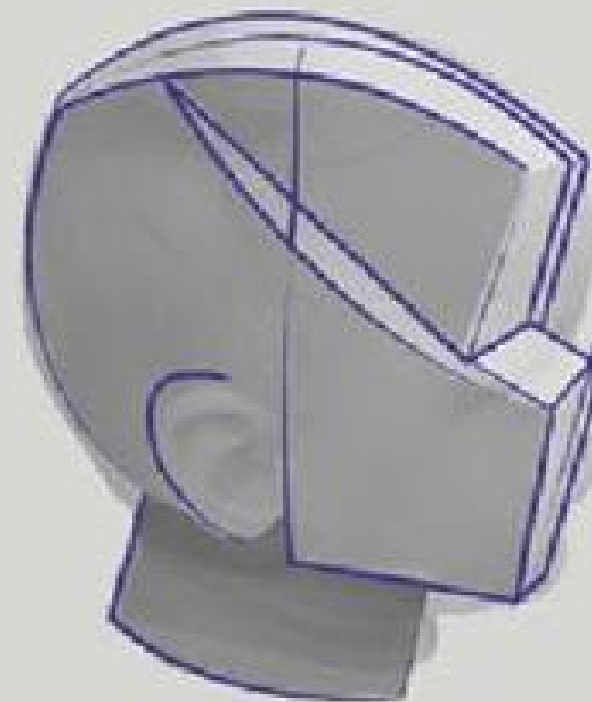

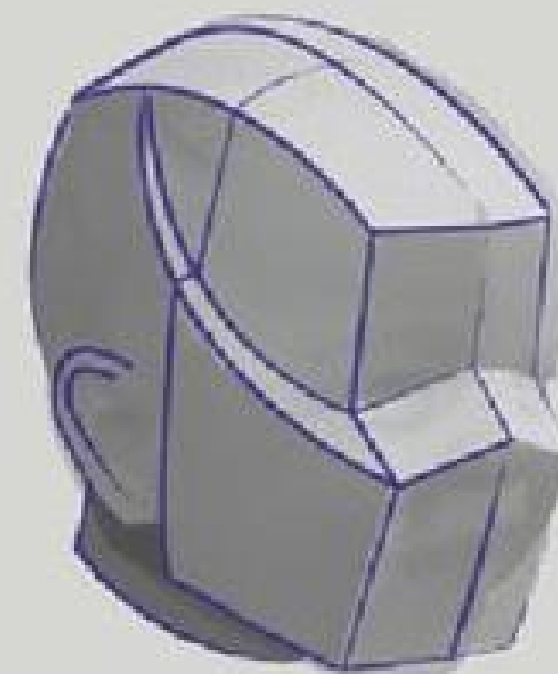

MASSES



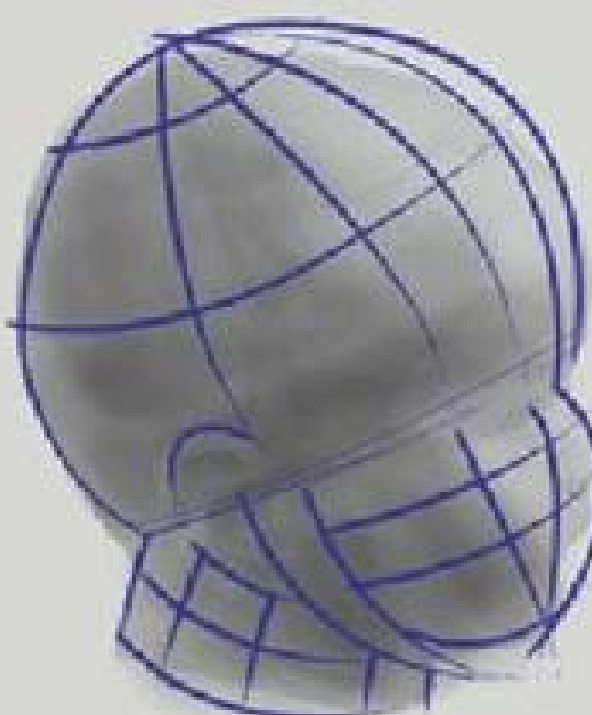

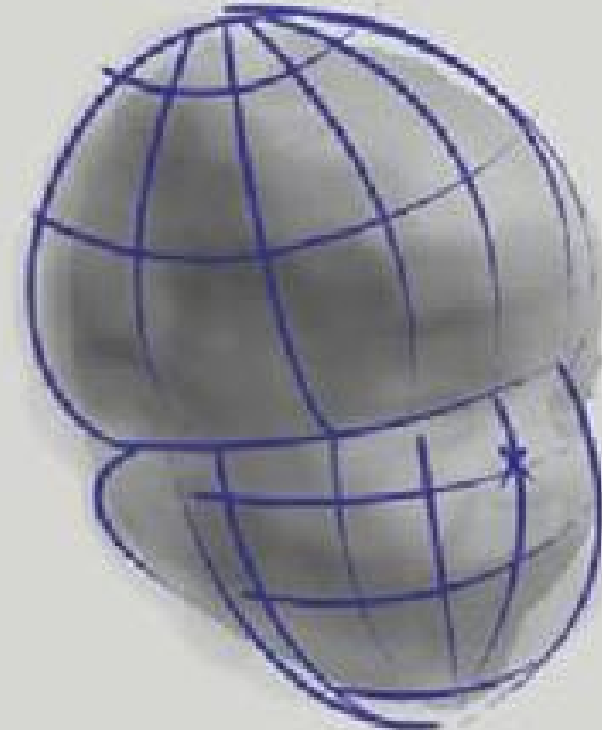

## THE HEAD SHAPE

CONTOUR OF THE CHIN IS NOT THE SAME AS JAWLINE.



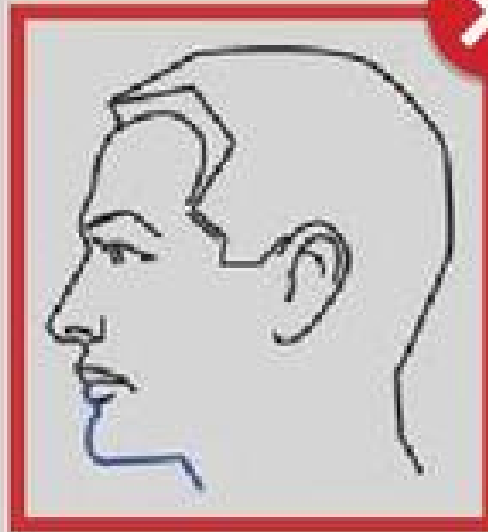

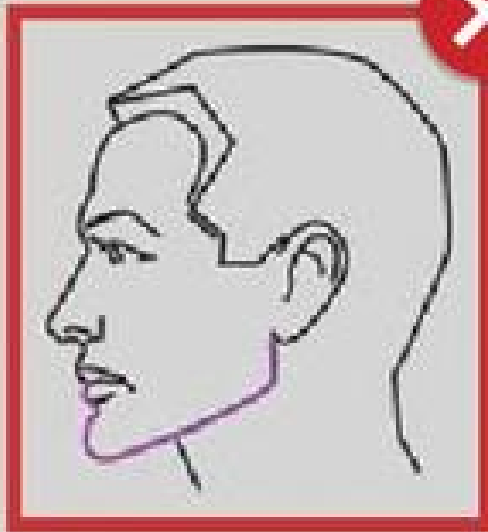

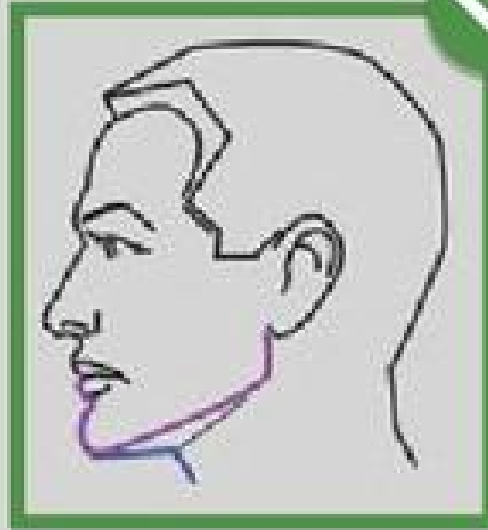

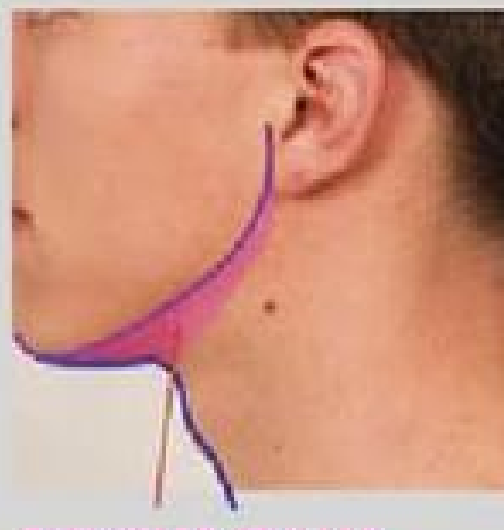

SUPRAHYOID MUSCLES

i

TEMPORAL LINE (THE EDGE BETWEEN TEMPORAL BONE AND FOREHEAD PLANE).



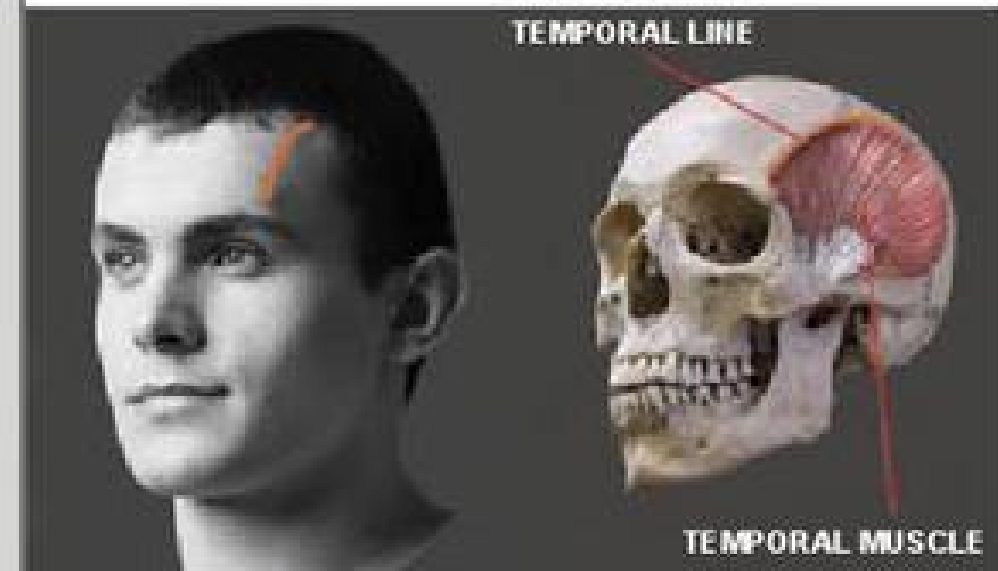

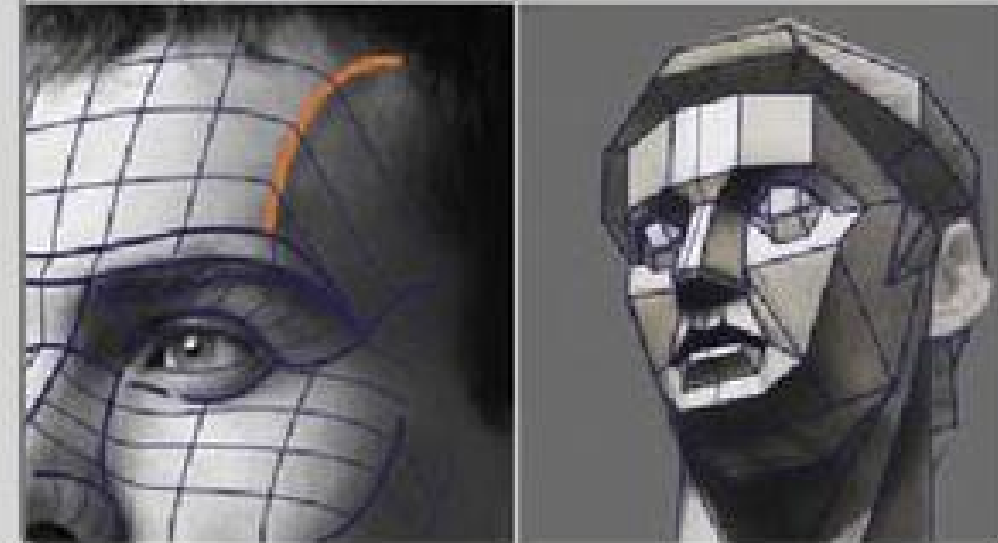

i

i



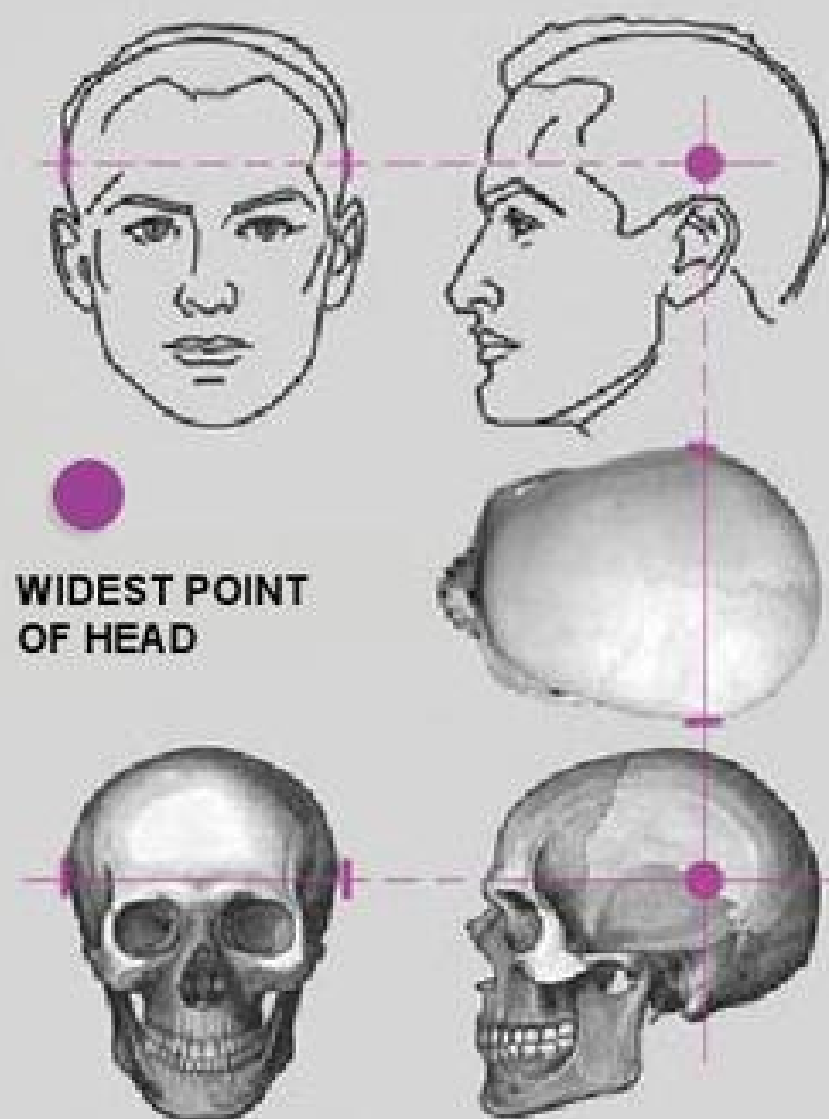

WIDEST POINT OF HEAD

HEAD IS NOT ROUND.



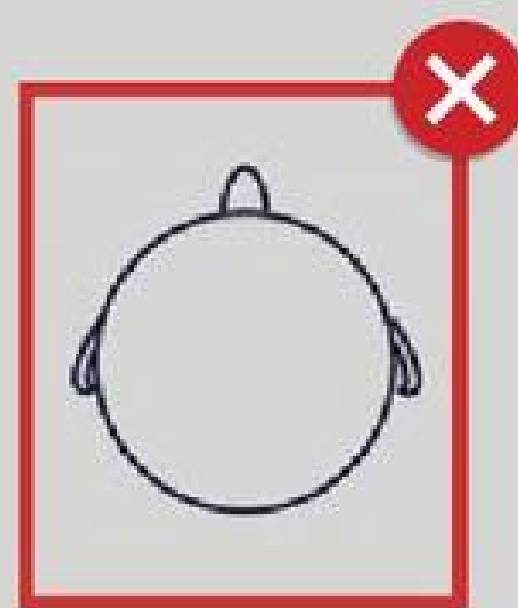

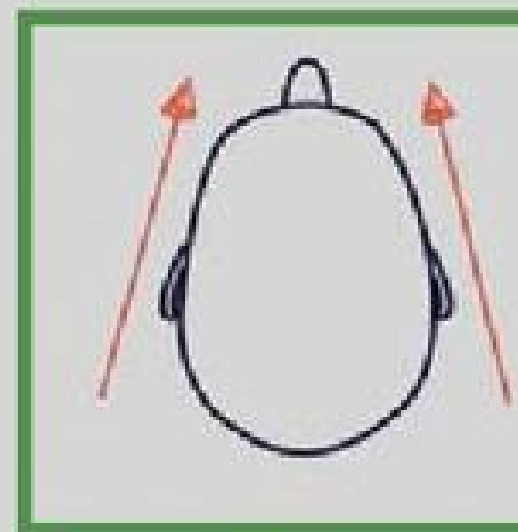

💡

## FRAMING THE EYES

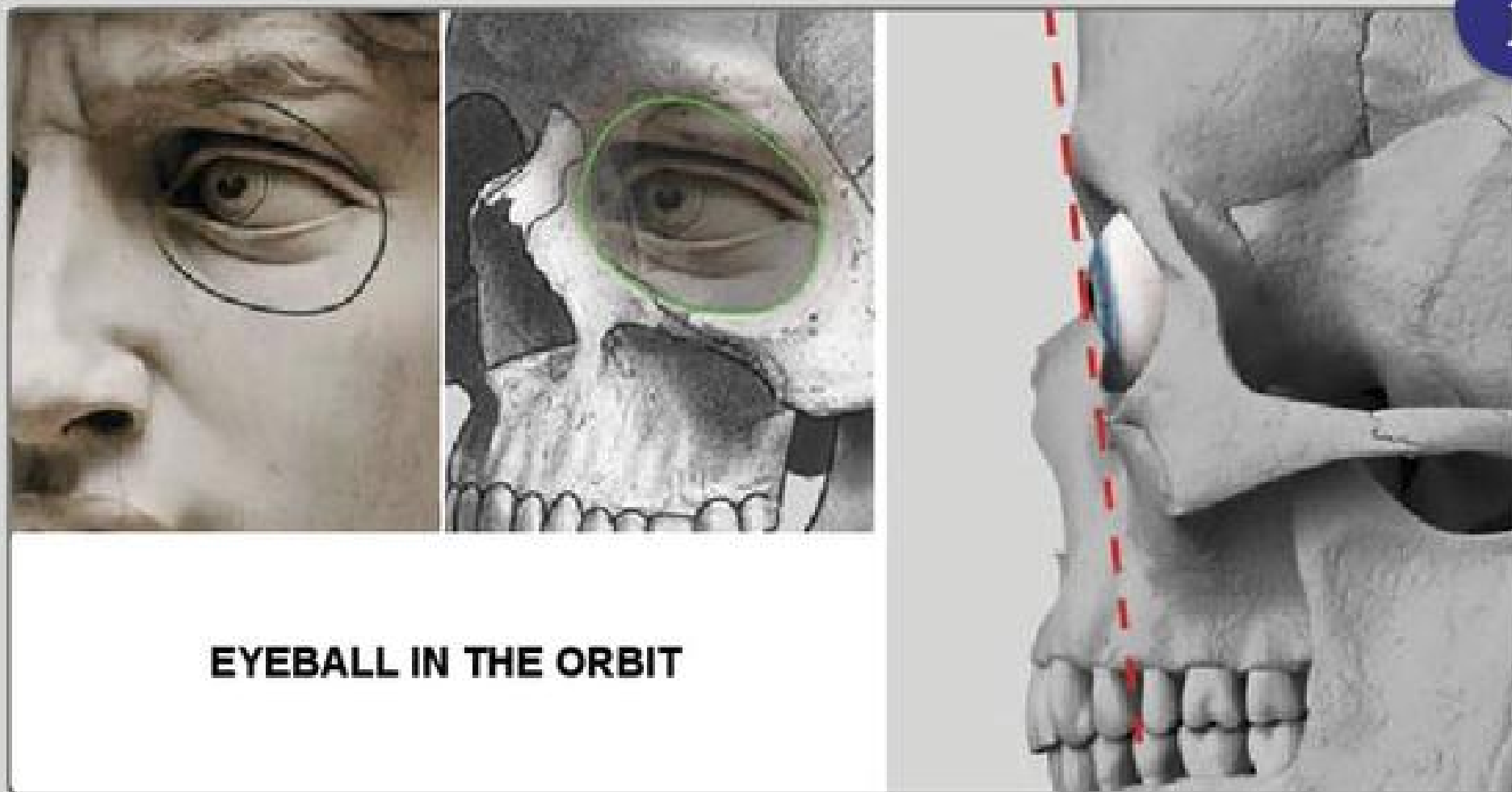

EYEBALL IN THE ORBIT

### EYEBROWS

**EYEBROW** CHANGES DIRECTION AS IT RUNS ACROSS **THE TEMPORAL LINE**, SLOPING DOWN AND BACK TOWARD THE EAR.



# ALL ABOUT EYES

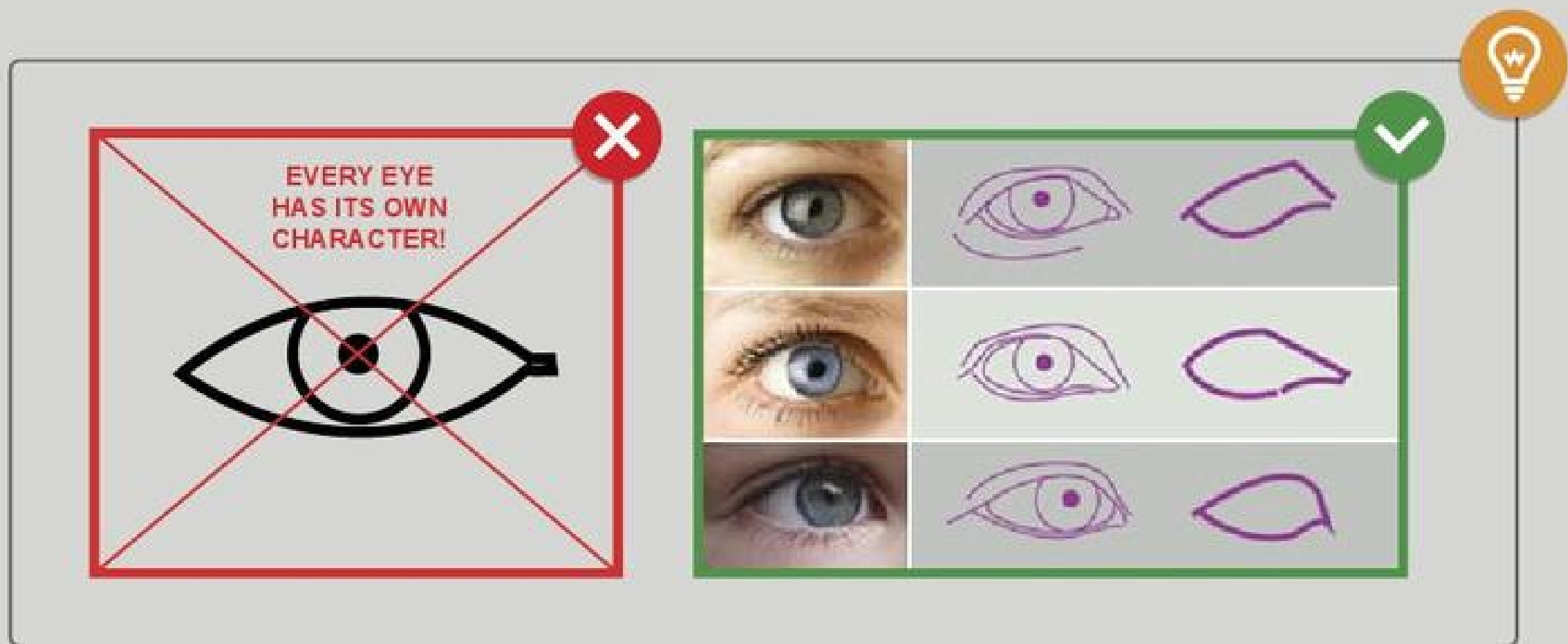

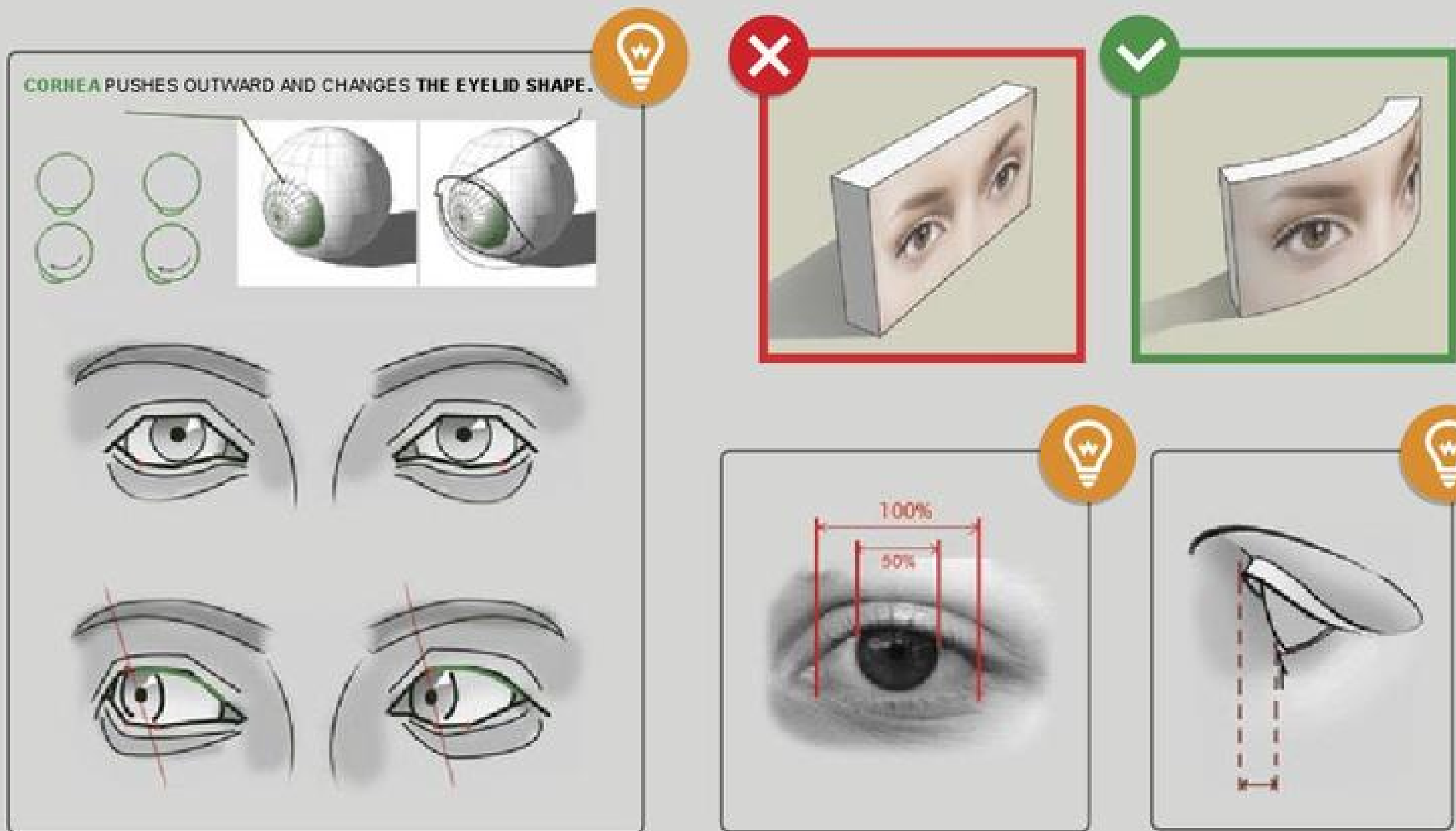

## EYE

WHAT MAKES A FACE LOOK FLAT?



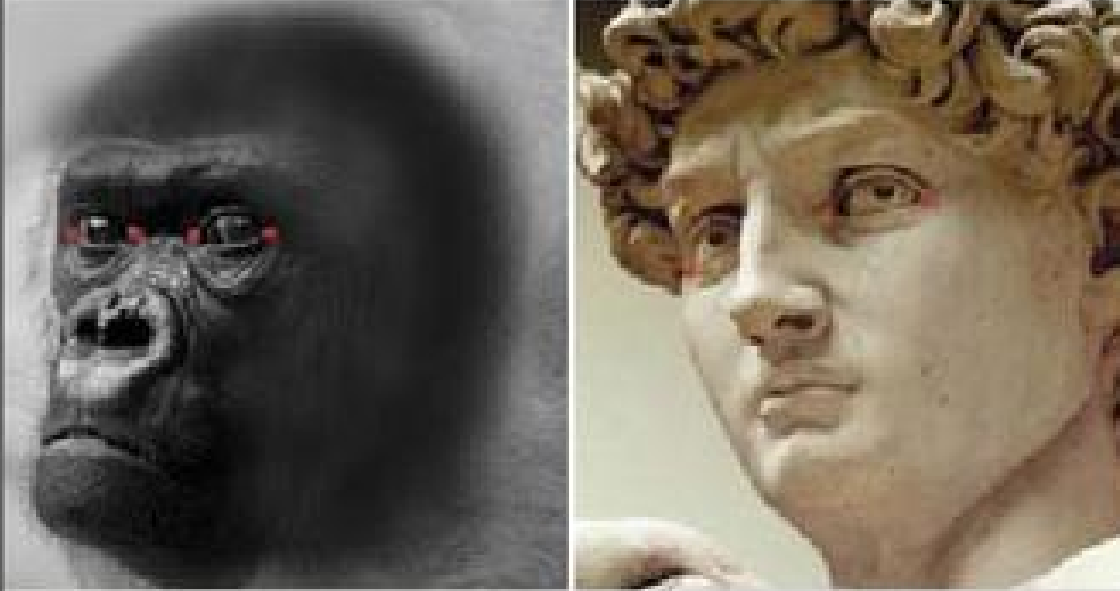

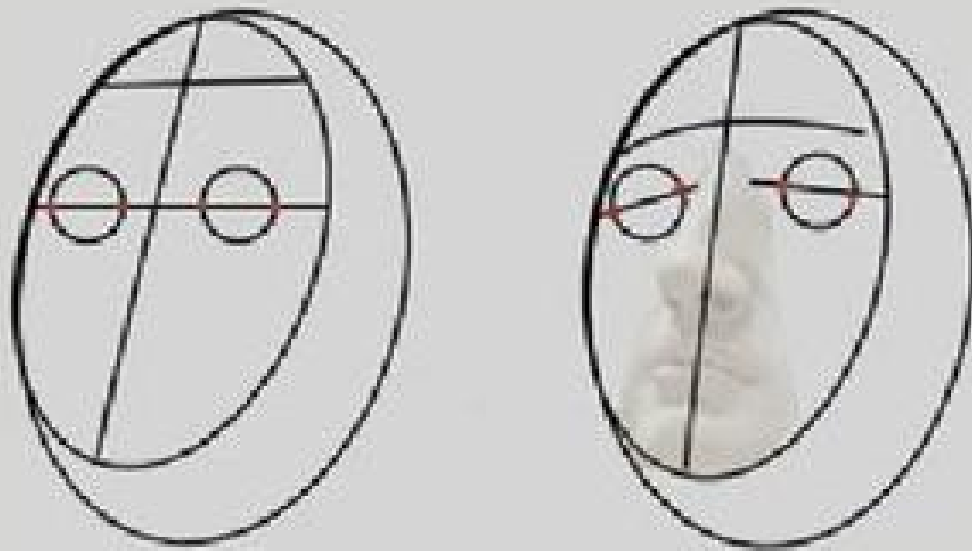

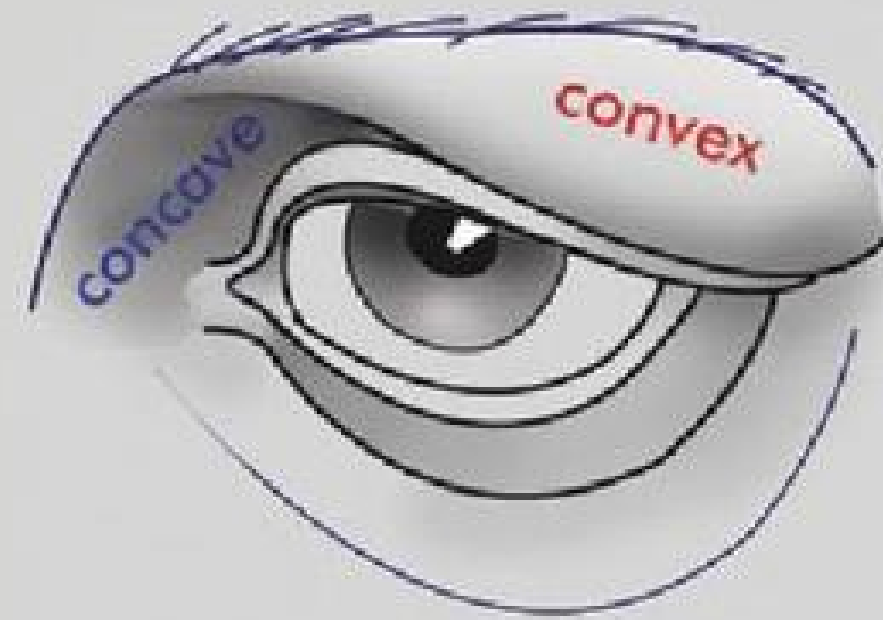

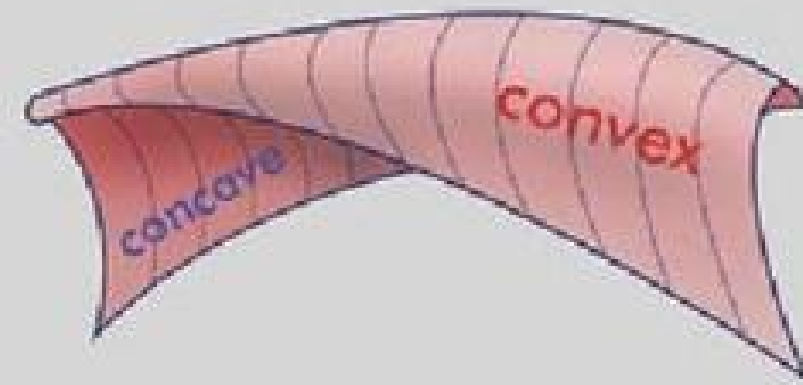

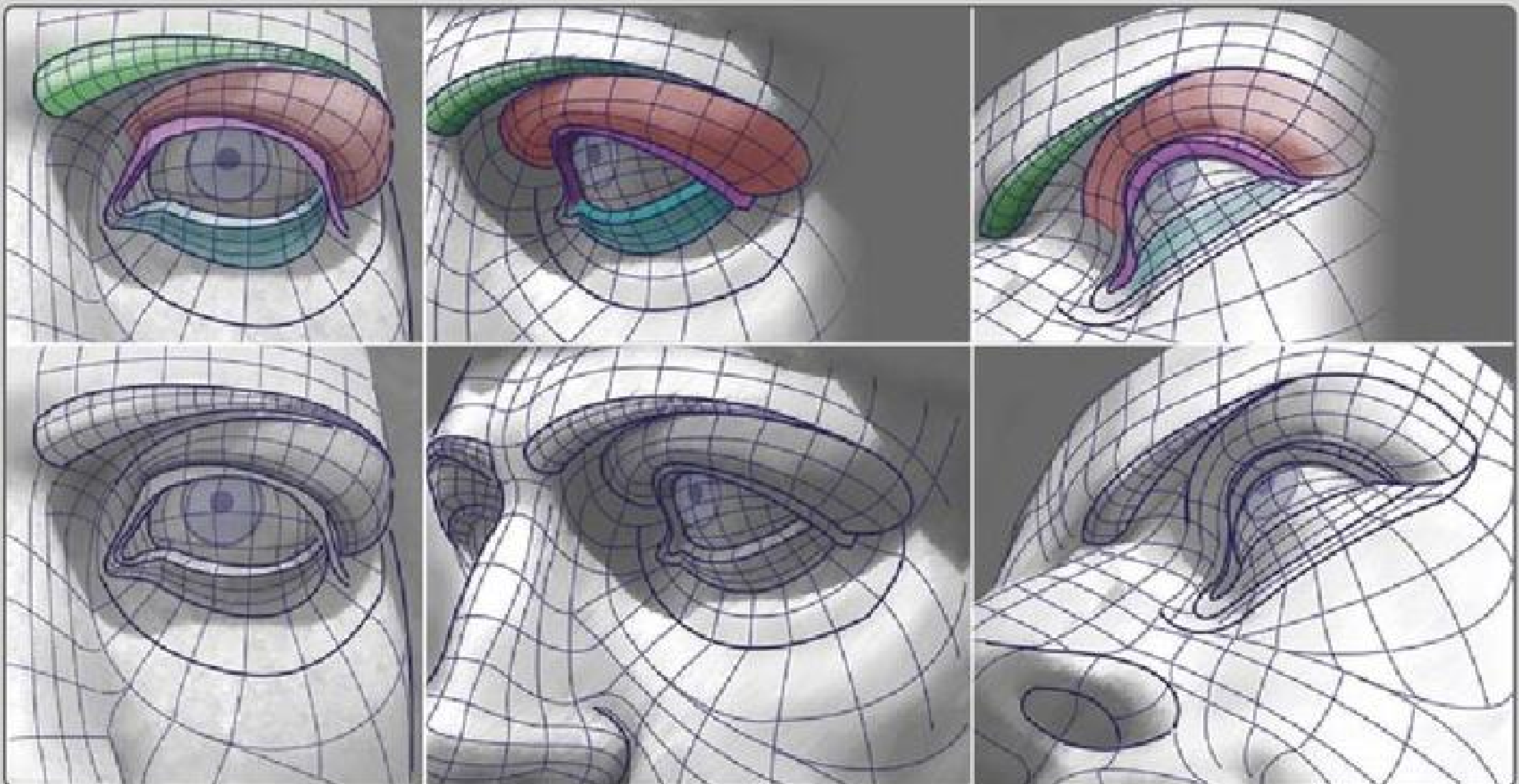

## BLOCKING-OUT A CLASSICAL EYE (STEP-BY-STEP)



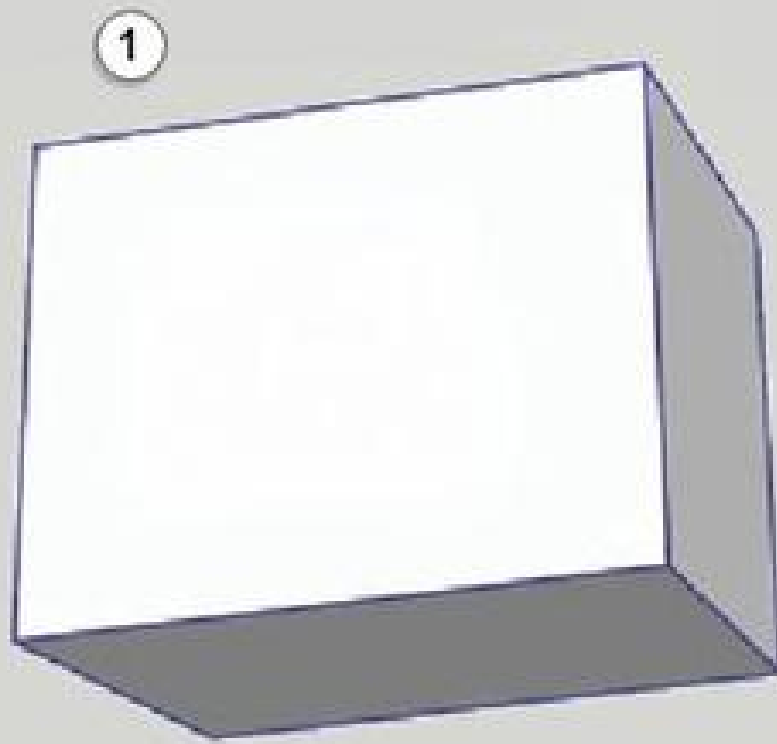

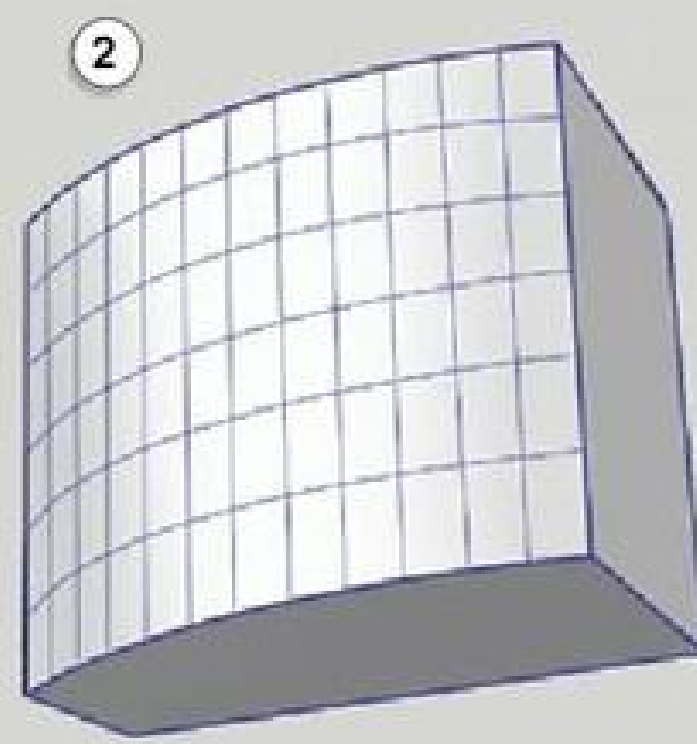

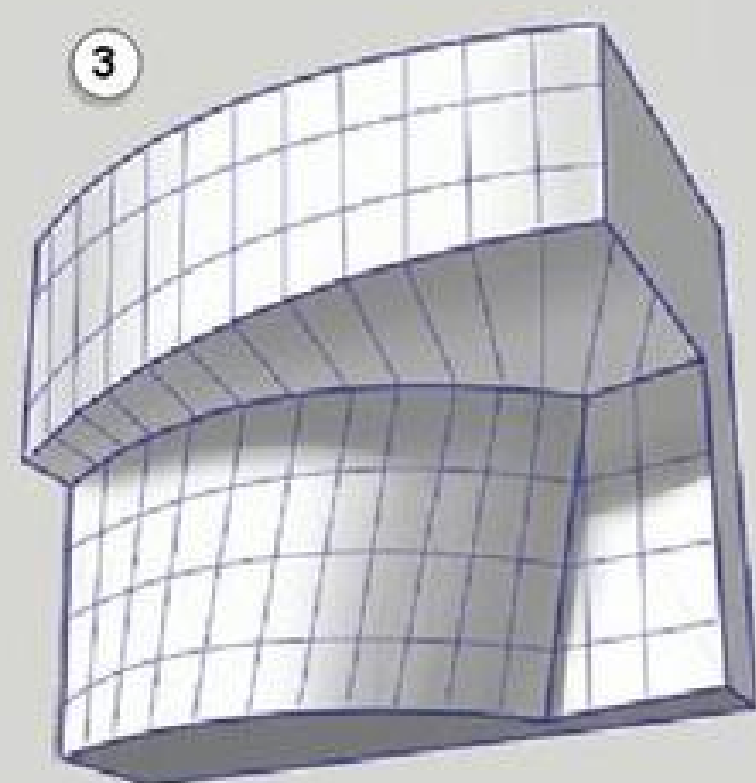

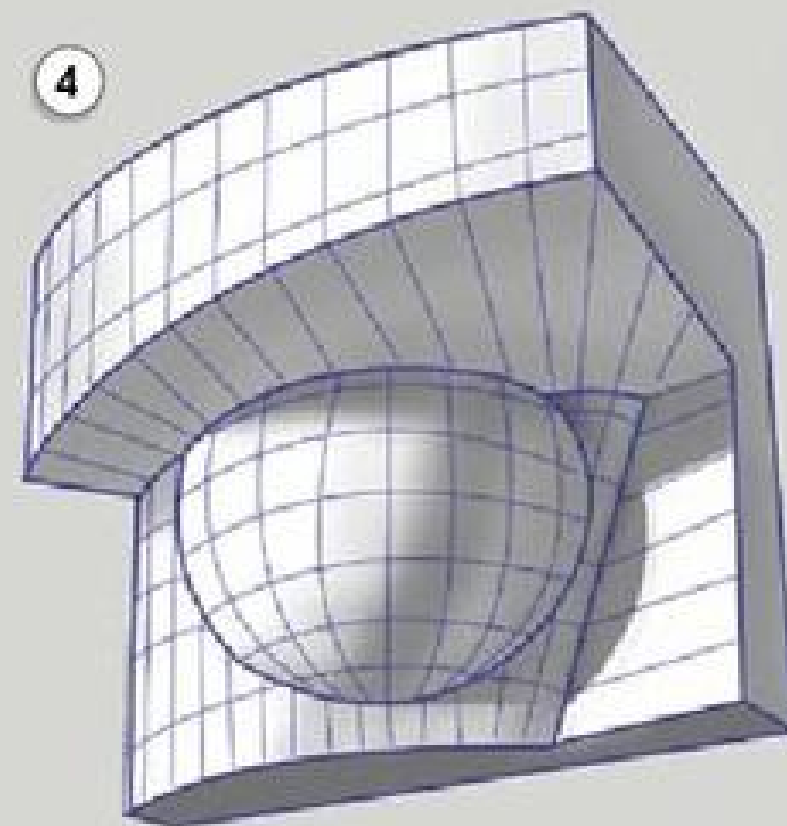

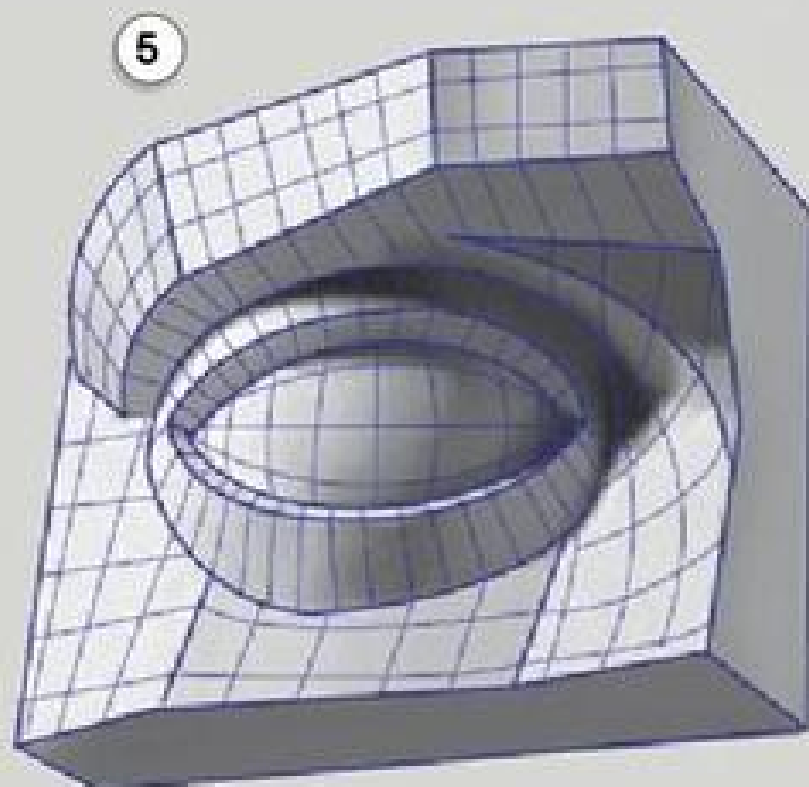

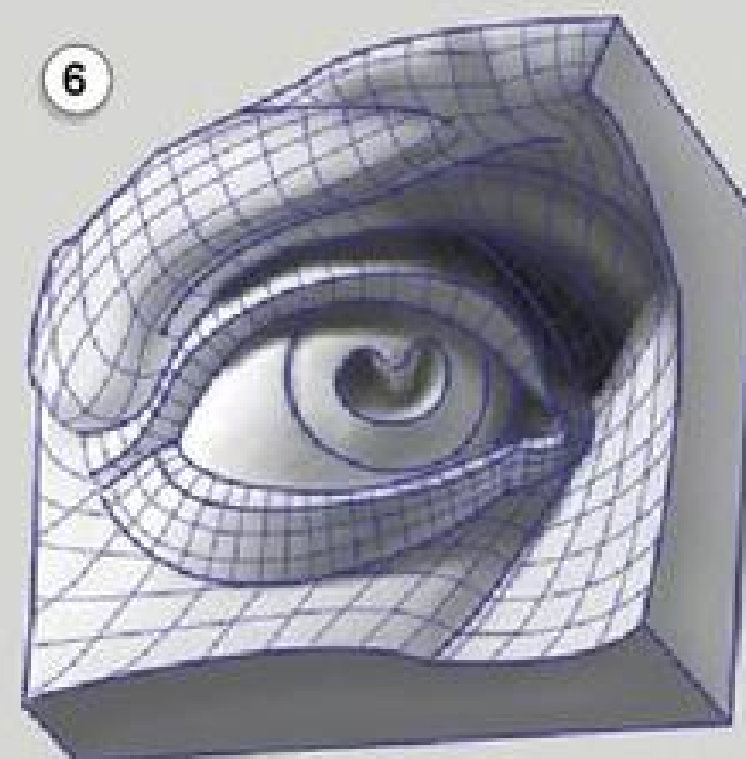

## EYES COME IN A VARIETY OF SHAPES

ADULT FEMALE



ADULT MALE



BABY



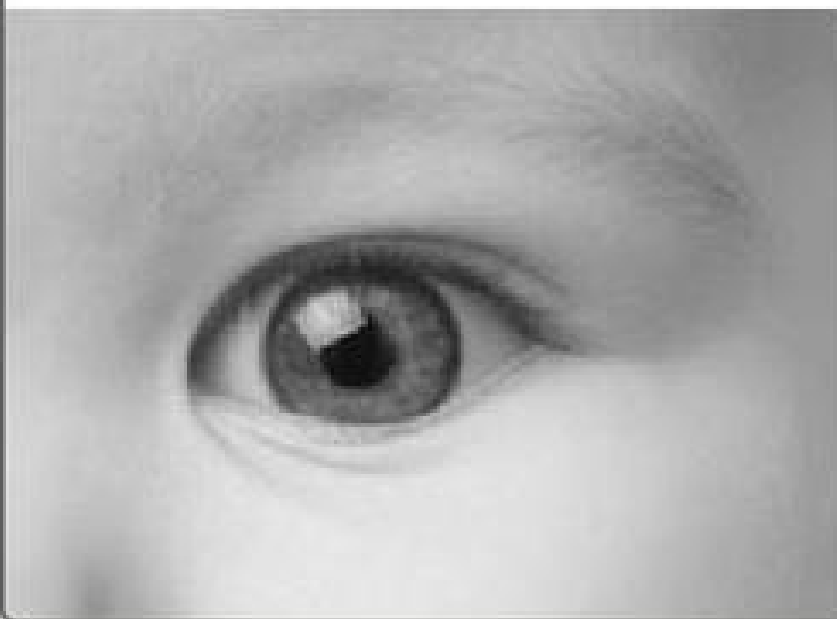

CHILD



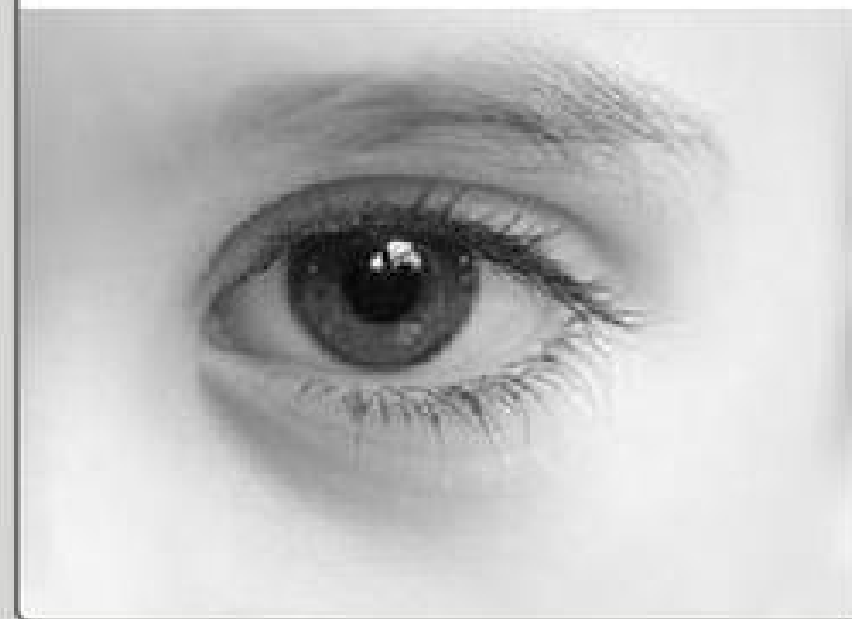

ASIAN



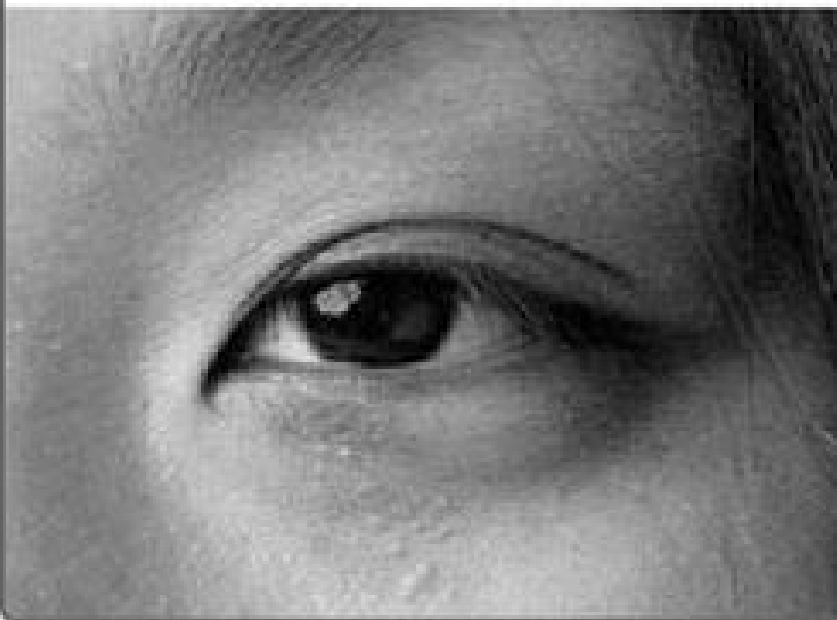

BLACK



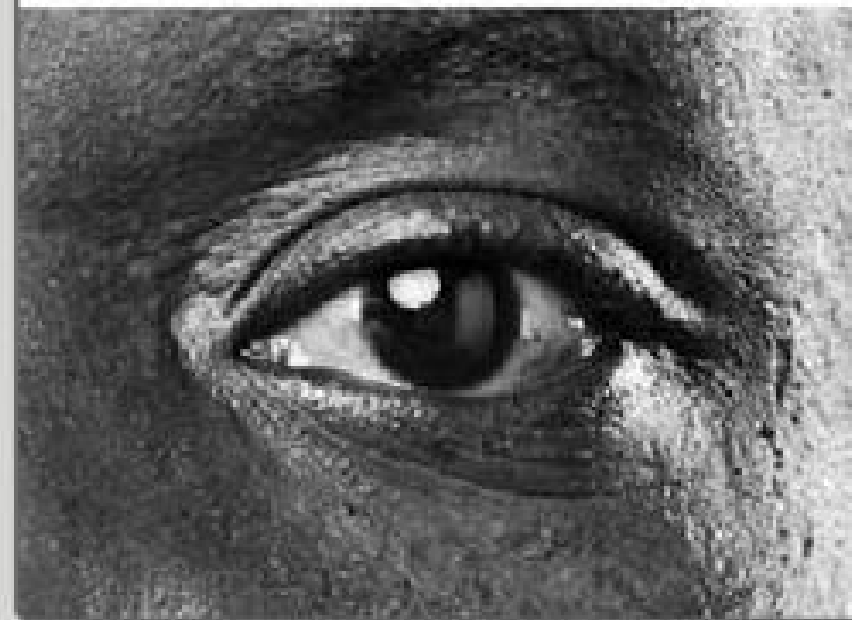

CLASSICAL SCULPTURE

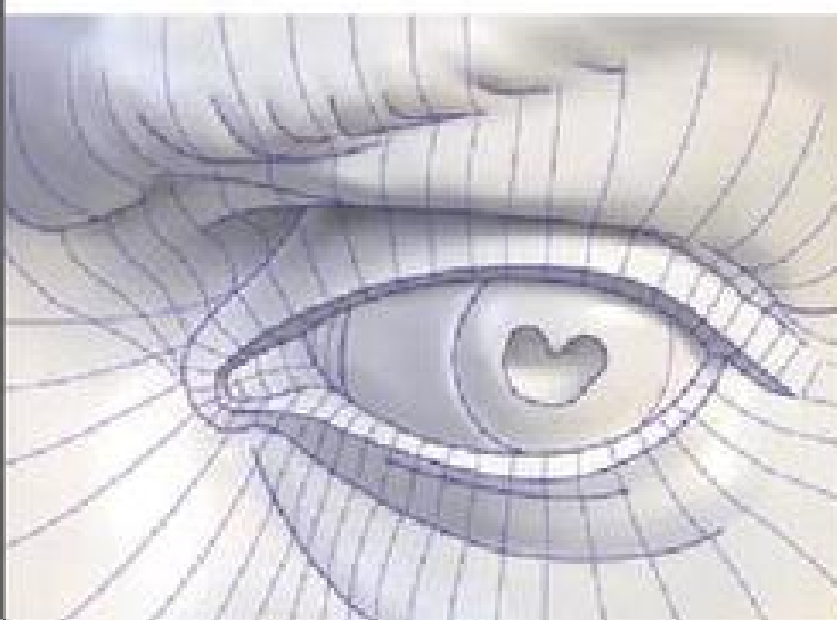

SENIOR

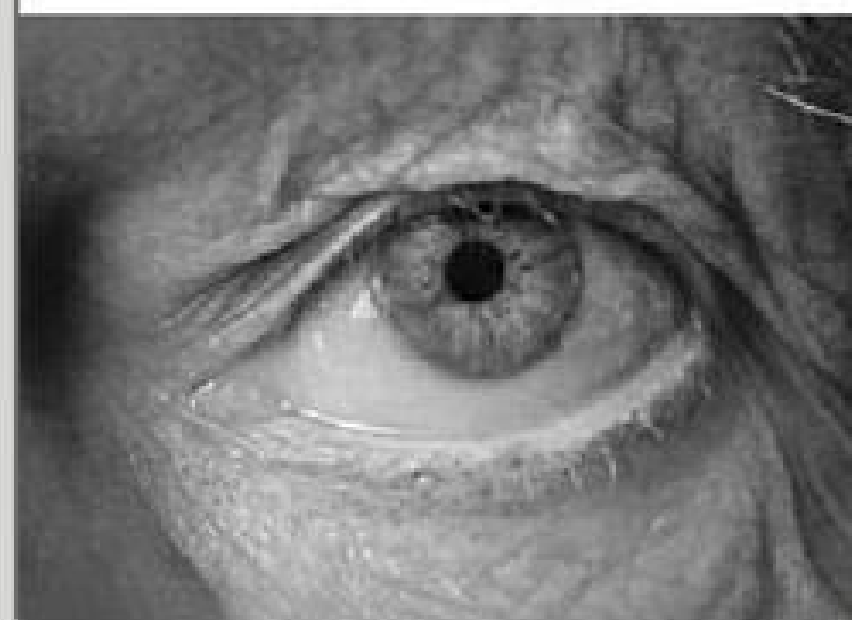

## EYE MOVEMENTS (EXPRESSIONS)



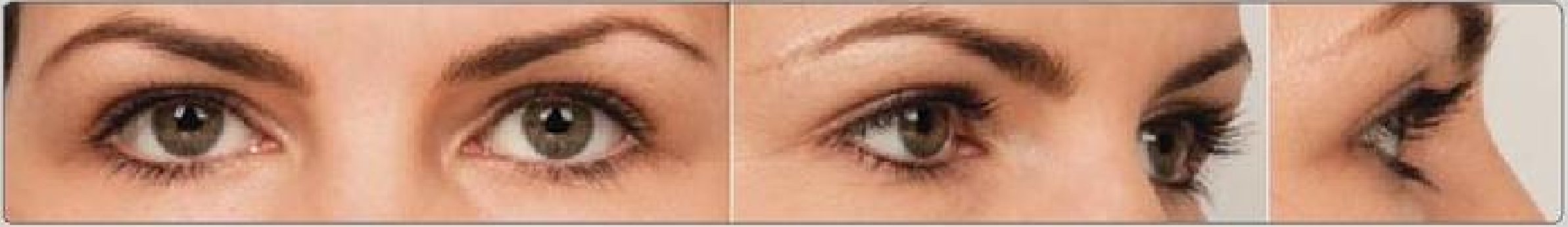

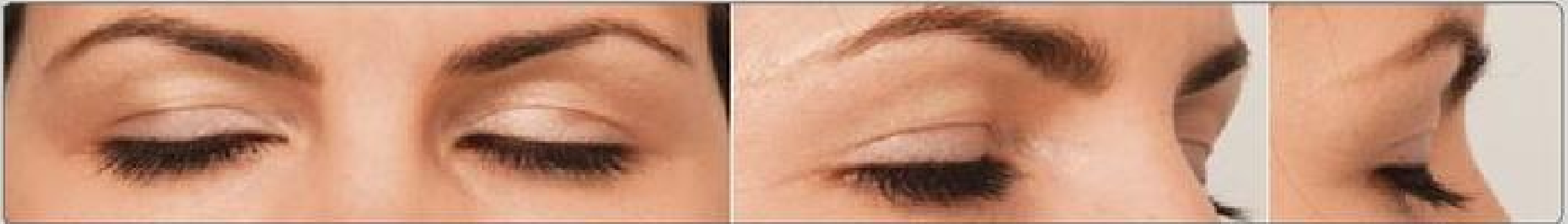

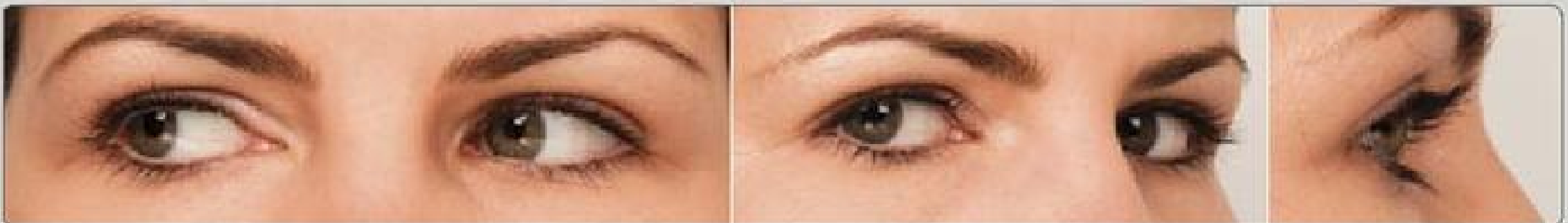

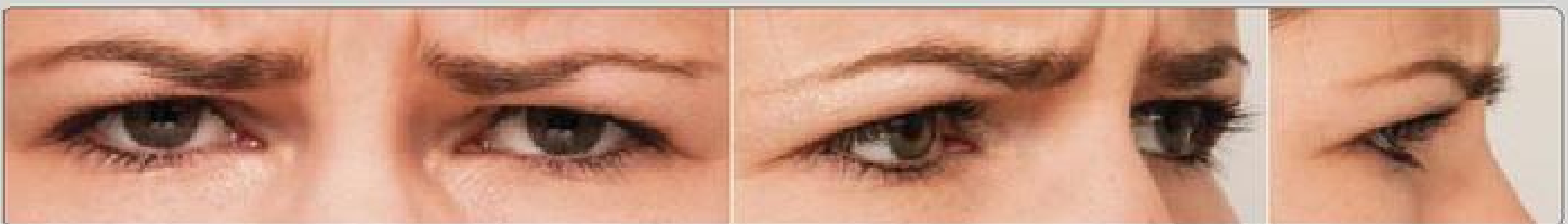

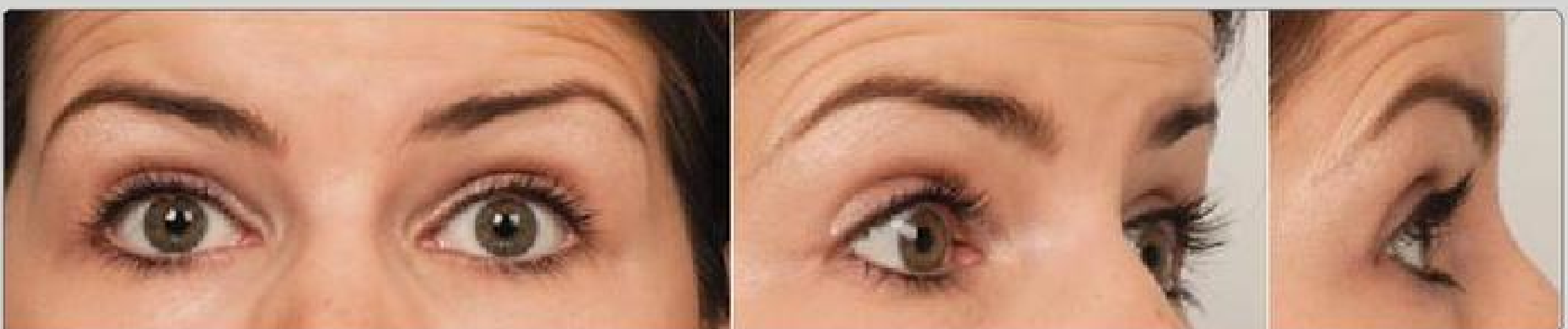

## EYE MOVEMENTS (EXPRESSIONS)



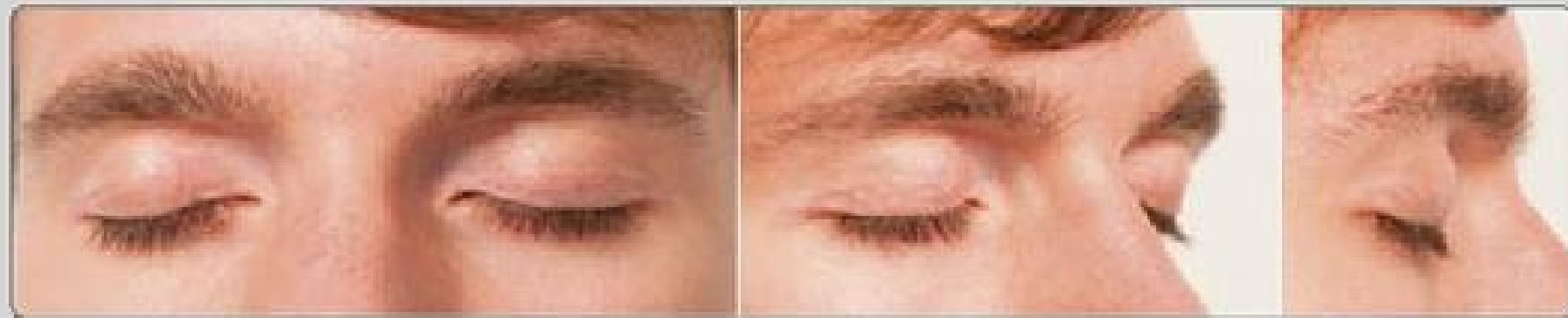

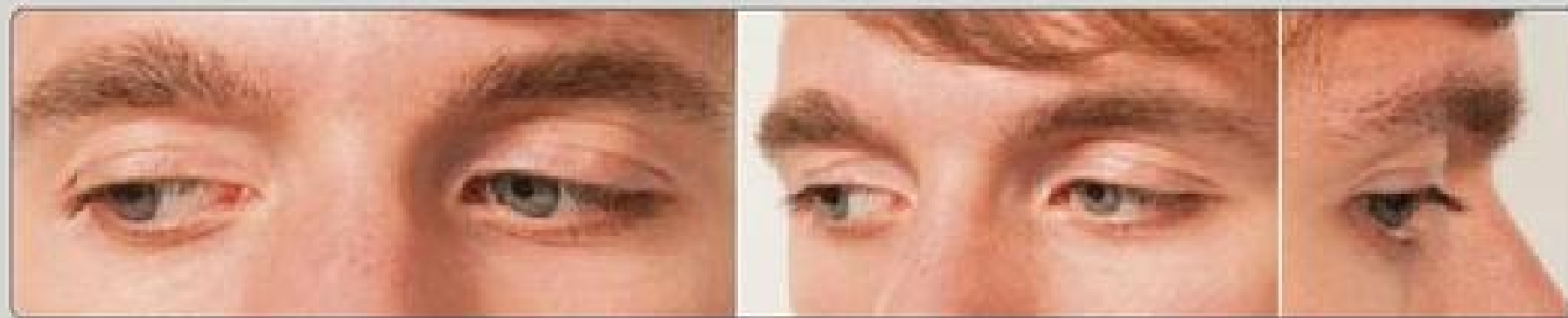

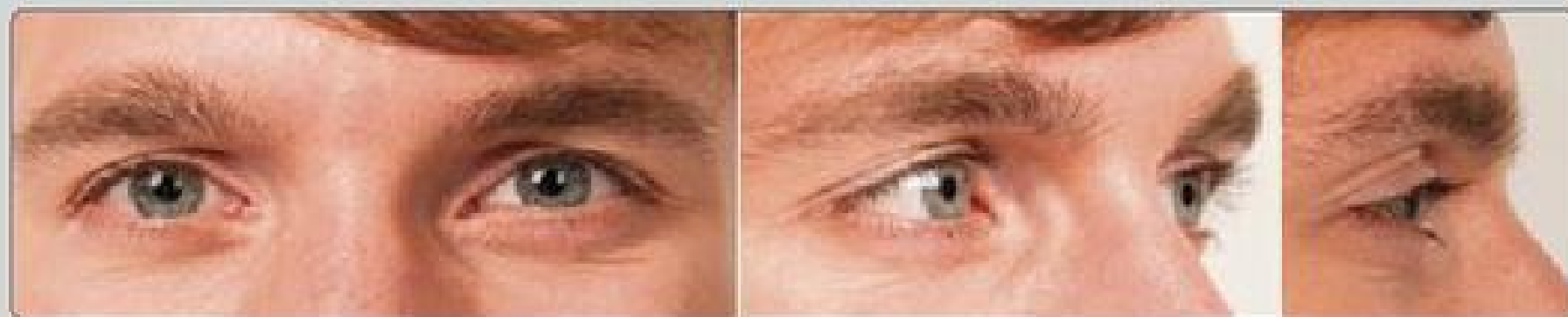

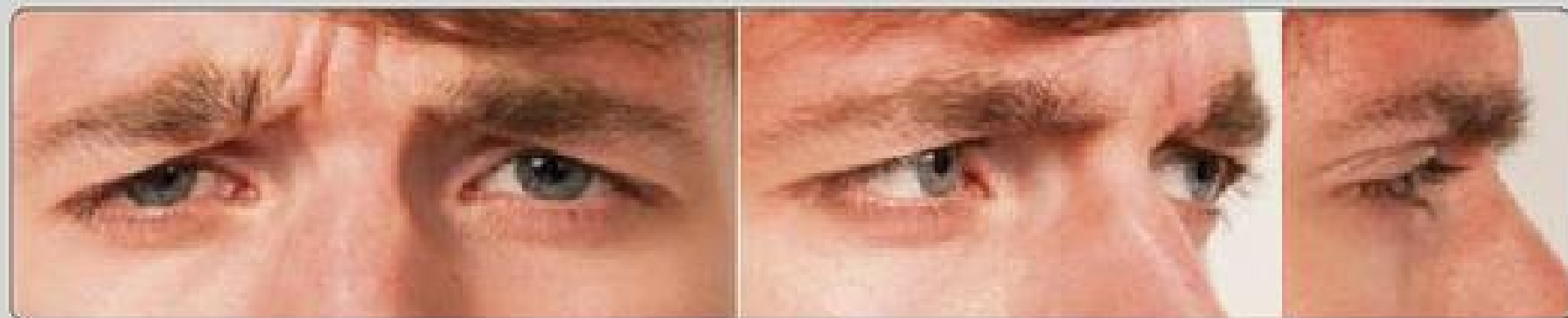

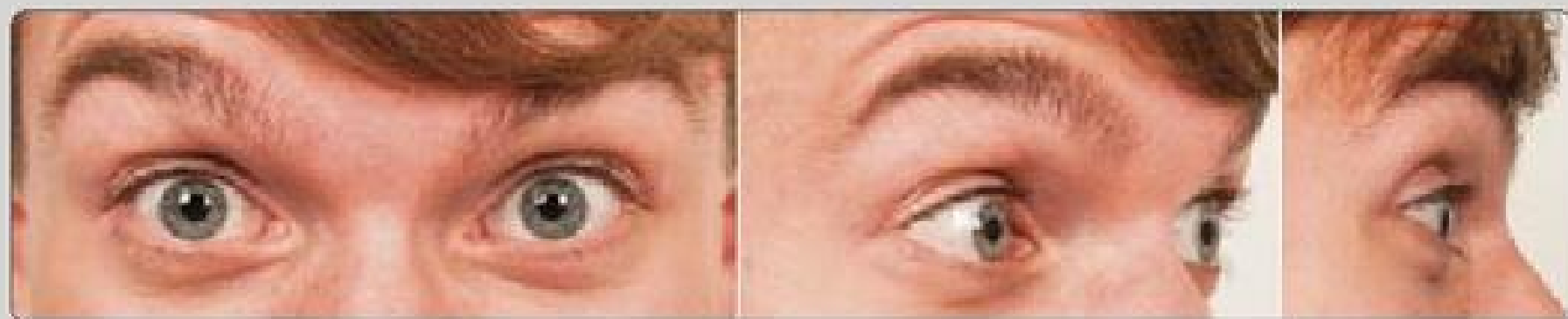

## WHAT STRONG JAWS YOU HAVE!

i

**TEMPORALIS MUSCLE** – HELPS TO CLOSE THE MOUTH AND KEEP IT SHUT!



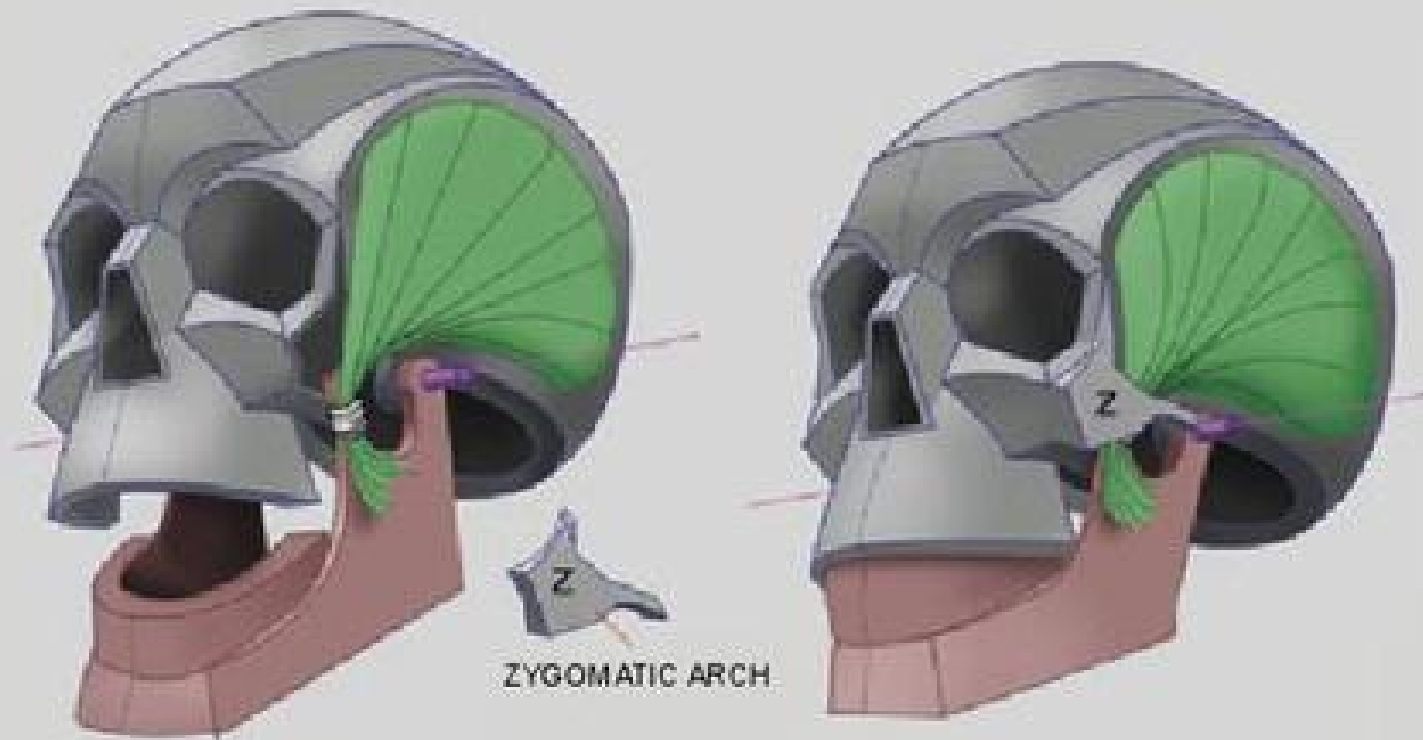

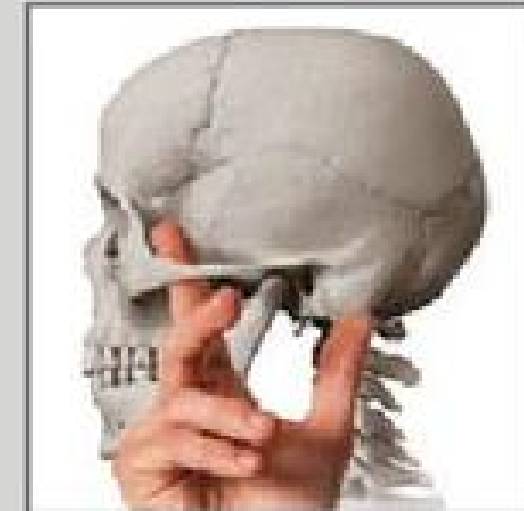

i

**THE CHEWING MUSCLE (MASSETER MUSCLE).**



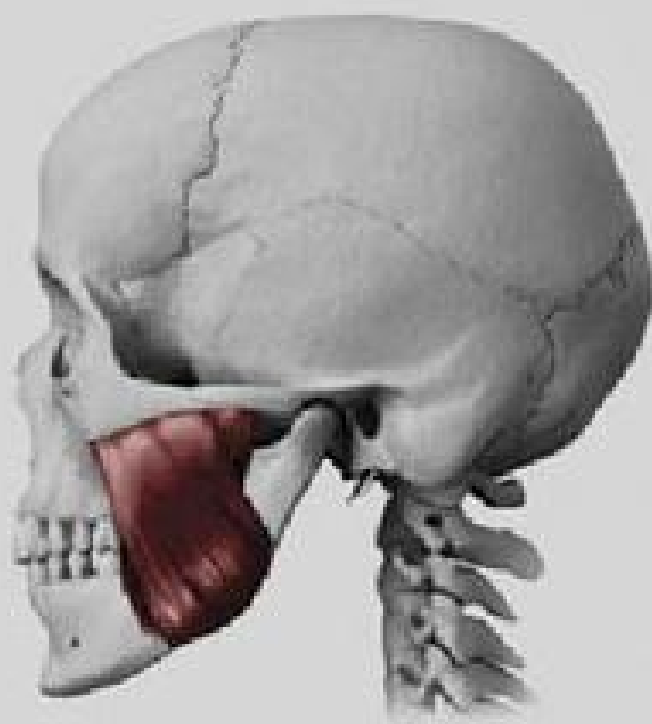

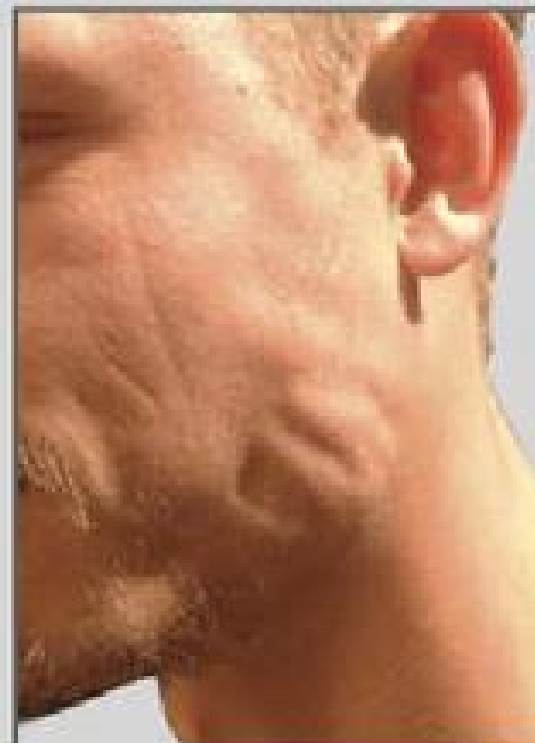

IT IS THE PRIMARY CHEWING MUSCLE AND PULLS THE JAWS CLOSED. ITS OUTER PORTION ORIGINATES FROM THE ZYGOMATIC ARCH AND INSERTS ON THE SURFACE OF THE RAMUS OF THE MANDIBLE.

i

**PAROTID GLAND** (SALIVARY GLAND) ALSO PLAYS IMPORTANT ROLE IN SHAPING THE JAWLINE AND FACE.





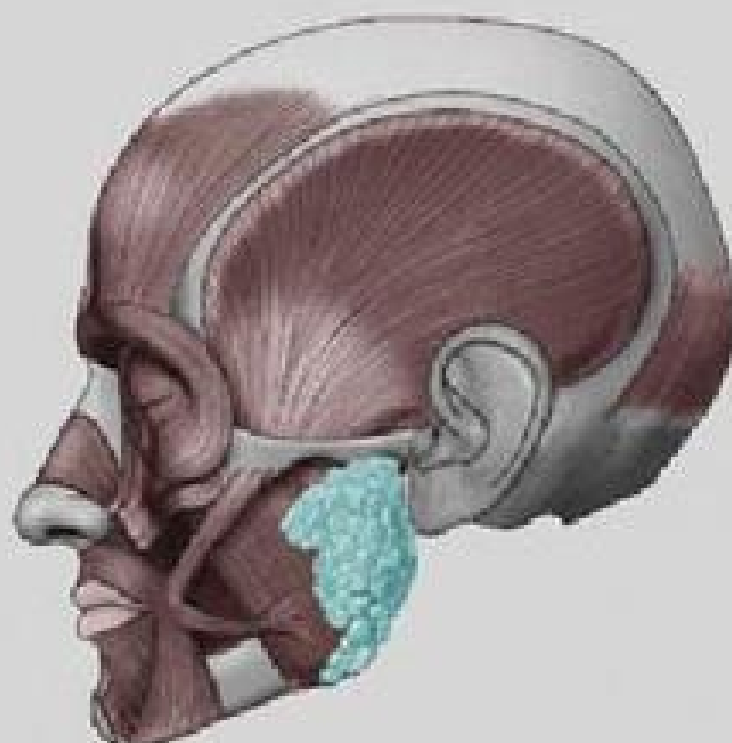

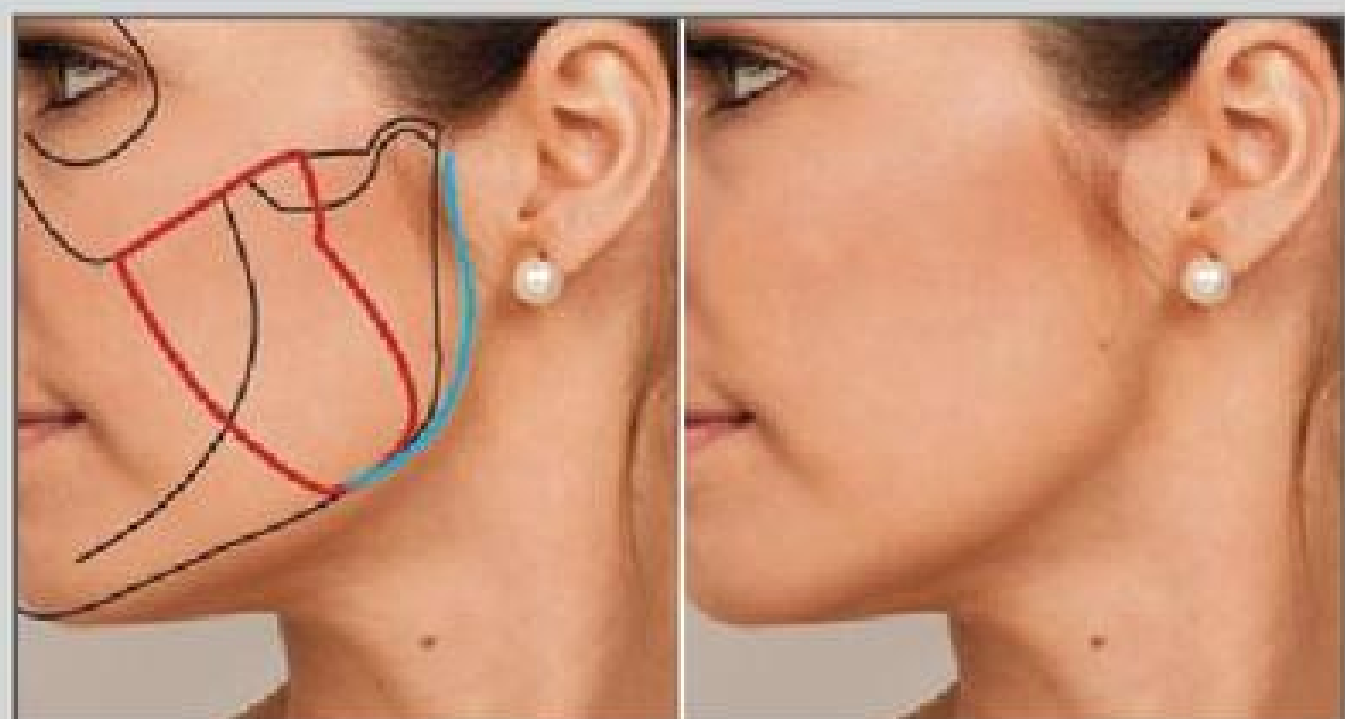

## UNDERSTANDING MOUTH CURVATURE



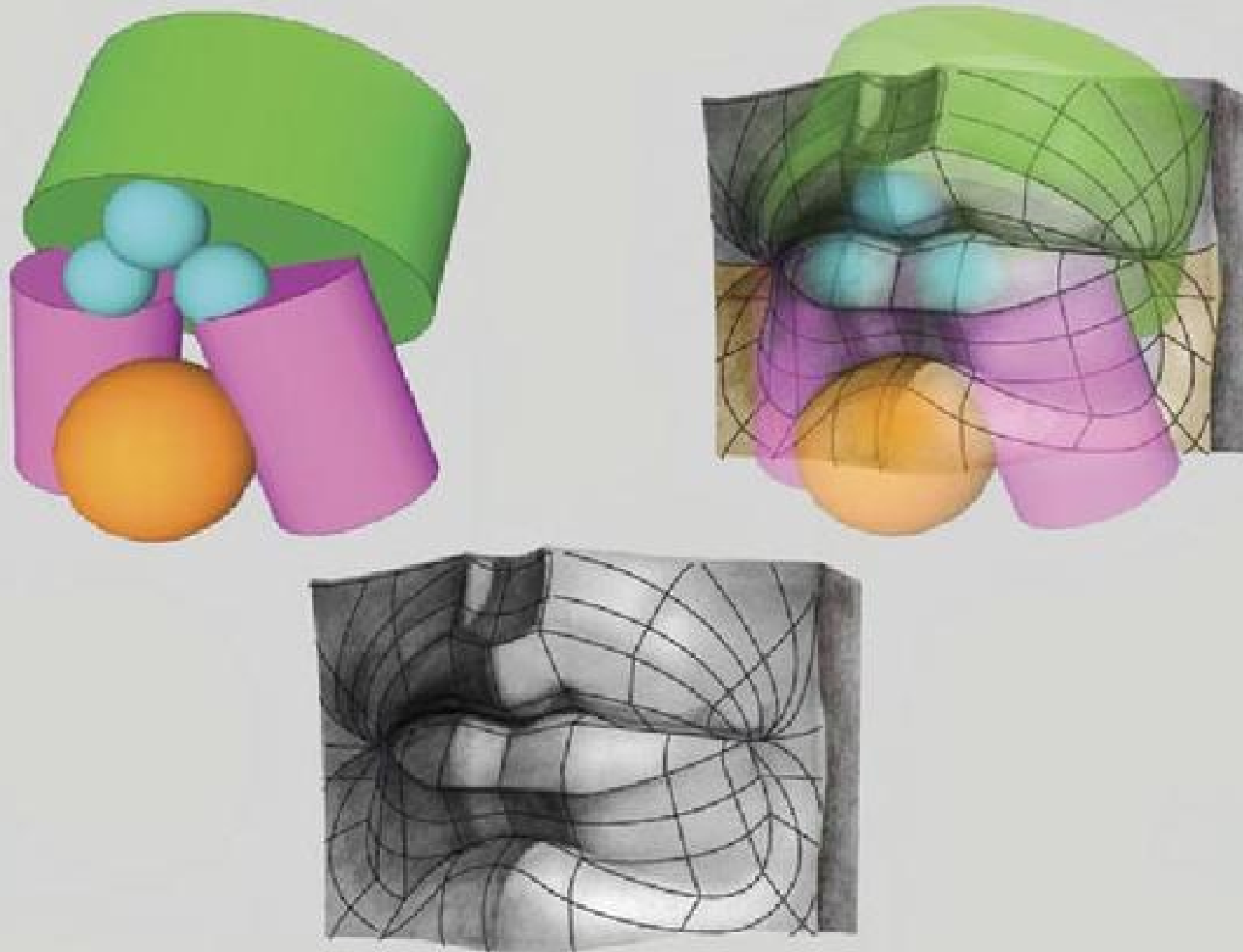

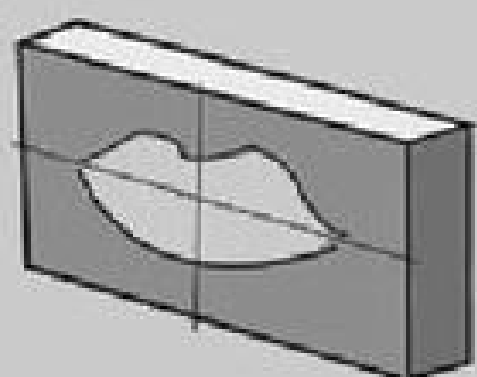

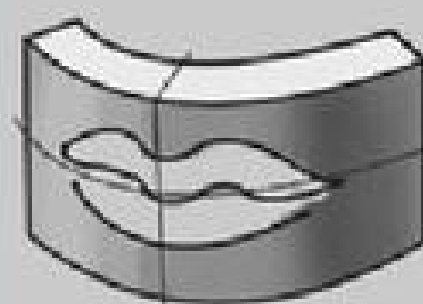

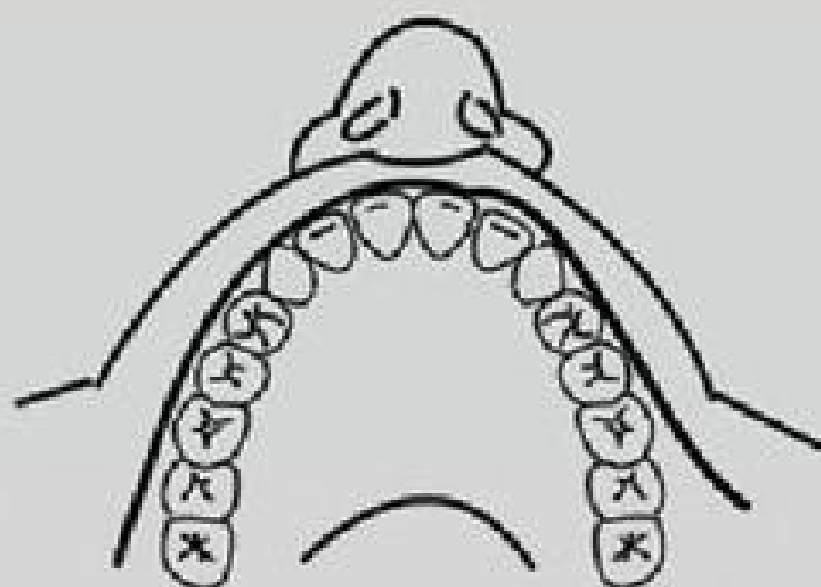

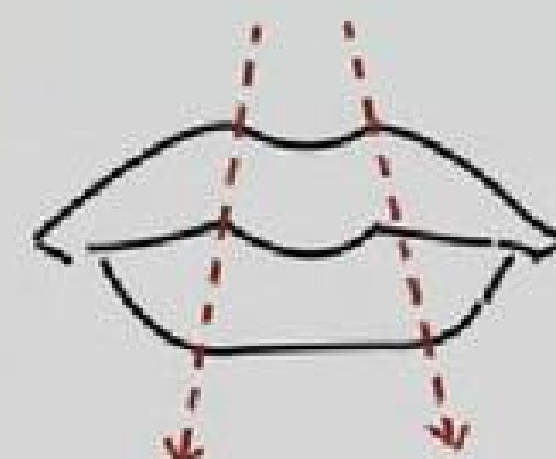

## SHAPE OF STILL LIPS

i



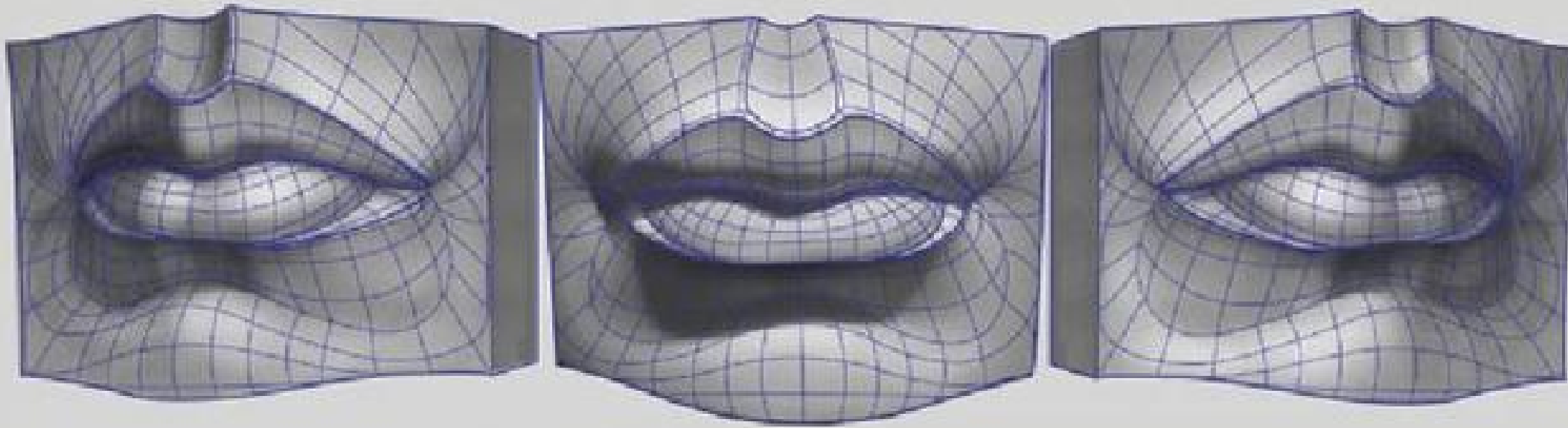

i



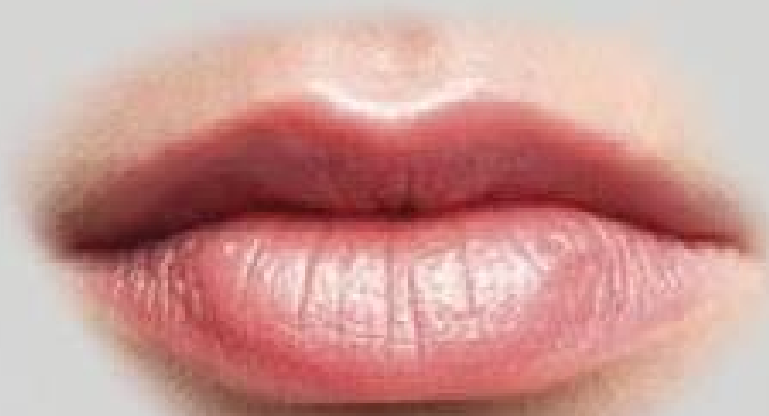

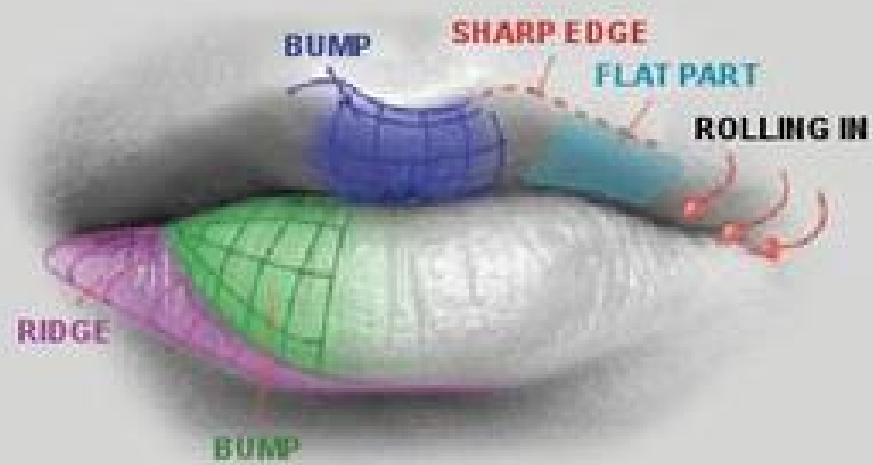

i



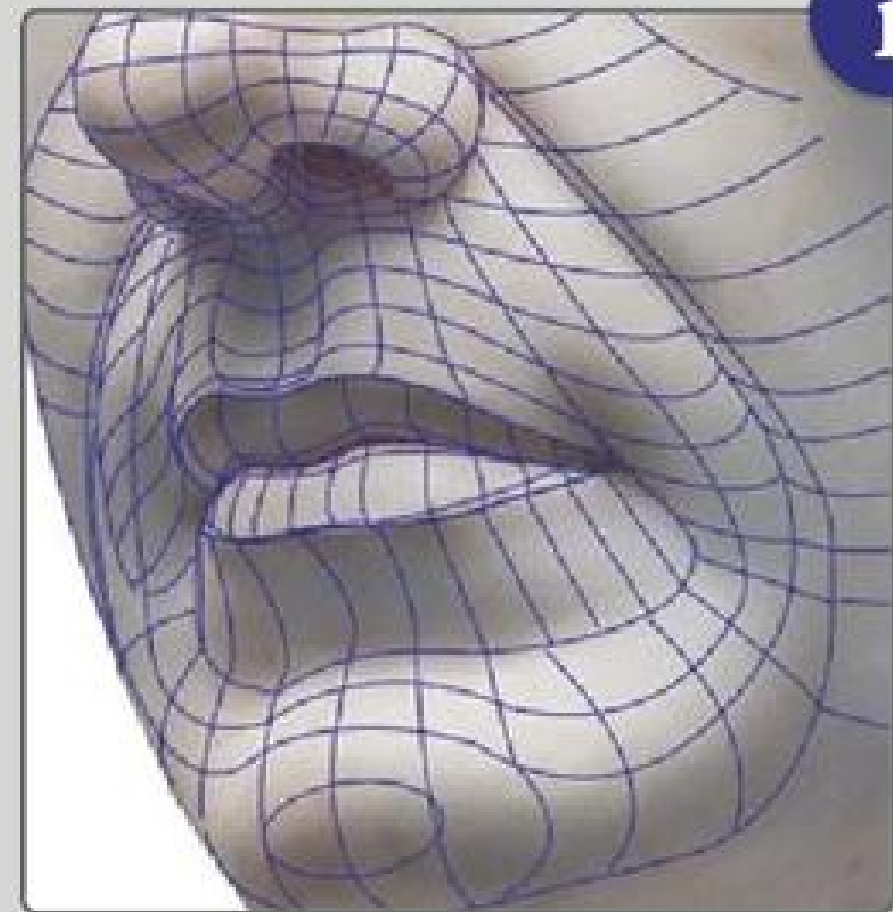

i



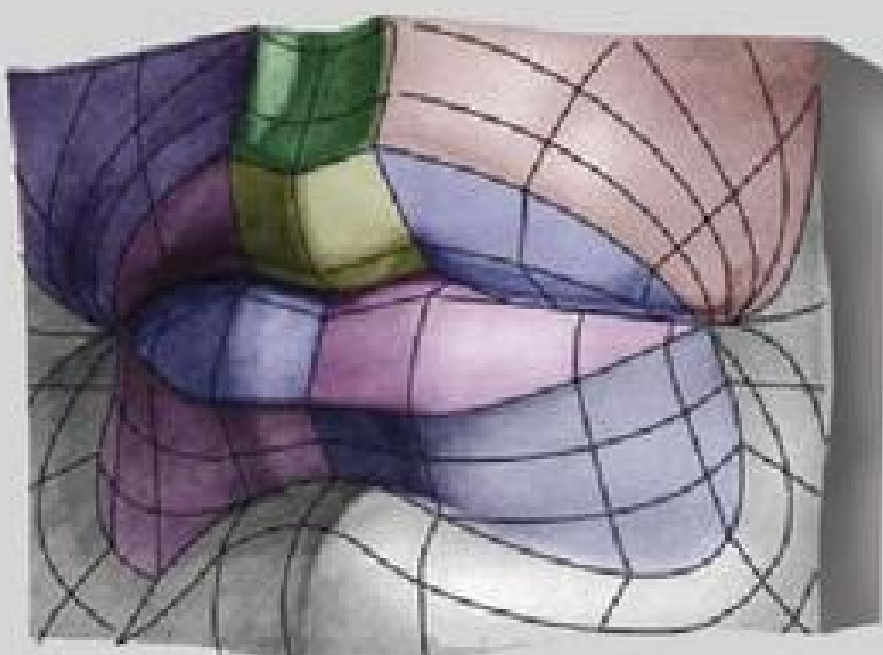

i



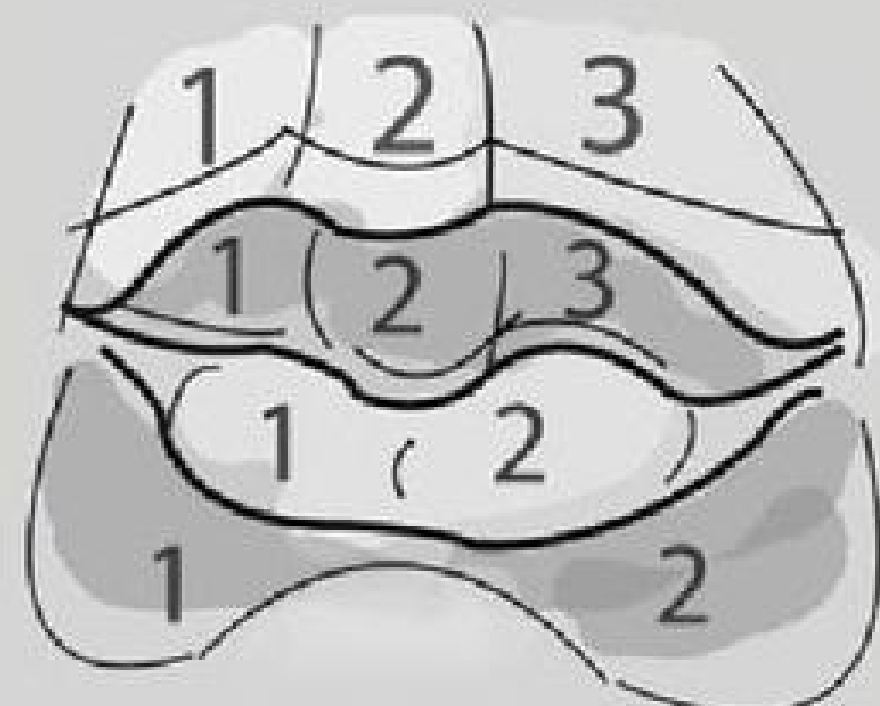

## MOUTH

i

MOUTH EXPRESSIONS – IT'S ALL ABOUT PULLING AND SQUEEZING.



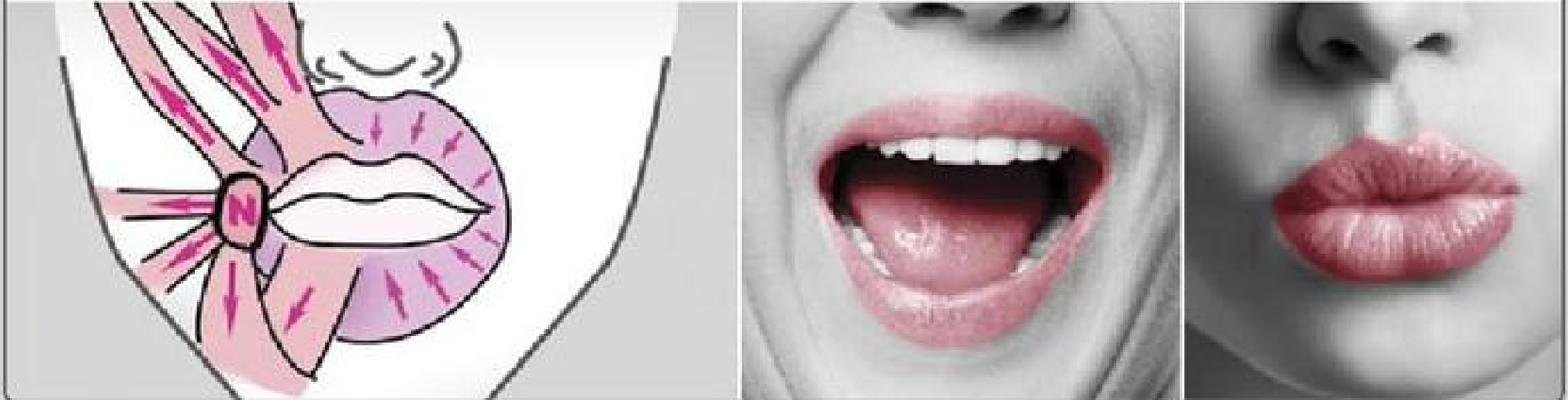

i

WHAT IS THIS BUMP?



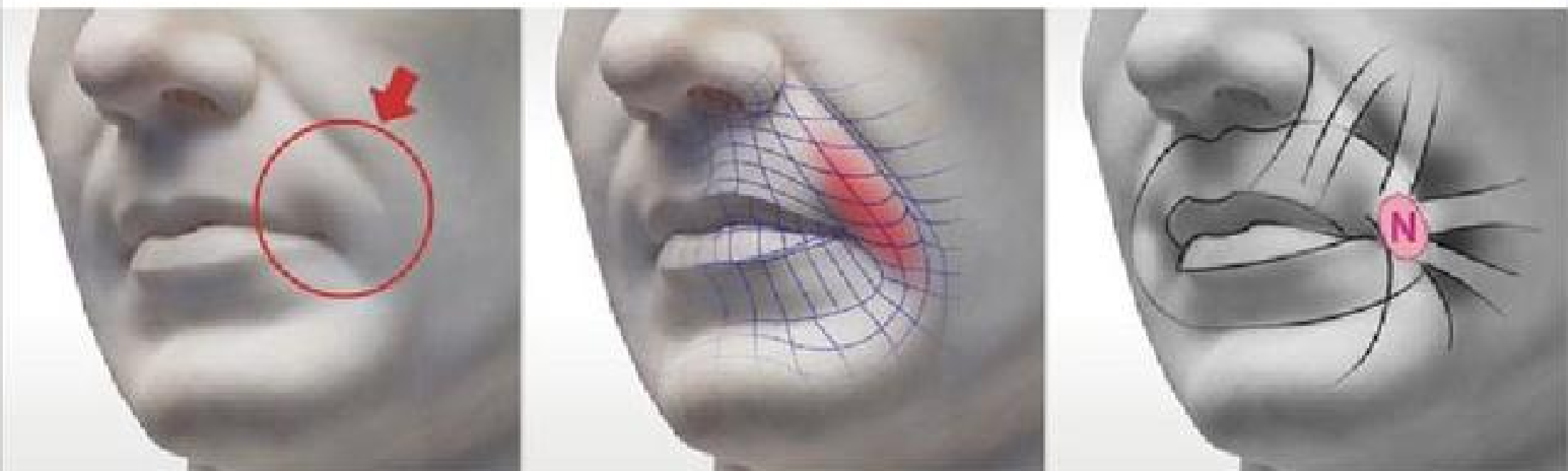

IT IS CALLED THE **"NODE"**.

IT IS THE POINT WHERE SEVERAL FACIAL MUSCLES CONNECT TO THE CORNER OF THE MOUTH.



WHEN YOU SCULPT EXPRESSIONS, REMEMBER BONY LANDMARKS! BY PULLING IN DIFFERENT DIRECTIONS, THESE MUSCLES CREATE THE EXPRESSIONS, WHILE SKULL REMAINS THE SAME.



## MOUTH EXPRESSIONS



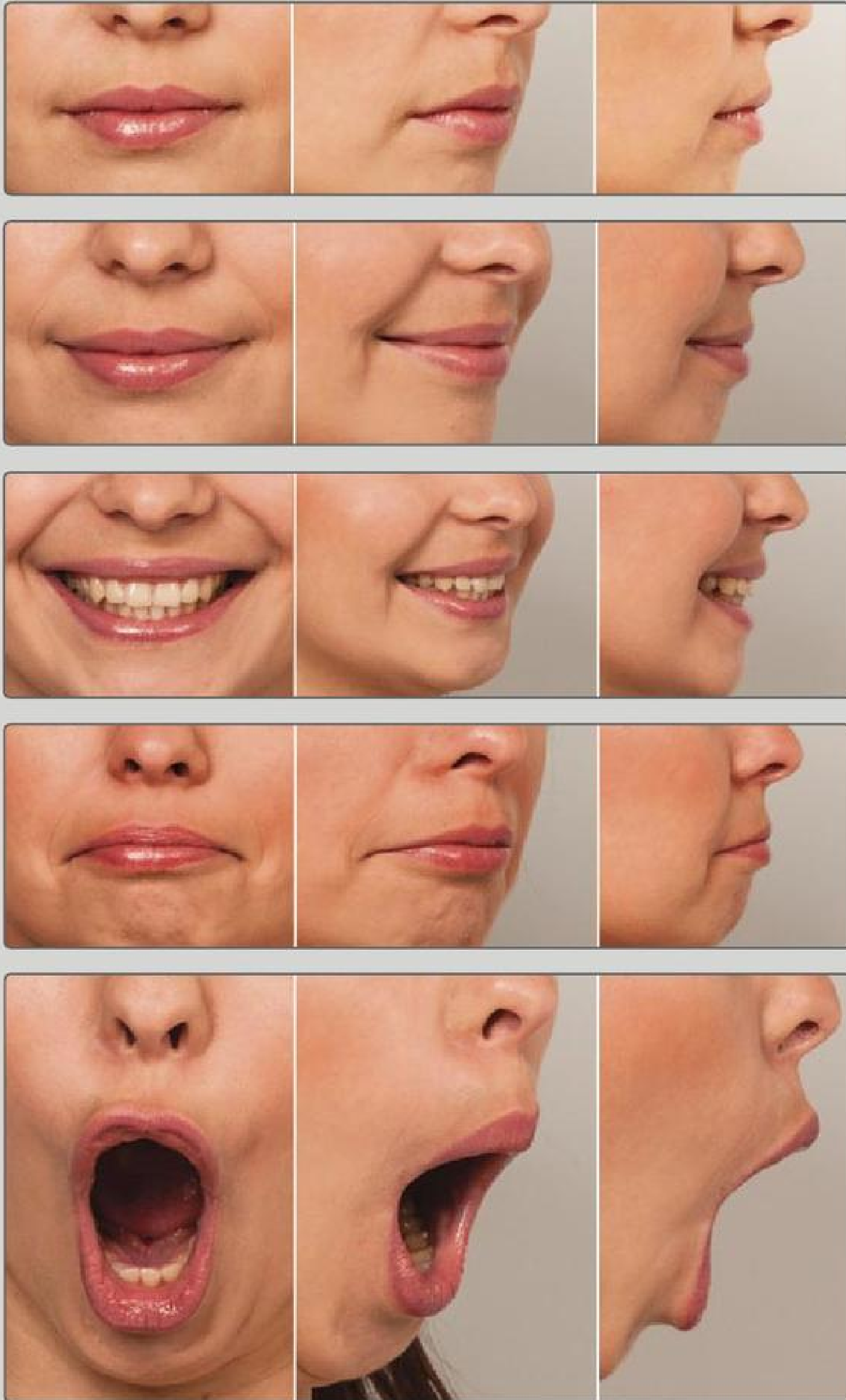

## MORE MOUTH EXPRESSIONS

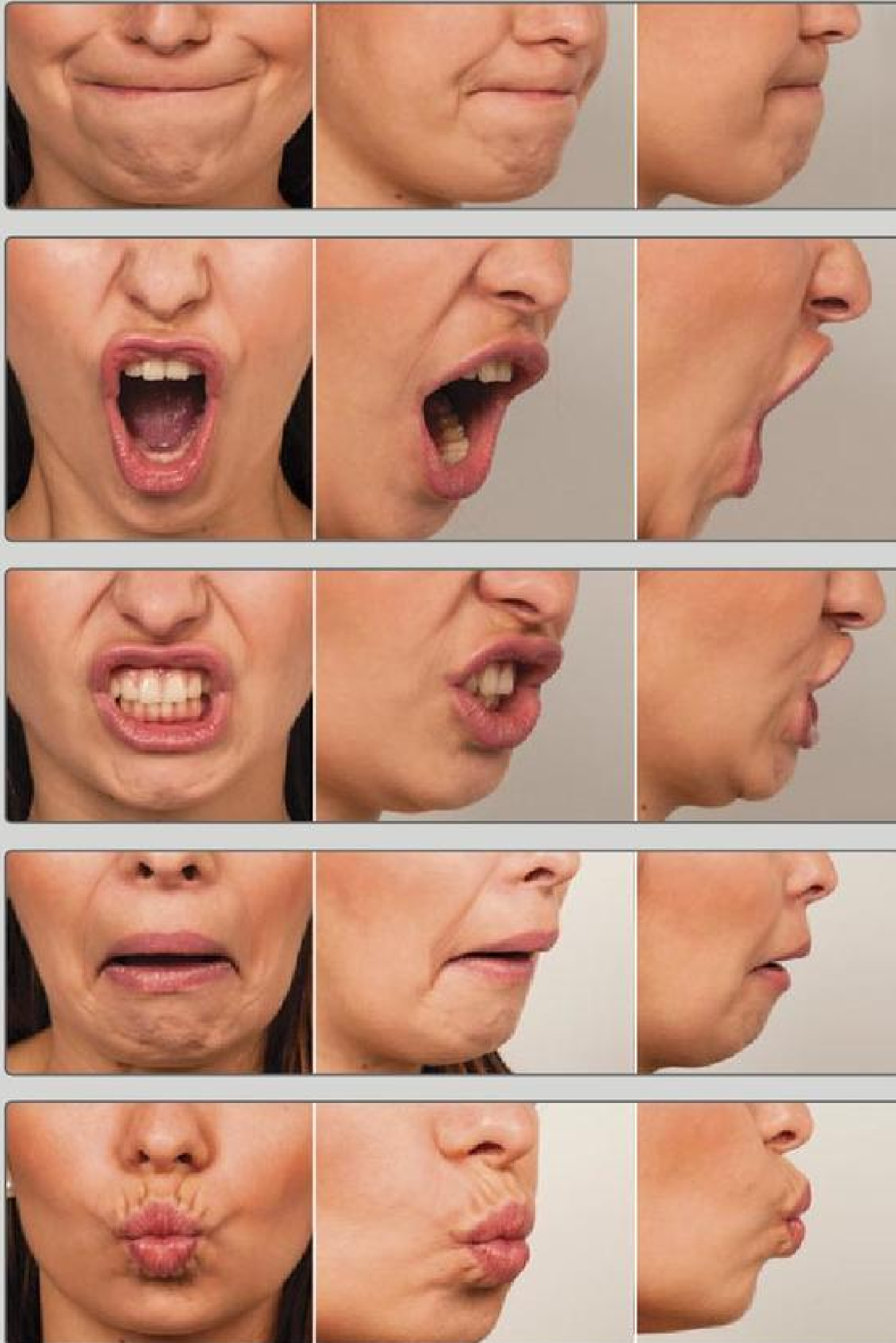

## EVEN MORE MOUTH EXPRESSIONS



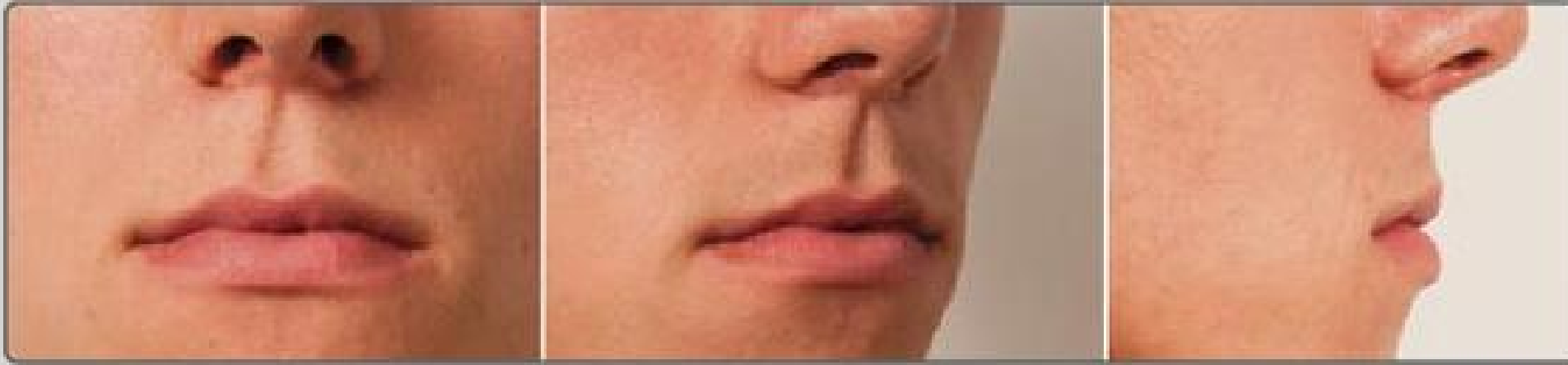

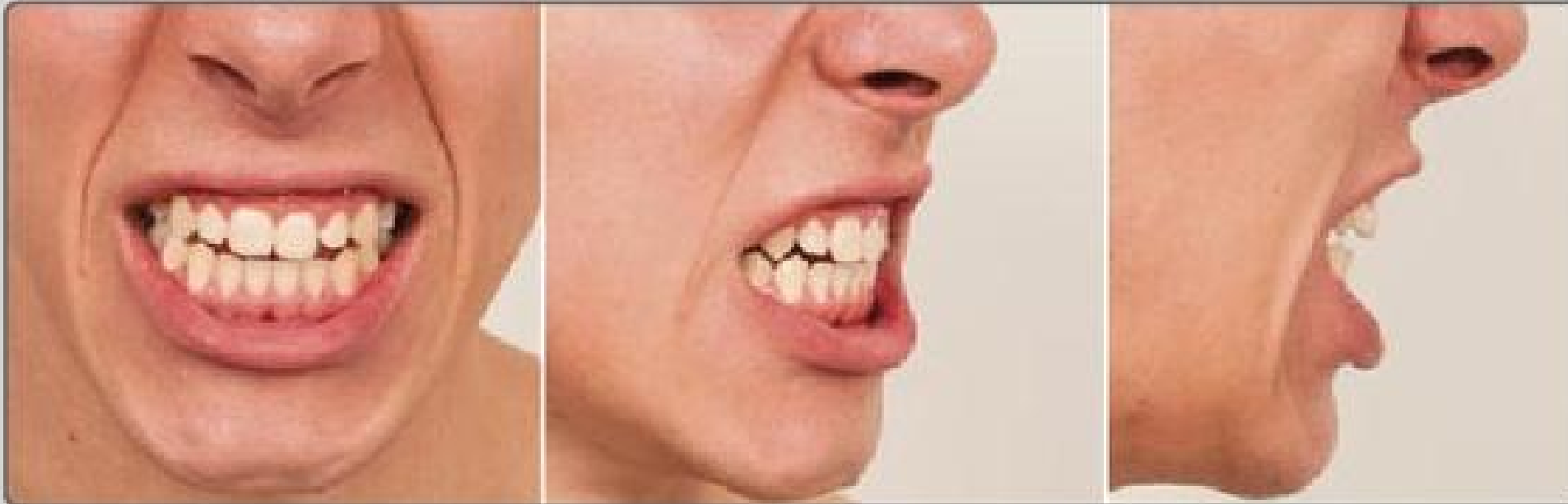

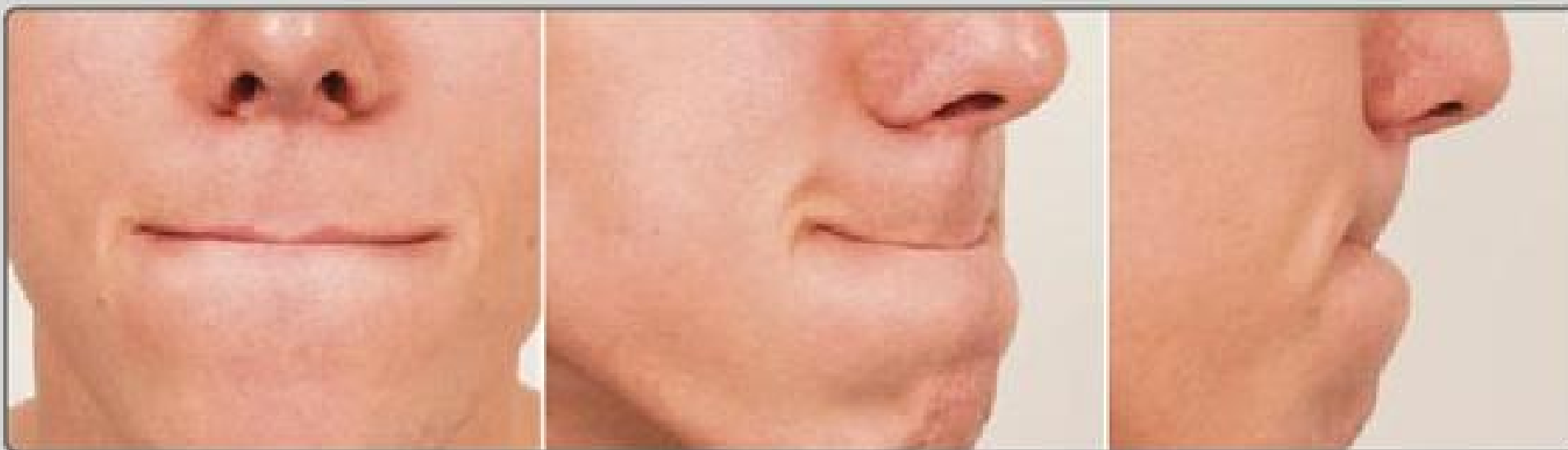

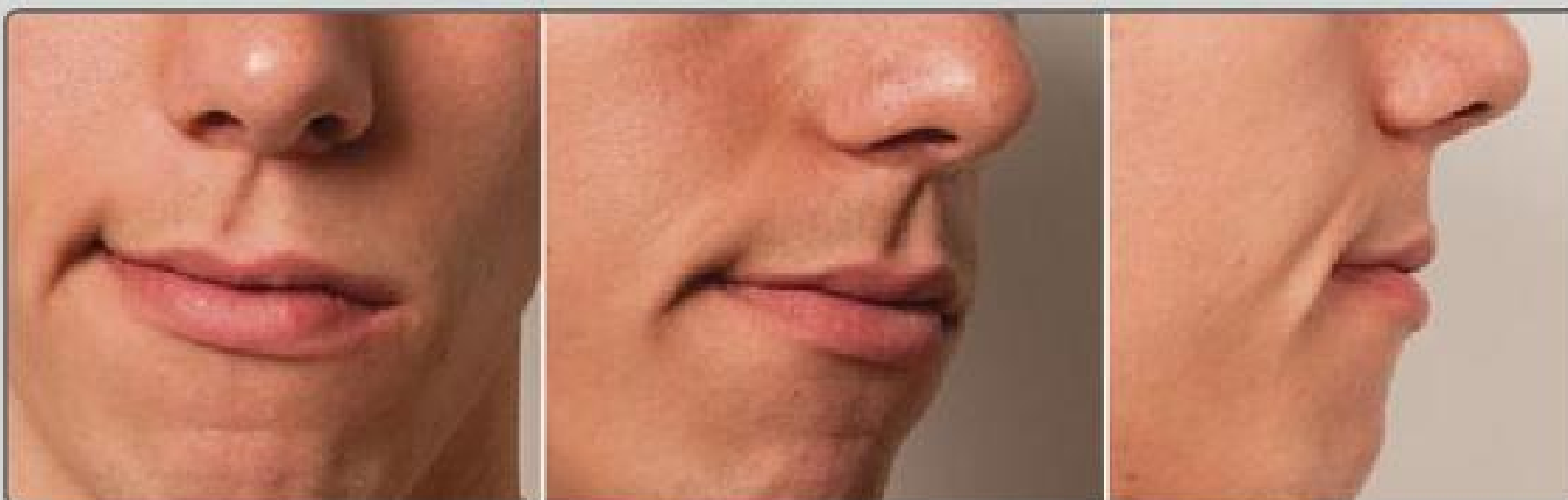

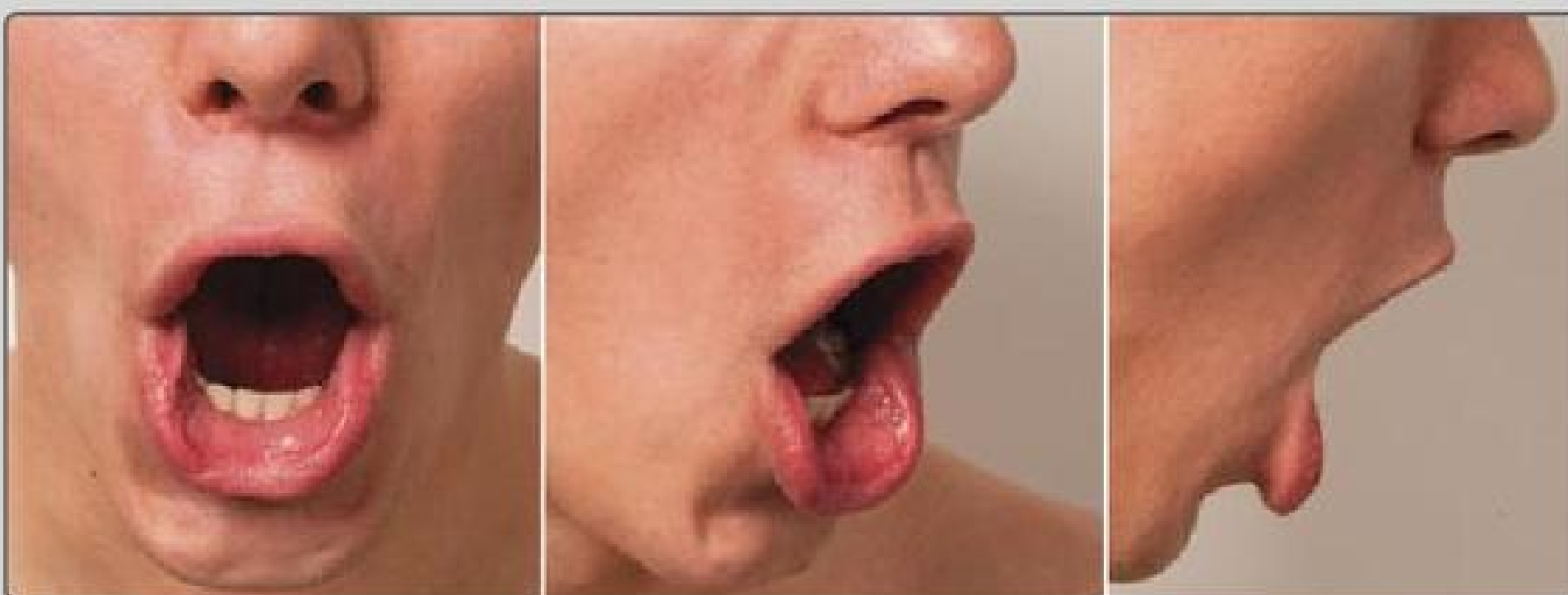

## PLATYSMA MUSCLE



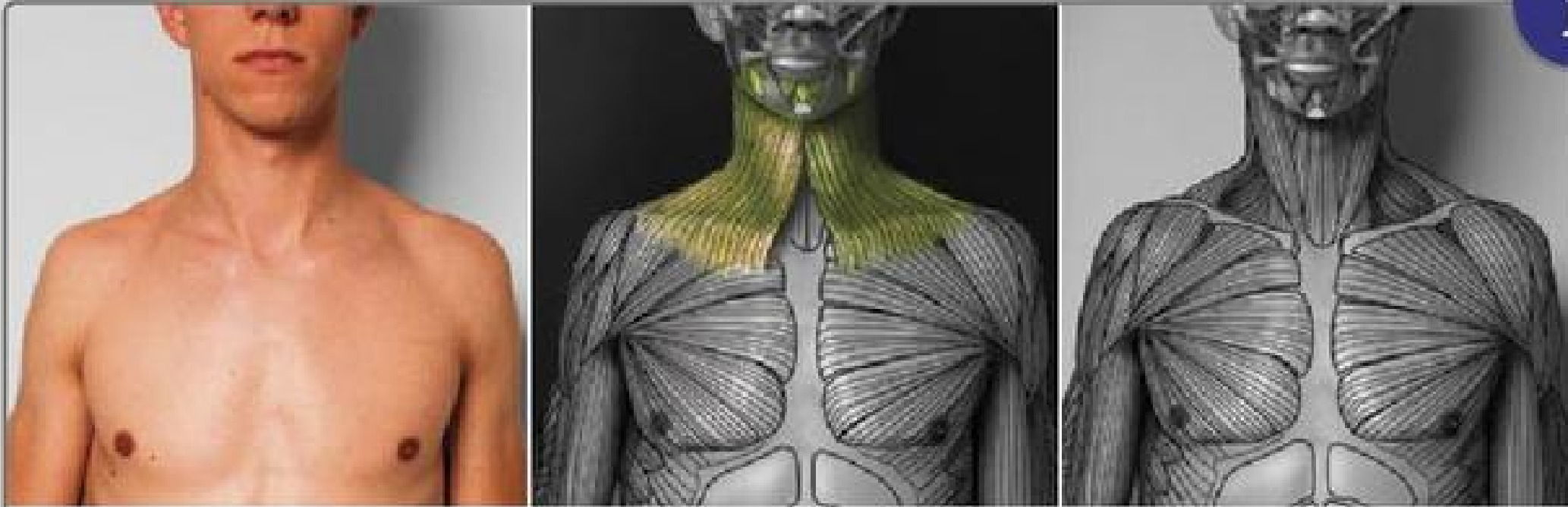

i

THE **PLATYSMA** IS A BROAD, THIN LAYER OF MUSCLE THAT IS SITUATED ON EACH SIDE OF THE NECK IMMEDIATELY UNDER THE SUPERFICIAL FASCIA.



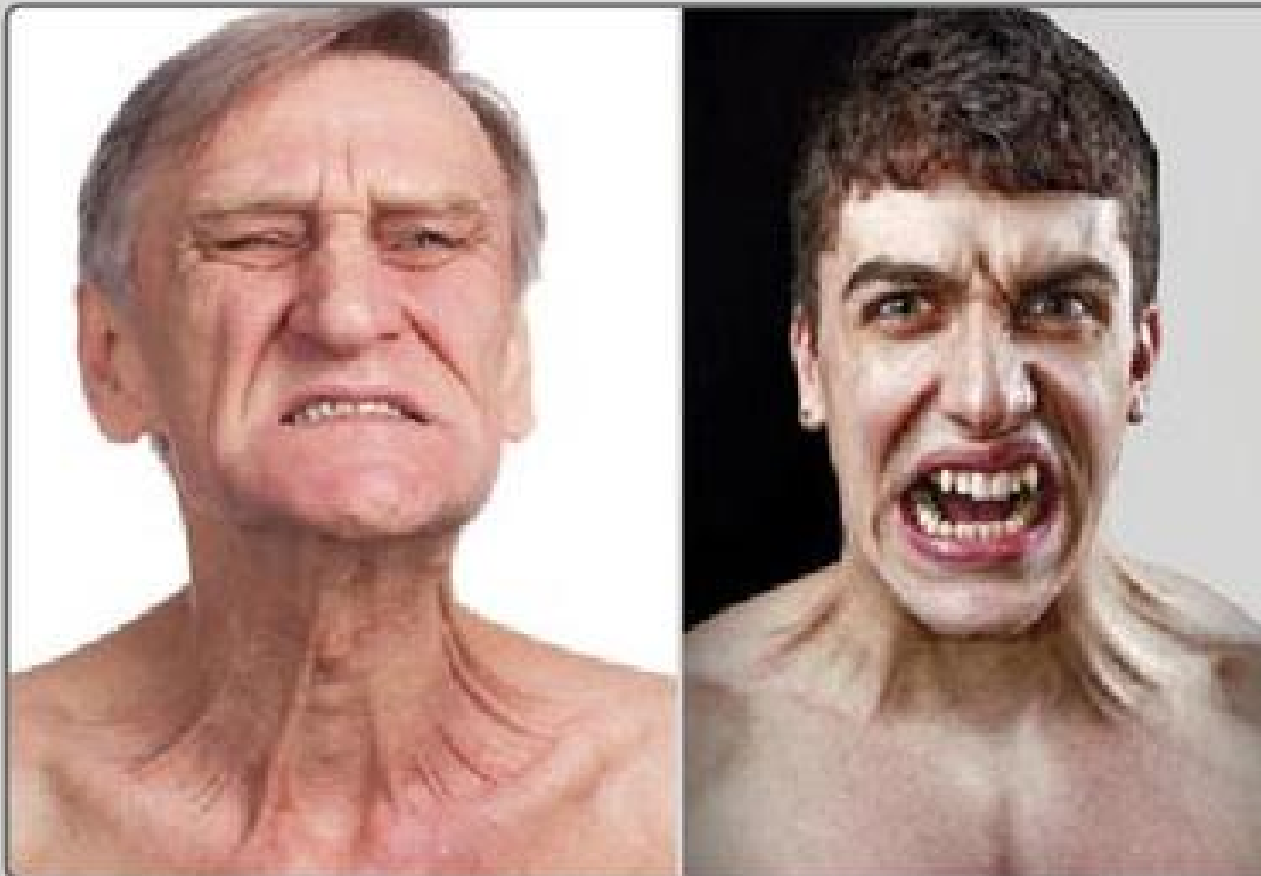

i

THE **PLATYSMA** BELONGS TO THE GROUP OF FACIAL MUSCLES AND DRAWS THE CORNERS OF THE LOWER LIP AND MOUTH TO THE SIDES AND DOWNWARD. WHEN FLEXED FORCEFULLY, IT EXPANDS THE NECK AND DRAWS ITS SKIN UPWARD.



!

WEAKNESS OF THIS MUSCLE IS OFTEN THE MAJOR FACTOR IN CAUSING SAGGING UNDER THE CHIN IN OLDER PEOPLE (THIS IS NOT DUE TO AGING SKIN OR FROM FAT ACCUMULATION).

## STERNOCLEIDOMASTOID MUSCLE IN ACTION

i



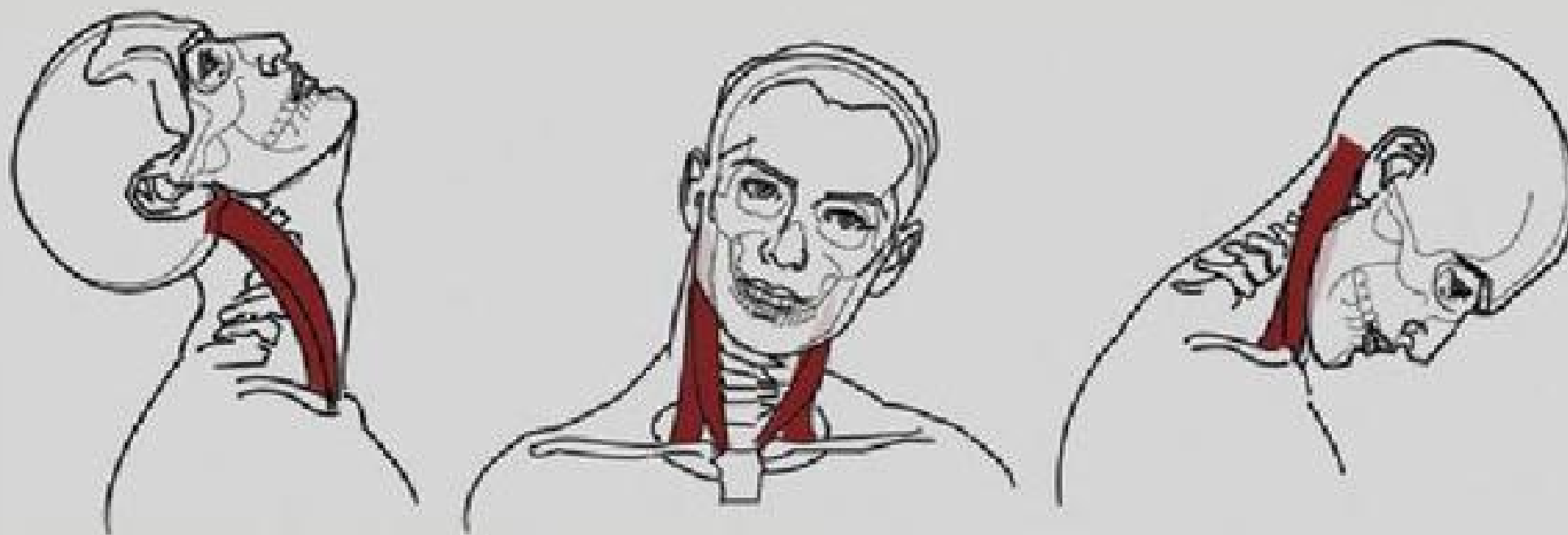

HEAD UP (BN) ABOVE (BE)

BOTTOM OF NOSE (BN)

BOTTOM OF EAR (BE)



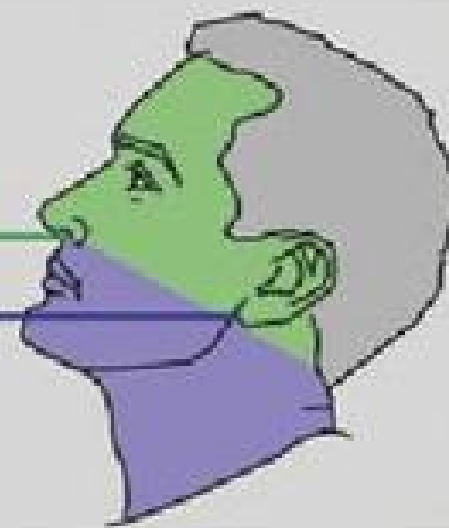

HEAD STRAIGHT (BN) LINED UP WITH (BE)

(BN) = (BE)



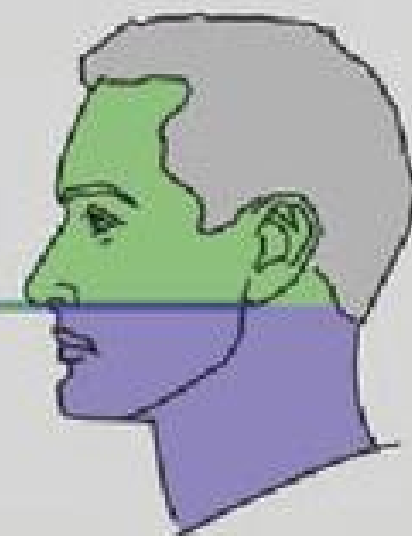

HEAD DOWN (BE) ABOVE (BN)

BOTTOM OF EAR (BE)

BOTTOM OF NOSE (BN)



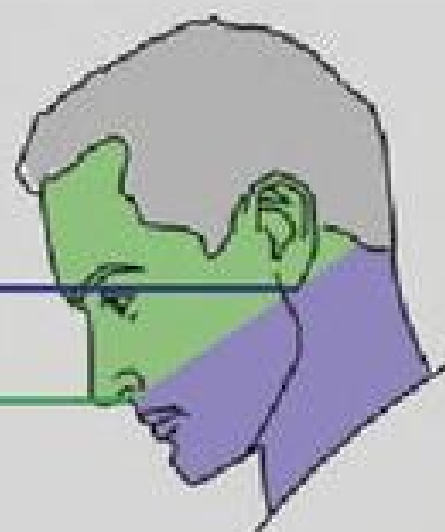

i

### 7TH CERVICAL VERTEBRAL BONE

(WHERE THE NECK MEETS THE SHOULDERS).

WHEN HEAD IS BENT FORWARD, YOU CAN SEE PROMINENT VERTEBRA AT THE TOP OF THE SPINE PROTRUDING OUTWARD SLIGHTLY.

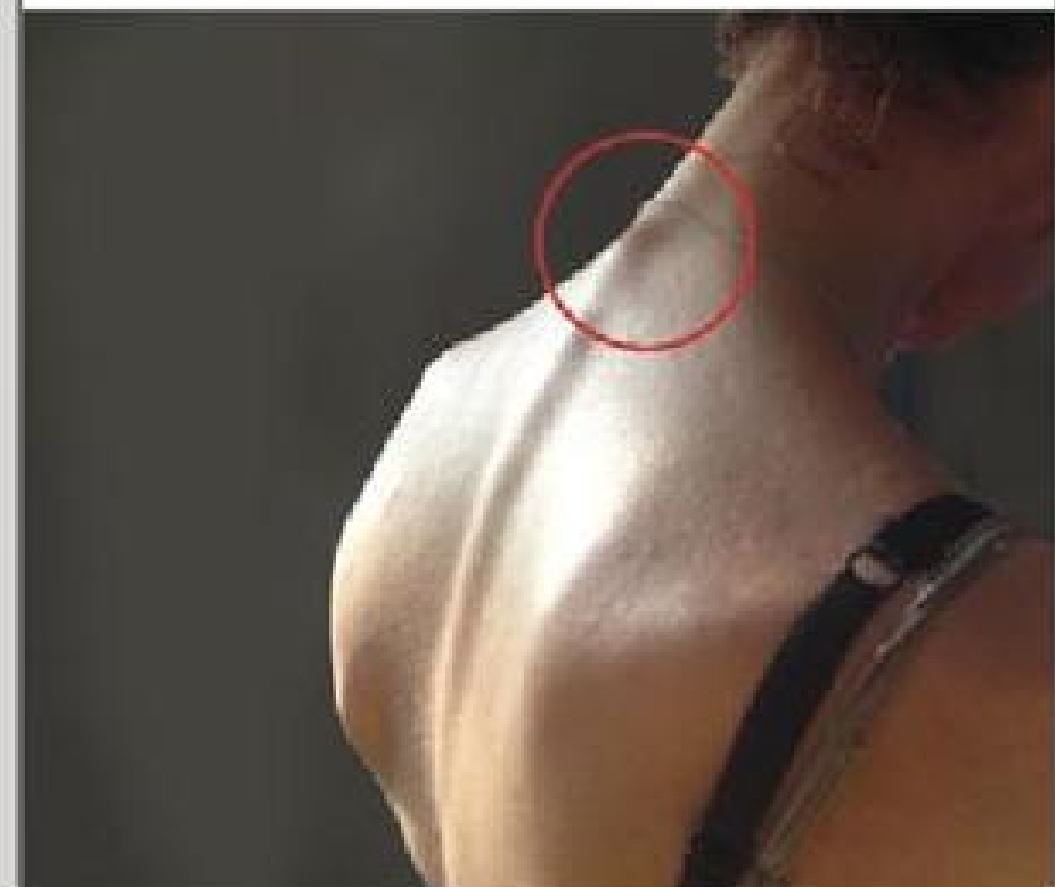

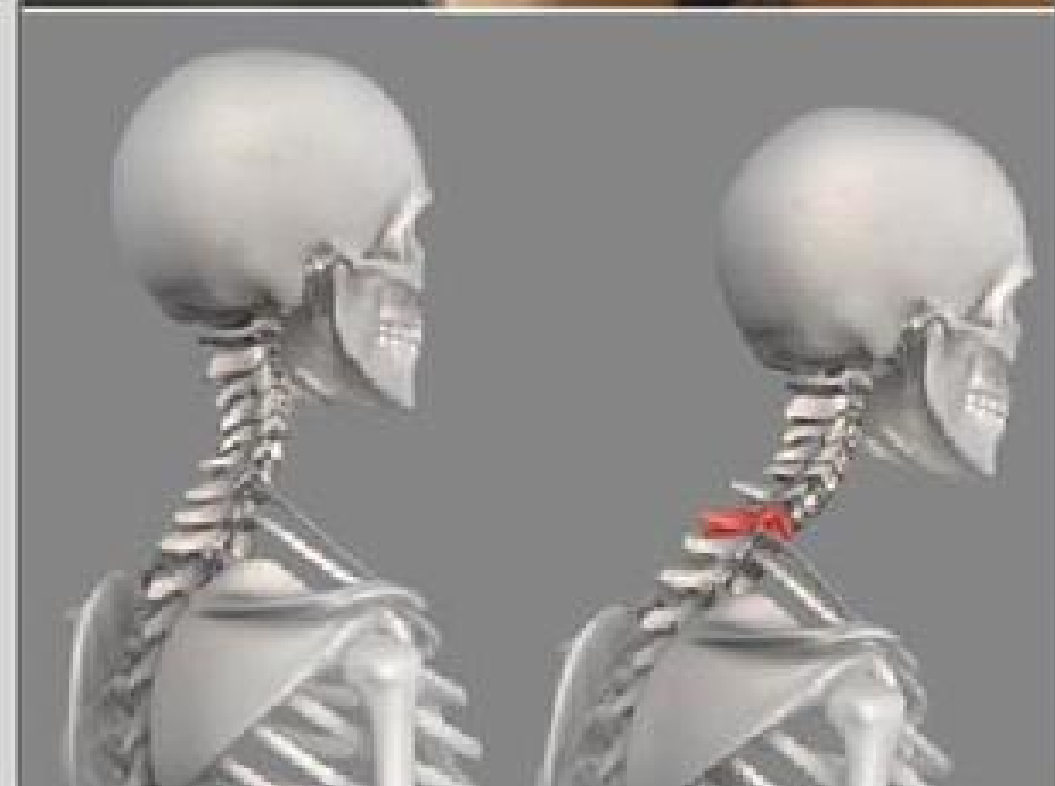

## TRAPEZIUS MUSCLE, STERNOCLEIDOMASTOID MUSCLE

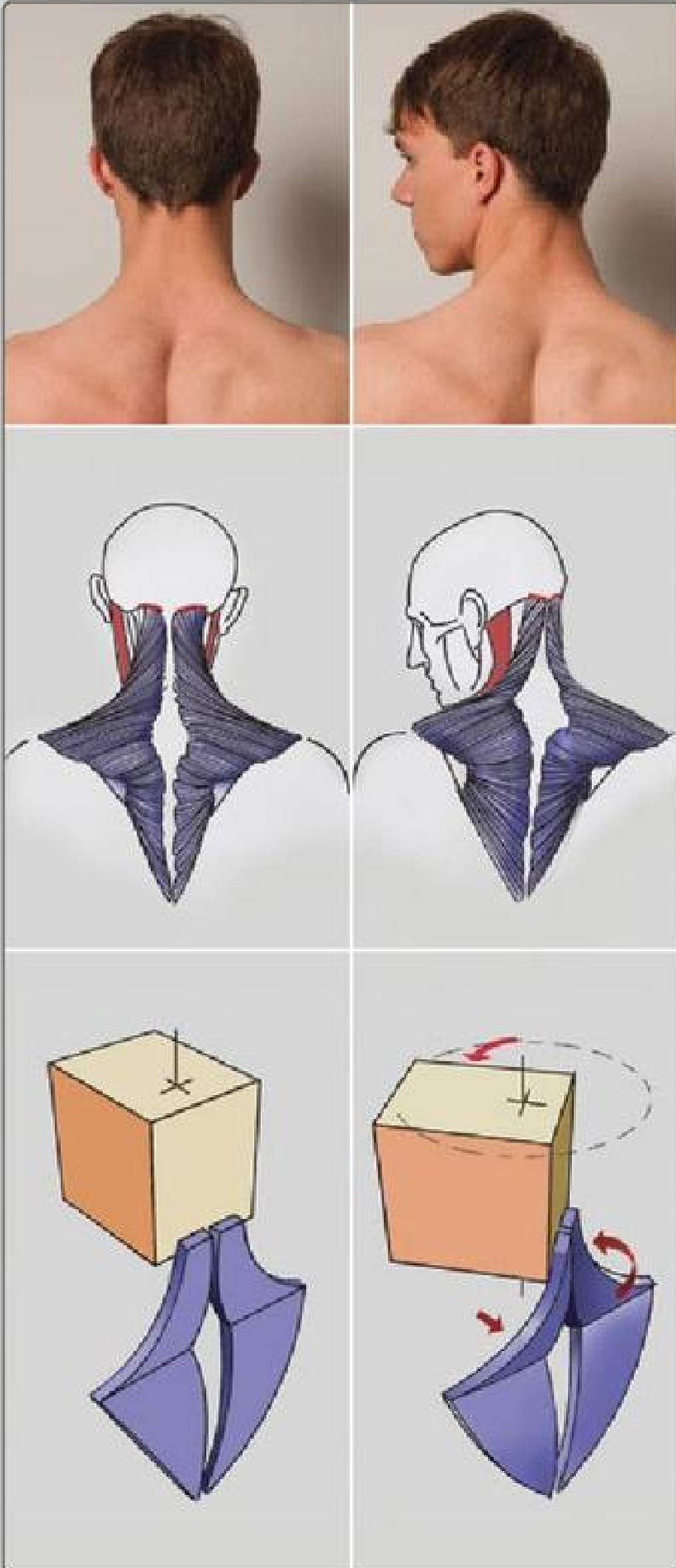

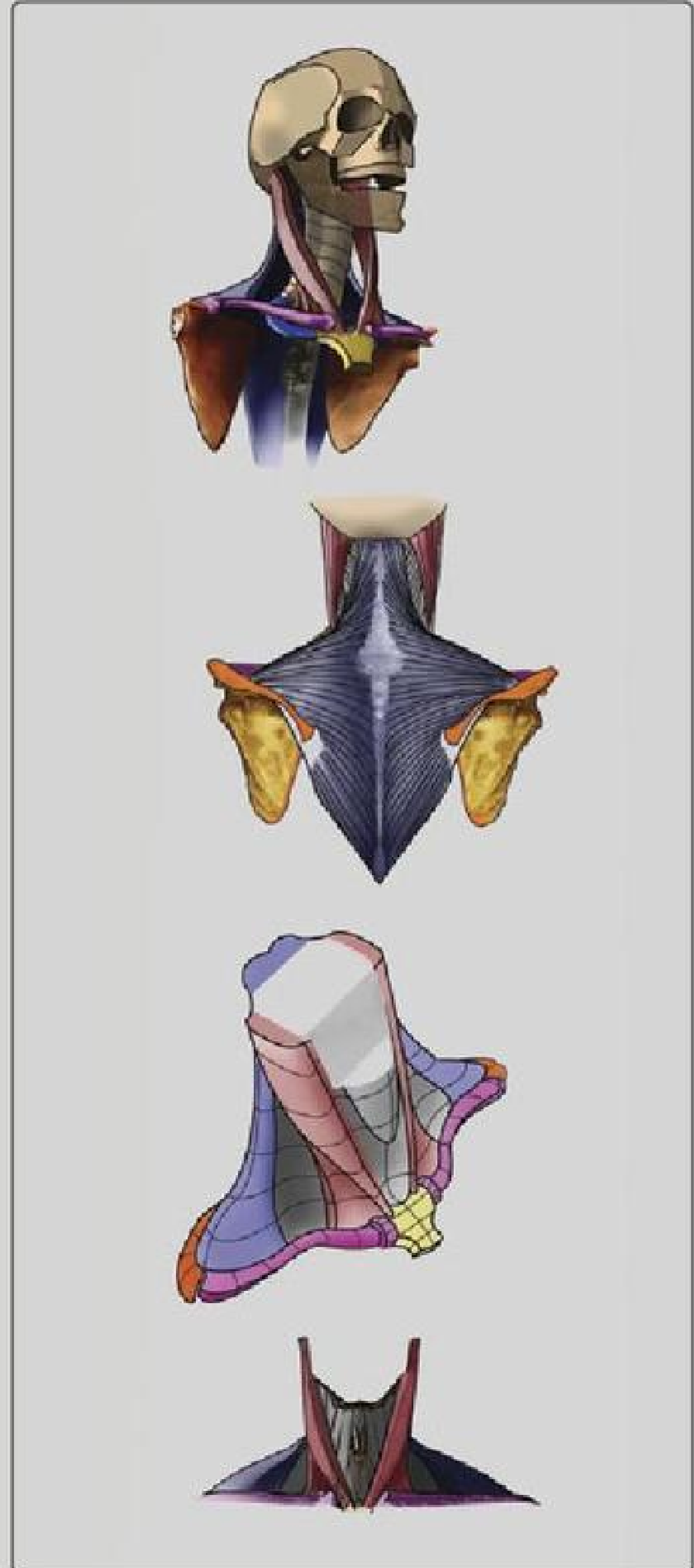

## MAJOR NECK MUSCLES (**TRAPEZIUS** AND **STERNOCLEIDOMASTOID**)



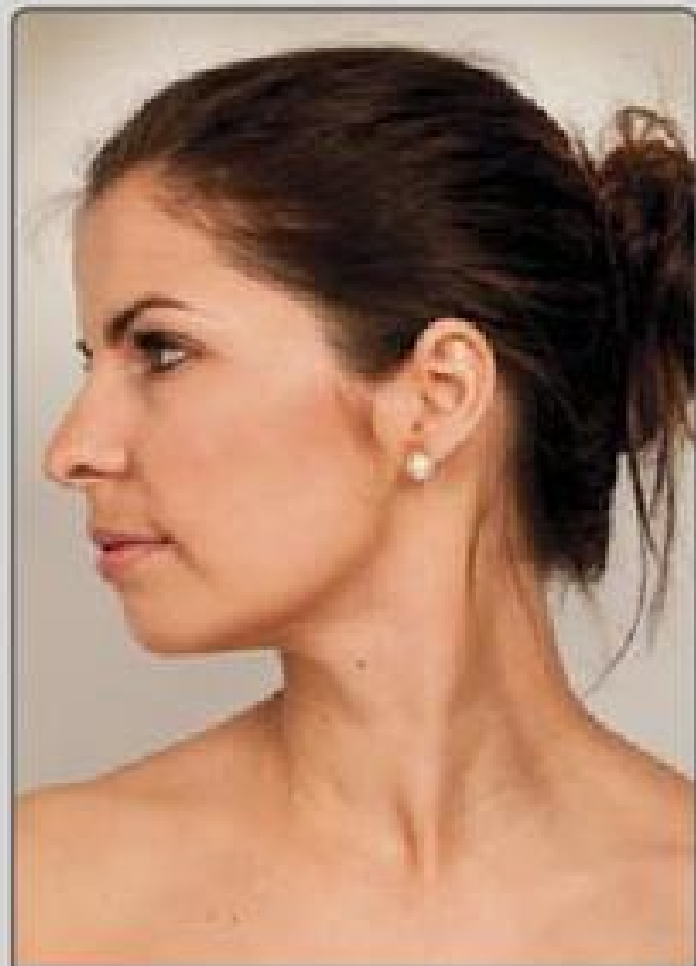

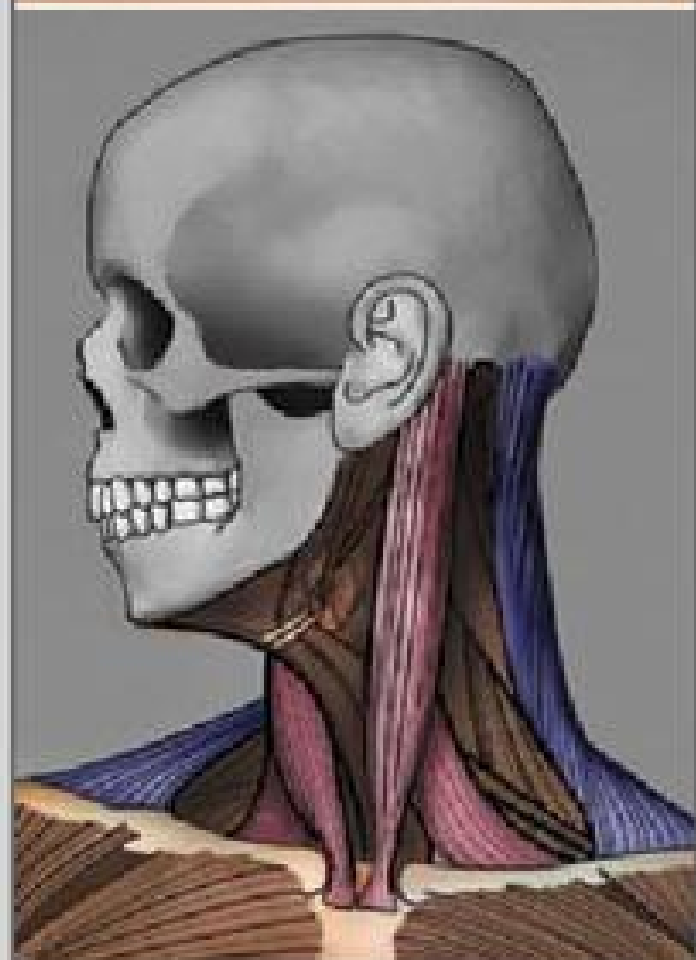

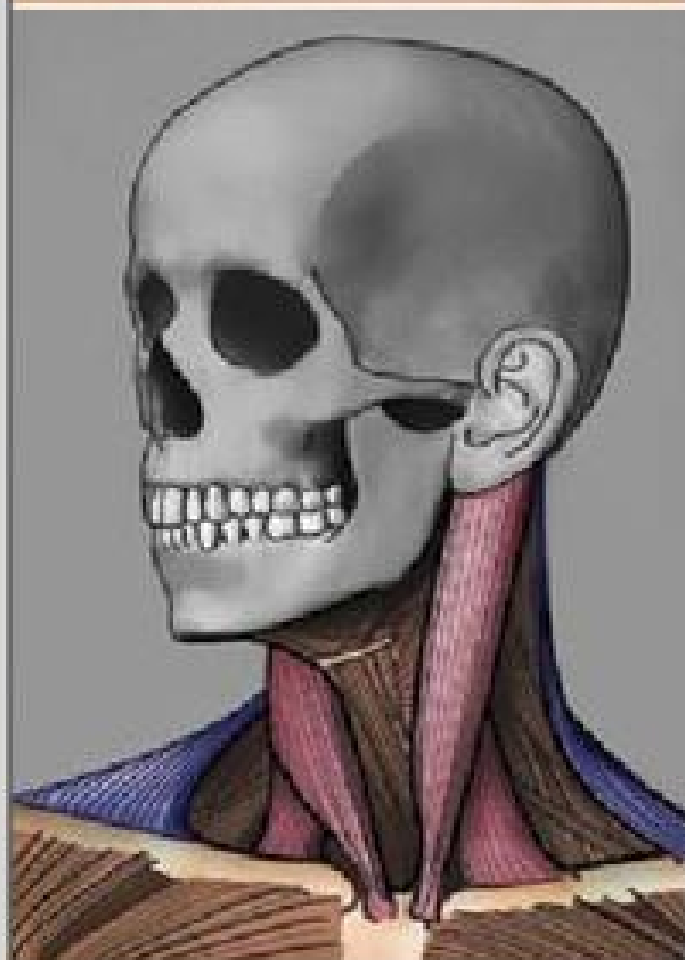

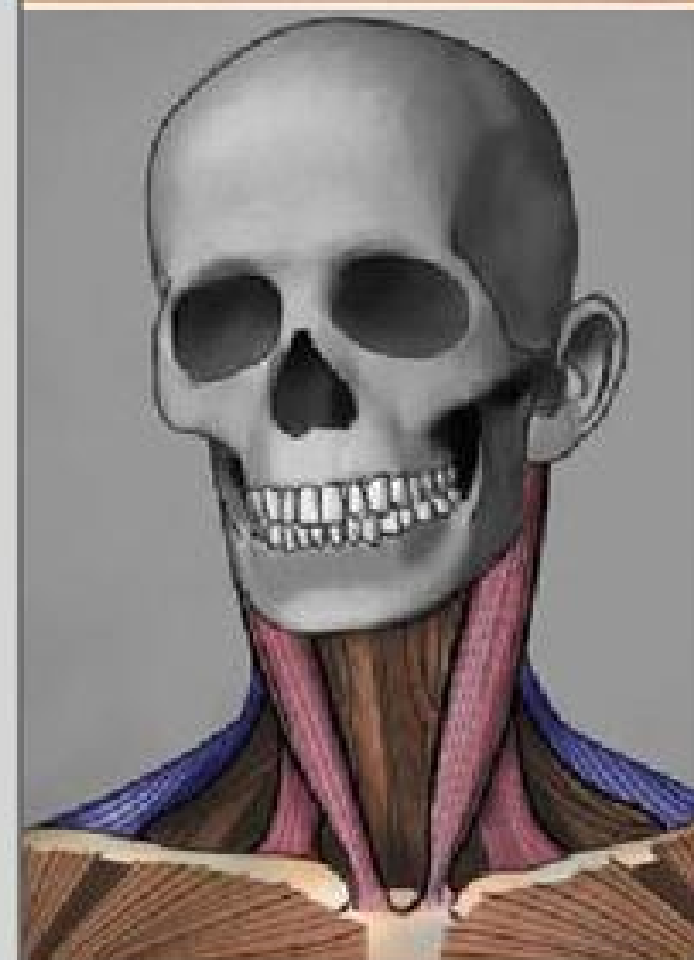

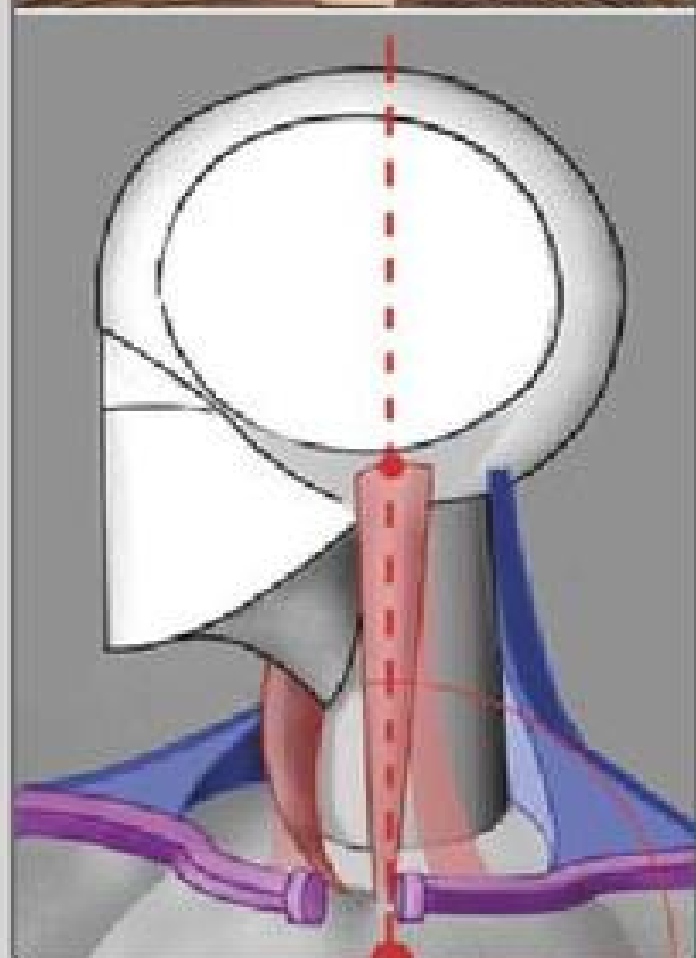

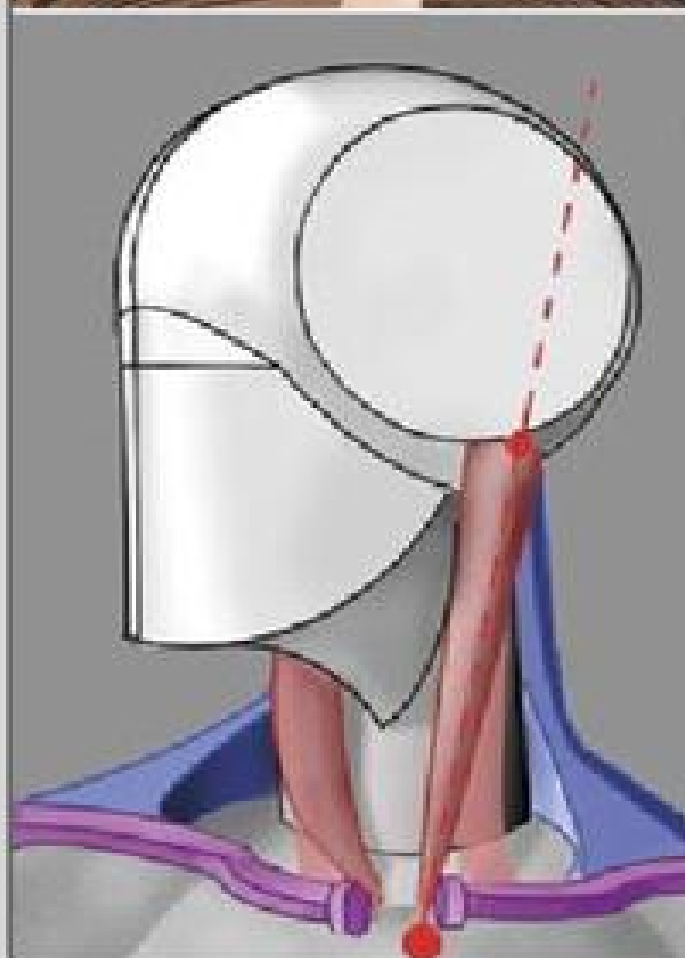

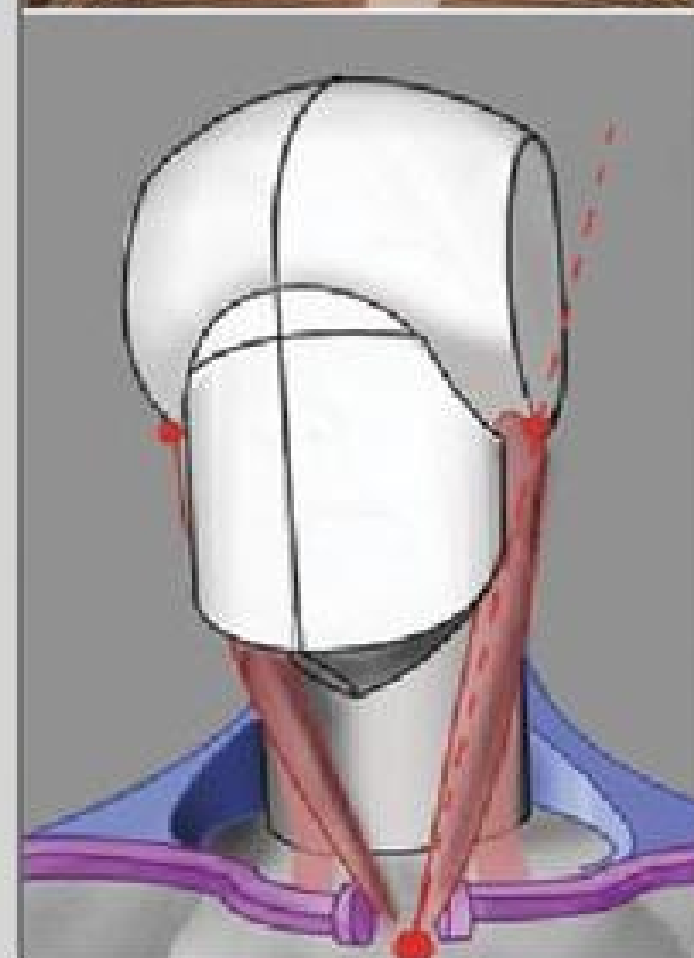

# EAR

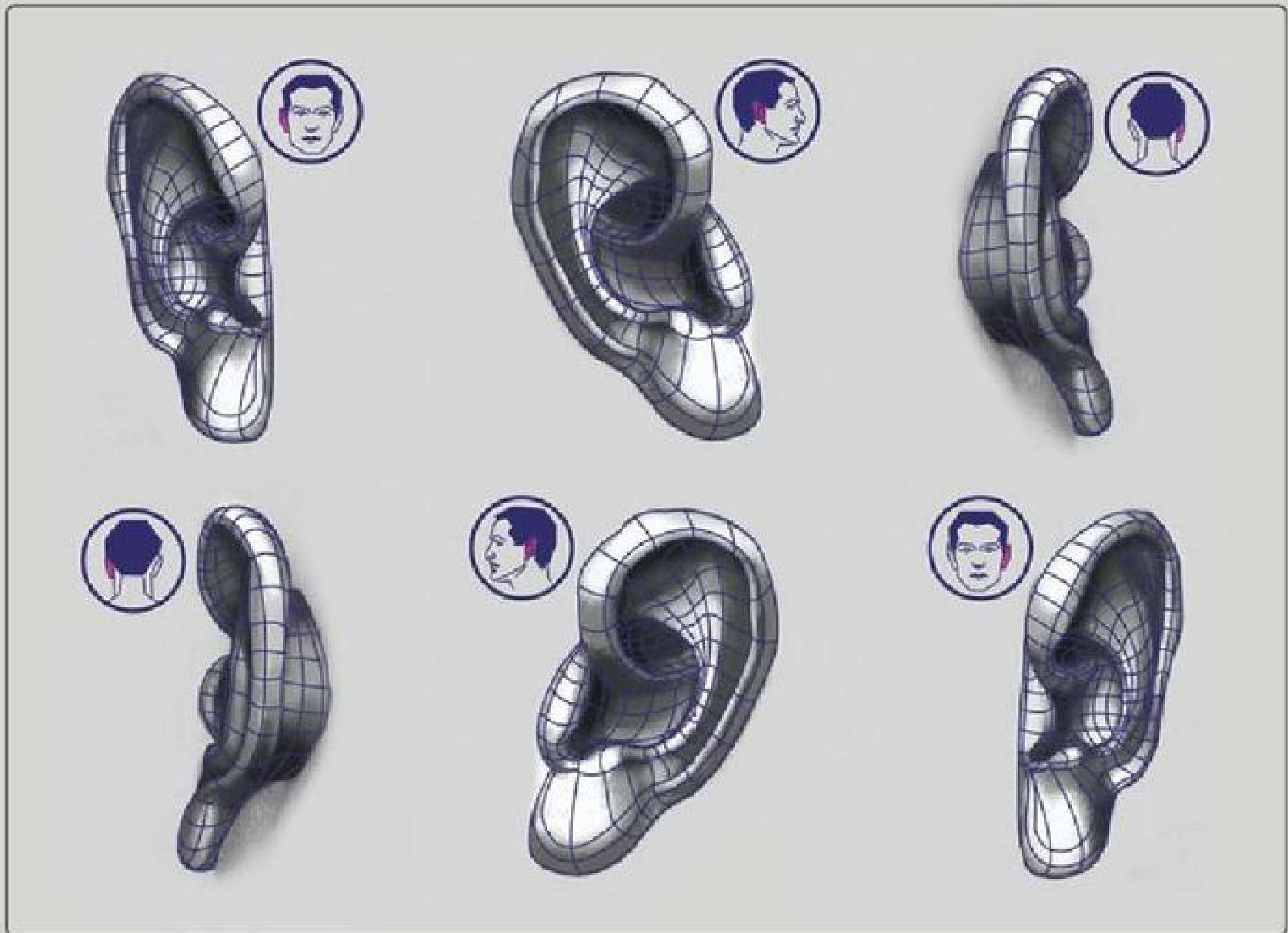

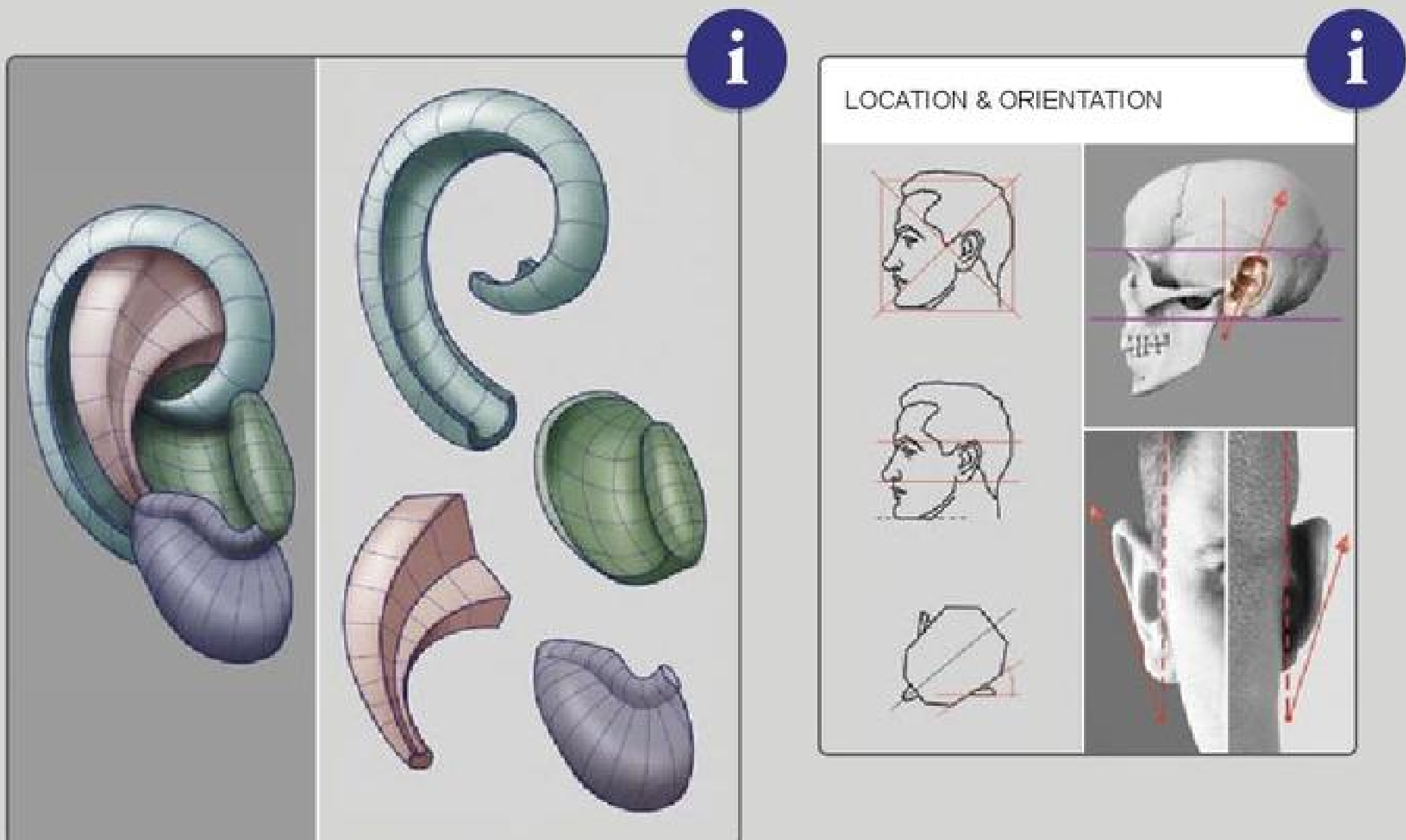

## CLASSICAL NOSE

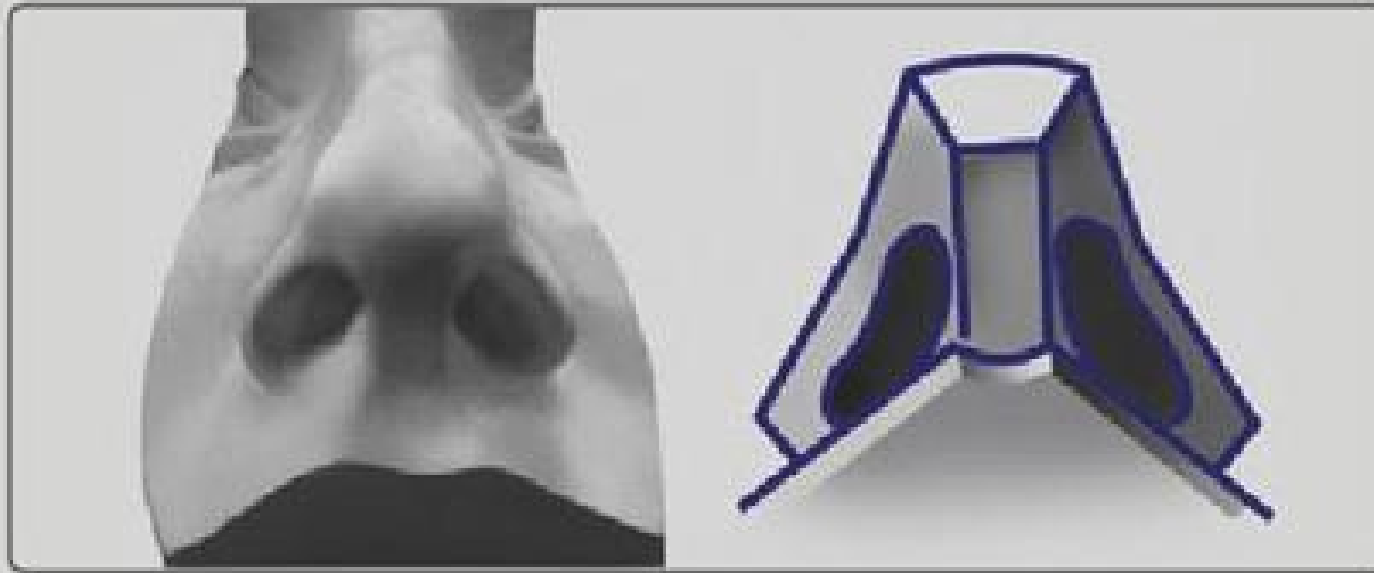

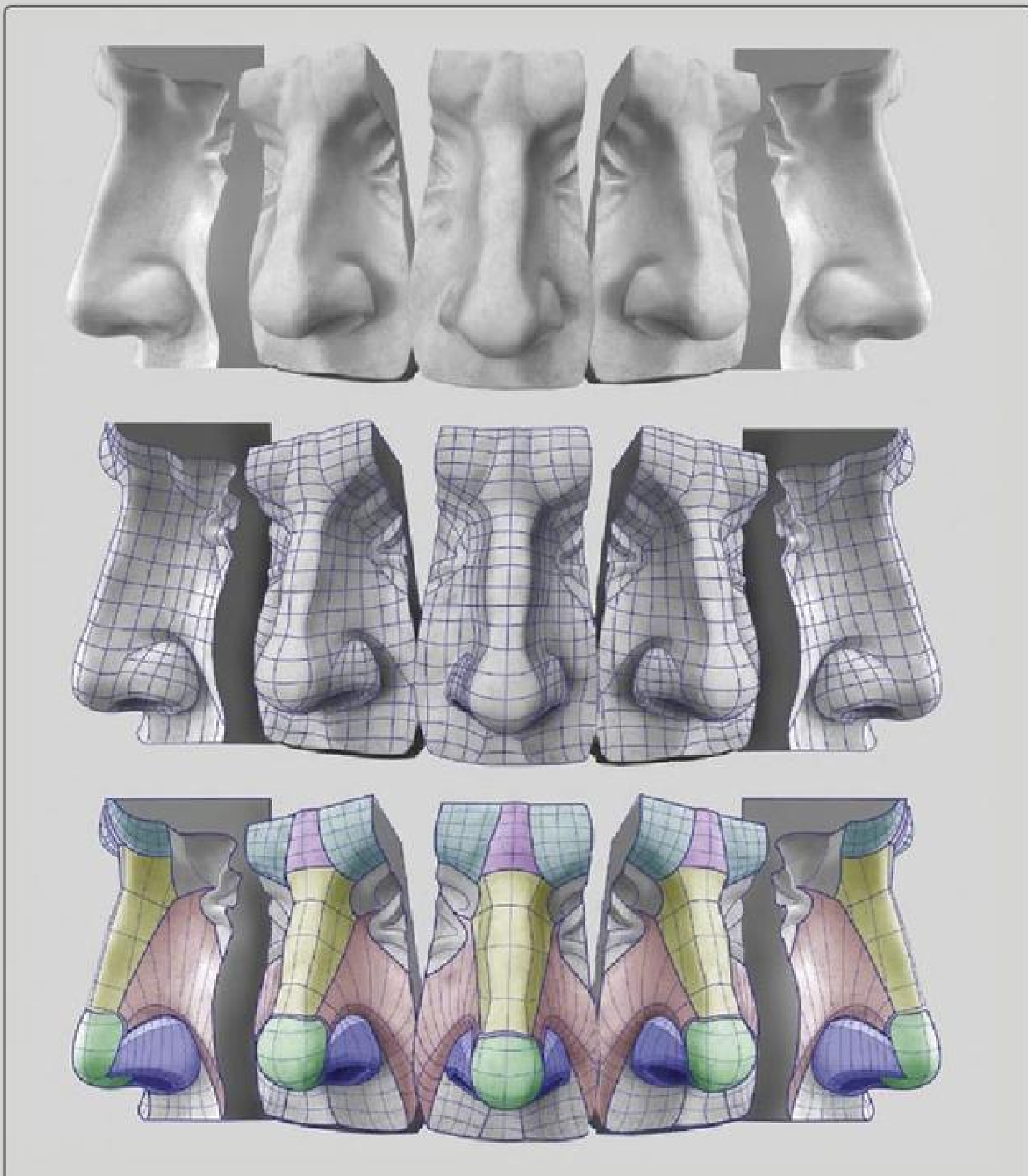

## ALL ABOUT NOSES

### NOSES CHANGE WITH AGE

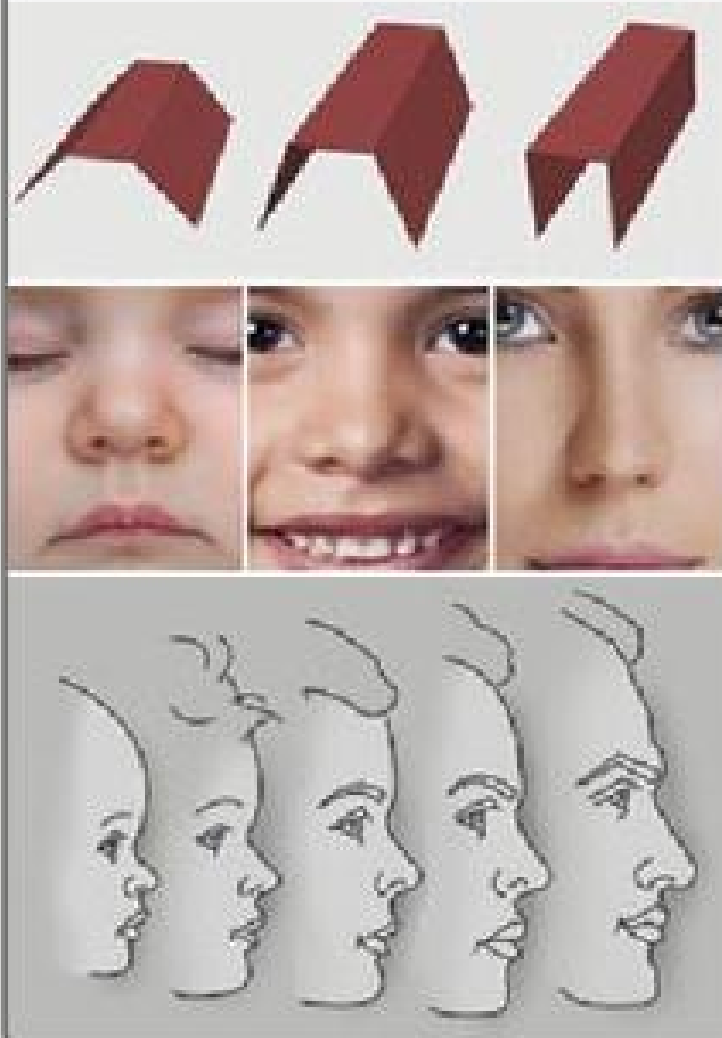

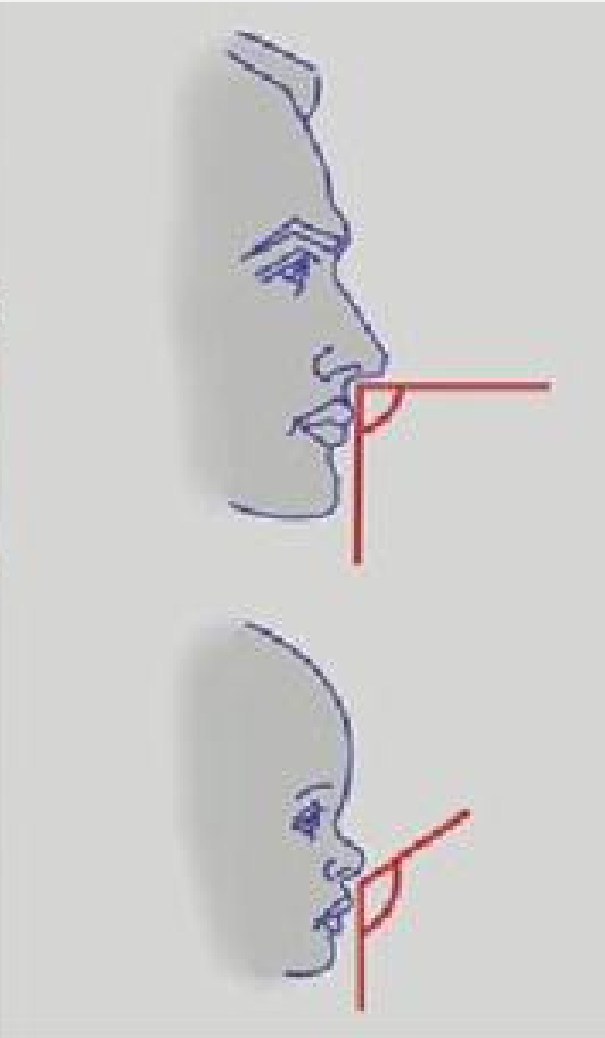

### PARTS OF A NOSE



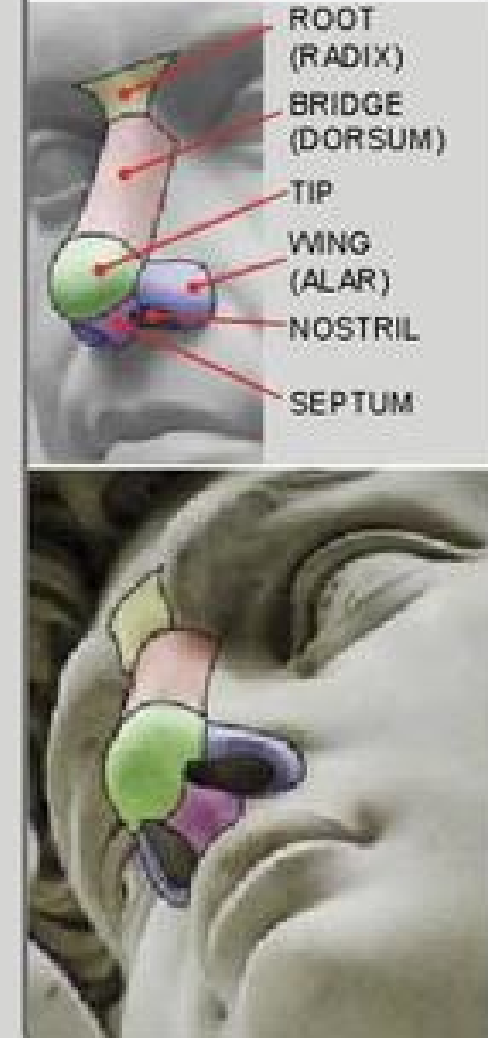

### FEMALE VS. MALE NOSE

#### IDEALISTIC NOSE



TIPPING UP THE POINT OF THE NOSE WILL MAKE IT LOOK CHILD-LIKE. GIVING IT A CONCAVE OR THIN BRIDGE WILL MAKE IT LOOK MORE FEMININE!



## FUNCTIONS OF FACIAL MUSCLES



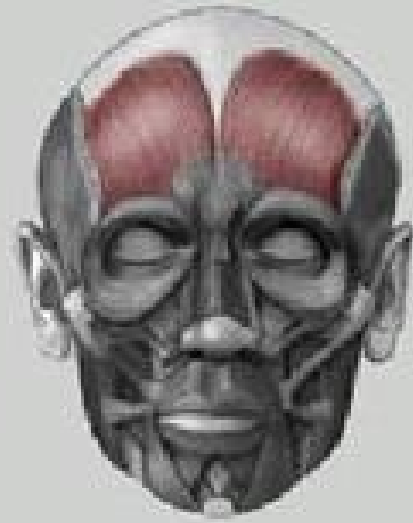

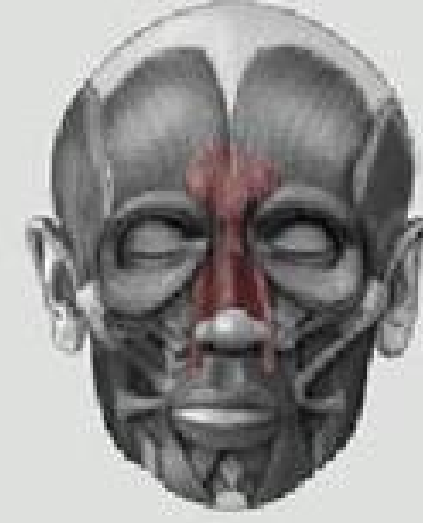

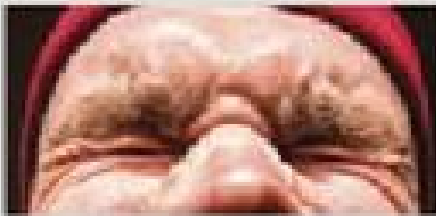

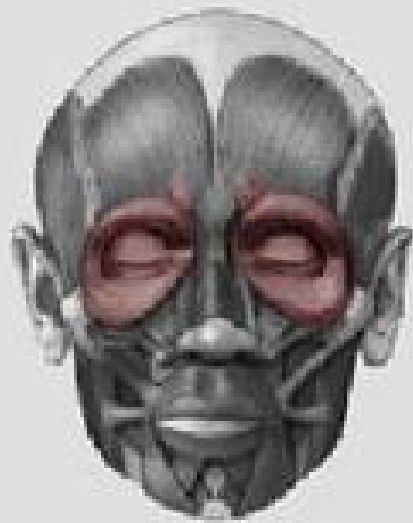

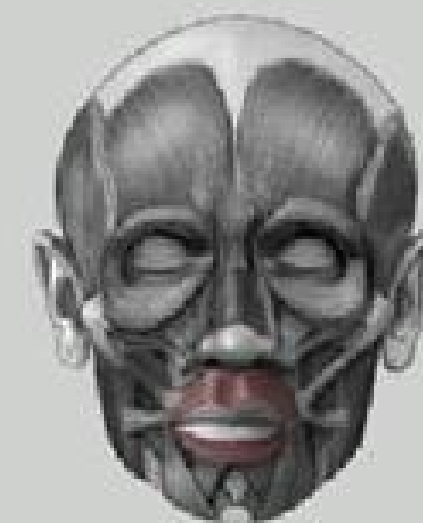

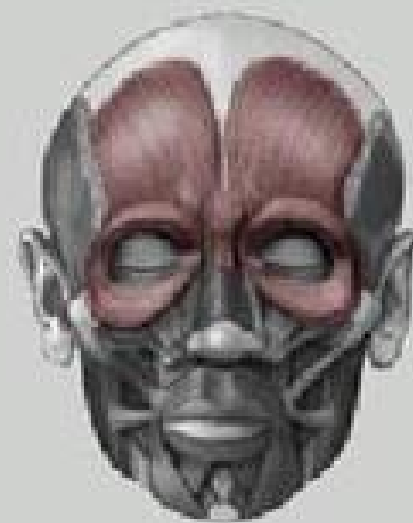

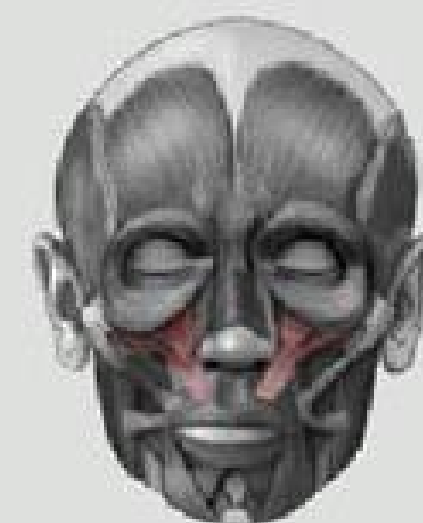

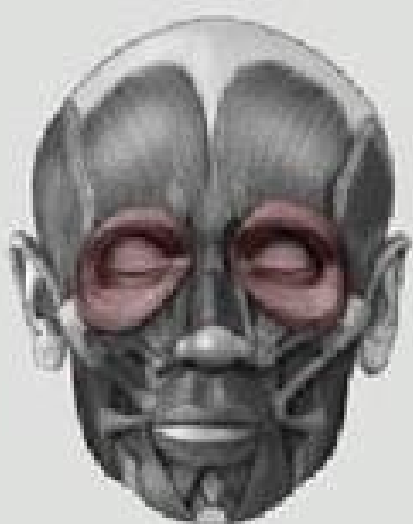

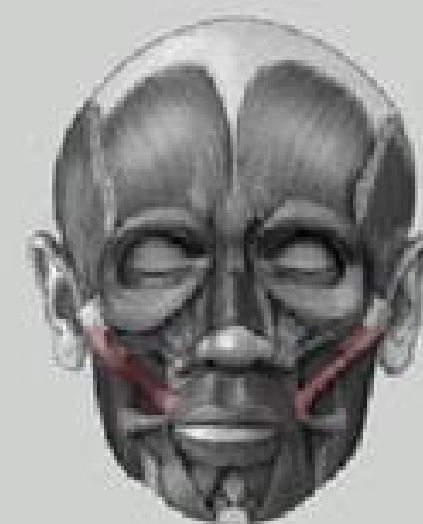

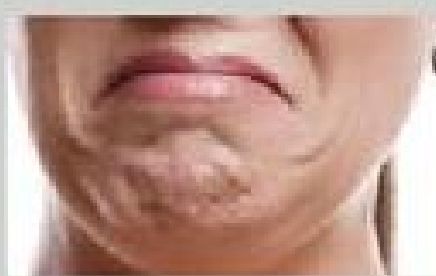

## DYNAMIC WRINKLES



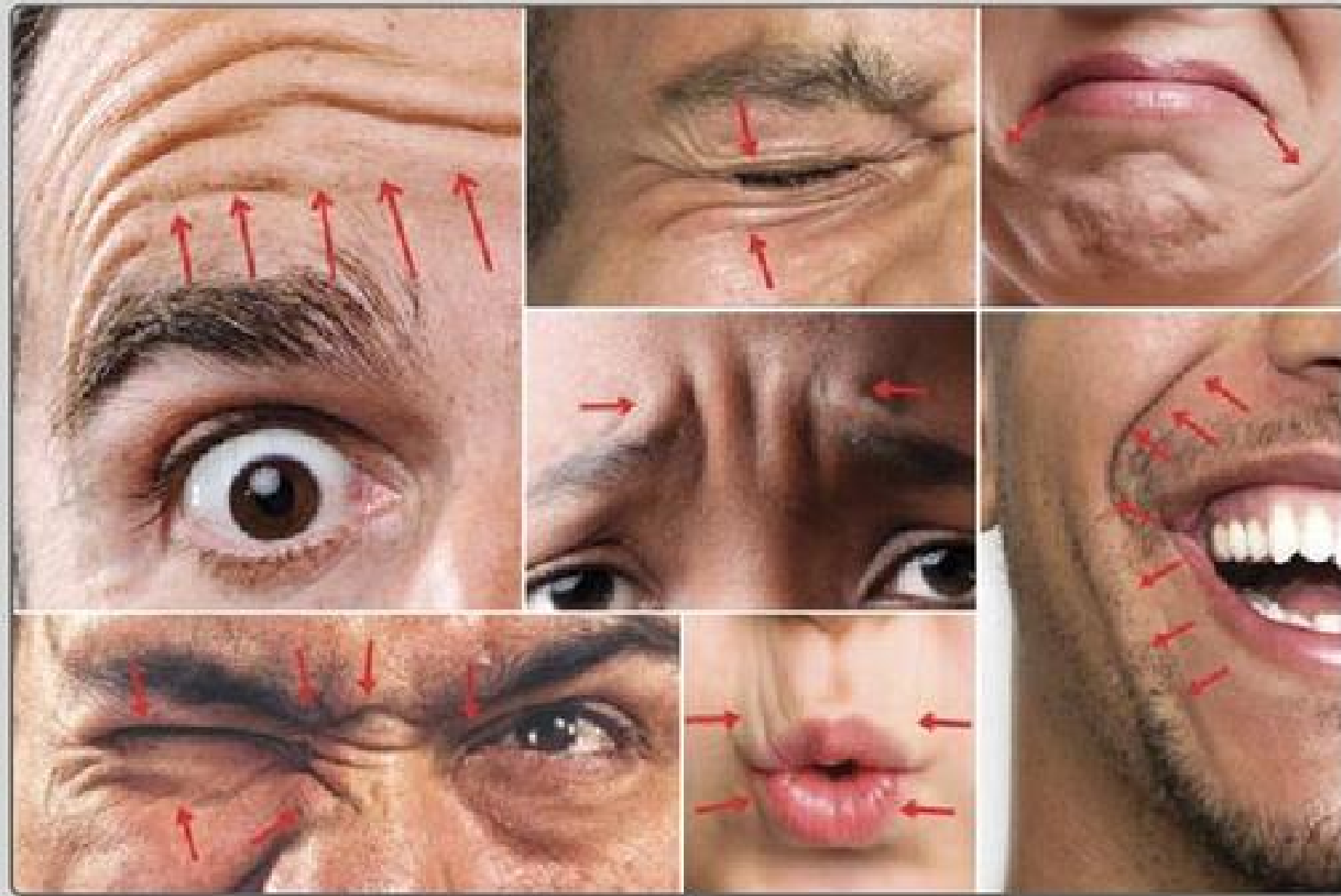

## AGING WRINKLES

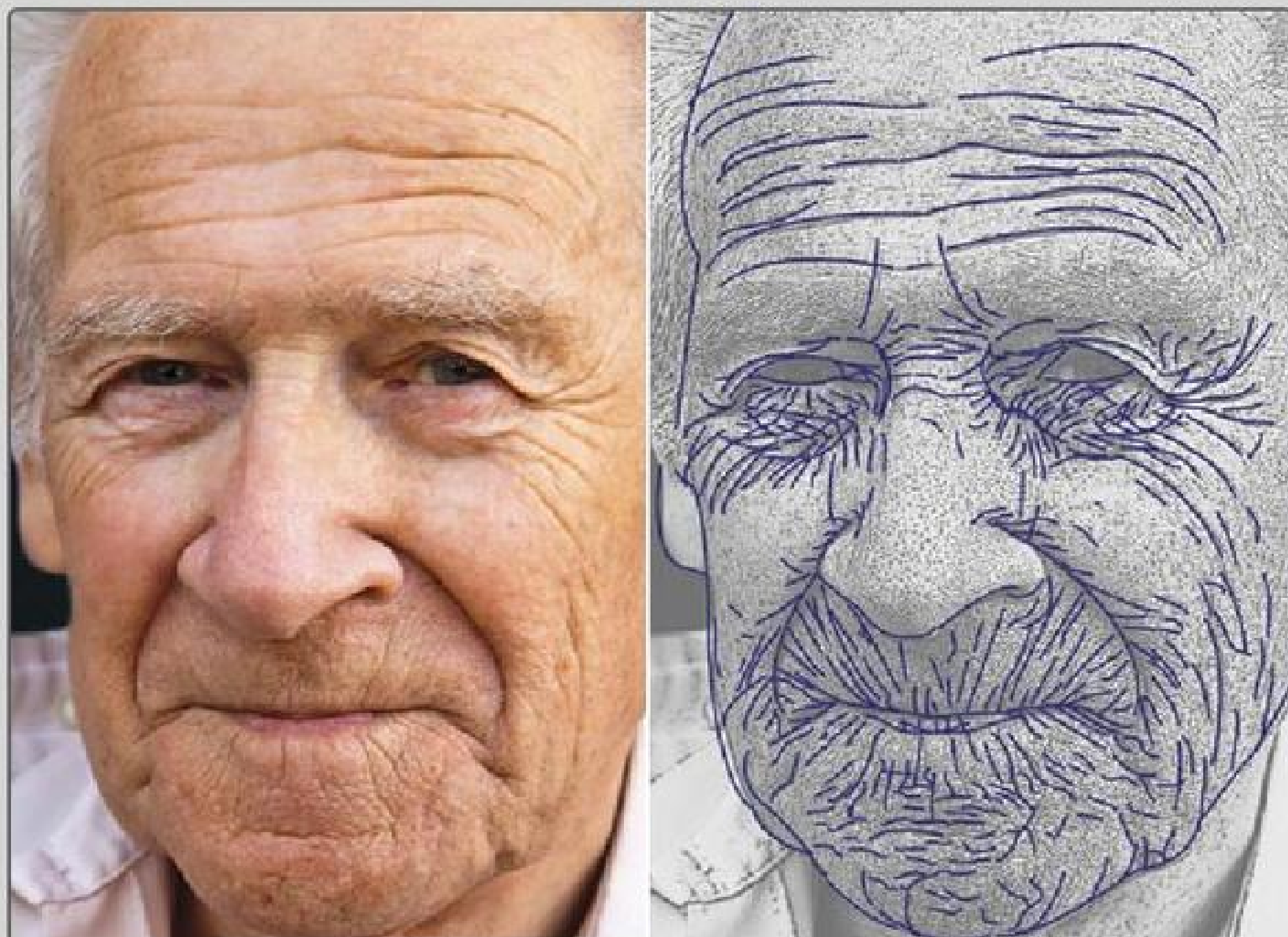

## IDEALIZED PROPORTIONS OF ADULT HEADS



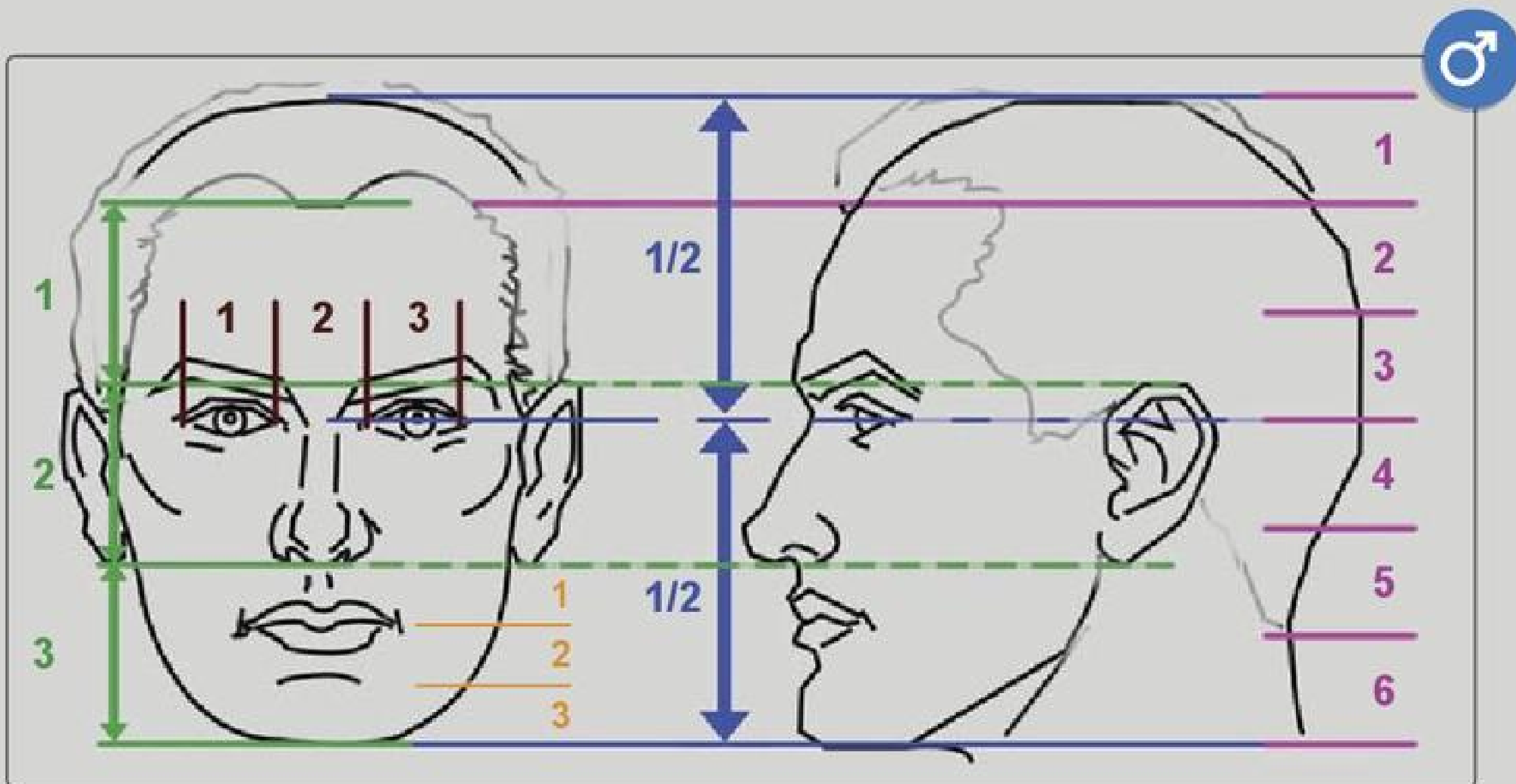

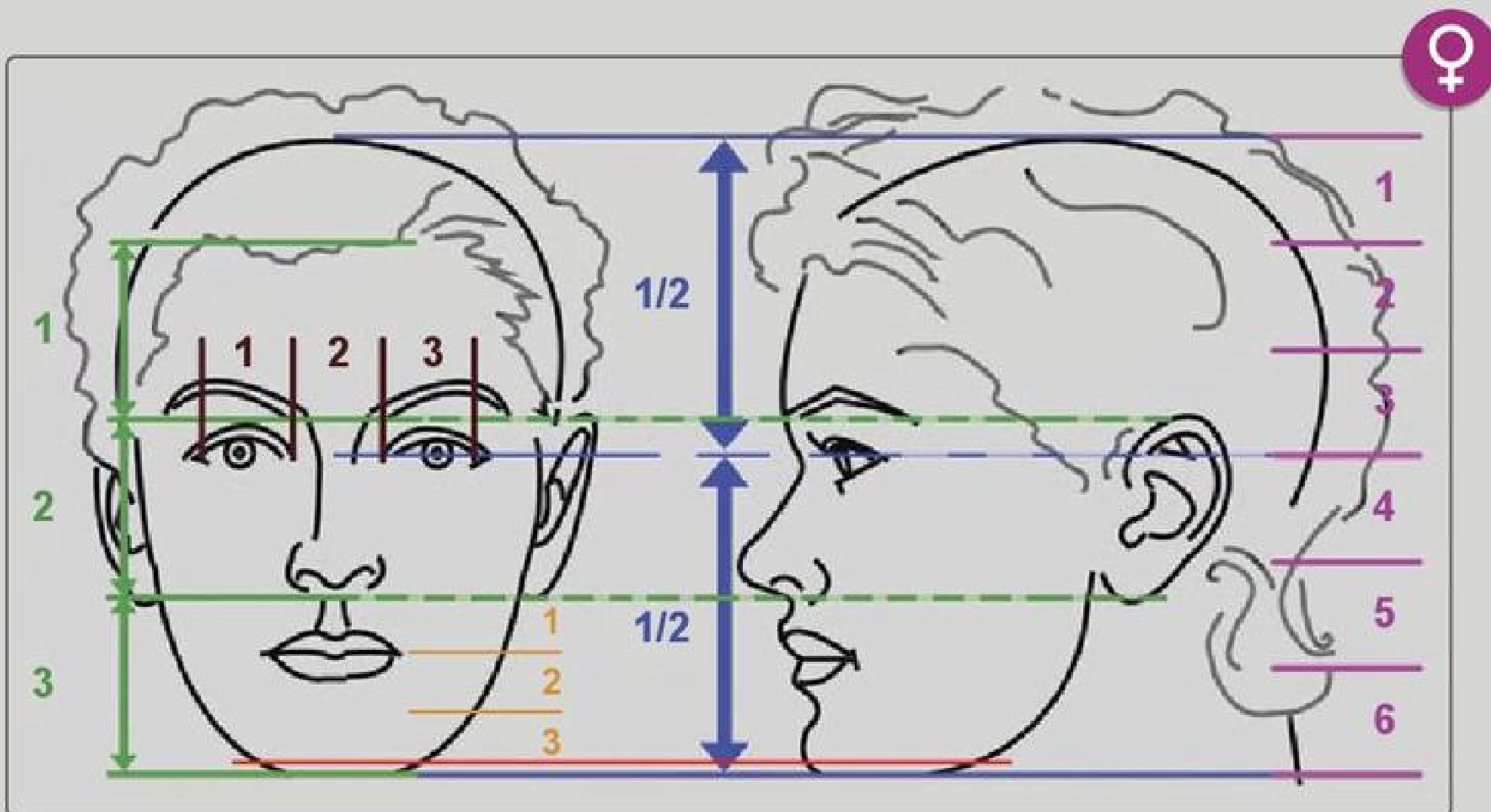

FEMALES HAVE A SLIGHTLY THINNER CHIN AND JAW.

## PROPORTIONS OF CHILDREN'S HEADS

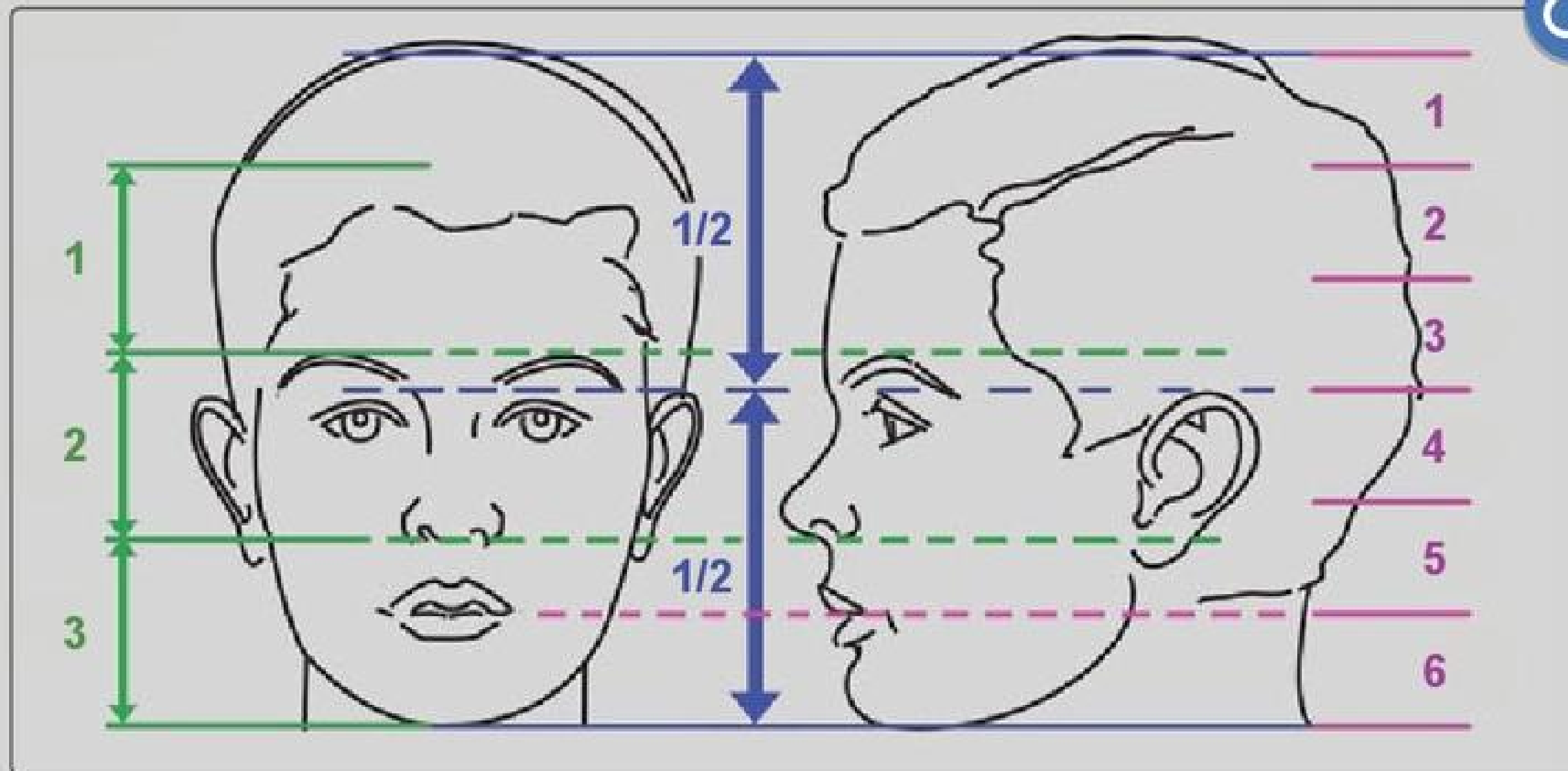

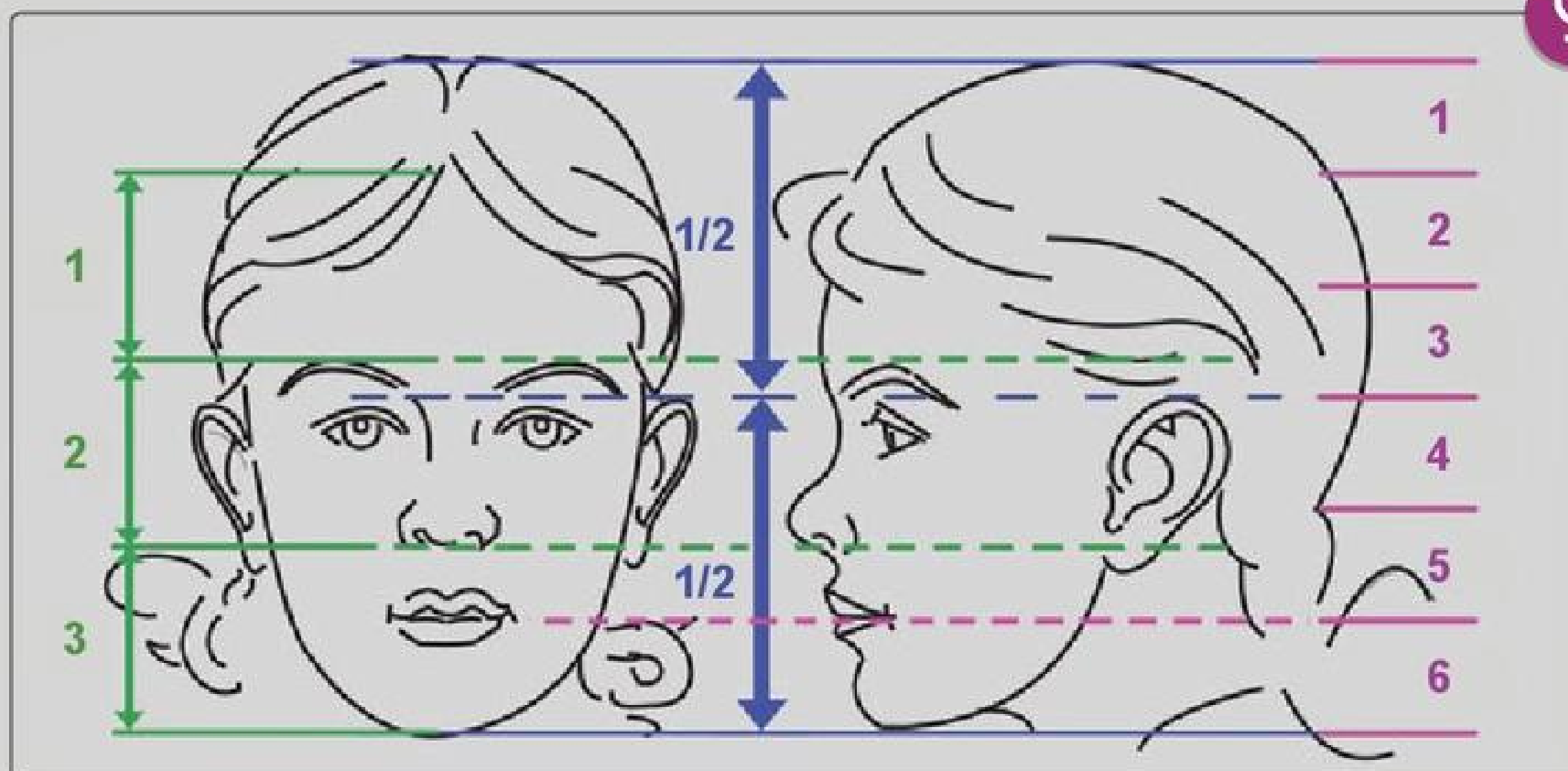

## PROPORTIONS OF BABY AND TODDLER HEADS



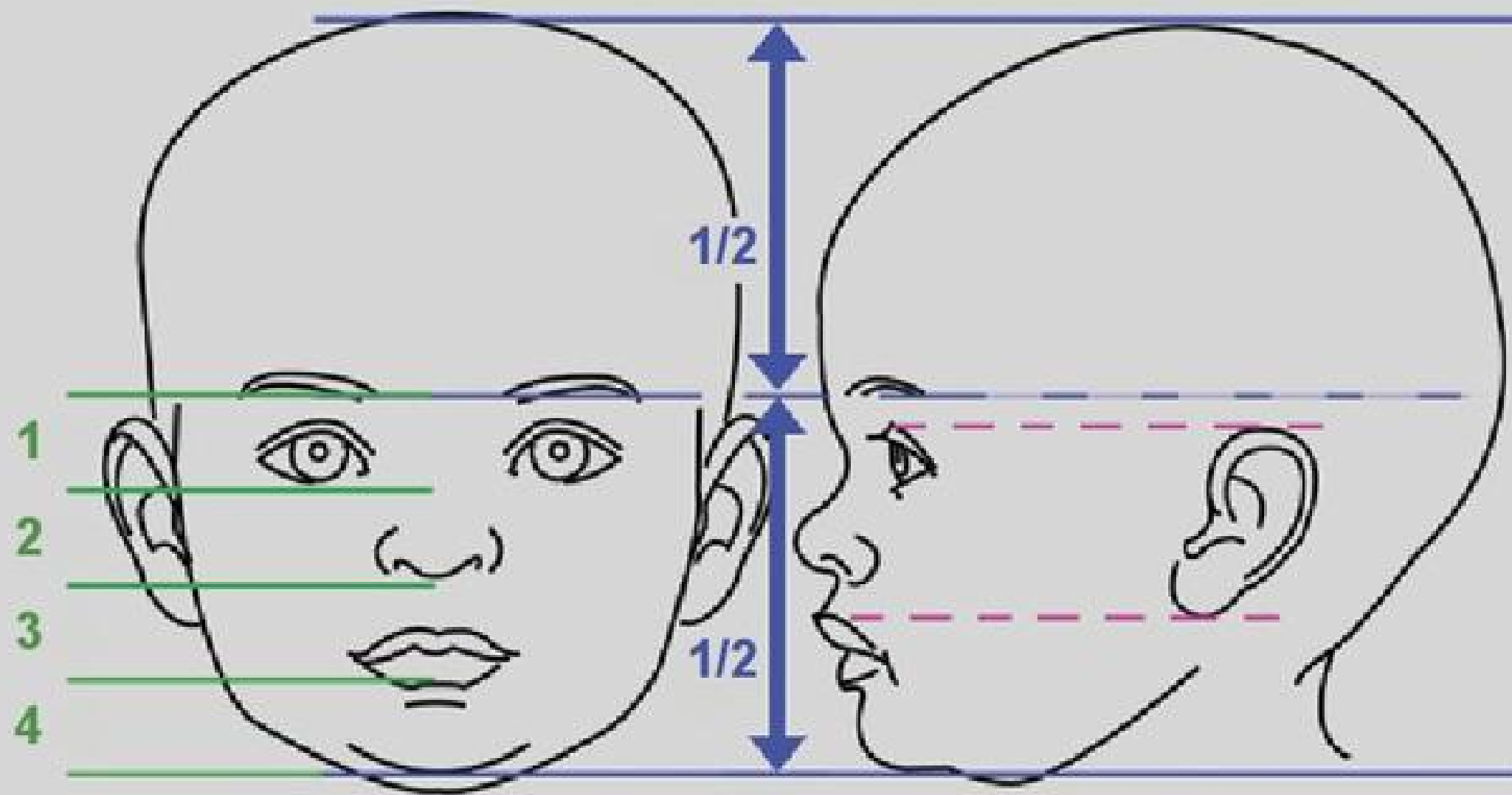

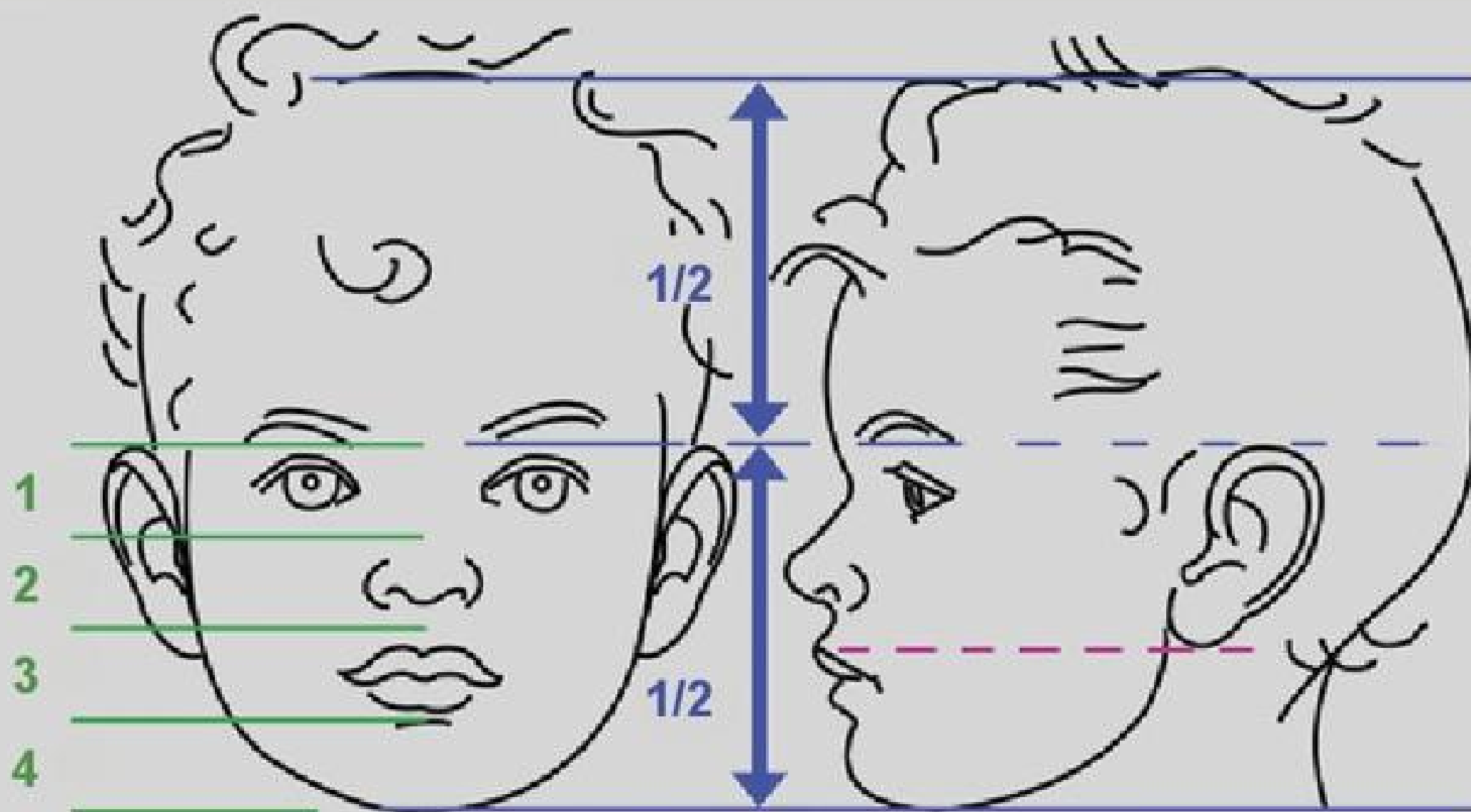

## PROPORTIONS OF ELDERLY HEADS



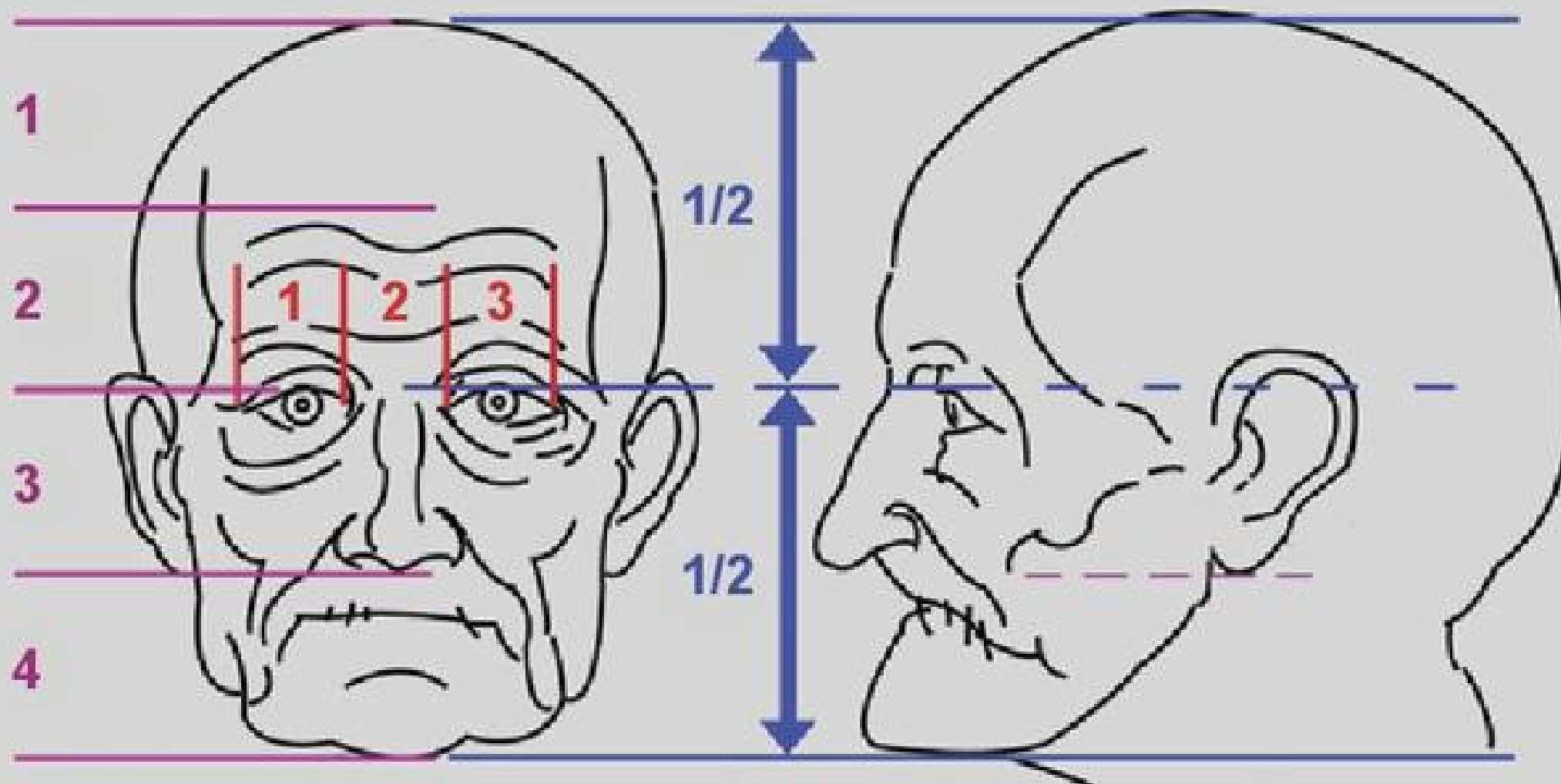

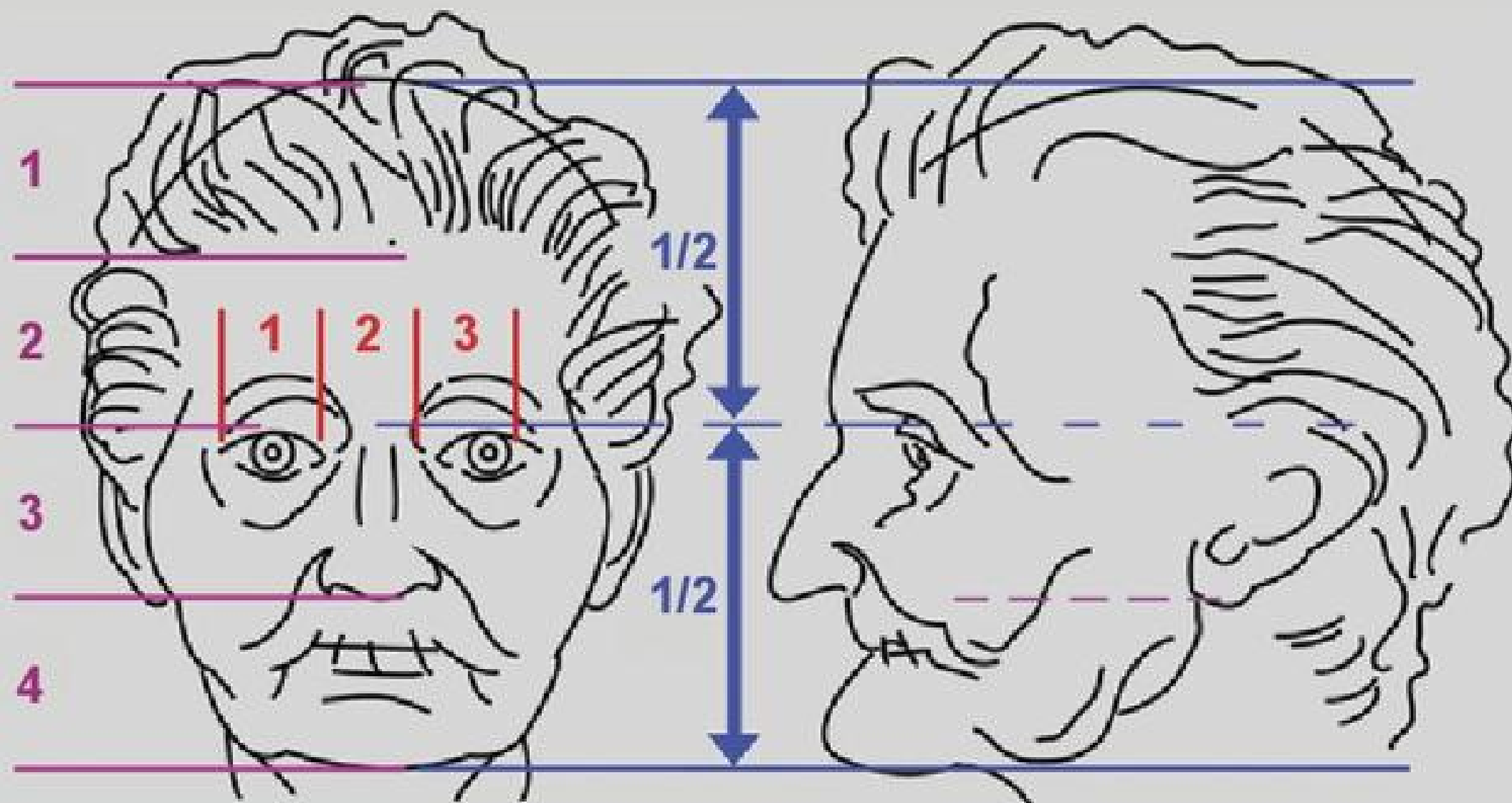

## PROPORTIONS OF TEEN HEADS



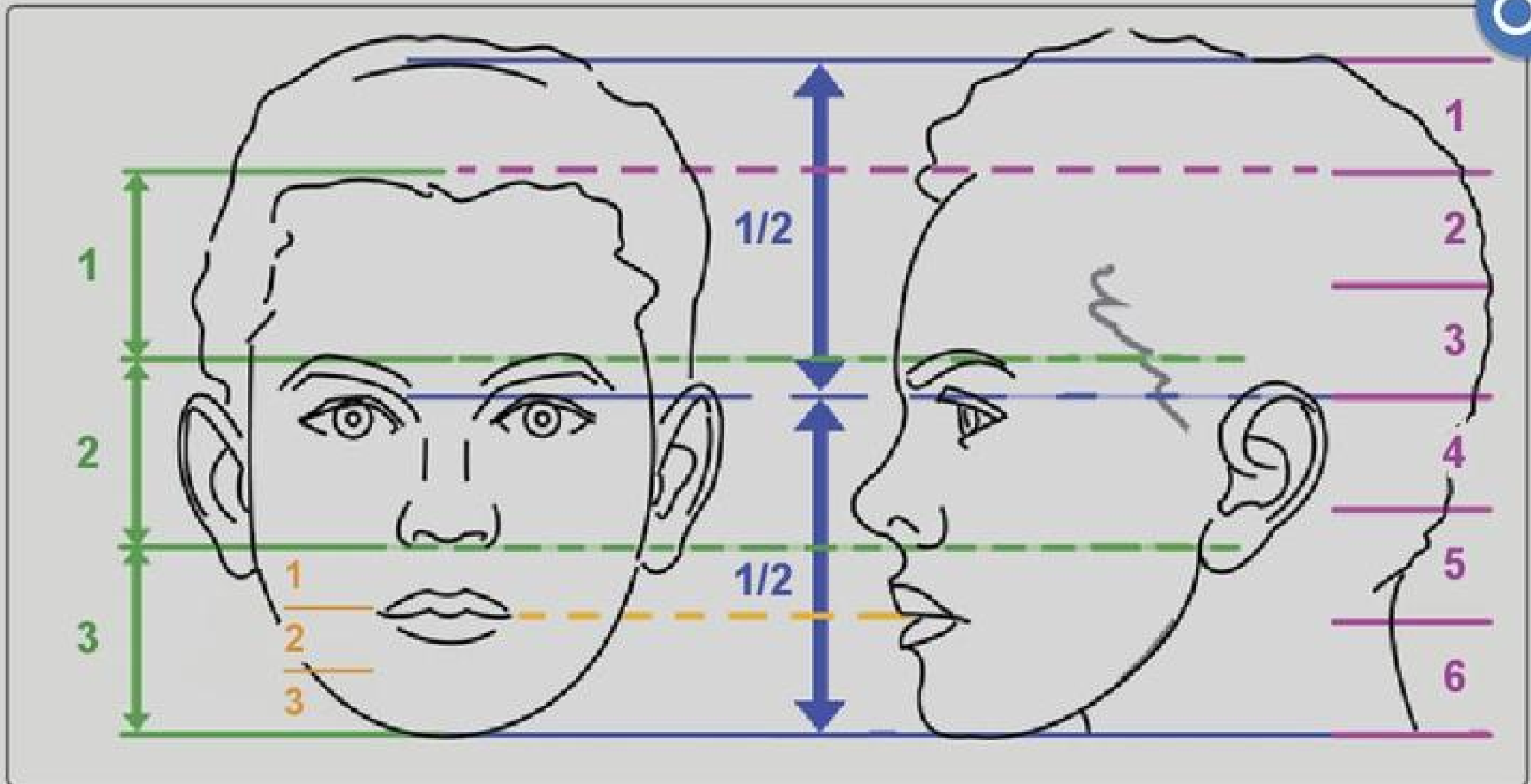

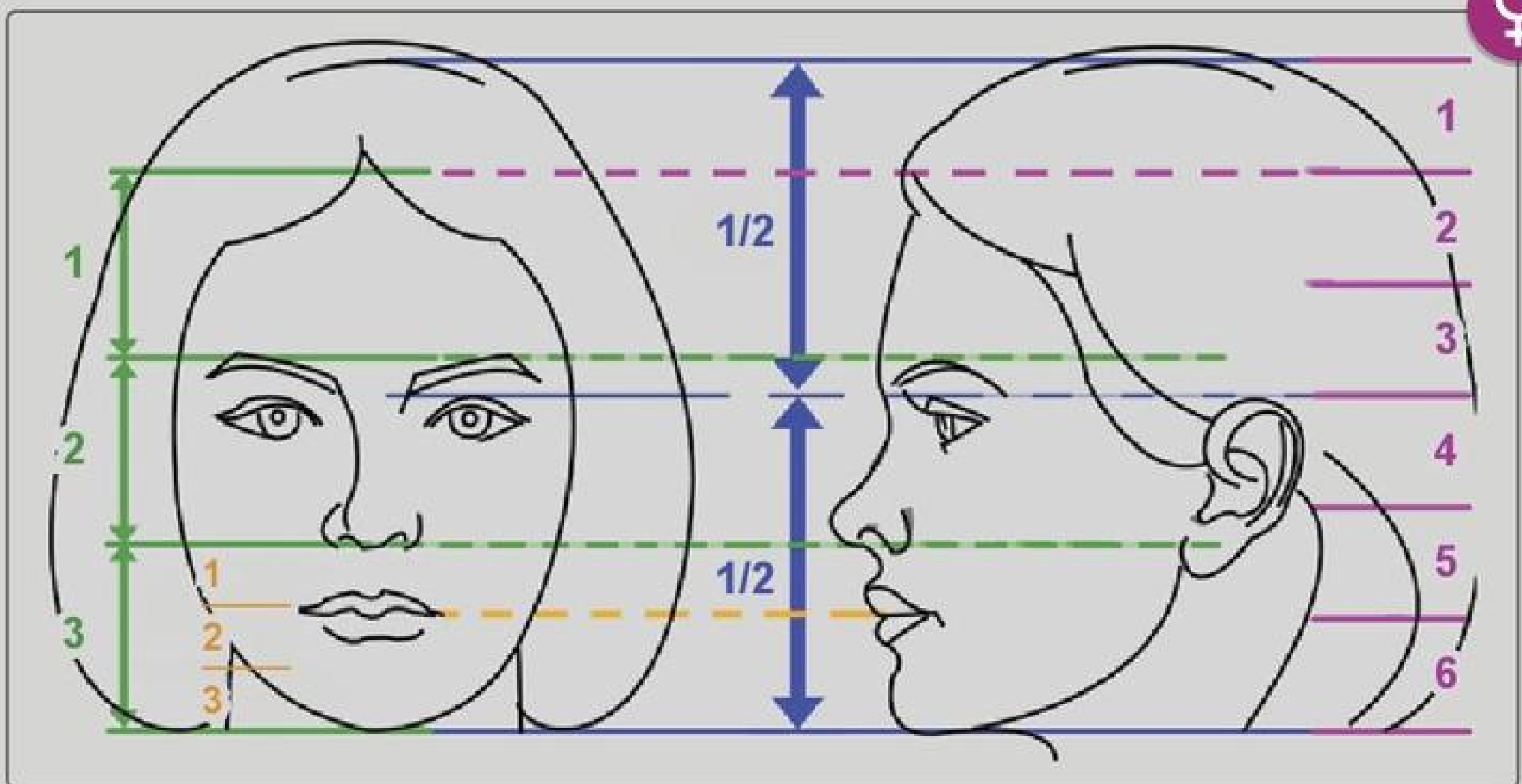

## GENDER DIFFERENCES BETWEEN IDEALIZED ADULT HEADS



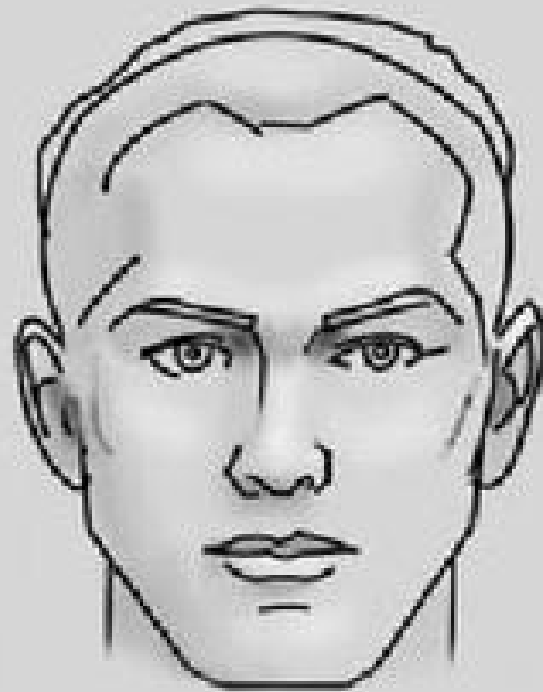

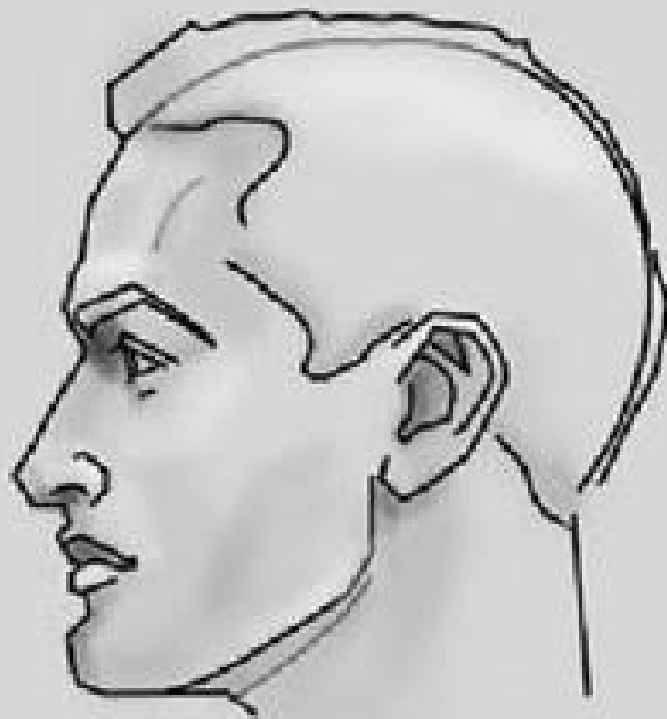

- DISTINCT PROTRUDING **BROW RIDGES**
- **NOSE ROOT** IS USUALLY EXPRESSED CLEARLY AND CAN BE QUITE DEEP
- **PLANE OF FOREHEAD** HAS A SMALL SLOPE TOWARDS THE REAR, CONTOUR OF FOREHEAD IS NOT STRAIGHT BUT SOMEWHAT WAVY
- **CHEEKBONES** EXPRESSED CLEARLY
- BUSHY **EYEBROWS** STAND OUT, AS A RULE ARE LESS ARCHED SHAPE AND SIT LOWER OVER EYES
- **UPPER EYELID** IS NOT PARTICULARLY DISTINGUISHED AND IS LOCATED CLOSE TO EDGE OF THE INFRAORBITAL FORAMEN
- LONGER **NOSE** COMPARED TO A FEMALE
- UNDERLYING **THE NOSE** IS A CLEARLY VISIBLE BONE-SKELETAL STRUCTURE, IT IS USUALLY LARGE. FORM IS ALMOST STRAIGHT OR SLIGHTLY CONVEX.
- **NOSE** IS THICK AND BROAD
- BASE OF **NOSE** LIES ON A HORIZONTAL PLANE
- TIP OF **NOSE** IS LARGE AND ROUNDED
- FOLD CONTOUR OF **UPPER LIP** IS SLIGHTLY CONVEX
- CAUCASIAN MALE **LIPS** ARE NOT AS FULL AND PUFFY AS A FEMALE'S
- PROTRUDING **CHEEKBONES**
- **CHIN** IS MASSIVE, CLEARLY DEFINED, OFTEN DIMPLED
- **LOWER JAW'S** WIDEST CORNERS ARE MARKED CLEARLY AND SOMEWHAT SHIFTED Laterally (DUE TO DEVELOPED CHEWING MUSCLES)



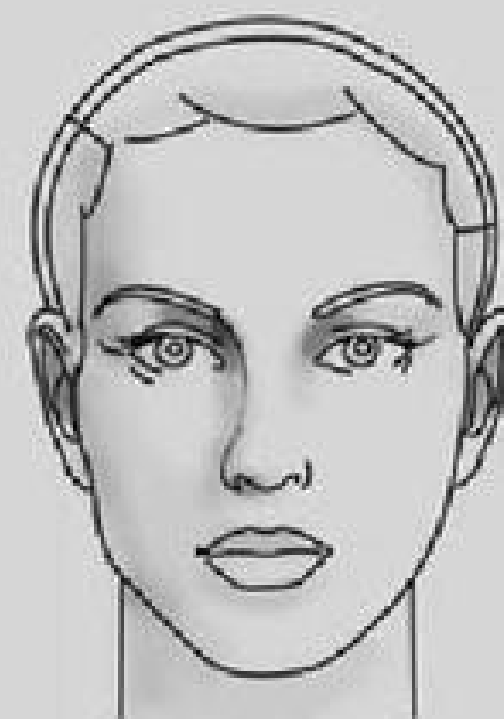

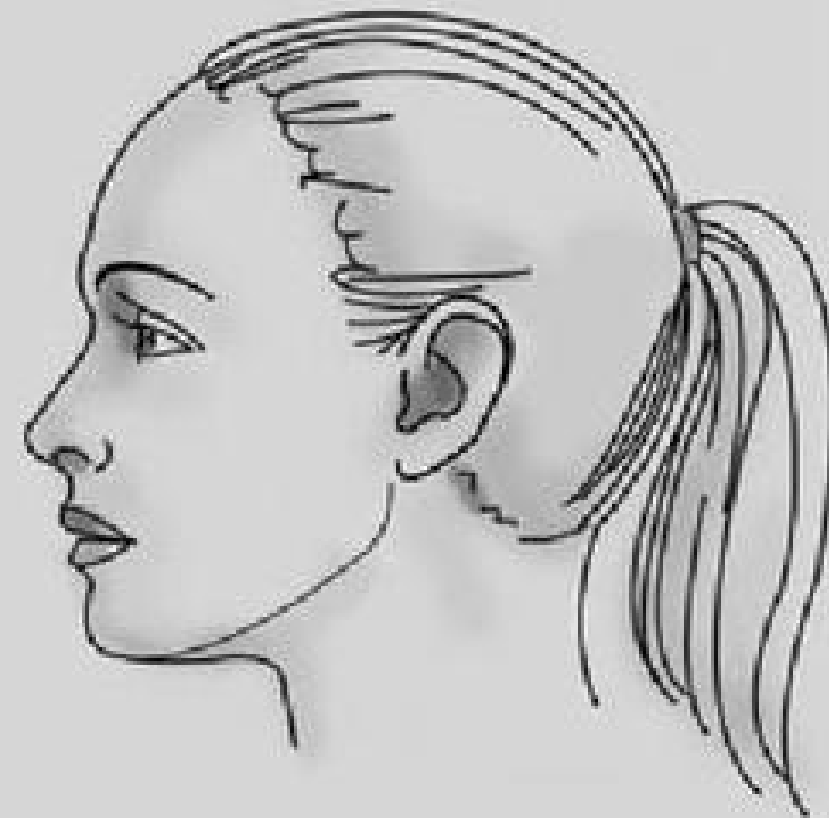

- CLEARLY EXPRESSED **EYEBROWS**
- SMALLER **NOSE ANGLE**
- MORE VERTICAL, PROMINENT AND ROUNDER **PLANE OF FOREHEAD**
- PROTRUDING **CHEEKBONES**
- THIN **EYEBROWS** WITH AN ARCHED FORM, USUALLY MUCH HIGHER THAN THE EYES OF MALES
- LARGER **UPPER EYELID**
- DEEPENING OF **ROOT OF THE NOSE** IS ALMOST UNNOTICEABLE
- STRUCTURE OF **NOSE** IS THIN AND USUALLY STRAIGHT OR SLIGHTLY CONCAVE
- **NOSE**, THIN WELL-DEFINED
- **BASE OF NOSE** ON PLANE, TILTED SOMEWHAT UPWARD
- **TIP OF THE NOSE** CLEARLY EXPRESSED (DUE TO CARTILAGE STRUCTURE)
- UPPER LIP OFTEN HAS A SLIGHT INDENTATION CENTERED UNDER THE NOSE CALLED THE PHILTRUM
- **LIPS** ARE SMALL, OFTEN FULL AND POUTY
- **CHEEKS** ARE SMOOTH, AND SOMETIMES PUBESCENT, FLAT OR SLIGHTLY CONVEX
- A SMALL **CHIN** WITH A ROUND SHAPE
- **LOWER JAW** IS MARKEDLY DEFINED, WITH A ROUNDED ANGLE
- IN RELATION TO THE SIZE OF HEAD AND SHOULDERS, WOMEN HAVE A LONG, SLENDER **NECK**



## EMOTION – EXCITEMENT



## EMOTION – HAPPINESS



## EMOTION – ANGER





## EMOTION – SURPRISE





## EMOTION – DISGUST



## EMOTION – FEAR





## EMOTION – INTEREST



## EMOTION – WORRY





## ETHNICITIES

## BABY EMOTIONS





## SENIOR EMOTIONS



# HAND AND WRIST MUSCLES



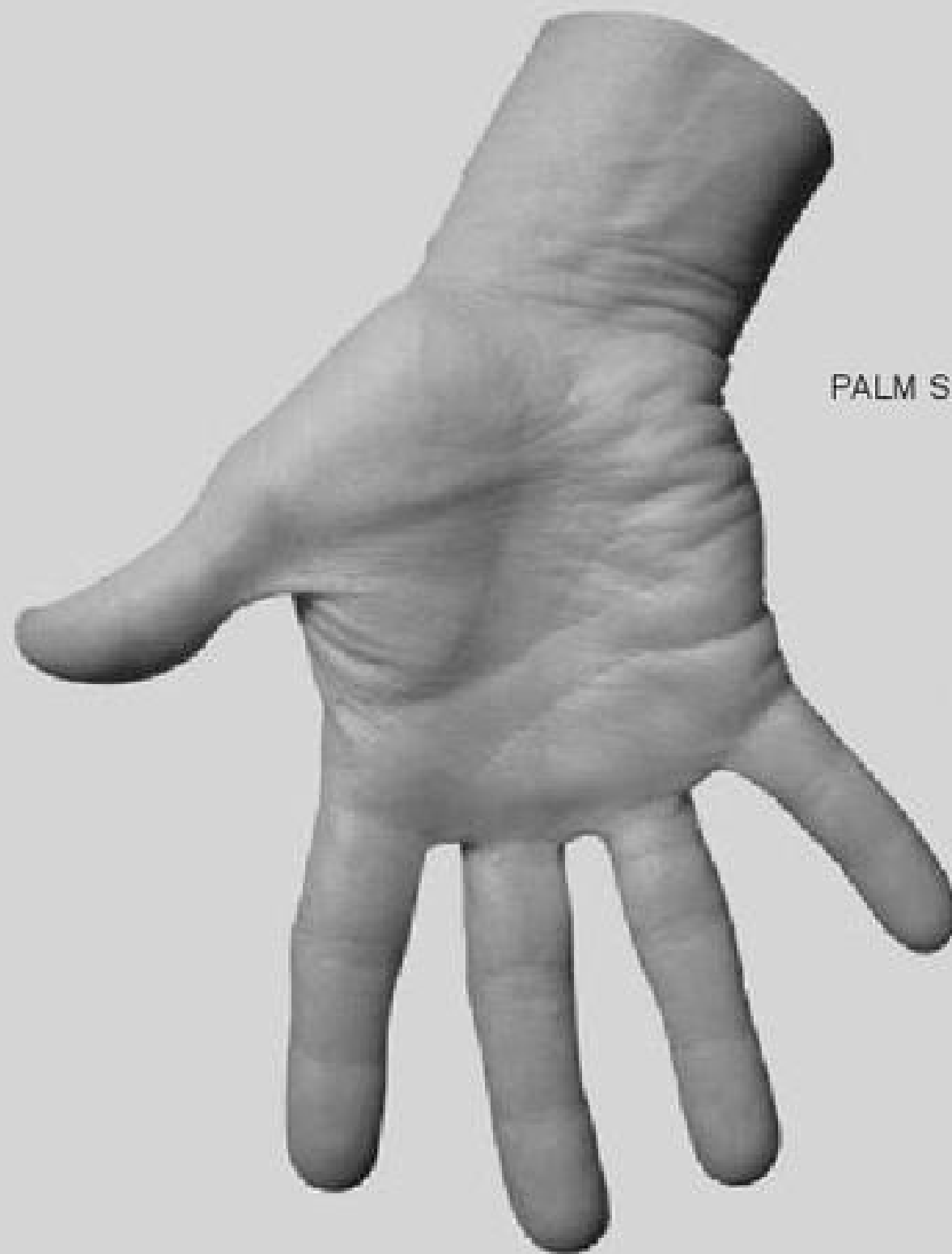

PALM SIDE



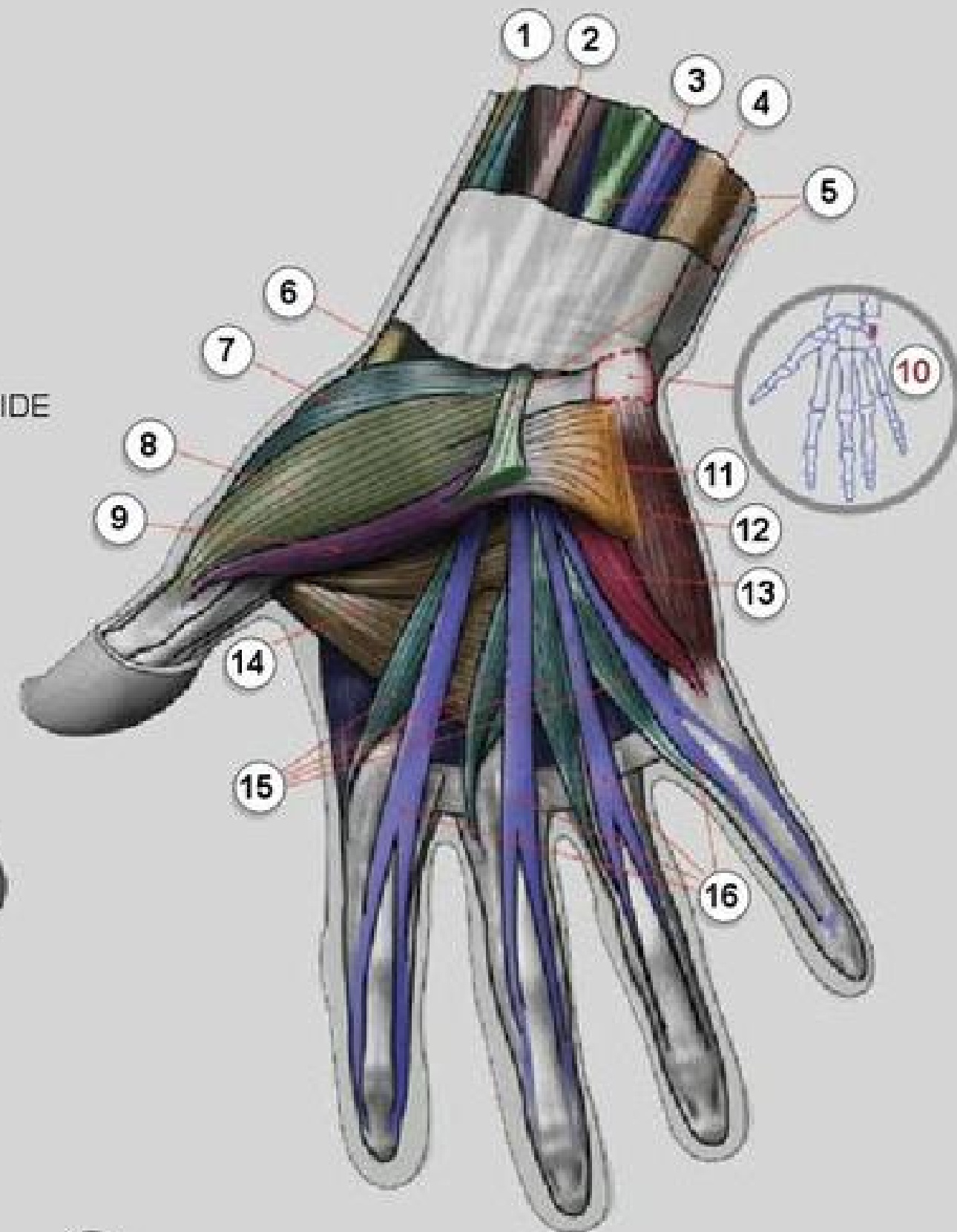

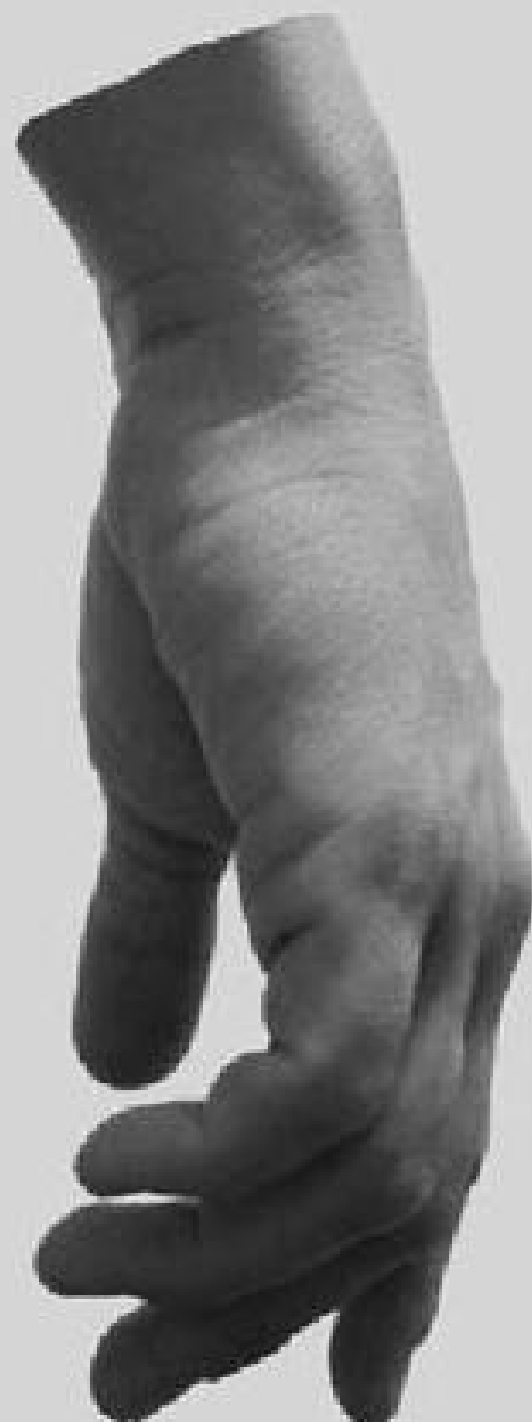

LITTLE  
FINGER  
SIDE



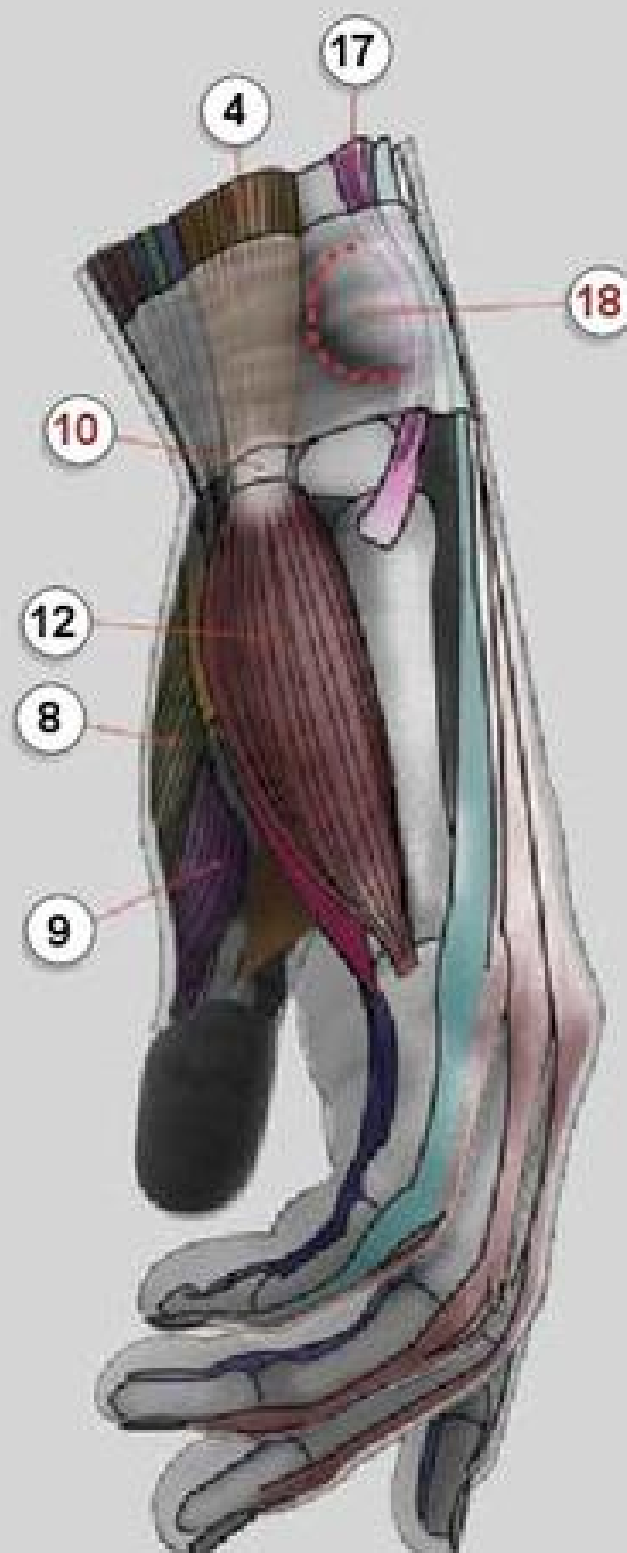

- 1 BRACHIORADIALIS
- 2 FLEXOR CARPI RADIALIS
- 3 f.d.s.\*
- 4 FLEXOR CARPI ULNARIS
- 5 PALMARIS LONGUS
- 6 ABDUCTOR POLLICIS LONGUS
- 7 OPPONENS POLLICIS
- 8 ABDUCTOR POLLICIS BREVIS
- 9 FLEXOR POLLICIS BREVIS
- 10 **PISIFORM BONE**
- 11 PALMARIS BREVIS
- 12 ABDUCTOR DIGITI MINIMI
- 13 FLEXOR DIGITI MINIMI BREVIS
- 14 ADDUCTOR POLLICIS
- 15 LUMBRICALS
- 16 TENDONS OF f.d.s.\*
- 17 EXTENSOR CARPI ULNARIS
- 18 **THE HEAD OF THE ULNA**

flexor digitorum superficialis \*

# HAND AND WRIST MUSCLES

i



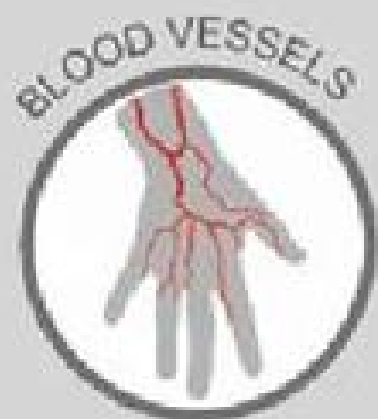

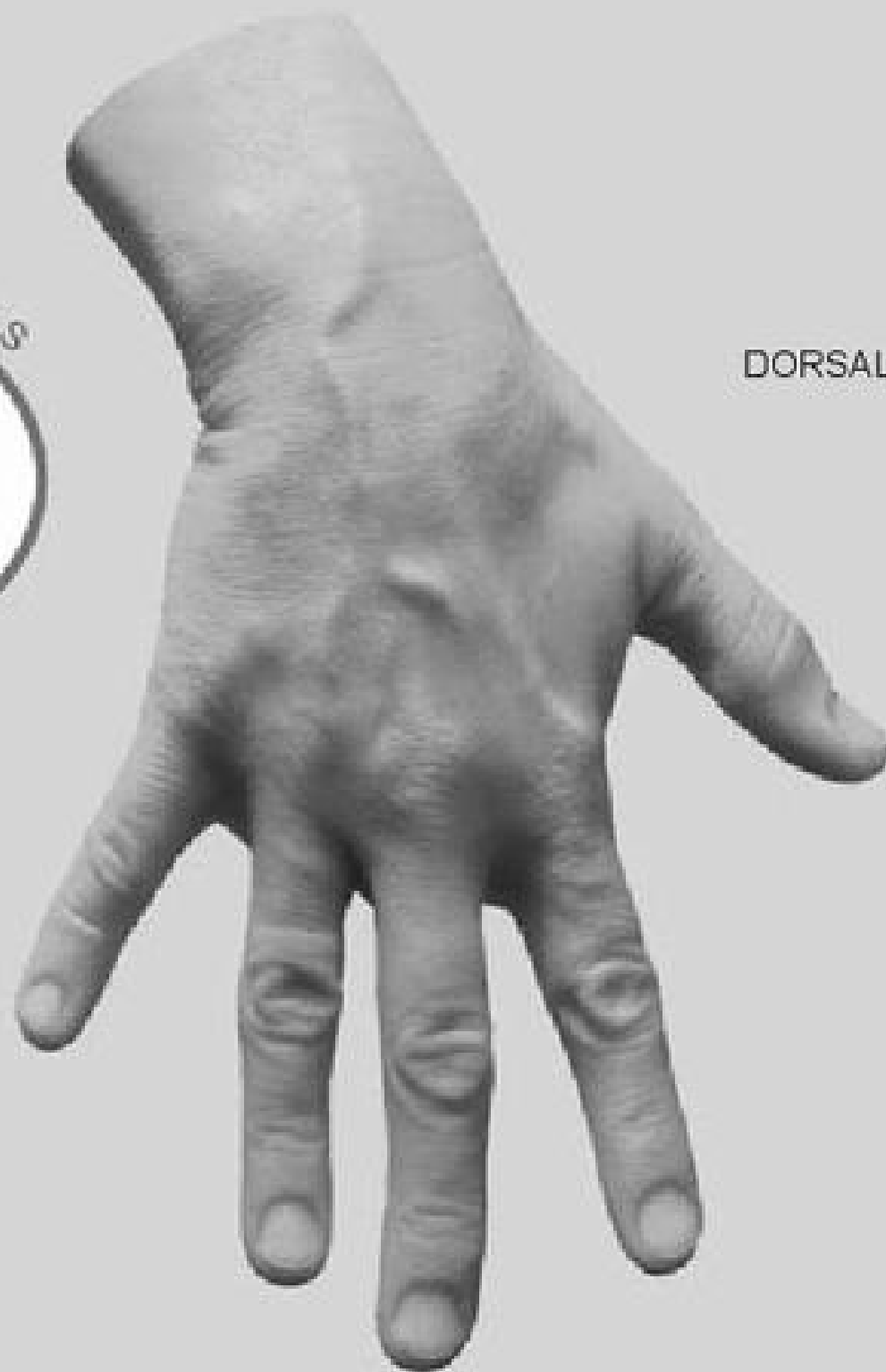

DORSAL SIDE



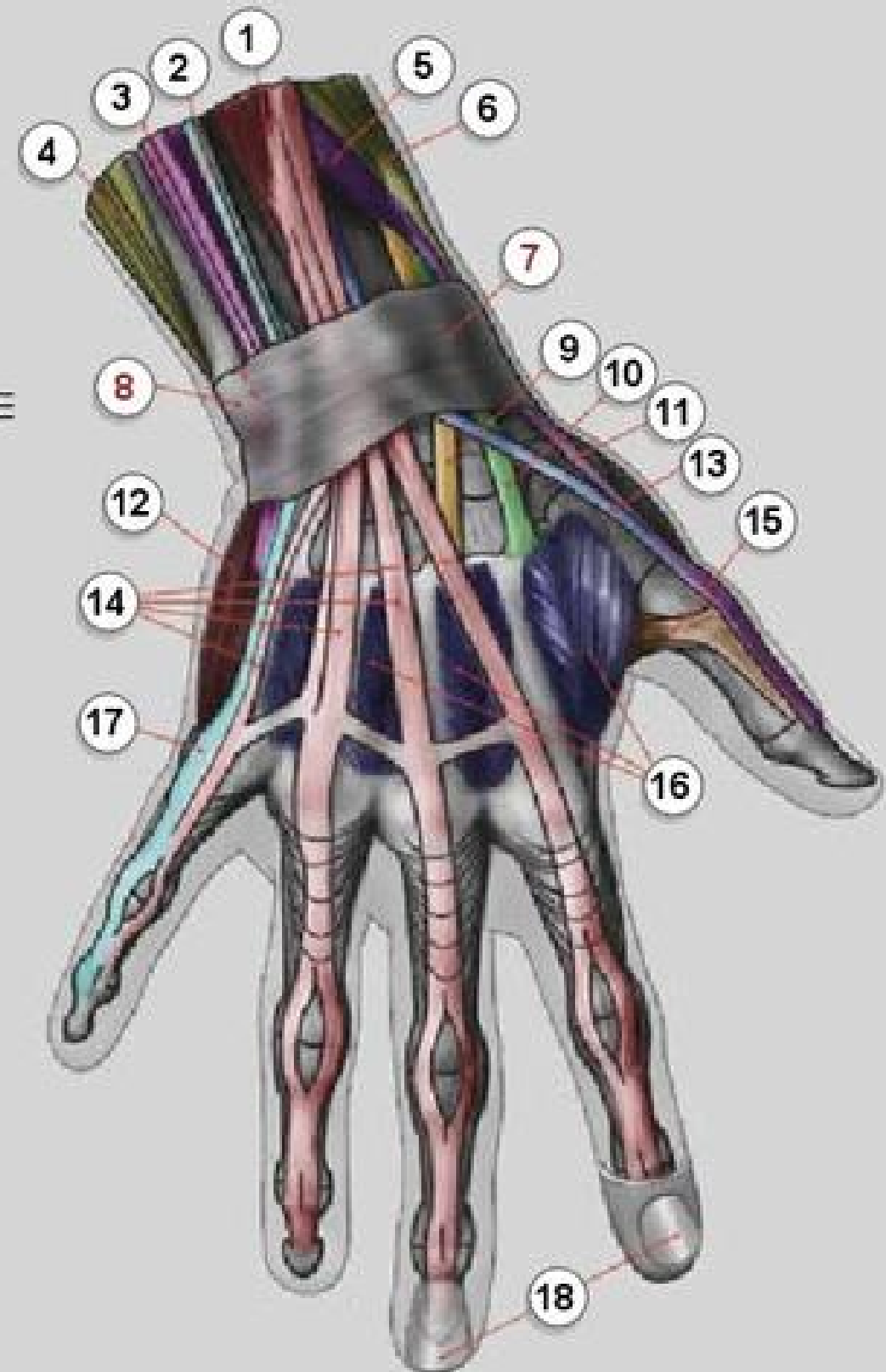

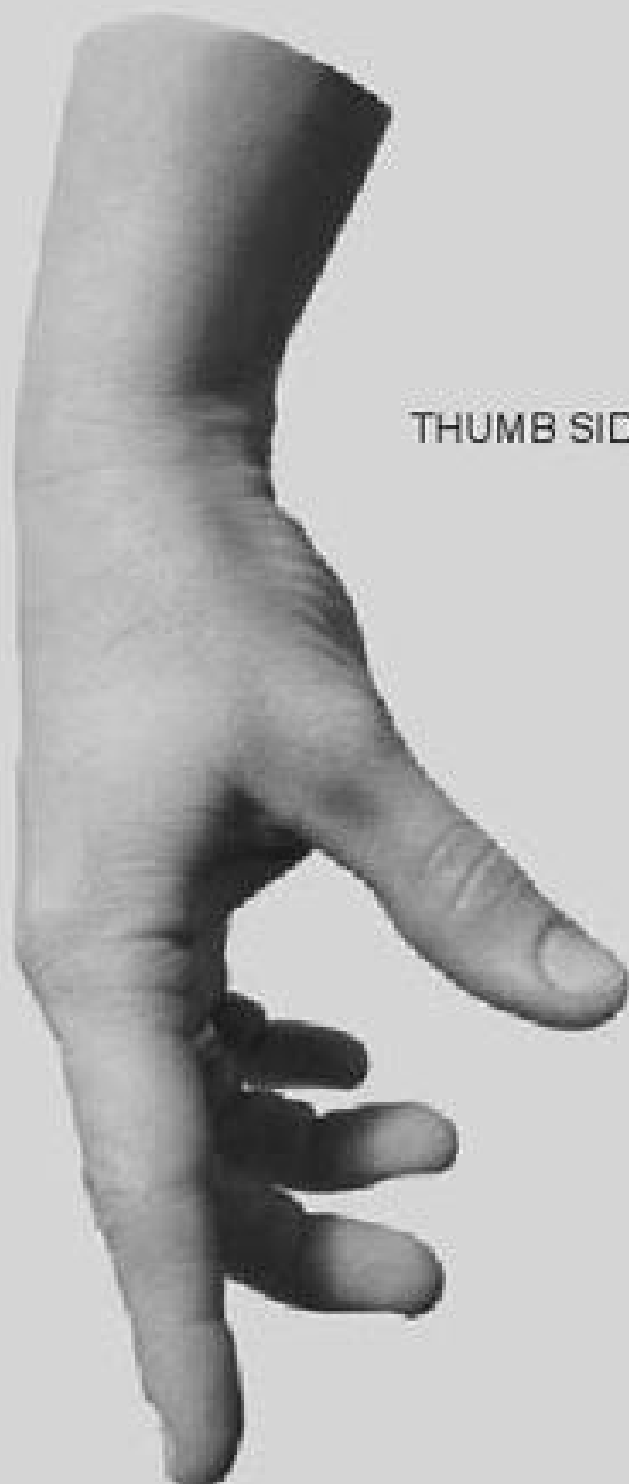

THUMB SIDE



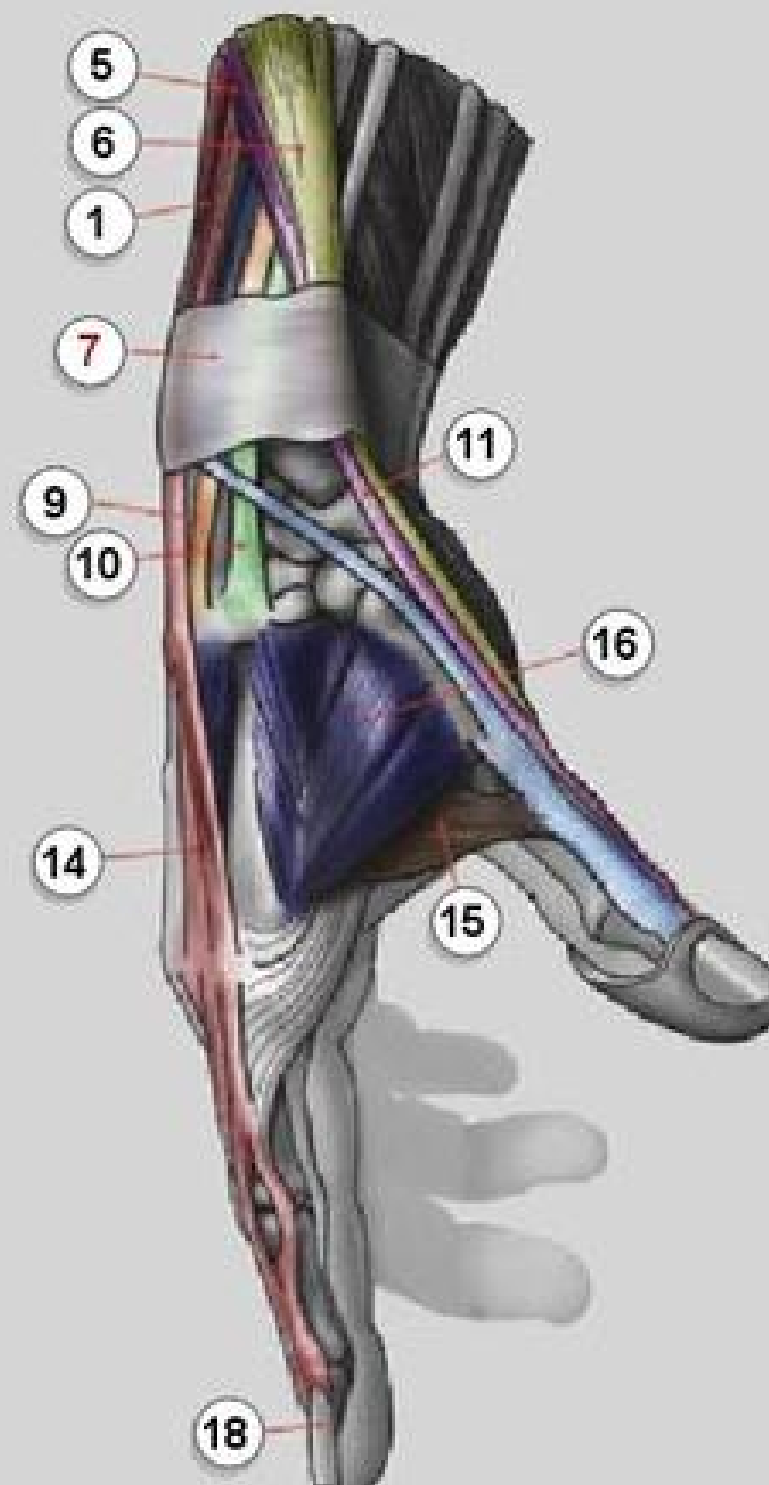

- 1 EXTENSOR DIGITORUM
- 2 EXTENSOR DIGITI MINIMI
- 3 EXTENSOR CARPI ULNARIS
- 4 FLEXOR CARPI ULNARIS
- 5 EXTENSOR POLLICIS BREVIS
- 6 ABDUCTOR POLLICIS LONGUS
- 7 EXTENSOR RETINACULUM
- 8 THE HEAD OF THE ULNA BONE
- 9 TENDON OF e.c.r.b.\*
- 10 TENDON OF e.c.r.l.\*\*
- 11 TENDON OF e.p.b.\*\*\*
- 12 ABDUCTOR DIGITI MINIMI
- 13 TENDON OF e.p.l.\*\*\*\*
- 14 TENDONS OF e.d.\*\*\*\*\*
- 15 ADDUCTOR POLLICIS
- 16 DORSAL INTEROSSEI MUSCLES
- 17 EXTENSOR OF e.d.m.\*\*\*\*\*
- 18 NAIL

extensor carpi radialis brevis \*  
extensor carpi radialis longus \*\*  
extensor pollicis brevis \*\*\*  
extensor pollicis longus \*\*\*\*  
extensor digitorum \*\*\*\*\*  
extensor digiti minimi \*\*\*\*\*

# HAND AND WRIST BONES

i



PALMAR VIEW

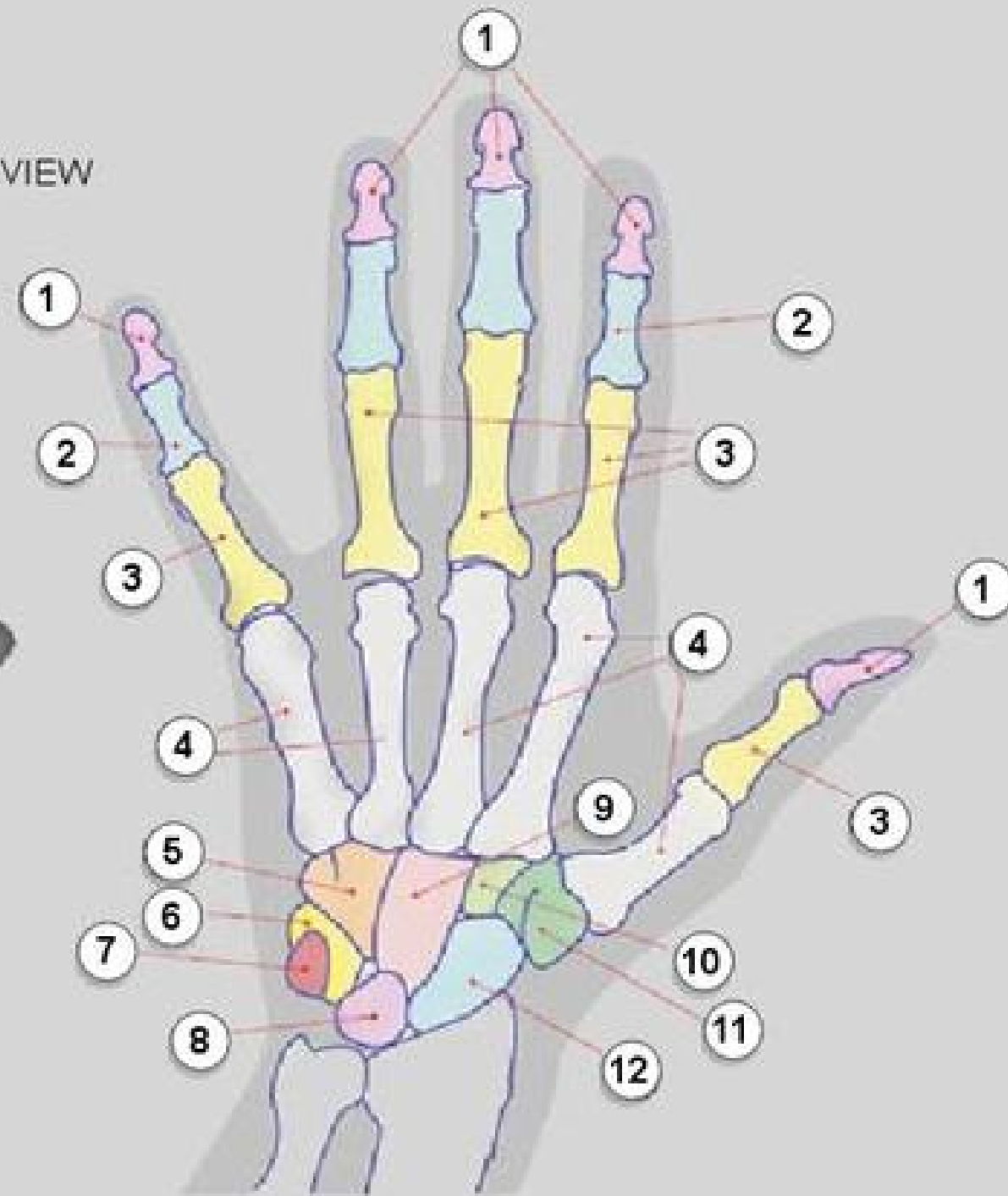

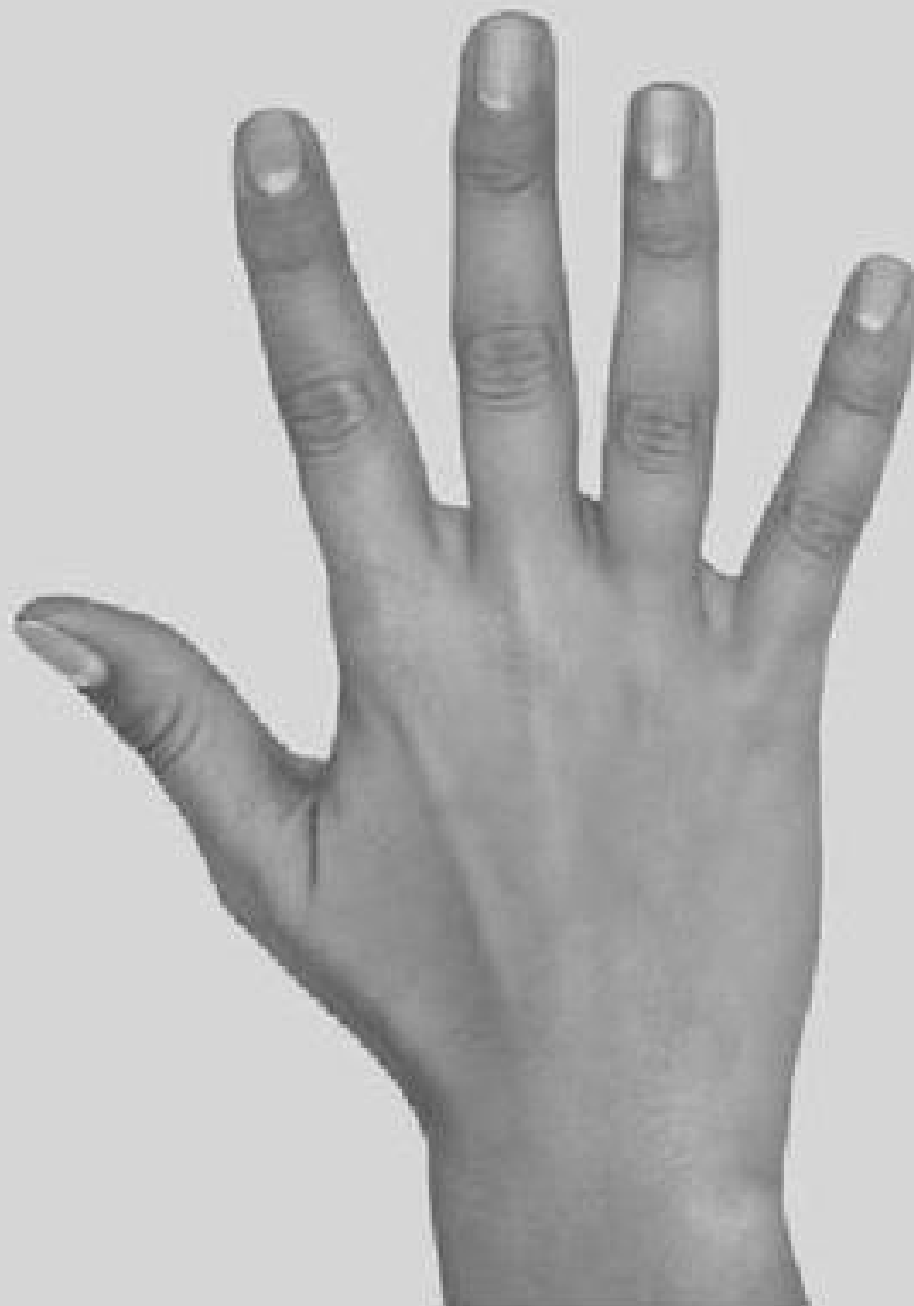

DORSAL VIEW



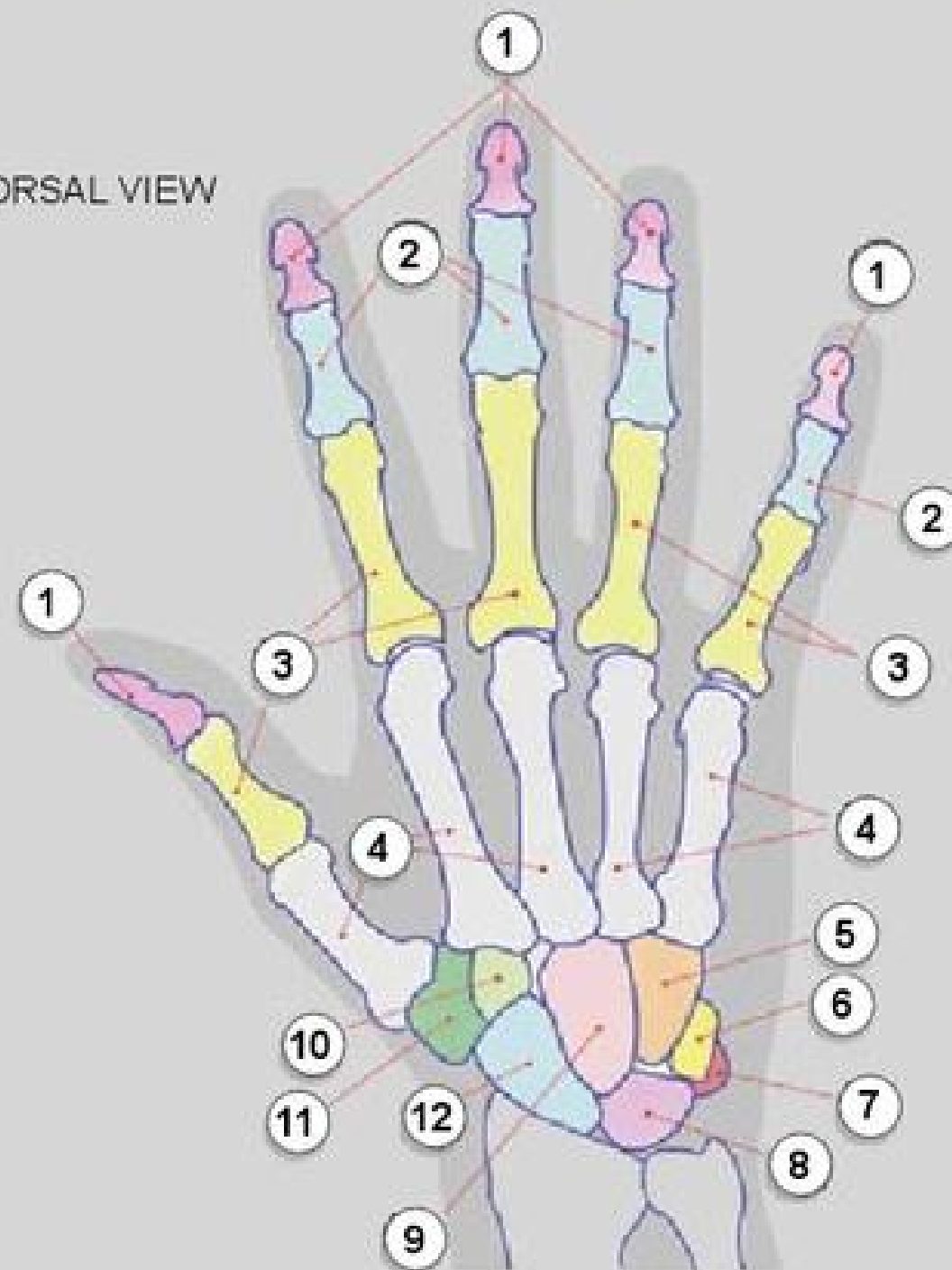

- |                      |               |            |              |
|----------------------|---------------|------------|--------------|
| 1 DISTAL PHALANGES   | 4 METACARPALS | 7 PISIFORM | 10 TRAPEZOID |
| 2 MIDDLE PHALANGES   | 5 HAMATE      | 8 LUNATE   | 11 TRAPEZIUM |
| 3 PROXIMAL PHALANGES | 6 TRIQUETRUM  | 9 CAPITATE | 12 SCAPHOID  |

## MAJOR MUSCLES OF UPPER LIMB



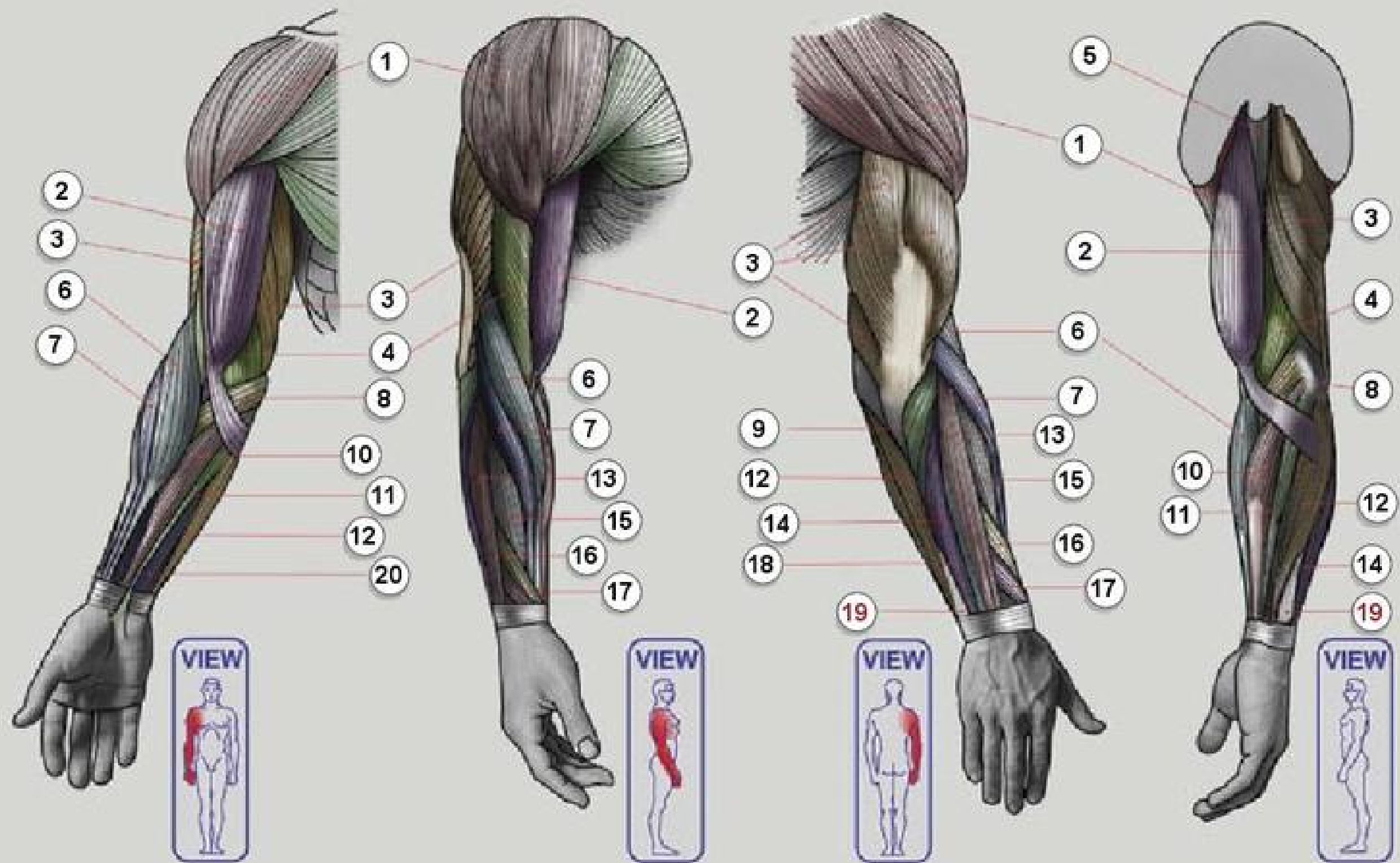

- |                                  |                                   |
|----------------------------------|-----------------------------------|
| 1 SHOULDER MUSCLE (deltoid)      | 11 PALMARIS LONGUS                |
| 2 BICEPS BRACHII                 | 12 FLEXOR CARPI ULNARIS           |
| 3 TRICEPS BRACHII                | 13 EXTENSOR DIGITORUM             |
| 4 BRACHIALIS                     | 14 EXTENSOR CARPI ULNARIS         |
| 5 CORACOBRACHIALIS               | 15 EXTENSOR CARPI RADIALIS BREVIS |
| 6 BRACHIORADIALIS                | 16 ABDUCTOR POLLICIS LONGUS       |
| 7 EXTENSOR CARPI RADIALIS LONGUS | 17 EXTENSOR POLLICIS BREVIS       |
| 8 PRONATOR TERES                 | 18 EXTENSOR DIGITI MINIMI         |
| 9 ANCONEUS                       | 19 <b>THE HEAD OF ULNA BONE</b>   |
| 10 FLEXOR CARPI RADIALIS         | 20 FLEXOR DIGITORUM SUPERFICIALIS |



## SUPINATION AND PRONATION

i

IN THE POSITION OF THE ARM CALLED **SUPINATION**, THE **RADIUS** AND **ULNA** ARE PARALLEL, THE PALM OF THE HAND FACES FORWARD OR UPWARD, AND THE THUMB IS AWAY FROM THE BODY. IN THE POSITION CALLED **PRONATION**, THE **RADIUS** AND **ULNA** ARE CROSSED, THE PALM FACES TO THE REAR OR DOWNWARD, AND THE THUMB IS TOWARD THE BODY.

**SUPINATION** – LIKE YOU'RE A WATER CARRYING SOUP.



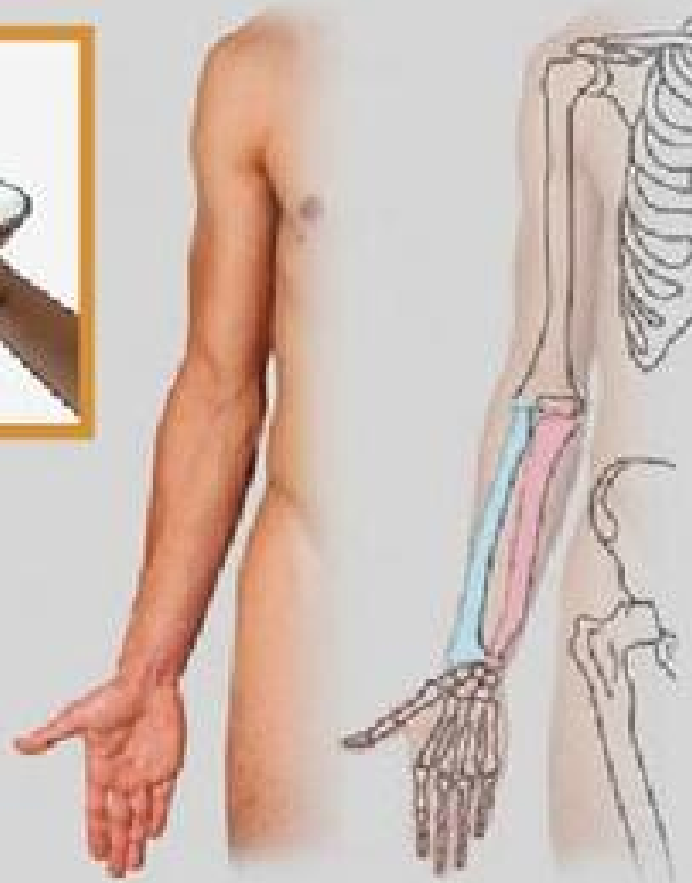

**PRONATION** – LIKE YOU'RE A PRO BASKETBALL PLAYER.



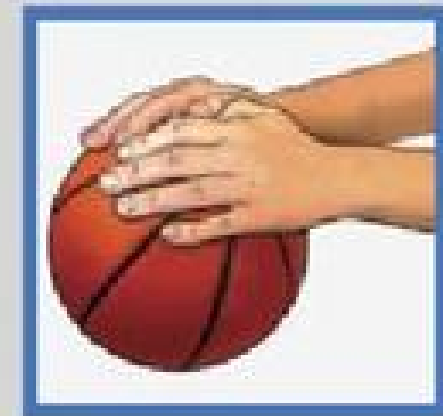

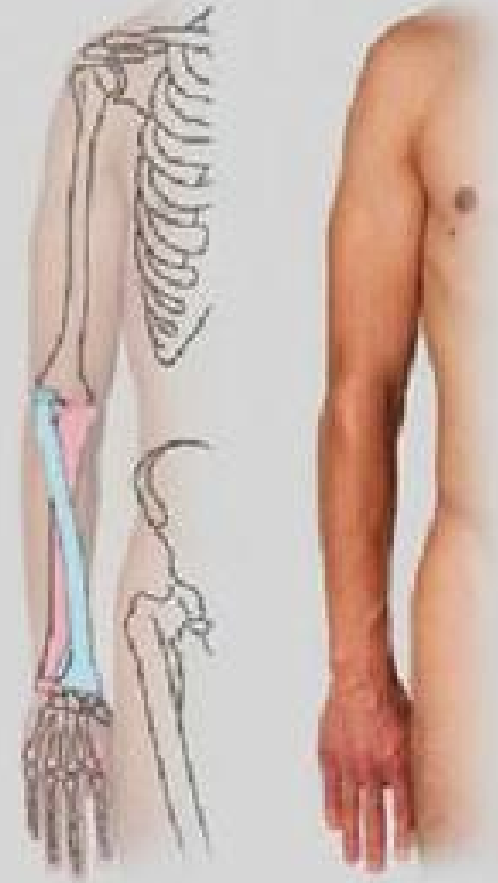

NOTE THAT PRONATION OF THE FOREARM DOES NOT INVOLVE ROTATION OF THE UPPER-ARM FROM THE SHOULDER JOINT!

- HUMERUS
- ULNA
- RADIUS

SUPINATION

SEMI PRONATION

PRONATION



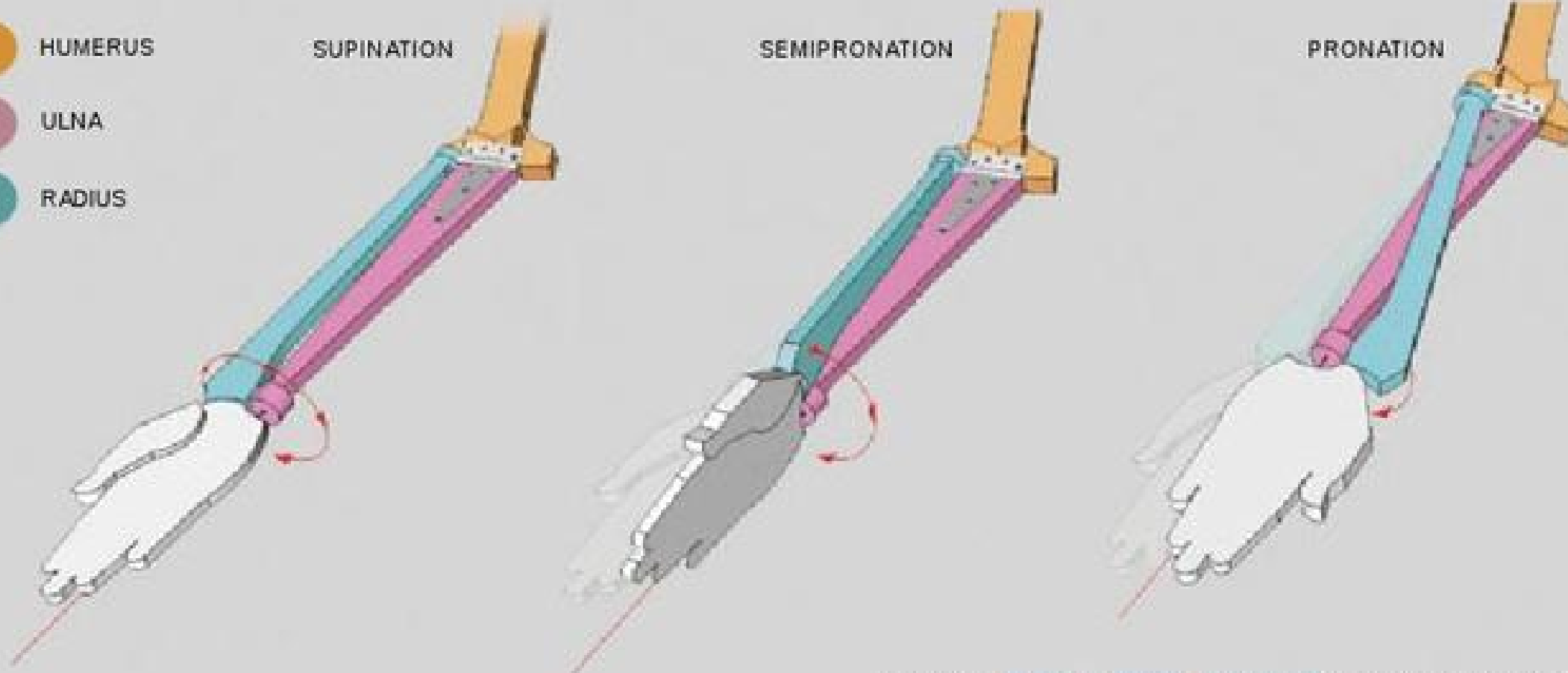

DURING **PRONATION**, **RADIUS** ROLLS AROUND **THE ULNA**

## PRONATION AND FORM CHANGES

CROSS SECTIONS OF ARM DURING PRONATION



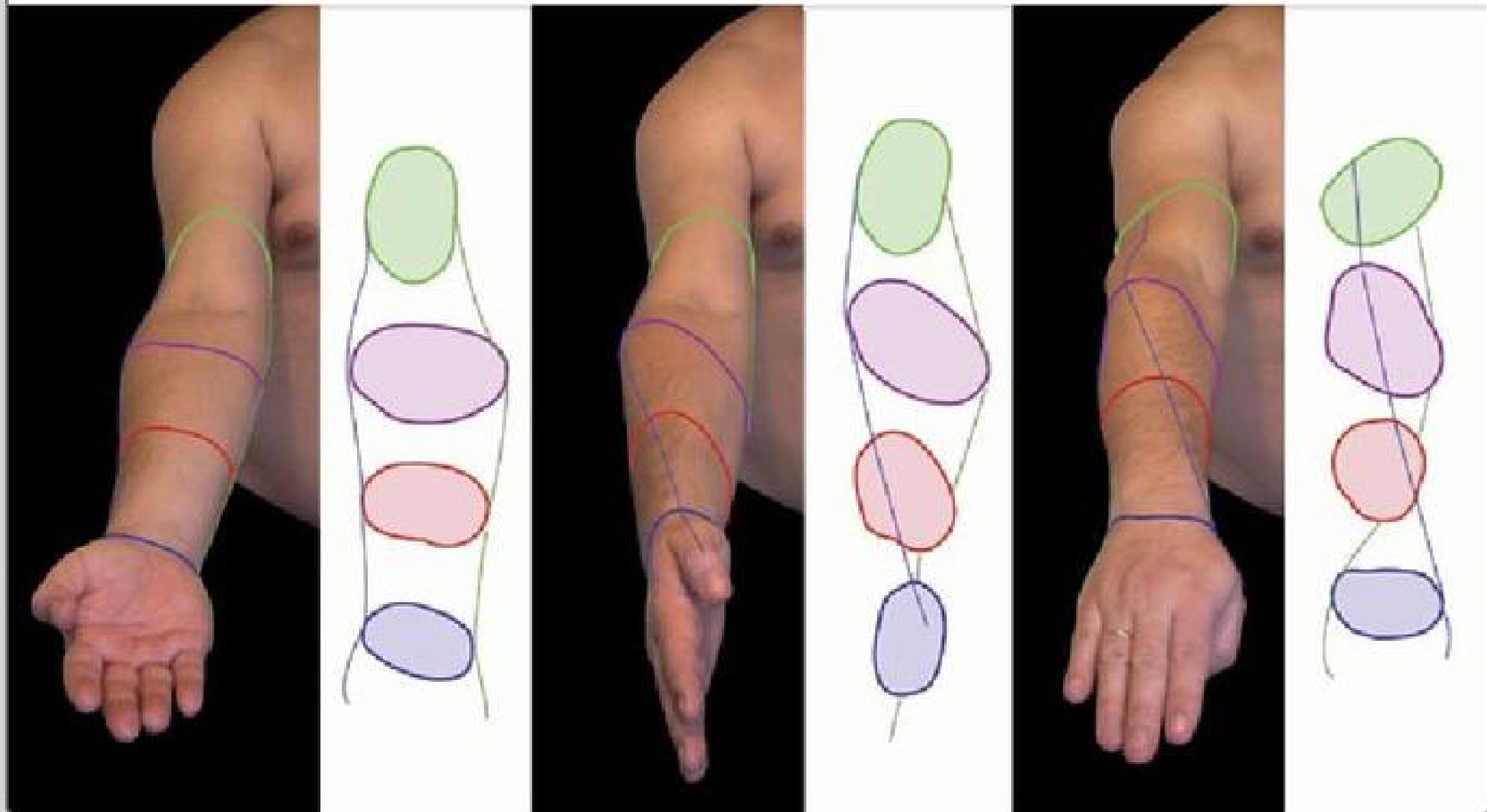

FLEXORS AND EXTENSORS



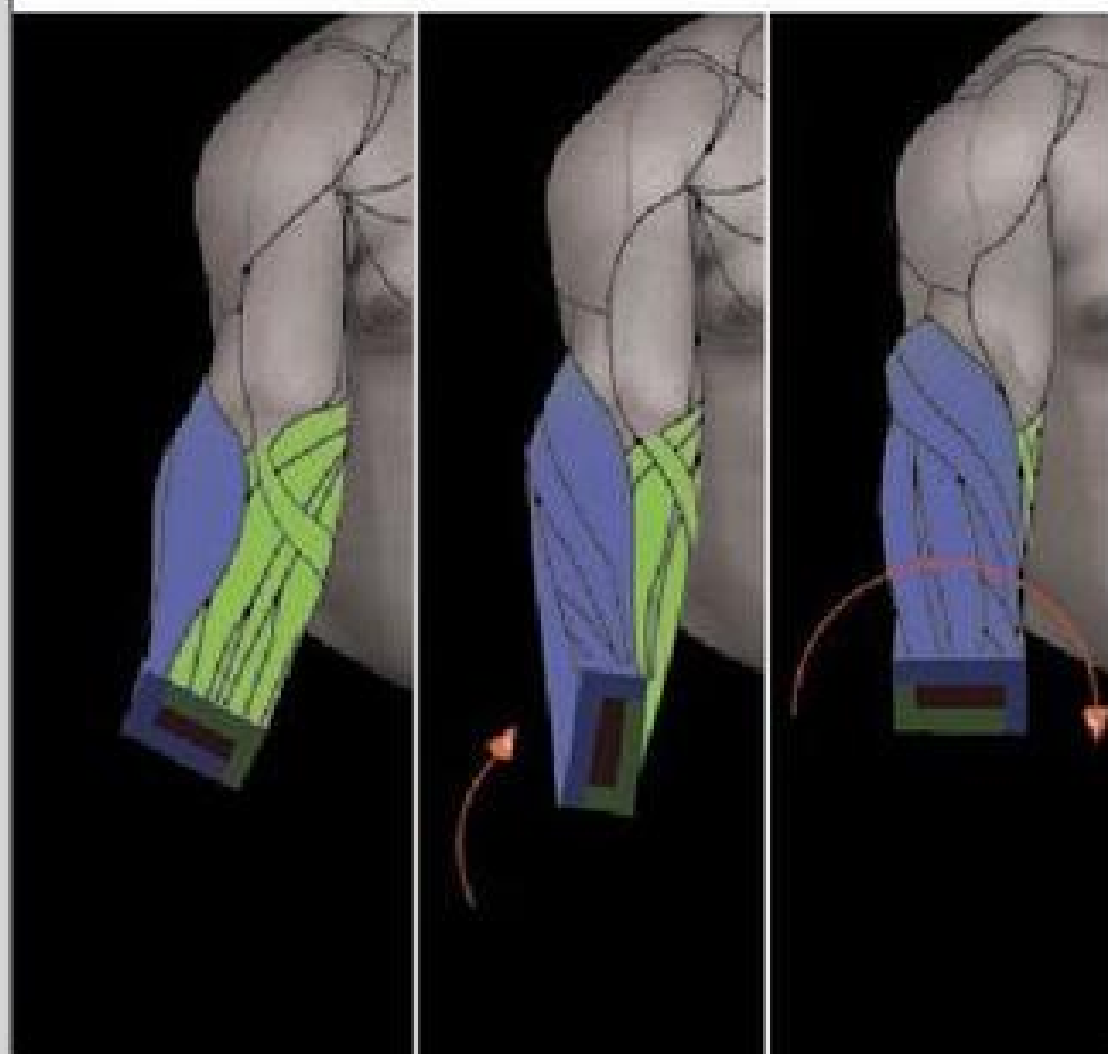

THIS IS AN EXAMPLE OF HOW IMPORTANT IT IS TO KNOW THE ORIGIN AND INSERTION POINTS OF MUSCLES.



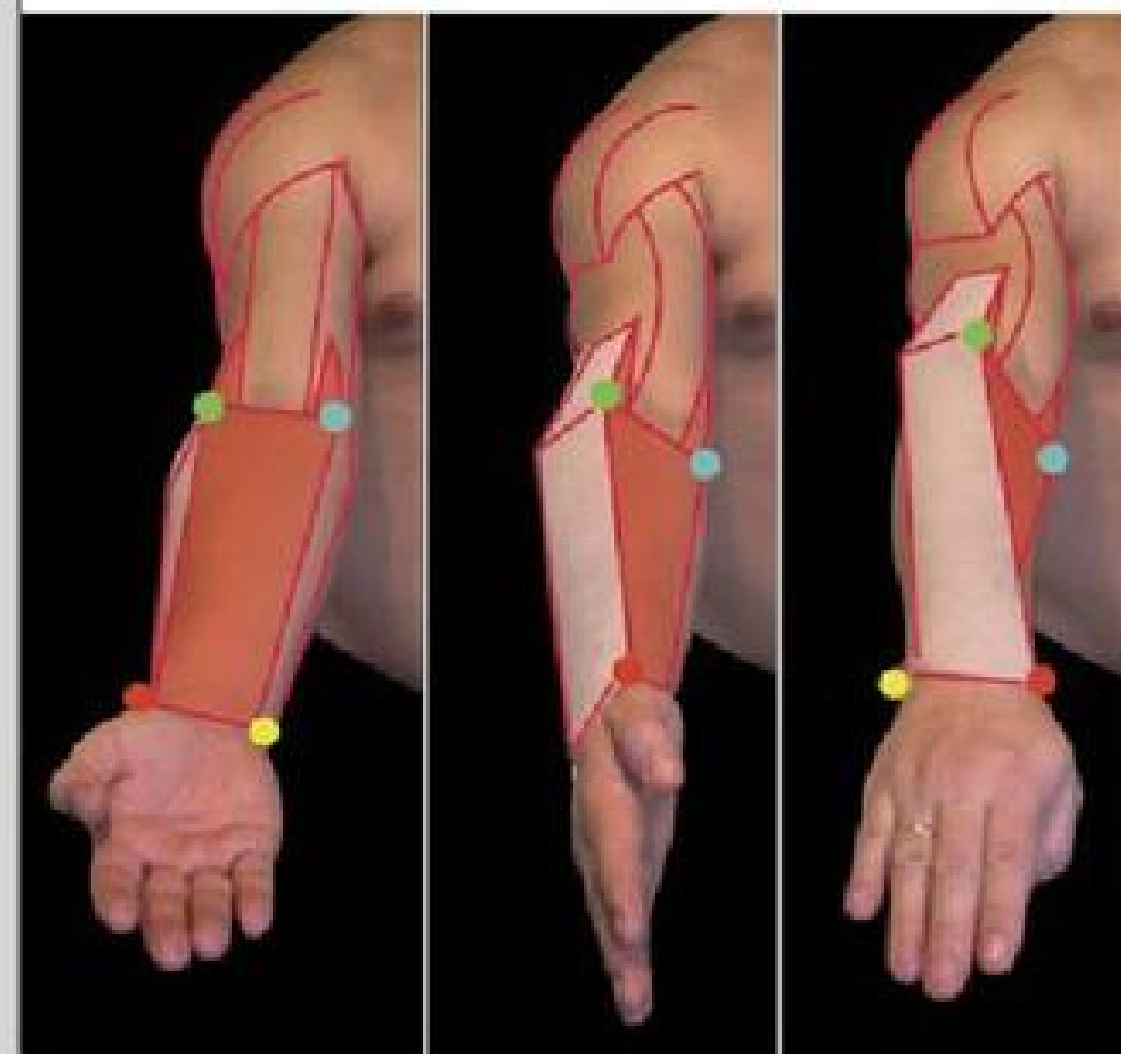

## SUPINATED UPPER LIMB

(WHEN THE FOREARM OR PALM FACES TOWARD THE FRONT)

RIGHT



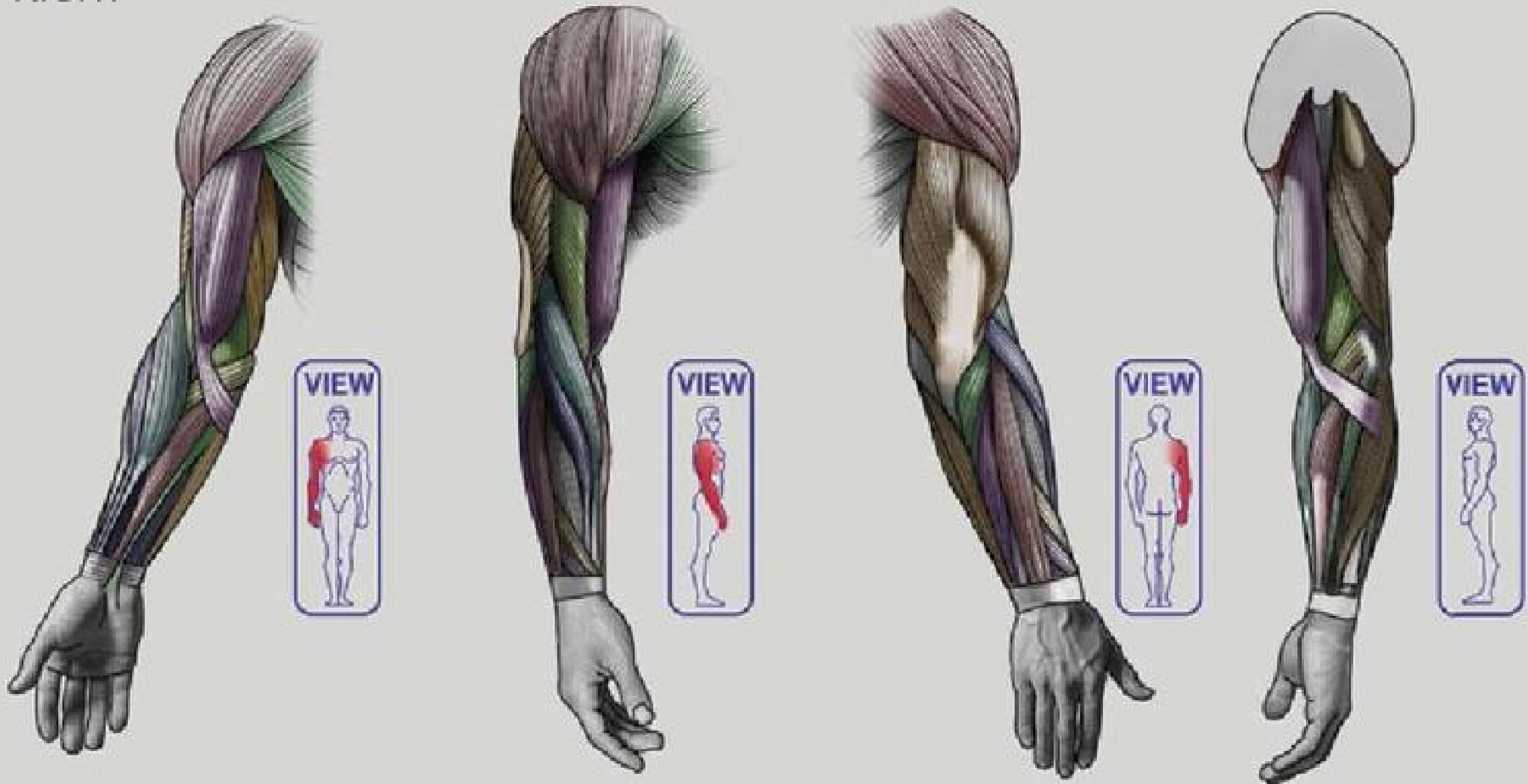

LEFT



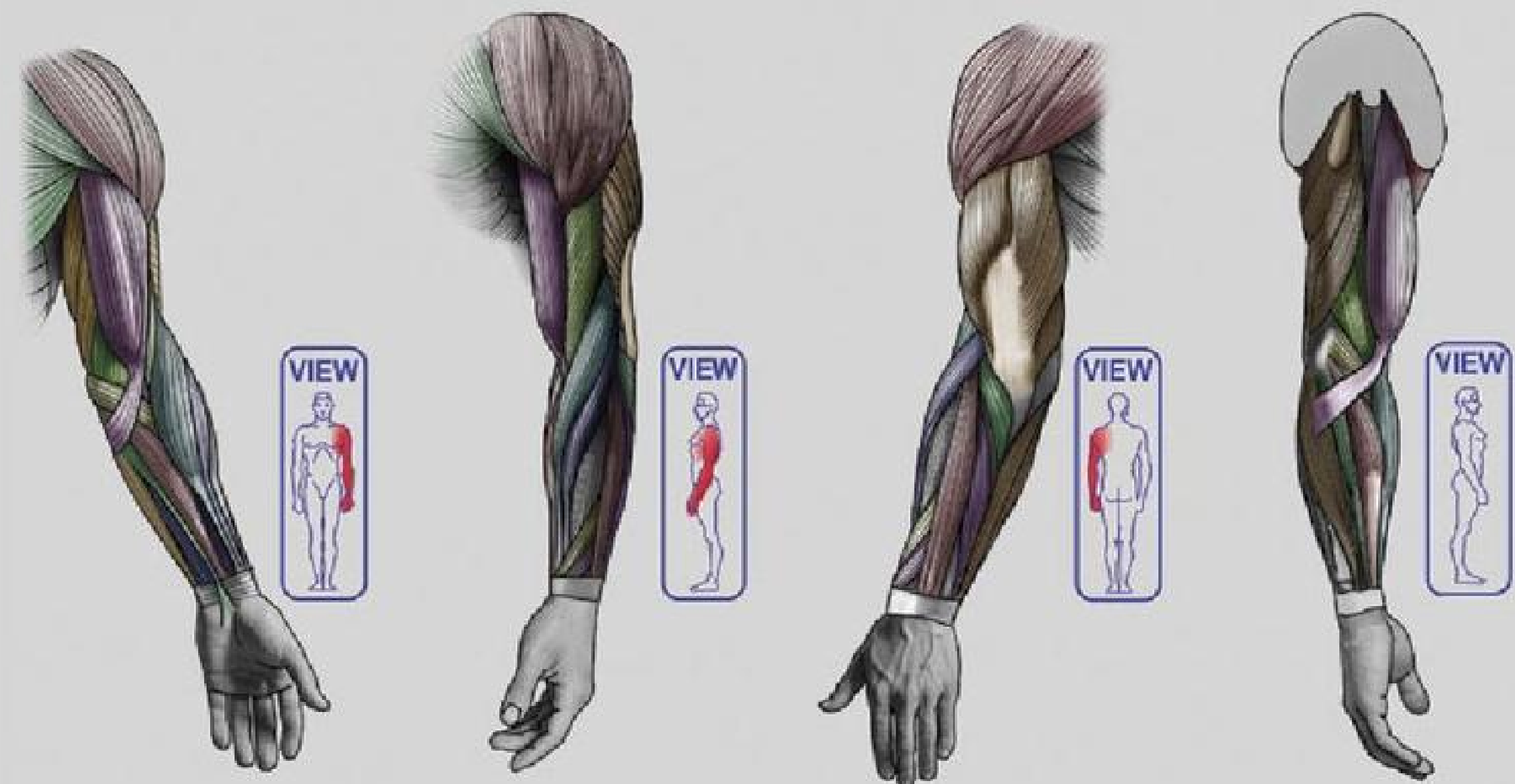

## SEMIPRONATED UPPER LIMB

(WHEN THE FOREARM OR PALM FACES TOWARD THE TRUNK)

RIGHT



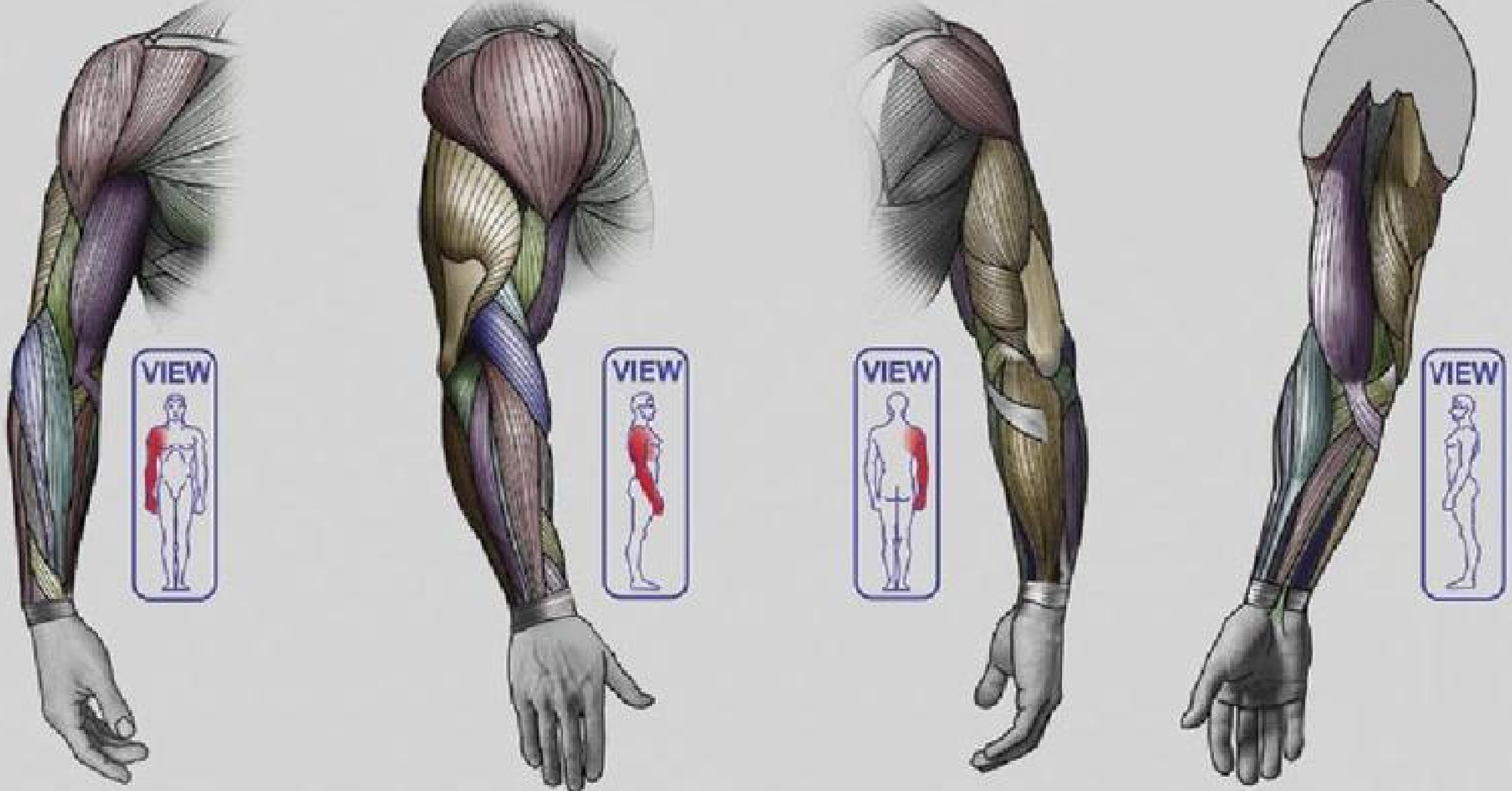

LEFT

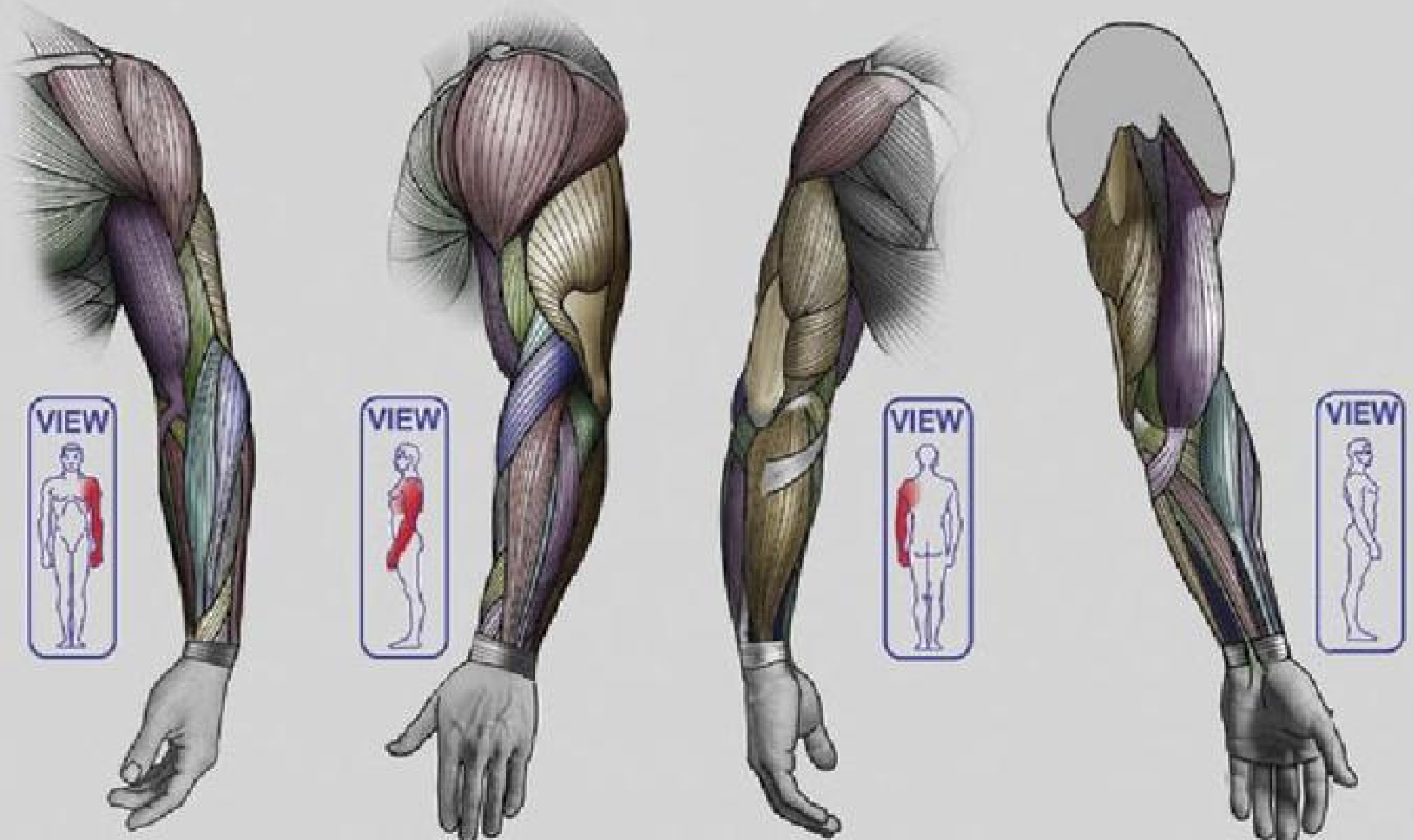

## PRONATED UPPER LIMB

(WHEN FOREARM OR PALM FACES TOWARD THE BACK)

RIGHT



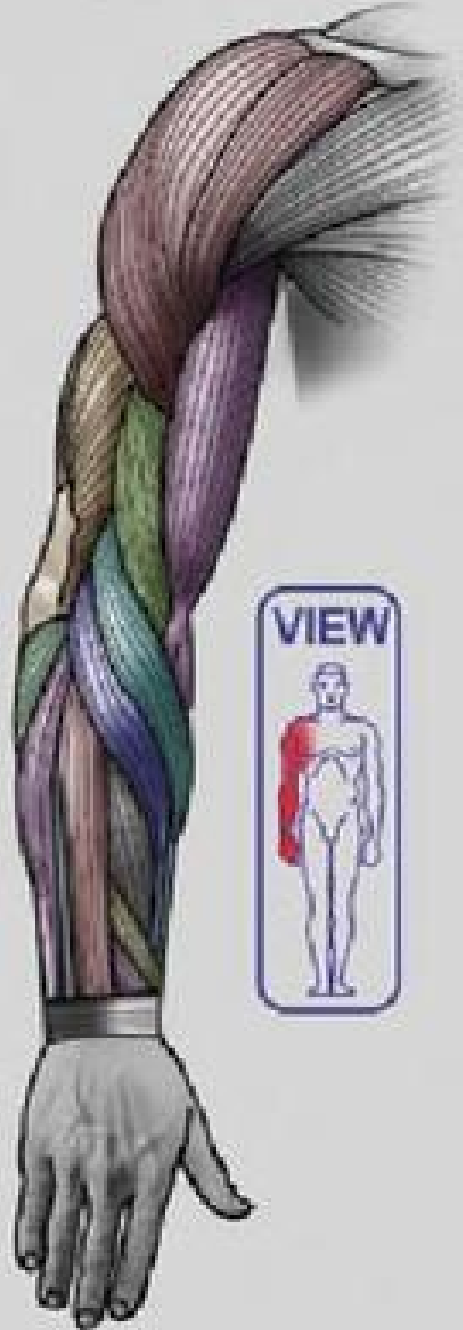

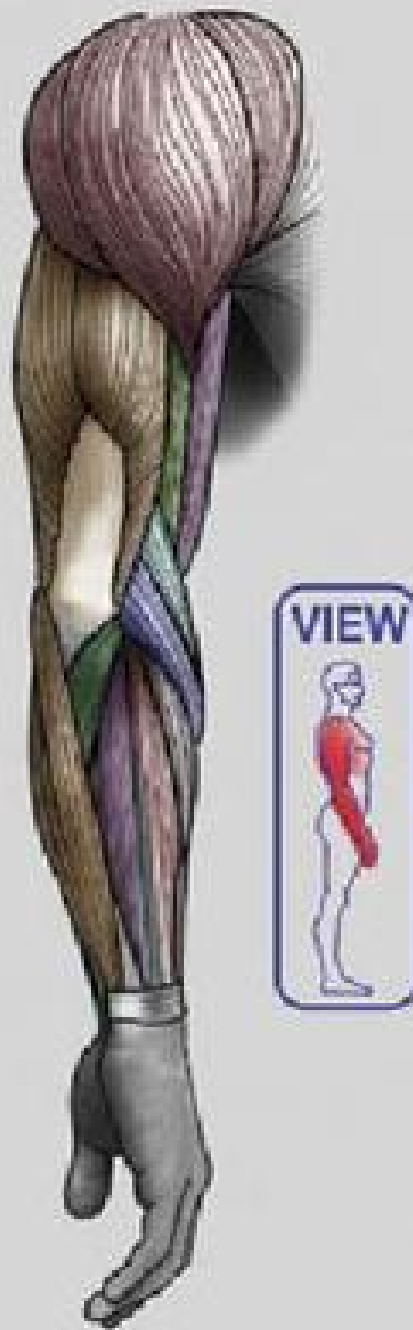

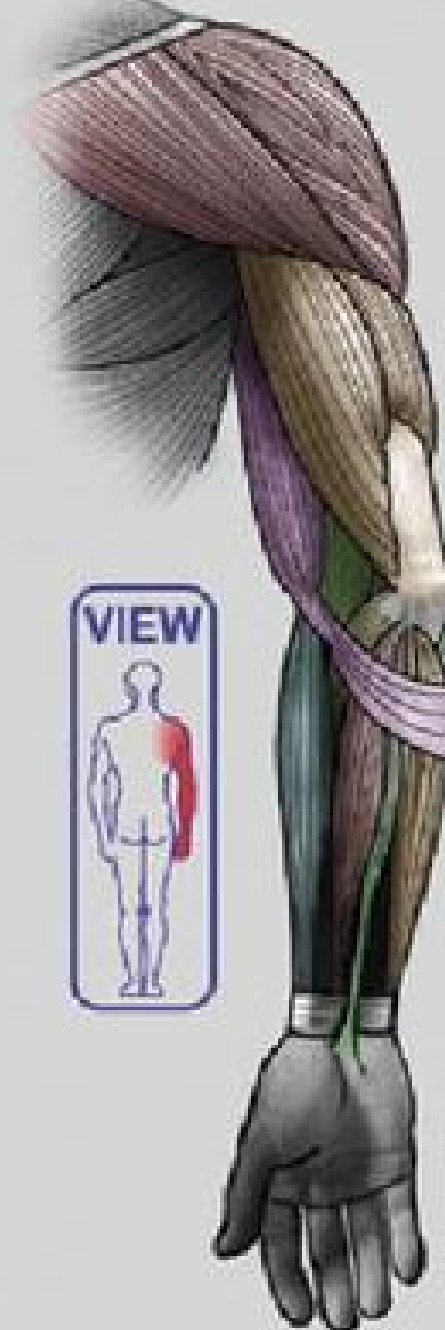

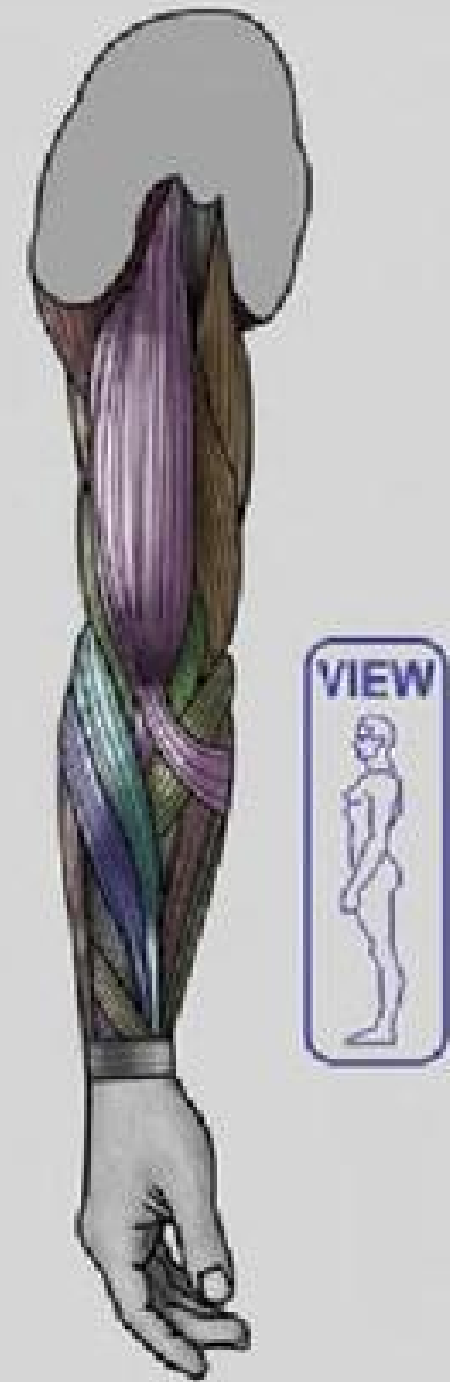

LEFT



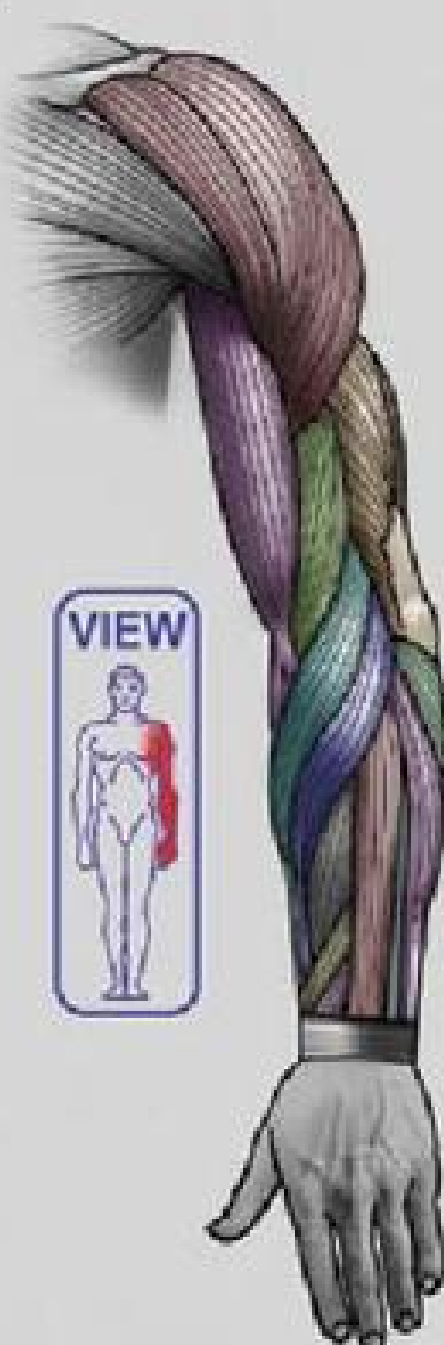

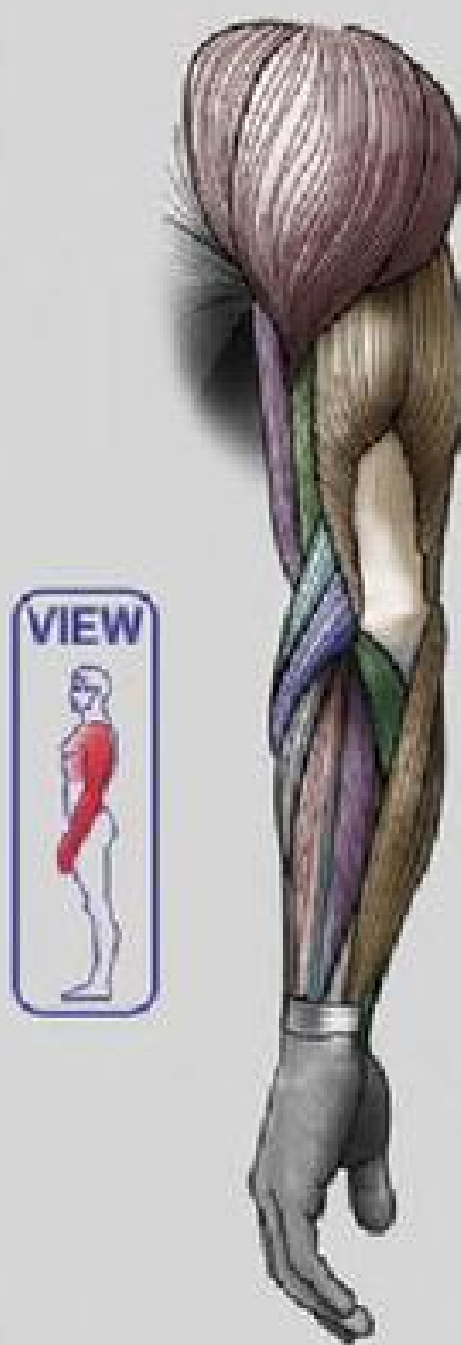

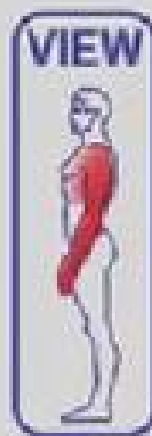

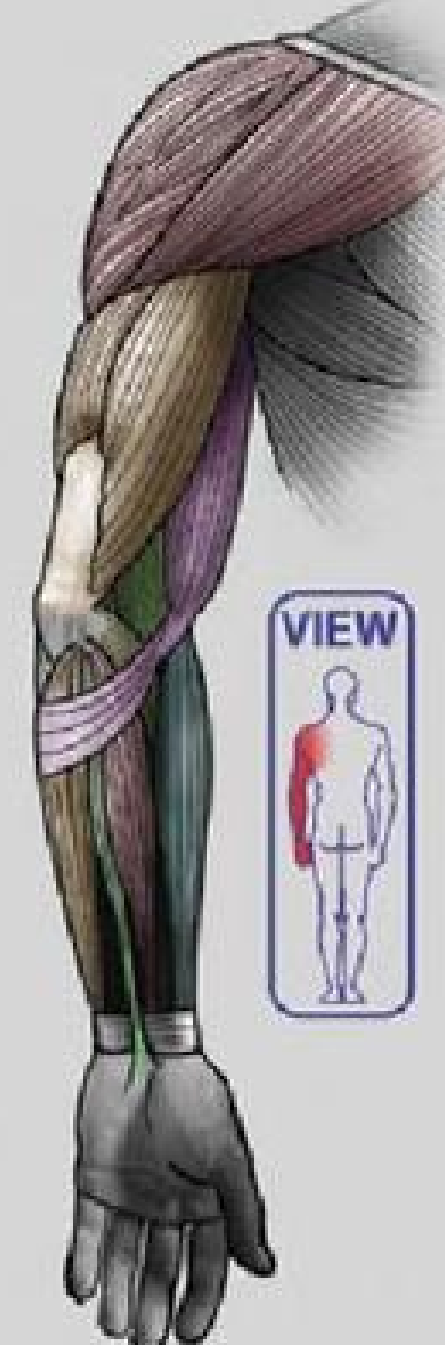

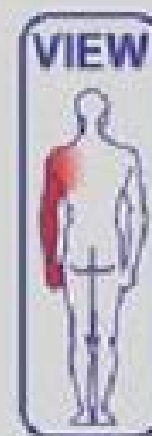

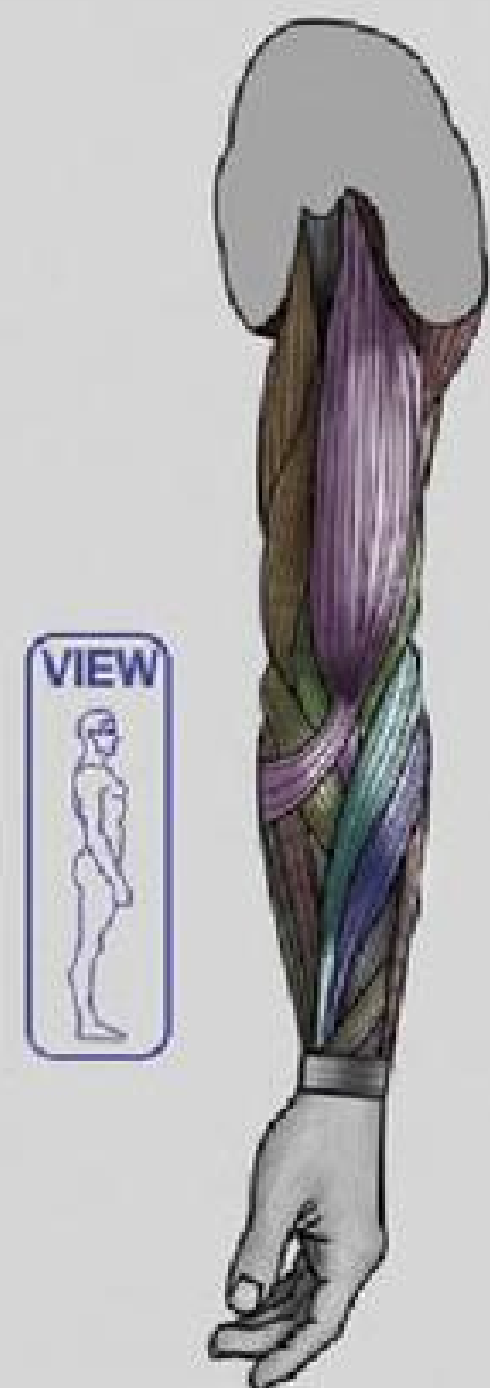

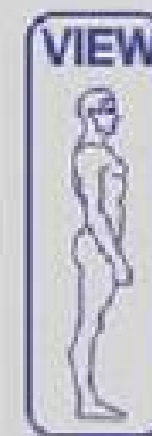

## FORCED PRONATION OF THE UPPER LIMB

(WHEN THE FOREARM OR PALM FACES AWAY FROM THE TRUNK)

RIGHT



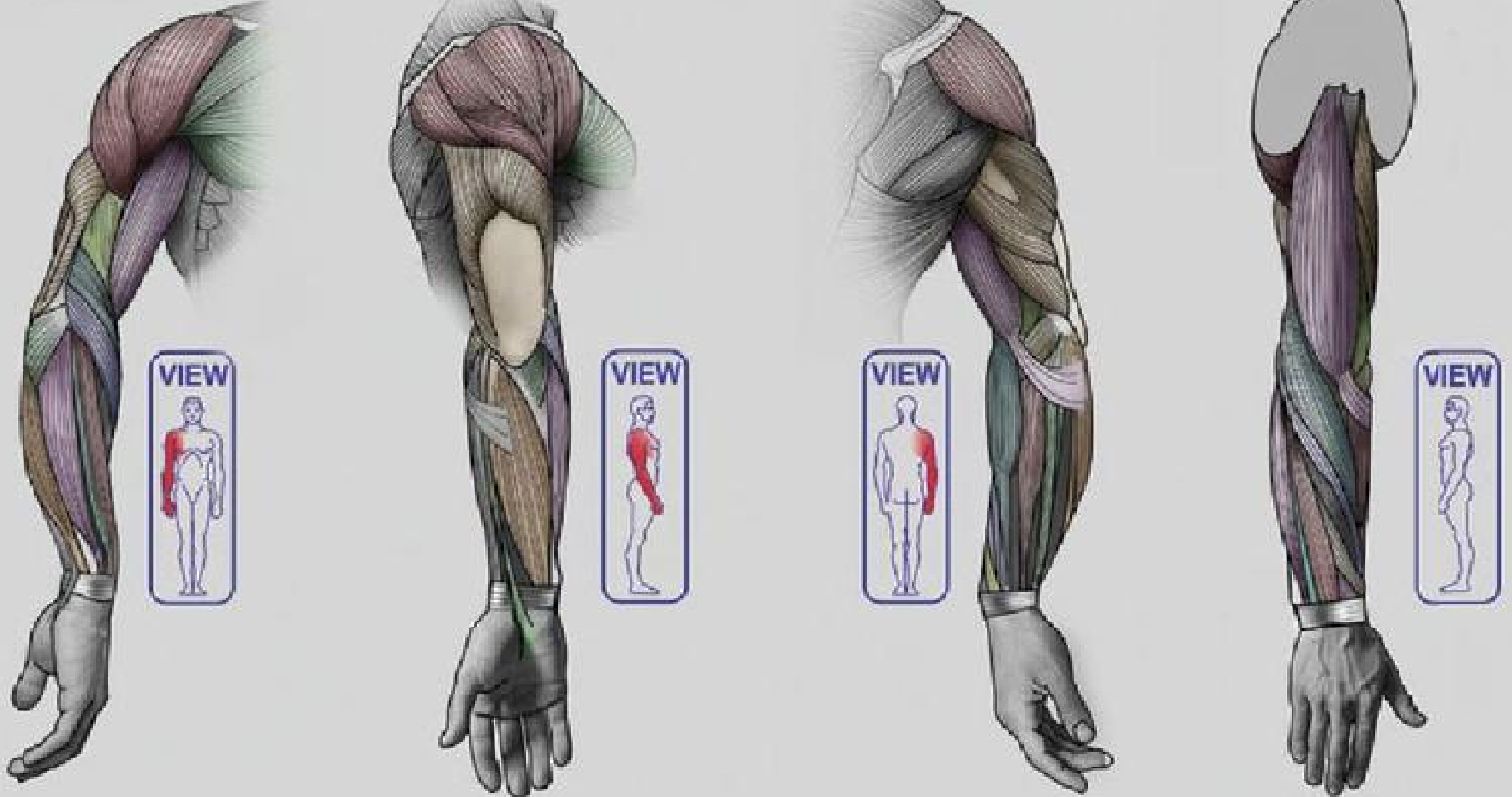

LEFT



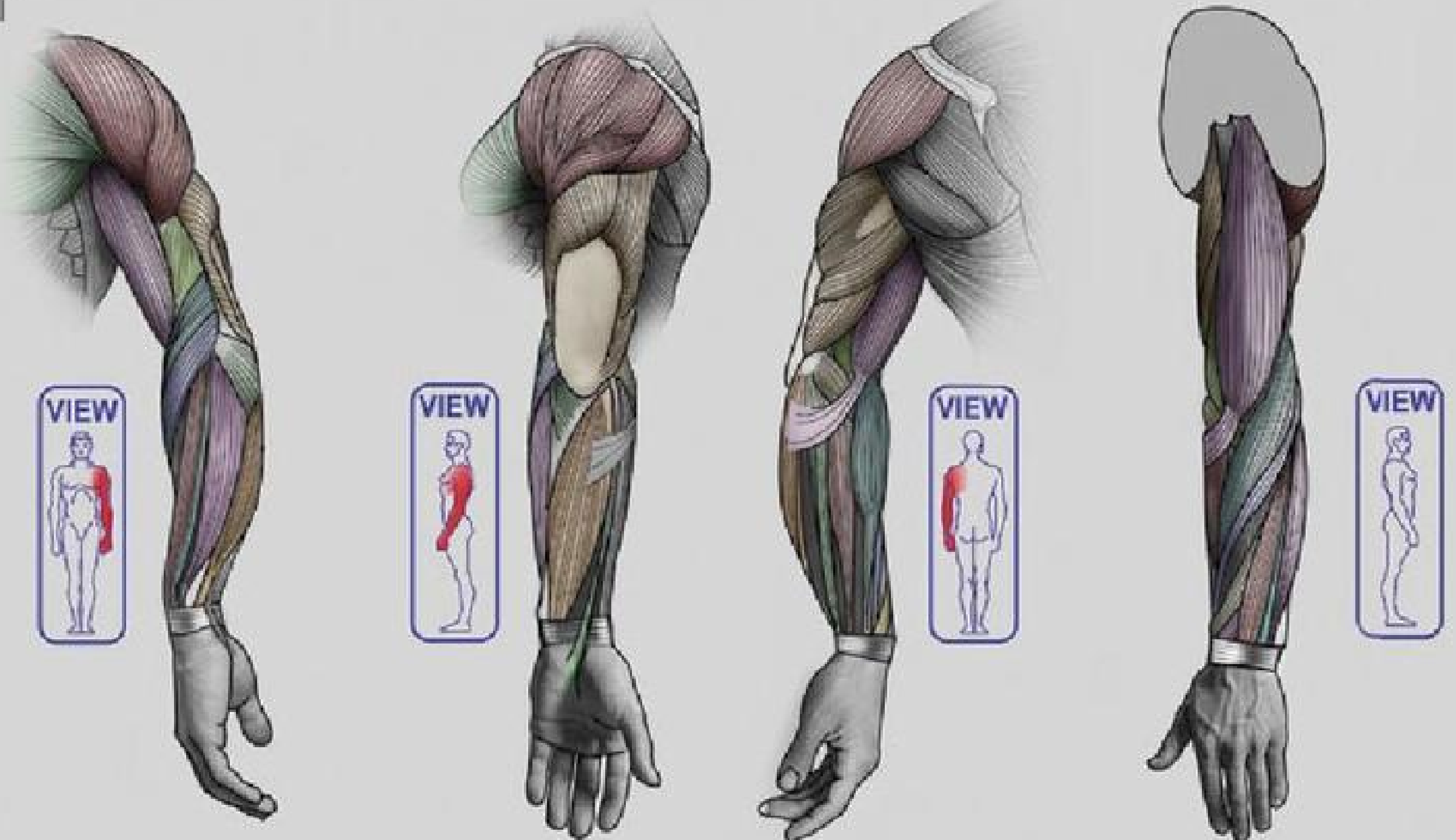

## PARTIALLY FLEXED ARM (AS IF HOLDING AN OBJECT)



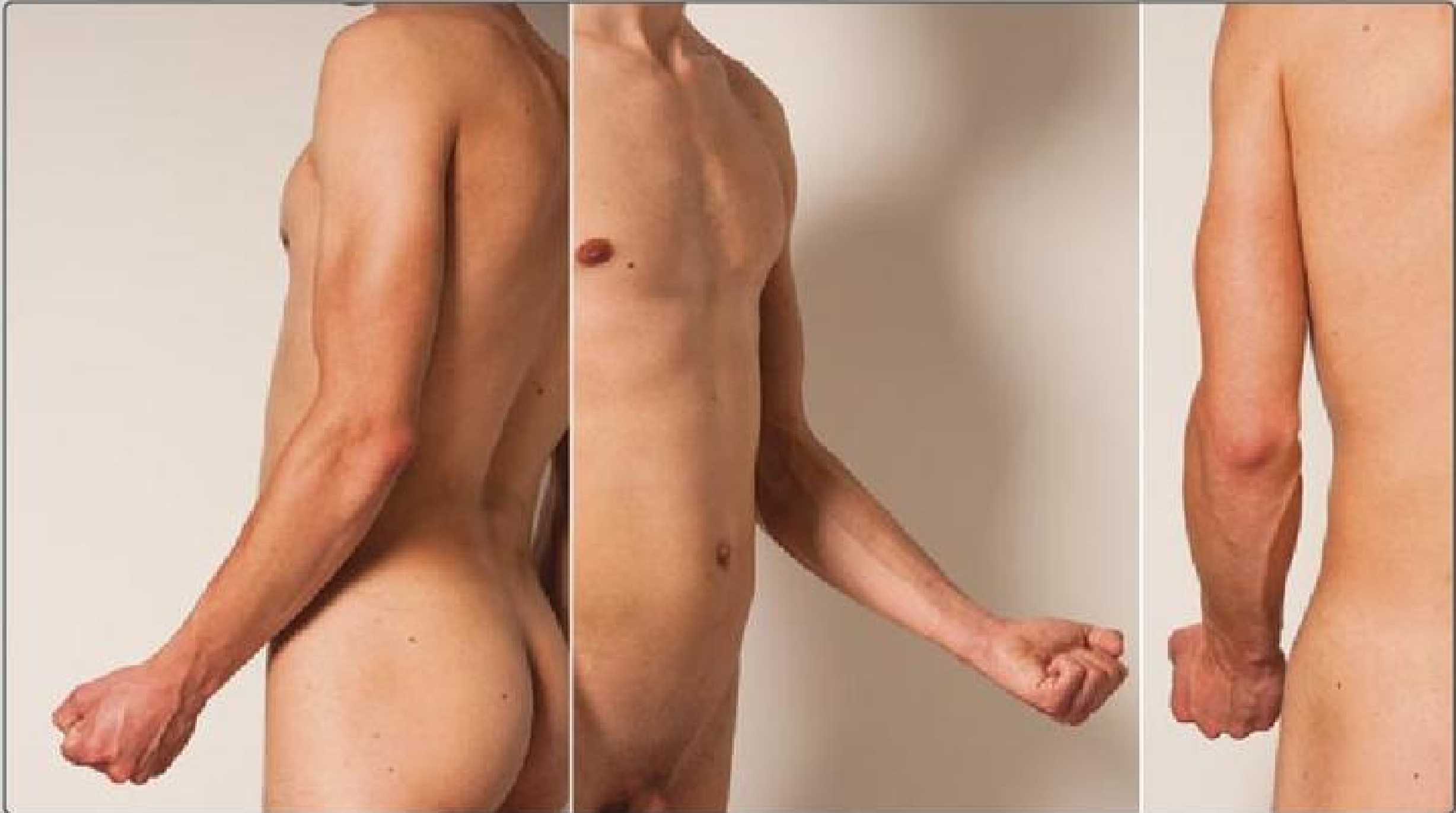

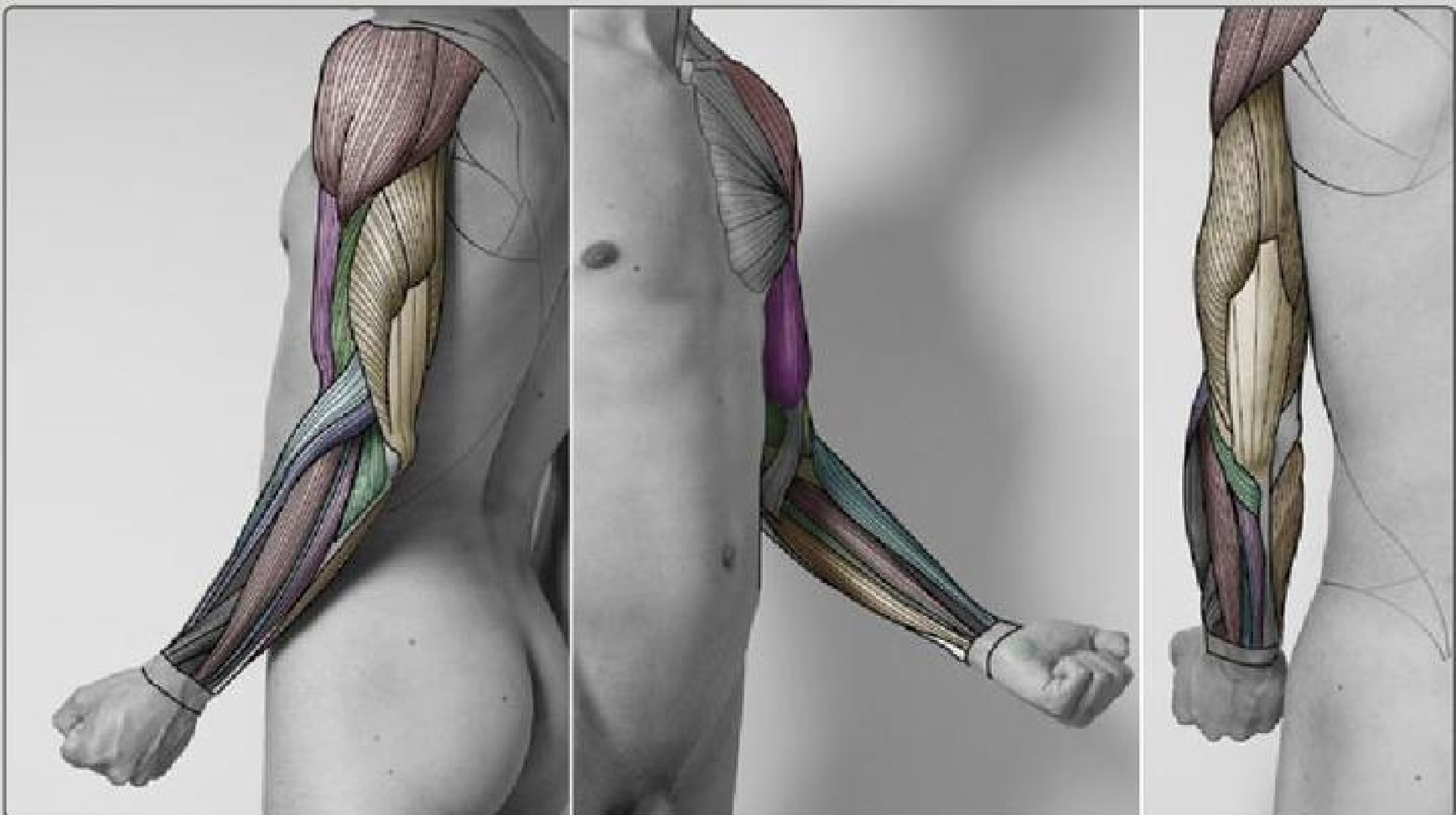

## BICEPS AND TRICEPS IN ACTION

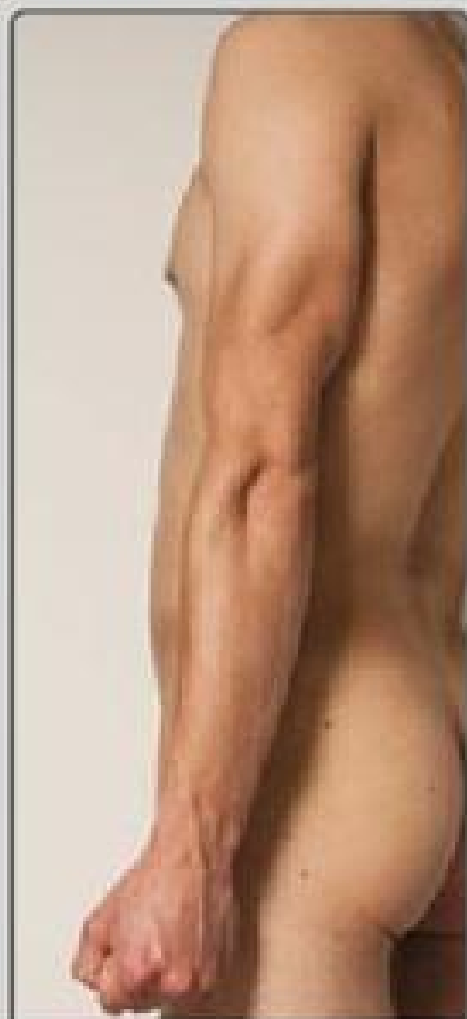

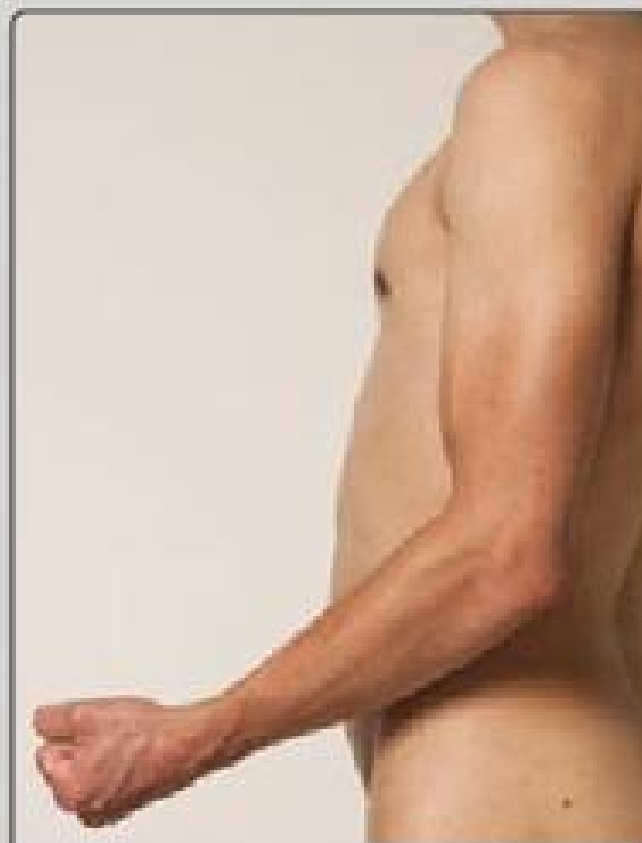

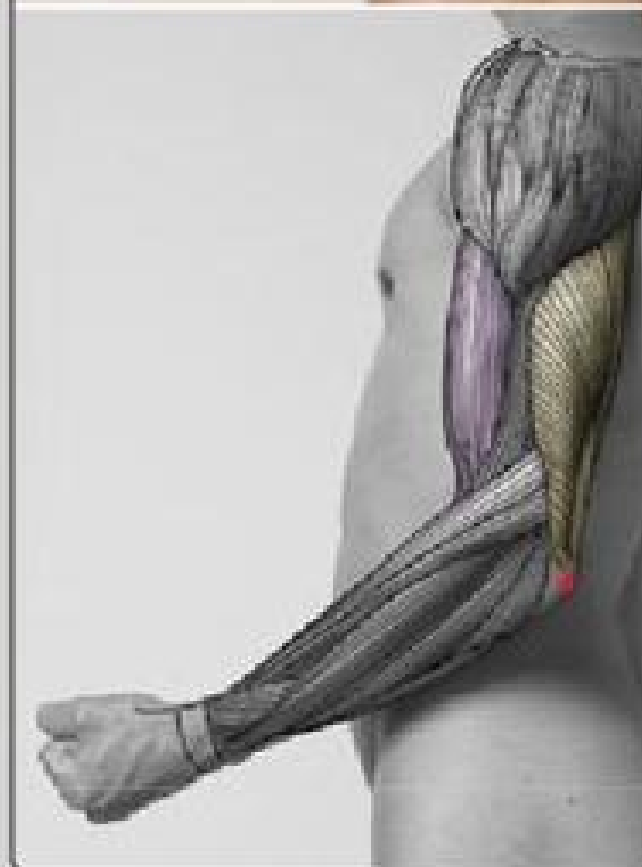

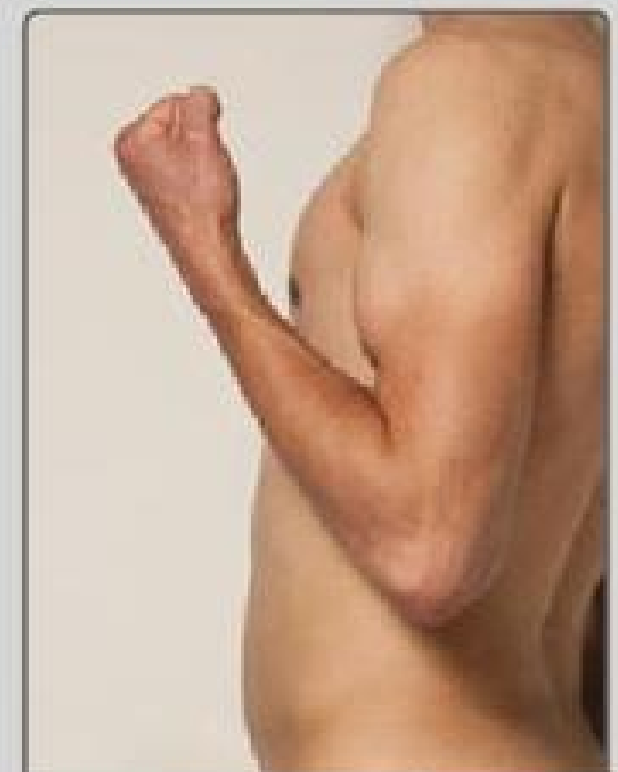

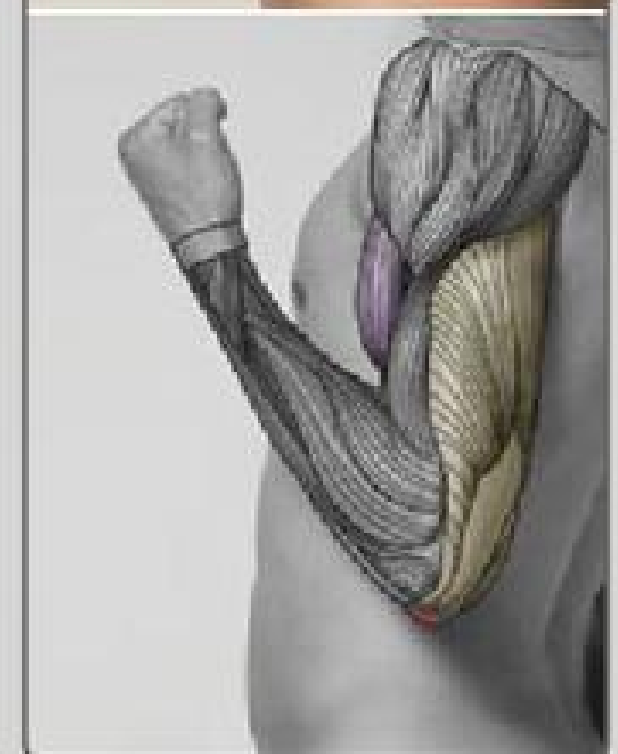

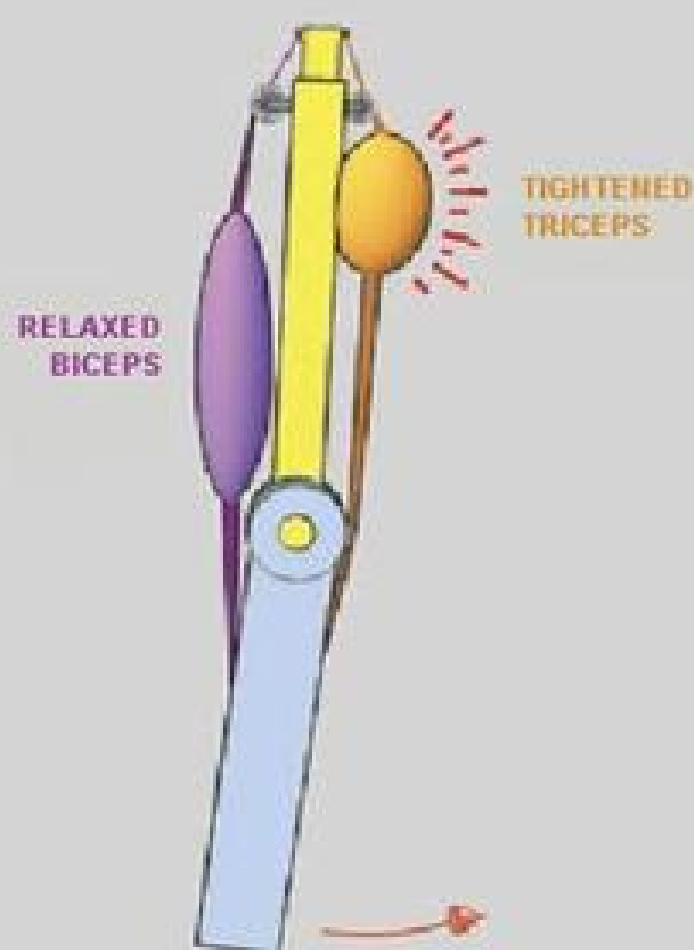

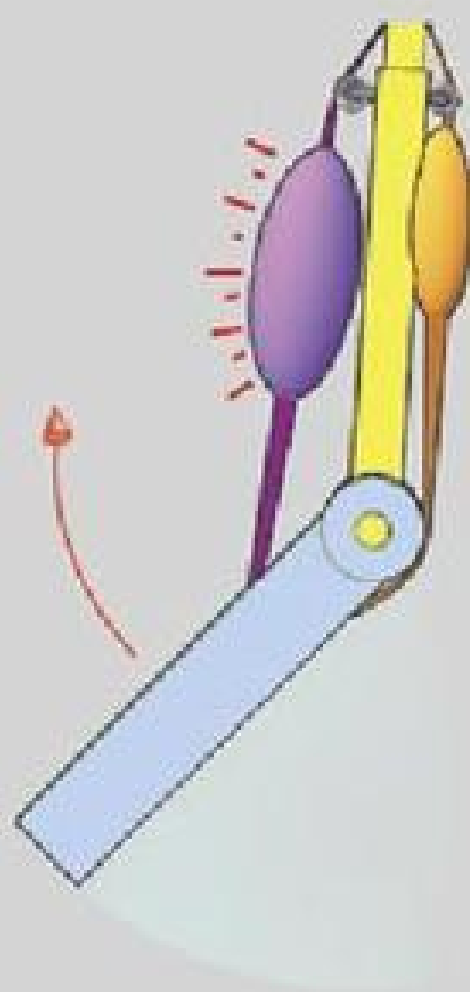

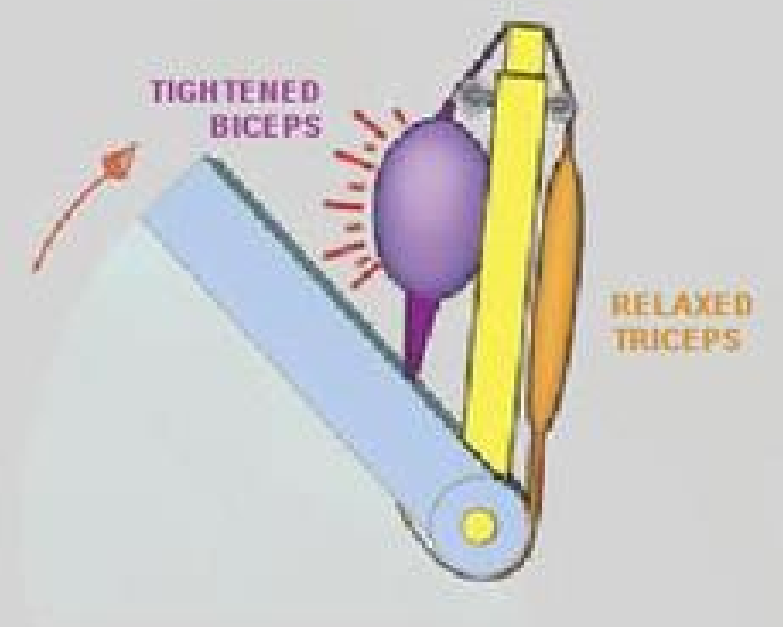

ELBOW BELONGS TO THE FOREARM.



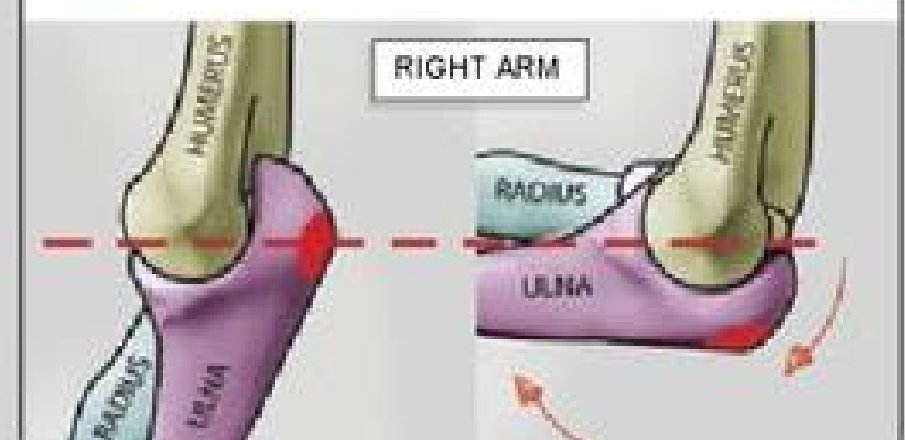

## BICEPS BRACHII MUSCLE

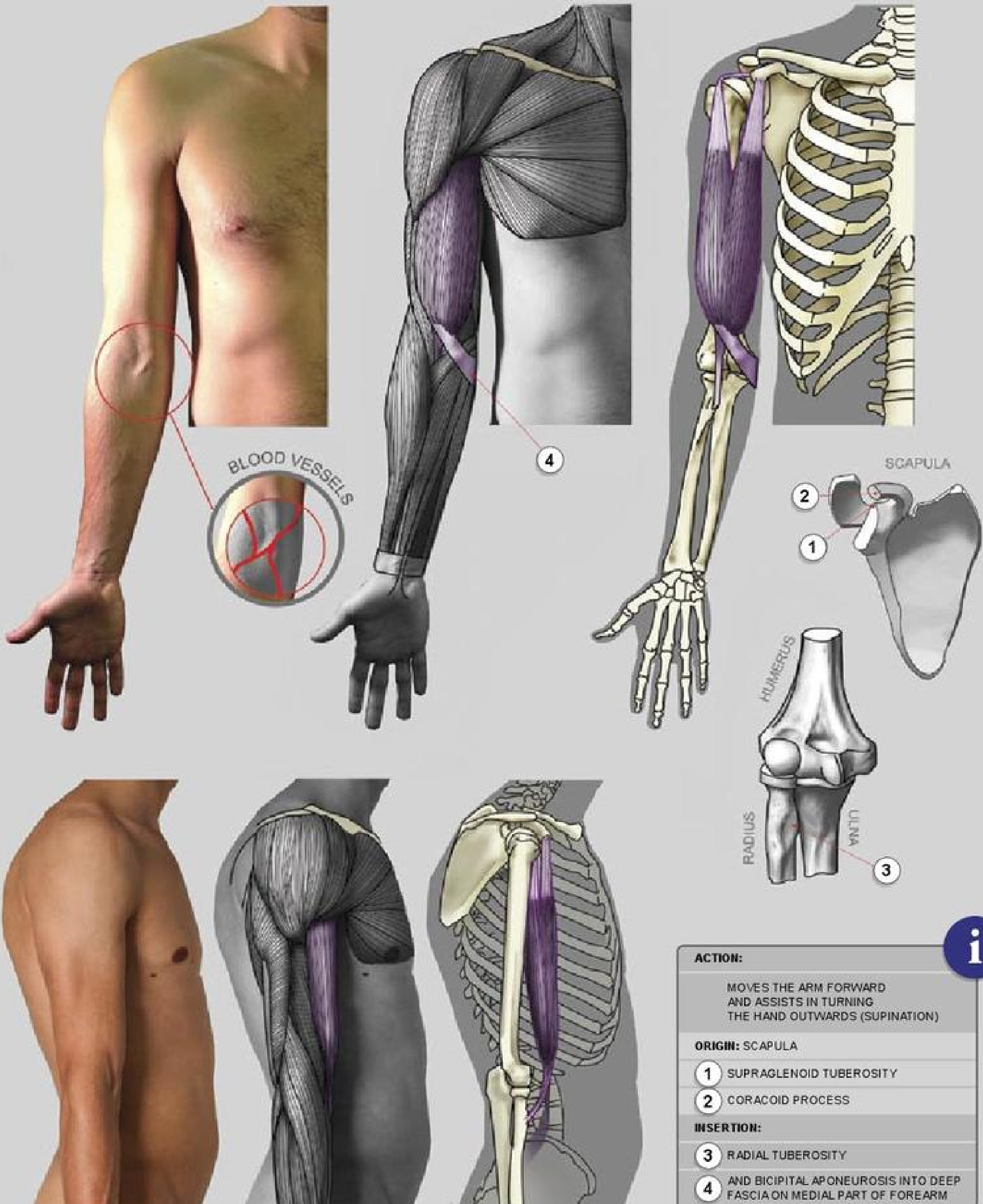

i

## BICEPS BRACHII MUSCLE



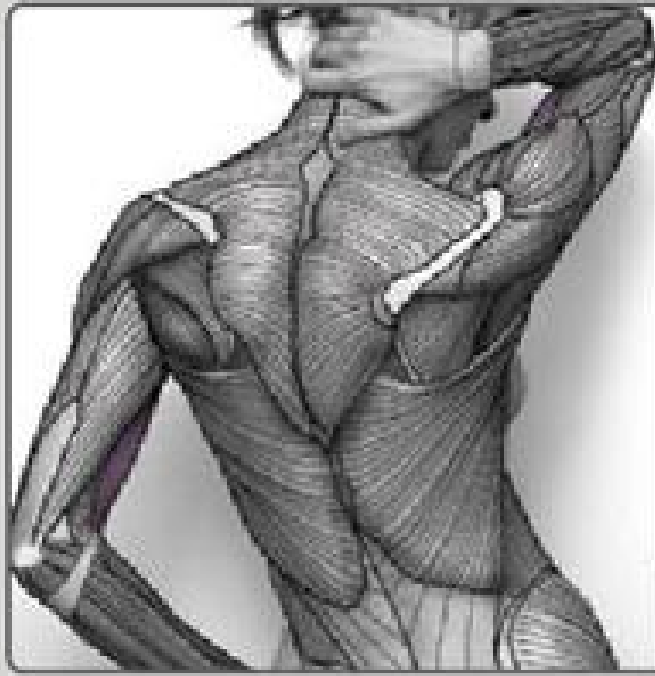

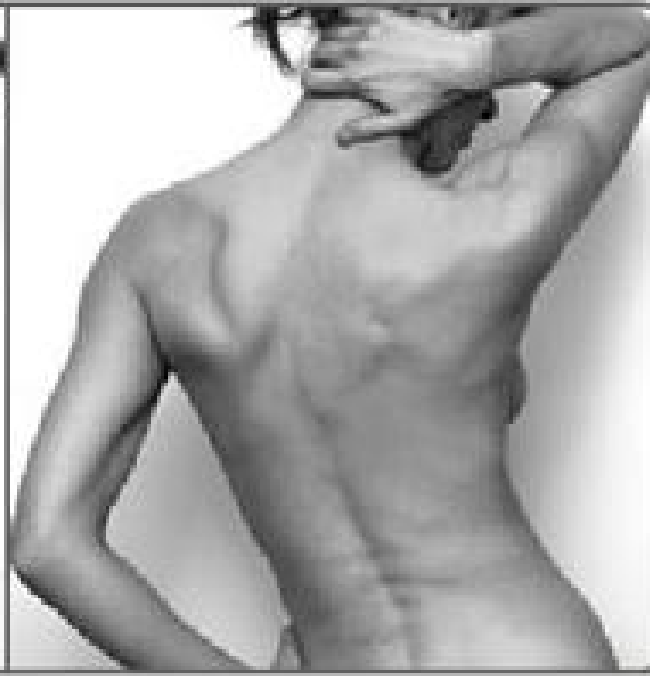

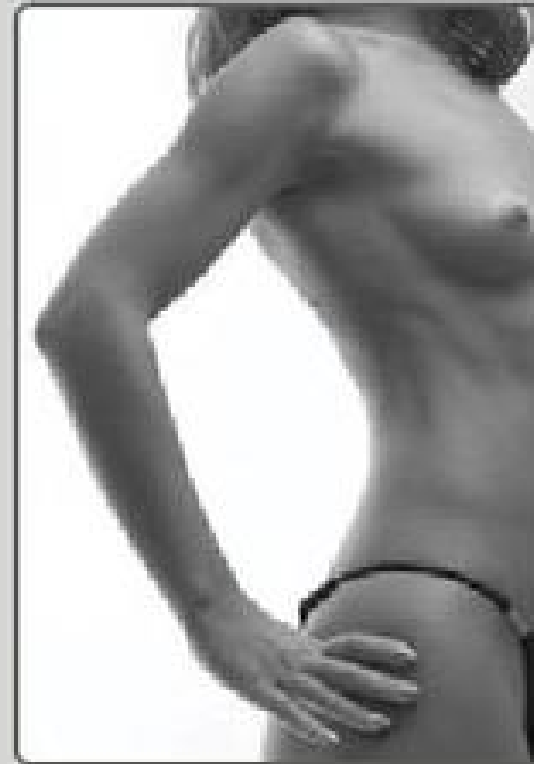

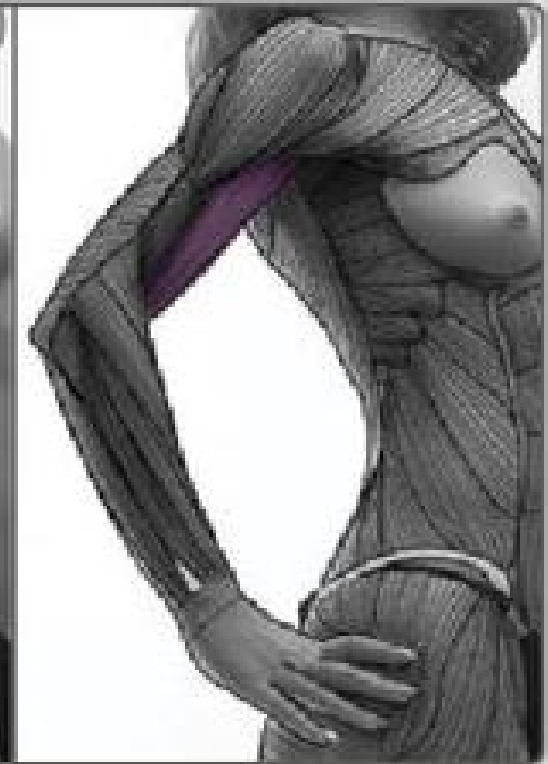

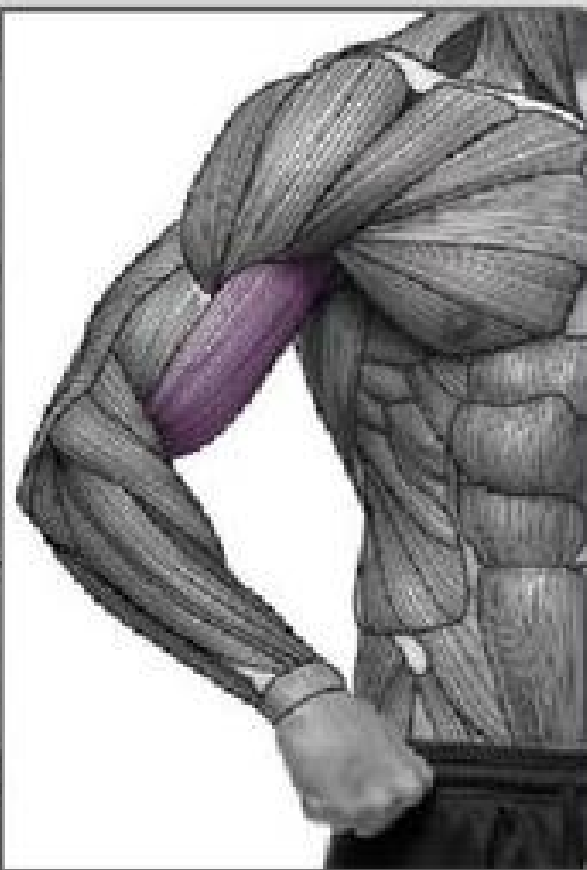

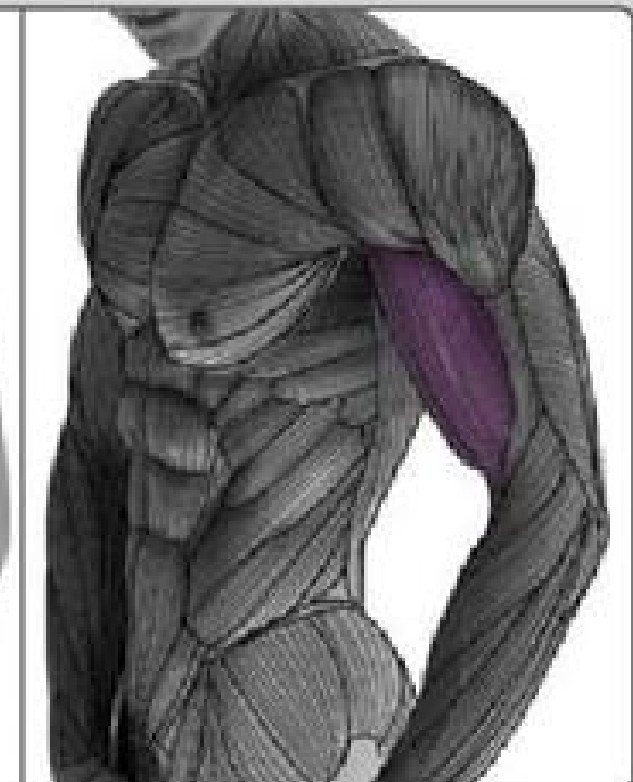

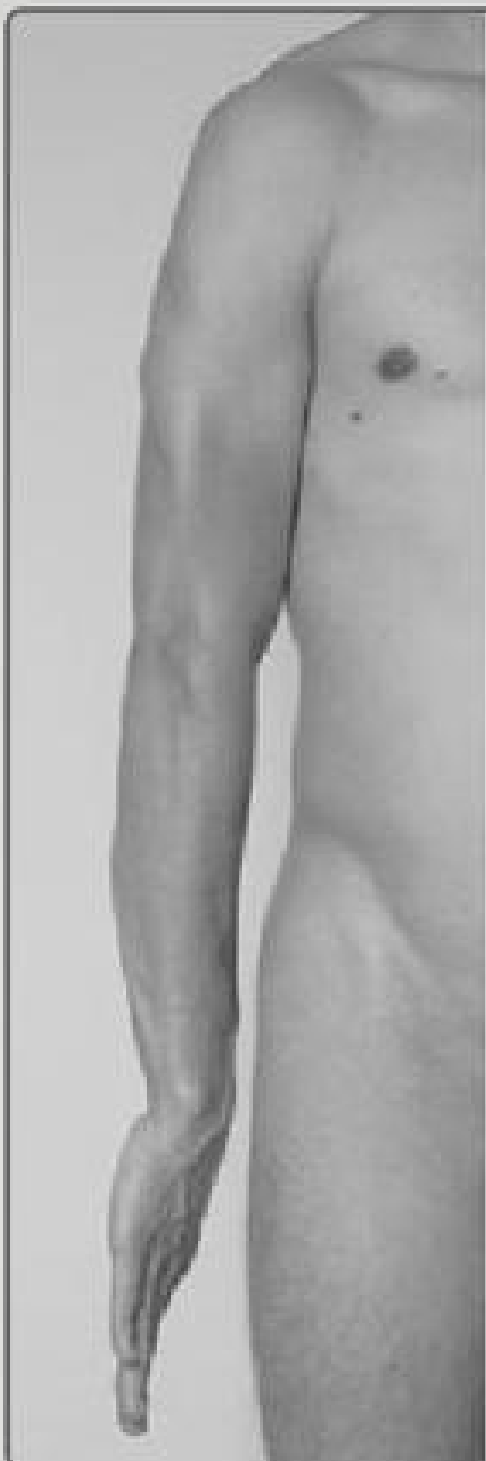

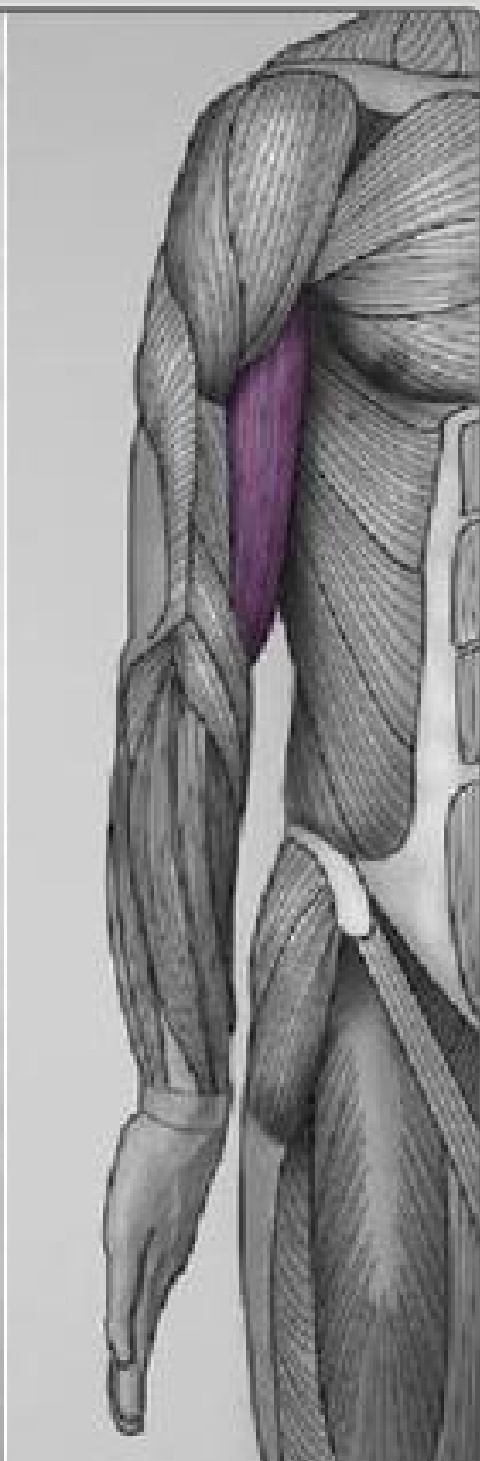

## TRICEPS BRACHII MUSCLE



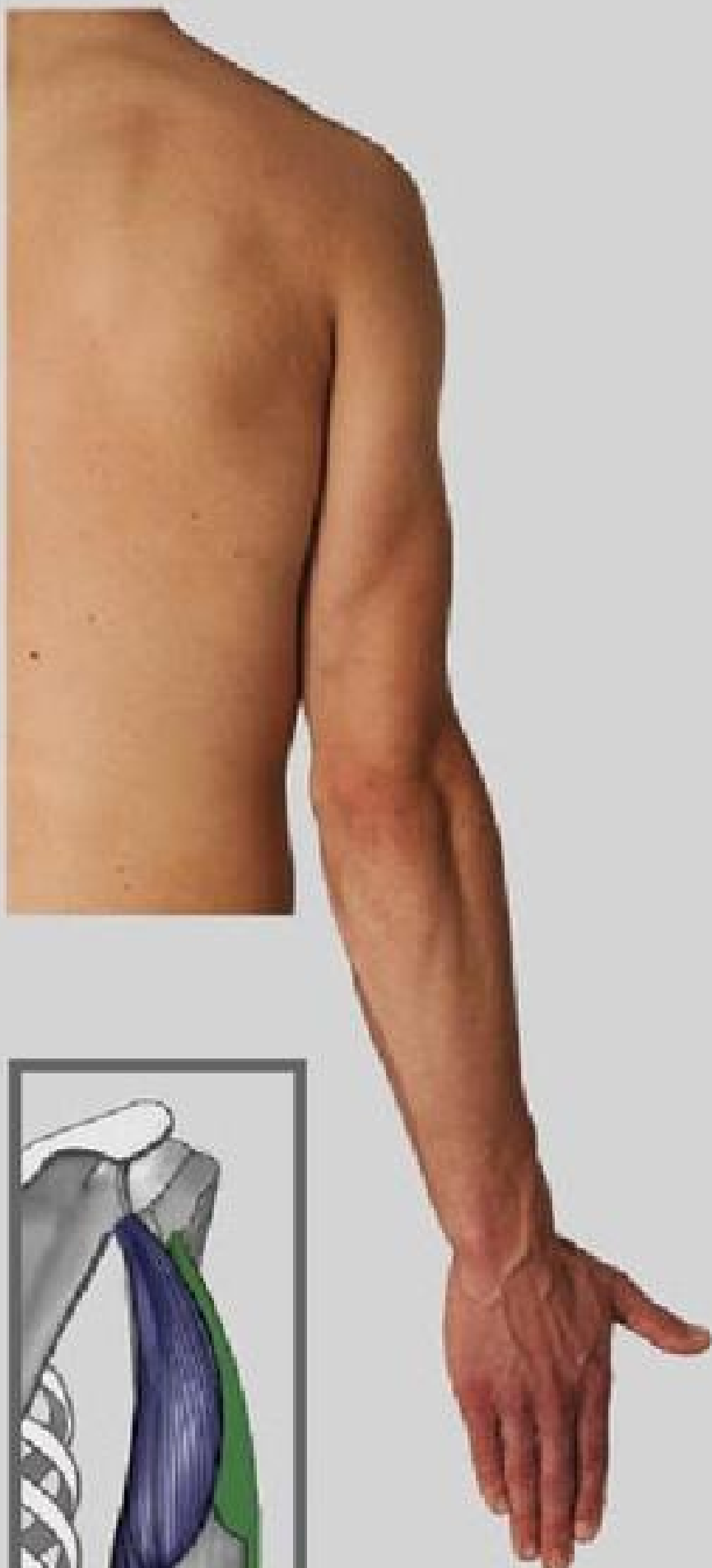

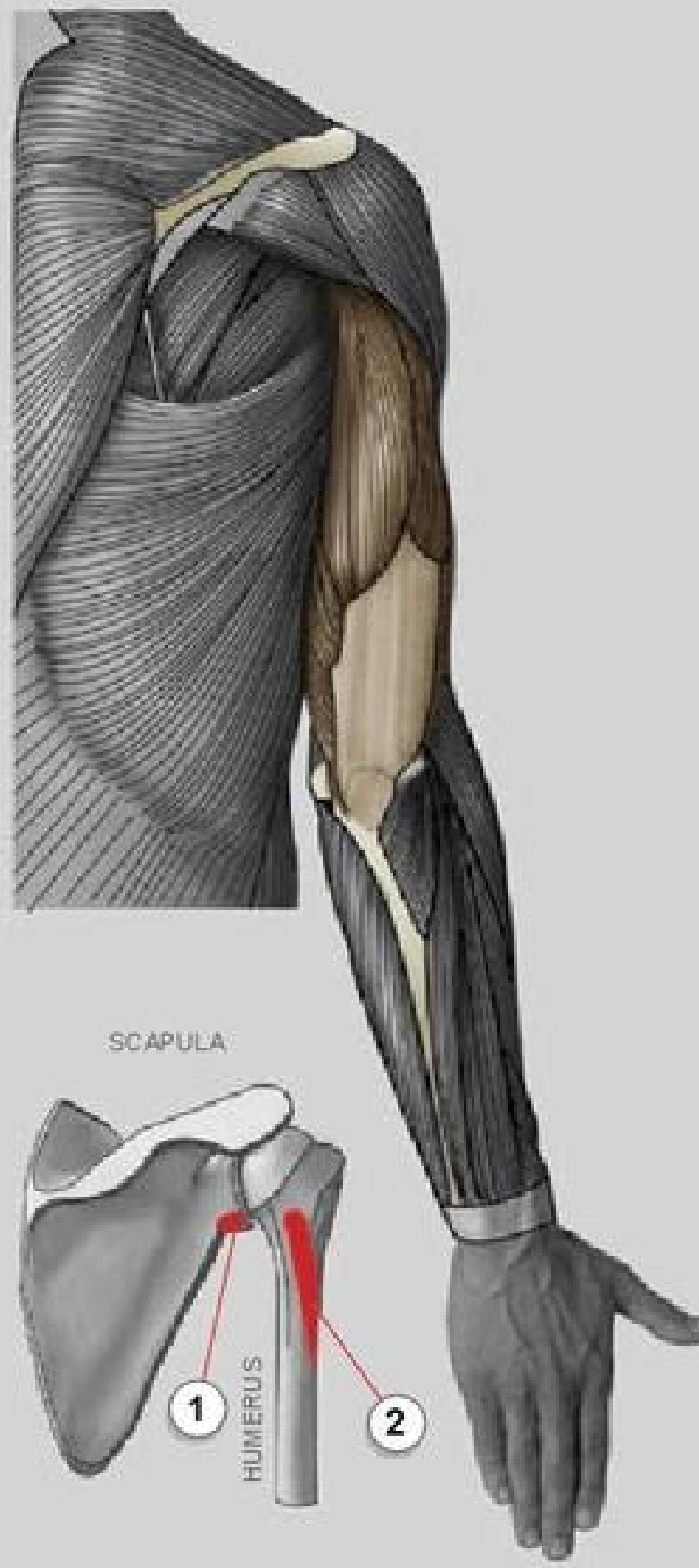

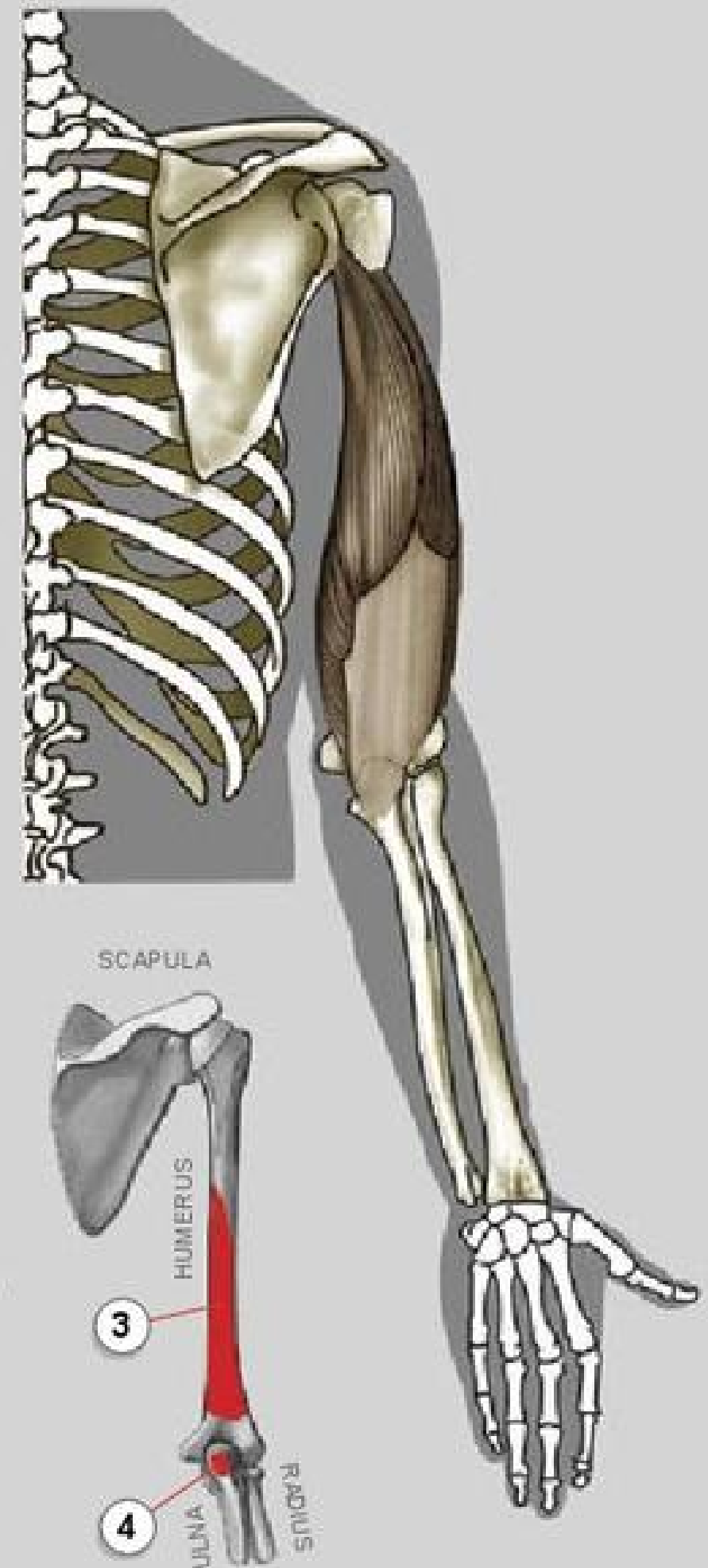

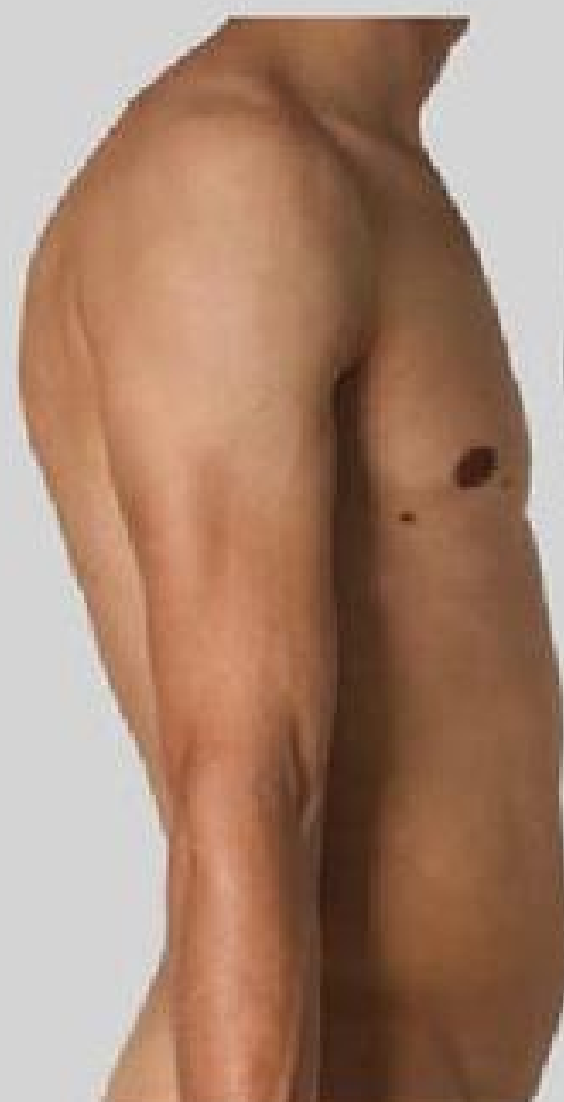

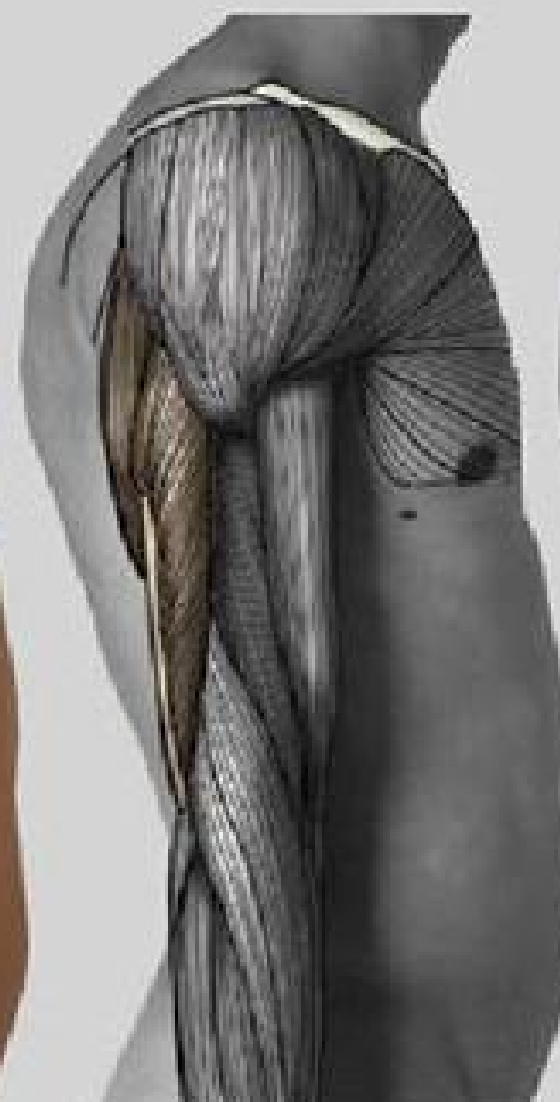

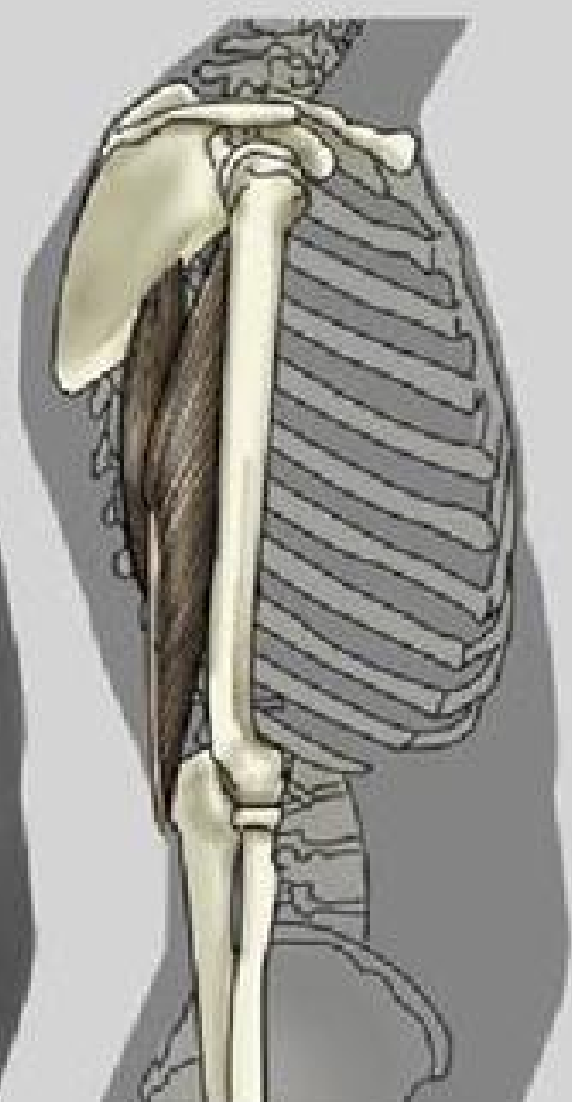

### ACTION:

EXTENDS FOREARM  
LONG HEAD EXTENDS SHOULDER

### ORIGIN:

- 1 LONG HEAD:  
INFRAGLENOID TUBERCLE OF SCAPULA
- 2 LATERAL HEAD:  
ABOVE THE RADIAL SULCUS
- 3 MEDIAL HEAD:  
BELOW THE RADIAL SULCUS

### INSERTION:

- 4 OLECRANON PROCESS OF ULNA

## TRICEPS BRACHII MUSCLE





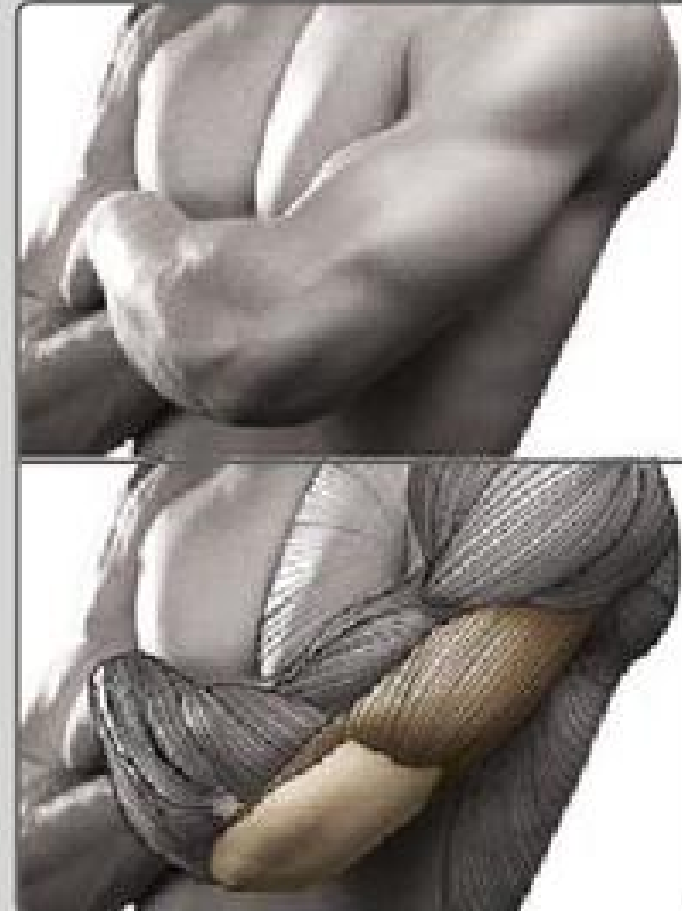

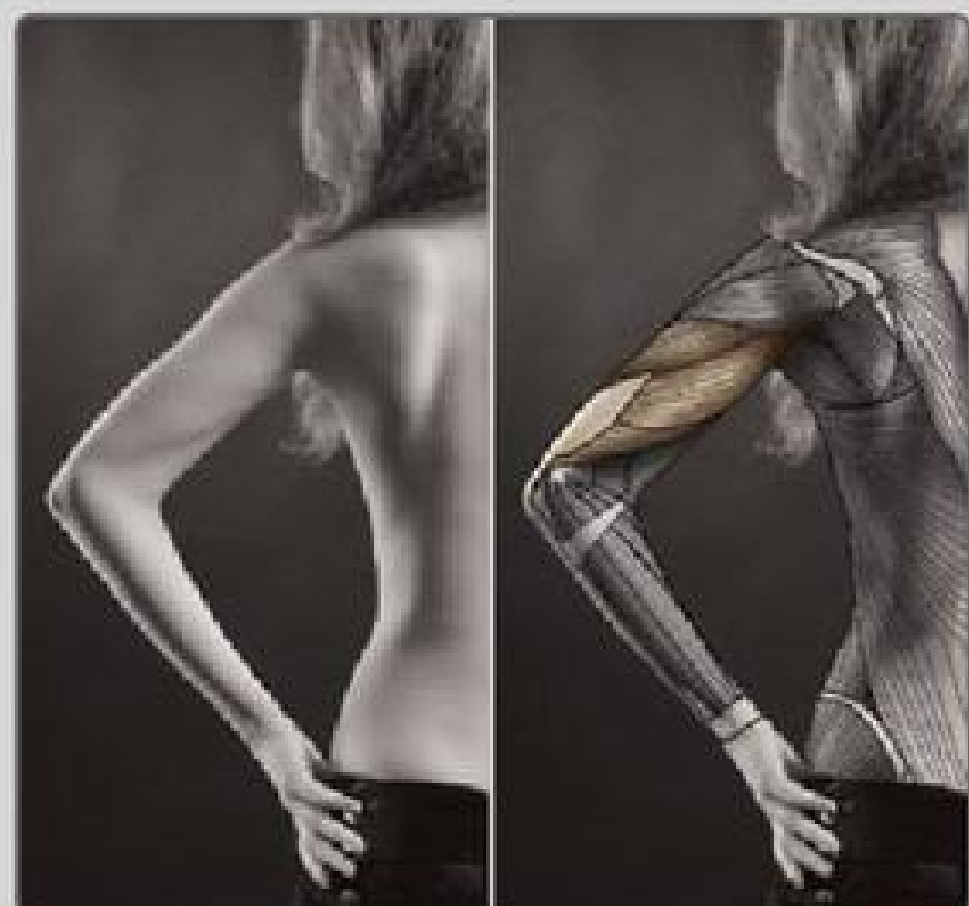

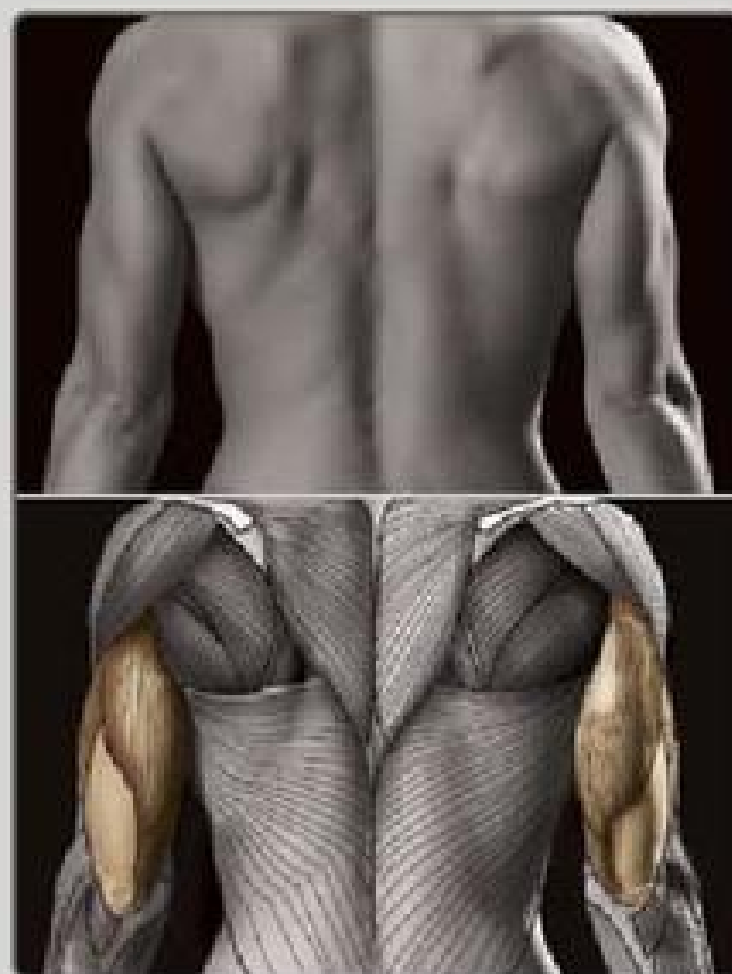

## BRACHIALIS AND CORACOBRACHIALIS MUSCLES



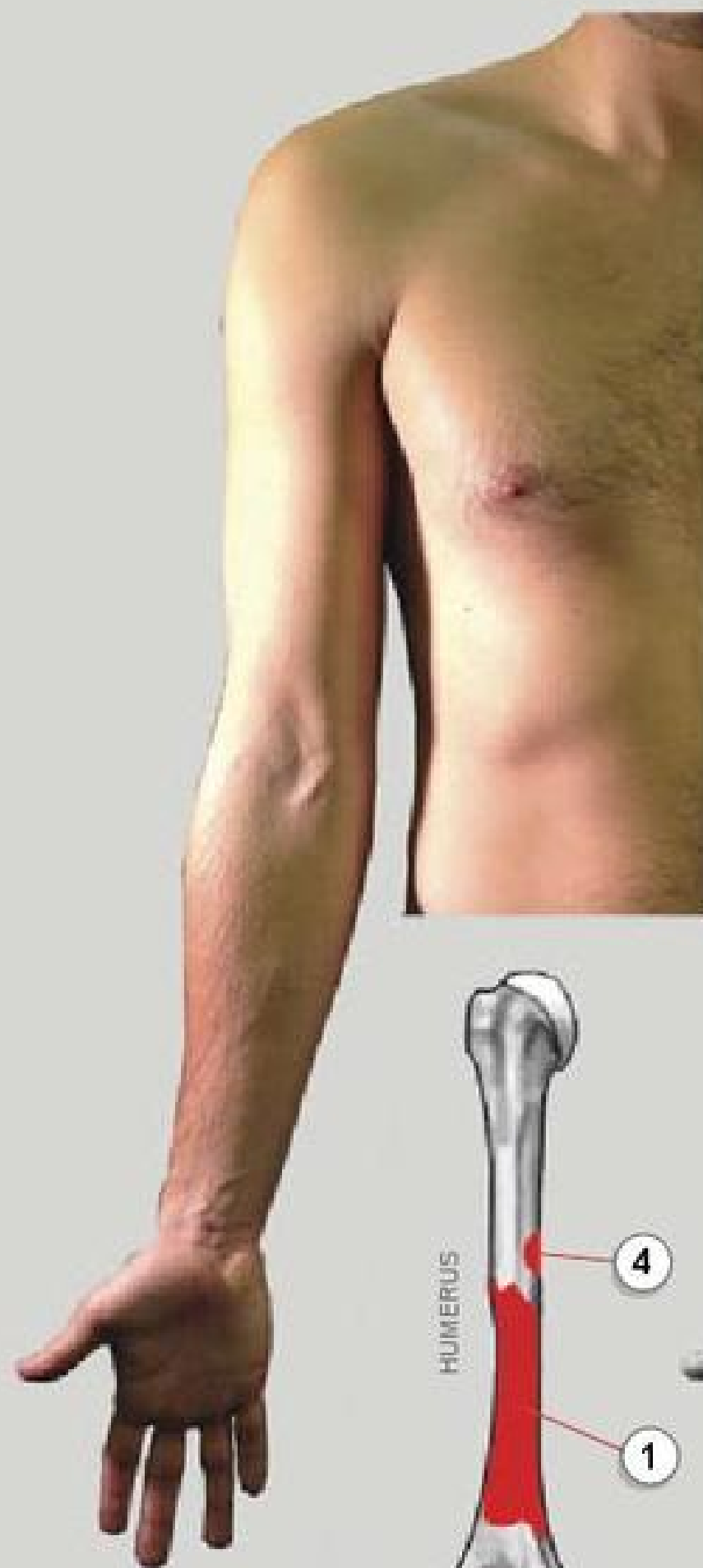

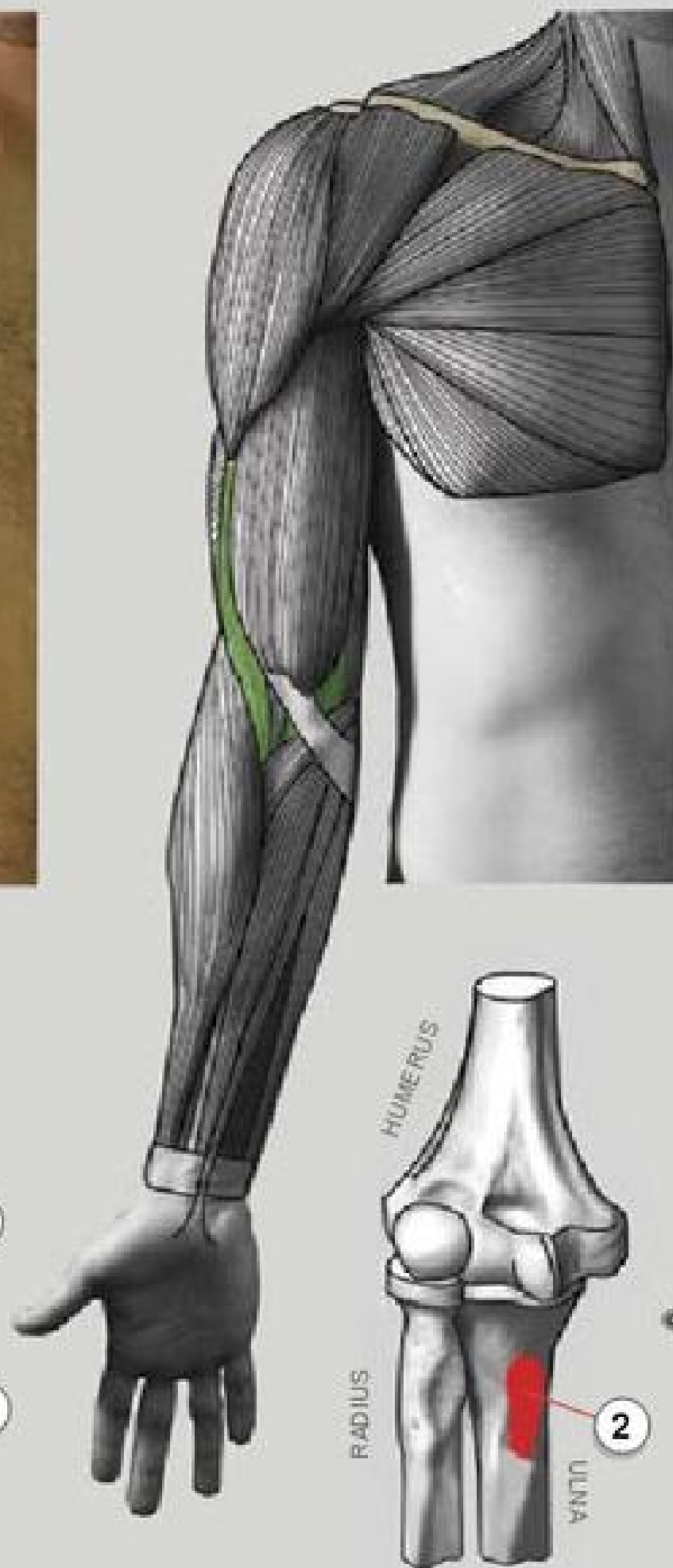

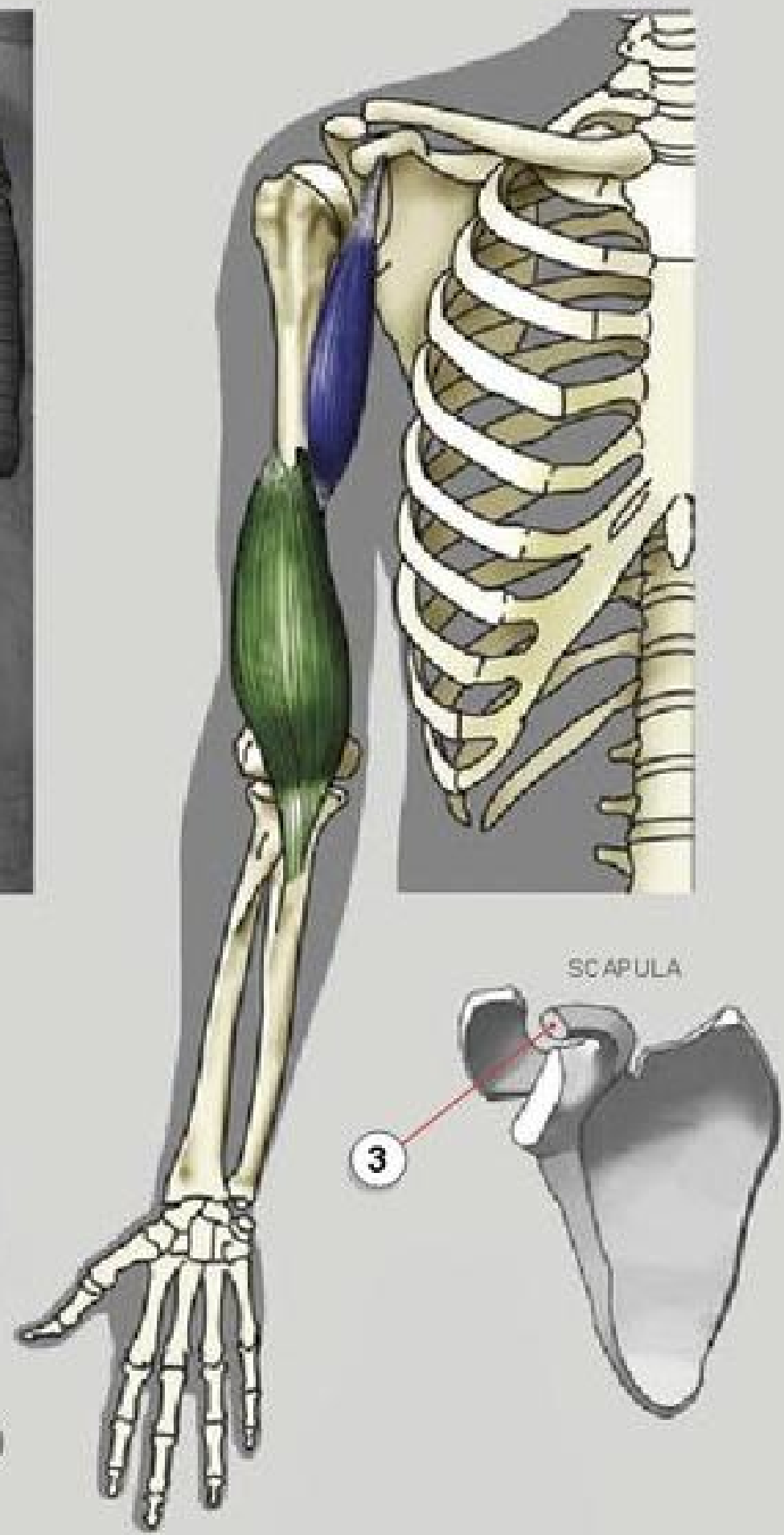

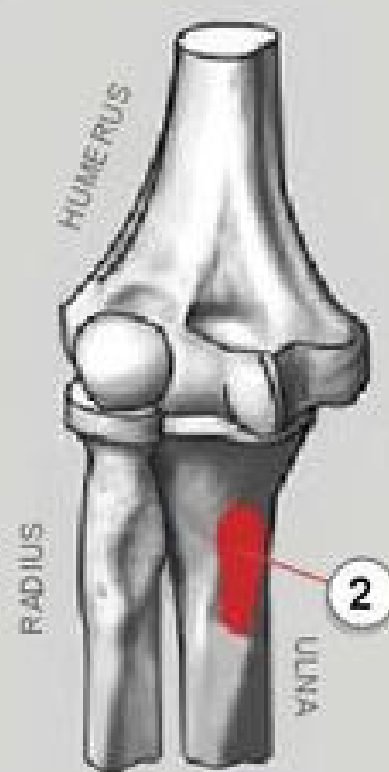

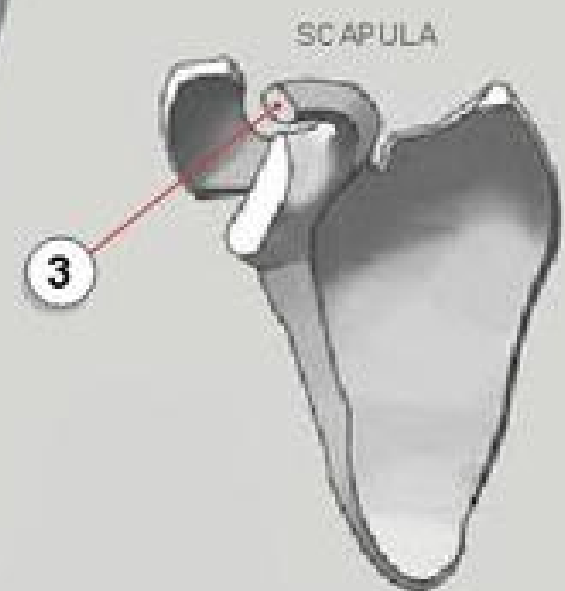

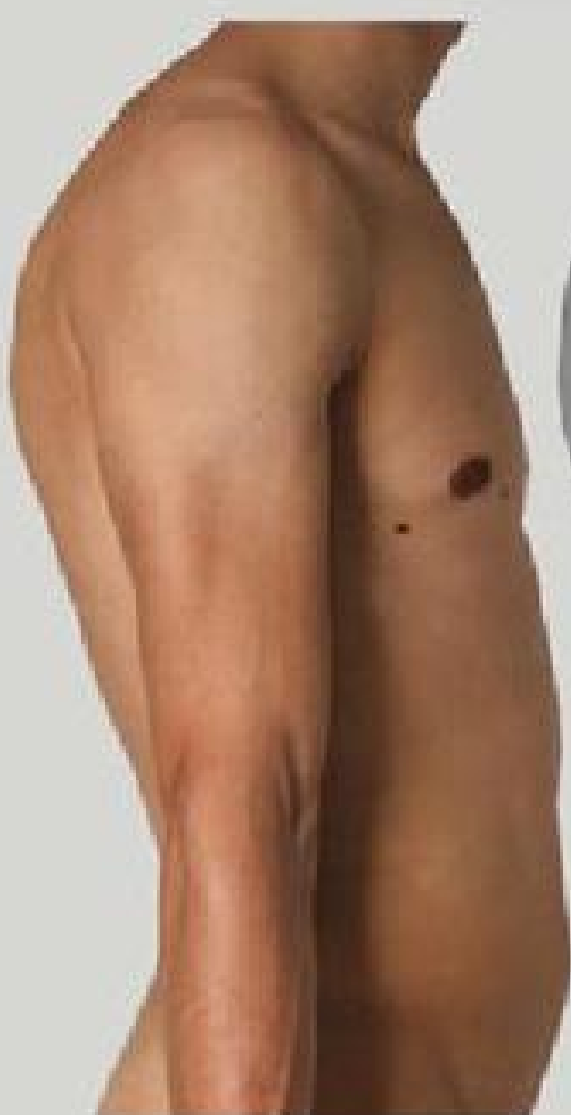

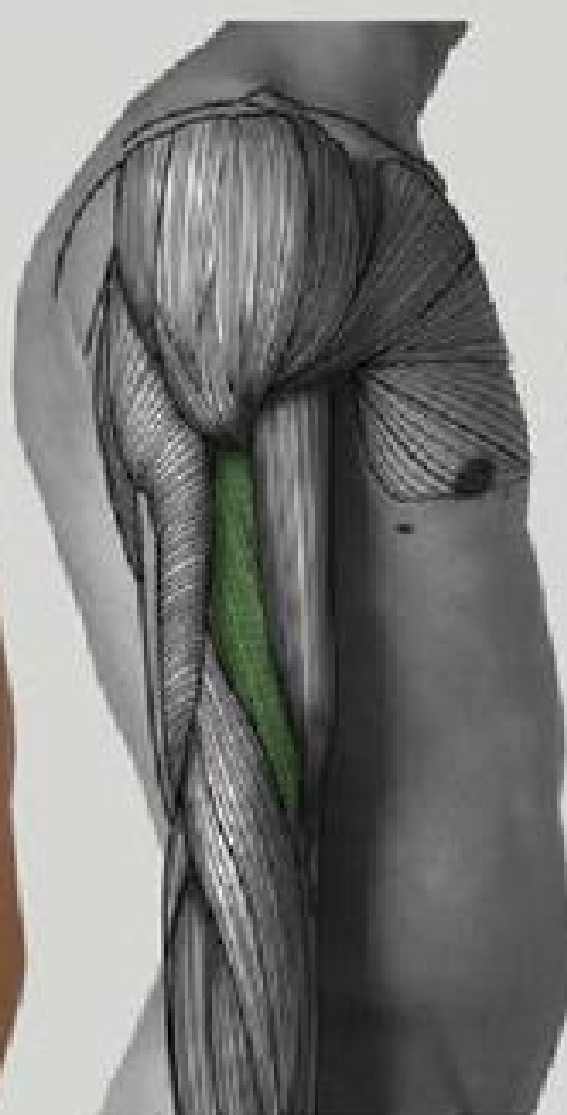

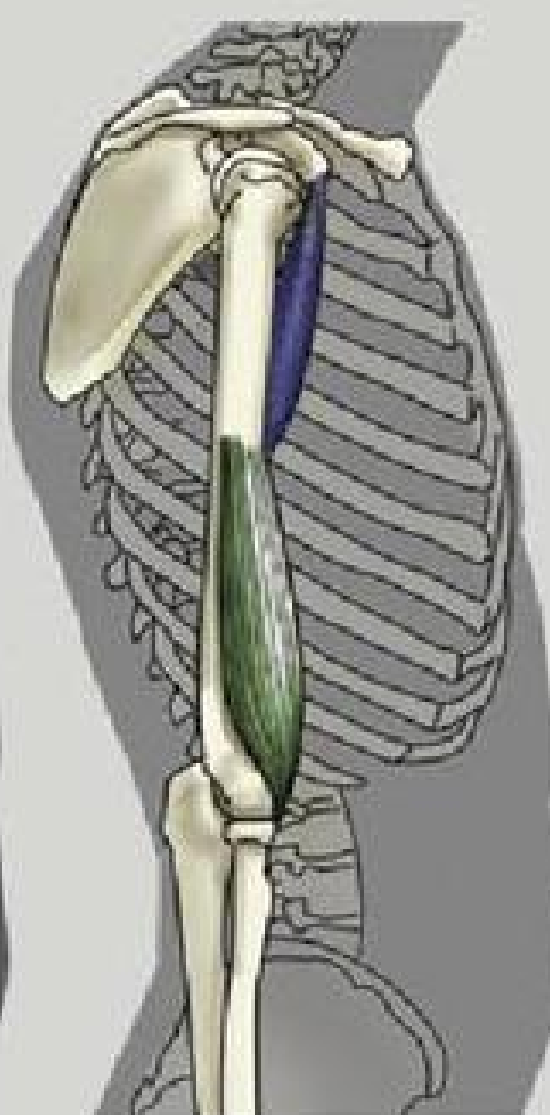

### BRACHIALIS

#### ACTION:

FLEXION AT ELBOW JOINT

#### ORIGIN:

1 ANTERIOR SURFACE OF THE HUMERUS

#### INSERTION:

2 CORONOID PROCESS AND THE TUBEROSITY OF THE ULNA

### CORACOBRACHIALIS

#### ACTION:

ADDUCTS HUMERUS, FLEXES THE ARM AT GLENOHUMERAL JOINT

#### ORIGIN:

3 CORACOID PROCESS OF SCAPULA

#### INSERTION:

4 MEDIAL HUMERUS

## BRACHIALIS AND CORACOBrachialis MUSCLES



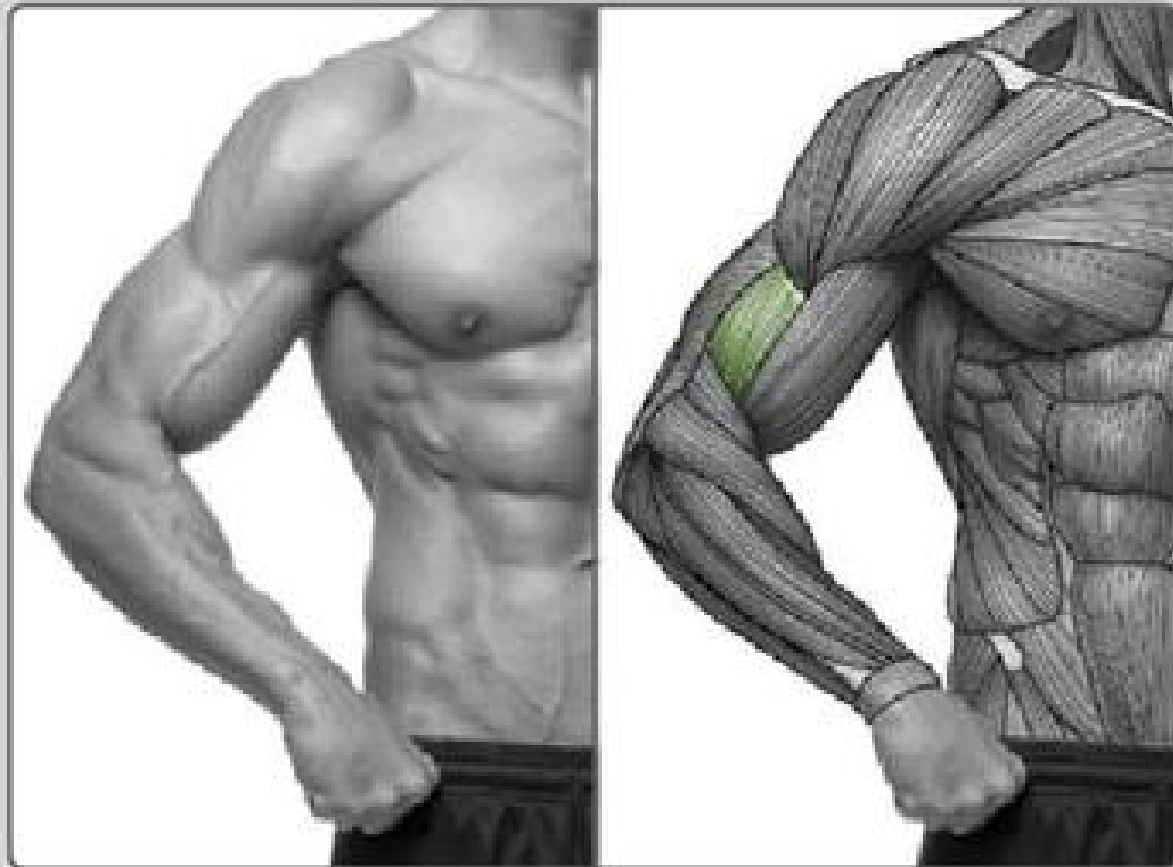

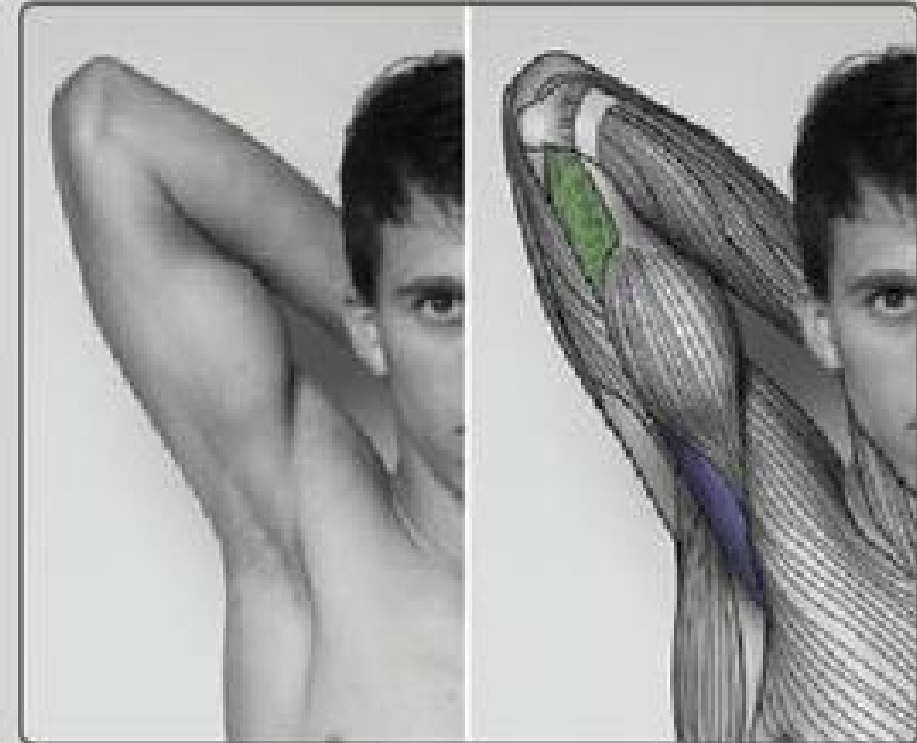

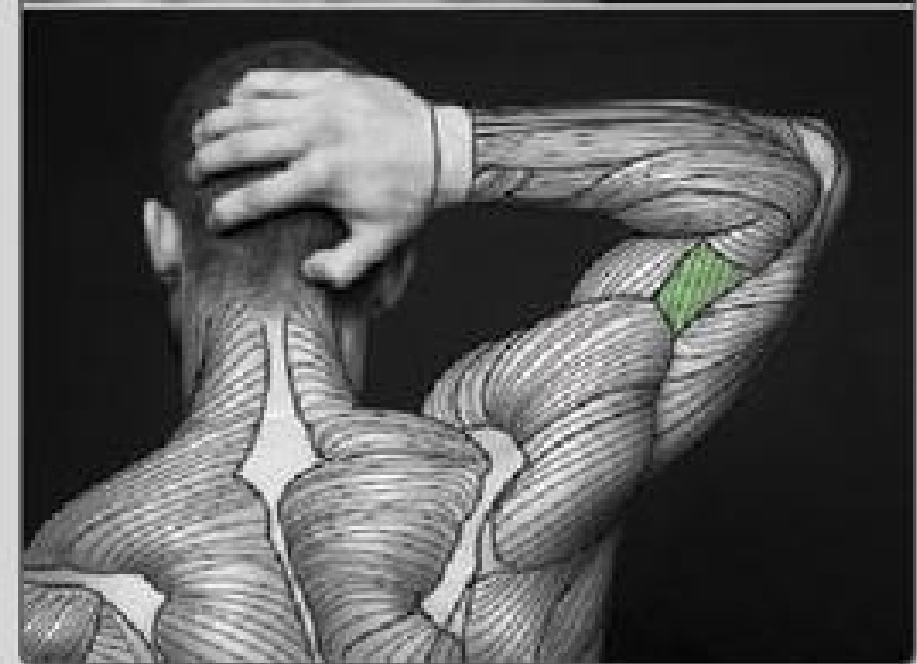

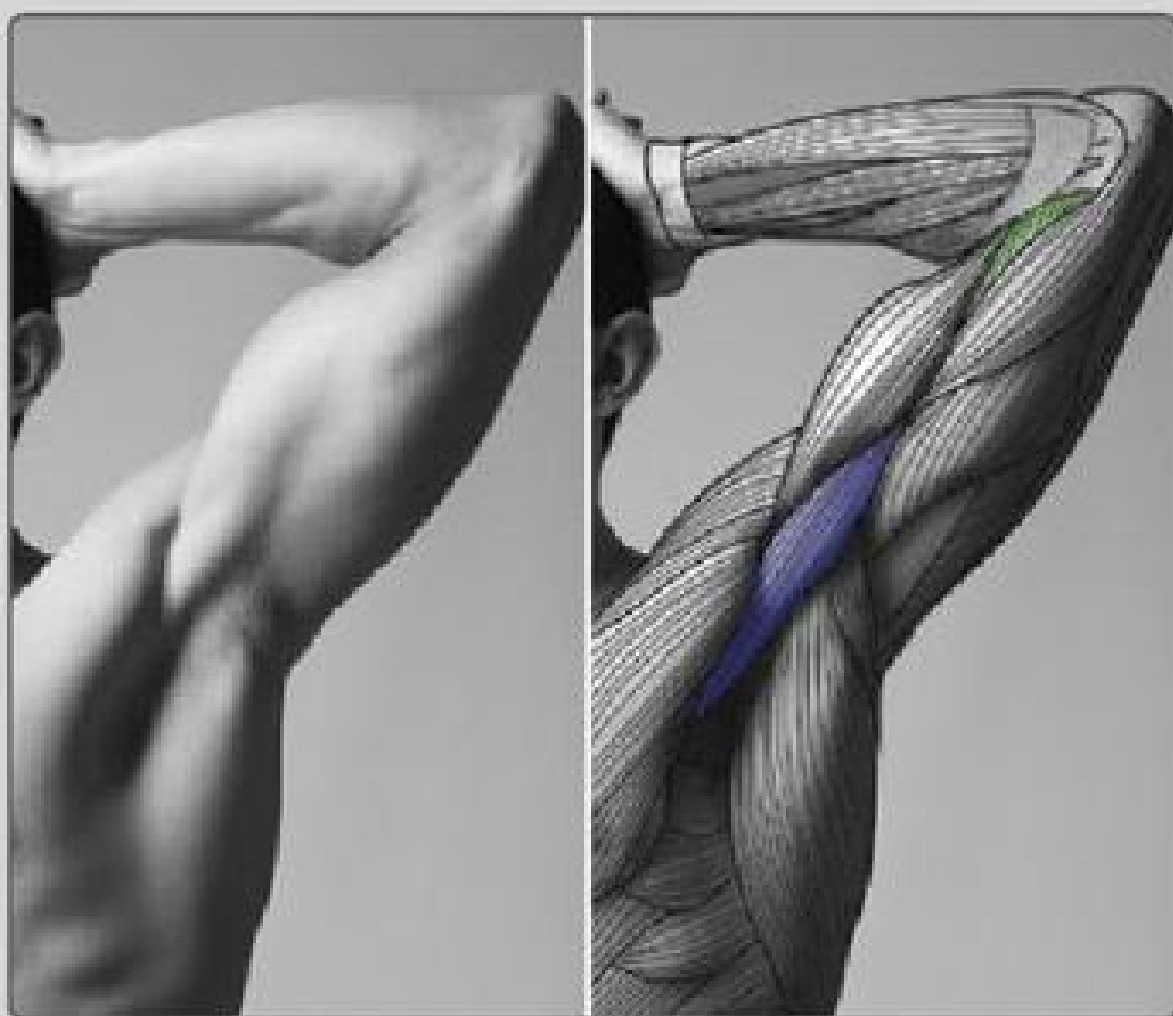

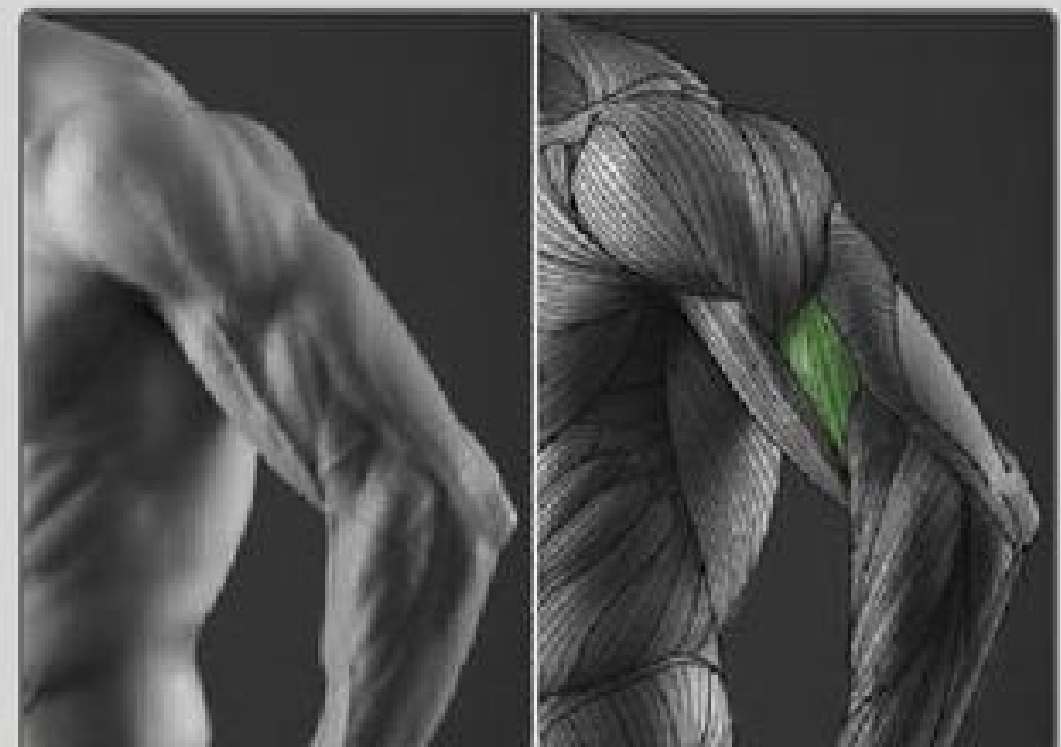

## BRACHIORADIALIS AND EXTENSOR CARPI RADIALIS LONGUS



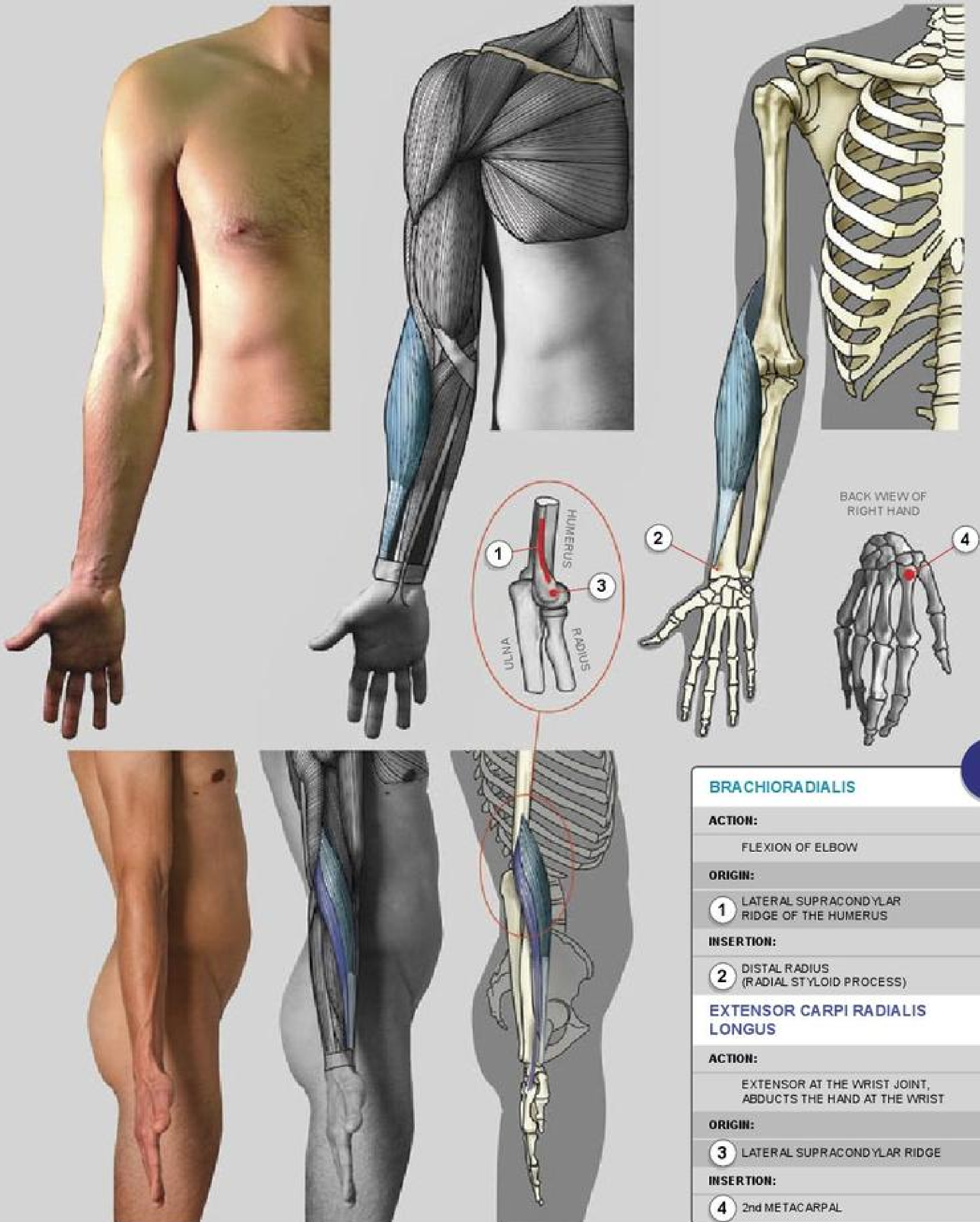

### BRACHIORADIALIS

#### ACTION:

FLEXION OF ELBOW

#### ORIGIN:

1 LATERAL SUPRACONDYLAR RIDGE OF THE HUMERUS

#### INSERTION:

2 DISTAL RADIUS (RADIAL STYLOID PROCESS)

### EXTENSOR CARPI RADIALIS LONGUS

#### ACTION:

EXTENSOR AT THE WRIST JOINT, ABDUCTS THE HAND AT THE WRIST

#### ORIGIN:

3 LATERAL SUPRACONDYLAR RIDGE

#### INSERTION:

4 2nd METACARPAL

## BRACHIORADIALIS AND EXTENSOR CARPI RADIALIS LONGUS





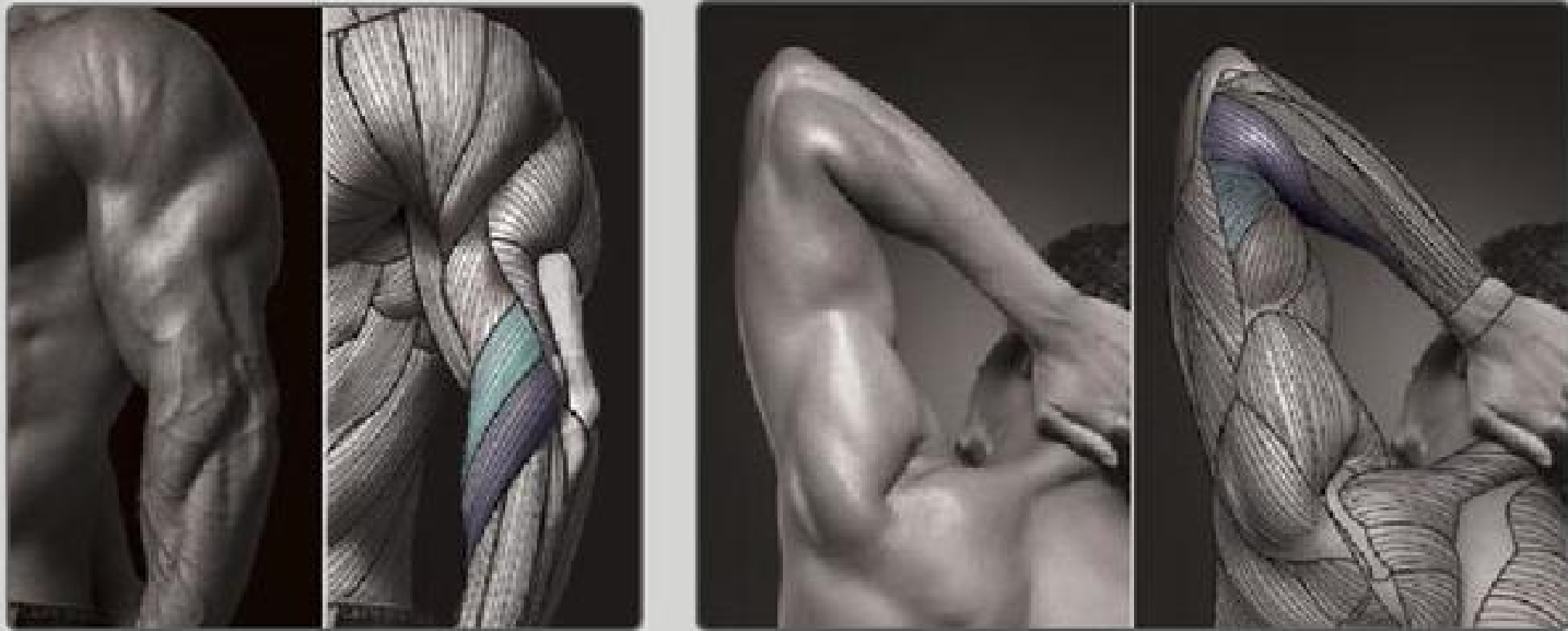

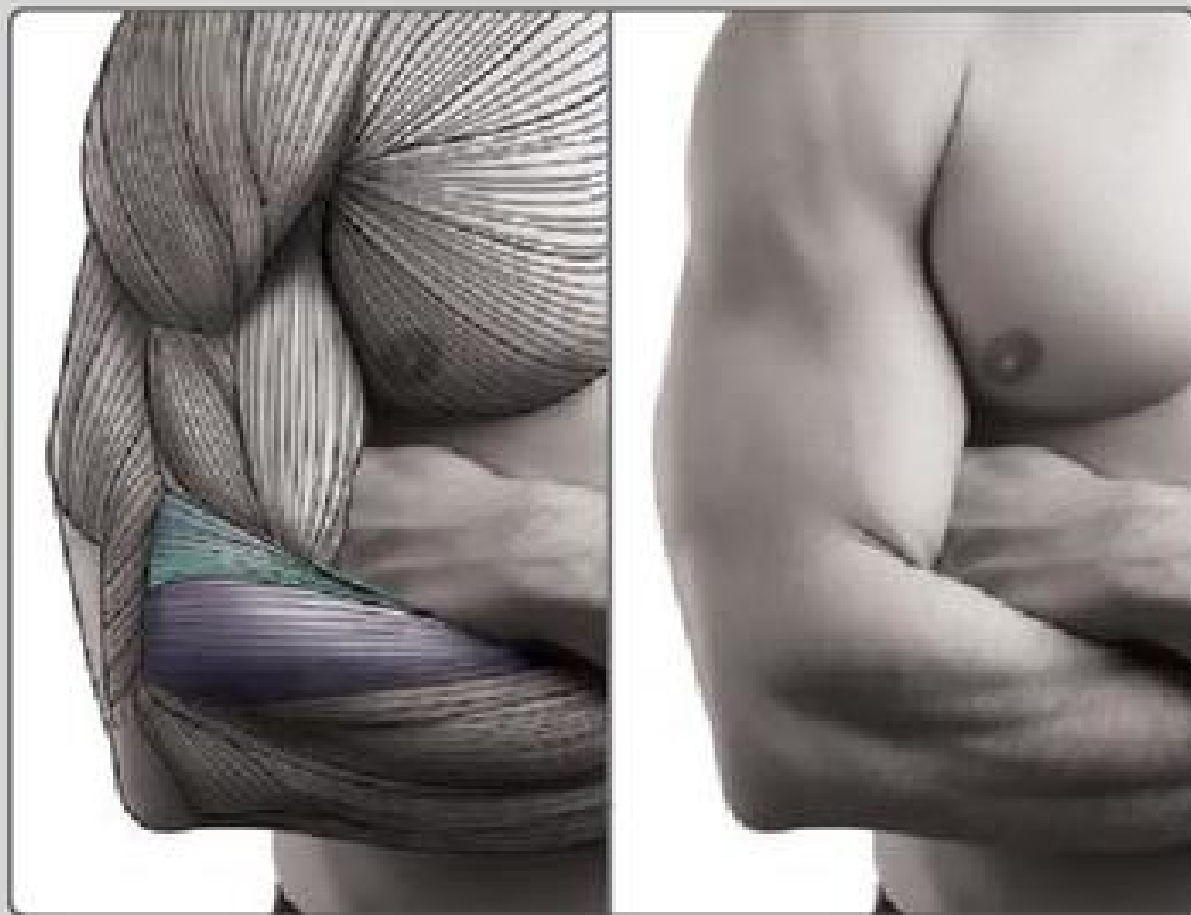

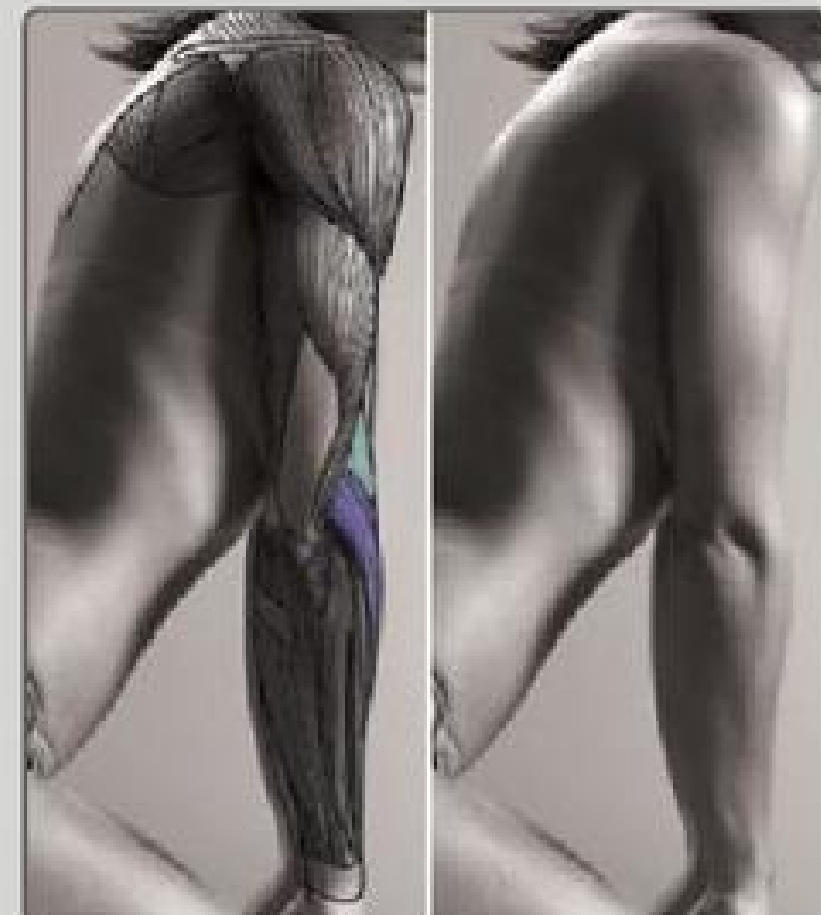

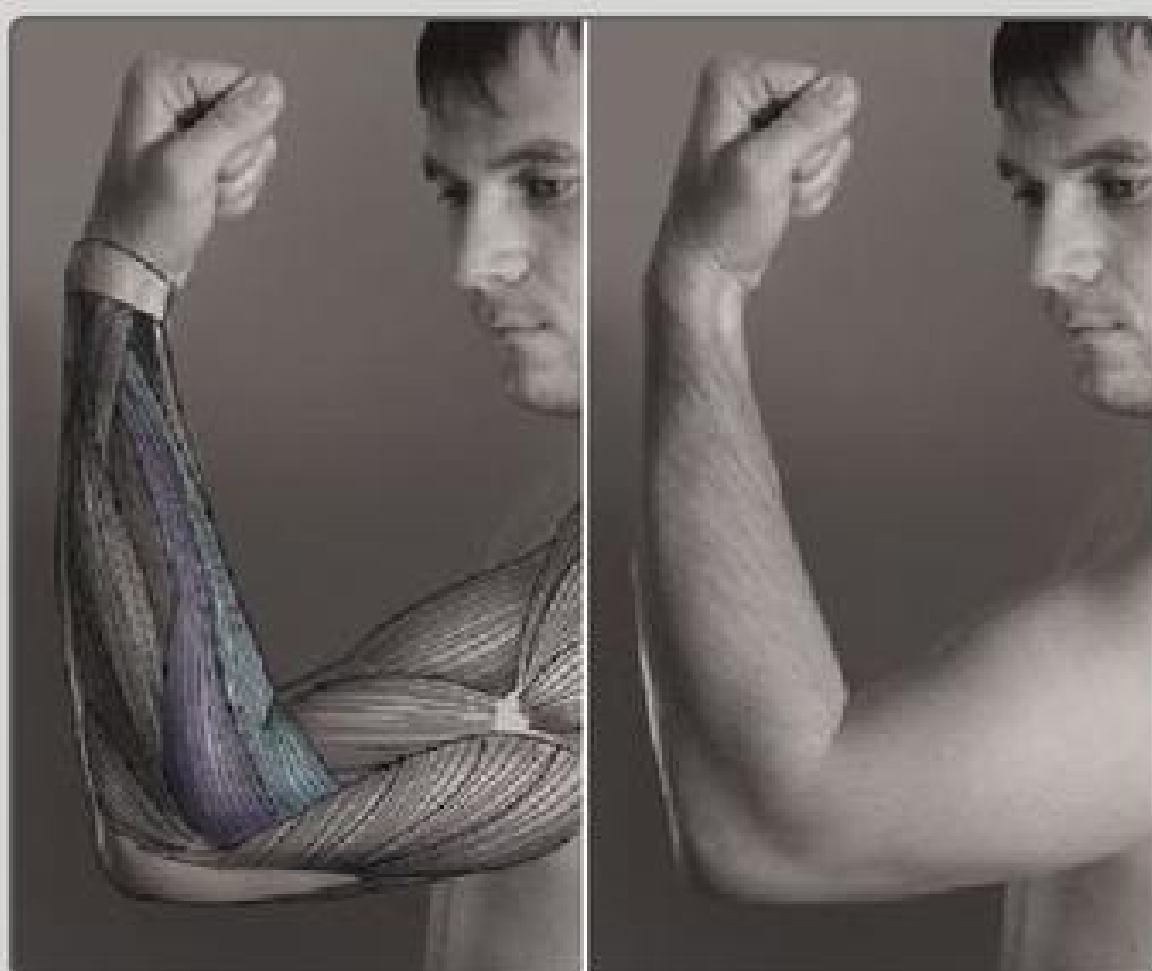

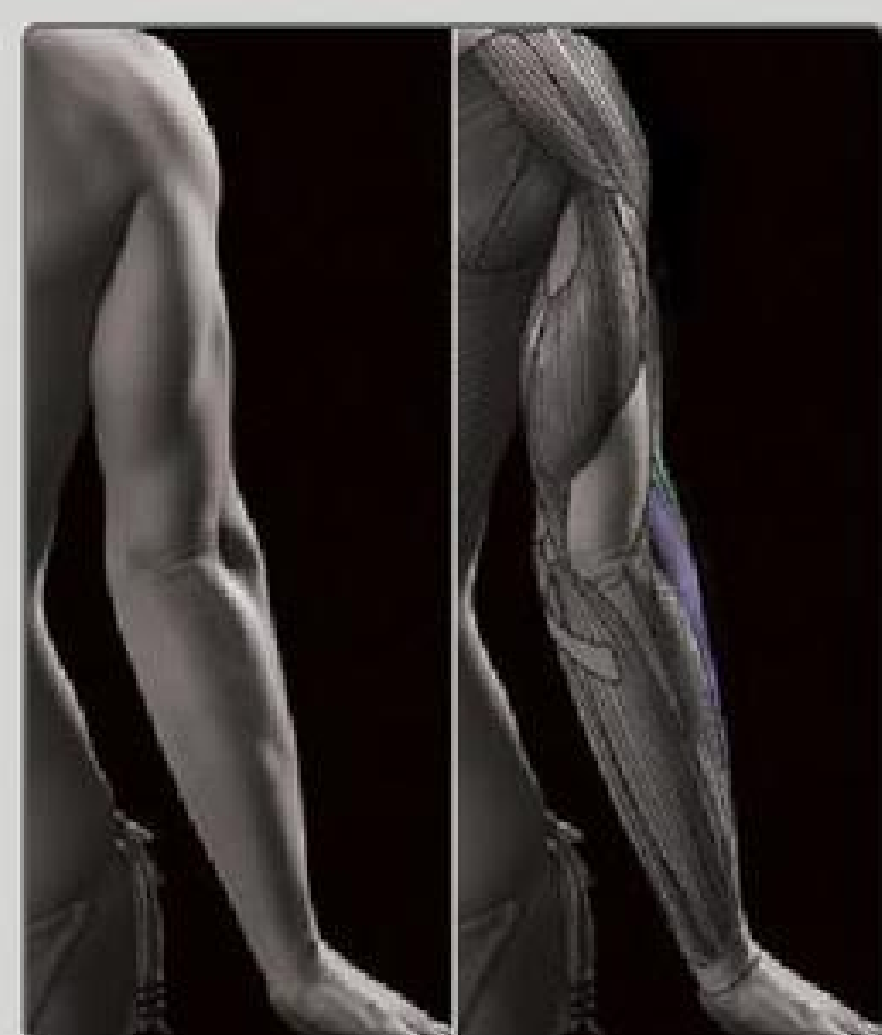

# **ANCONEUS, EXTENSOR CARPI ULNARIS, EXTENSOR DIGITI MINIMI AND EXTENSOR DIGITORUM MUSCLES**



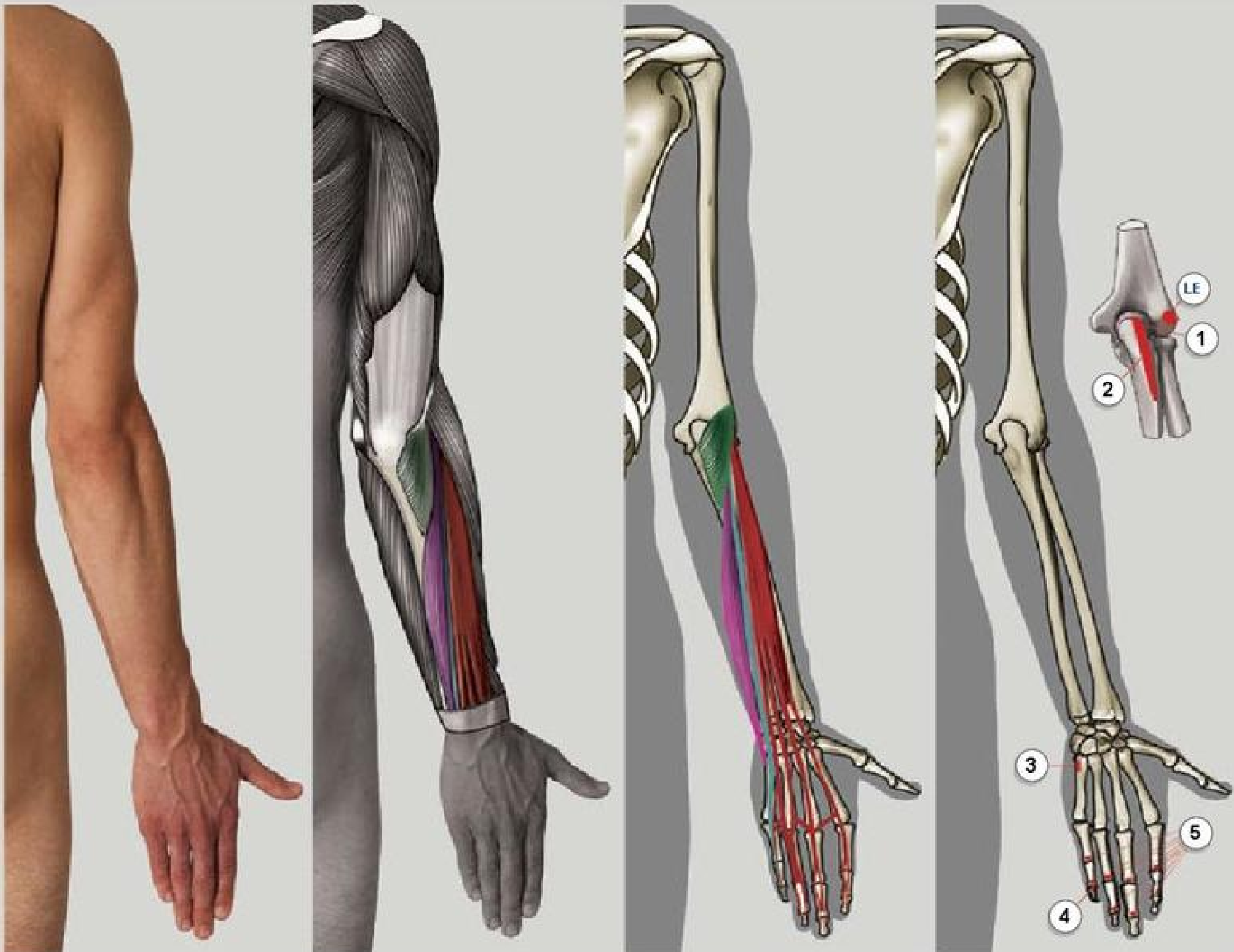

## **ANCONEUS**

### **ACTION:**

STABILIZES THE ELBOW

### **ORIGIN:**

**LE** LATERAL EPICONDYLE OF THE HUMERUS

### **INSERTION:**

- 1** LATERAL SURFACE OF THE OLECRANON PROCESS
- 2** SUPERIOR PART OF THE POSTERIOR ULNADISTALLY

## **EXTENSOR CARPI ULNARIS**

### **ACTION:**

EXTENDS AND ADDUCTS THE WRIST

### **ORIGIN:**

**LE** LATERAL EPICONDYLE OF THE HUMERUS, ULNA

### **INSERTION:**

- 3** 5th METACARPAL

## **EXTENSOR DIGITI MINIMI**

### **ACTION:**

EXTENDS THE WRIST AND THE LITTLE FINGER AT ALL JOINTS

### **ORIGIN:**

**LE** LATERAL EPICONDYLE OF THE HUMERUS

### **INSERTION:**

- 4** AT THE EXTENSOR EXPANSION ON PROXIMAL PHALANX OF THE LITTLE FINGER

## **EXTENSOR DIGITORUM**

### **ACTION:**

EXTENDS HAND, WRIST AND FINGERS

### **ORIGIN:**

**LE** LATERAL EPICONDYLE OF THE HUMERUS

### **INSERTION:**

- 5** EXTENSOR EXPANSION OF MIDDLE AND DISTAL PHALANGES OF THE 2nd, 3rd, 4th AND 5th FINGERS

## SUPINATION AND PRONATION



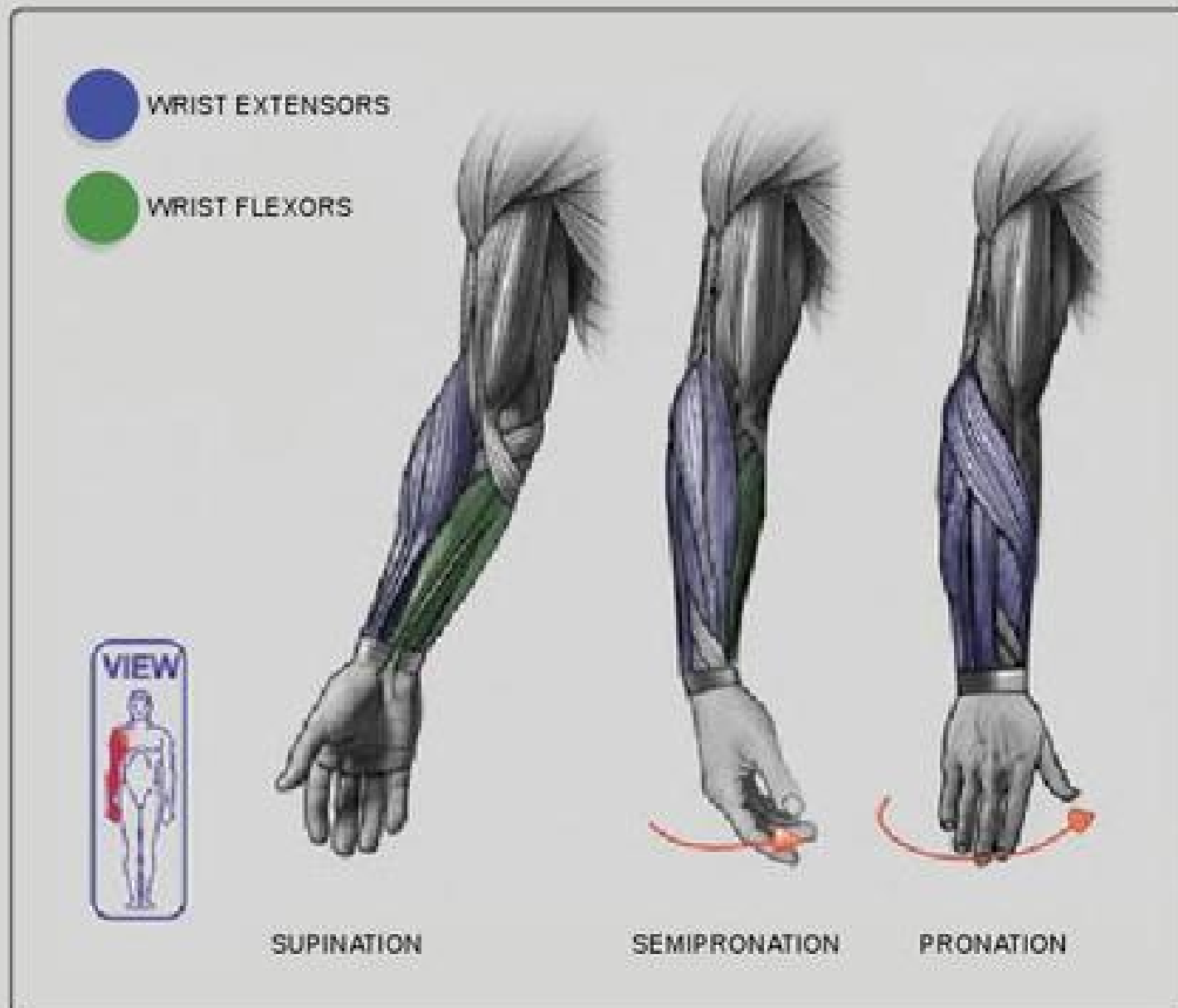

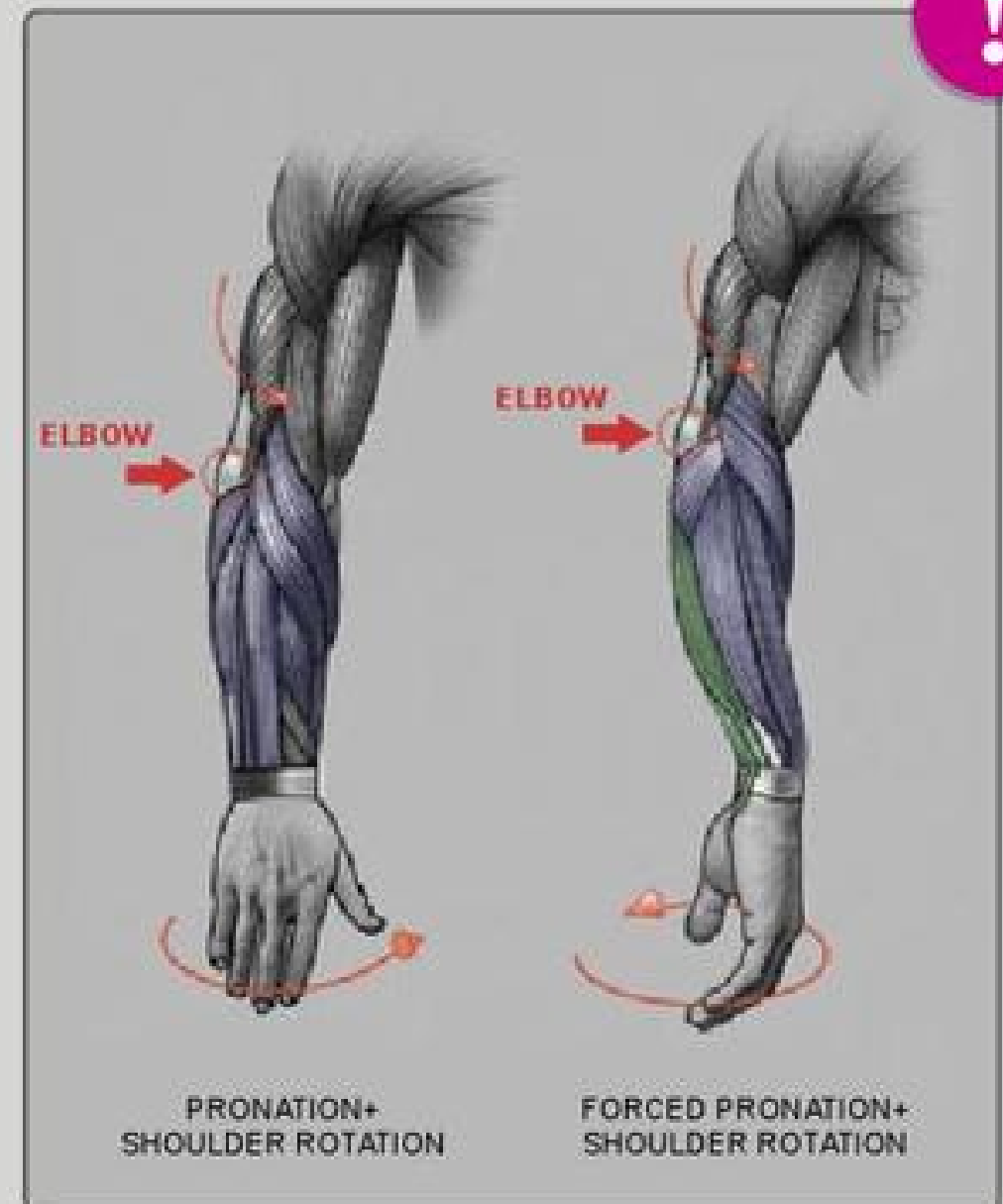

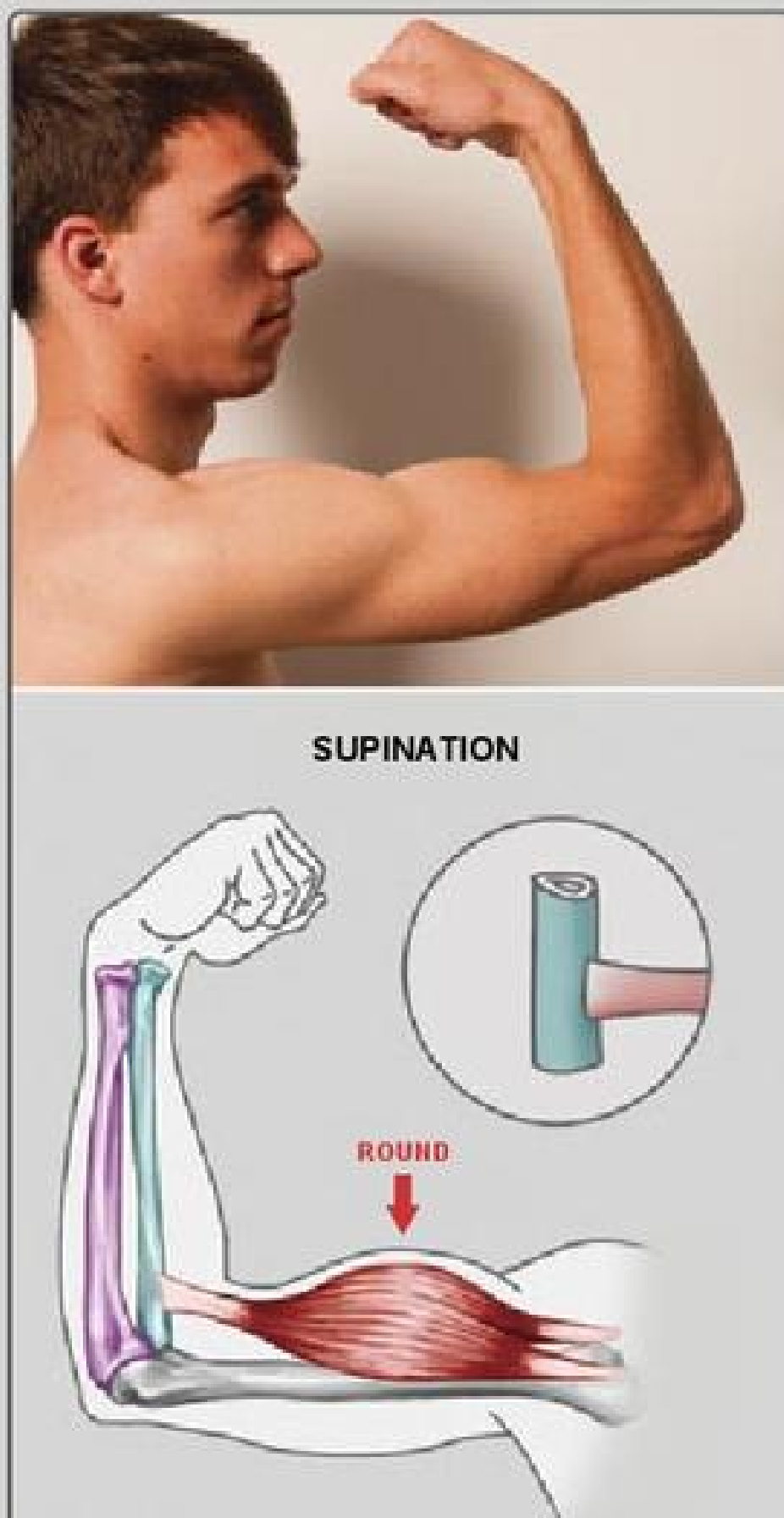

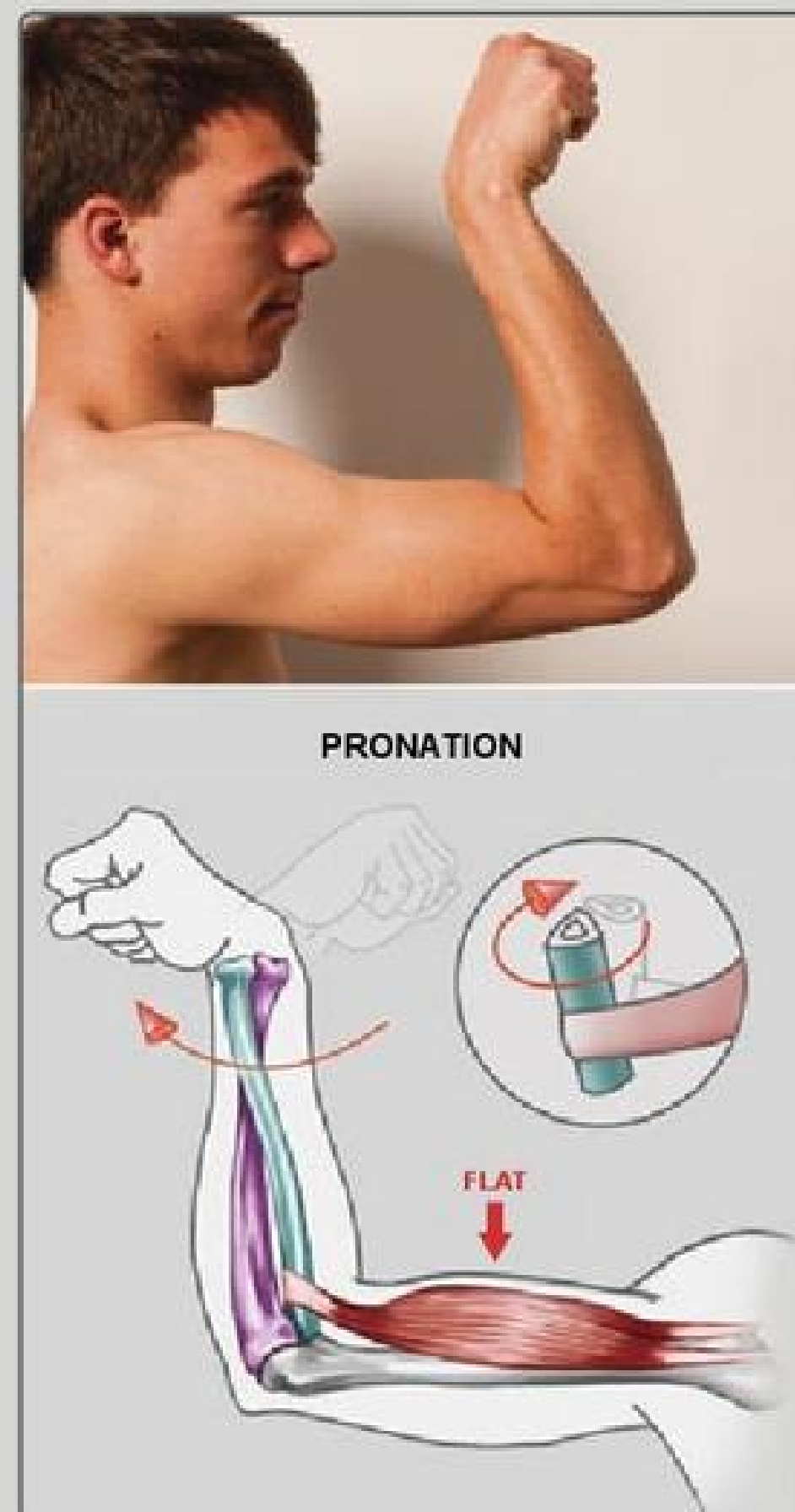

## FLEXOR MUSCLES



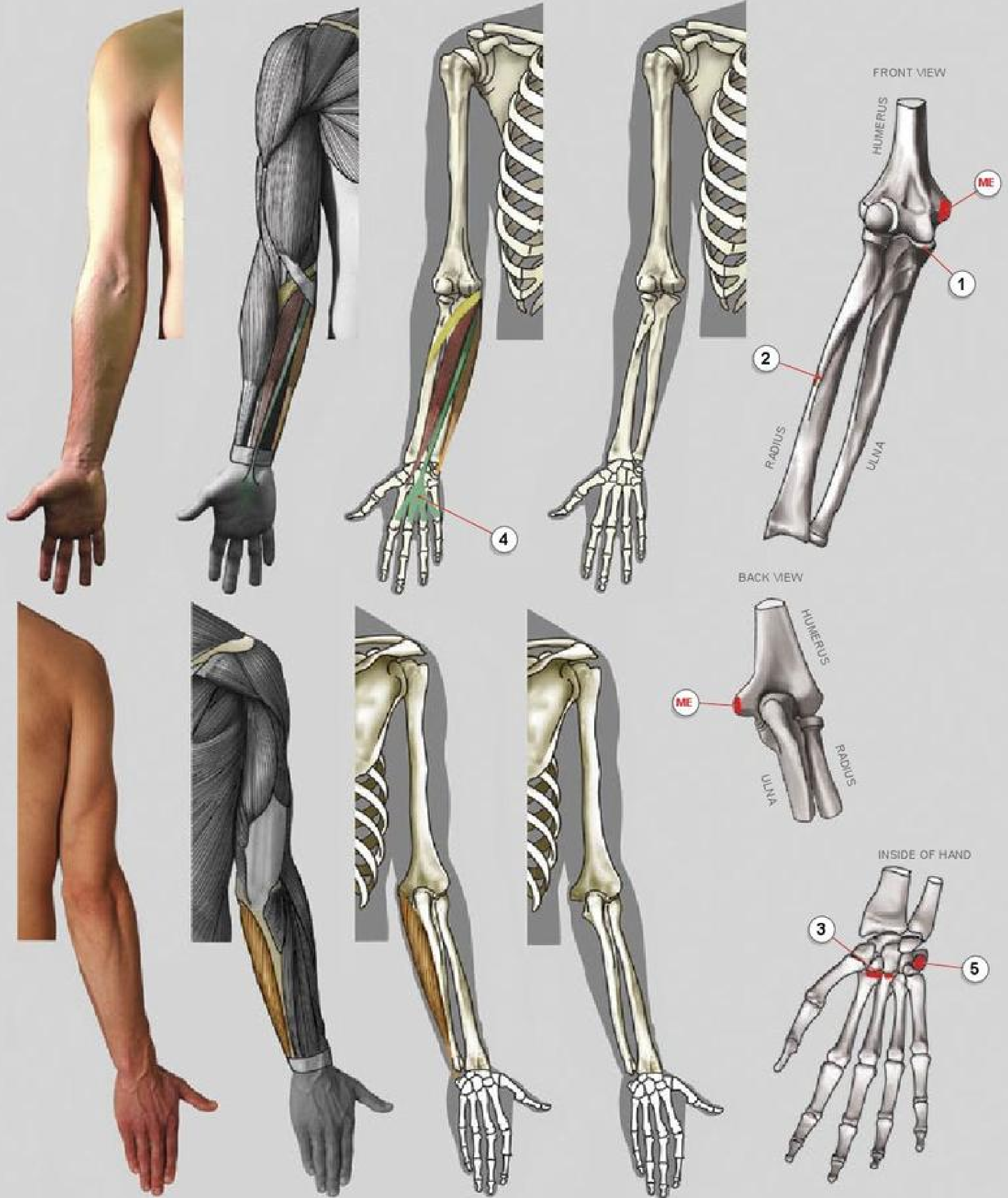

## FLEXOR MUSCLES (FROM INNER SIDE)



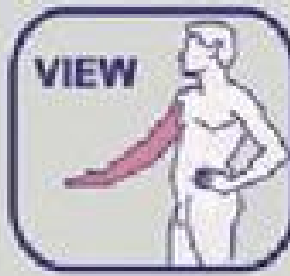

ALL FLEXORS ARISE FROM THE **MEDIAL EPICONDYLE OF THE HUMERUS** (ME).



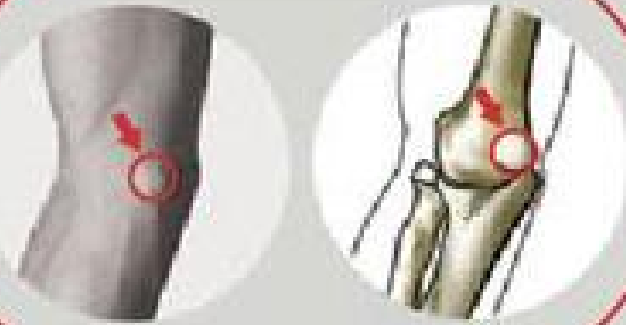

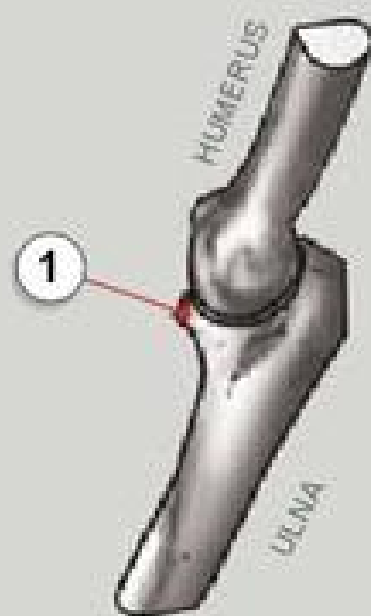

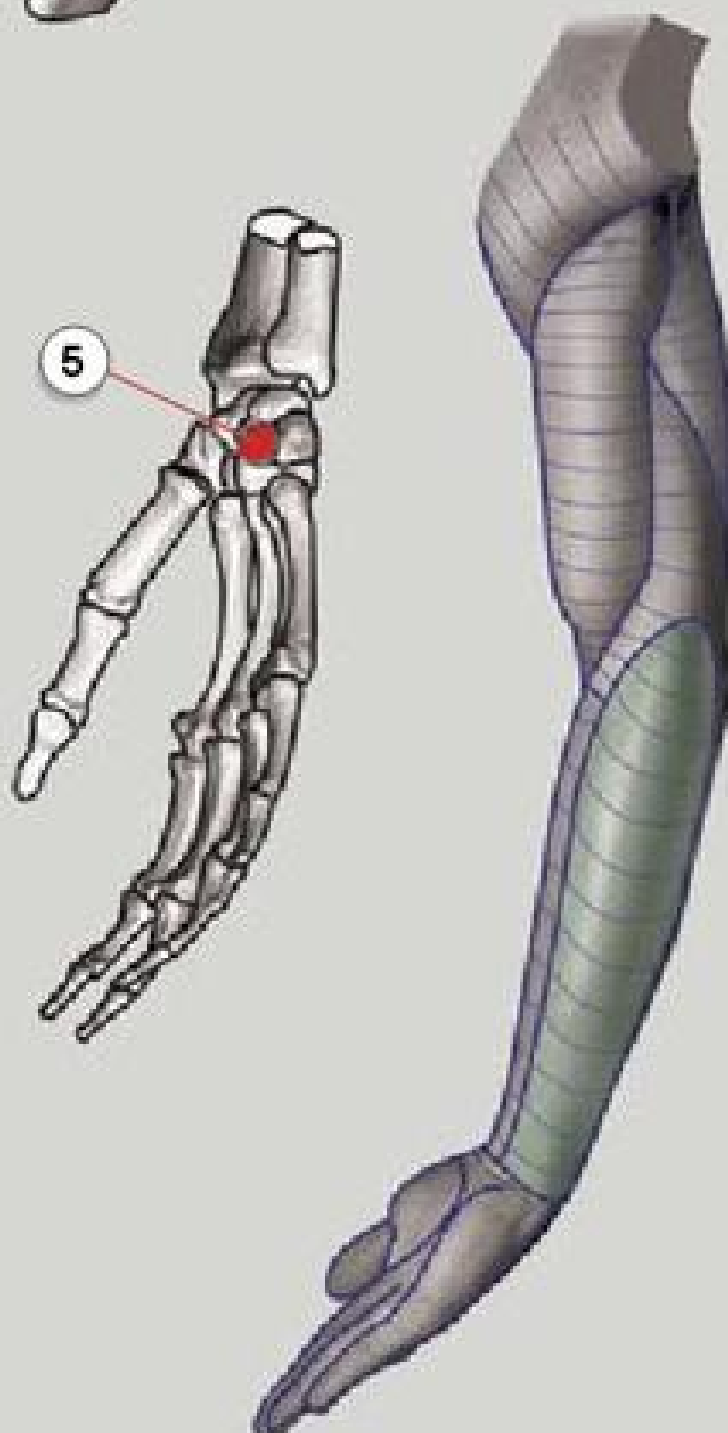

### PRONATOR TERES

#### ACTION:

PRONATION OF FOREARM, FLEXES ELBOW

#### ORIGIN:

- ME** MEDIAL EPICONDYLE OF HUMERUS (COMMON FLEXOR TENDON)
- 1** ULNAR HEAD: CORONOID PROCESS OF ULNA

#### INSERTION:

- 2** MIDDLE OF THE LATERAL SURFACE OF THE RADIUS

### FLEXOR CARPI RADIALIS

#### ACTION:

FLEXION AND ABDUCTION AT WRIST

#### ORIGIN:

- ME** MEDIAL EPICONDYLE OF HUMERUS (COMMON FLEXOR TENDON)

#### INSERTION:

- 3** BASE OF SECOND AND THIRD METACARPAL BONES

### PALMARIS LONGUS

#### ACTION:

WRIST FLEXOR

#### ORIGIN:

- ME** MEDIAL EPICONDYLE OF HUMERUS (COMMON FLEXOR TENDON)

#### INSERTION:

- 4** PALMAR APONEUROSIS

### FLEXOR CARPI ULNARIS

#### ACTION:

FLEXION AND ABDUCTION AT WRIST

#### ORIGIN:

- ME** MEDIAL EPICONDYLE OF HUMERUS (COMMON FLEXOR TENDON)

#### INSERTION:

- 5** PISIFORM



## FLEXOR MUSCLES



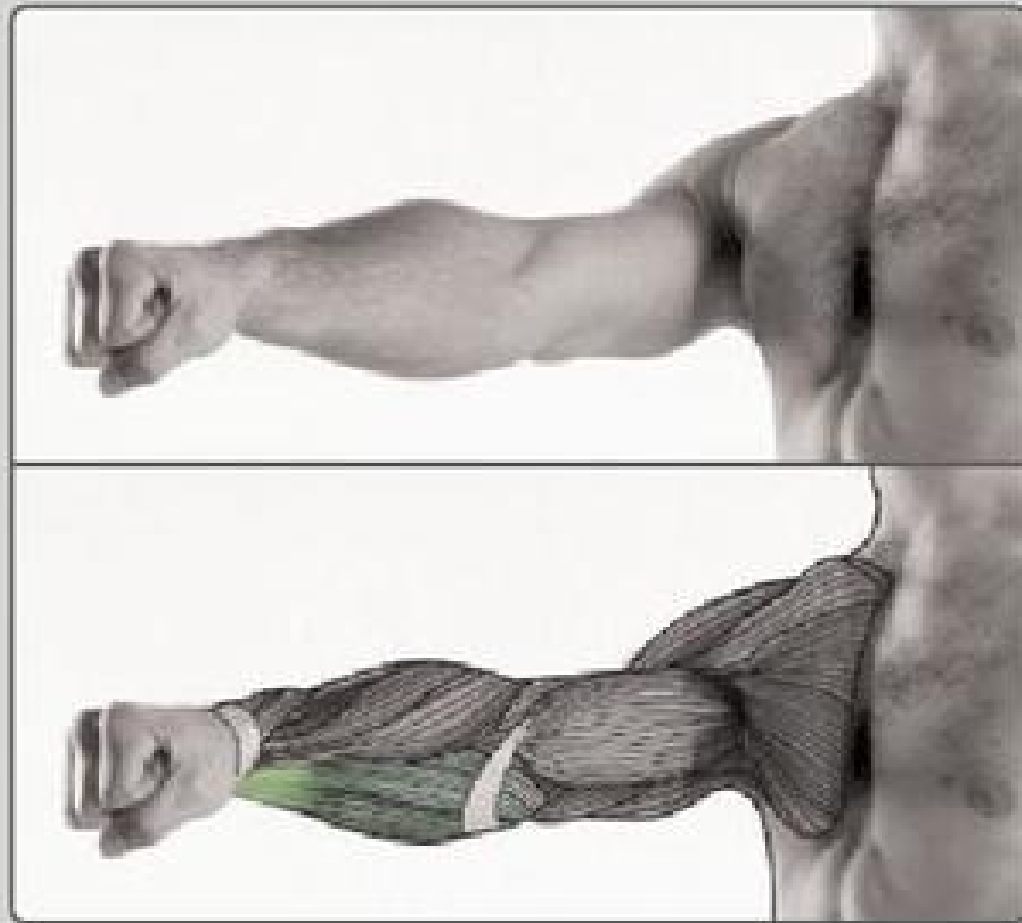

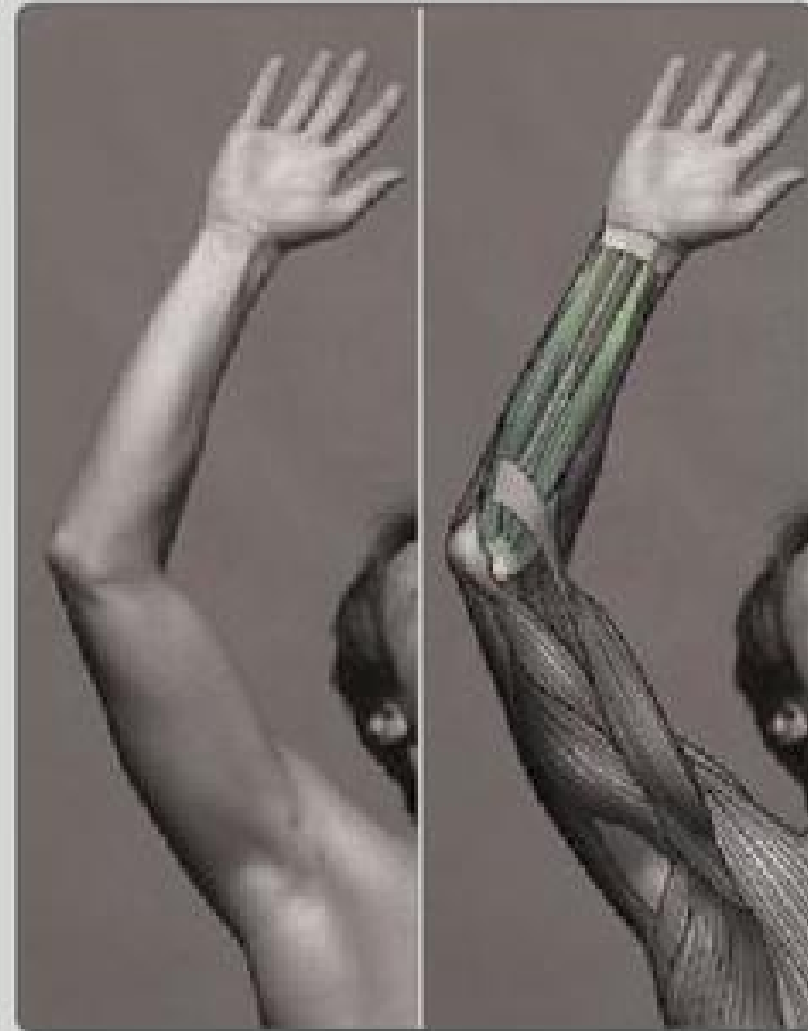

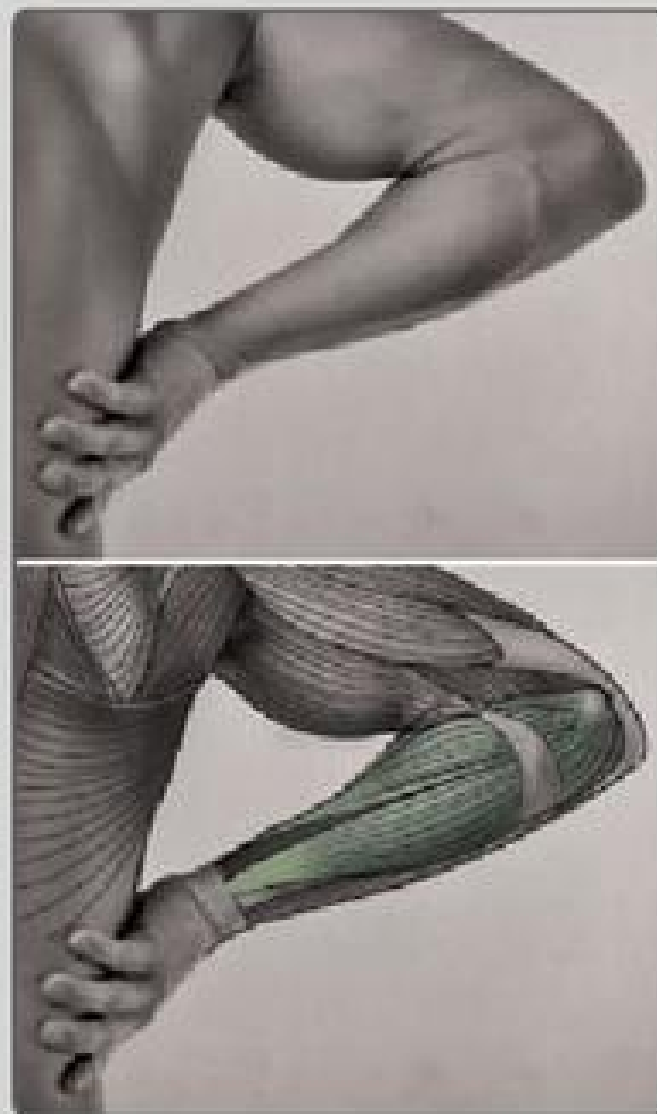

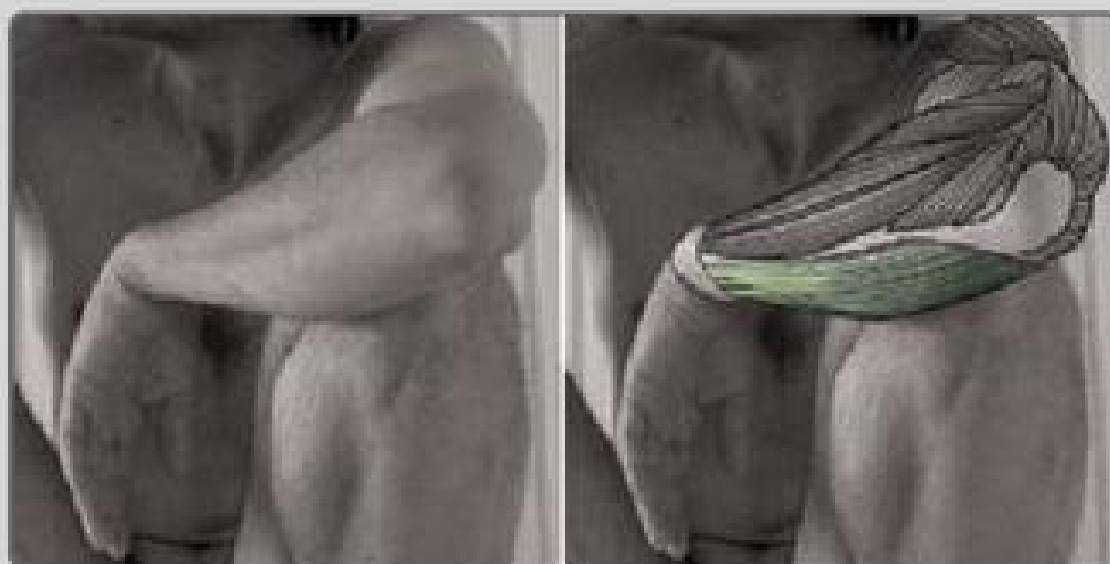

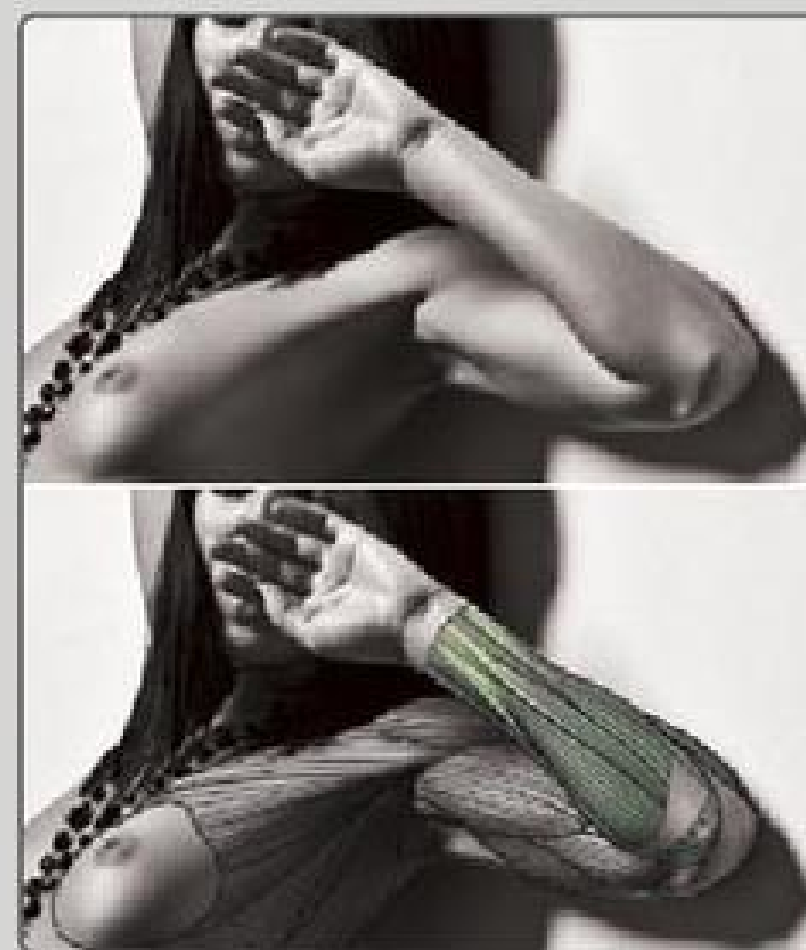

## ABDUCTOR POLLICIS LONGUS AND EXTENSOR POLLICIS BREVIS MUSCLES



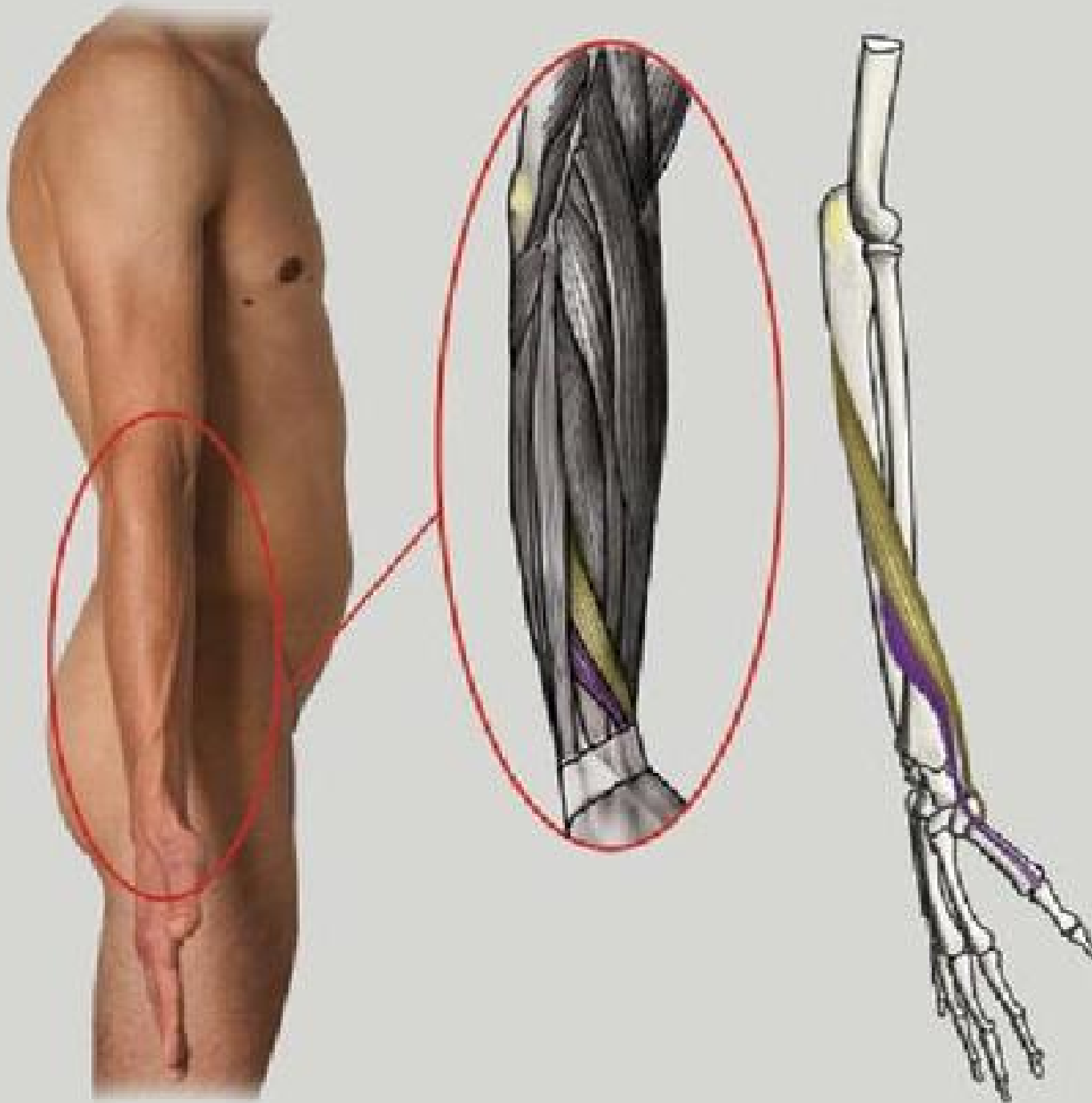

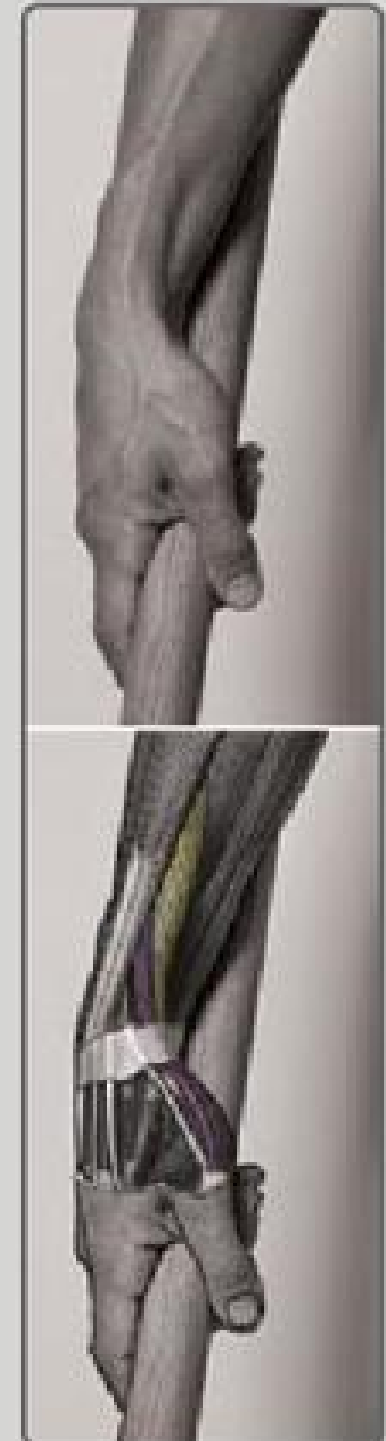

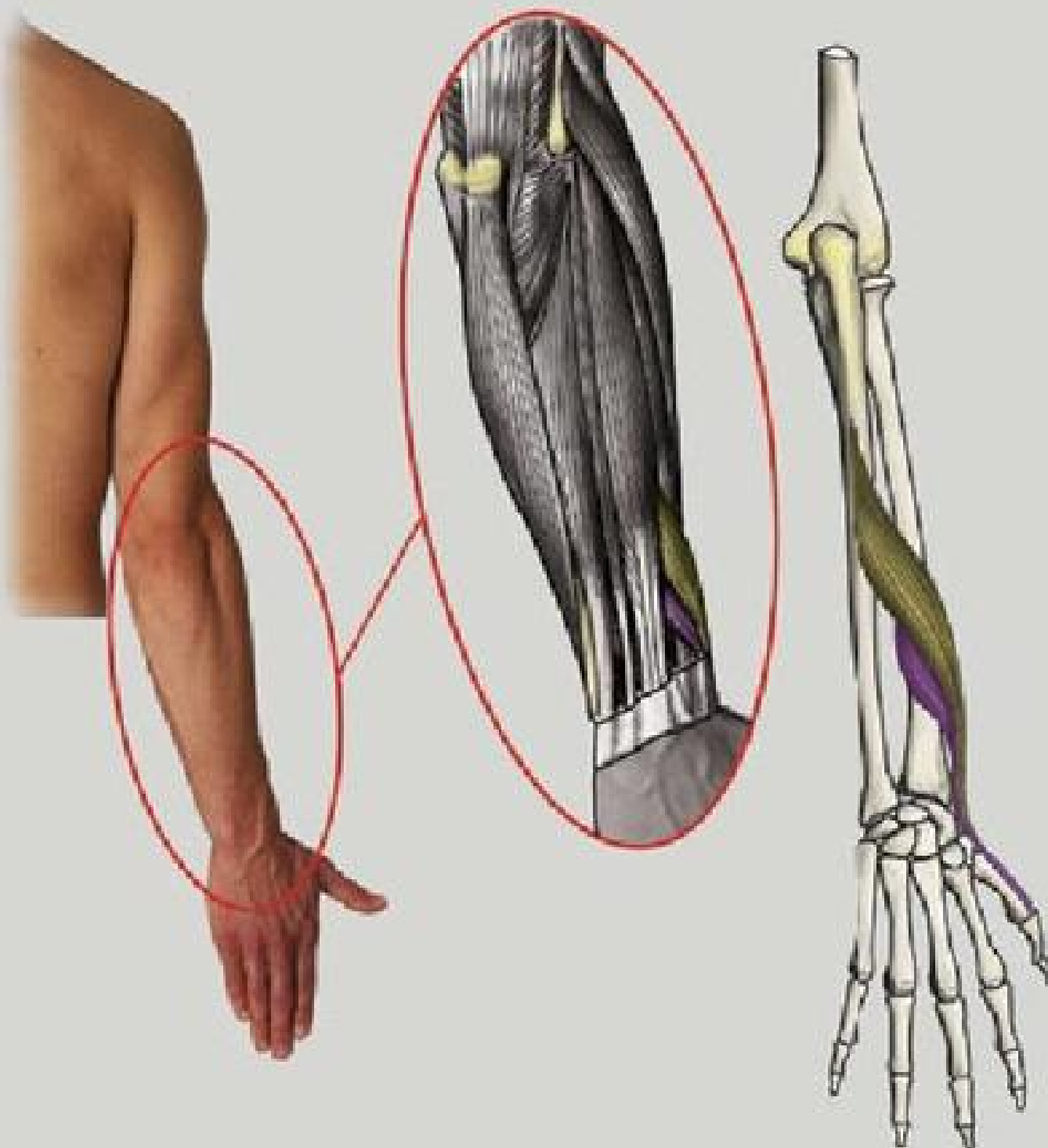

### ABDUCTOR POLLICIS LONGUS

#### ACTION:

ABDUCTION, EXTENSION OF THUMB

#### ORIGIN:

ULNA, RADIUS,  
INTEROSSEOUS MEMBRANE

#### INSERTION:

FIRST METACARPAL

### EXTENSOR POLLICIS BREVIS

#### ACTION:

EXTENSION OF THUMB AT  
METACARPOPHALANGEAL JOINT

#### ORIGIN:

RADIUS AND THE INTEROSSEOUS MEMBRANE

#### INSERTION:

THUMB, PROXIMAL PHALANX

## THE BODY OF THE ULNA

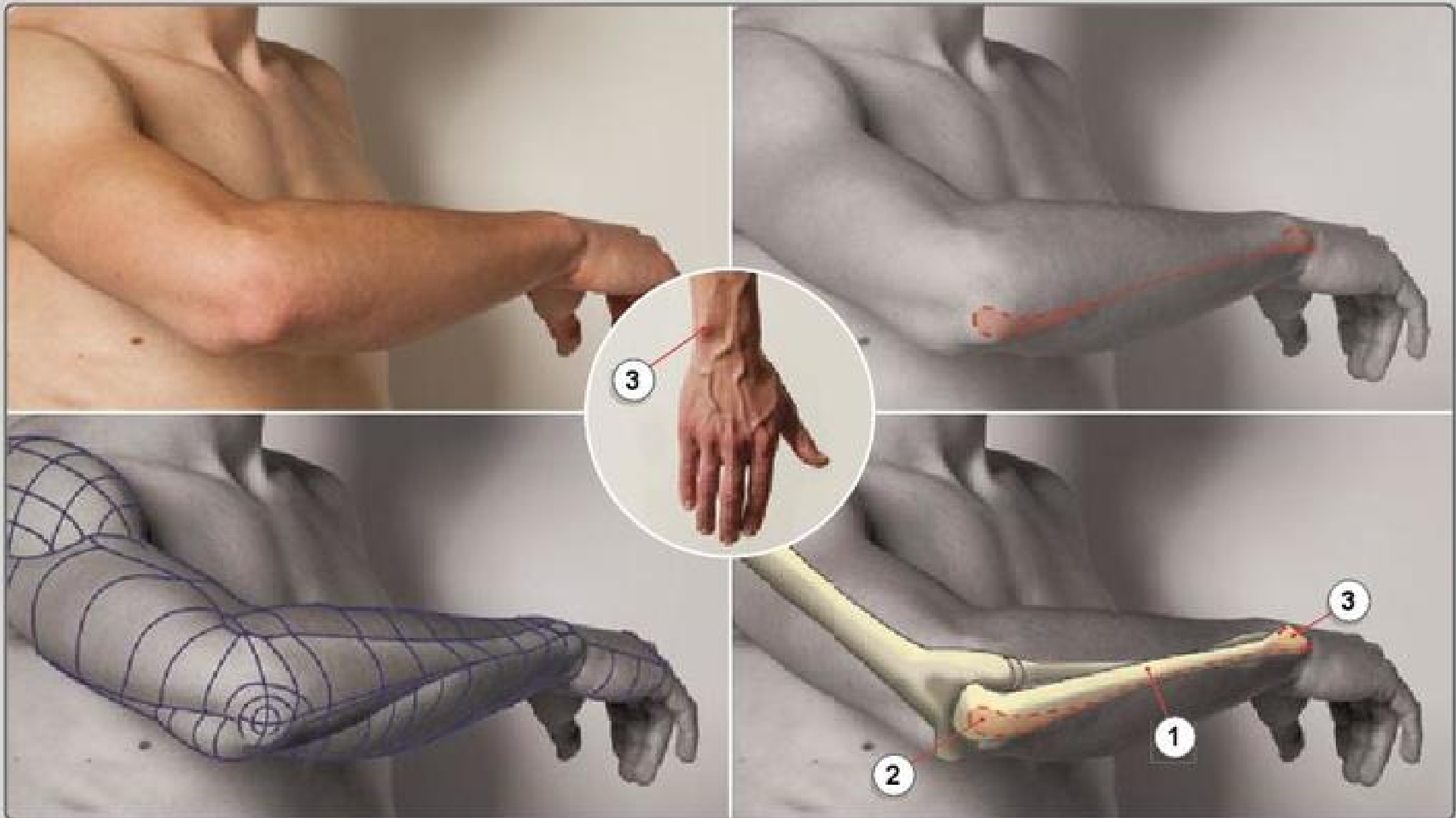

i

THE BODY OF **THE ULNA** ① IS AN IMPORTANT LANDMARK. WHEREVER YOU TURN THE HAND, THE ULNA ALWAYS EXTENDS FROM **THE ELBOW** ② TO LITTLE FINGER SIDE OF THE HAND, WHERE IT IS VISIBLE AS **A BUMP** ③ IT IS ALWAYS VISIBLE AS A RIDGE OR FURROW. BOTH ENDS OF THE BONE ARE NOT COVERED BY MUSCLES, ONLY BY THIN LAYER OF SKIN.



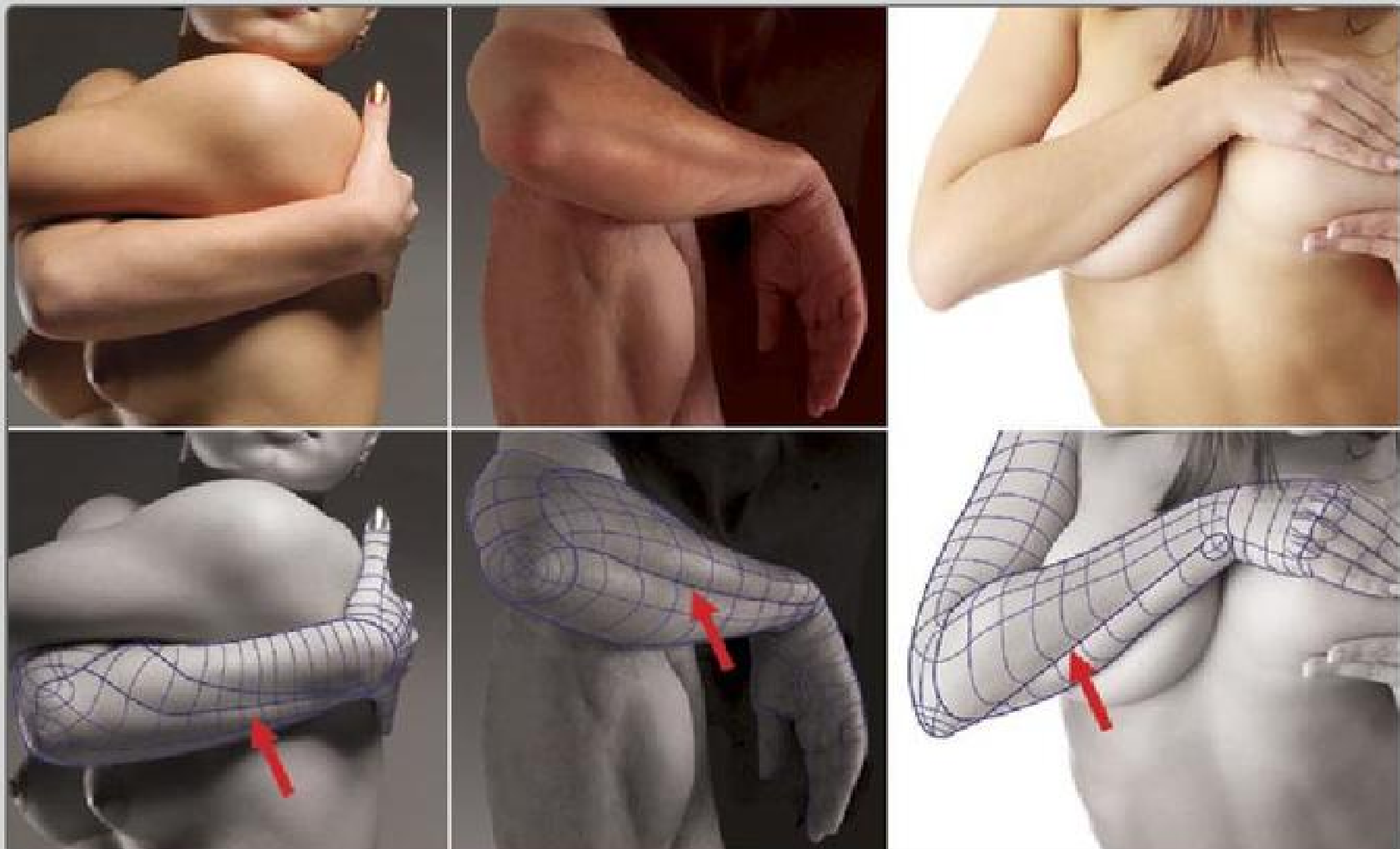

## HOW ARMS CONNECT TO THE BODY

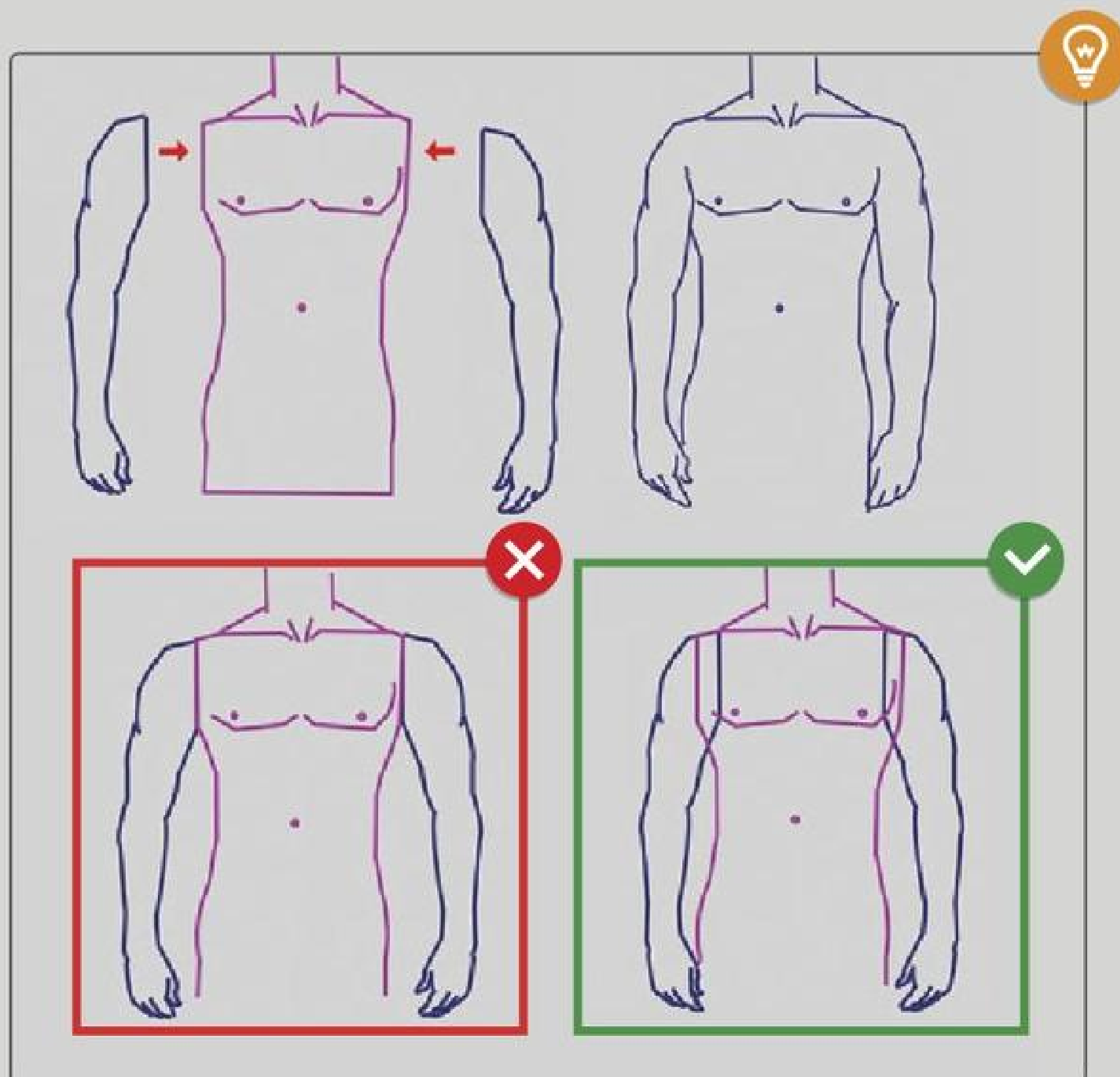

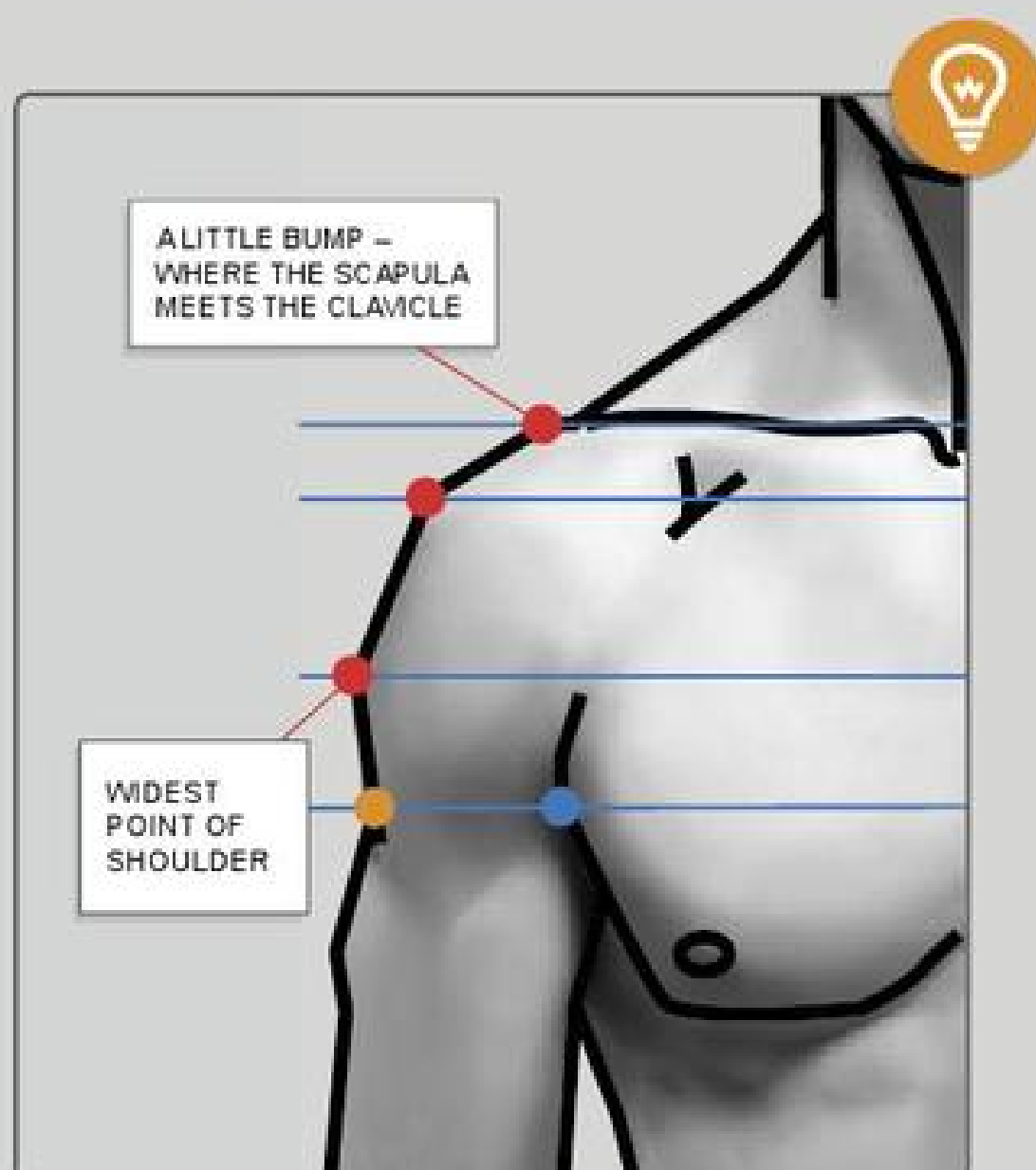

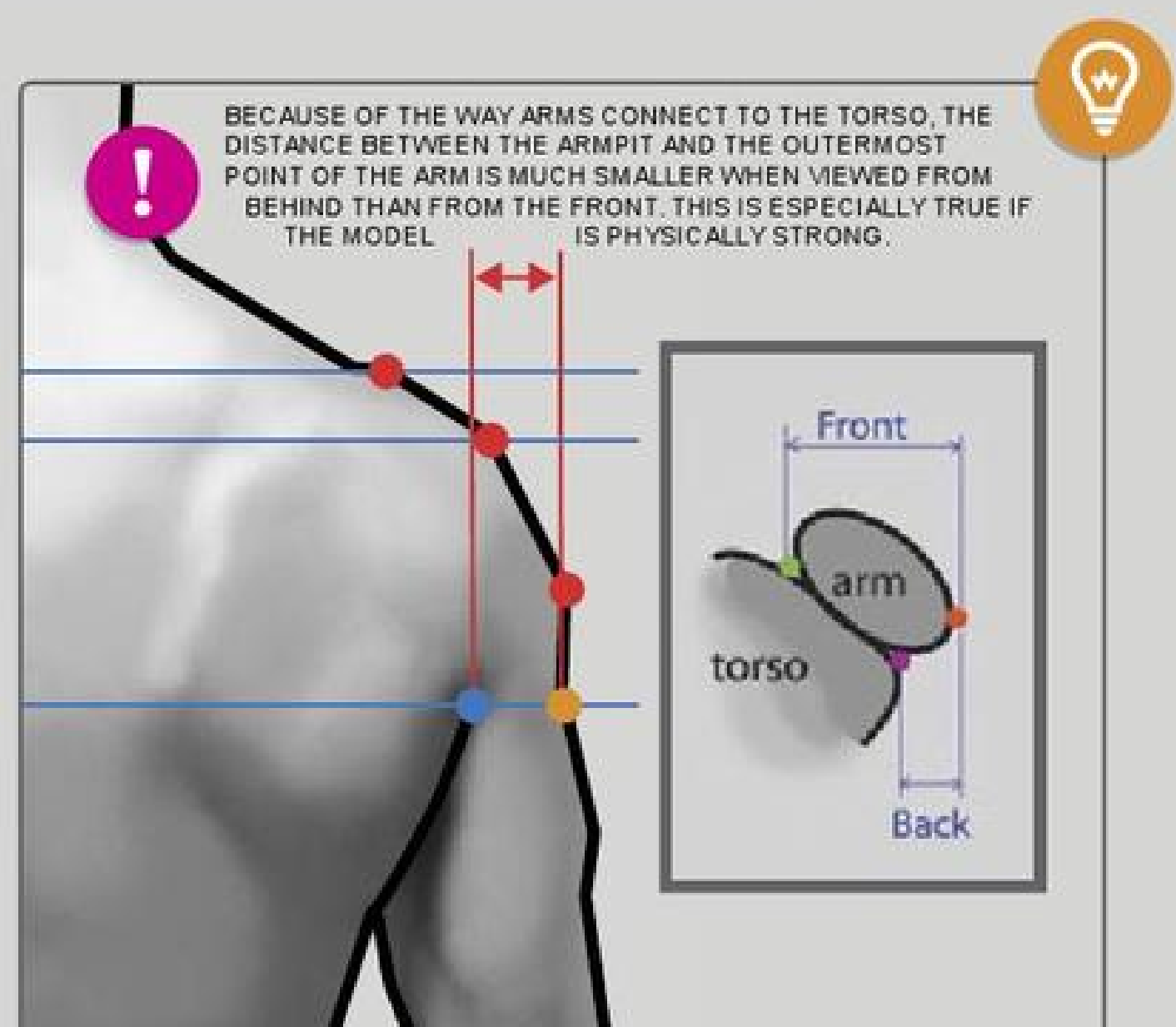

## BLOCKING OUT A SEMIPRONATED ARM



JUST LIKE A CHAIN



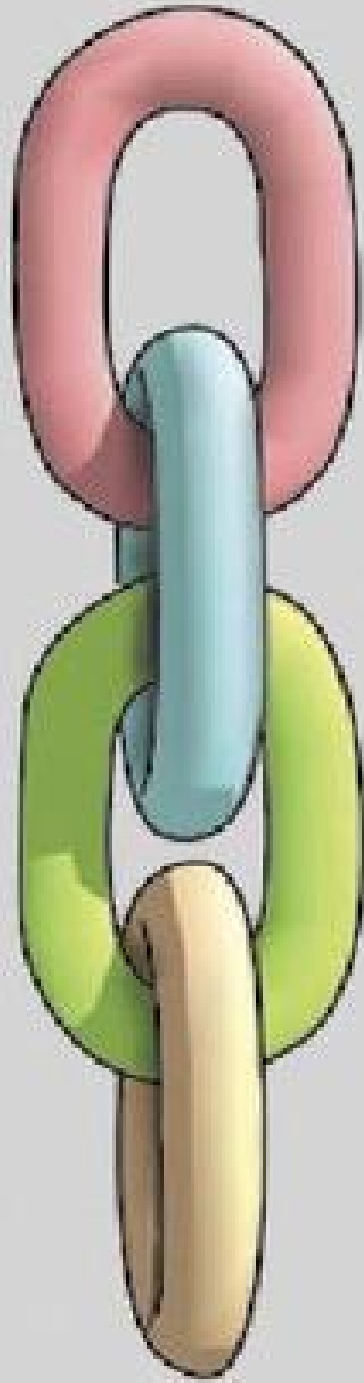

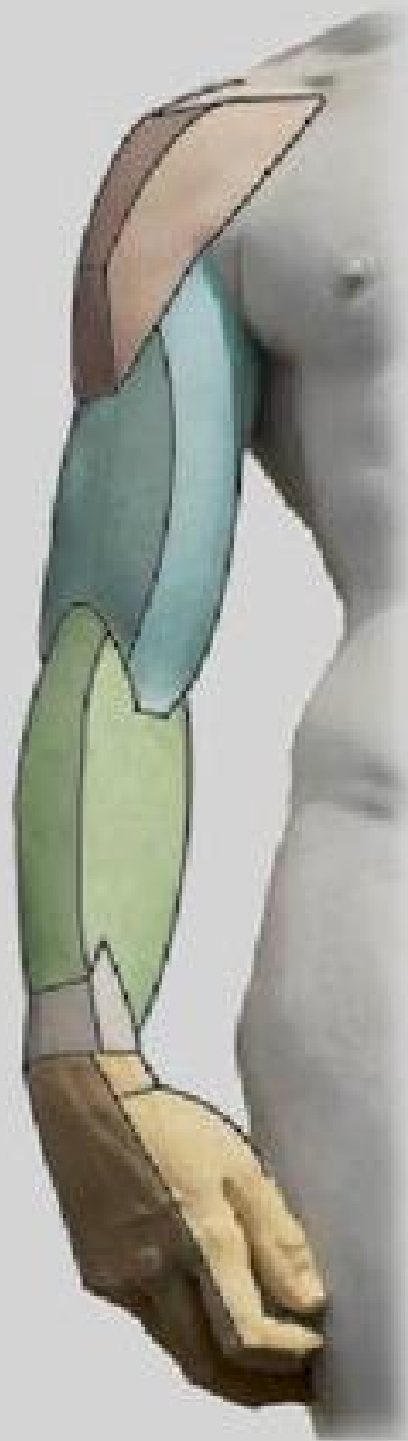

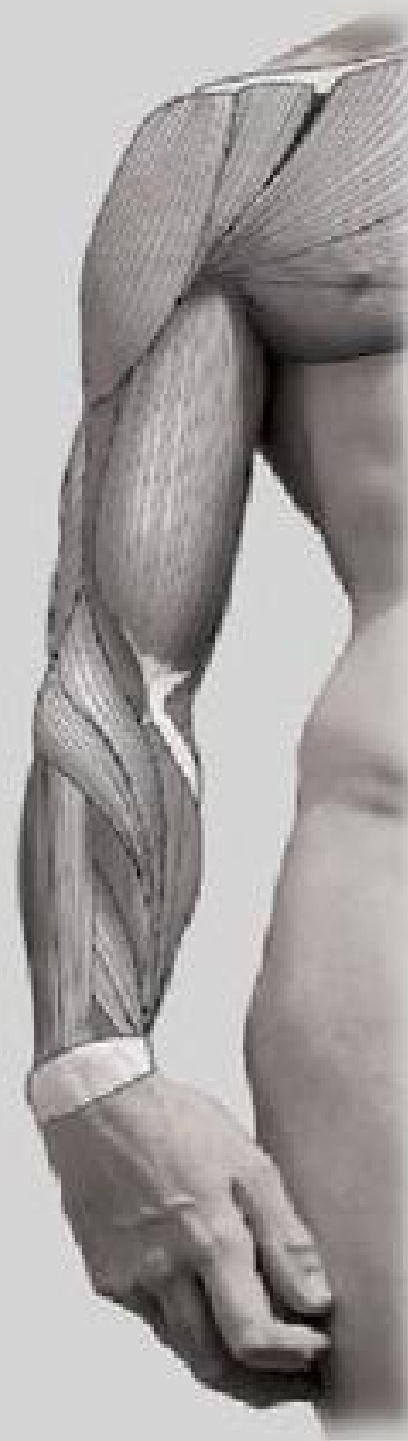

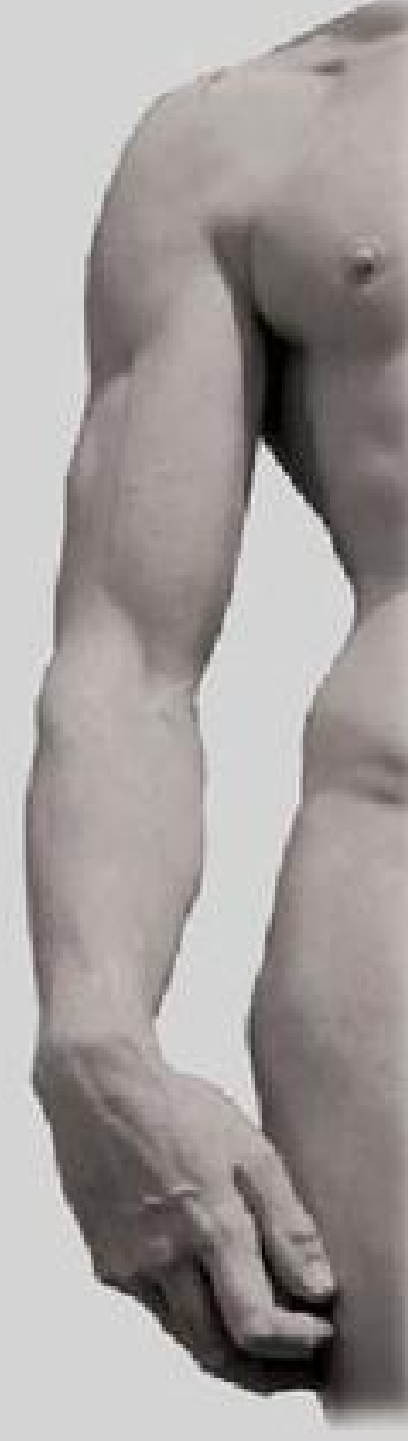

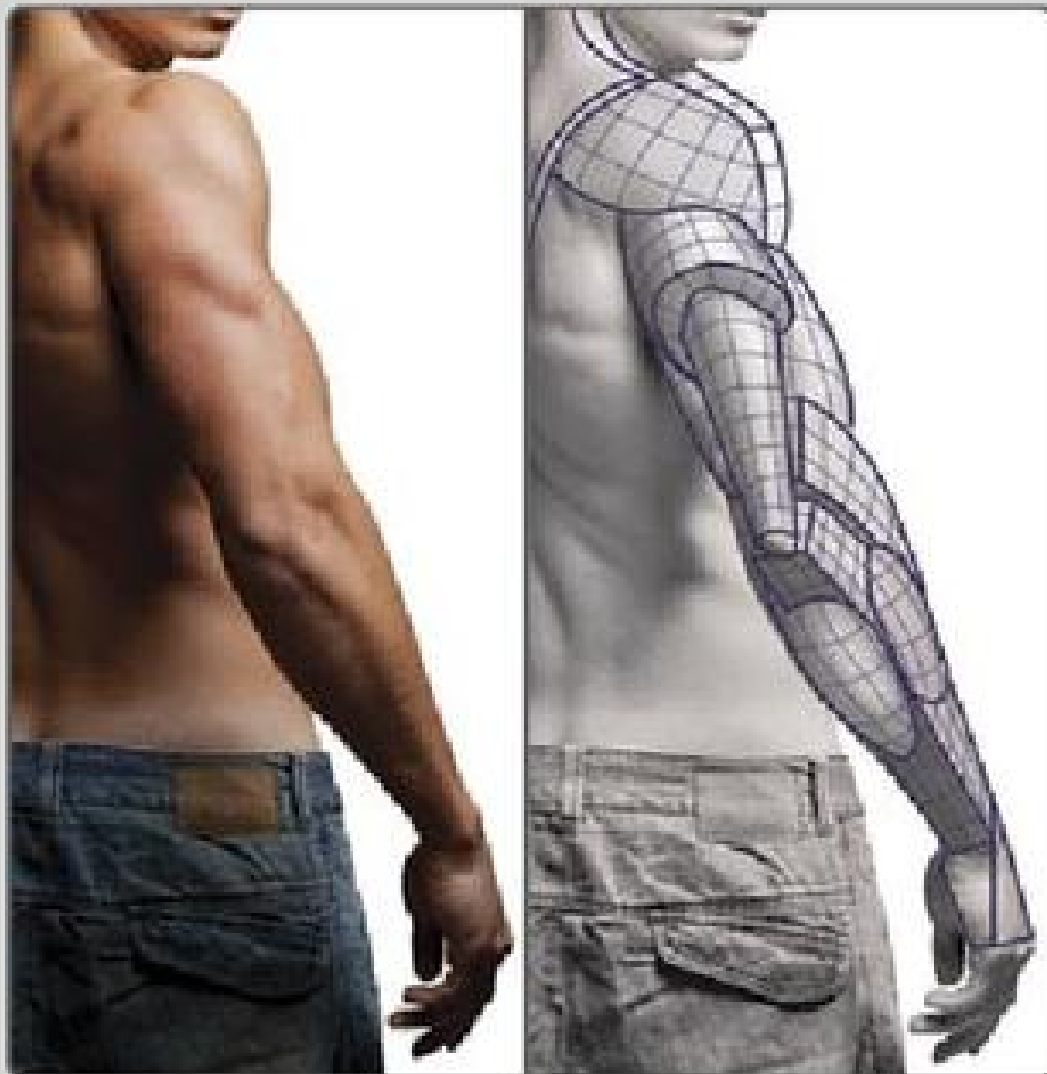

## BLOCKING OUT AN ARM



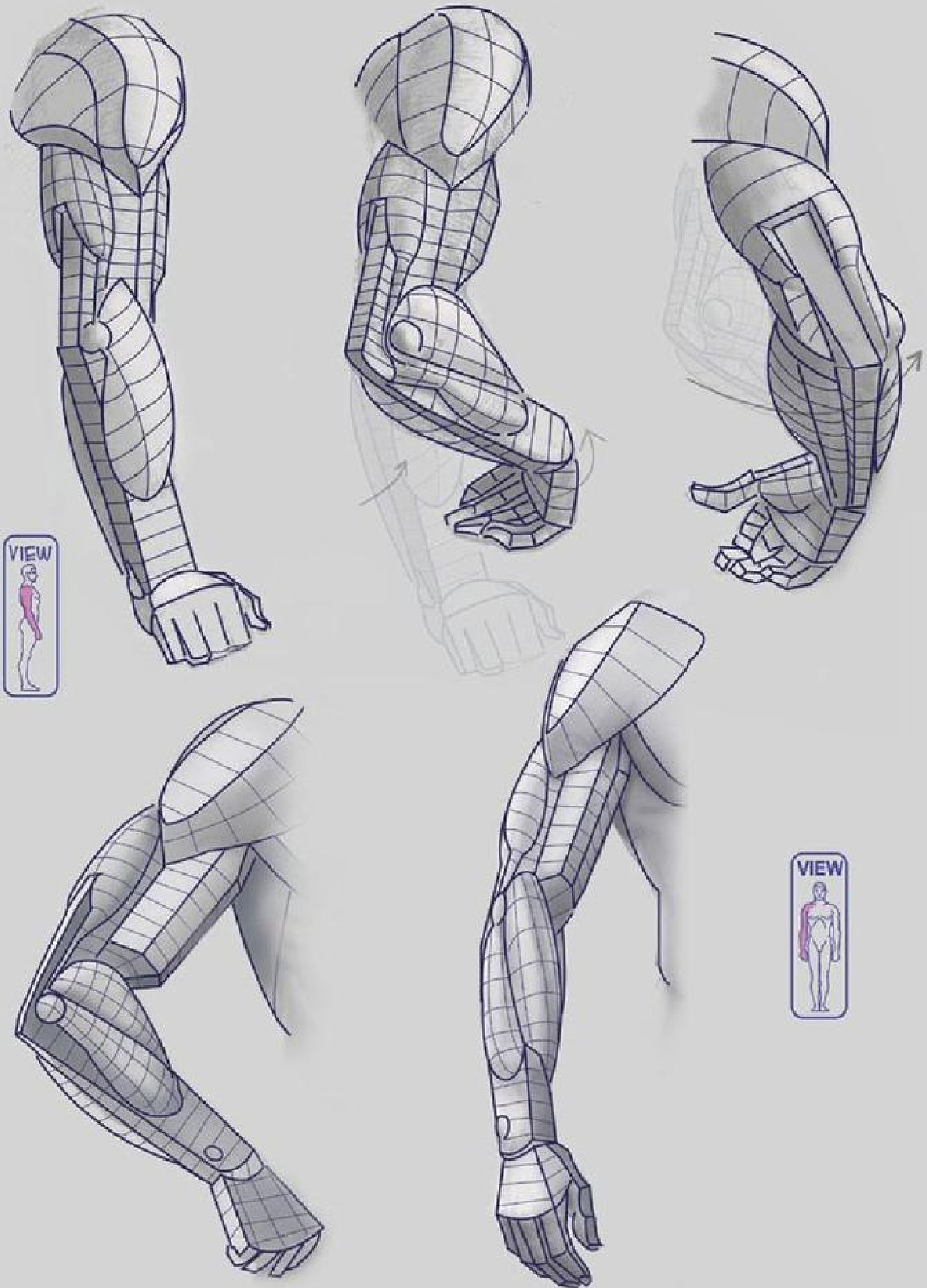

## HOW DO YOU MAKE ARMS AND HANDS LOOK LESS STIFF?



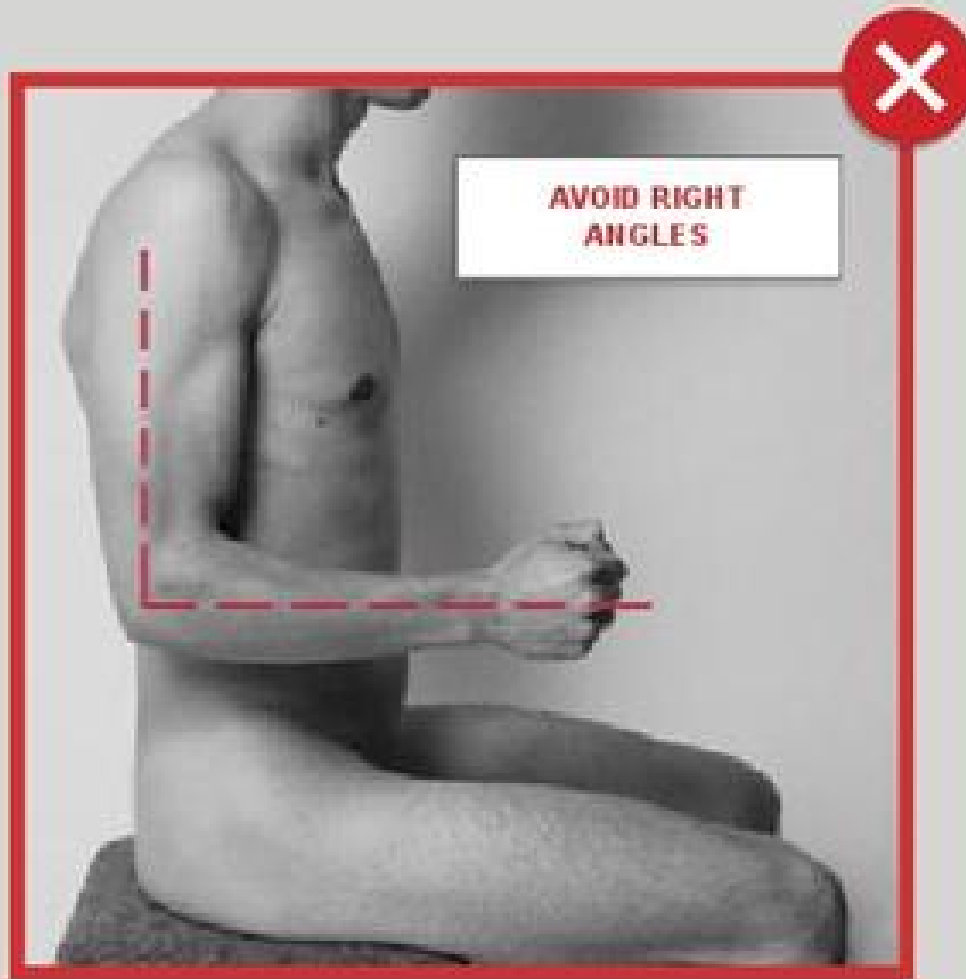

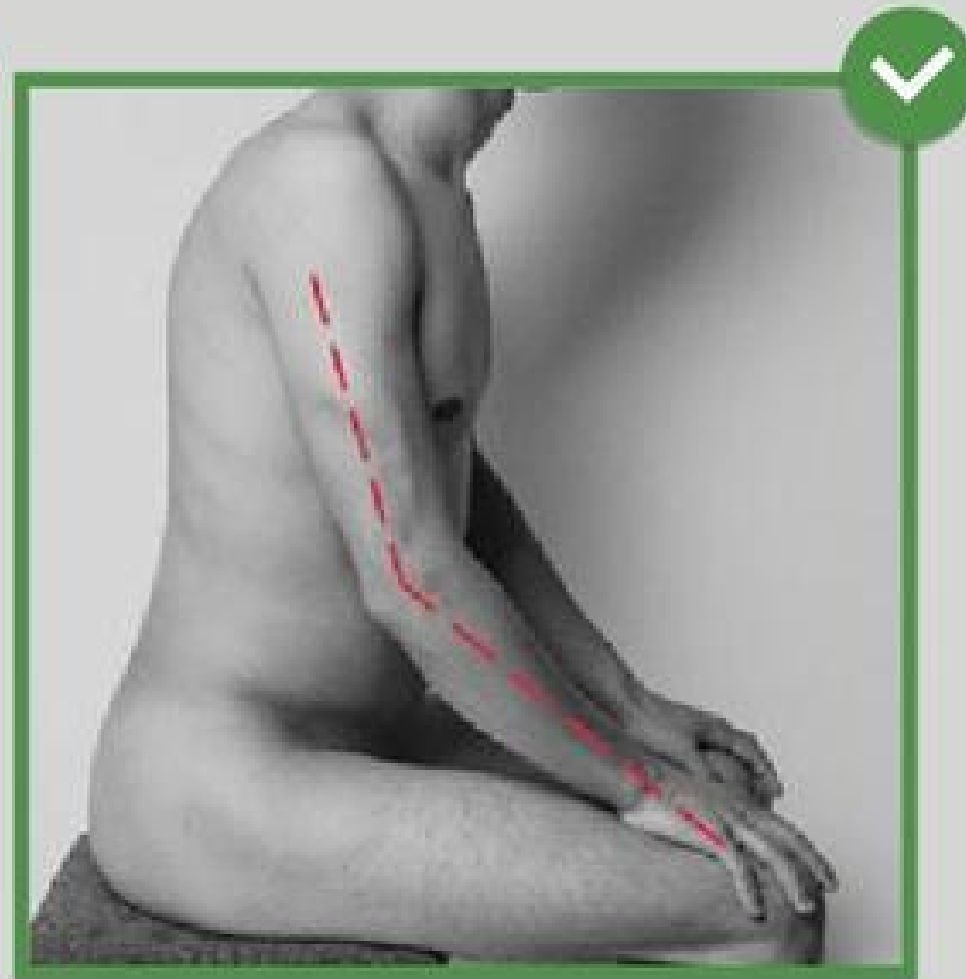

DON'T MAKE ARMS OR HANDS STRAIGHT WITHOUT SPECIAL REASON.

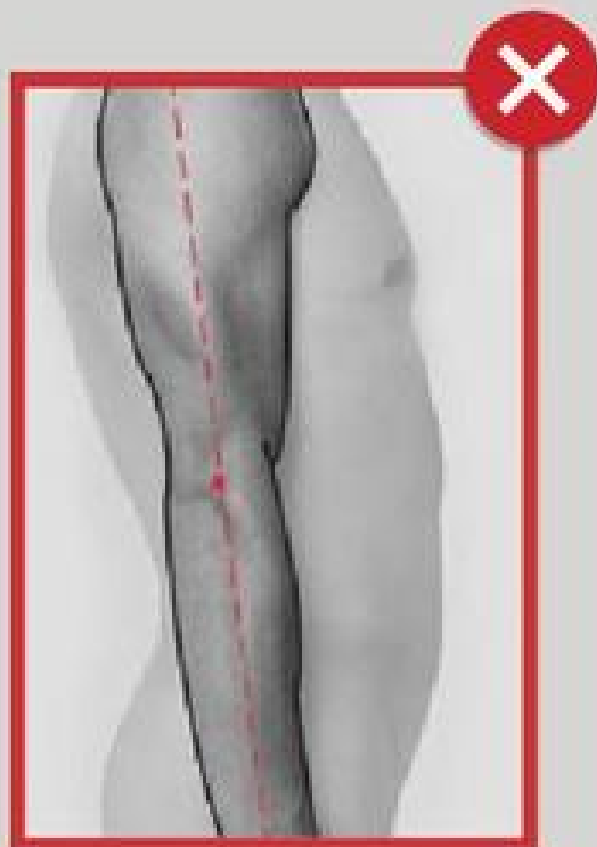

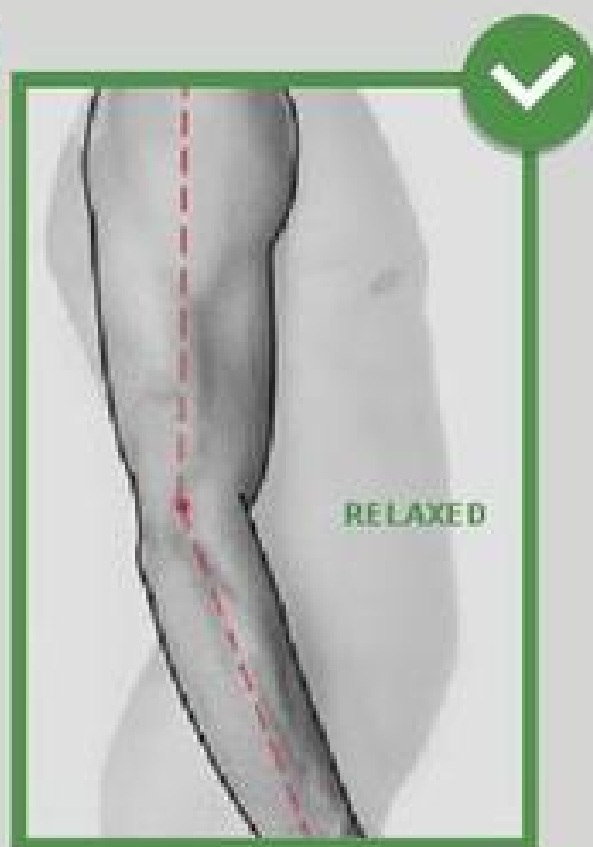

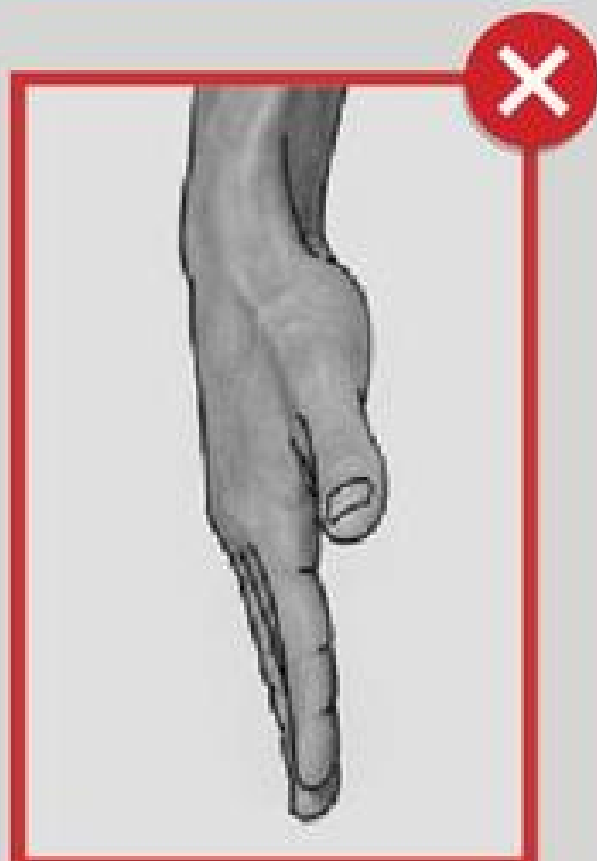

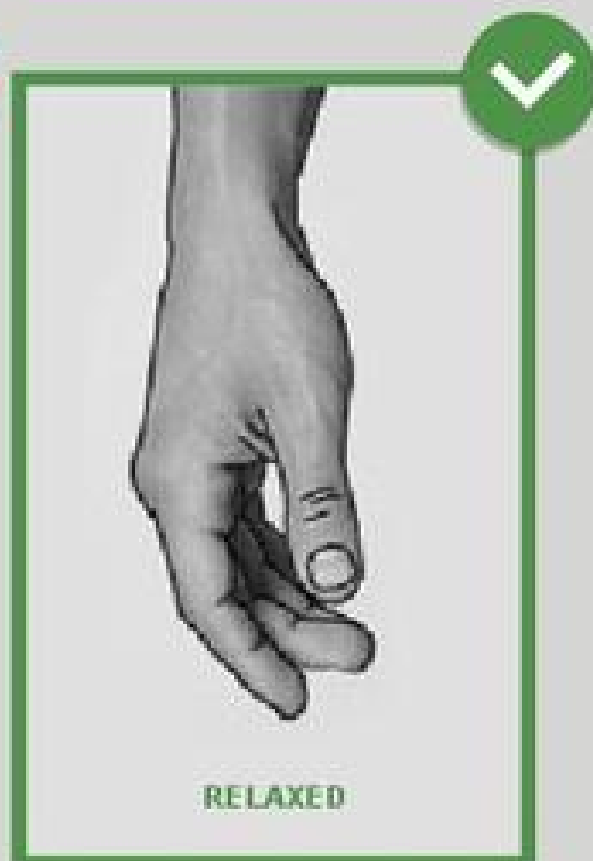

## HANDY TIPS



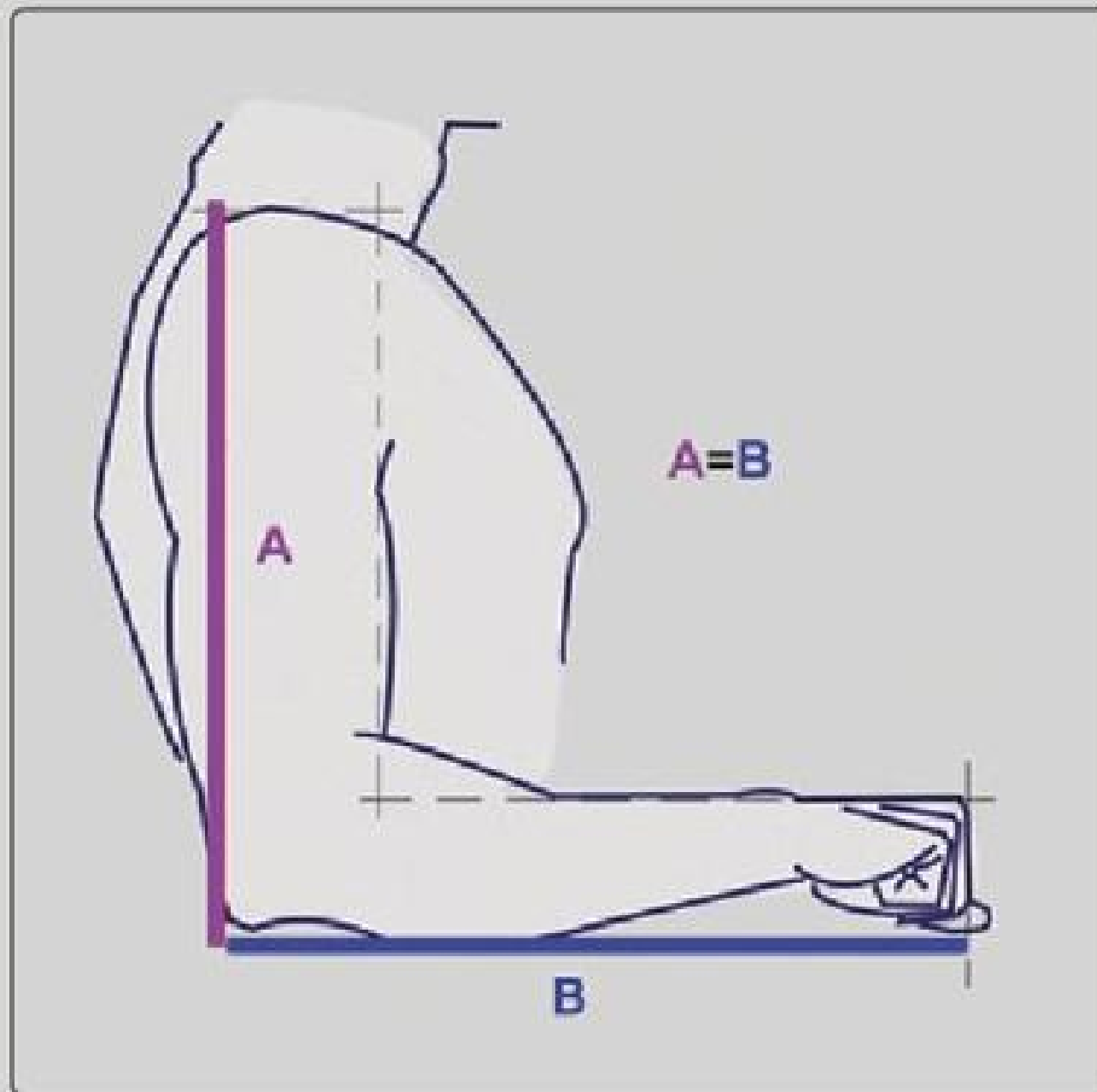

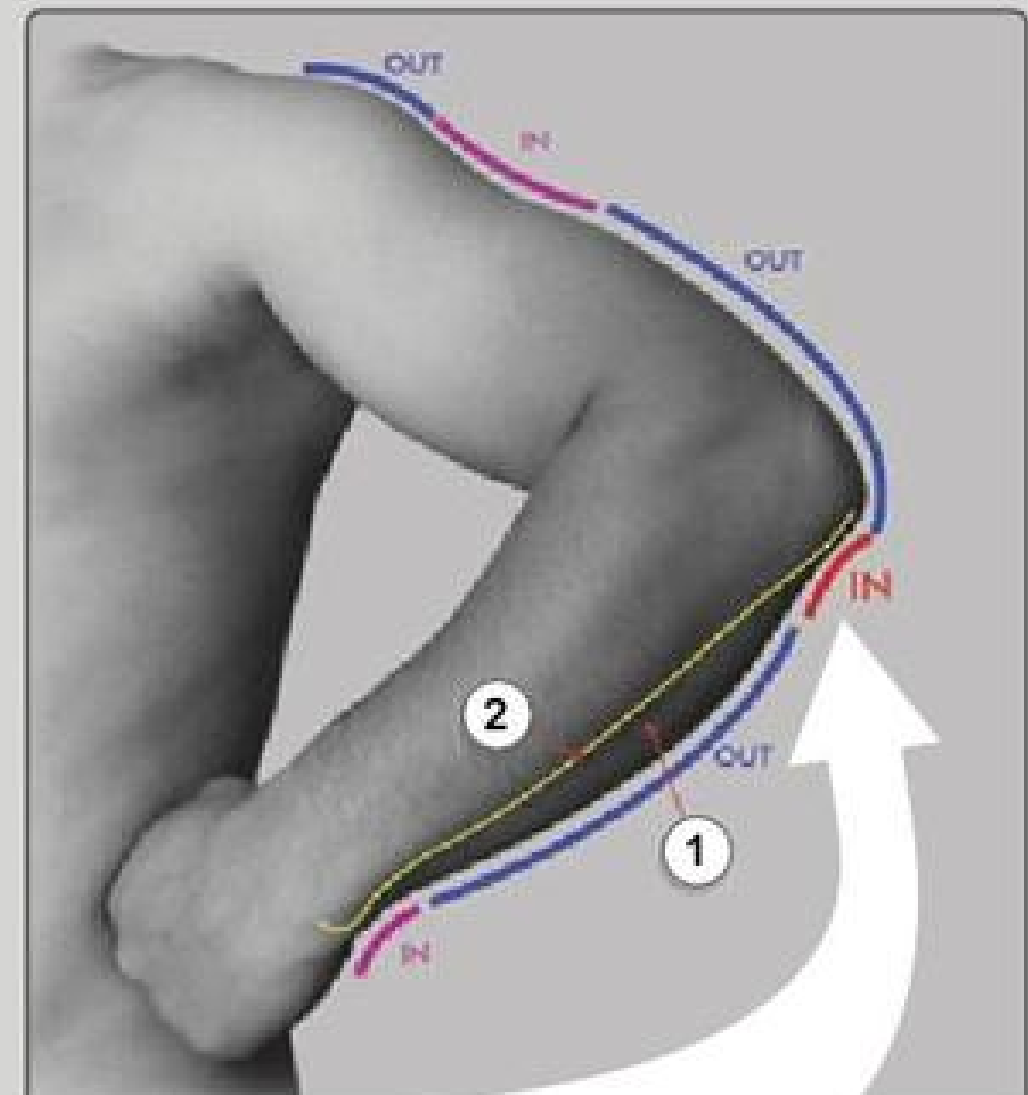

BODY SILHOUETTE APPEARS TO BEND **INWARD** RIGHT BELOW THE ELBOW DUE TO THE FLEXOR CARPI ULNARIS MUSCLE ① POPPING **OUTWARD**.

ULNA BONE ② REMAINS STRAIGHT.



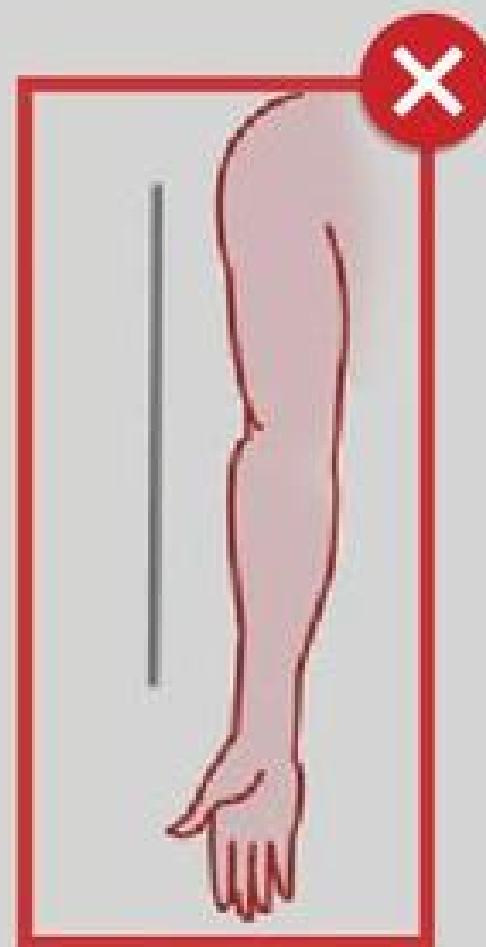

WHEN ARMS ARE HELD OUT AT THE SIDES WITH PALMS FACING FORWARD (SUPINATION), FOREARM AND HAND ARE ABOUT 5 TO 15 DEGREES AWAY FROM THE BODY. THIS IS CALLED "THE CARRYING ANGLE".

FEMALE ARMS HAVE A GREATER C.A.



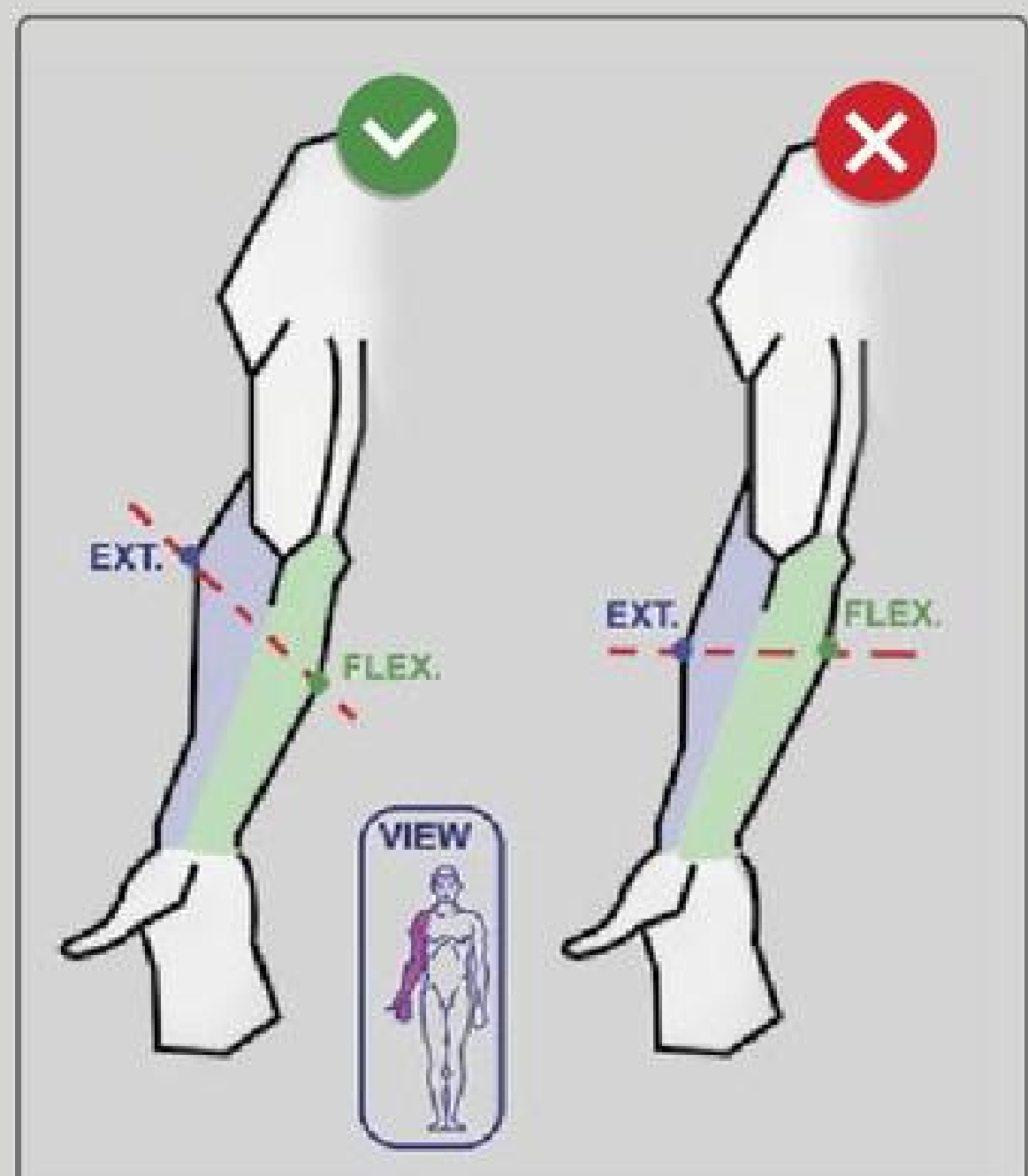

THE HIGHEST POINT OF **THE EXTENSOR MUSCLES** IS LOCATED HIGHER THAN THE TOP POINT OF **THE FLEXOR MUSCLES**.



## SHAPES OF THE HAND



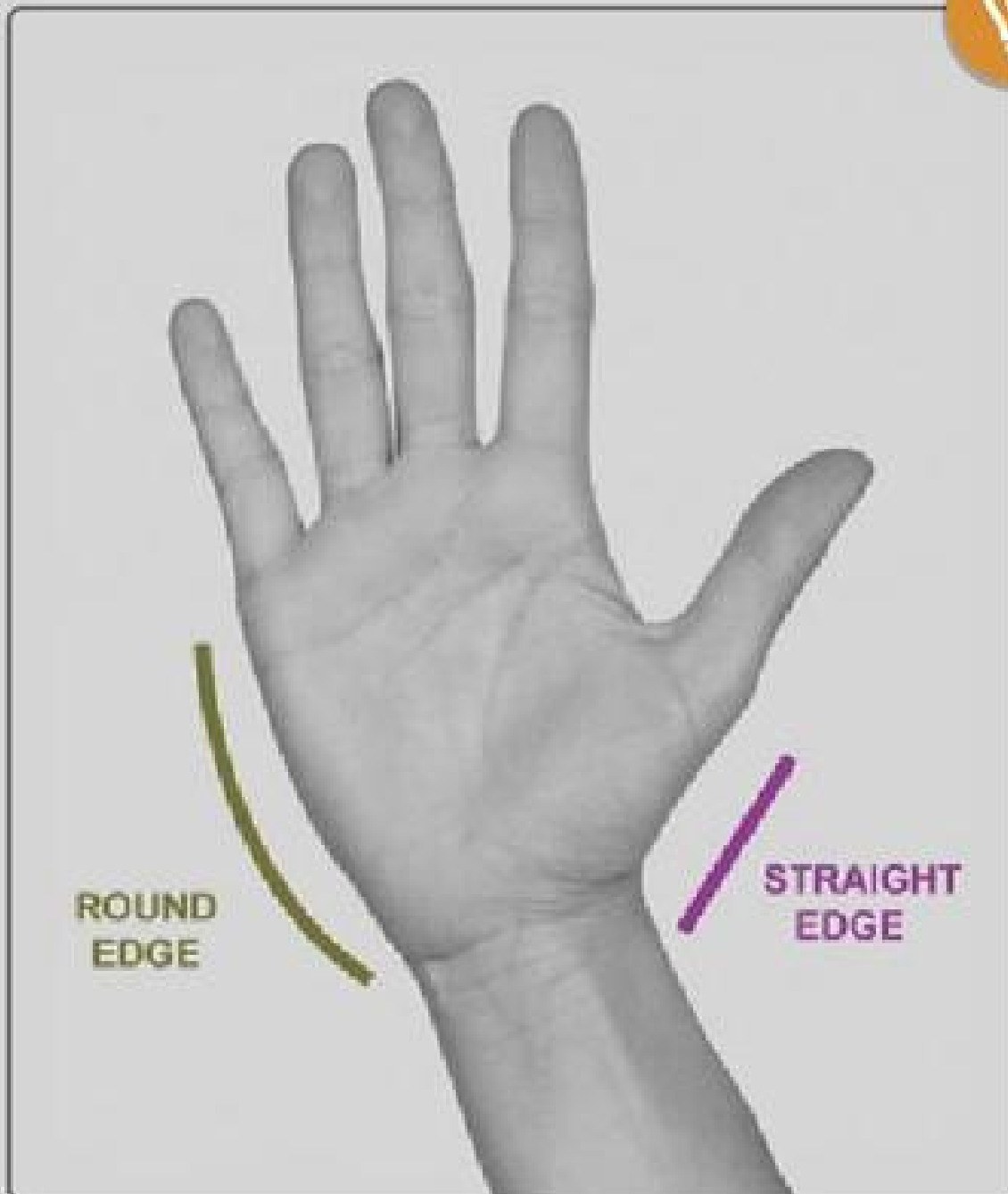

PALM IS MADE OF 3 PADS



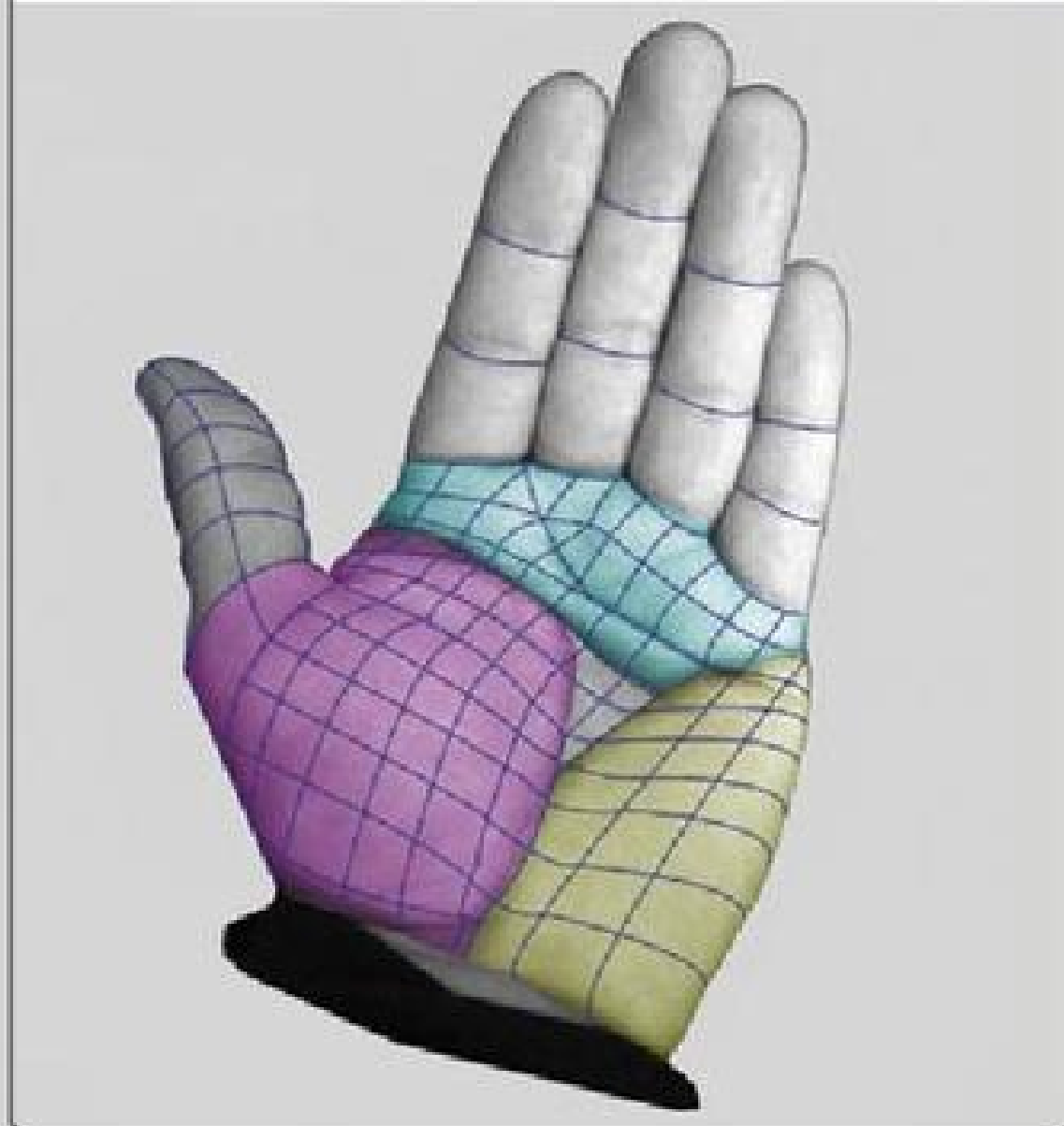

CROSS SECTIONS OF THE HAND



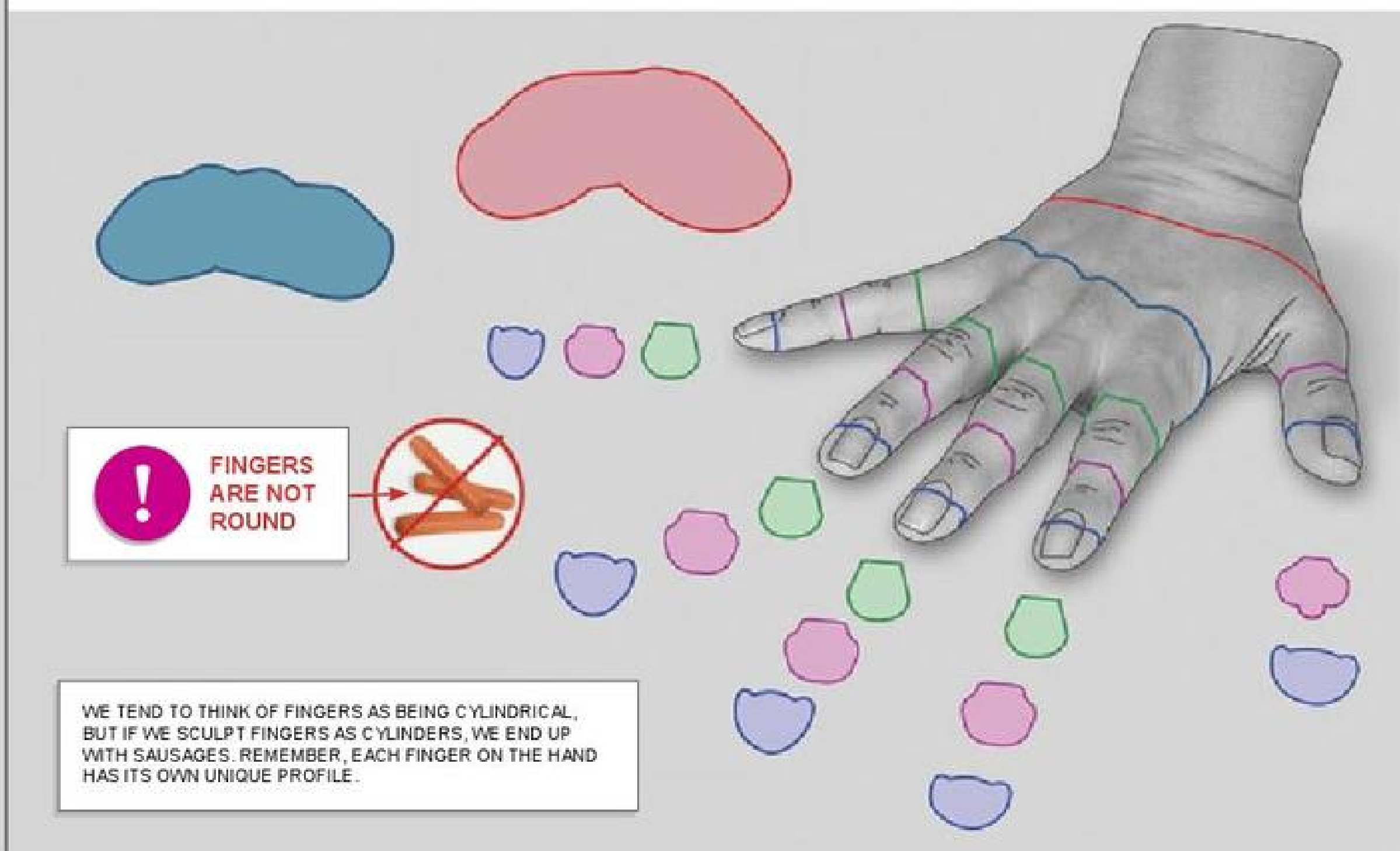

## IDEALIZED HAND PROPORTIONS

### SIZE OF AN ADULT'S HAND



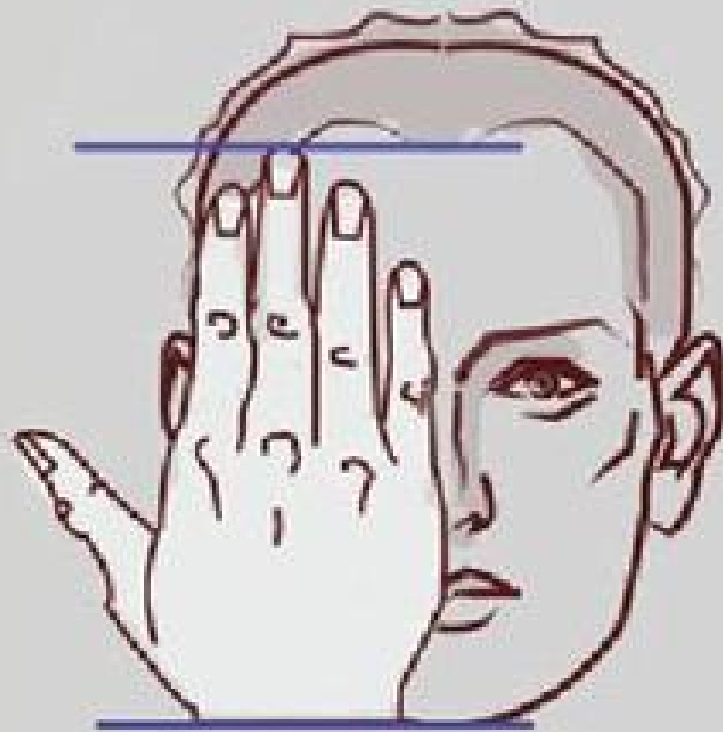

MAKE SURE YOU ARE MODELING THE HAND LARGE ENOUGH.

IDEALLY, HAND IS THE SAME SIZE AS FACE (FROM TIP OF CHIN TO HAIRLINE).

### BABY

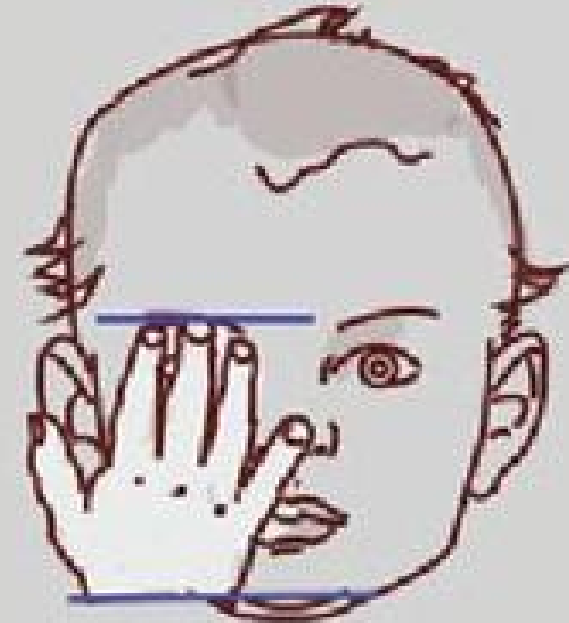

LENGTH OF HAND IS THE DISTANCE FROM CHIN TO EYEBROW LINE.

### TEEN

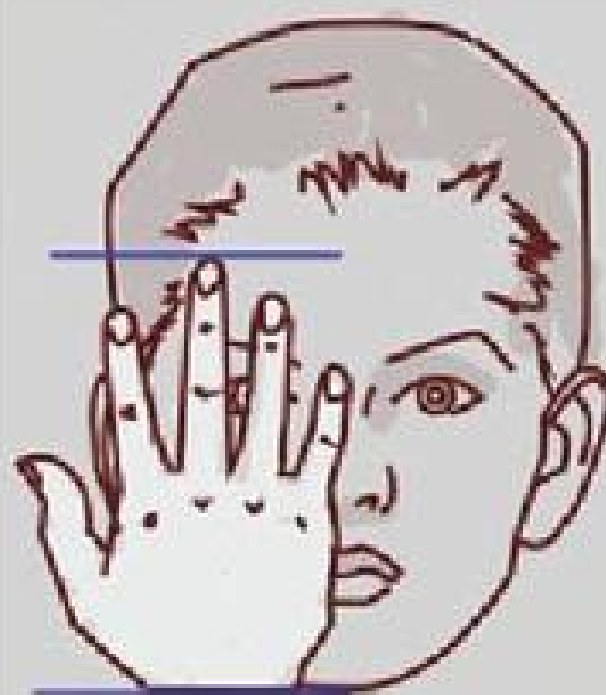

LENGTH OF HAND IS THE DISTANCE FROM CHIN TO THE MIDDLE OF FOREHEAD.

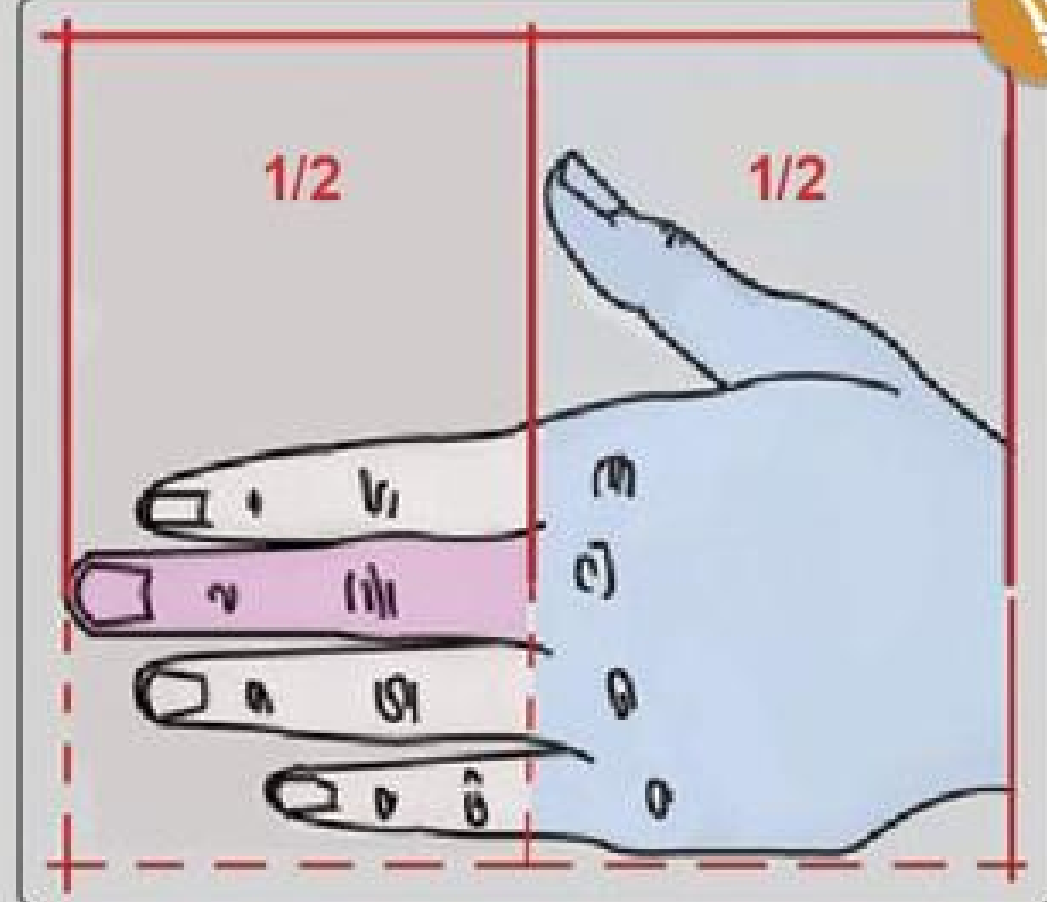

THERE ARE TWO METHODS YOU CAN USE TO CALCULATE FINGER LENGTH.

#### 1st METHOD



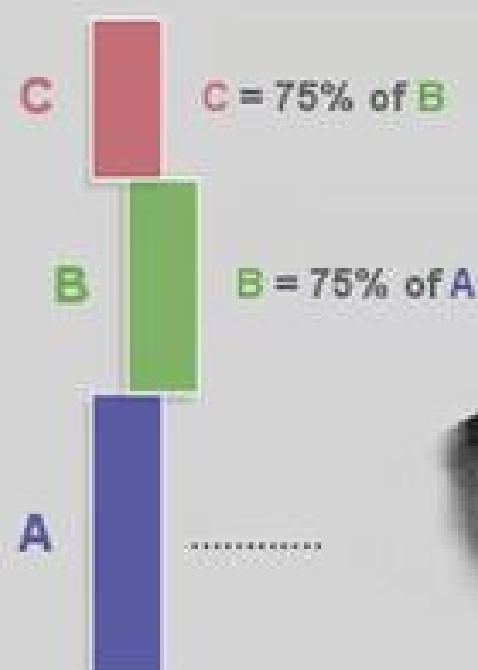

#### 2nd METHOD (9+1/4 parts)



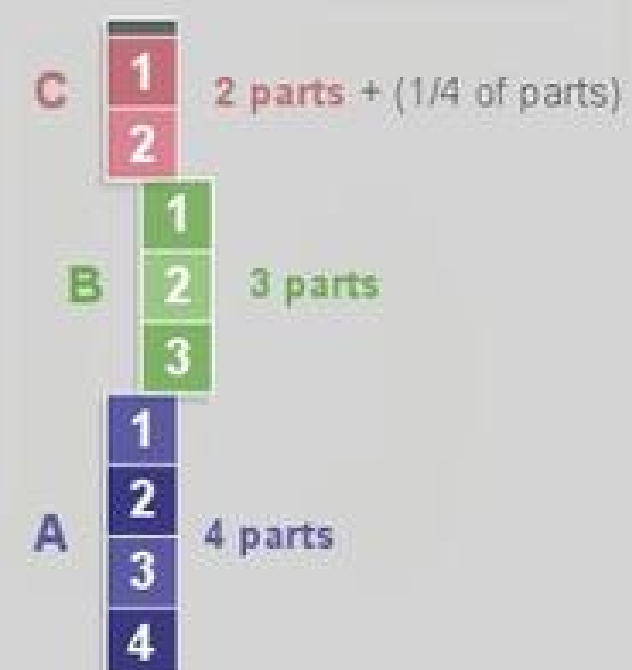

## HAND

i

### FINGER LENGTHS OF AN IDEALIZED HAND

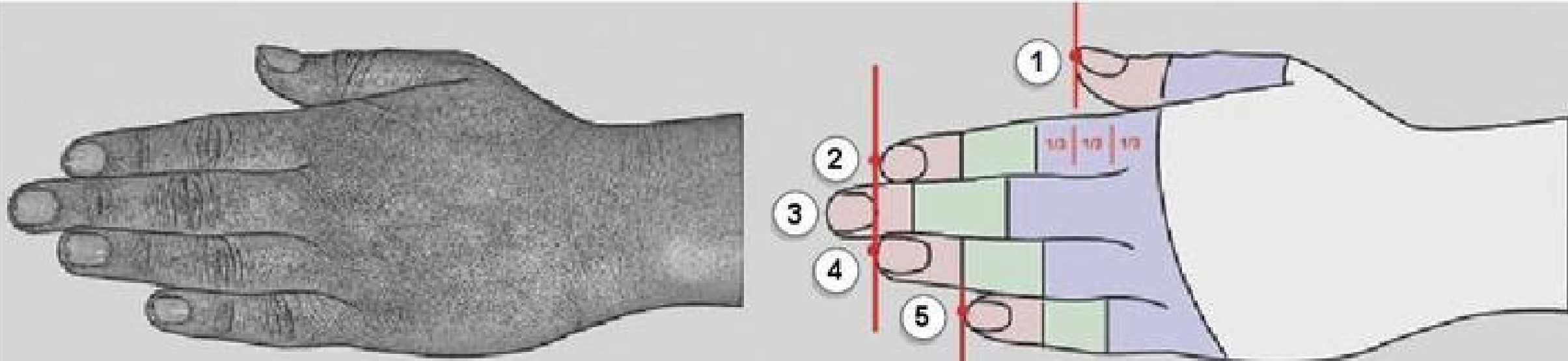

- ① THUMB DOES NOT POSSESS A MIDDLE (INTERMEDIATE) PHALANX!  
② ③ ④ ⑤ FINGERS CONSIST OF 3 PHALANGES: PROXIMAL, MIDDLE AND DISTAL.

$2 = 4$

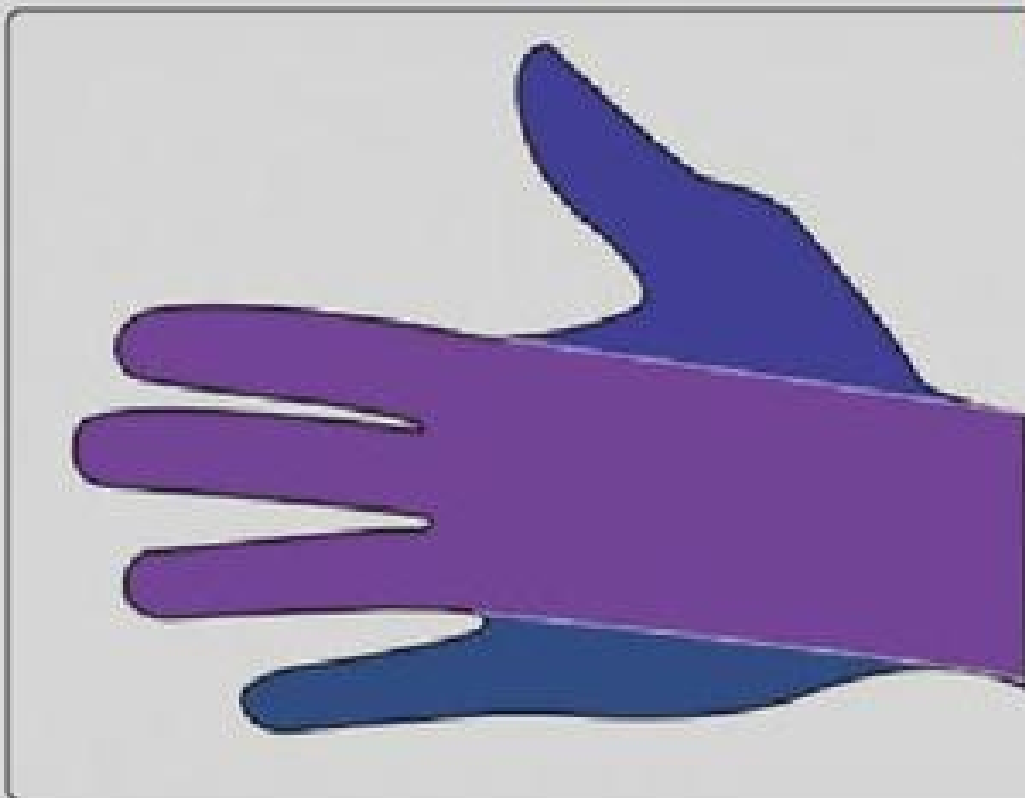

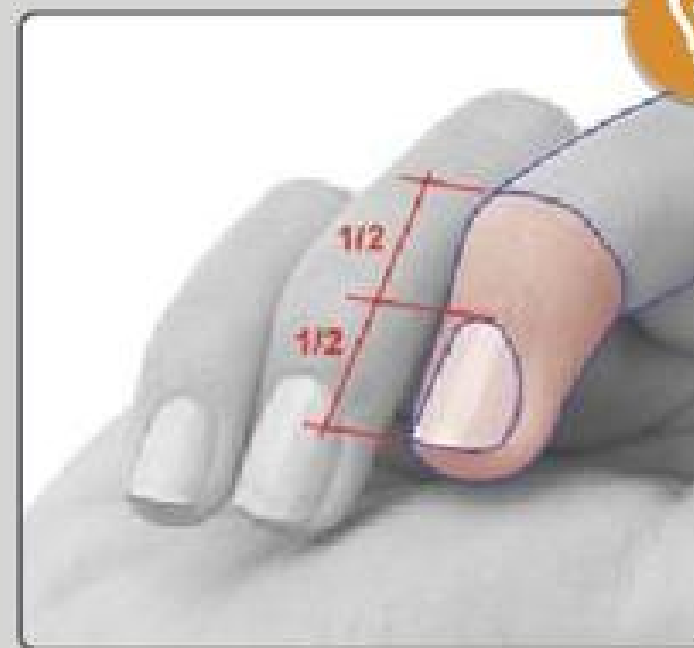

### THUMB NAIL FACES A DIFFERENT DIRECTION THAN OTHER NAILS.

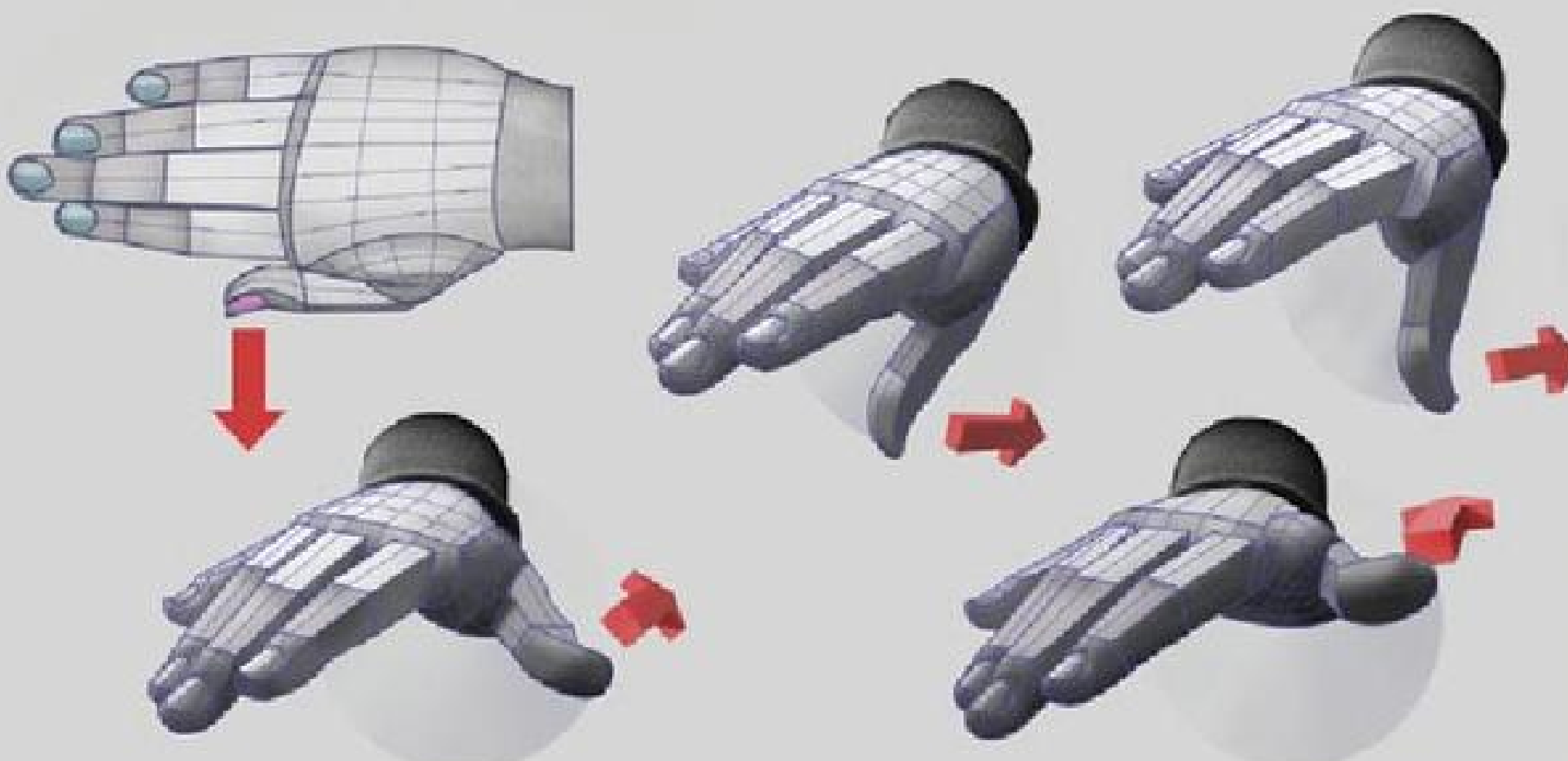

## SHAPING HAND AND FINGERS

IT IS MUCH EASIER TO BEGIN MODELING FINGERS FROM SIMPLE SQUARE FORMS.



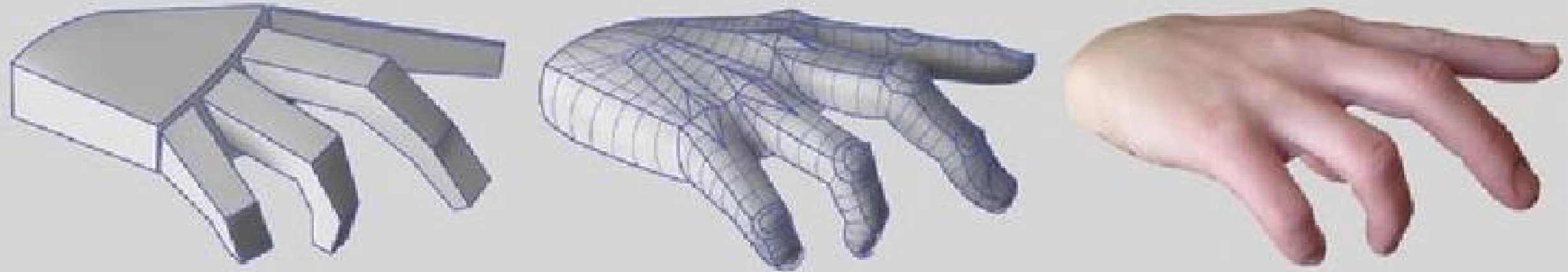

FINGERNAIL



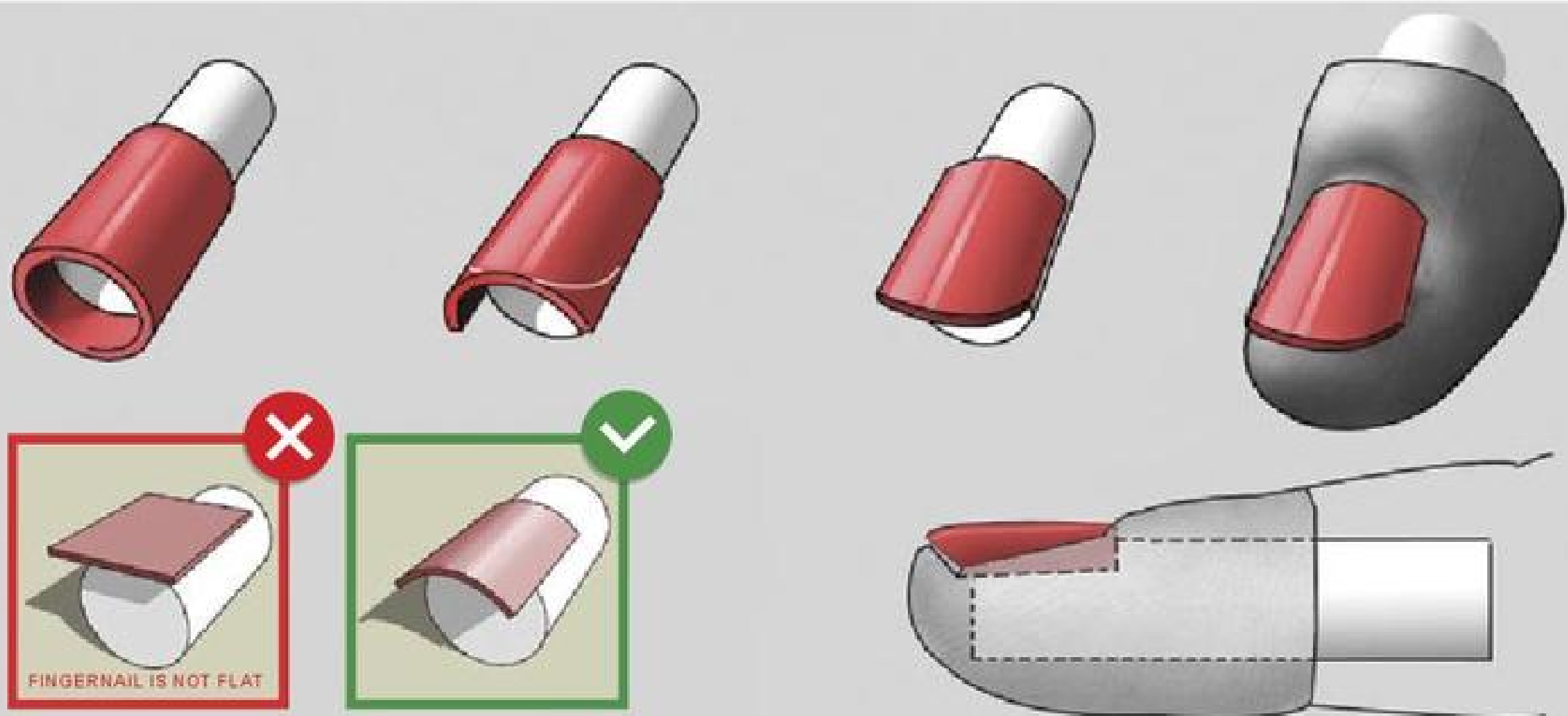

**THUMB** IS SHAPED DIFFERENTLY THAN OTHER FINGERS.



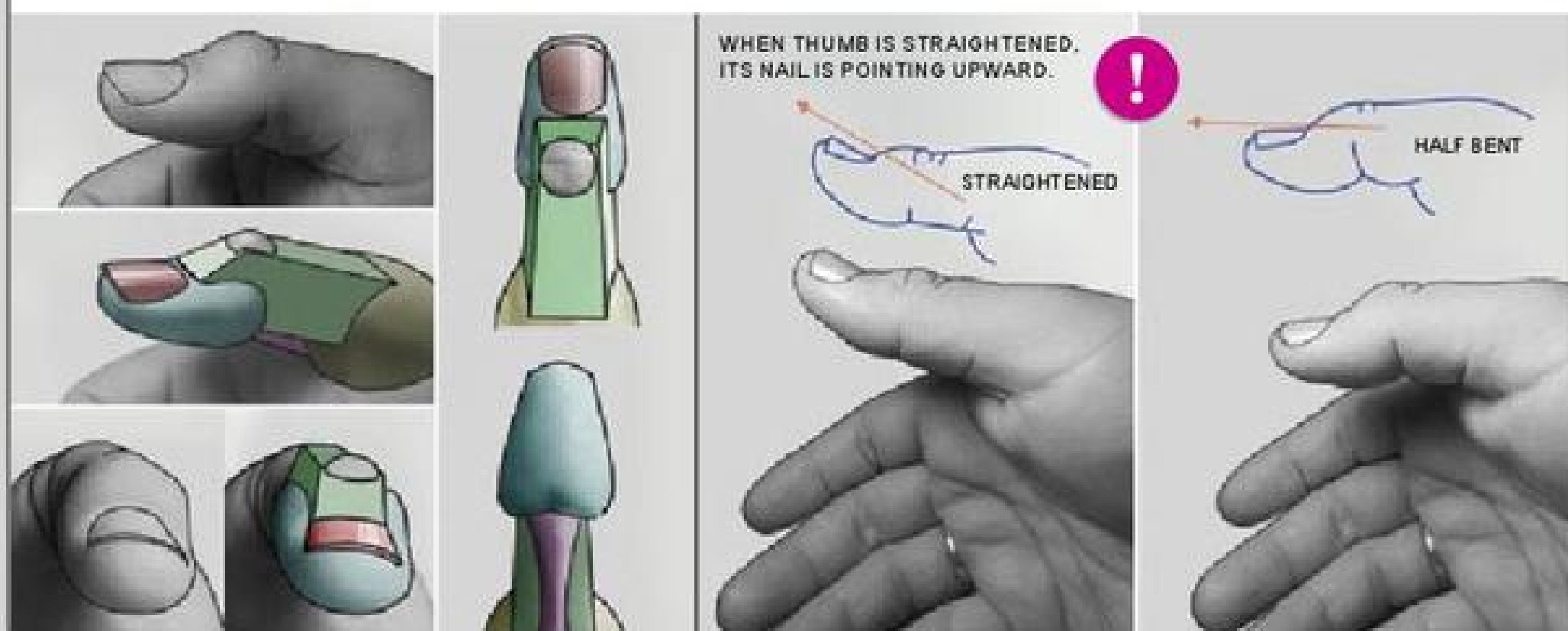

## HAND MOVEMENTS

### ULNAR DEVIATION (ADDUCTION)

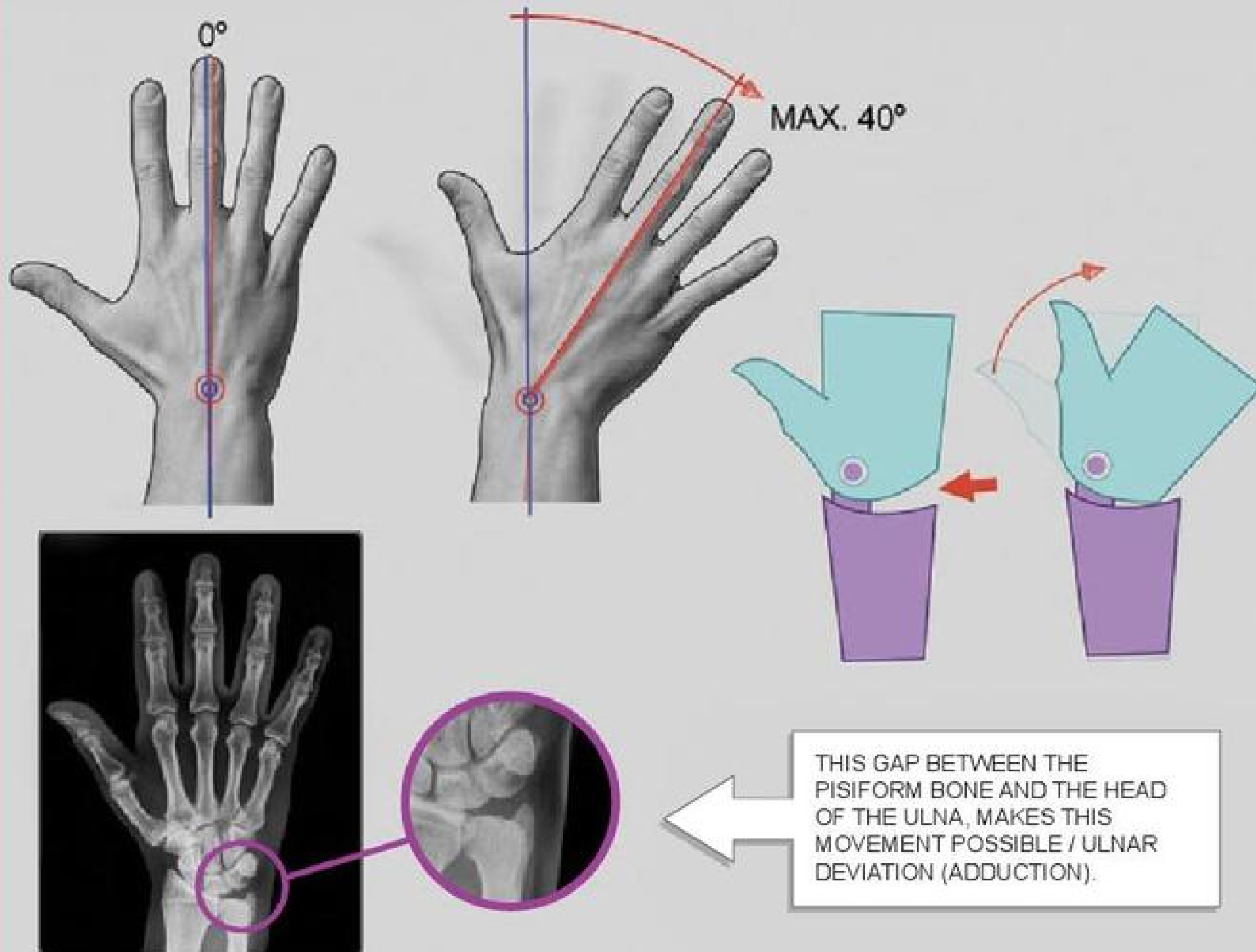

### RADIAL DEVIATION (ABDUCTION)



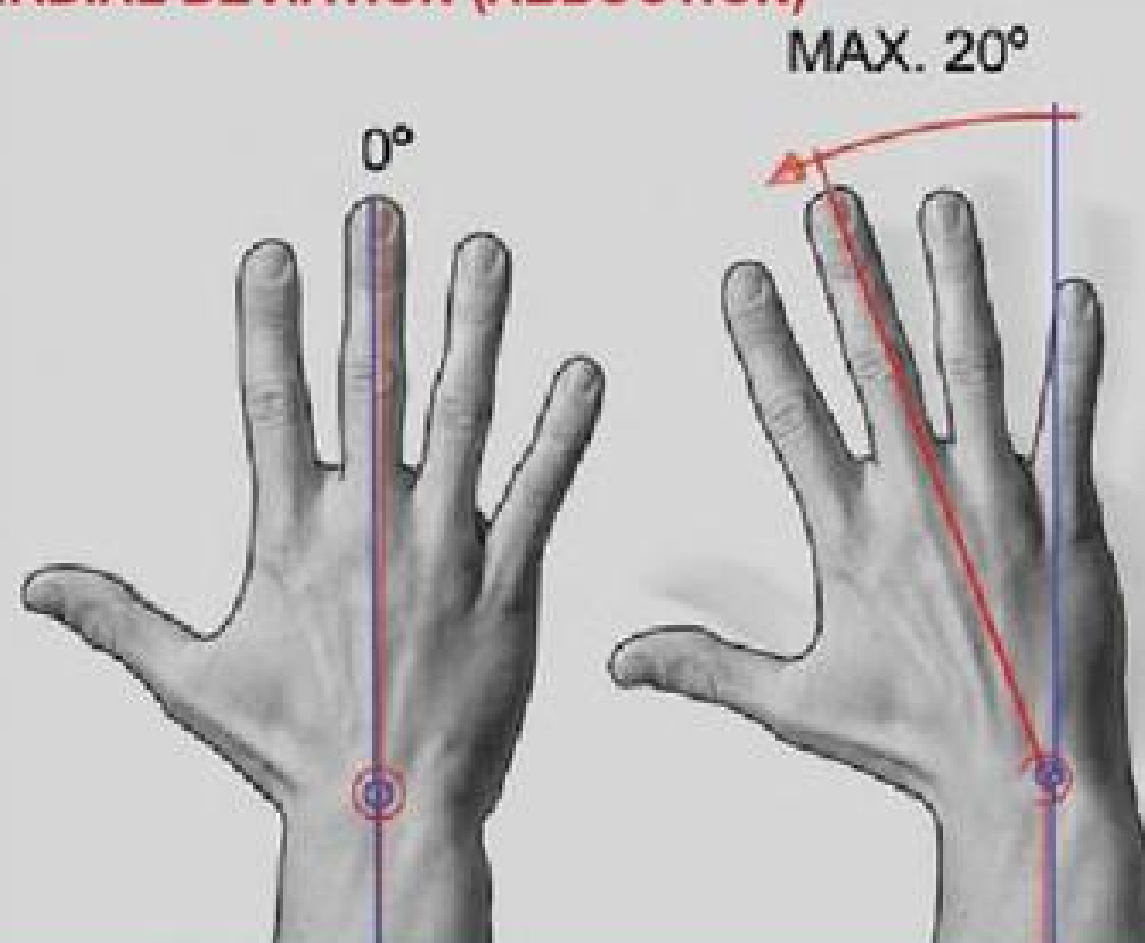

IT'S AN UNNATURAL MOTION: THERE AREN'T ANY MUSCLES DESIGNED SPECIFICALLY TO DO THIS MOVEMENT, SO THE EFFORT COMES FROM THE FLEXOR AND EXTENSOR TENDONS. **WOULD BE BETTER TO AVOID SCULPTING THIS HAND POSITION!**

## WRIST POSITIONS



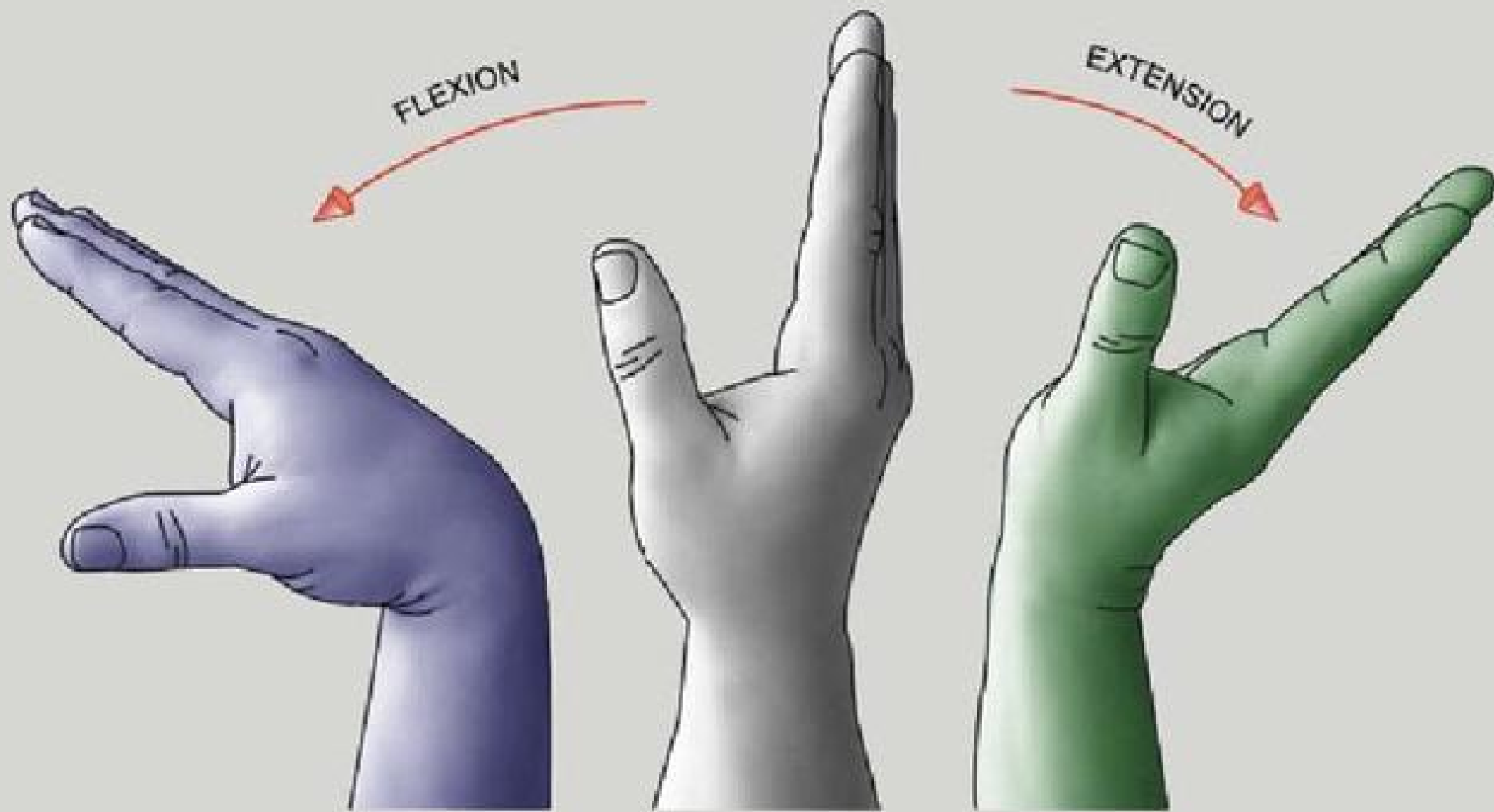

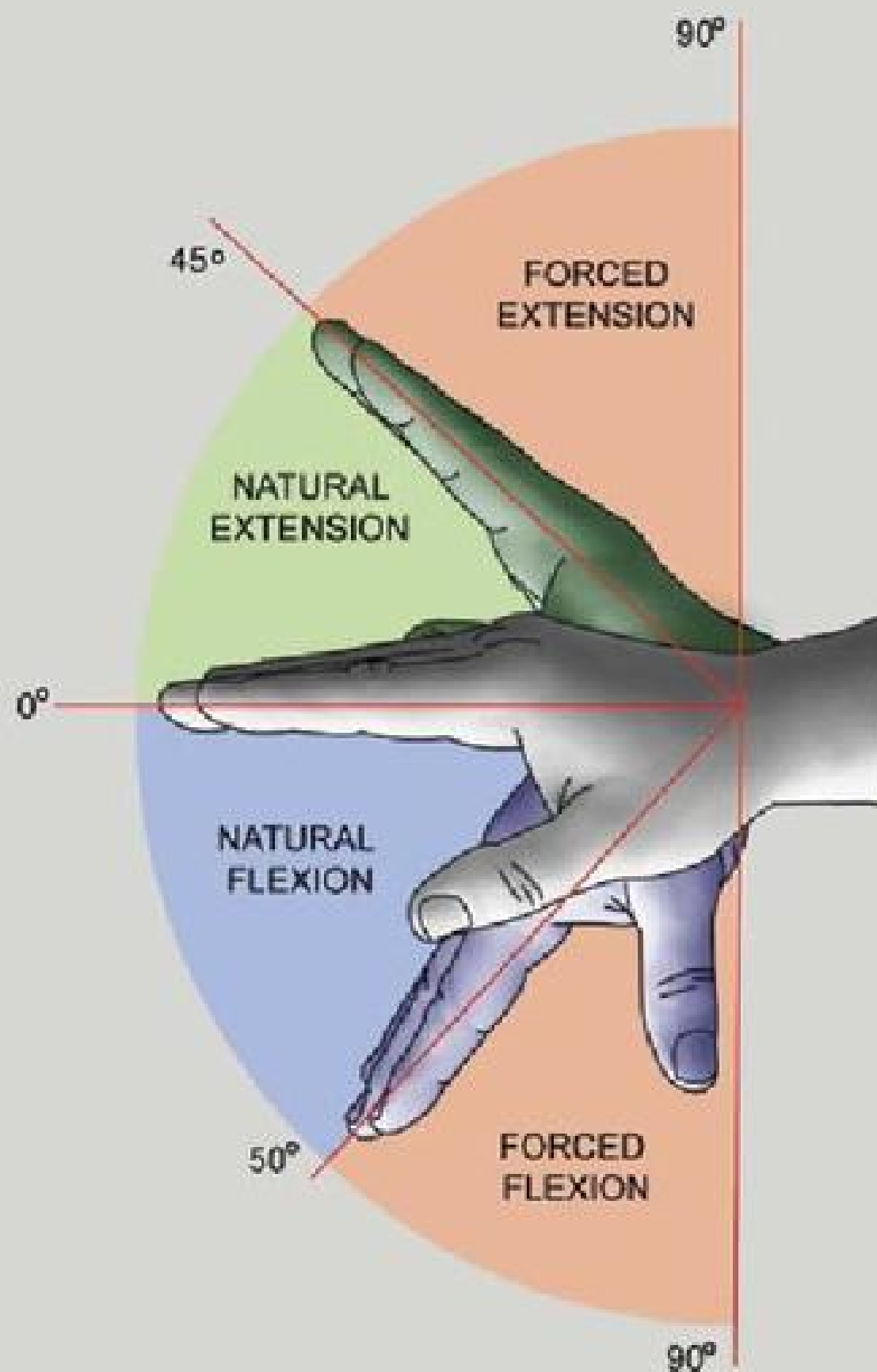

EXTENSION



FORCED EXTENSION



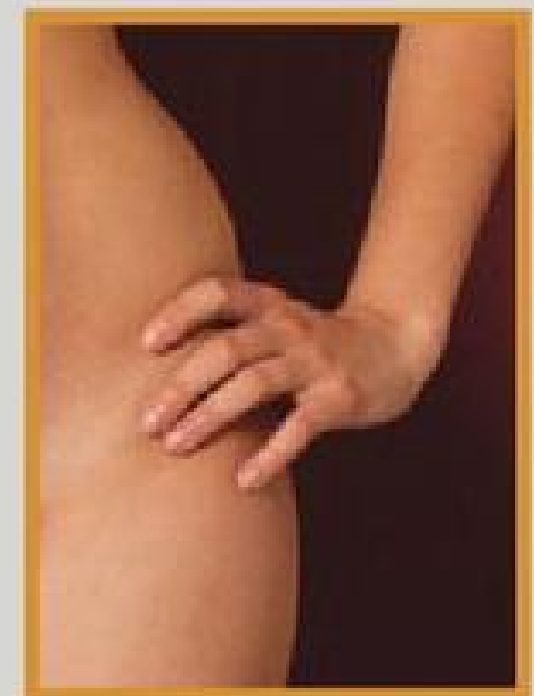

FLEXION



FORCED FLEXION



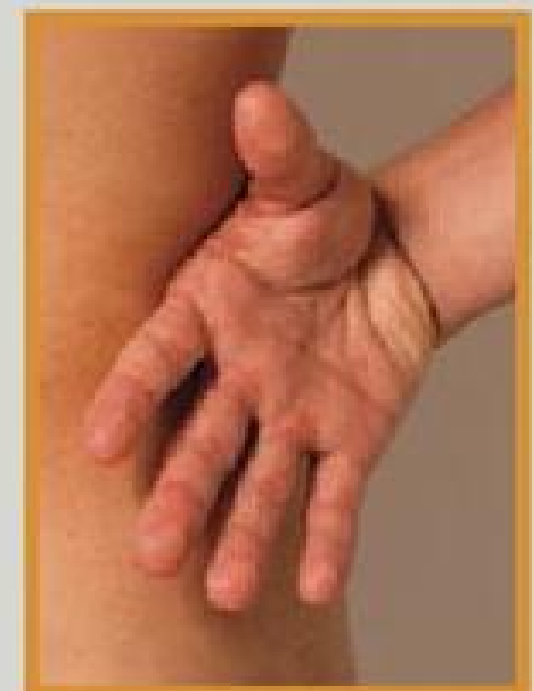

## CREASES AND GAPS OF FINGERS

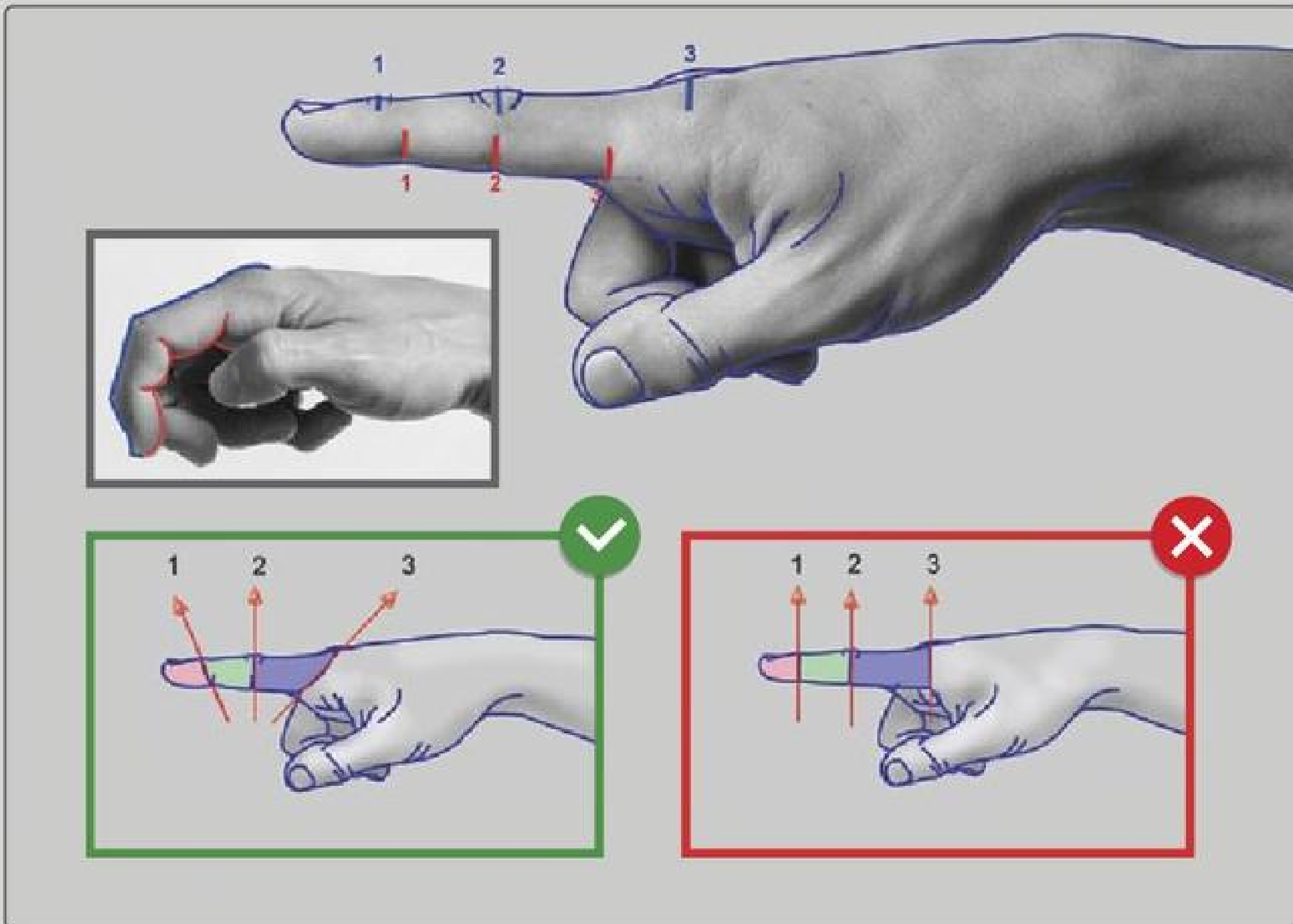

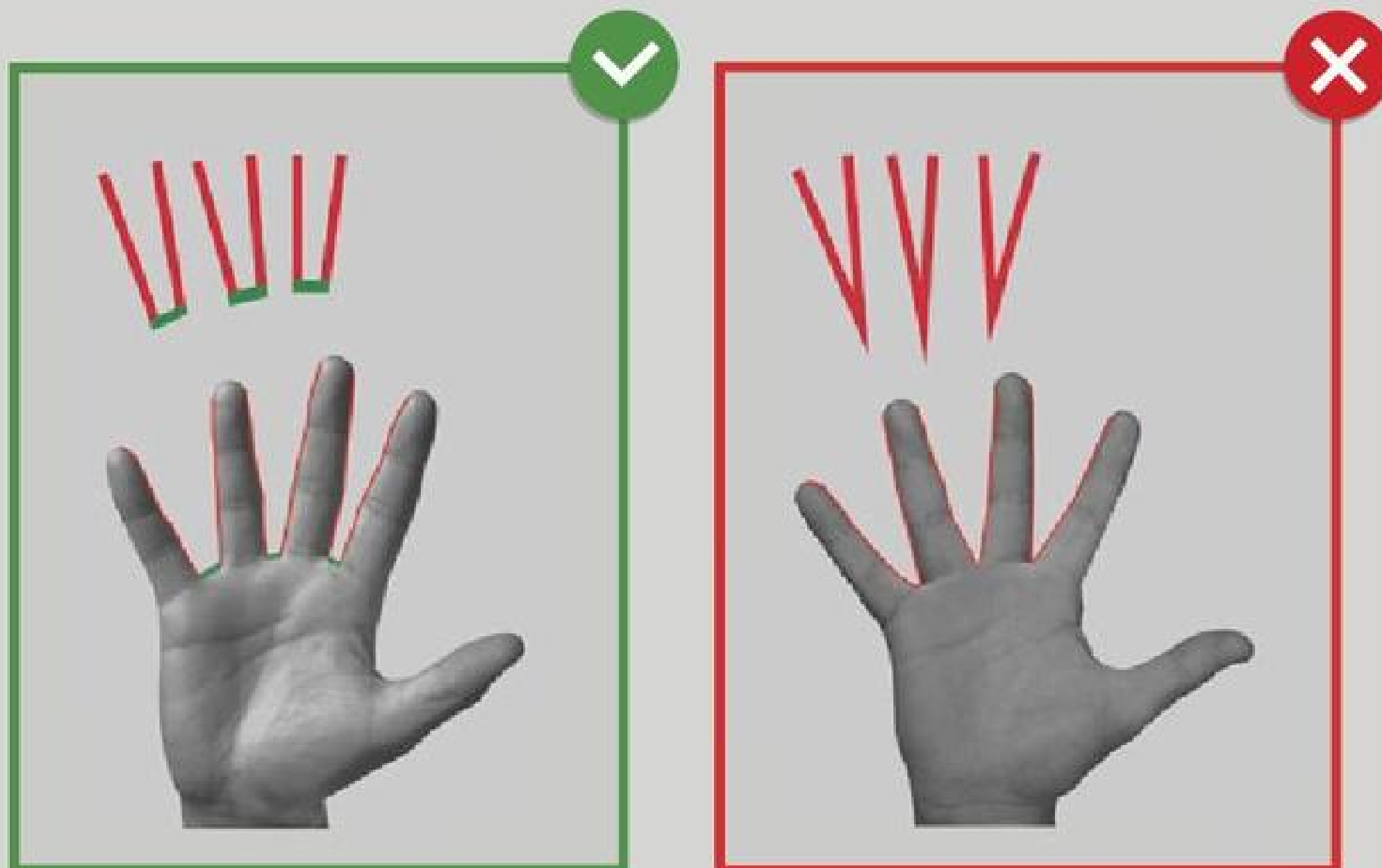

## BENDING AND CONNECTION LINE OF FINGERS



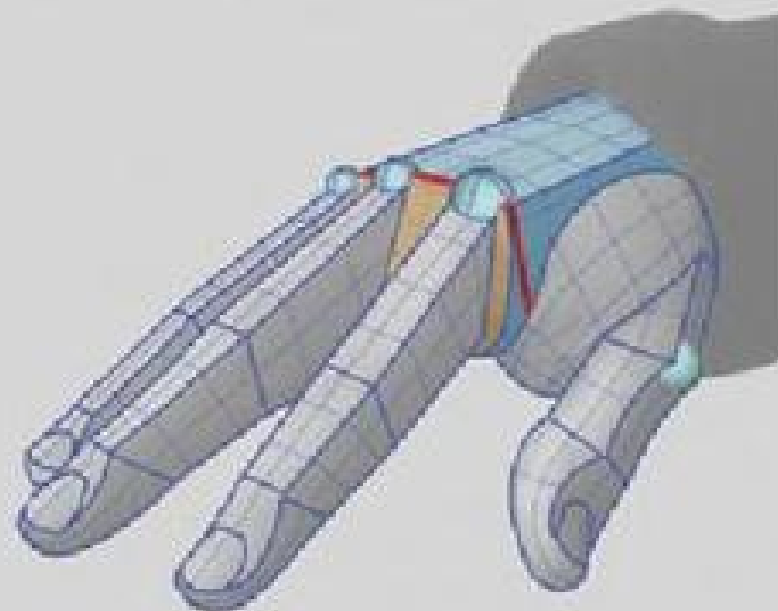

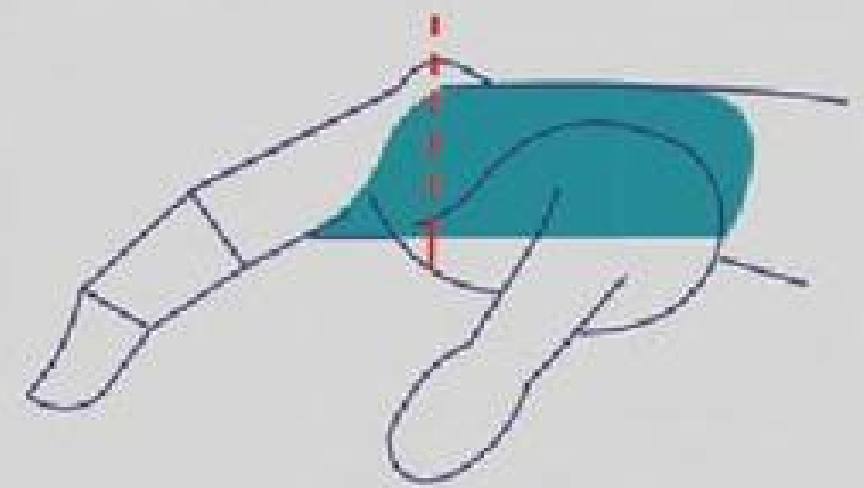

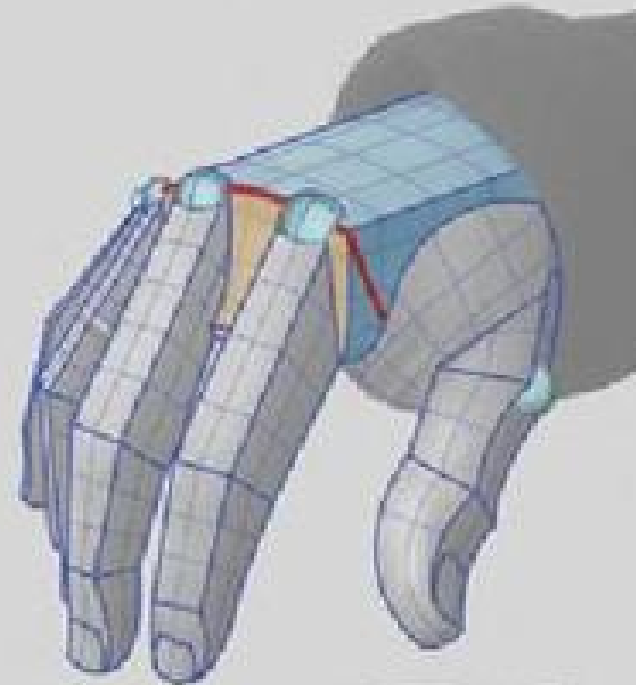

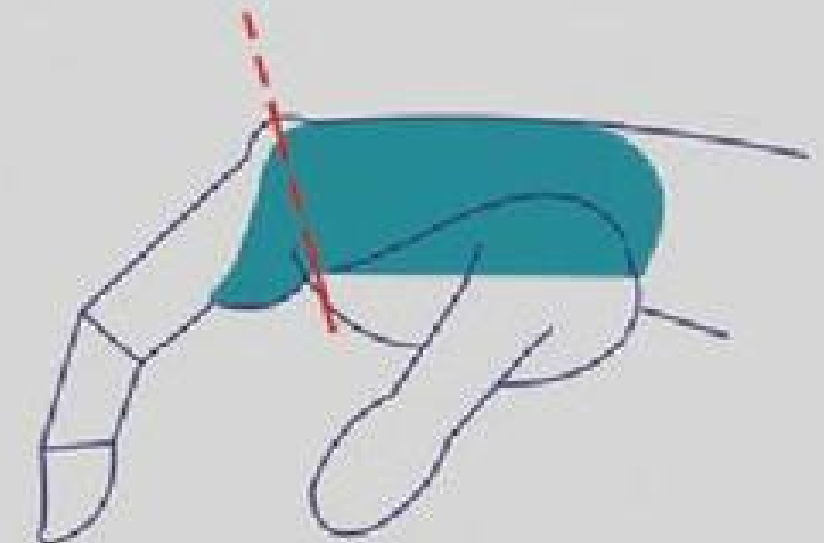

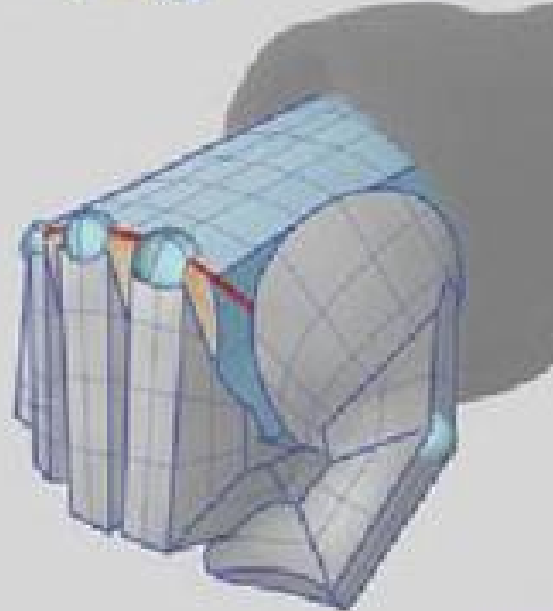

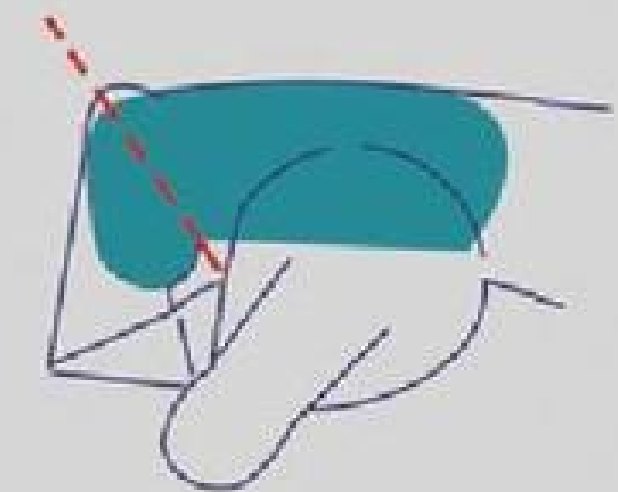

FINGERS ARE SHORTER FROM PALM SIDE OF THE HAND.

**CREASE LINE** ON THE PALM DOES NOT MATCH UP WITH **CONNECTION LINE** WHERE FINGERS JOIN THE BODY OF THE HAND.



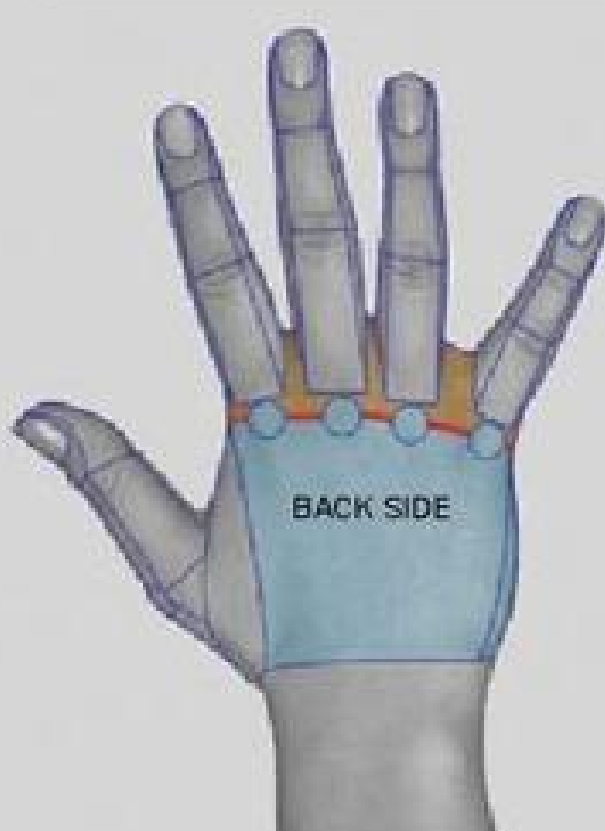

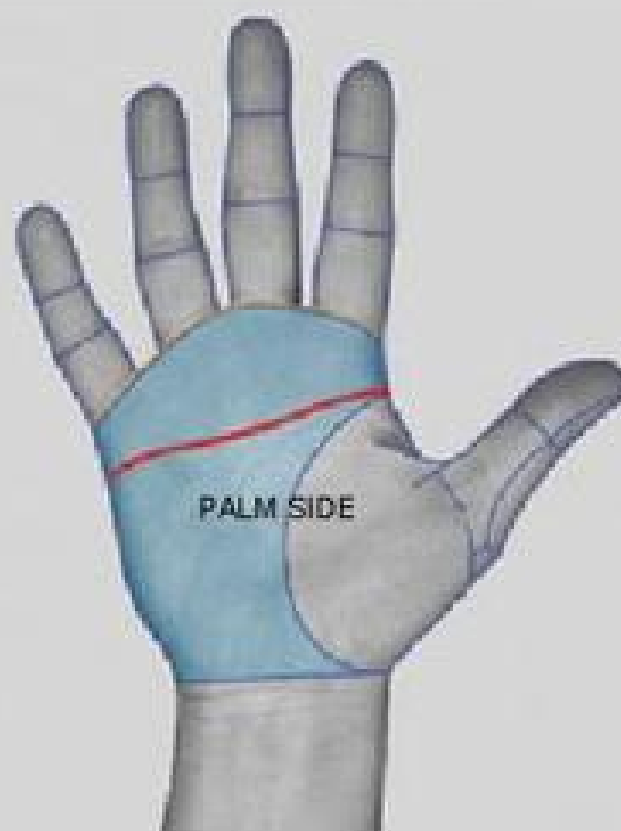

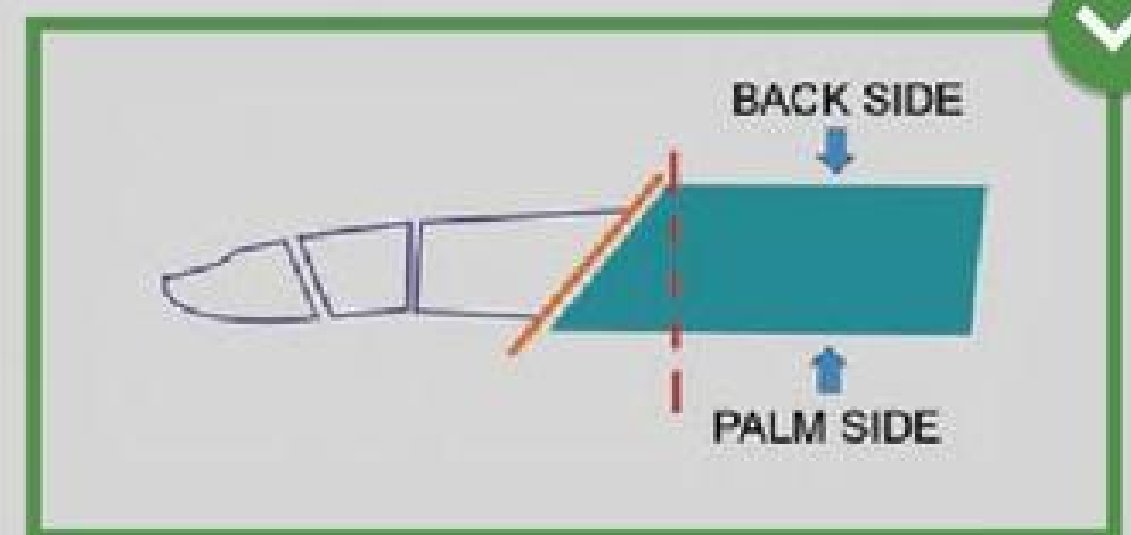

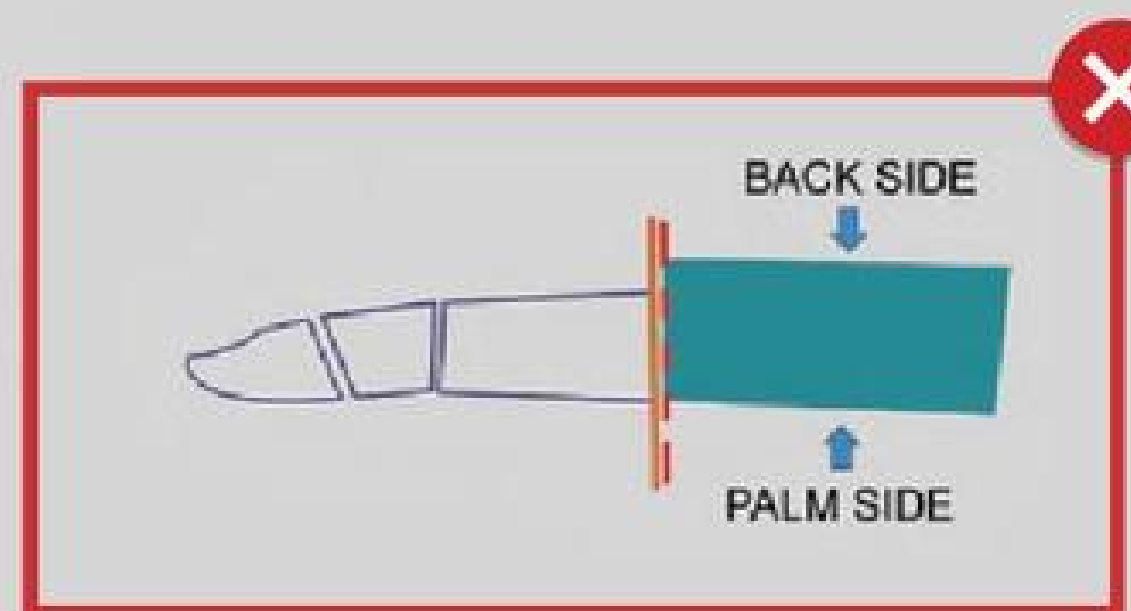

## HOW HANDS AGE





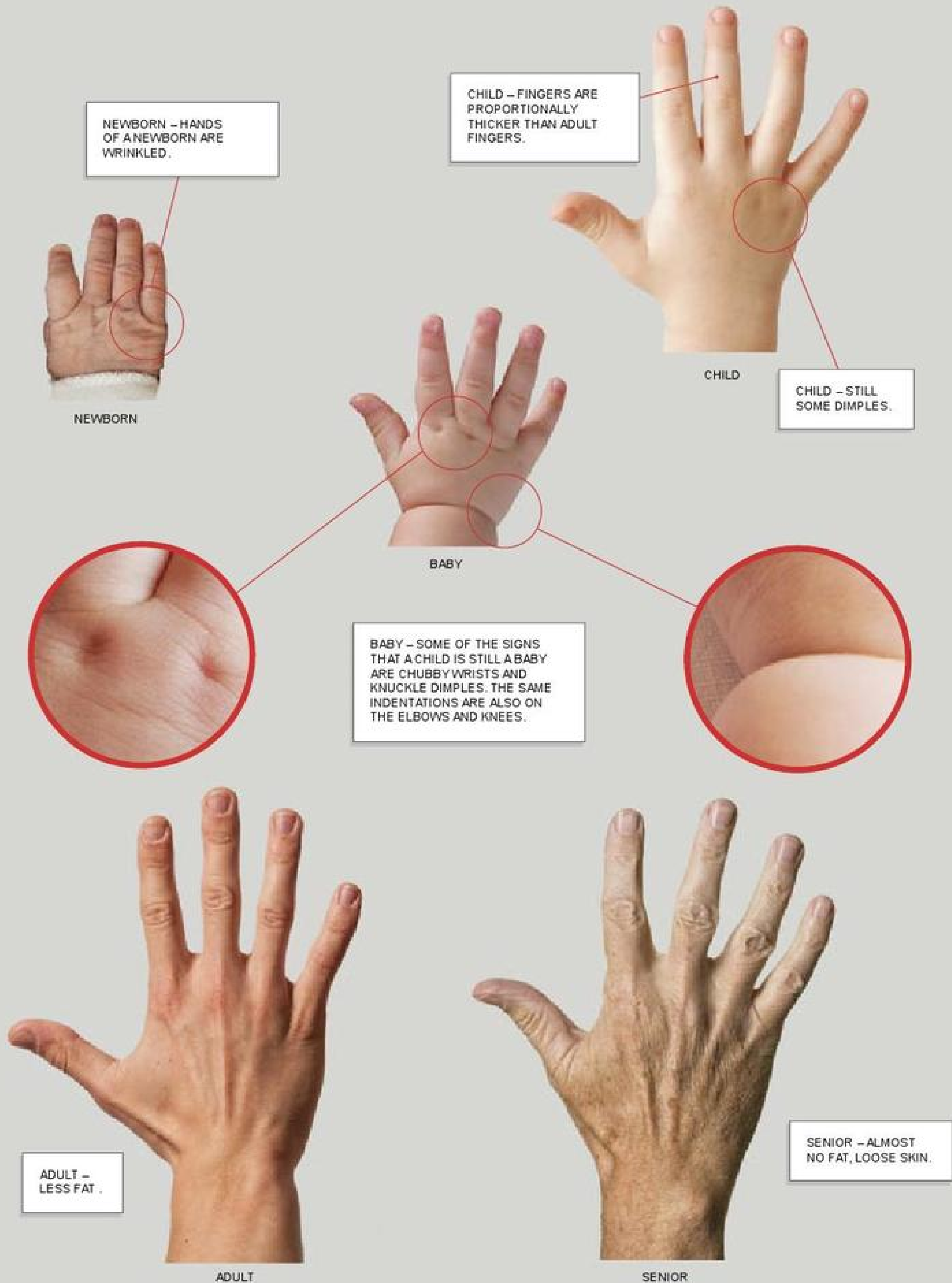

## BONES OF LOWER LIMB

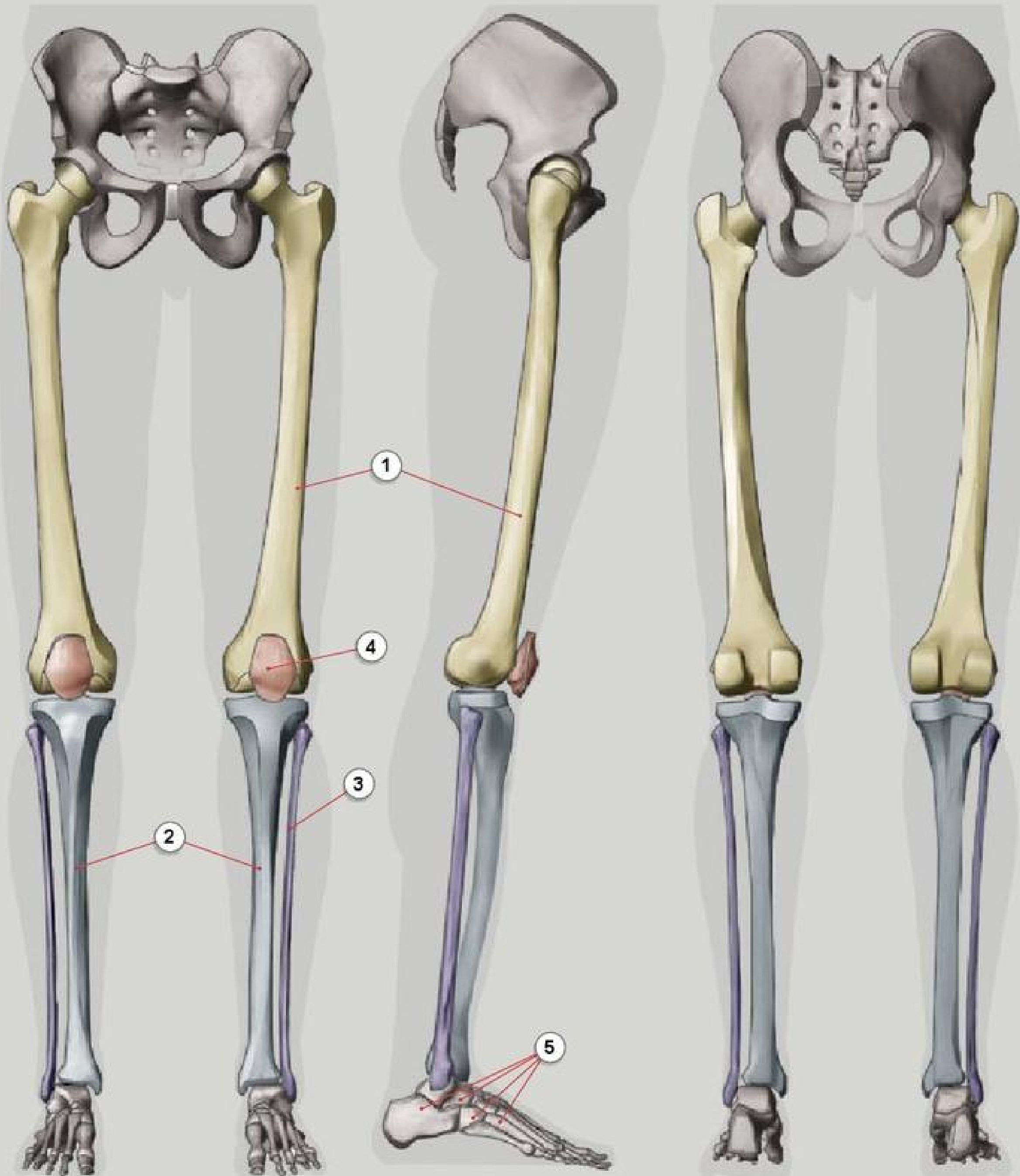

- |                      |                     |          |
|----------------------|---------------------|----------|
| 1 FEMUR              | 2 TIBIA             | 3 FIBULA |
| 4 KNEE CAP (patella) | 5 BONES OF THE FOOT |          |

# BONES OF THE FOOT

i

BACK VIEW



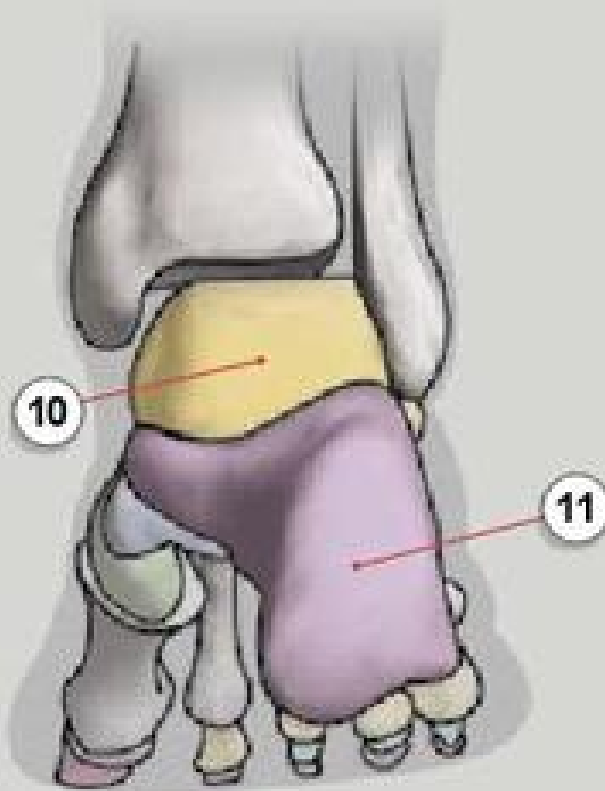

INSIDE VIEW



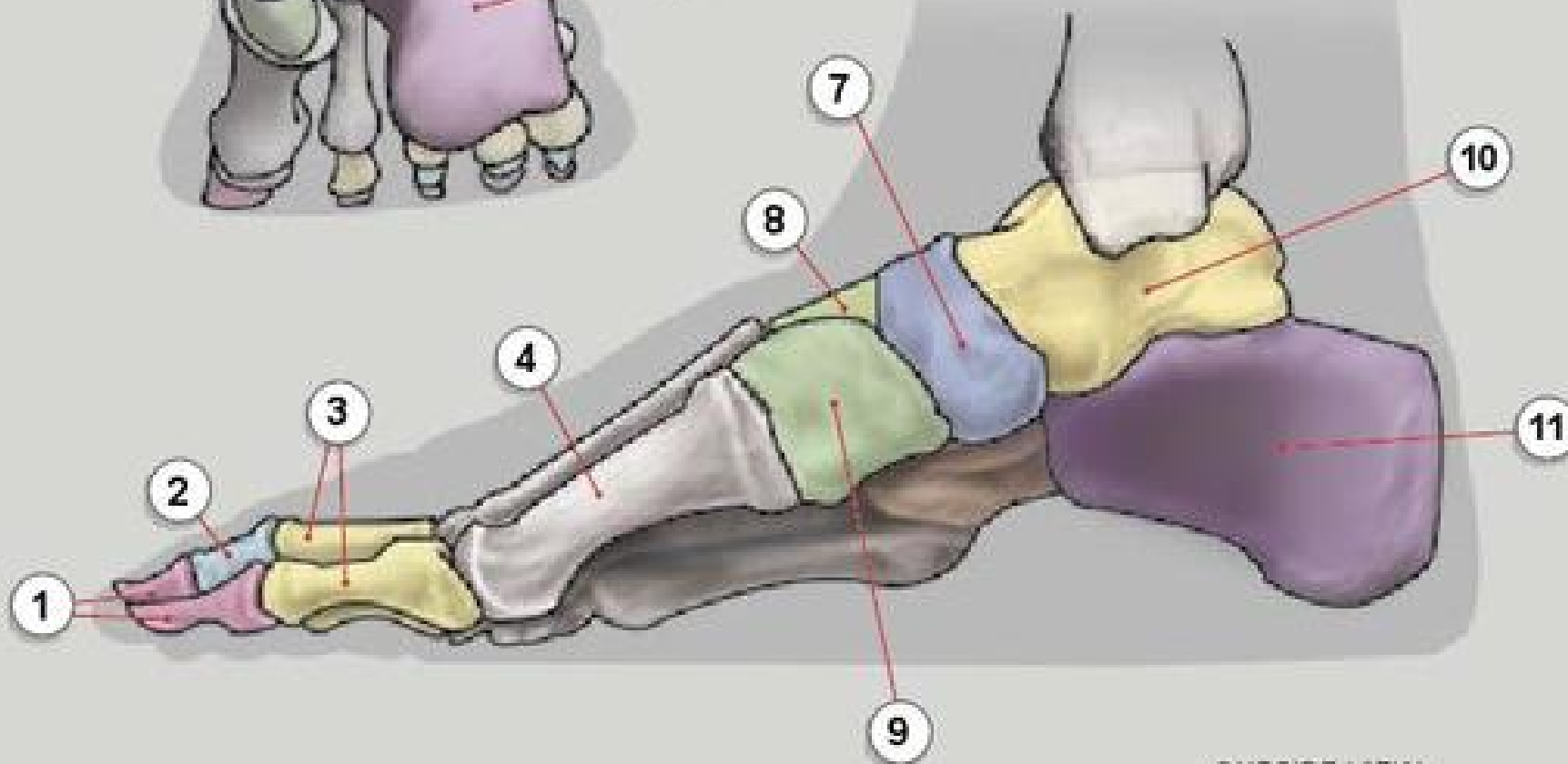

TOP VIEW



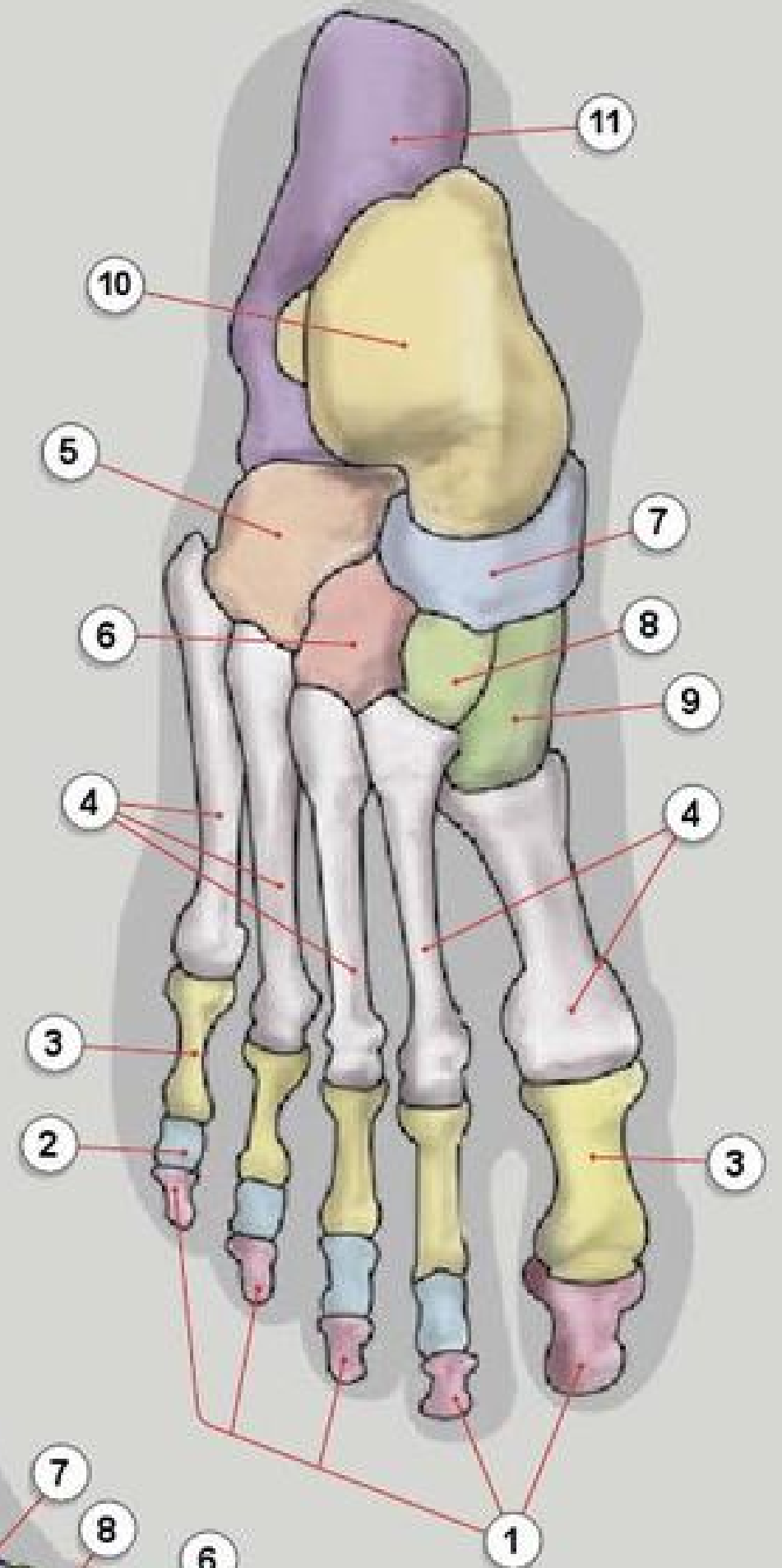

FRONT VIEW



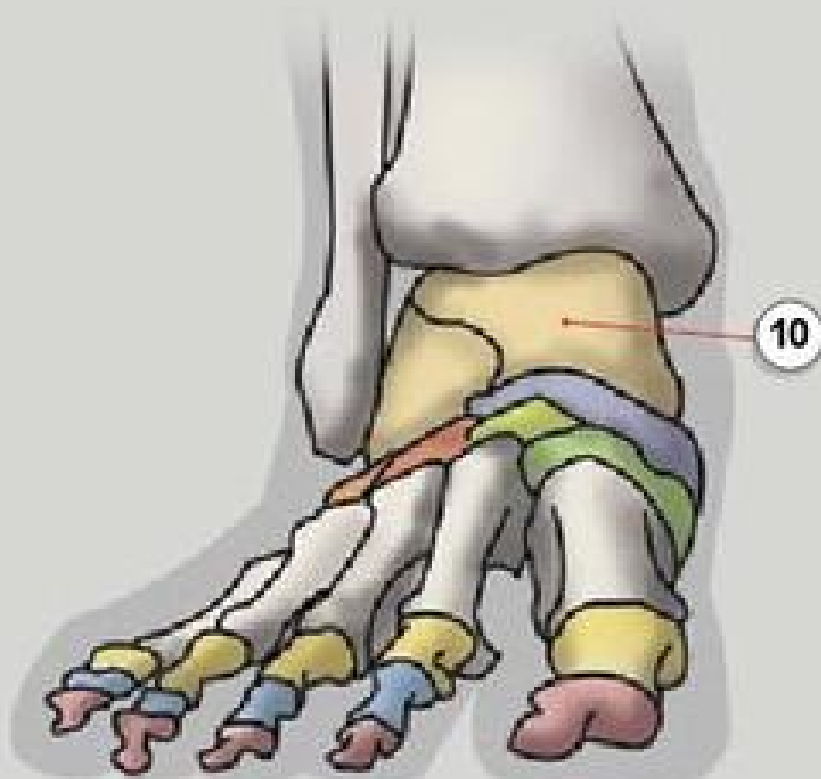

OUTSIDE VIEW

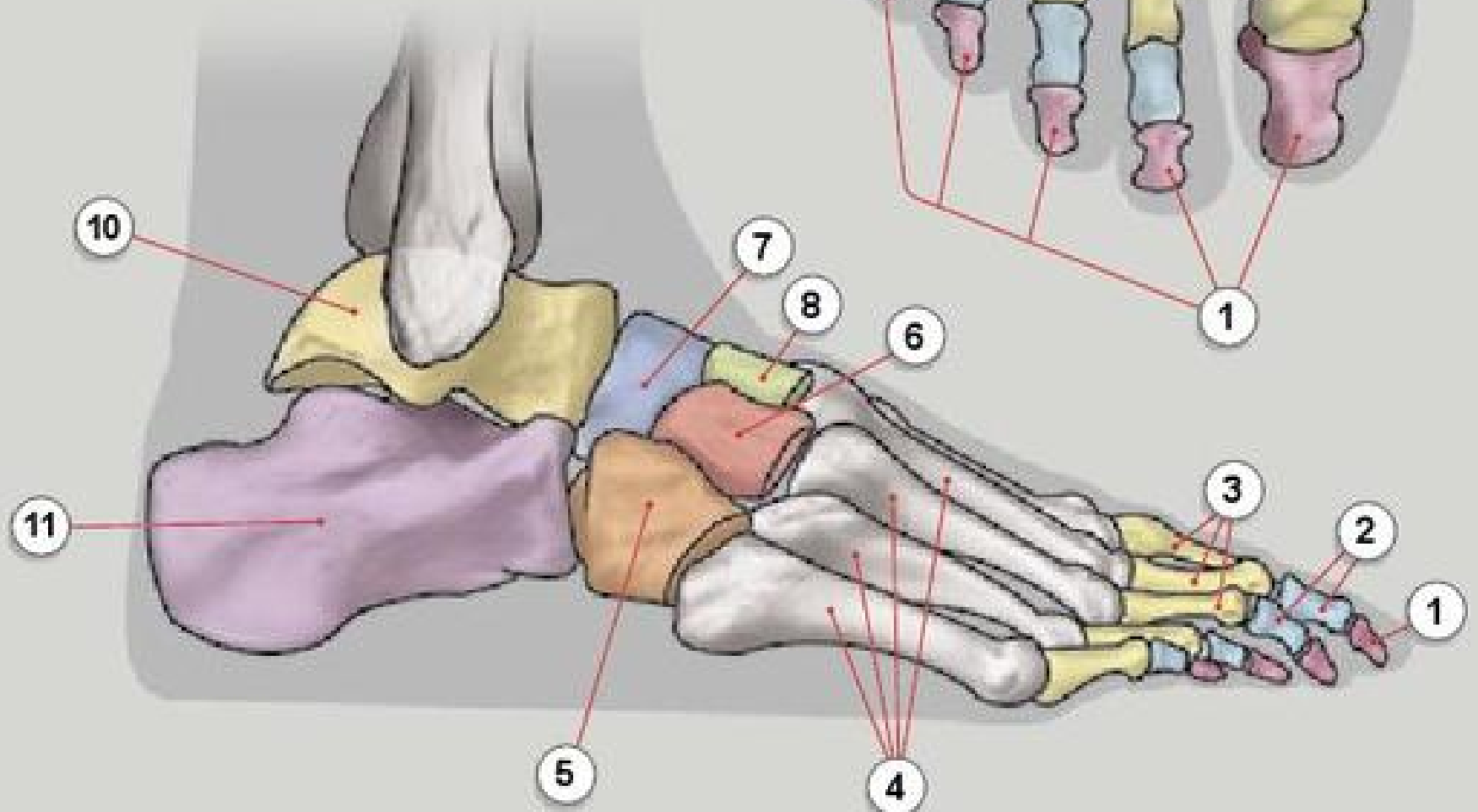

- |                      |                          |                          |
|----------------------|--------------------------|--------------------------|
| 1 DISTAL PHALANGES   | 5 CUBOID                 | 9 MEDIAL CUNEIFORM       |
| 2 MIDDLE PHALANGES   | 6 LATERAL CUNEIFORM      | 10 TALUS                 |
| 3 PROXIMAL PHALANGES | 7 NAVICULAR              | 11 HEEL BONE (calcaneus) |
| 4 METATARSAL BONES   | 8 INTERMEDIATE CUNEIFORM |                          |



# MUSCLES OF LOWER LIMB

i



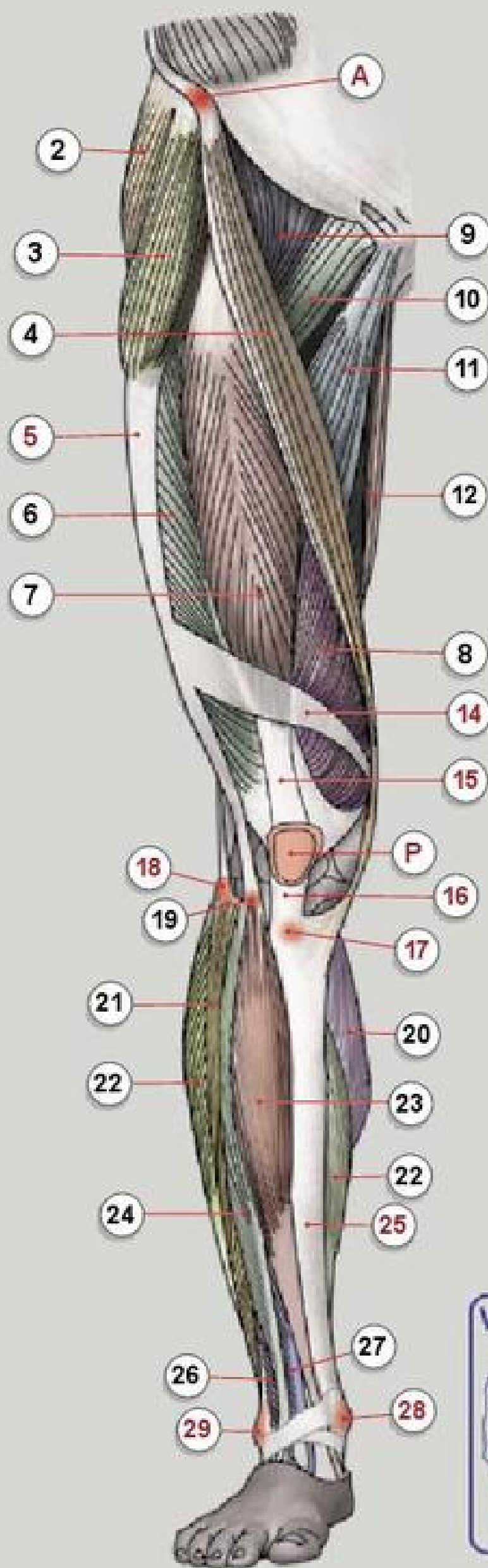

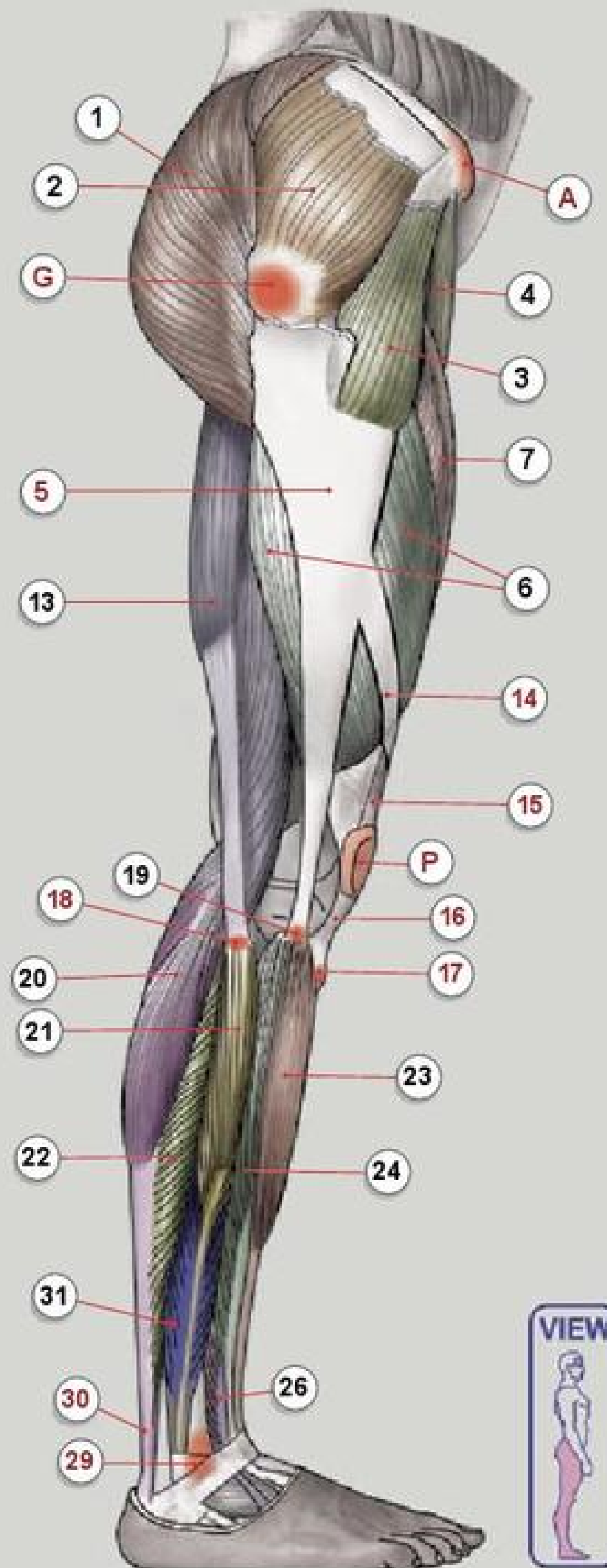

|                               |                           |                             |
|-------------------------------|---------------------------|-----------------------------|
| <b>A</b> A.S.I.S.             | <b>5</b> ILIOTIBIAL BAND  | <b>12</b> GRACILIS          |
| <b>G</b> GREATER TROCHANTER   | <b>6</b> VASTUS LATERALIS | <b>13</b> BICEPS FEMORIS    |
| <b>P</b> KNEE CAP (PATELLA)   | <b>7</b> RECTUS FEMORIS   | <b>14</b> RICHER'S BAND     |
| <b>1</b> GLUTEUS MAXIMUS      | <b>8</b> VASTUS MEDIALIS  | <b>15</b> QUADRICEPS TENDON |
| <b>2</b> GLUTEUS MEDIUS       | <b>9</b> ILIOPSOAS        | <b>16</b> PATELLAR LIGAMENT |
| <b>3</b> TENSOR FASCIAE LATAE | <b>10</b> PECTINEUS       | <b>17</b> TIBIAL TUBEROSITY |
| <b>4</b> SARTORIUS            | <b>11</b> ADDUCTOR LONGUS | <b>18</b> HEAD OF FIBULA    |

# MUSCLES OF LOWER LIMB

i

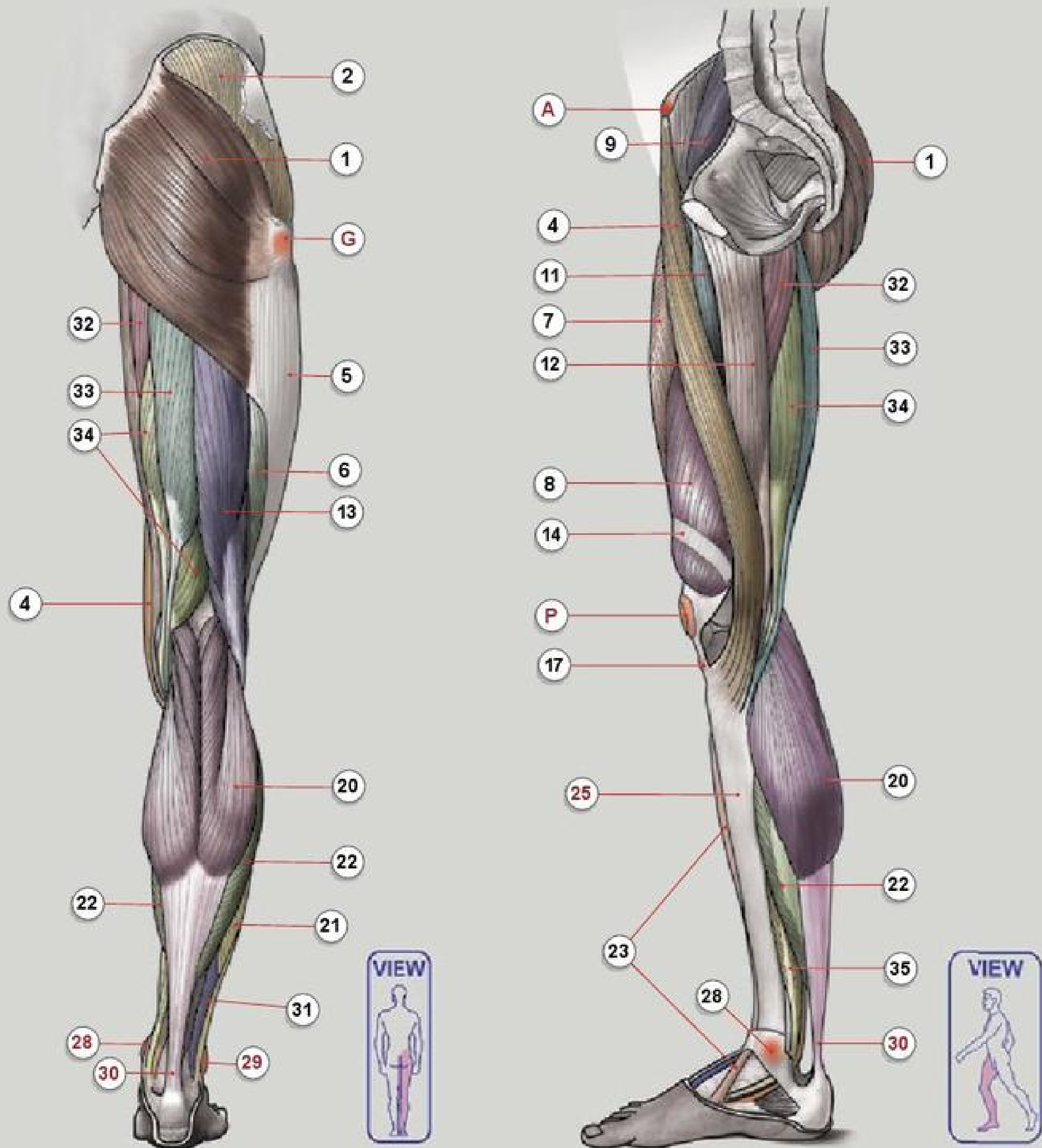

- |                              |                                 |                            |
|------------------------------|---------------------------------|----------------------------|
| 19 LATERAL TIBIAL CONDYLE    | 25 MEDIAL SURFACE OF TIBIA      | 31 PERONEUS BREVIS         |
| 20 GASTROCNEMIUS             | 26 PERONEUS TERTIUS             | 32 ADDUCTOR MAGNUS         |
| 21 PERONEUS LONGUS           | 27 EXTENSOR HALLUCIS LONGUS     | 33 SEMITENDINOSUS          |
| 22 SOLEUS                    | 28 MEDIAL ANKLE (M. MALLEOLUS)  | 34 SEMIMEMBRANOSUS         |
| 23 TIBIALIS ANTERIOR         | 29 LATERAL ANKLE (L. MALLEOLUS) | 35 FLEXOR DIGITORUM LONGUS |
| 24 EXTENSOR DIGITORUM LONGUS | 30 ACHILLES TENDON              |                            |

## 3D SCAN OF RIGHT LEG

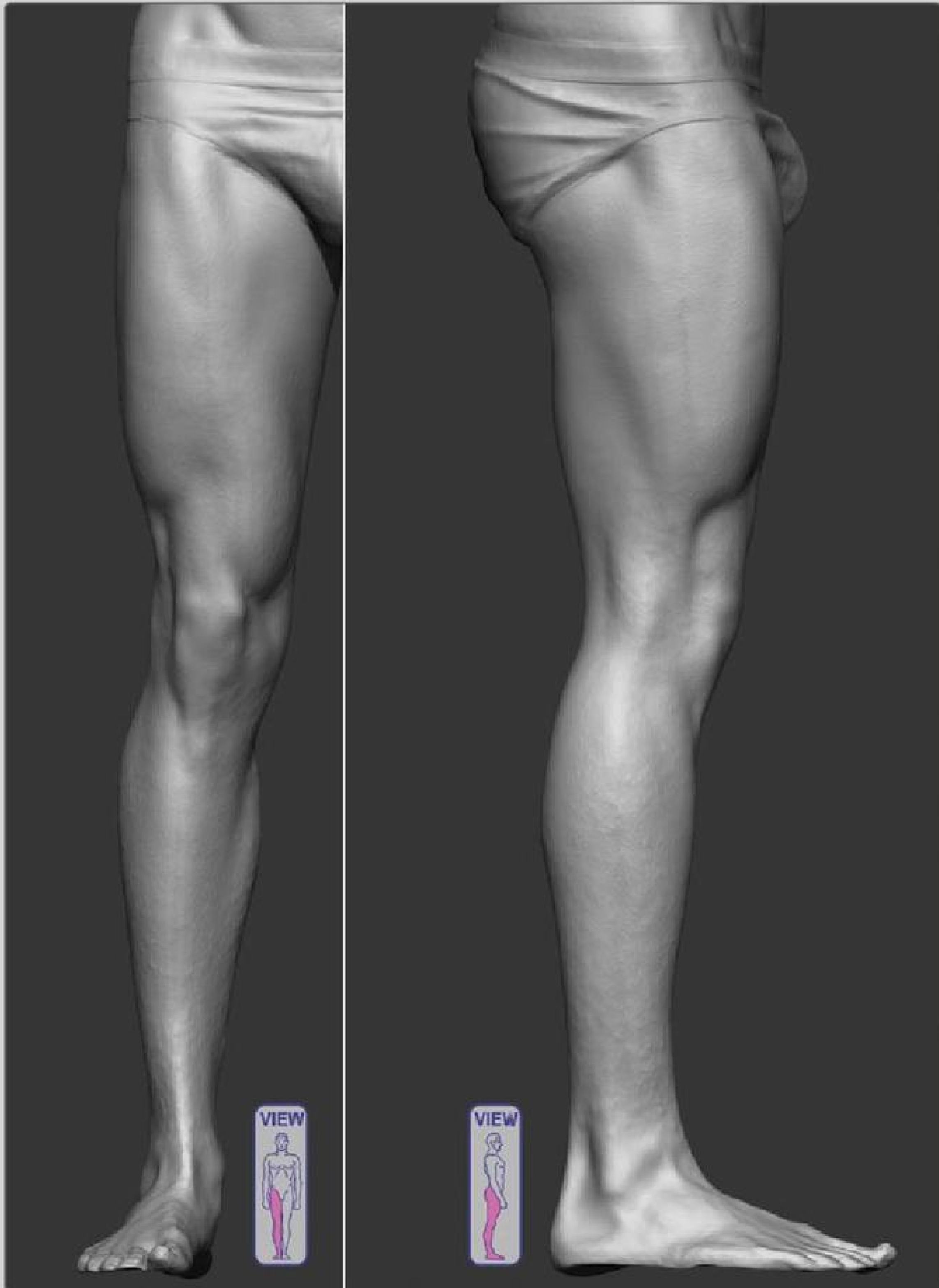

## 3D SCAN OF RIGHT LEG

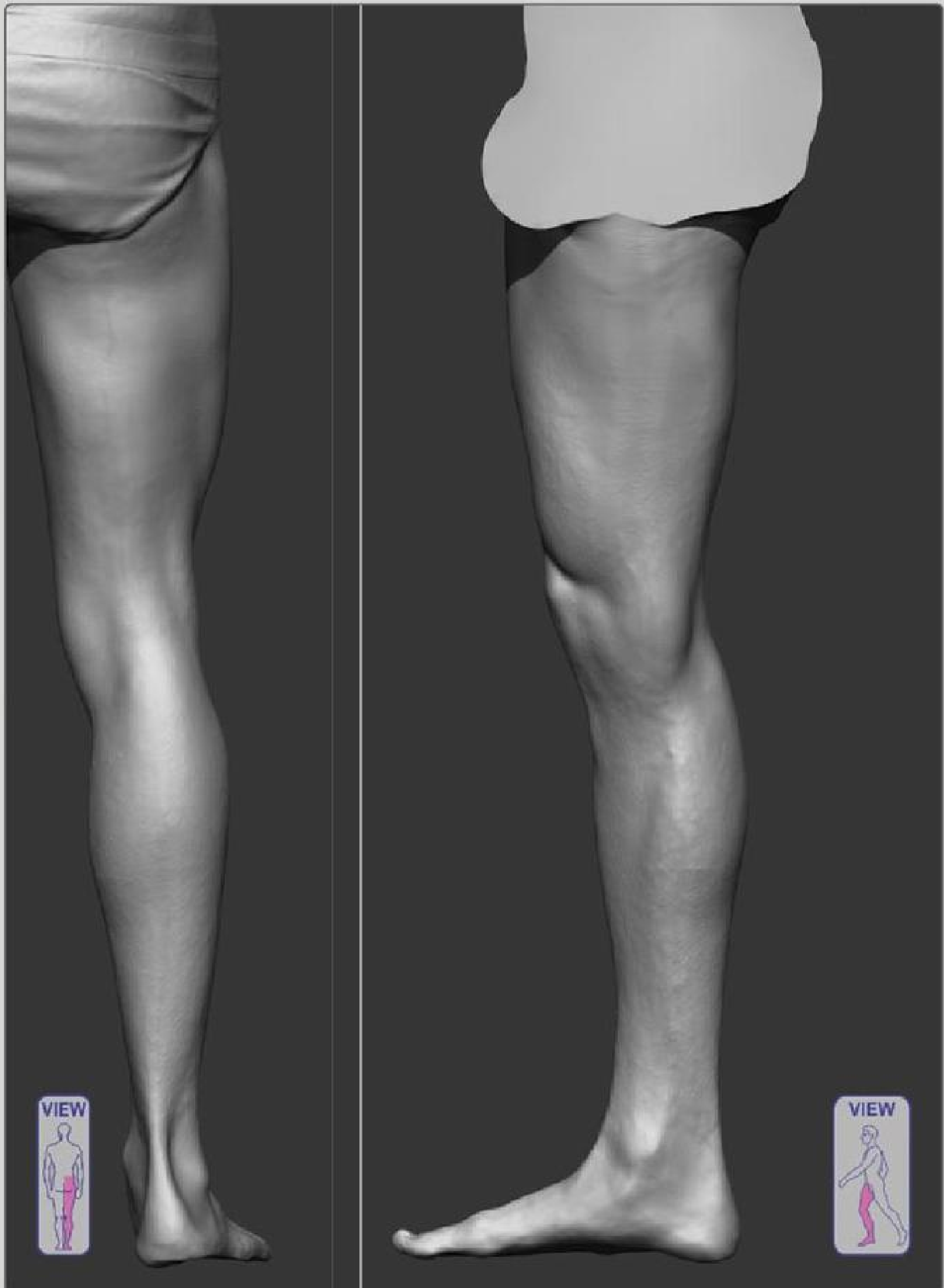

## BONY LANDMARKS OF LOWER LIMB

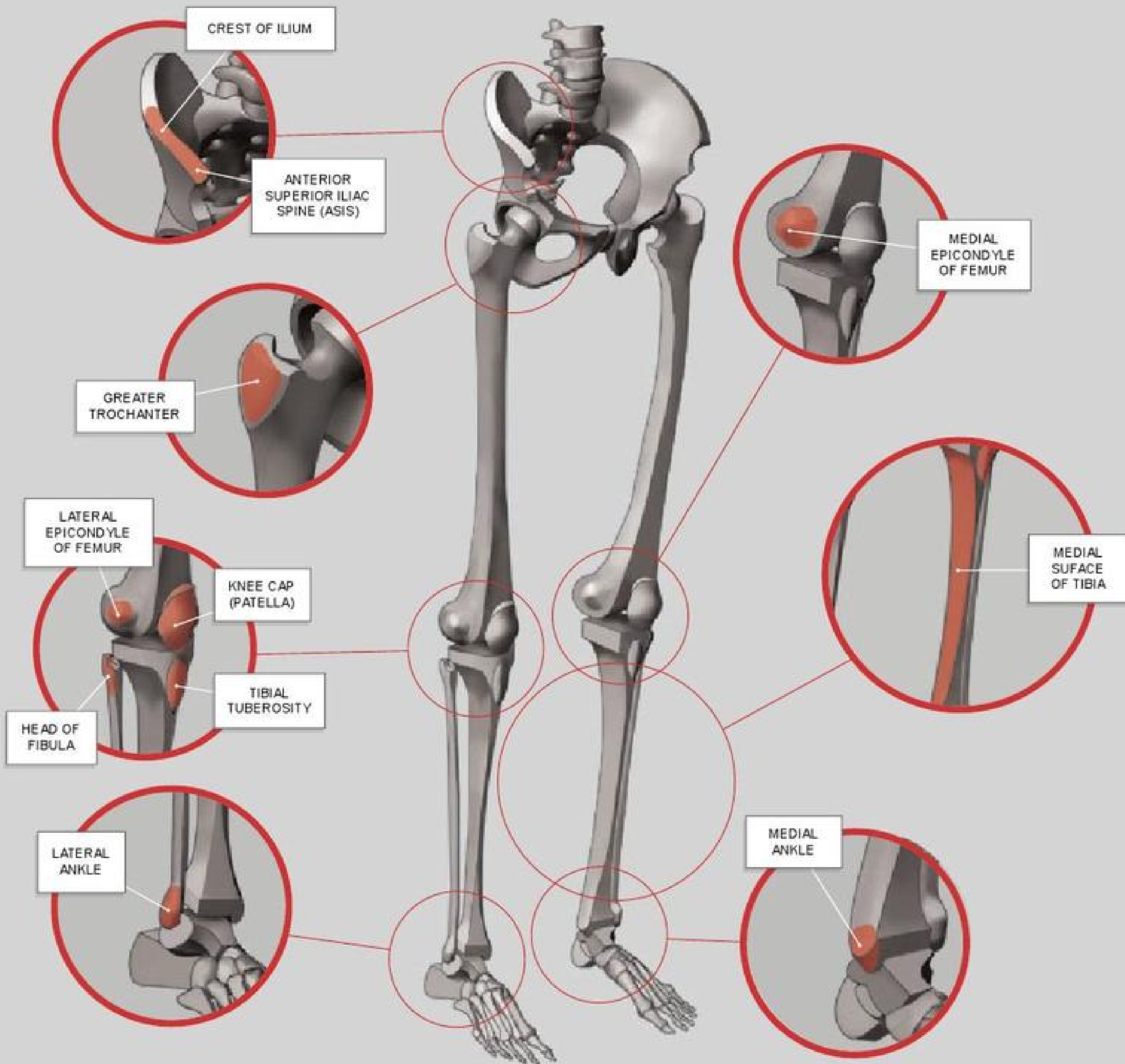

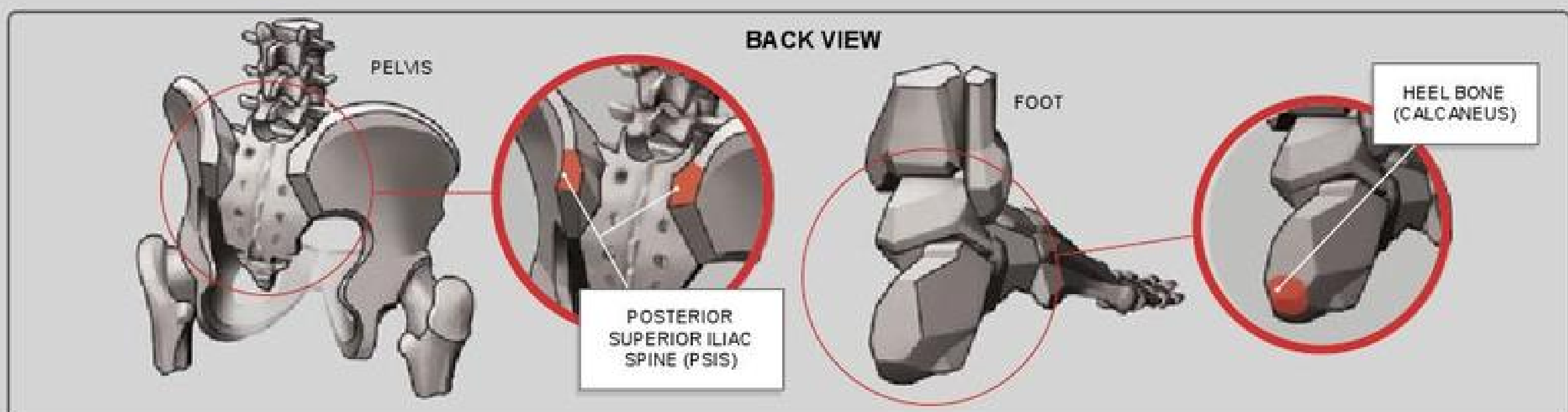

## BONY LANDMARKS OF PELVIS



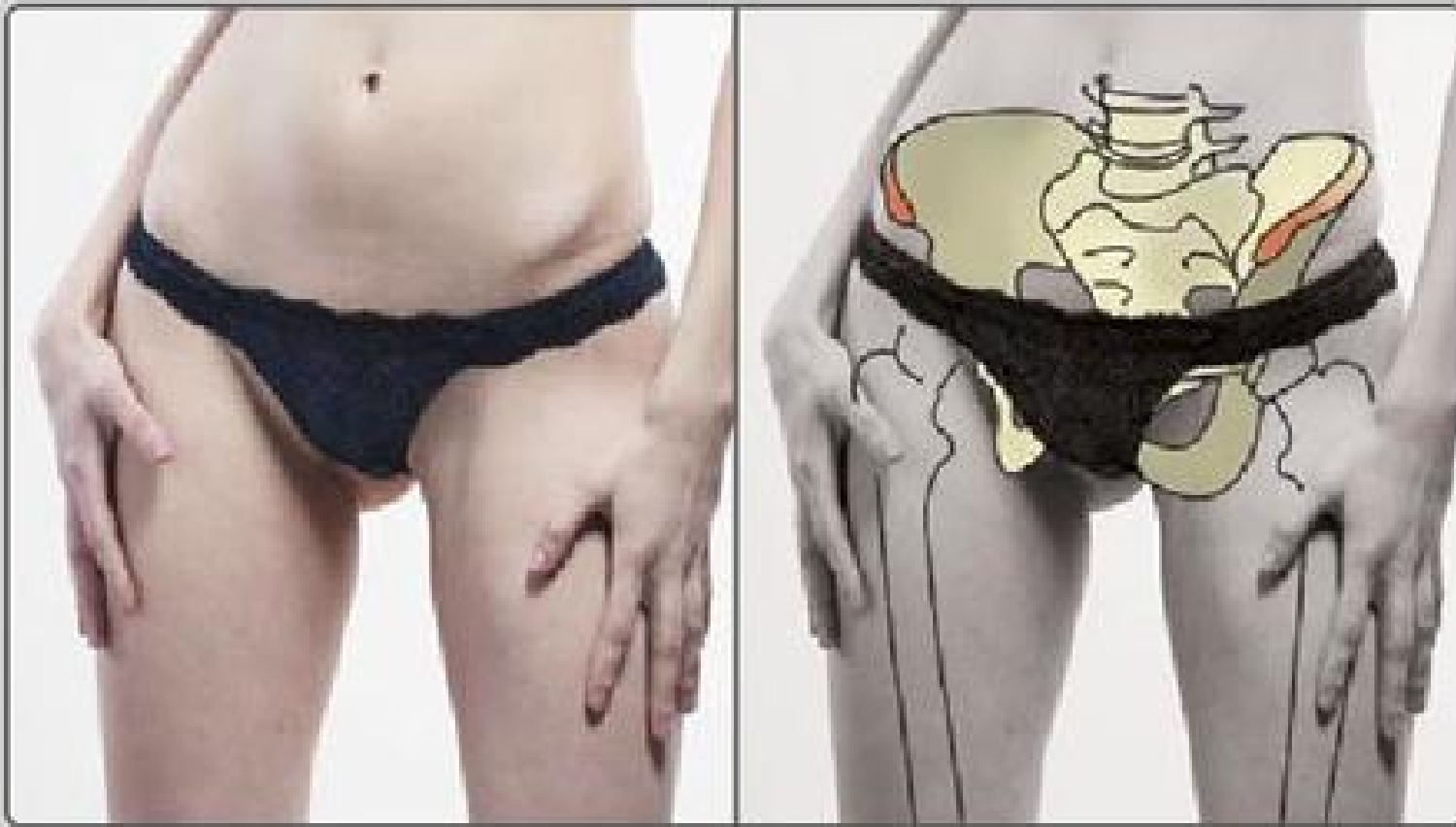

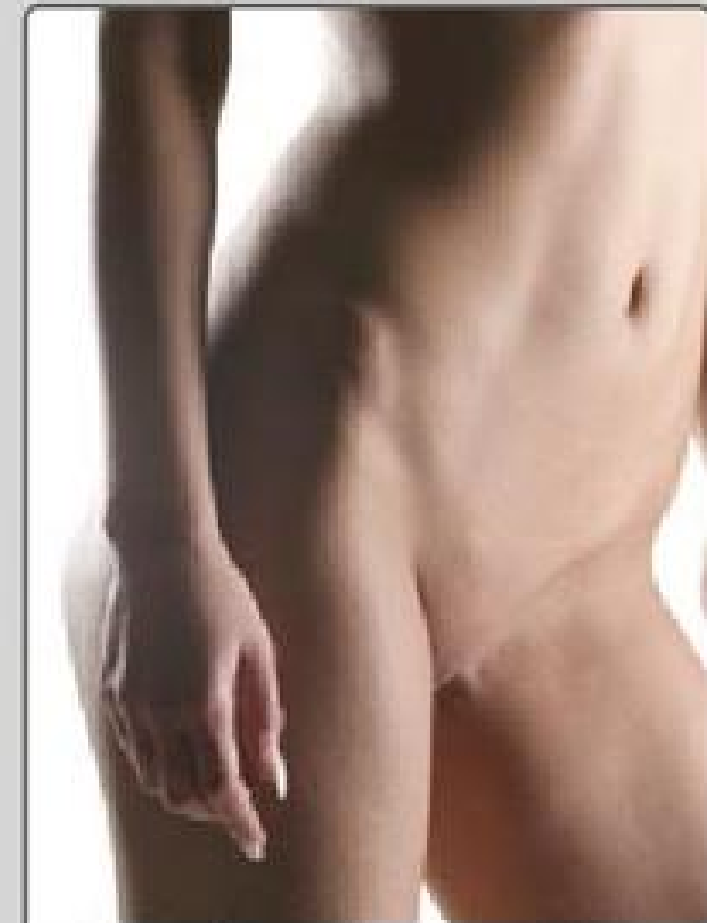

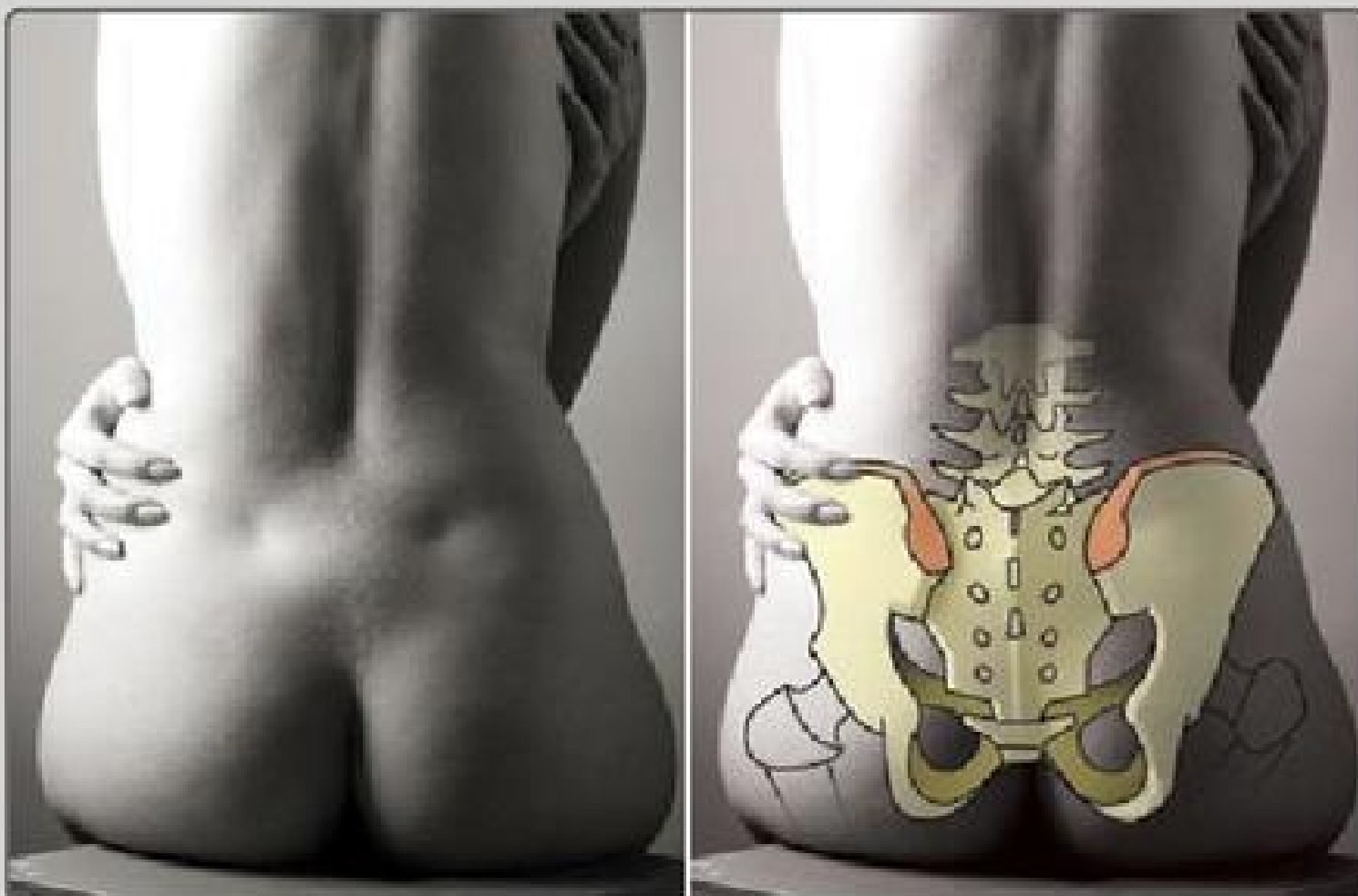

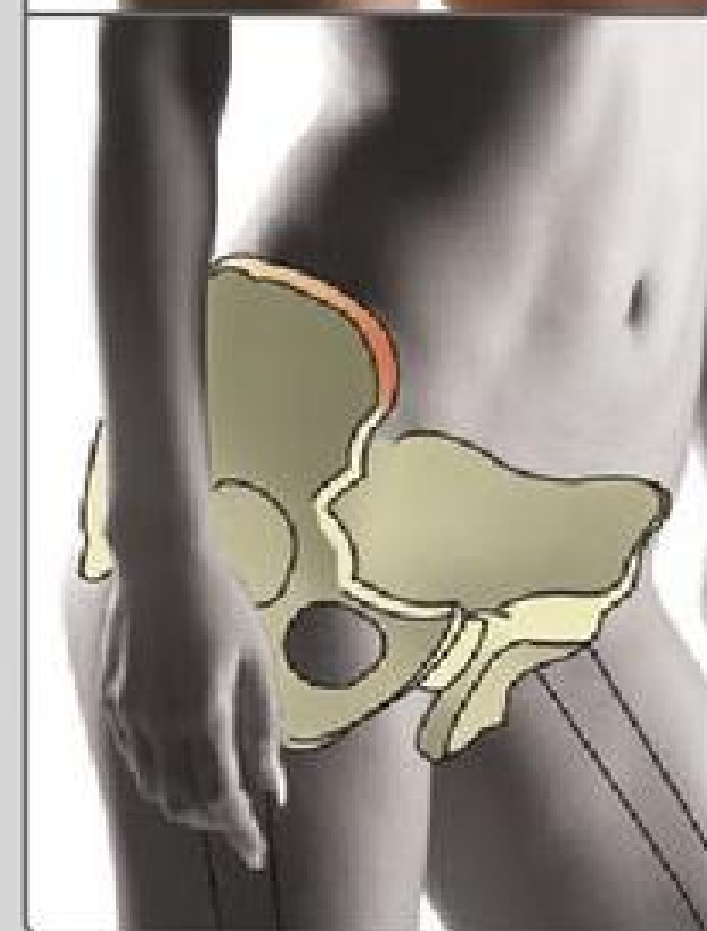

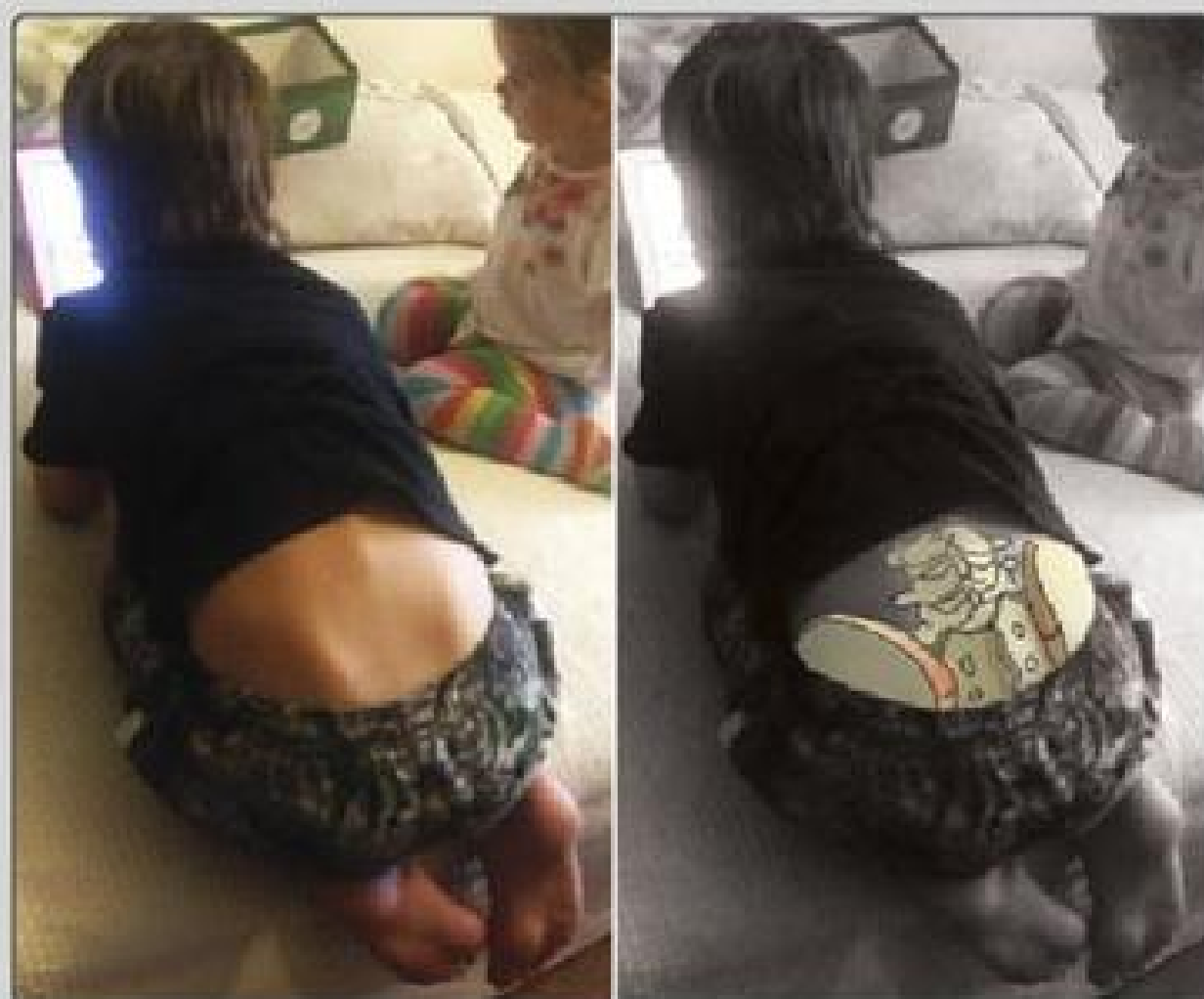

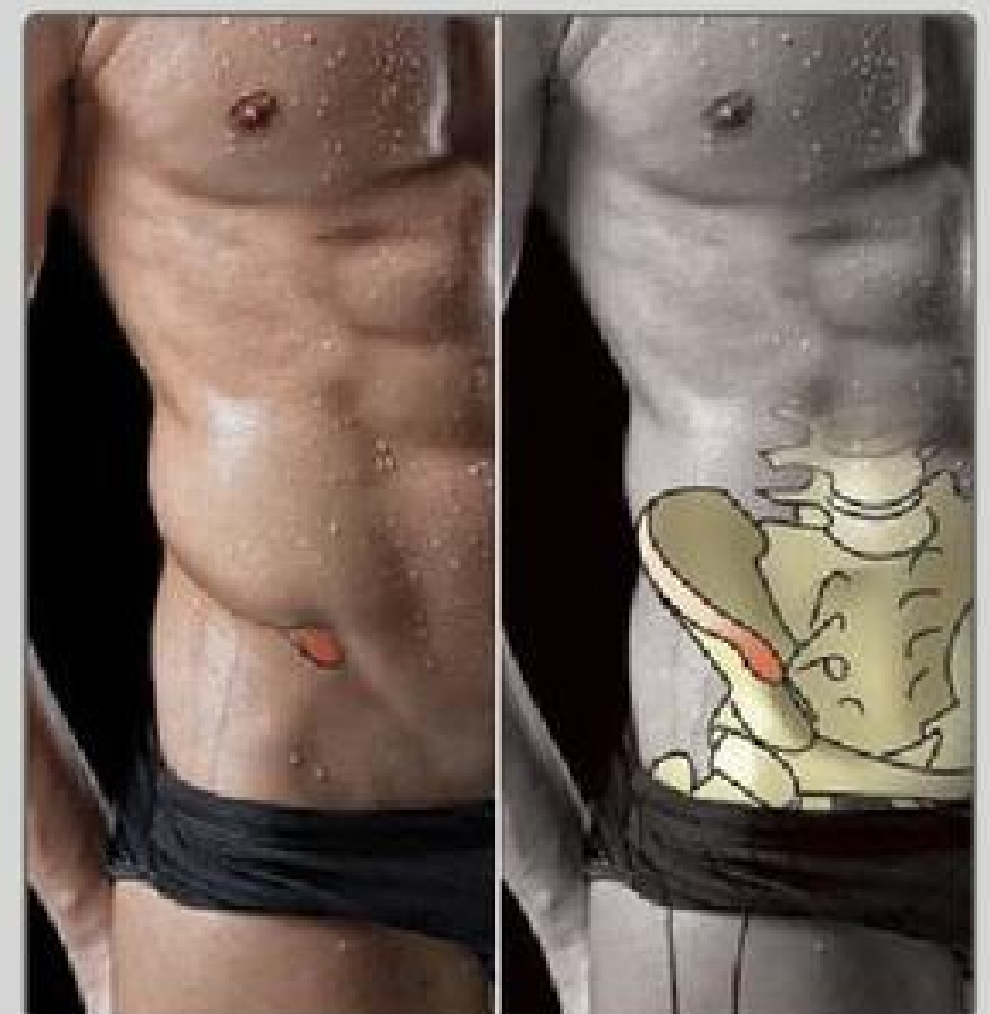

## BONY LANDMARKS OF LOWER LIMB

### GREATER TROCHANTER



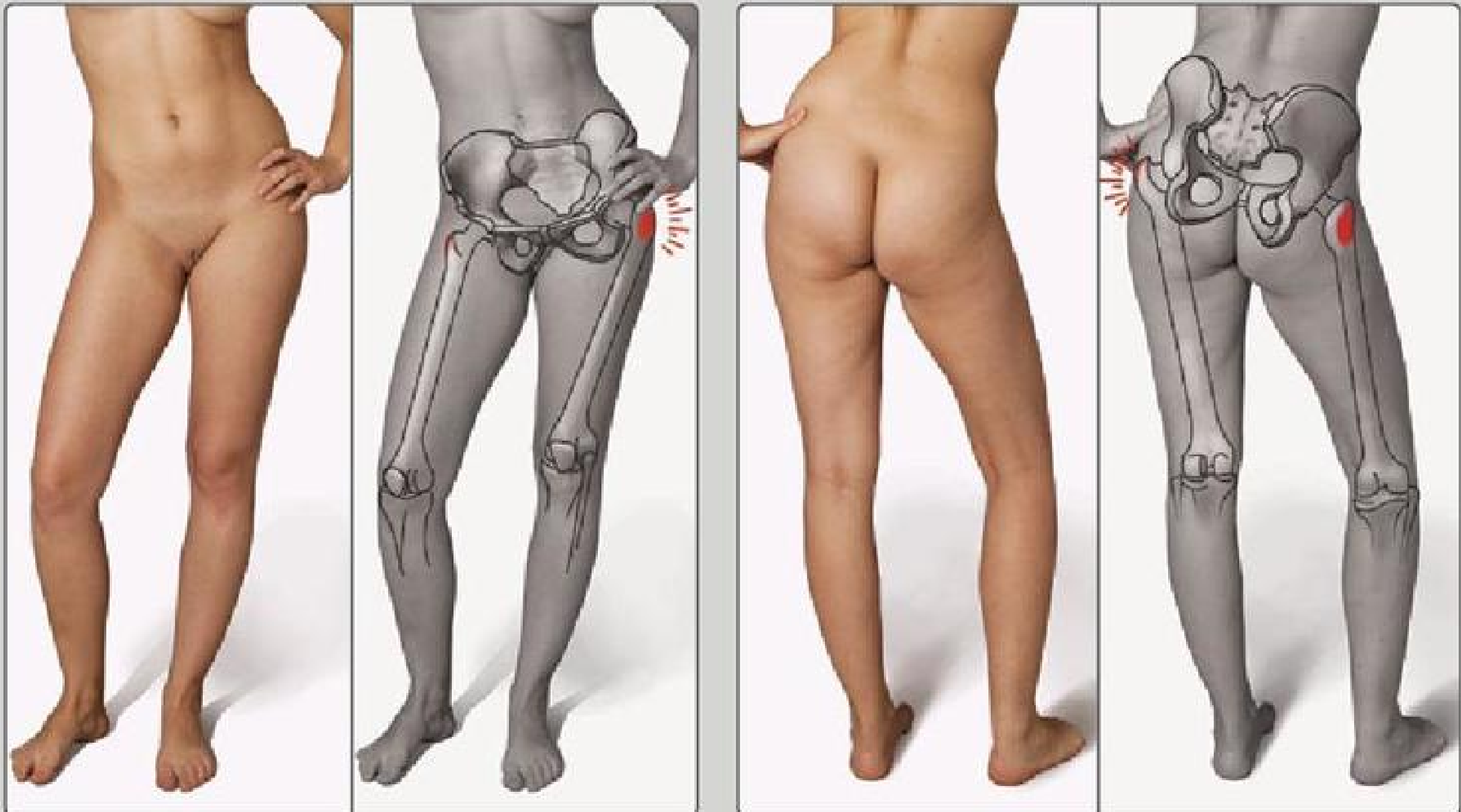

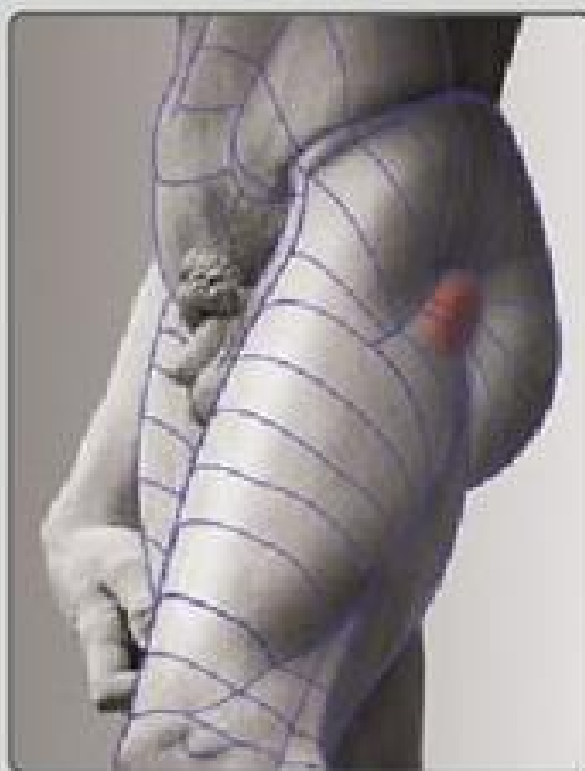

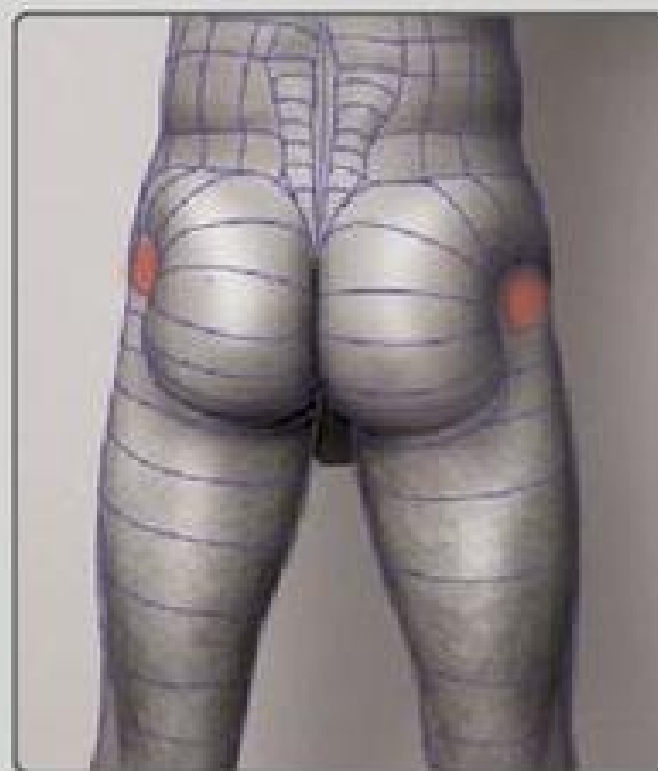

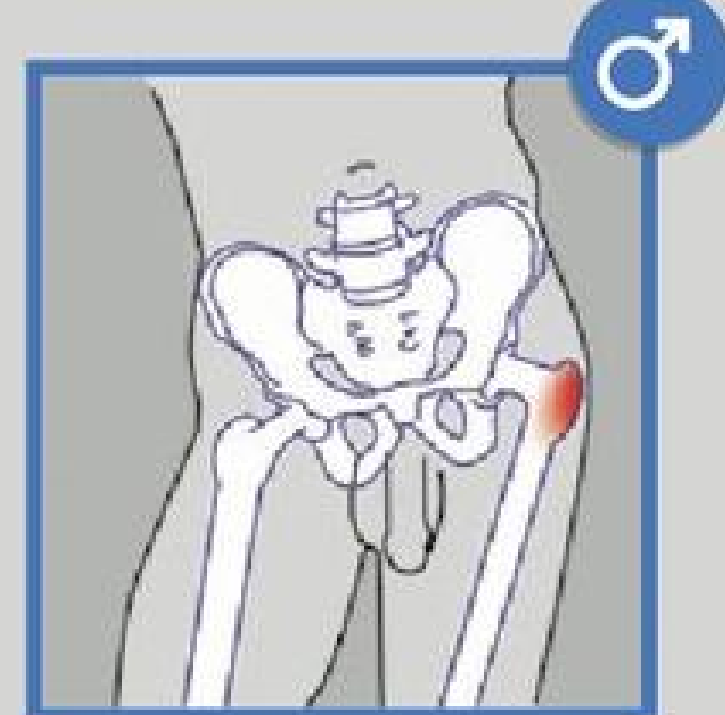

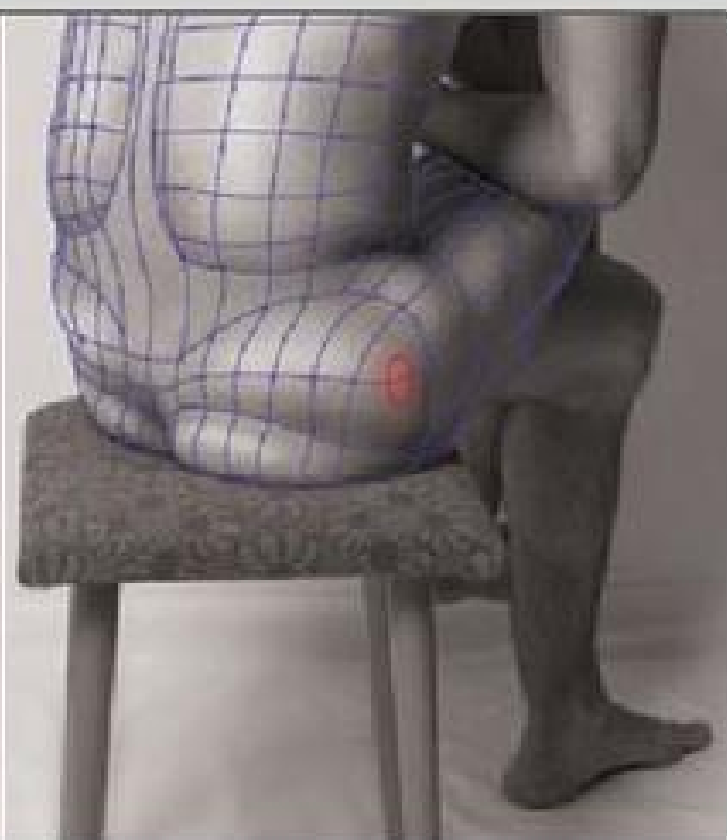

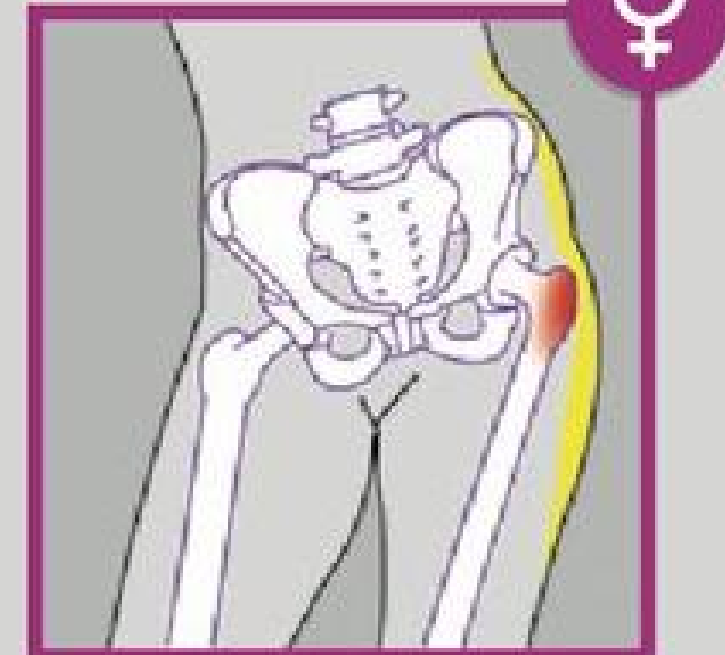

IN FEMALE HIPs, **SUBCUTANEOUS FAT** COVERS GT AT THE TOP OF FEMUR AND THEREFORE MAKES IT LESS PROMINENT.



## MALE LEG SHAPES





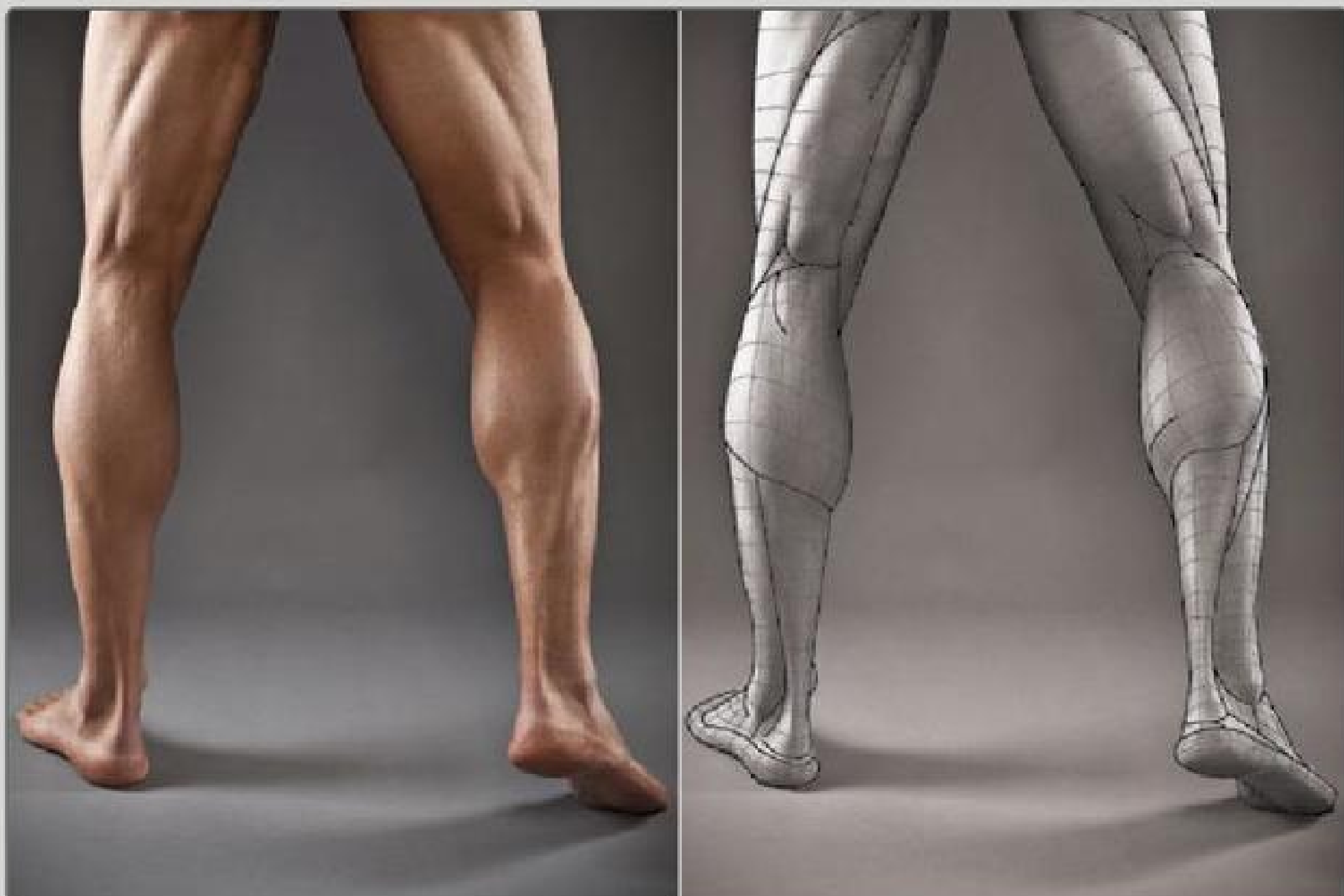

## QUADS

(QUADRICEPS FEMORIS MUSCLE)



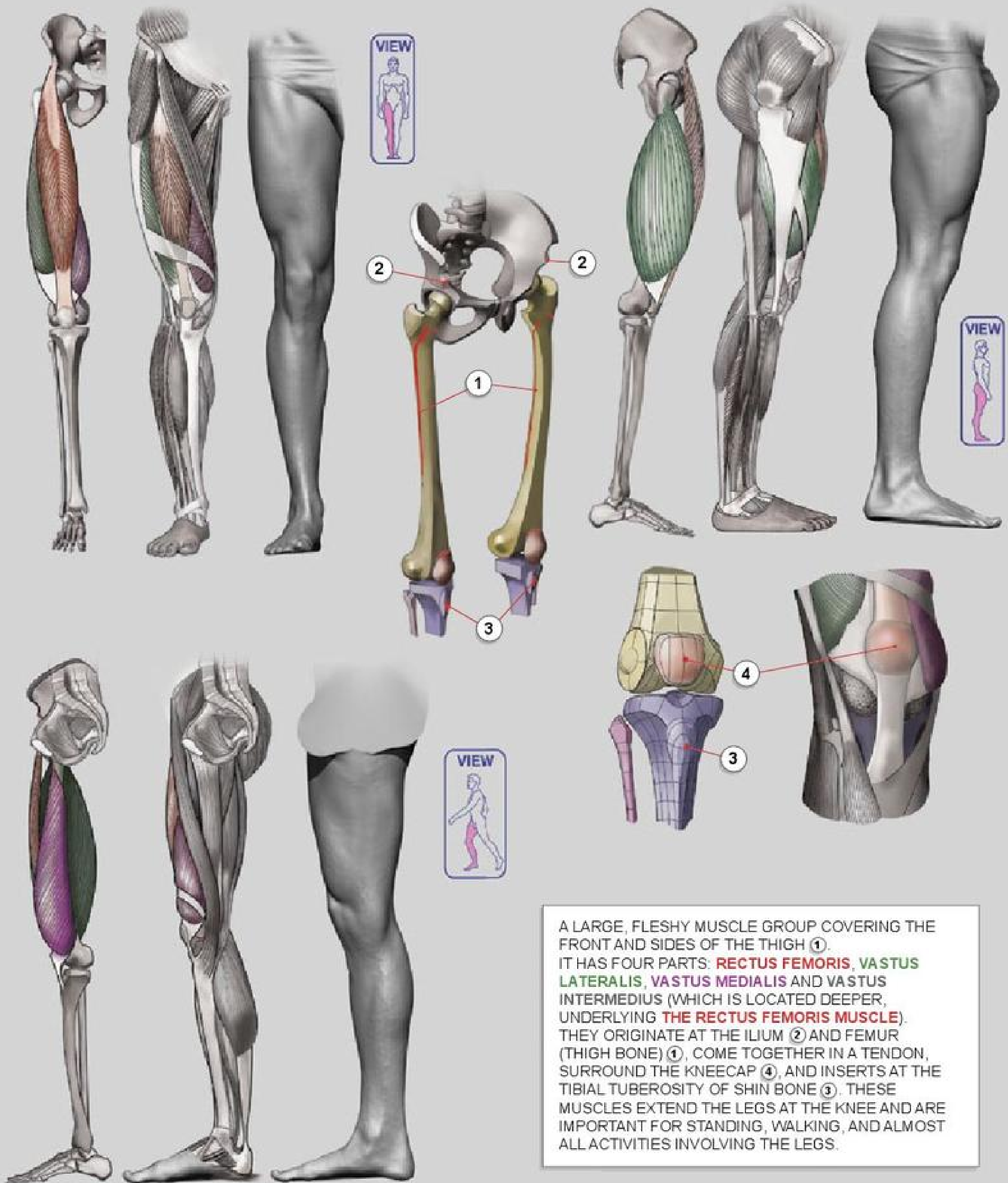

A LARGE, FLESHY MUSCLE GROUP COVERING THE FRONT AND SIDES OF THE THIGH ①. IT HAS FOUR PARTS: **RECTUS FEMORIS**, **VASTUS LATERALIS**, **VASTUS MEDIALIS** AND VASTUS INTERMEDIUS (WHICH IS LOCATED DEEPER, UNDERLYING **THE RECTUS FEMORIS MUSCLE**). THEY ORIGINATE AT THE ILIUM ② AND FEMUR (THIGH BONE) ①, COME TOGETHER IN A TENDON, SURROUND THE KNEECAP ④, AND INSERTS AT THE TIBIAL TUBEROSITY OF SHIN BONE ③. THESE MUSCLES EXTEND THE LEGS AT THE KNEE AND ARE IMPORTANT FOR STANDING, WALKING, AND ALMOST ALL ACTIVITIES INVOLVING THE LEGS.

## SARTORIUS MUSCLE

i

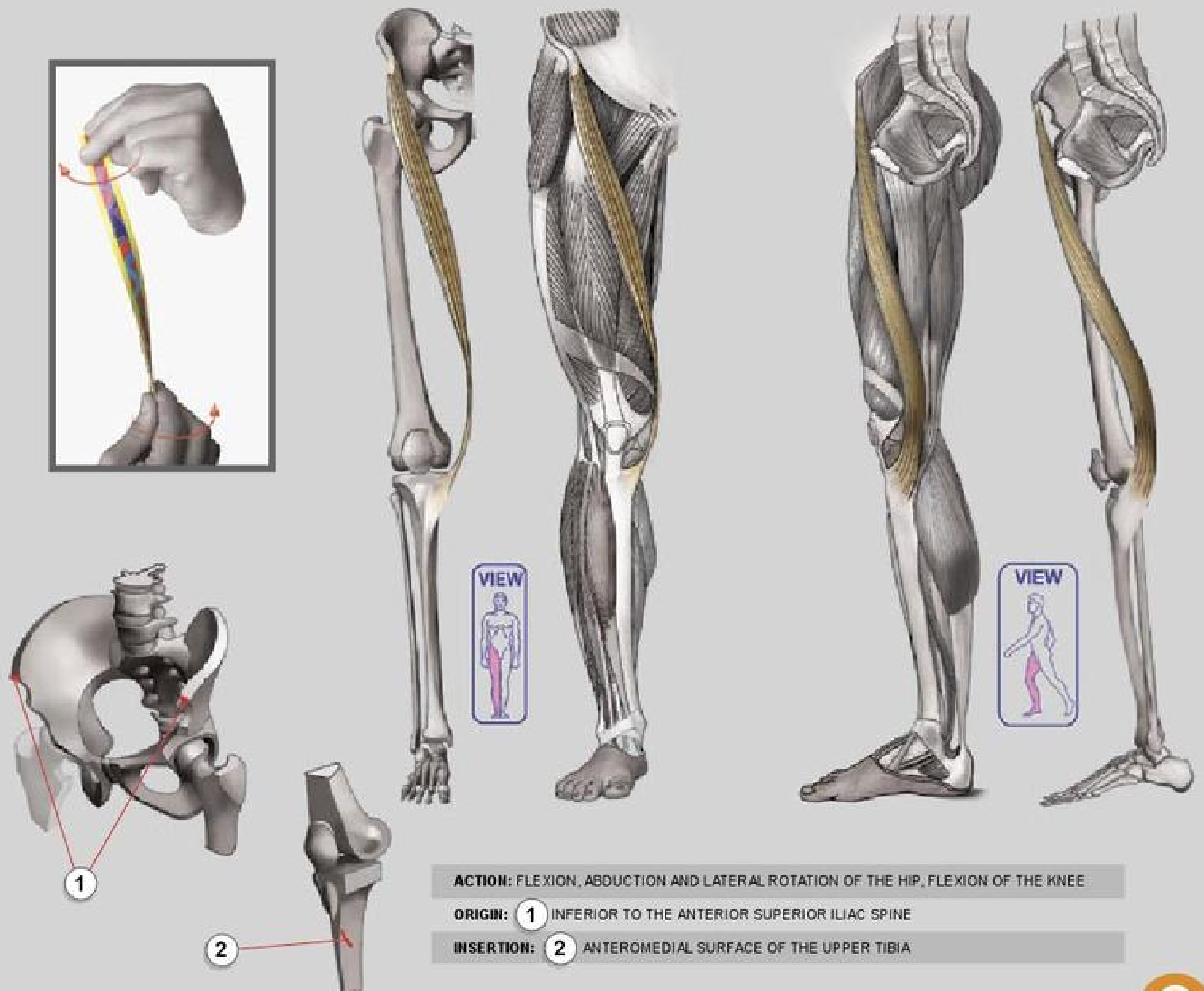

### SARTORIUS MUSCLE DIVIDES THIGH INTO TWO PLANES



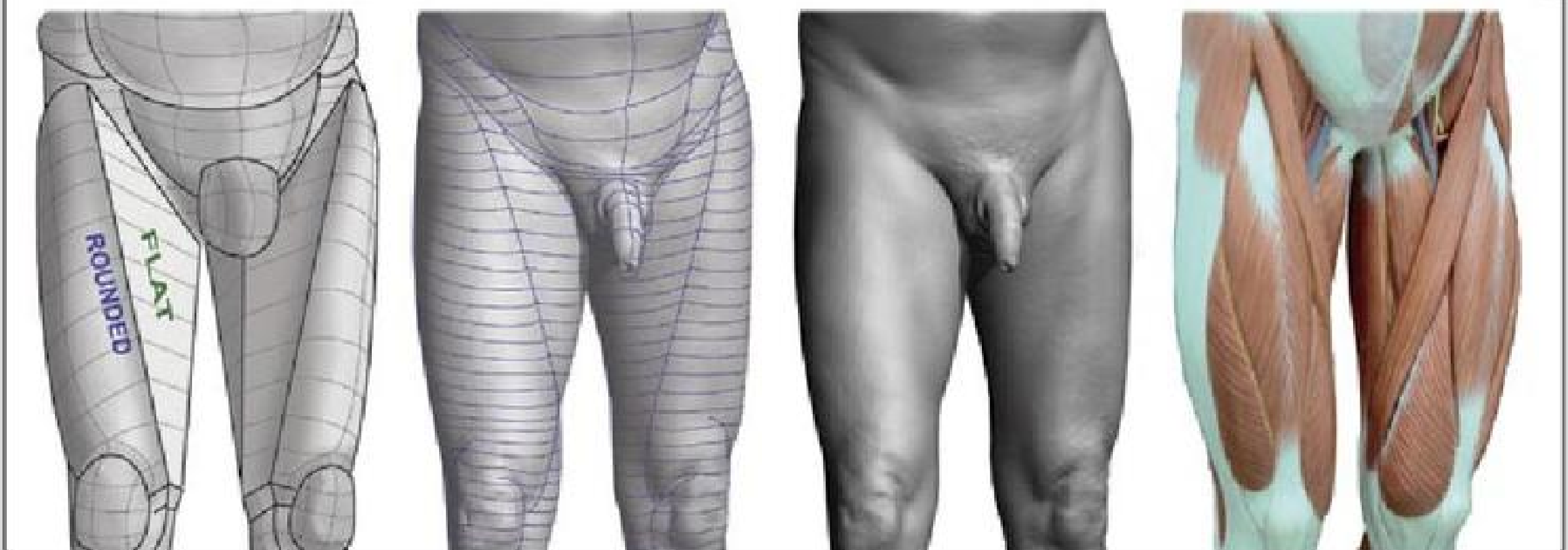

# PECTINEUS, ADDUCTOR LONGUS, GRACILIS, AND ADDUCTOR MAGNUS

(ADDUCTOR MUSCLES OF THE HIP)



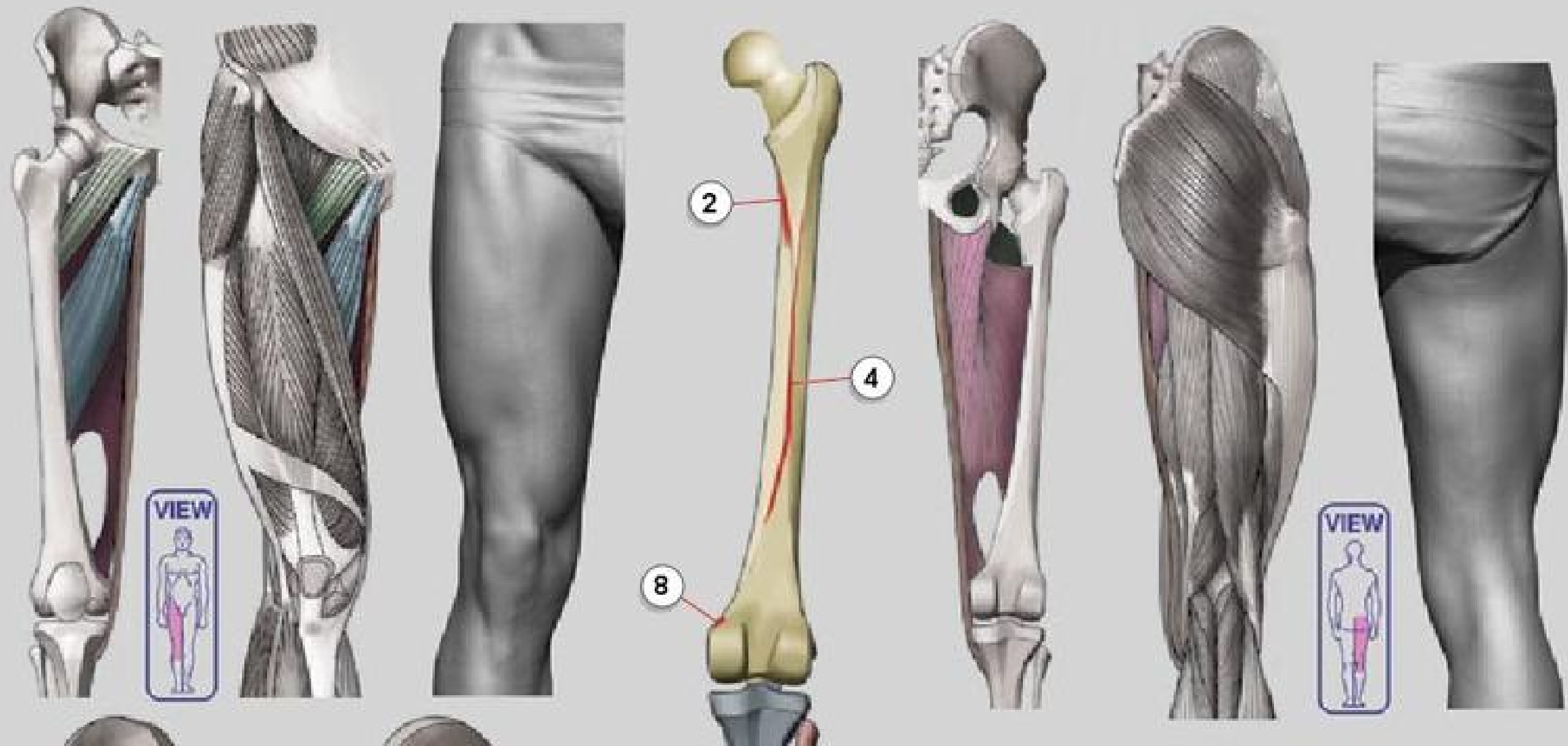

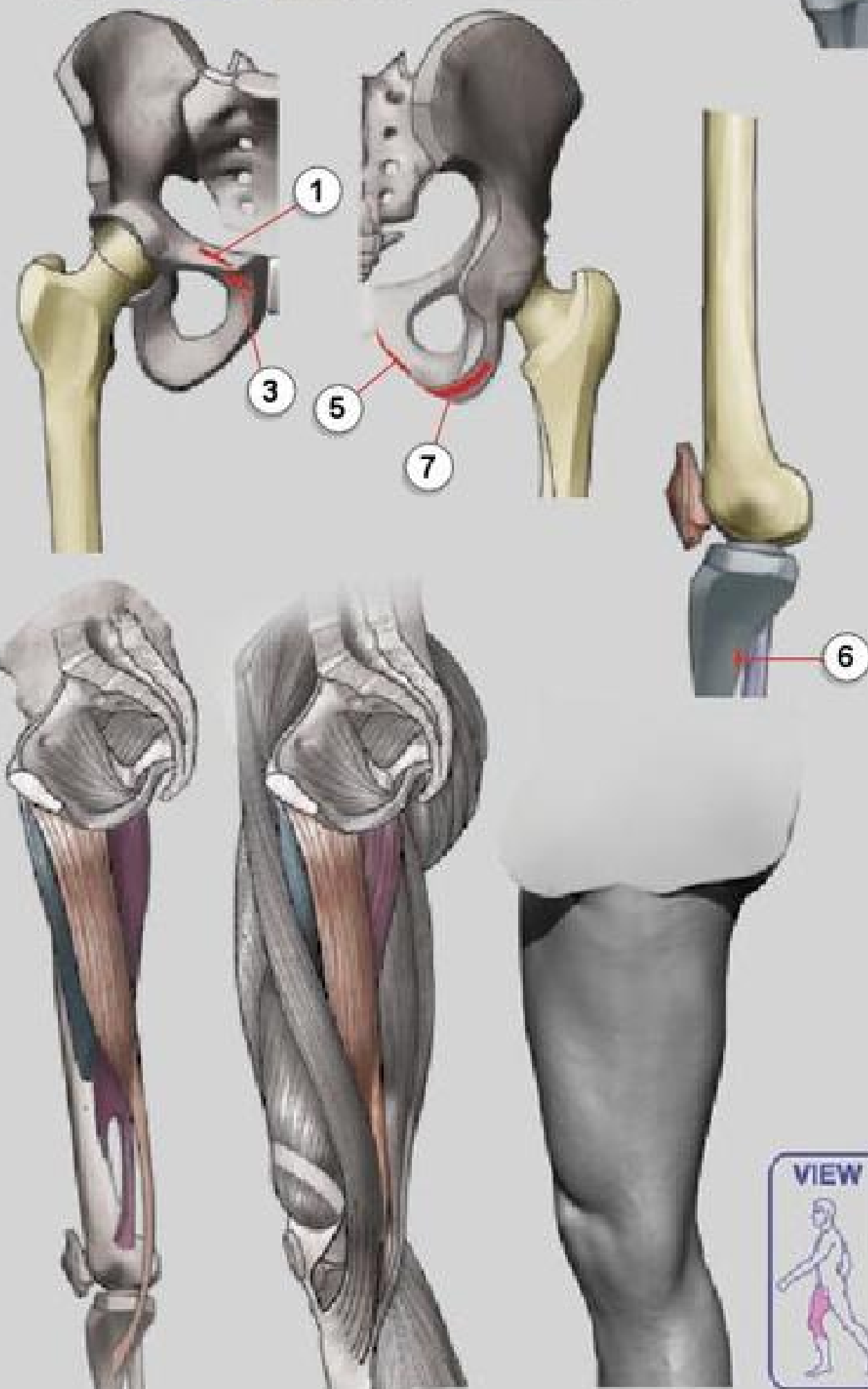

## PECTINEUS

|                   |                                    |
|-------------------|------------------------------------|
| <b>ACTION:</b>    | THIGH FLEXION, ADDUCTION           |
| <b>ORIGIN:</b>    | 1 PECTINEAL LINE OF THE PUBIC BONE |
| <b>INSERTION:</b> | 2 PECTINEAL LINE OF THE FEMUR      |

## ADDUCTOR LONGUS

|                   |                                         |
|-------------------|-----------------------------------------|
| <b>ACTION:</b>    | ADDUCTION OF HIP, FLEXION OF HIP JOINT  |
| <b>ORIGIN:</b>    | 3 PUBIC BODY JUST BELOW THE PUBIC CREST |
| <b>INSERTION:</b> | 4 MIDDLE THIRD OF LINEA ASPERA          |

## GRACILIS

|                   |                                                                |
|-------------------|----------------------------------------------------------------|
| <b>ACTION:</b>    | FLEXES, MEDIANLY ROTATES, AND ADDUCTS THE HIP, FLEXES THE KNEE |
| <b>ORIGIN:</b>    | 5 ISCHIO-PUBIC RAMUS                                           |
| <b>INSERTION:</b> | 6 PES ANSERINUS                                                |

## ADDUCTOR MAGNUS

|                   |                                                |
|-------------------|------------------------------------------------|
| <b>ACTION:</b>    | ADDUCTION, FLEXION AND EXTENSION OF HIP        |
| <b>ORIGIN:</b>    | 7 PUBIS, TUBEROSITY OF THE ISCHIUM             |
| <b>INSERTION:</b> | 4 LINEA ASPERA<br>8 ADDUCTOR TUBERCLE OF FEMUR |



## HAMSTRINGS

(FLEXORS OF THE THIGH)

### SEMITENDINOSUS, SEMIMEMBRANOSUS AND BICEPS FEMORIS MUSCLES



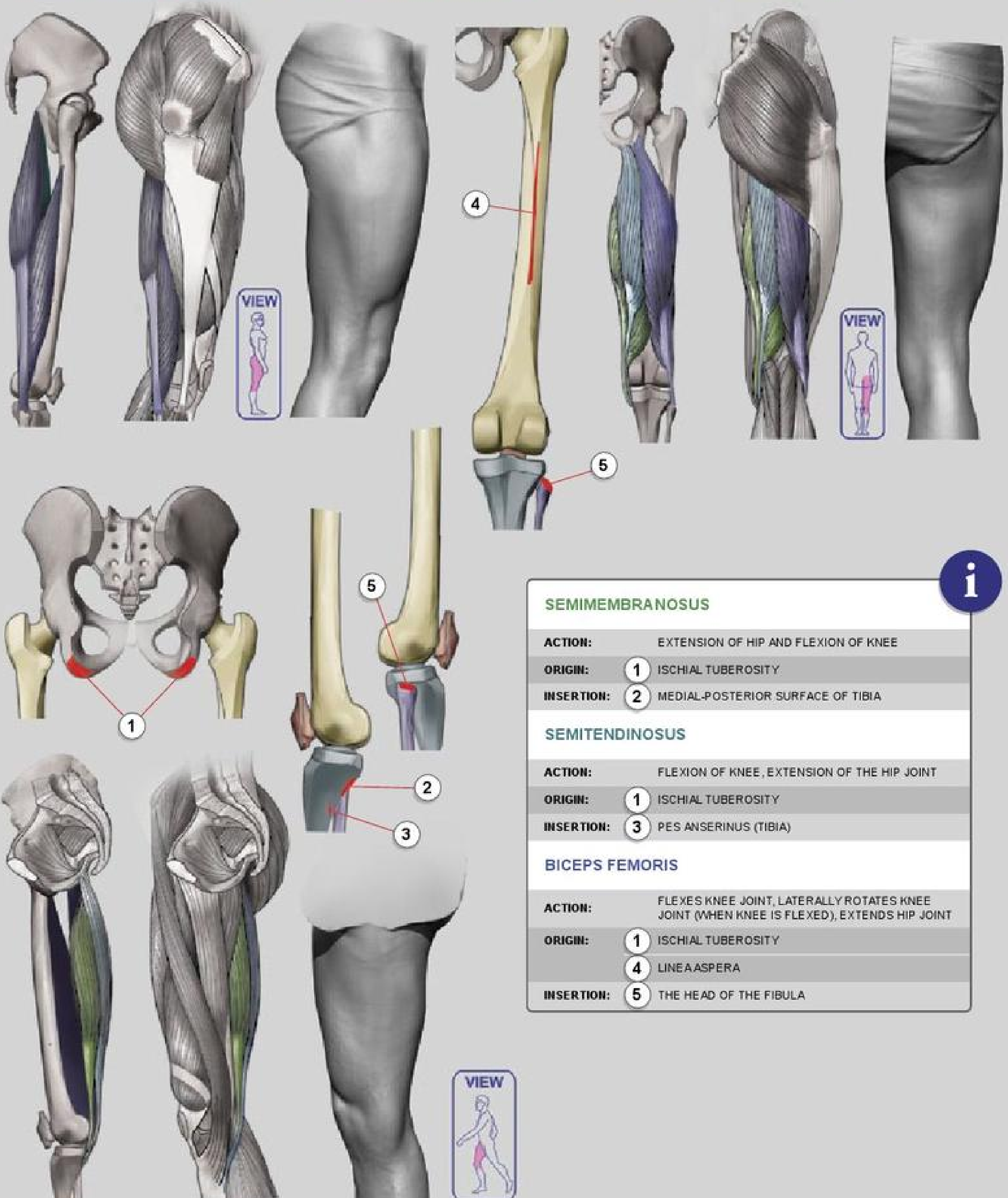

#### SEMIMEMBRANOSUS

**ACTION:** EXTENSION OF HIP AND FLEXION OF KNEE

**ORIGIN:** 1 ISCHIAL TUBEROSITY

**INSERTION:** 2 MEDIAL-POSTERIOR SURFACE OF TIBIA

#### SEMITENDINOSUS

**ACTION:** FLEXION OF KNEE, EXTENSION OF THE HIP JOINT

**ORIGIN:** 1 ISCHIAL TUBEROSITY

**INSERTION:** 3 PES ANSERINUS (TIBIA)

#### BICEPS FEMORIS

**ACTION:** FLEXES KNEE JOINT, LATERALLY ROTATES KNEE JOINT (WHEN KNEE IS FLEXED), EXTENDS HIP JOINT

**ORIGIN:** 1 ISCHIAL TUBEROSITY

4 LINEA ASPERA

**INSERTION:** 5 THE HEAD OF THE FIBULA

i

## CALVES



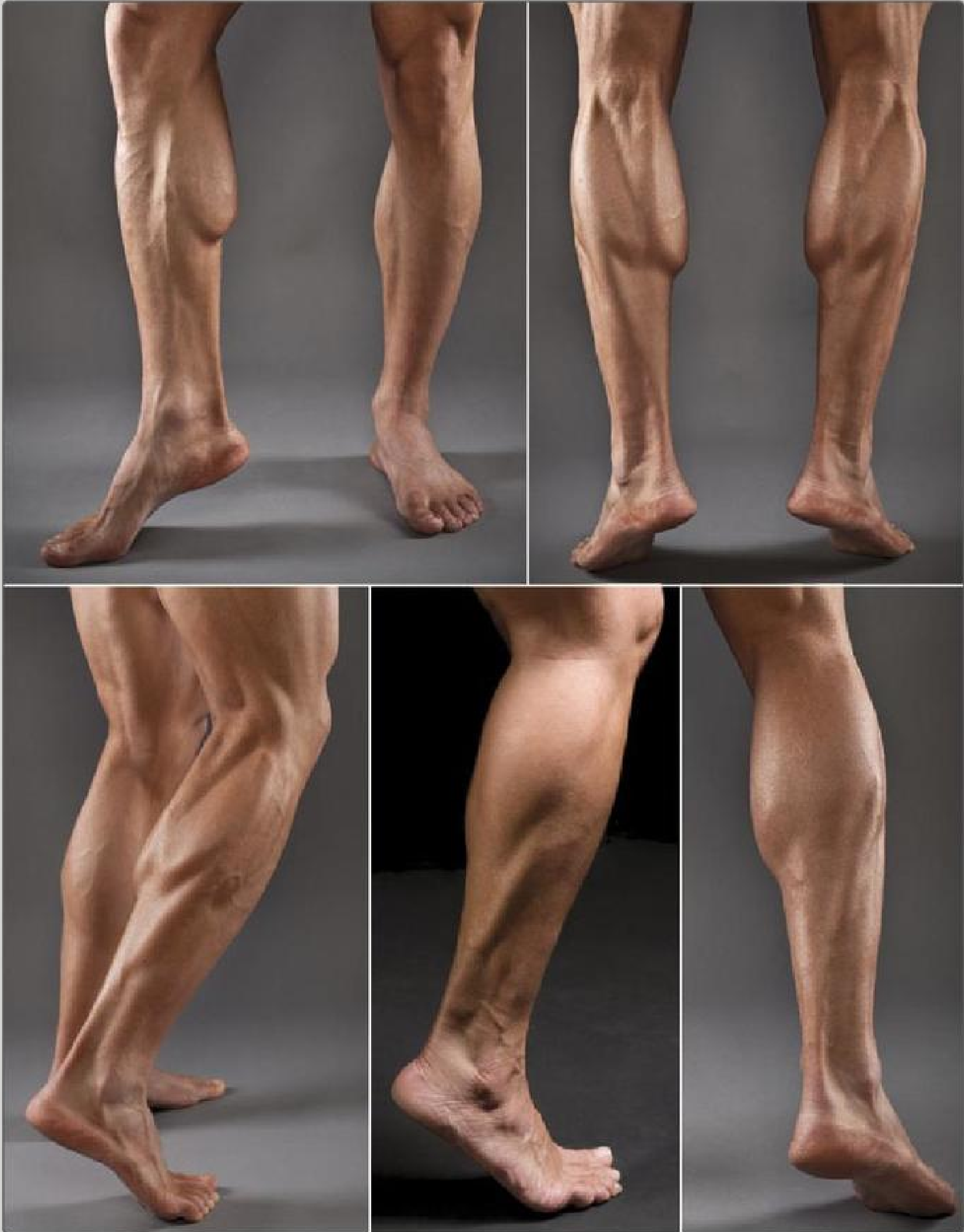

## THE CALF

(GASTROCNEMIUS AND SOLEUS MUSCLES)



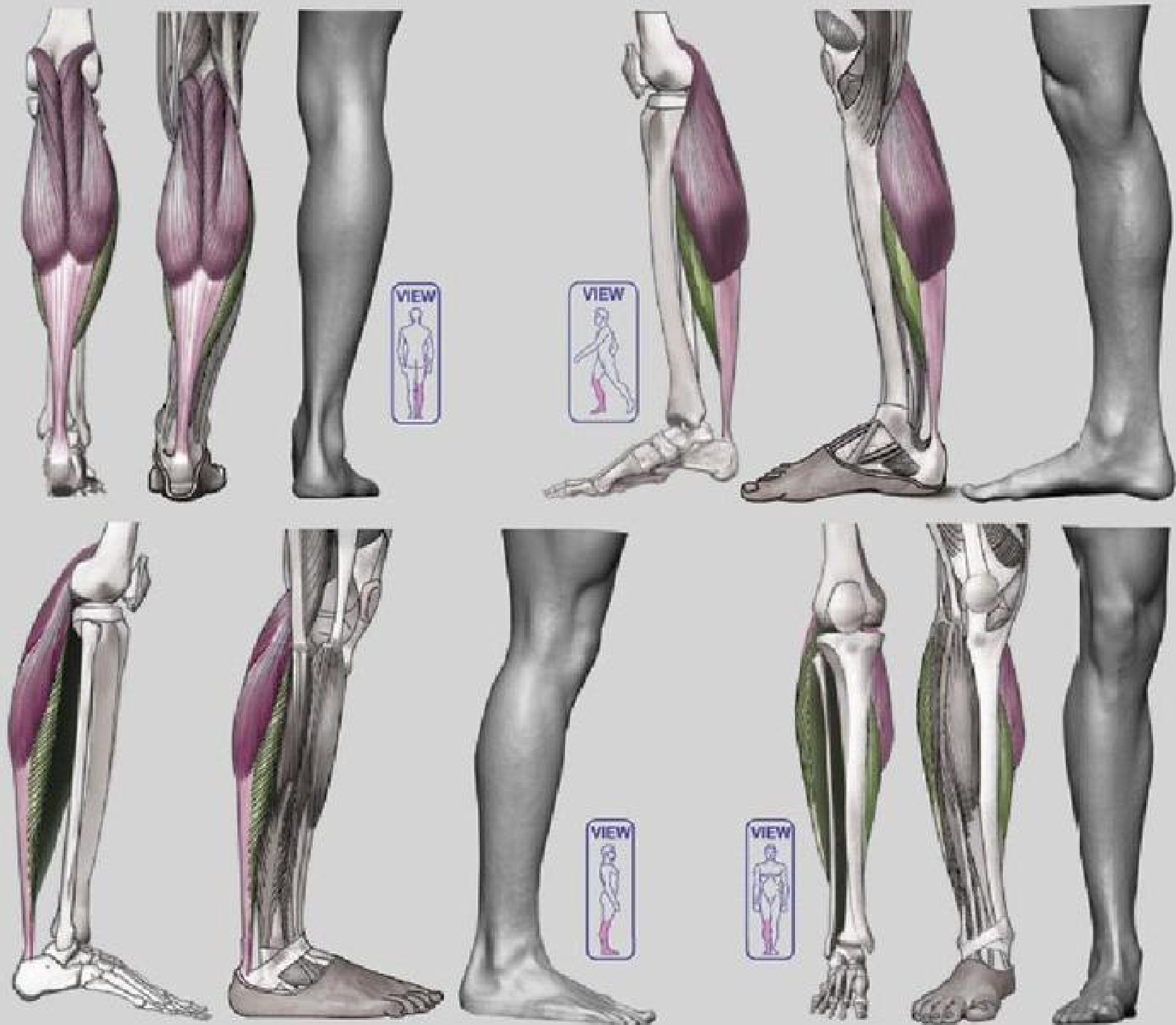

**GASTROCNEMIUS** MUSCLE IS THE LARGER CALF MUSCLE, FORMING A BULGE VISIBLE BENEATH THE SKIN. **THE GASTROCNEMIUS** HAS TWO PARTS OR 'HEADS', WHICH TOGETHER CREATE ITS DIAMOND SHAPE. **THE SOLEUS** IS A SMALLER, FLAT MUSCLE THAT LIES UNDERNEATH THE **GASTROCNEMIUS** MUSCLE. CONNECTIVE TISSUE AT THE BOTTOM OF THE CALF MUSCLE MERGES WITH THE ACHILLES TENDON. THE ACHILLES TENDON INSERTS INTO THE HEEL BONE (CALCANEUS).



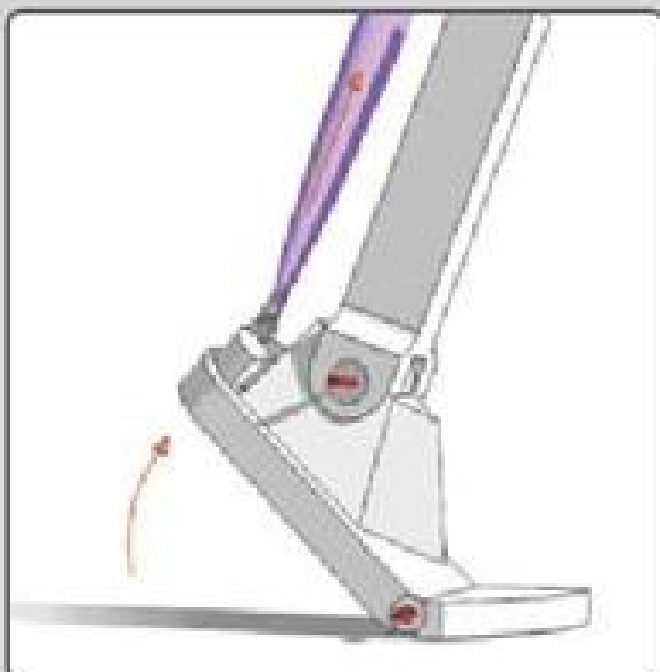

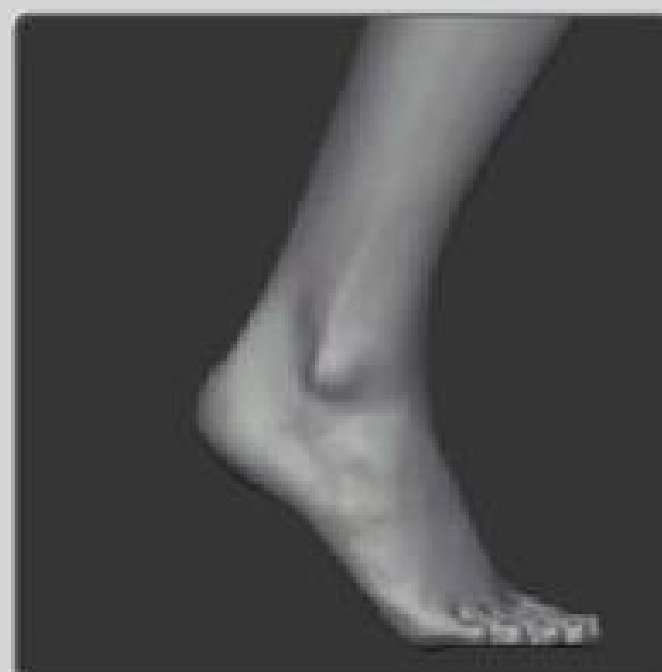

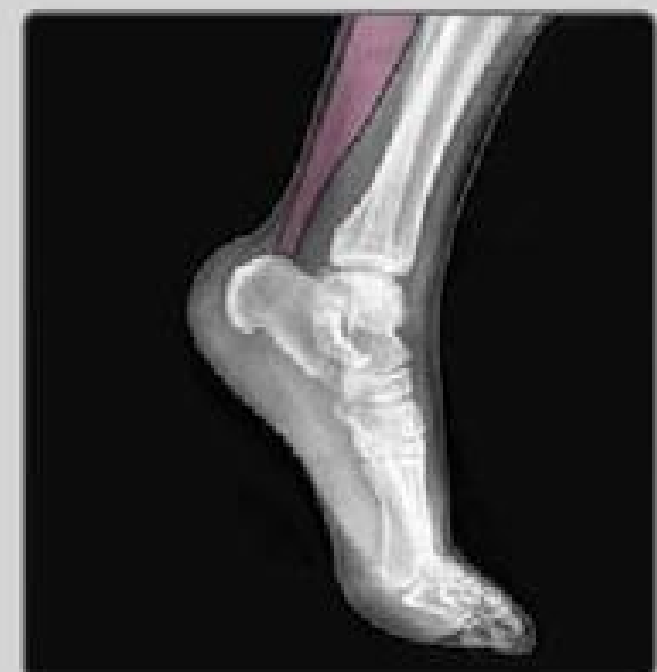

## EXTENSOR DIGITORUM LONGUS AND **TIBIALIS ANTERIOR** MUSCLES



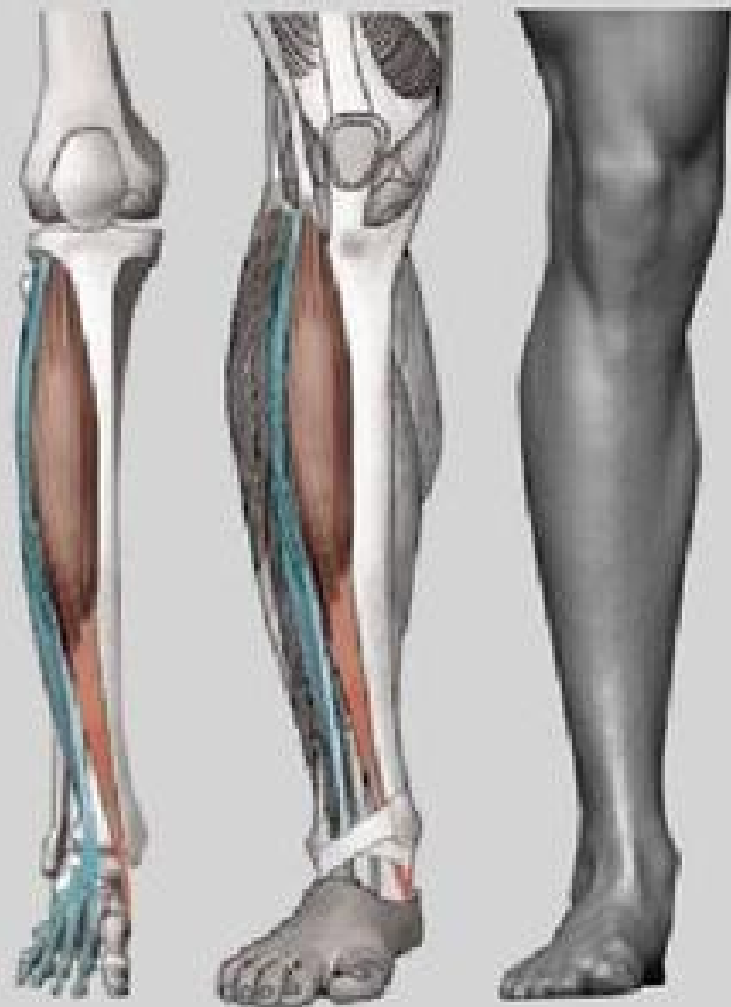

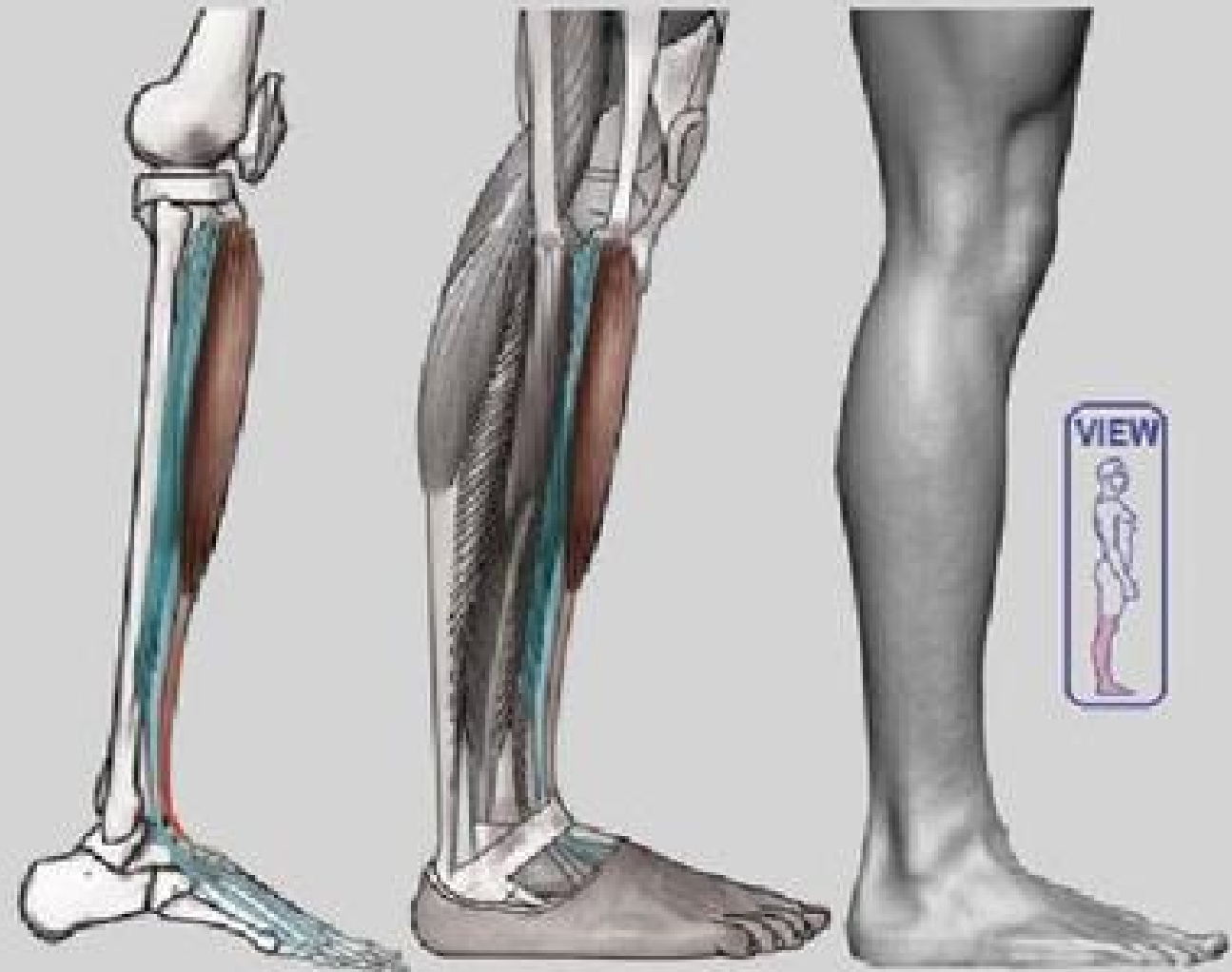

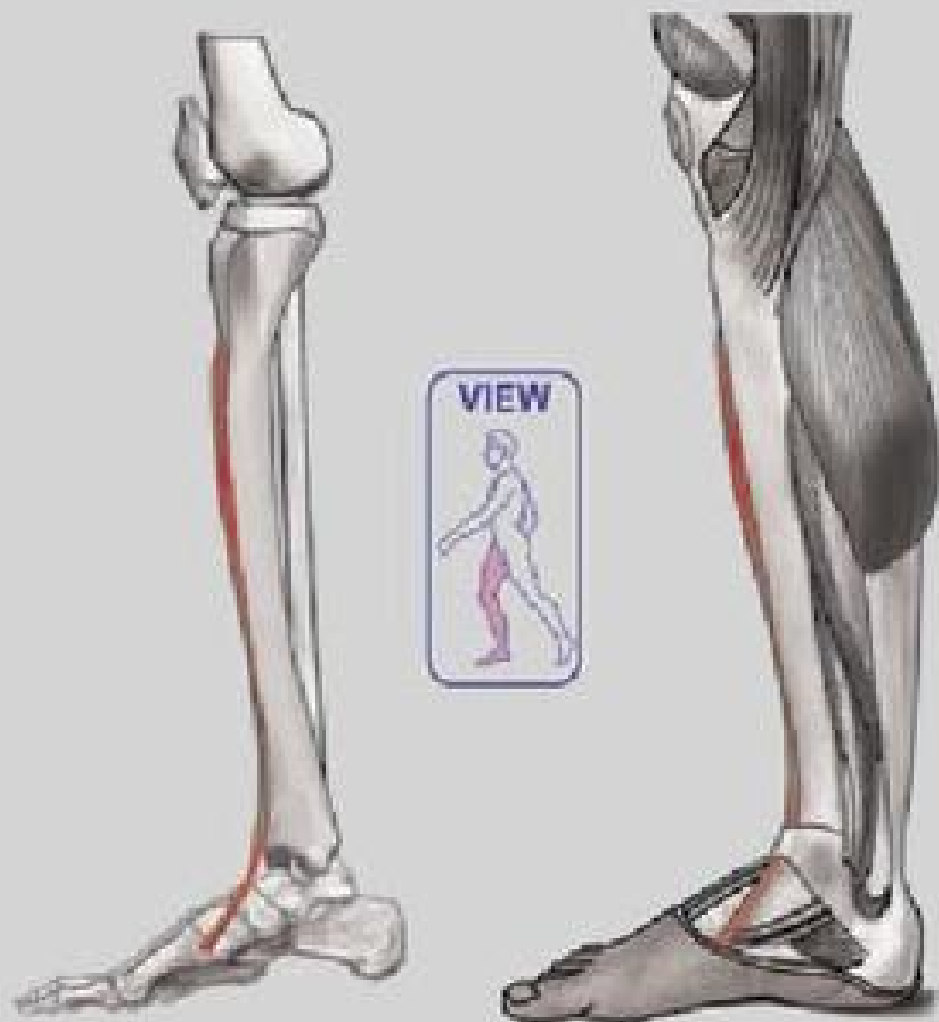

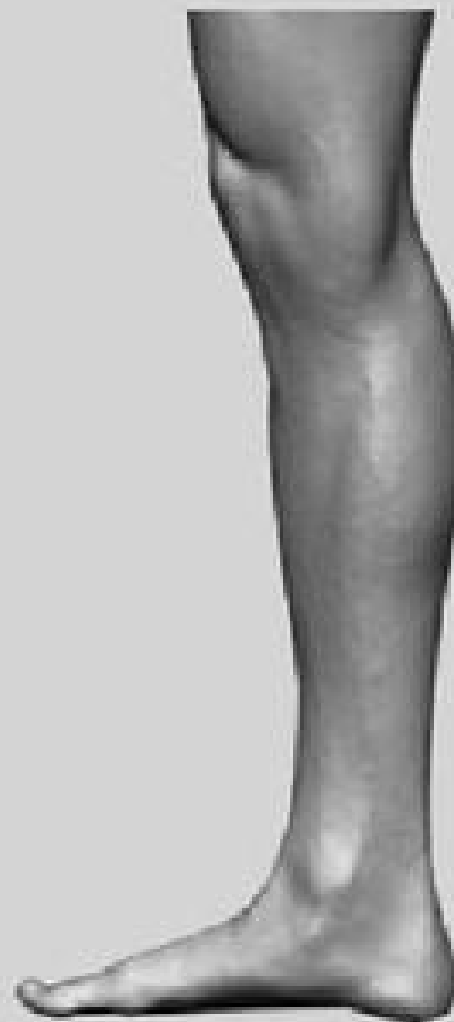

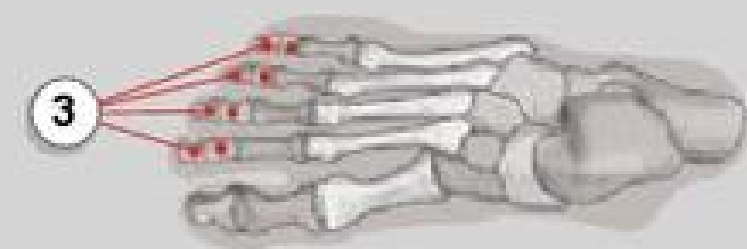

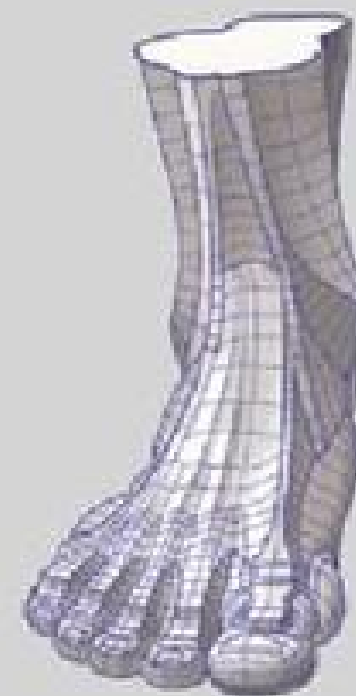

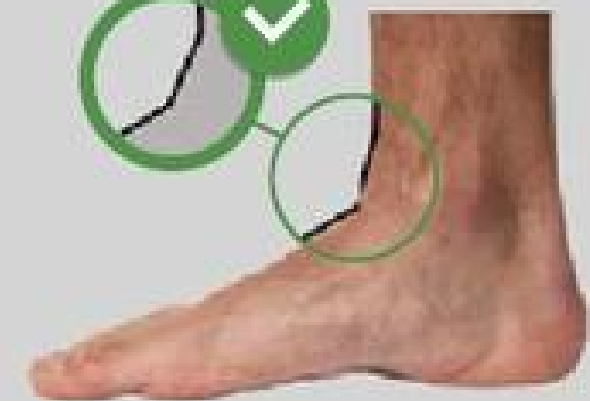

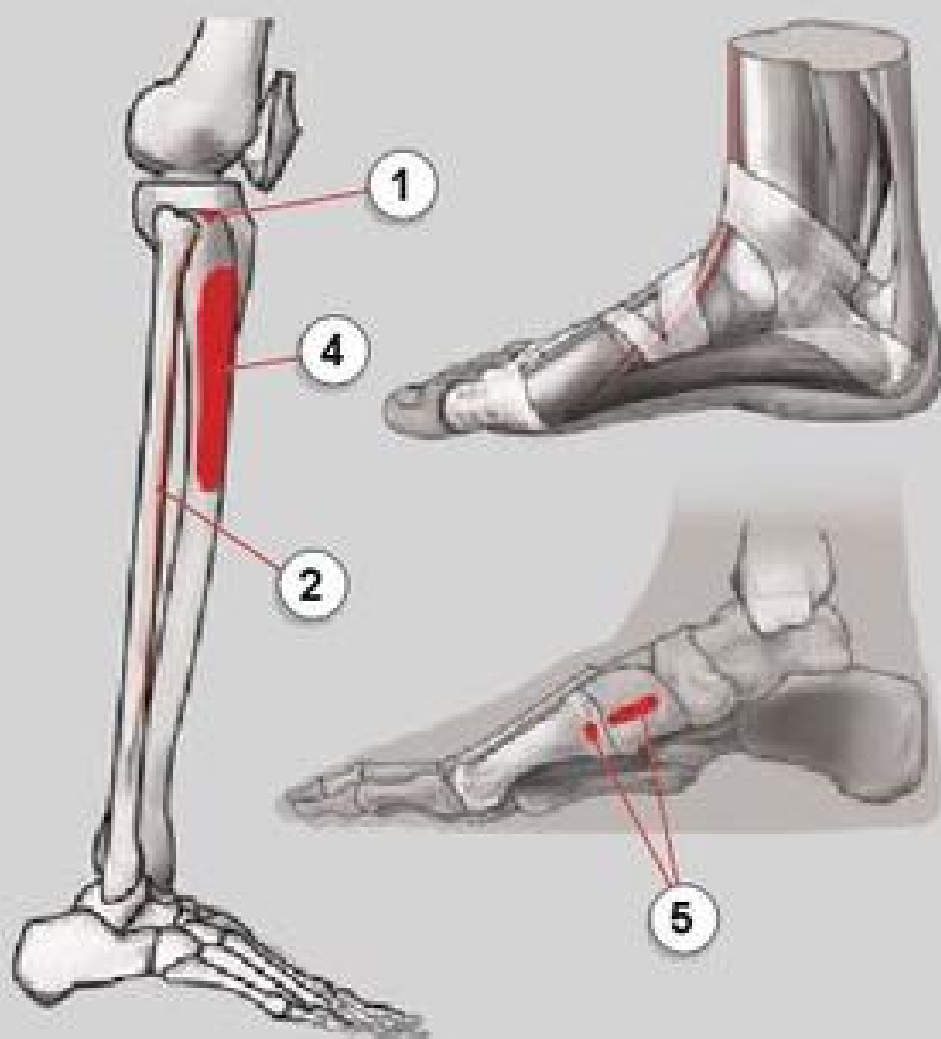

### EXTENSOR DIGITORUM LONGUS

**ACTION:** EXTENSION OF TOES AND DORSIFLEXION OF ANKLE

**ORIGIN:** ① ANTERIOR LATERAL CONDYLE OF TIBIA

② ANTERIOR SHAFT OF FIBULA

**INSERTION:** ③ DORSAL SURFACE: MIDDLE AND DISTAL PHALANGES OF DIGITS 2, 3, 4, 5

### **TIBIALIS ANTERIOR**

**ACTION:** DORSIFLEXION AND INVERSION OF THE FOOT

**ORIGIN:** ④ BODY OF TIBIA

**INSERTION:** ⑤ MEDIAL CUNEIFORM AND FIRST METATARSAL



## PERONEUS BREVIS AND PERONEUS LONGUS MUSCLES



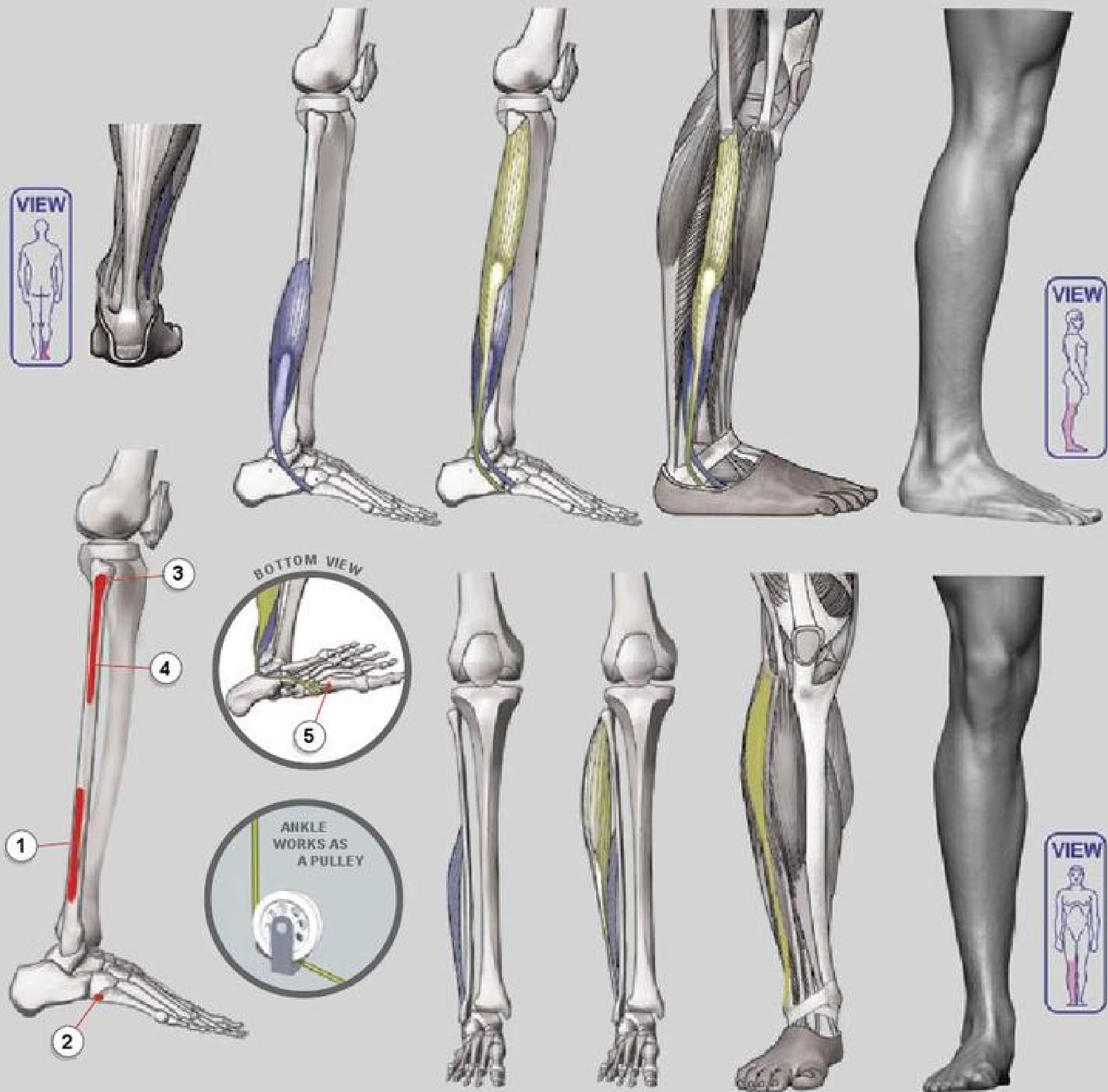

### PERONEUS BREVIS

**ACTIONS:** EVERTS AND PLANTAR FLEXES THE FOOT

**ORIGIN:** 1 LOWER 2/3 OF THE LATERAL FIBULA

**INSERTION:** 2 ENLARGED BASE OF THE 5TH METATARSAL

### PERONEUS LONGUS

**ACTIONS:** EVERTS AND PLANTAR FLEXES THE FOOT, MAINTAINS THE ARCH OF THE FOOT

**ORIGIN:** 3 HEAD OF FIBULA

4 UPPER 2/3 OF THE SHAFT OF FIBULA

**INSERTION:** 5 UNDER THE FOOT INTO THE BASE OF THE 1st. METATARSAL BONE, AND MEDIAL CUNEIFORM



## TIPS FOR BACKSIDE OF LEGS



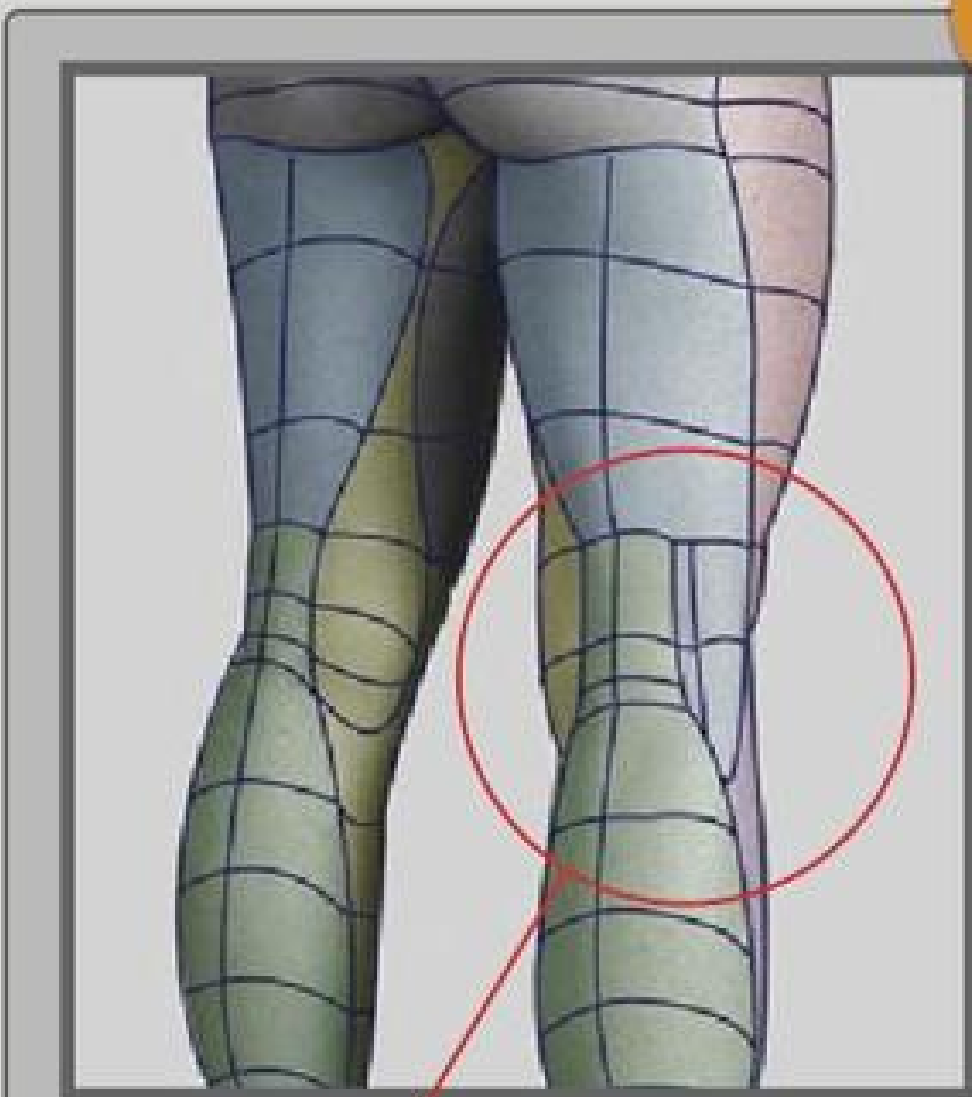

HERE, IN THE MUSCLE VIEW, THE BACK OF THE KNEE IS A SHALLOW DEPRESSION. BUT IN REAL LIFE, WHEN THE LEG IS STRAIGHT, THIS AREA POPS OUTWARD. THIS IS BECAUSE OF A FAT PAD LOCATED RIGHT ON TOP OF THE POPLITEAL FOSSA.

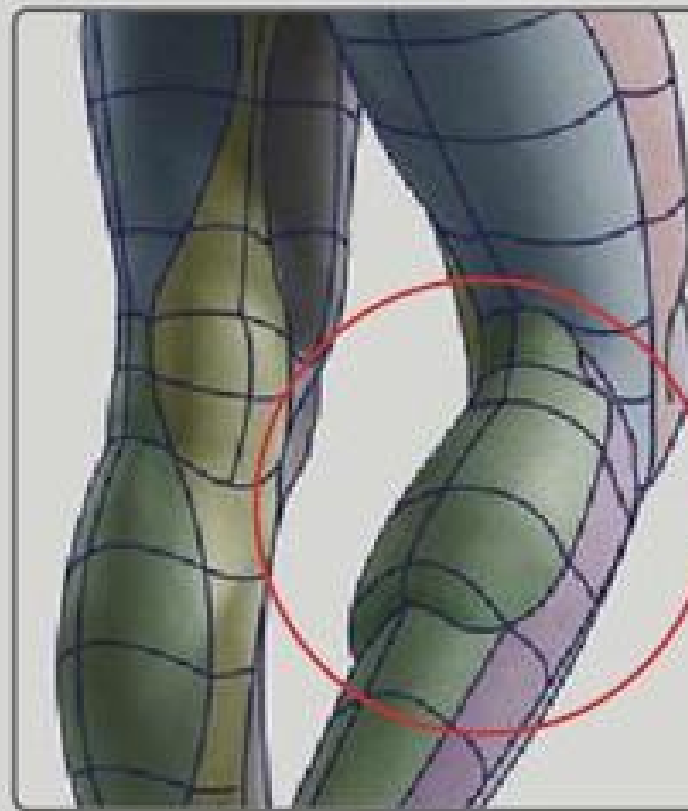

WHEN THE LEG IS BENT, CALF MUSCLES (GASTROCNEMIUS AND SOLEUS) ARE MORE PRONOUNCED!

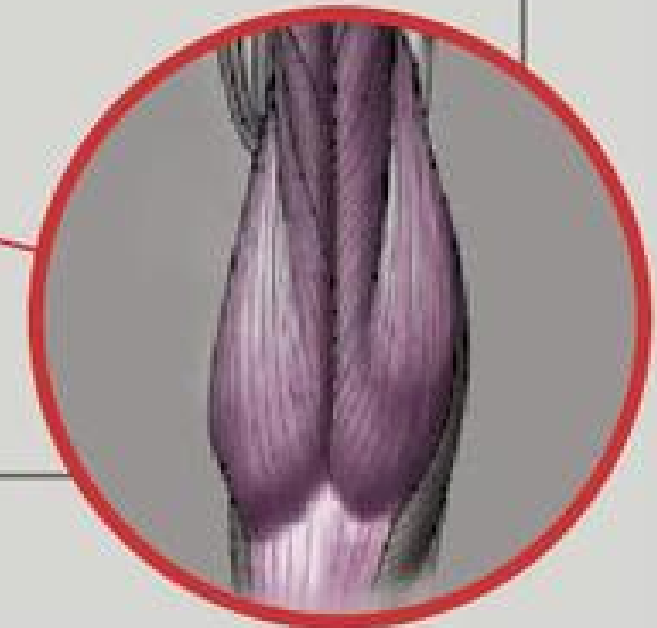

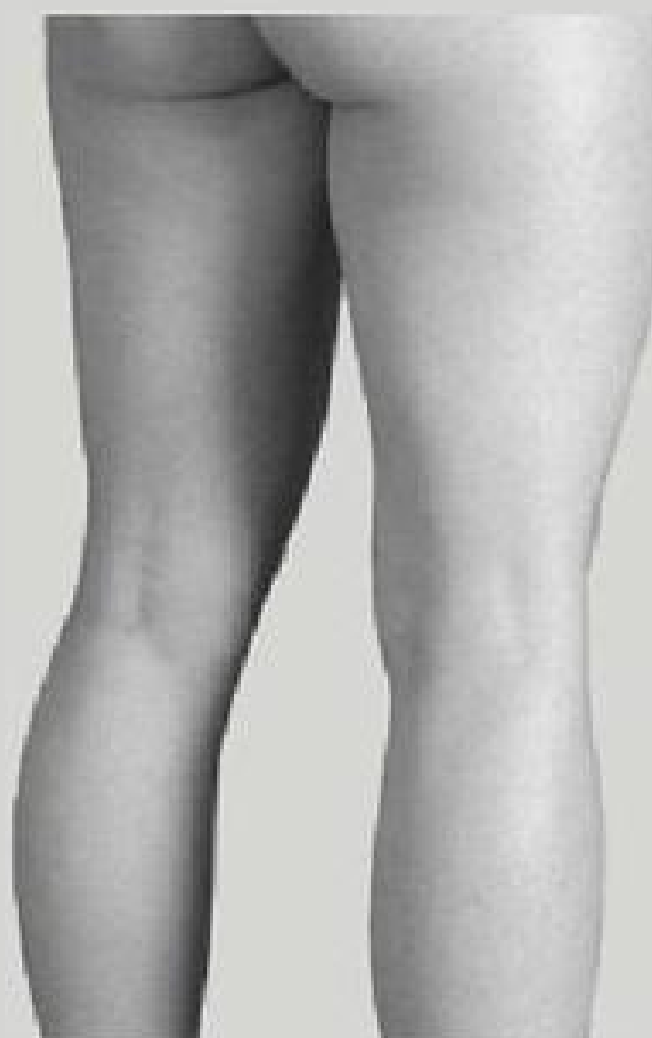

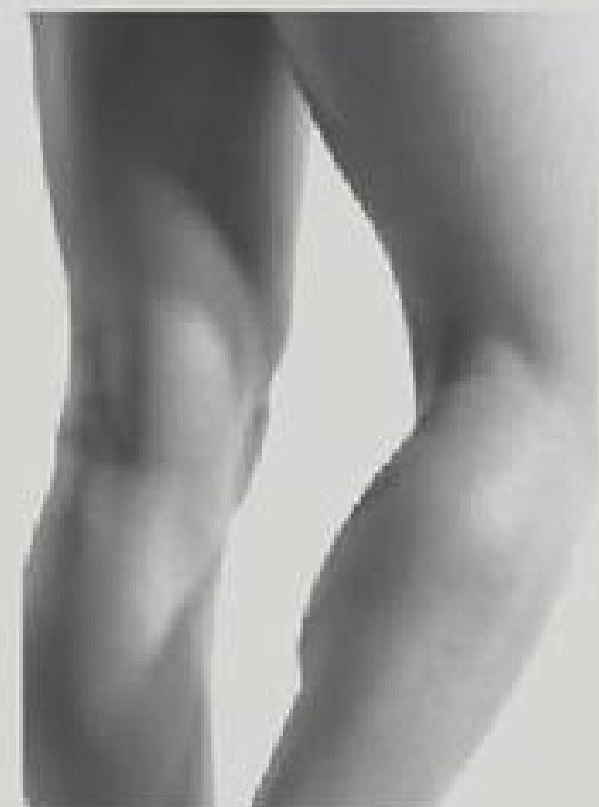

AS THE LEG IS BENT FURTHER, THE DEPRESSION, CALLED THE POPLITEAL FOSSA (THE KNEE PIT), BECOMES DEEPER.

- 1 FOSSA (THE KNEE PIT) BECOMES PROMINENT
- 2 HAMSTRING MUSCLES



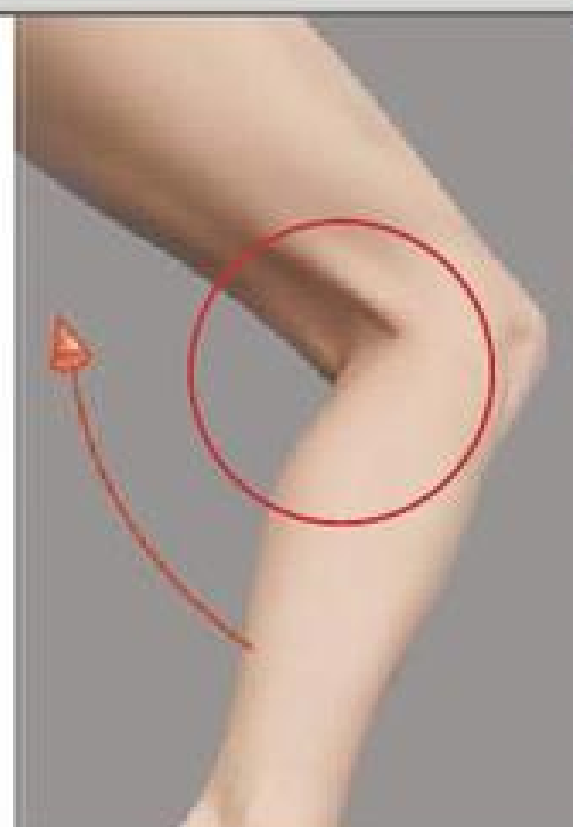

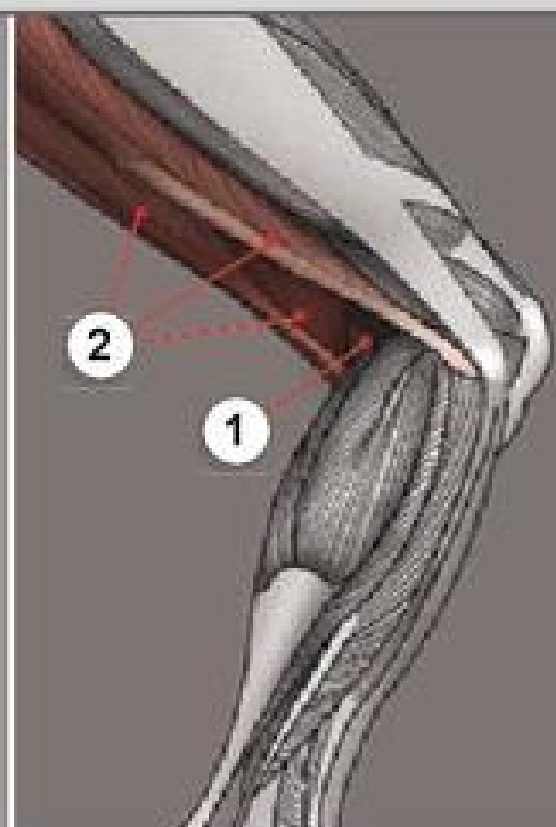

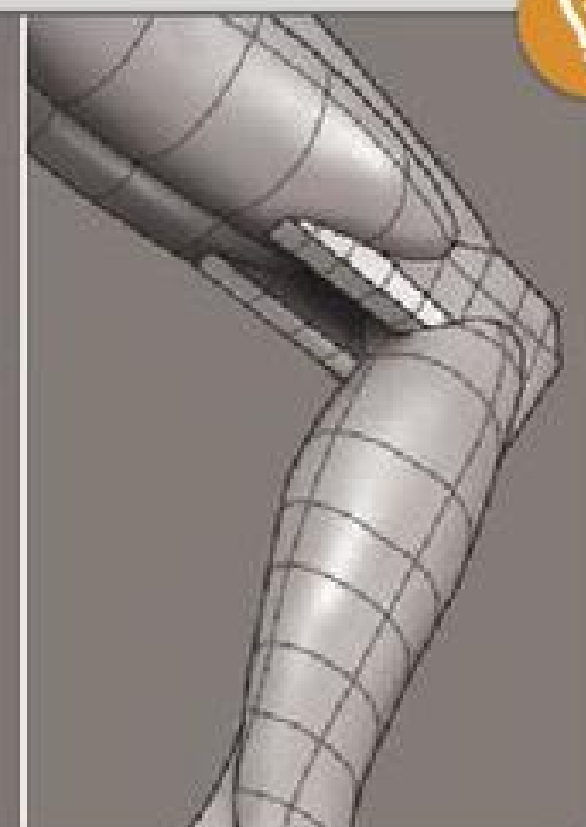

## CROSS SECTION OF THE LOWER LIMB

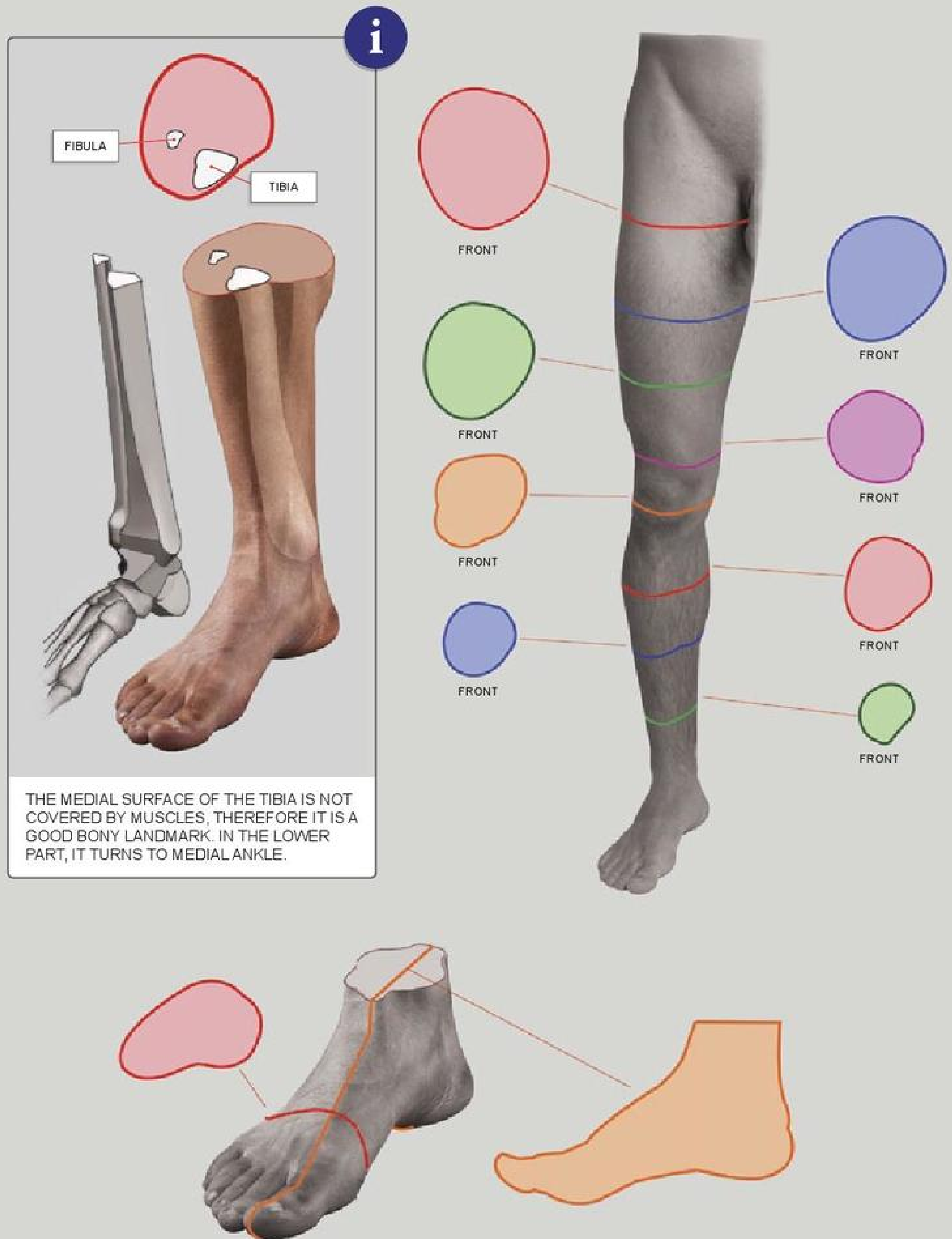

## KNEE MECHANICS



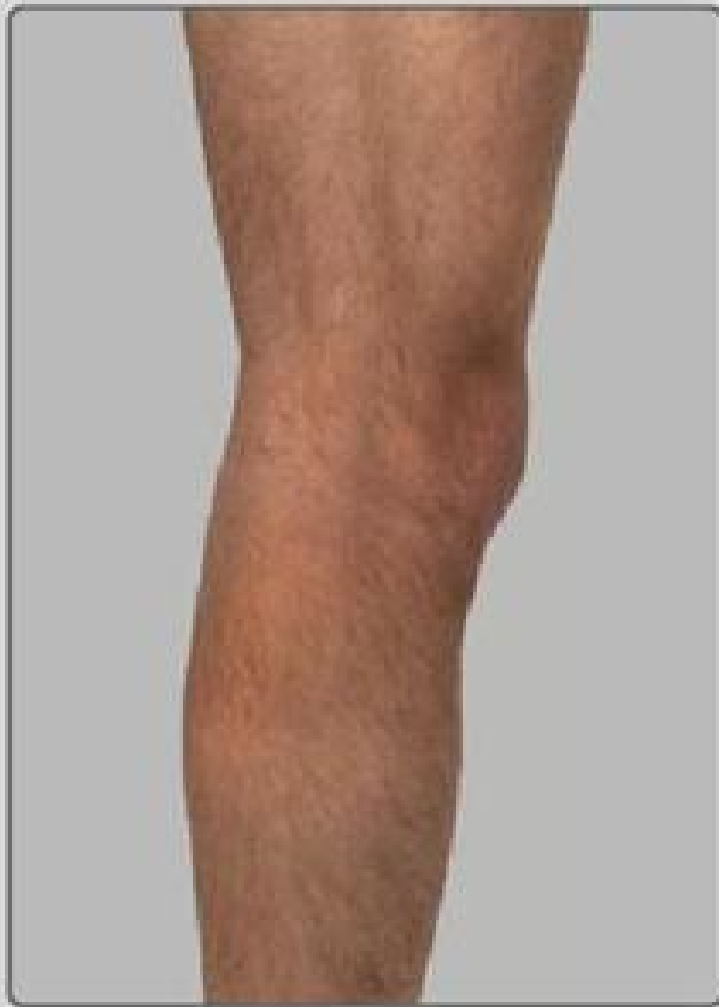

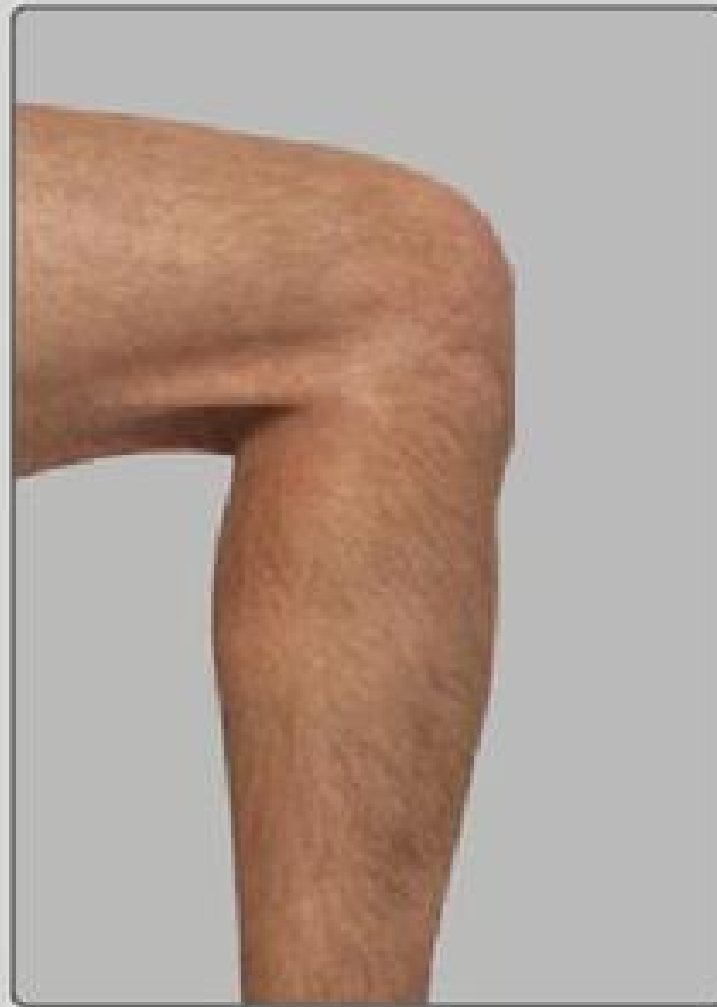

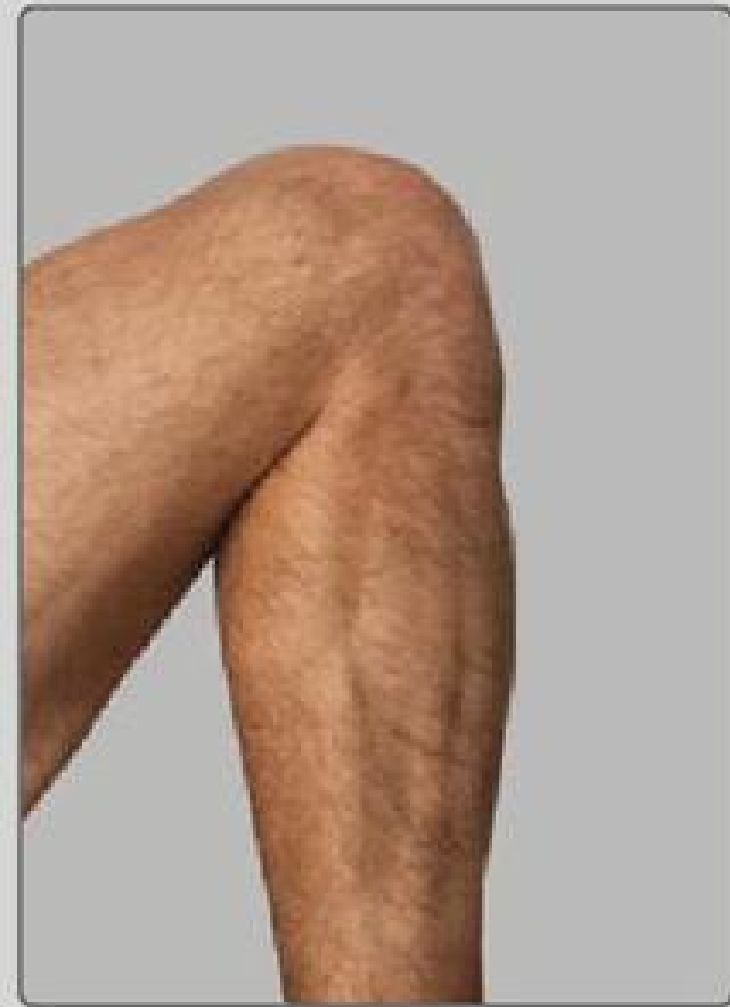

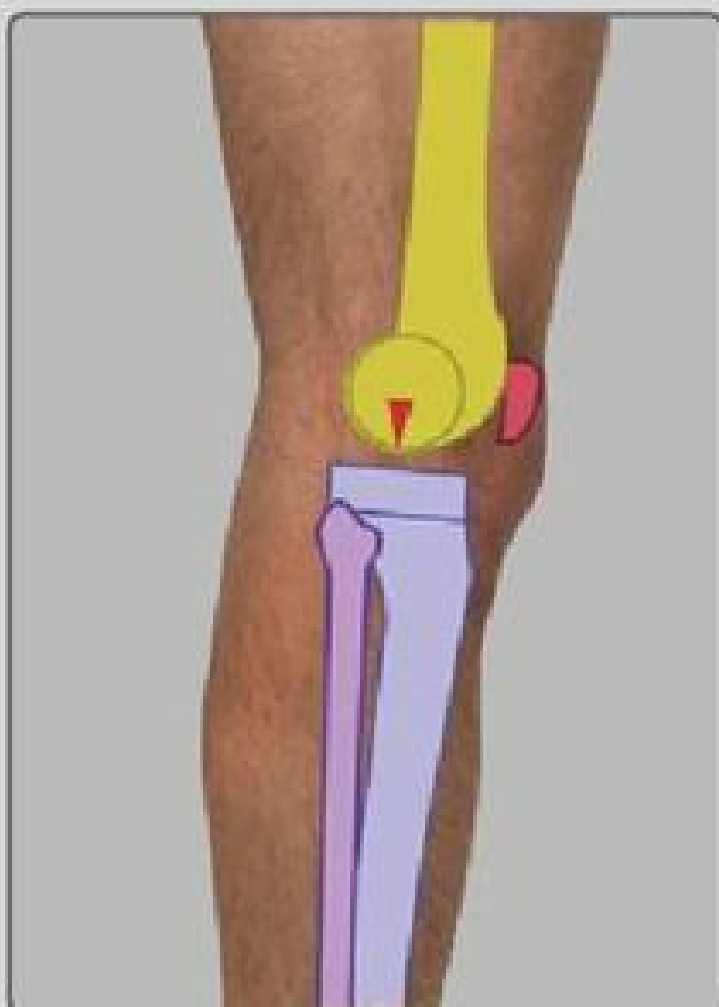

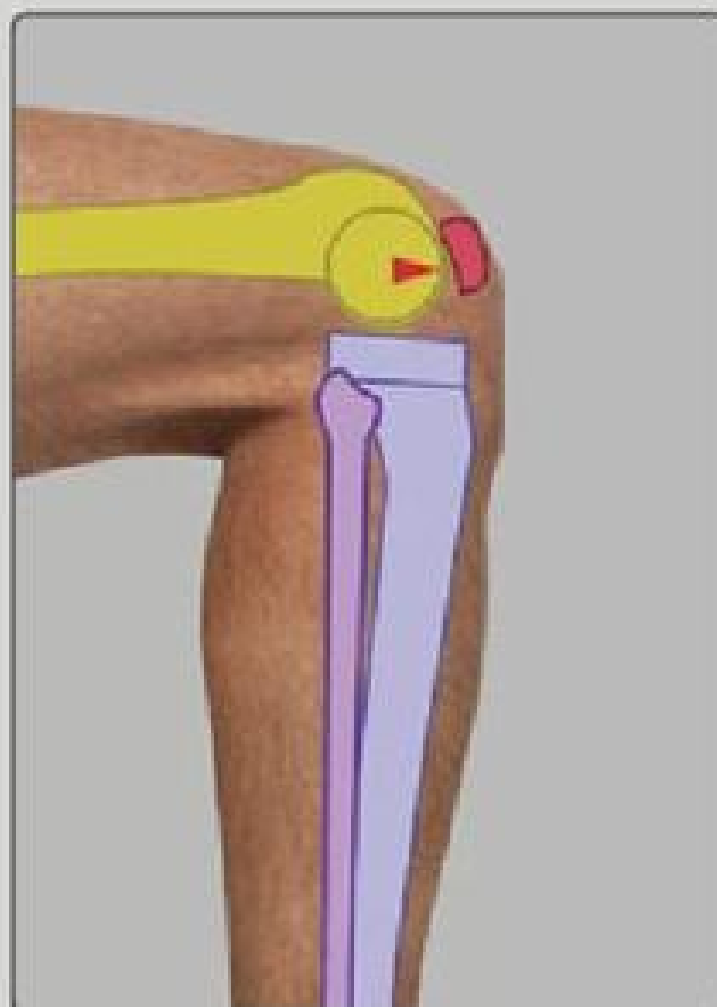

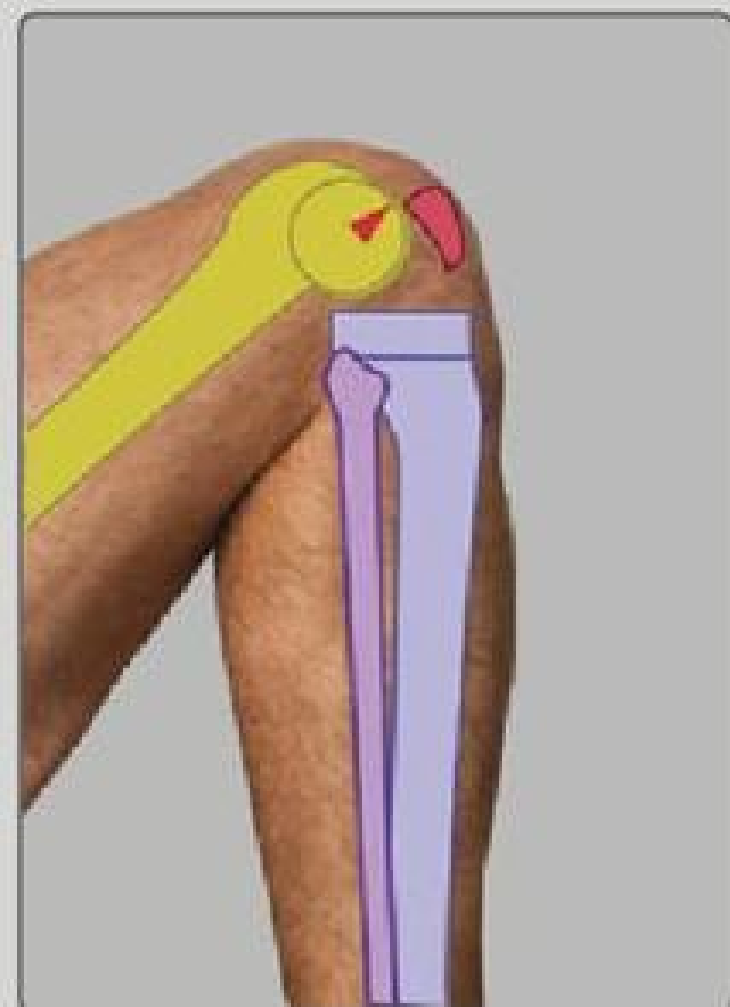

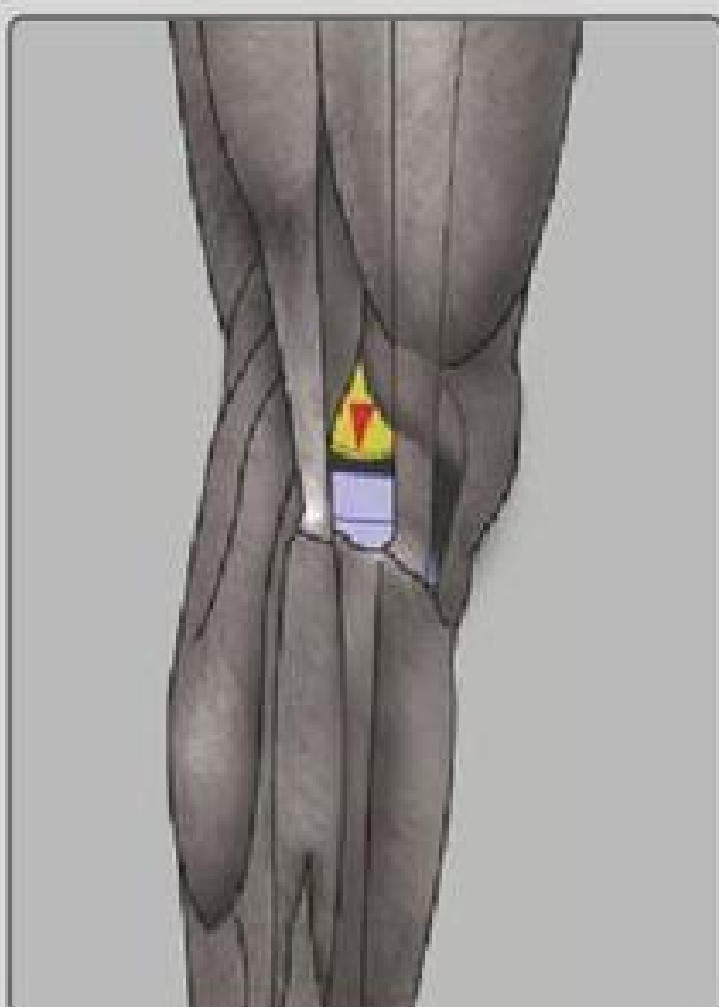

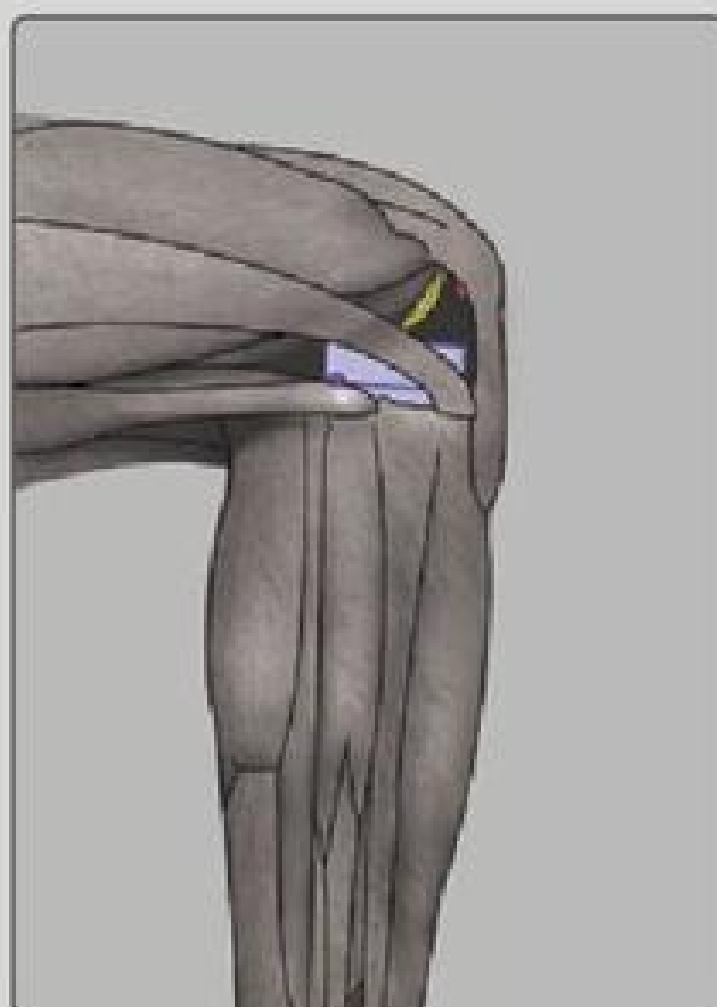

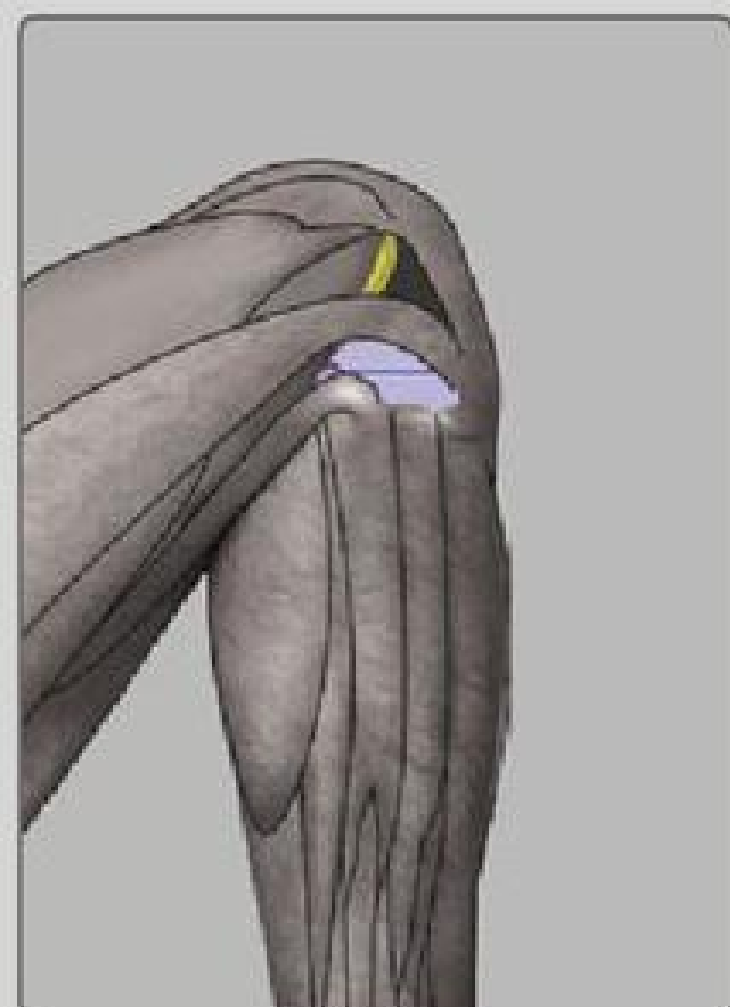

## THE KNEE

(WHAT ARE THESE BUMPS?)

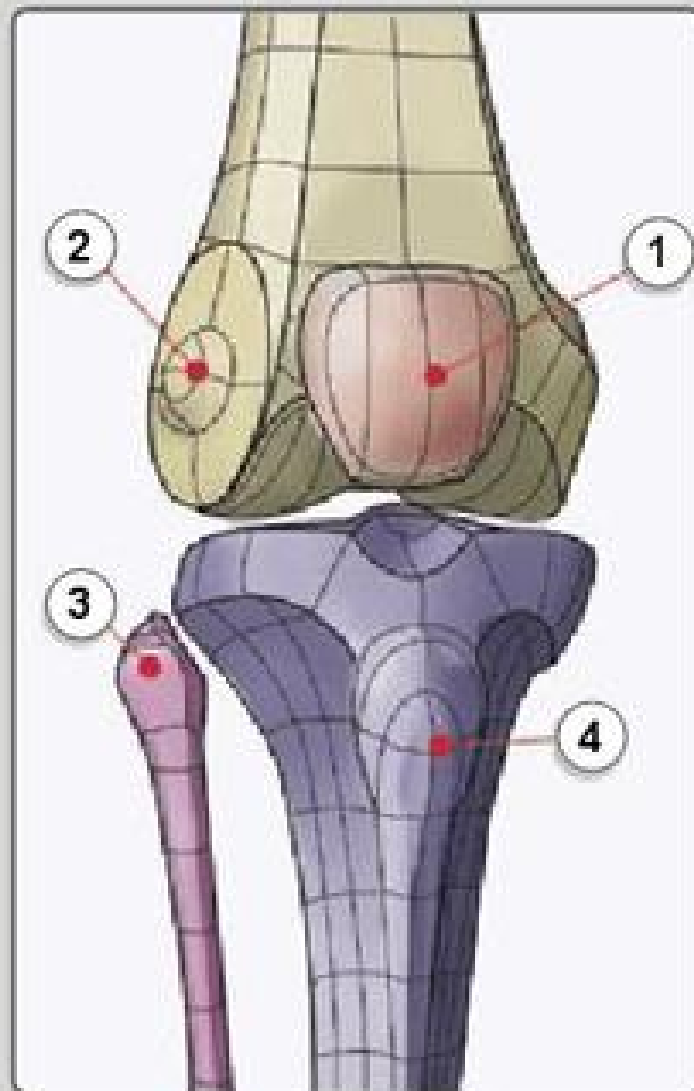

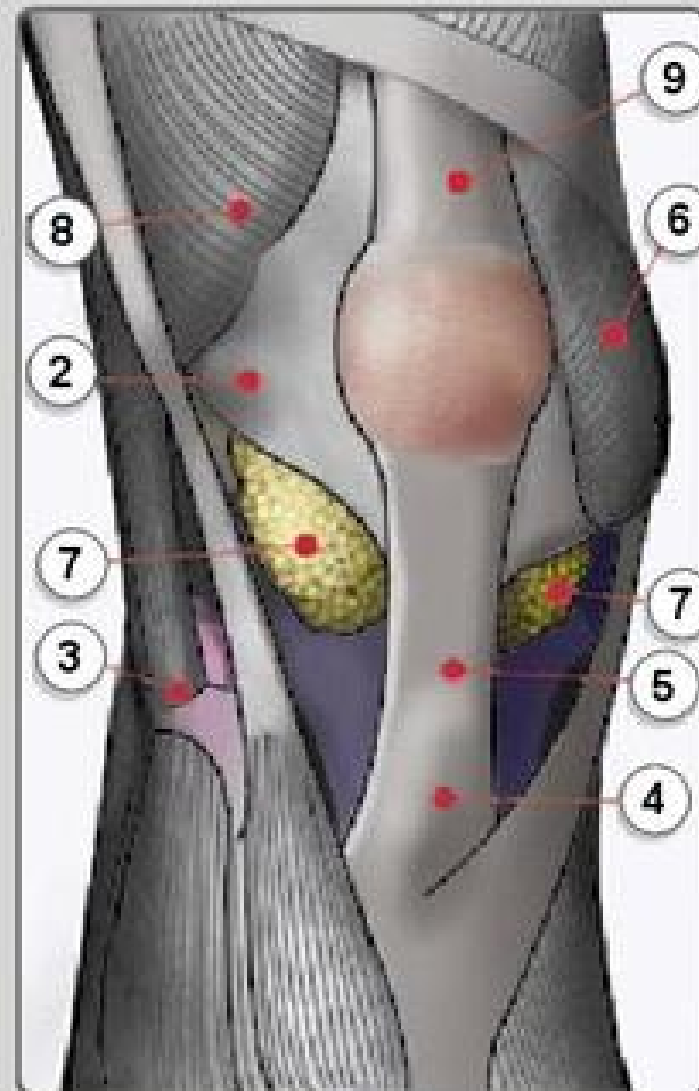

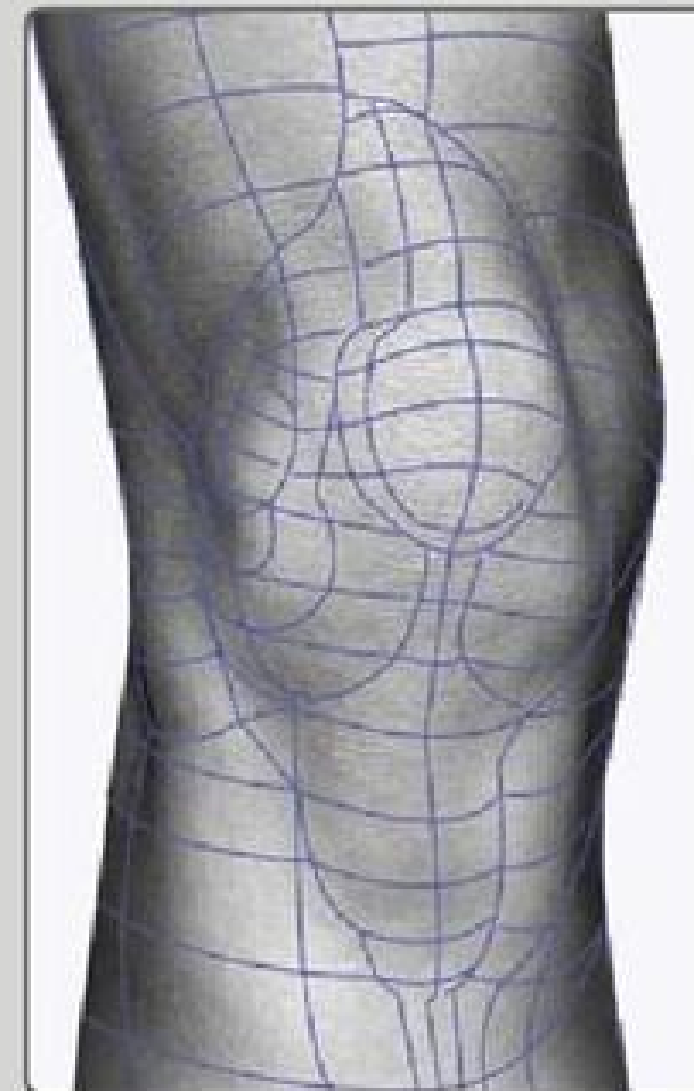

- |                               |                     |                         |
|-------------------------------|---------------------|-------------------------|
| 1 KNEE CAP (PATELLA)          | 4 TIBIAL TUBEROSITY | 7 INFRAPATELLAR FAT PAD |
| 2 LATERAL EPICONDYLE OF FEMUR | 5 PATELLAR LIGAMENT | 8 VASTUS LATERALIS      |
| 3 HEAD OF FIBULA              | 6 VASTUS MEDIALIS   | 9 QUADRICEPS TENDON     |

**PATELLAR LIGAMENT ⑤** DO NOT STRETCH LIKE TENDONS ⑨ SO THE DISTANCE BETWEEN KNEE CAP AND TIBIAL TUBEROSITY ④ REMAINS CONSISTENT.



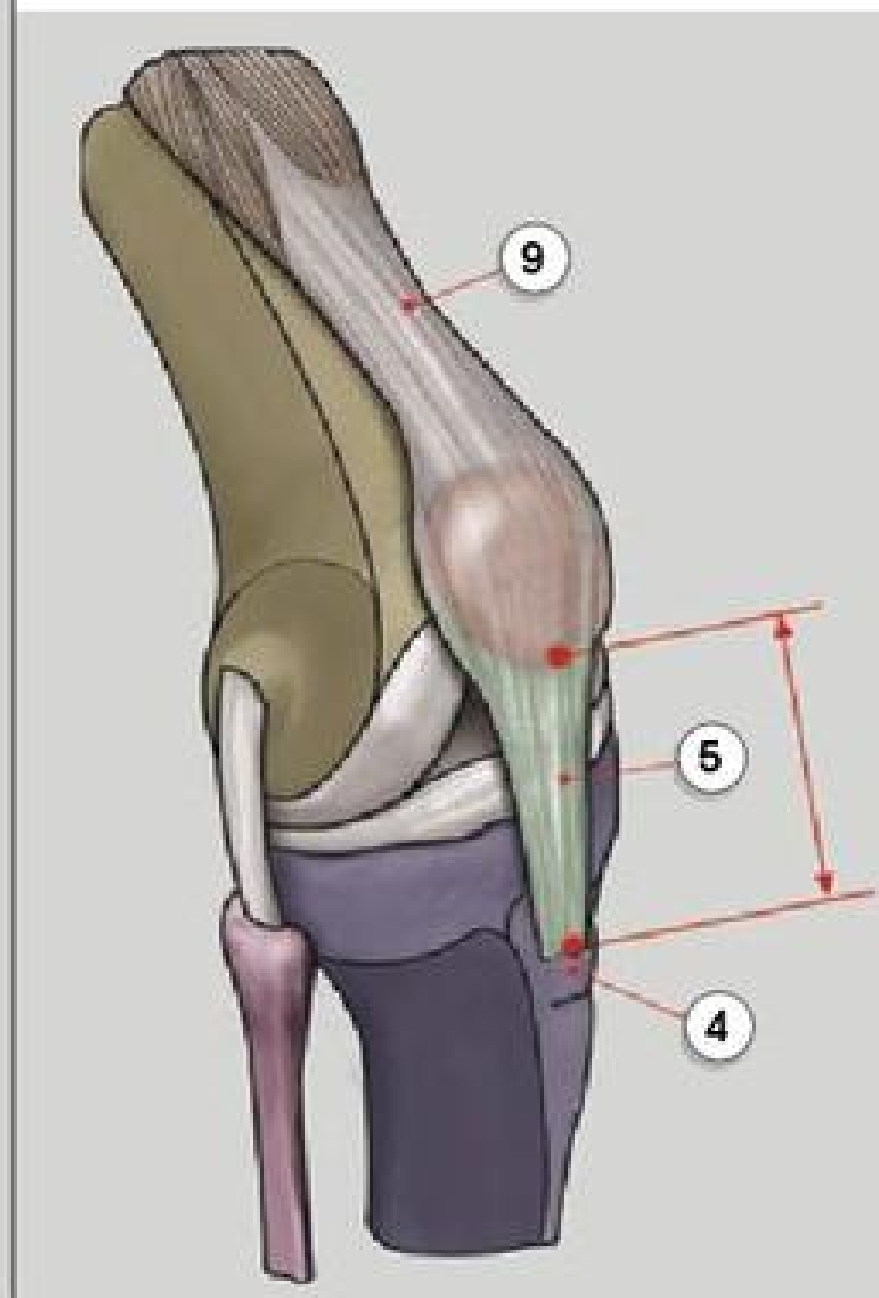

THE HEAD OF THE **FEMUR** IS **ROLLING** OVER THE TOP OF THE **TIBIA**, **NOT TURNING**.





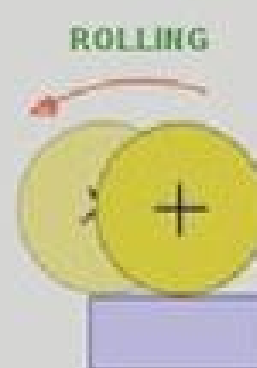

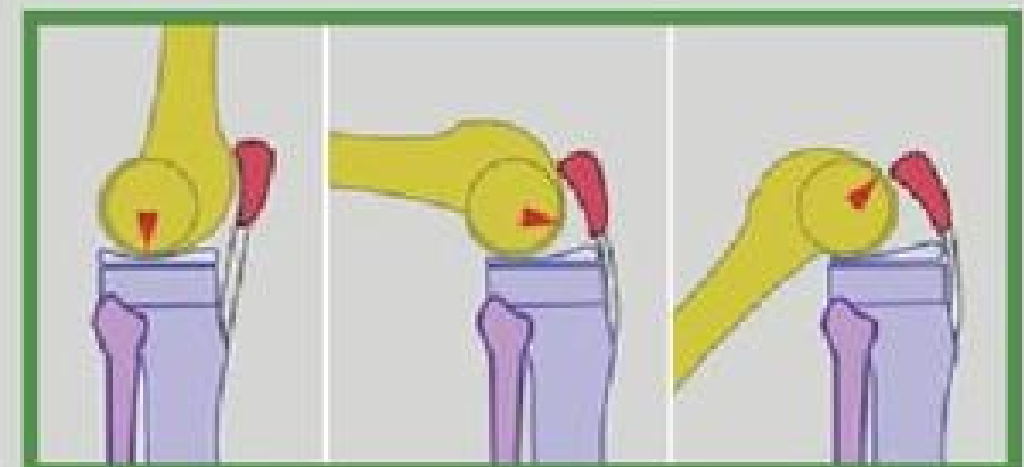

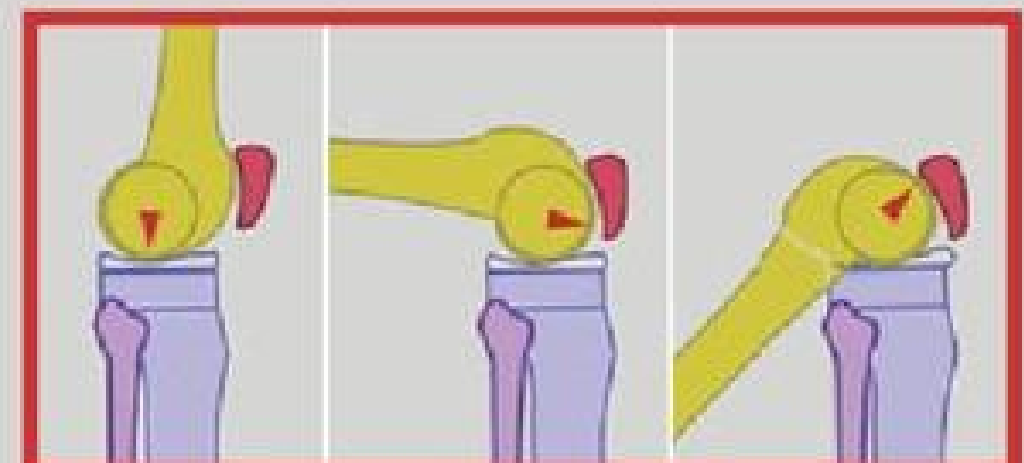

## 3D SCAN OF RIGHT KNEE

BENT

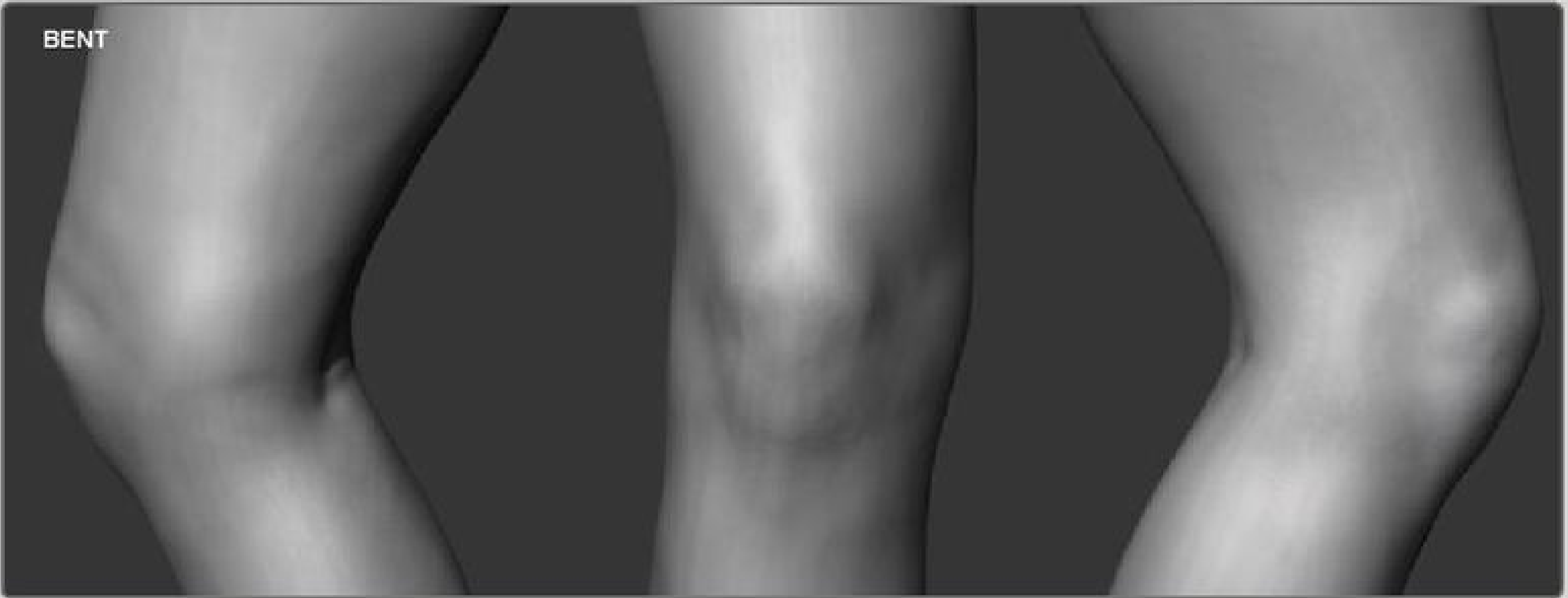

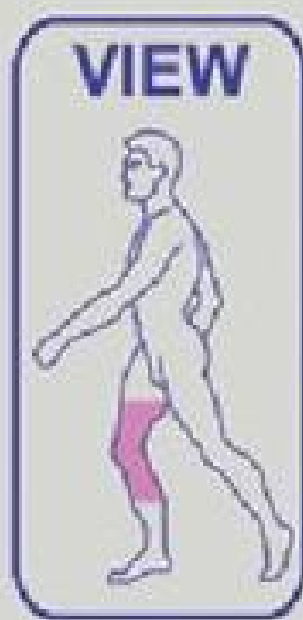

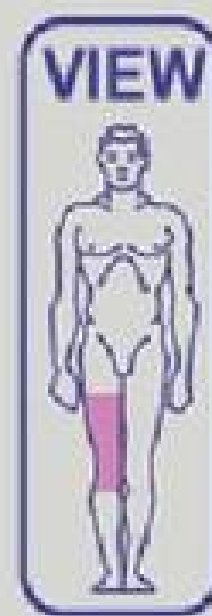

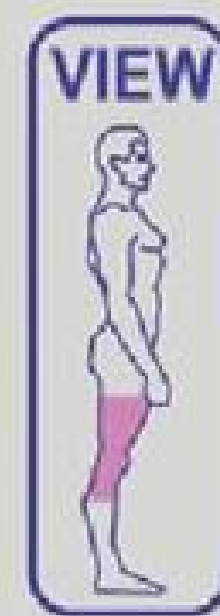

STRAIGHTENED



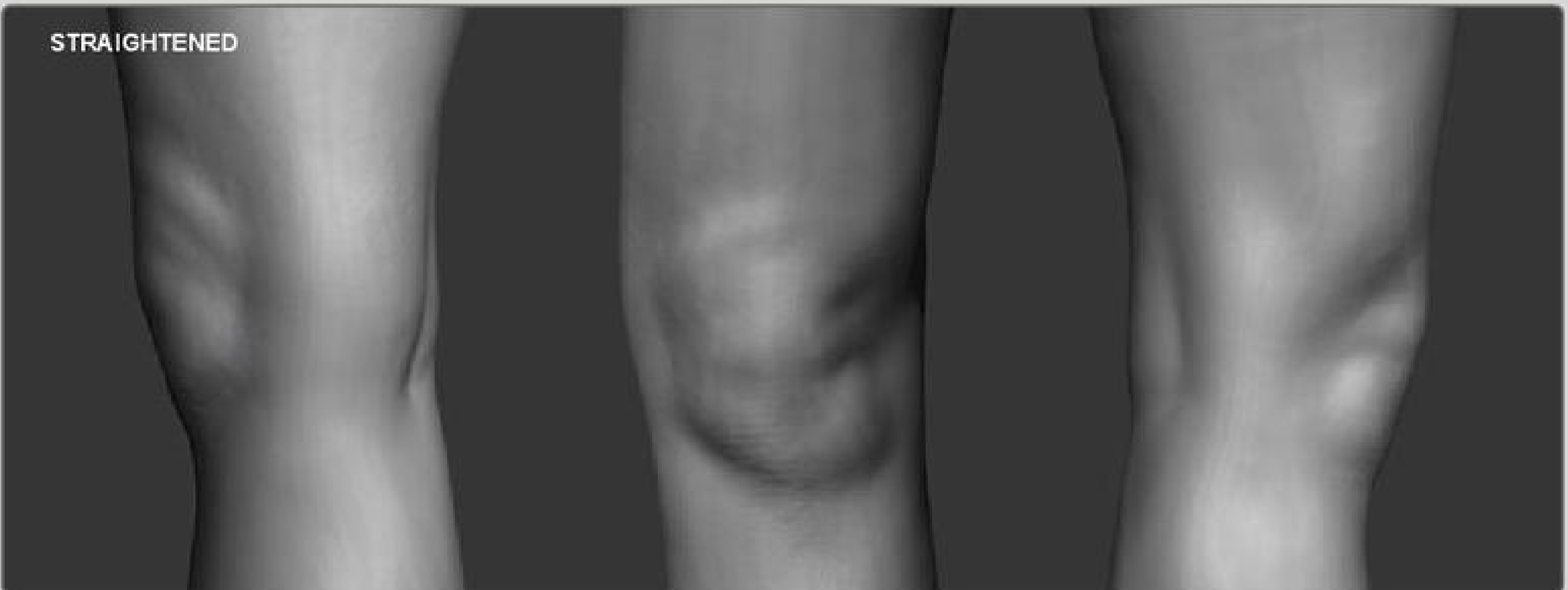

## 3D SCAN OF LEFT KNEE

BENT



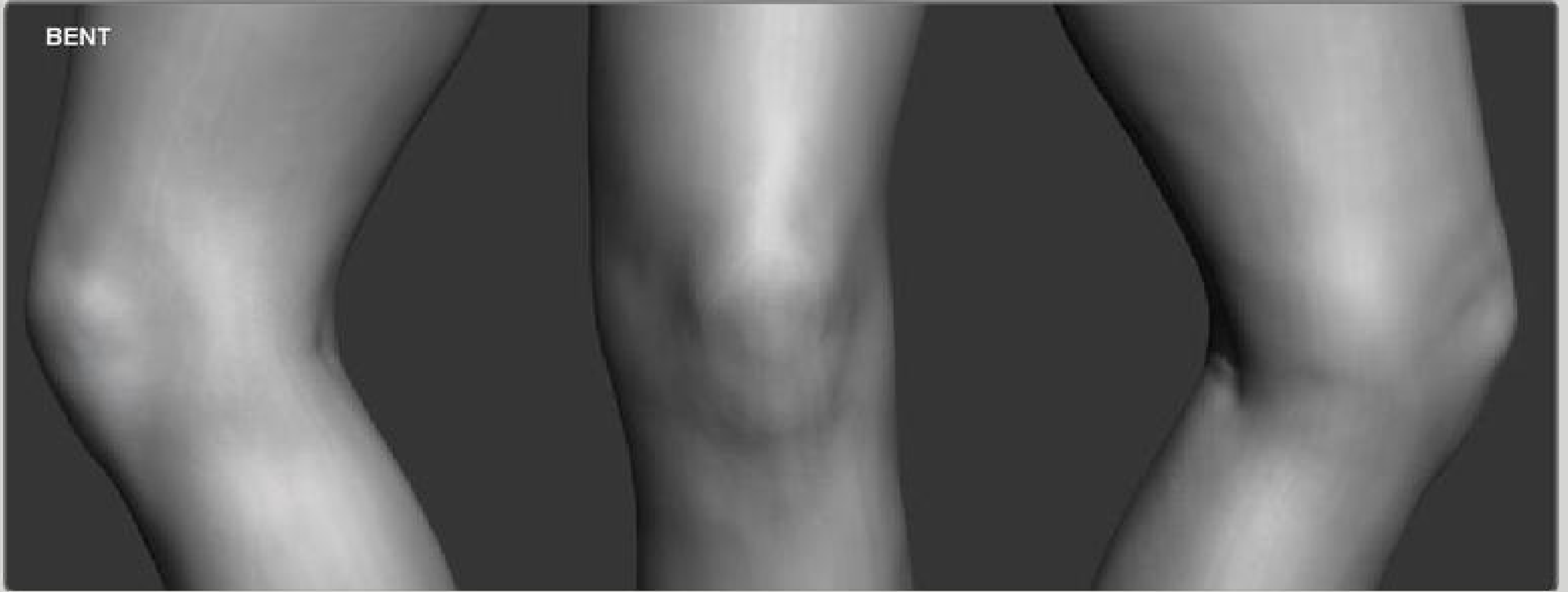

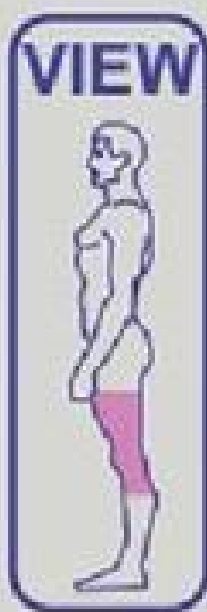

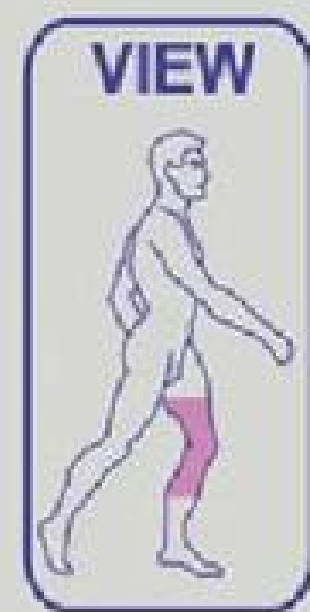

STRAIGHTENED



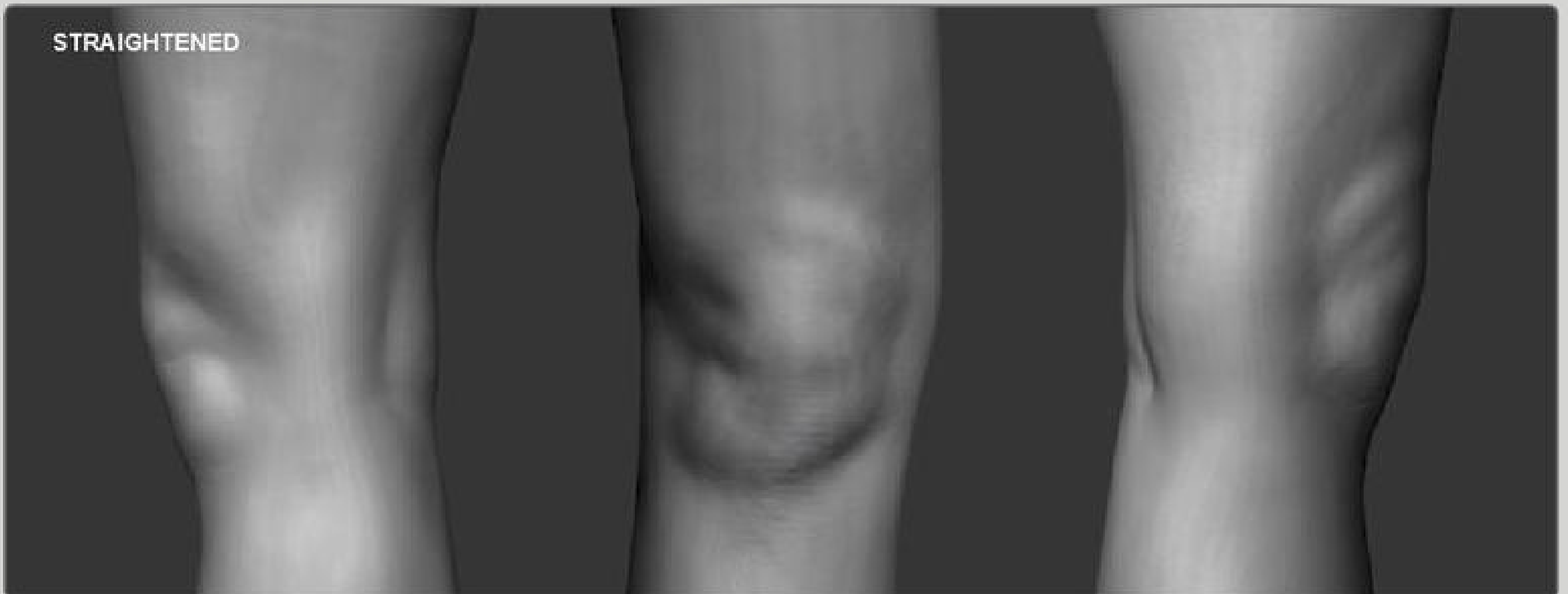

## 3D SCAN OF LEFT AND RIGHT KNEES

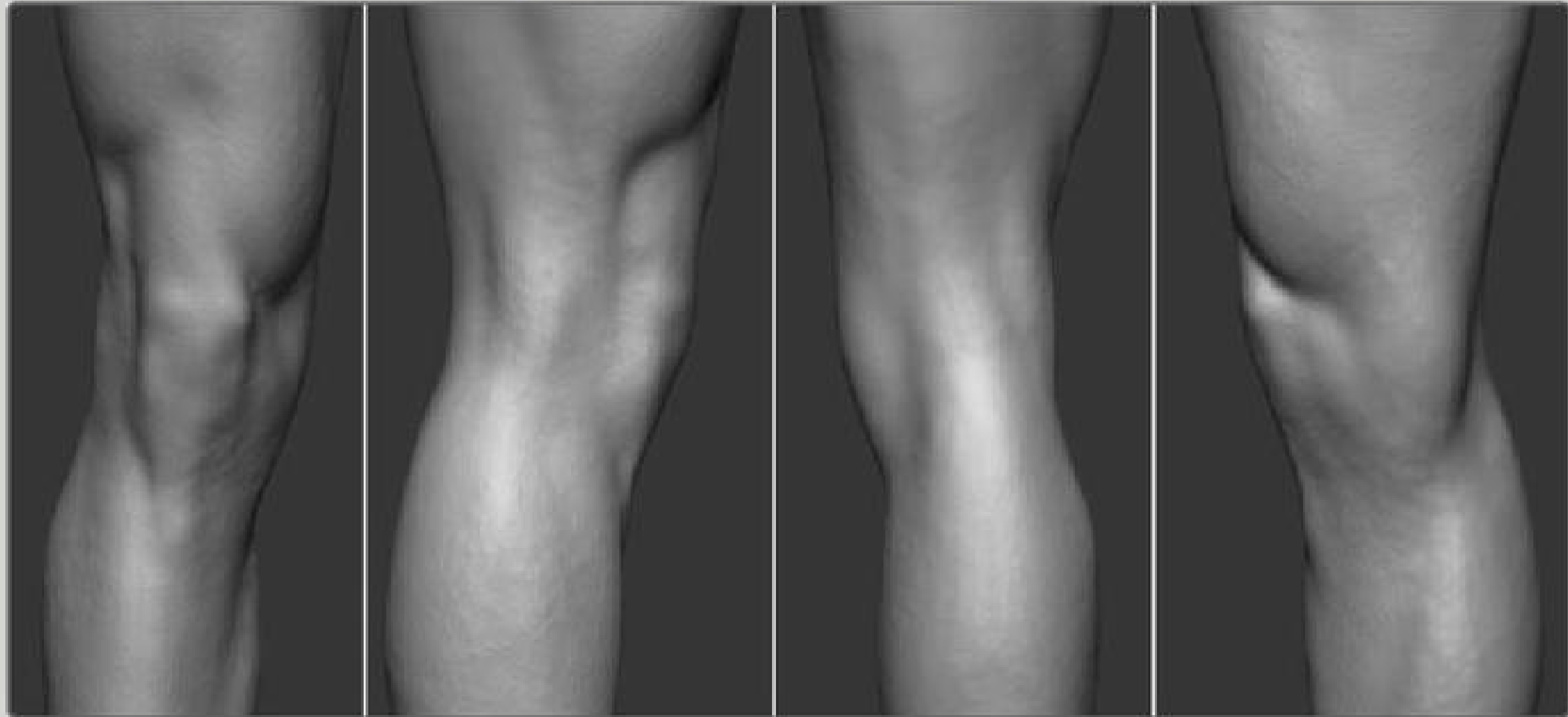

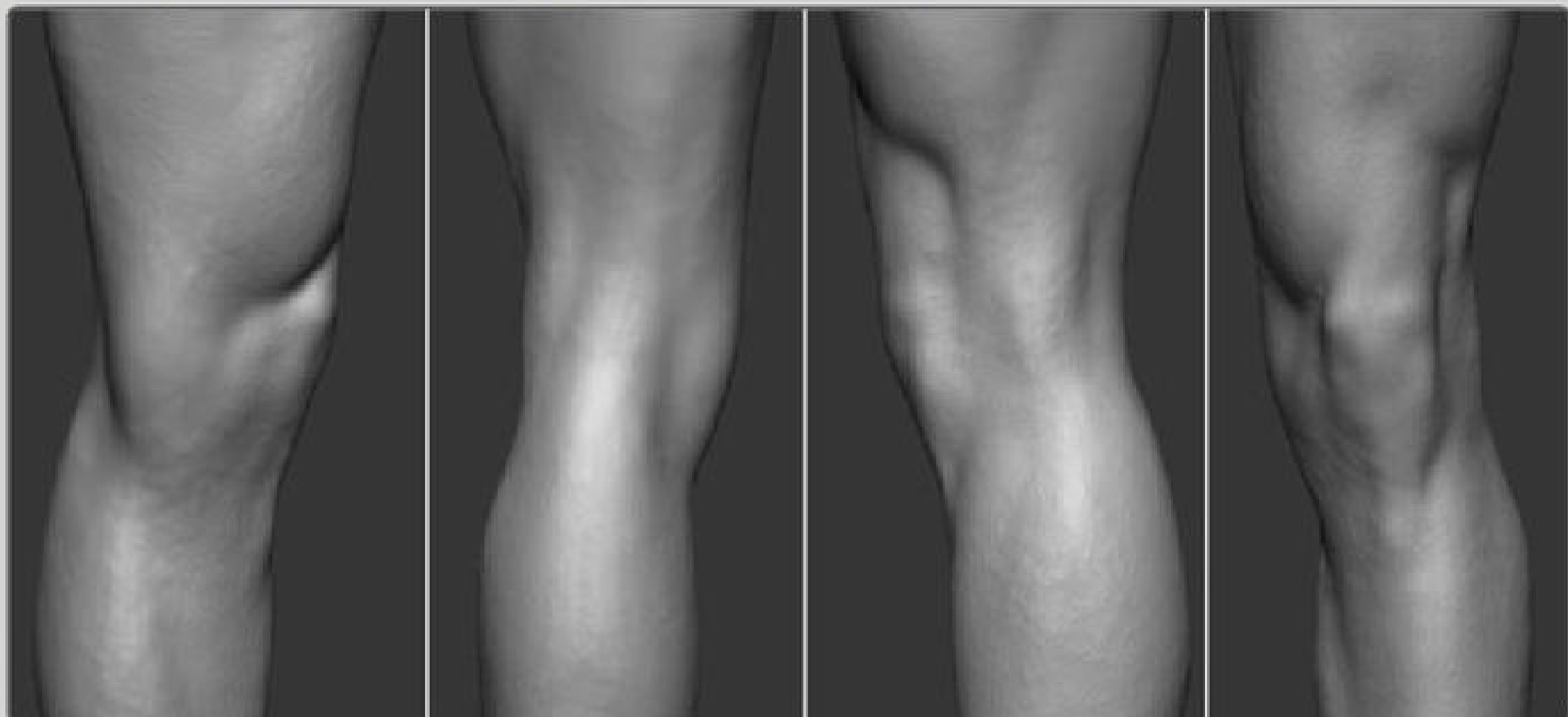

## FEMALE LEGS





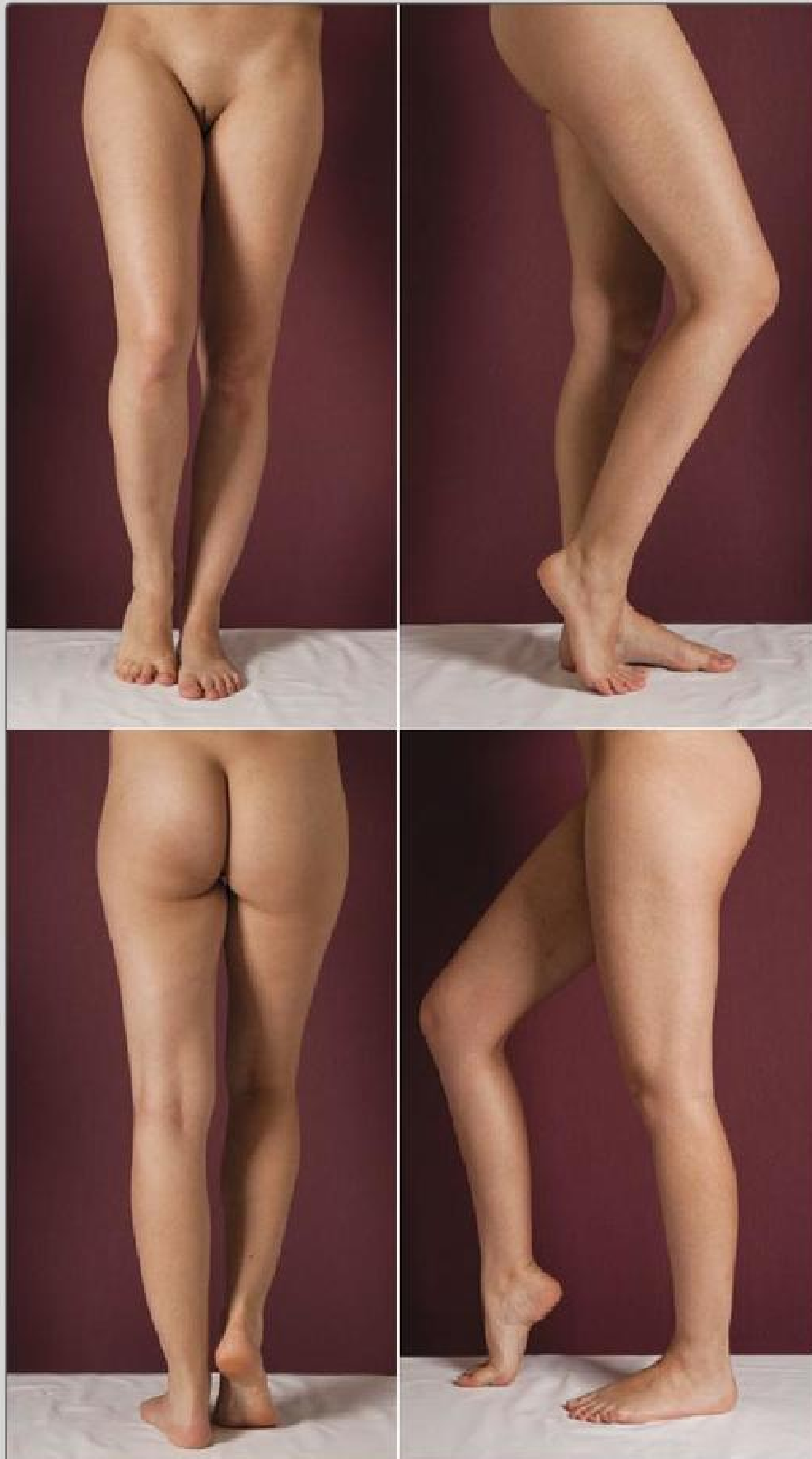

## LEG SHAPES VIEWED FROM ALL SIDES



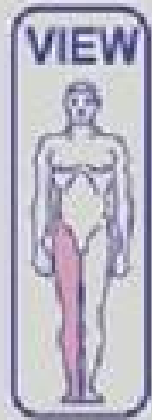

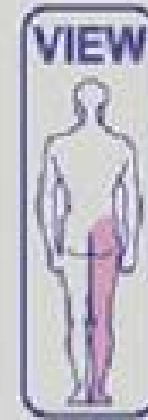

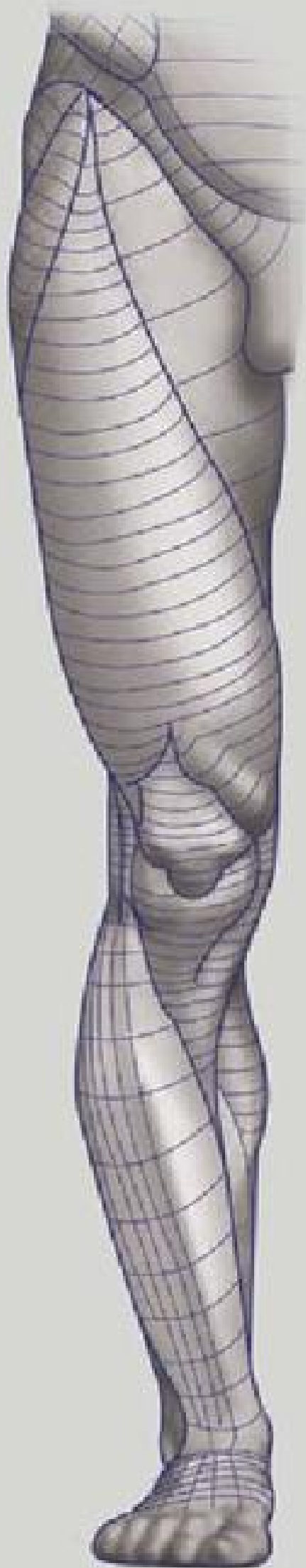

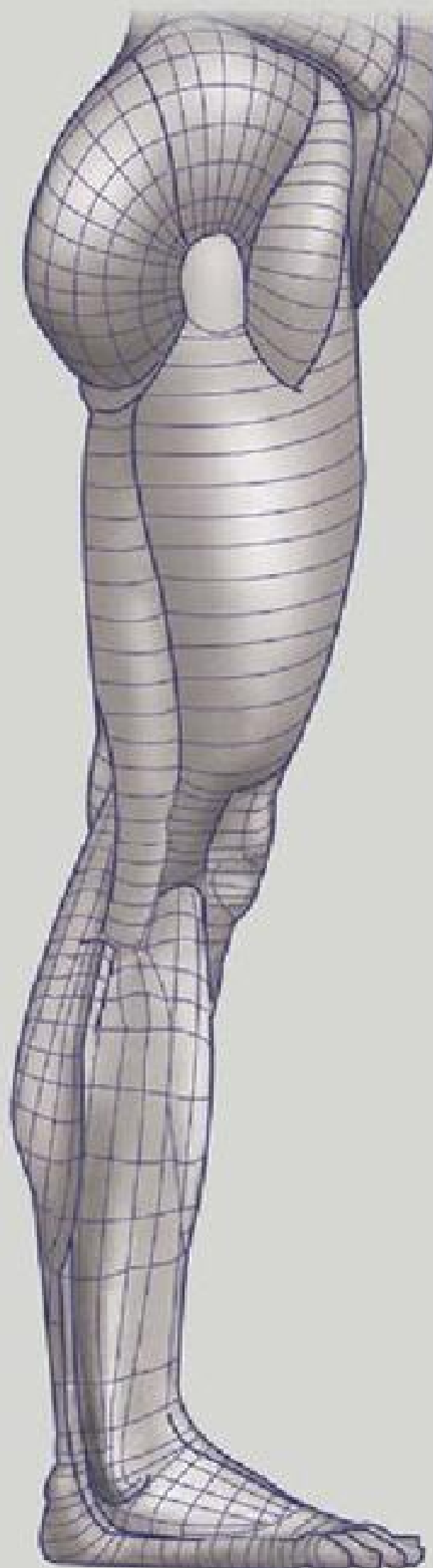

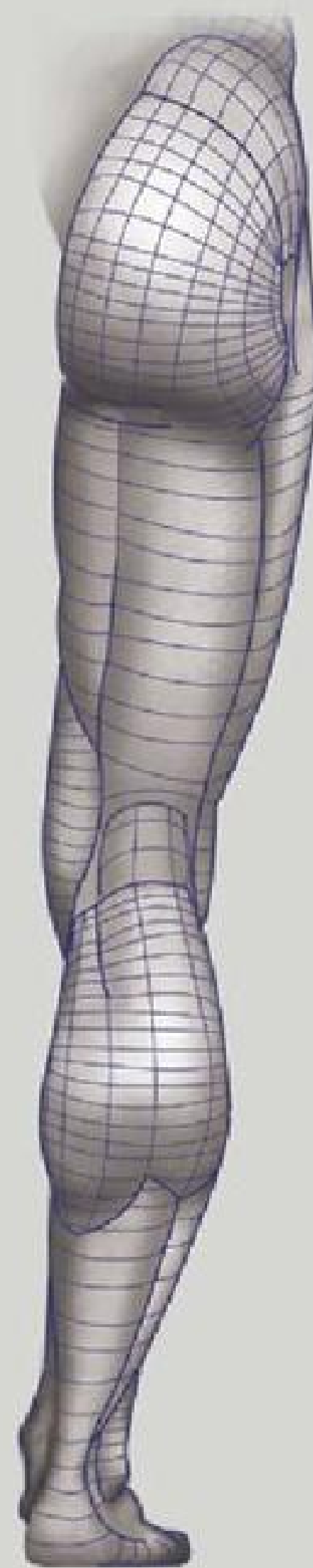

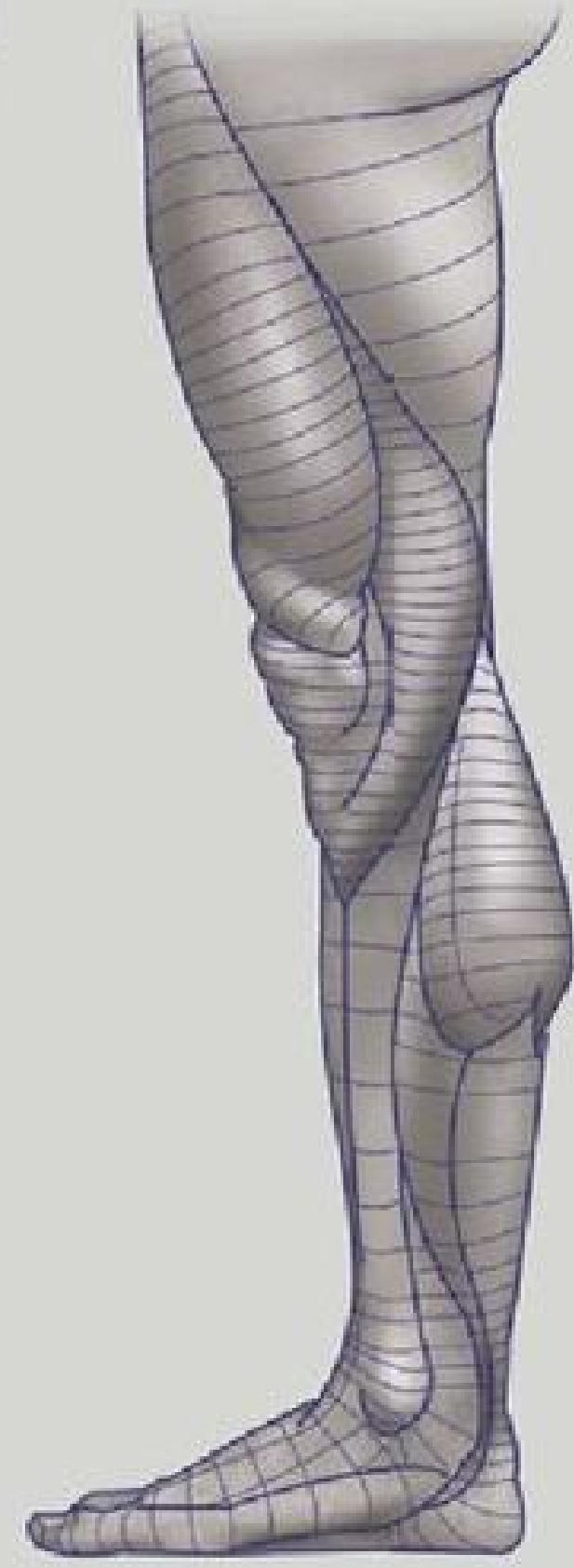

## 3D SCAN OF LOWER LIMB

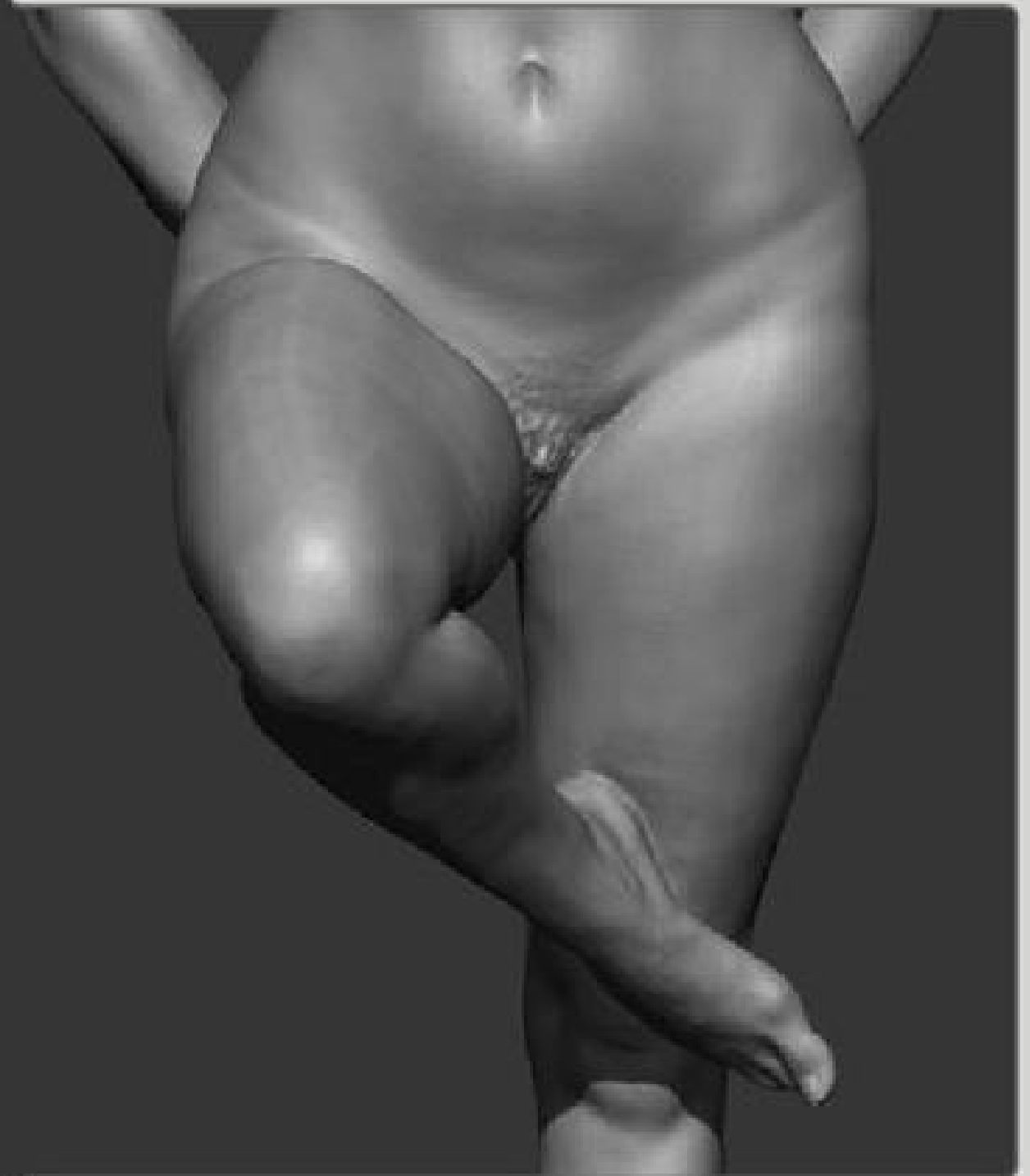

## MUSCLES TRAVERSING DOWN THE LOWER LIMB

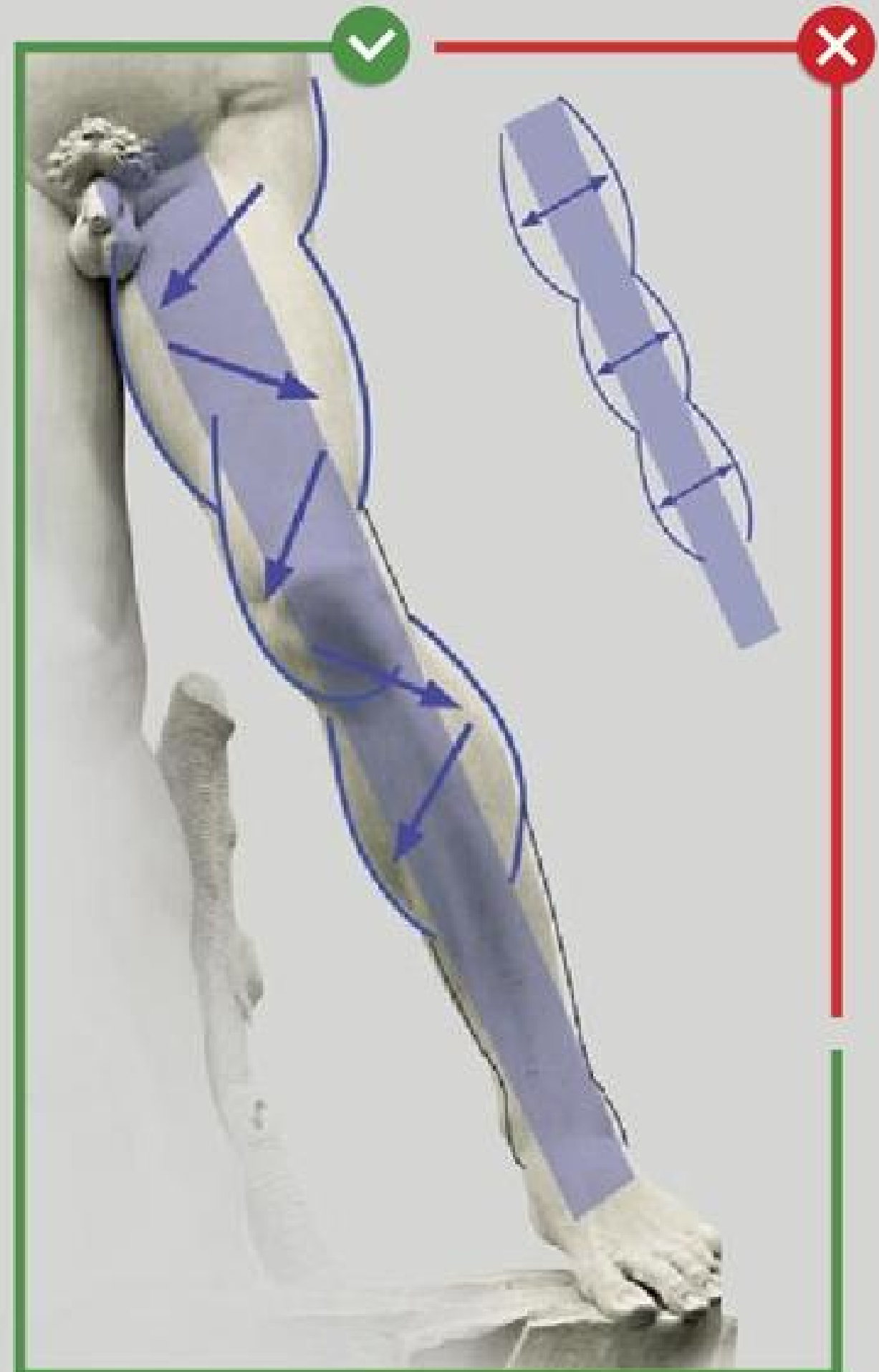

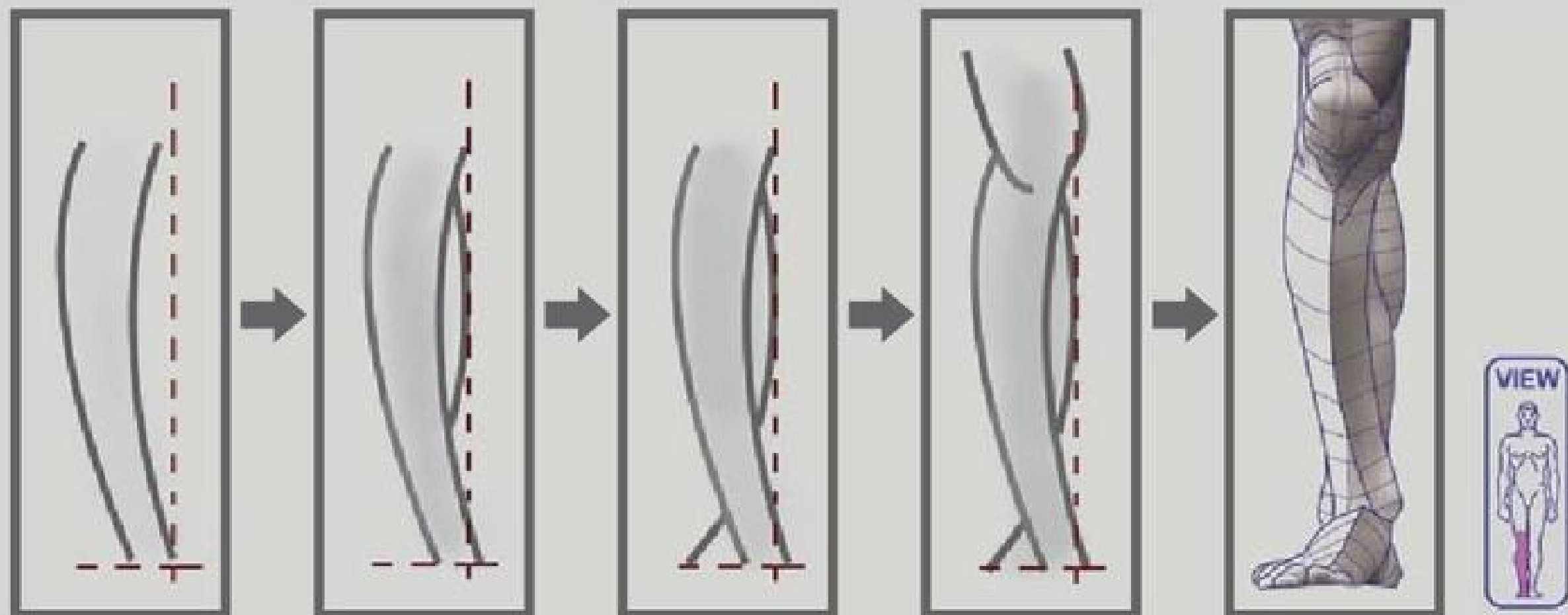

## ADDITIONAL SHAPES OF THE LEG AND FOOT

HEEL IS MOSTLY SHAPED BY **FAT PAD**.



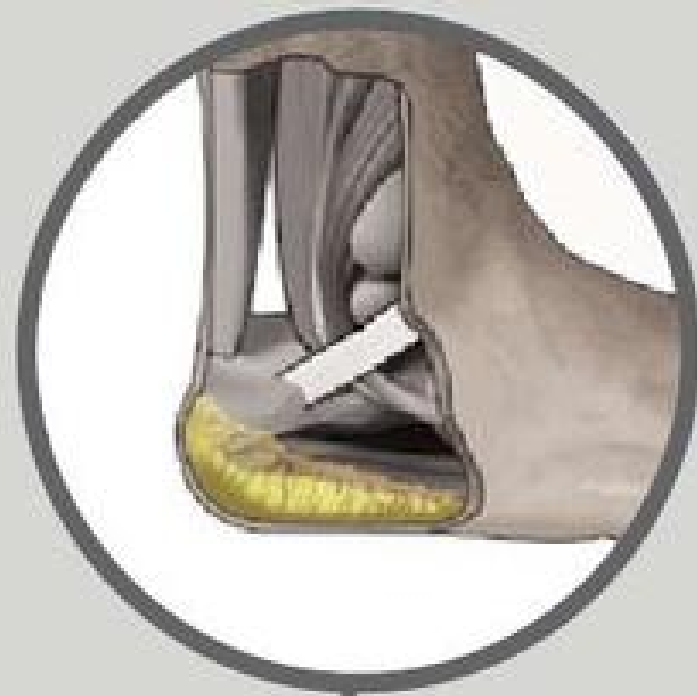

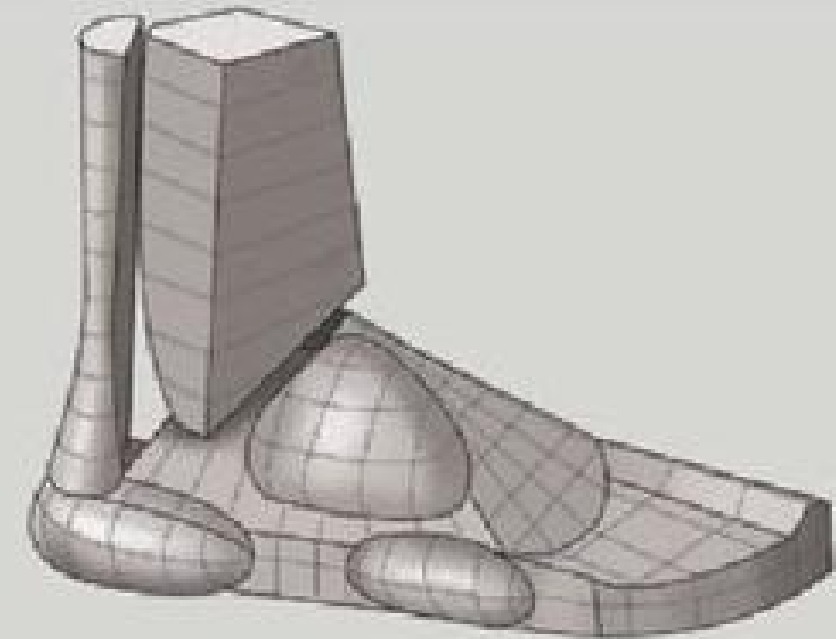

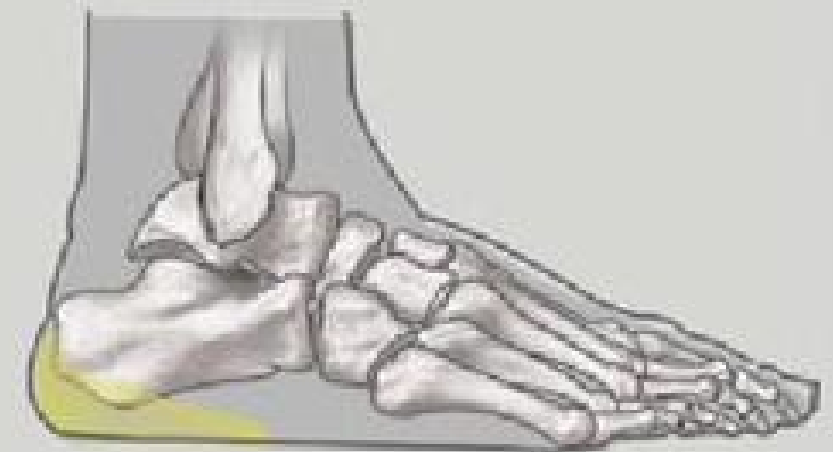

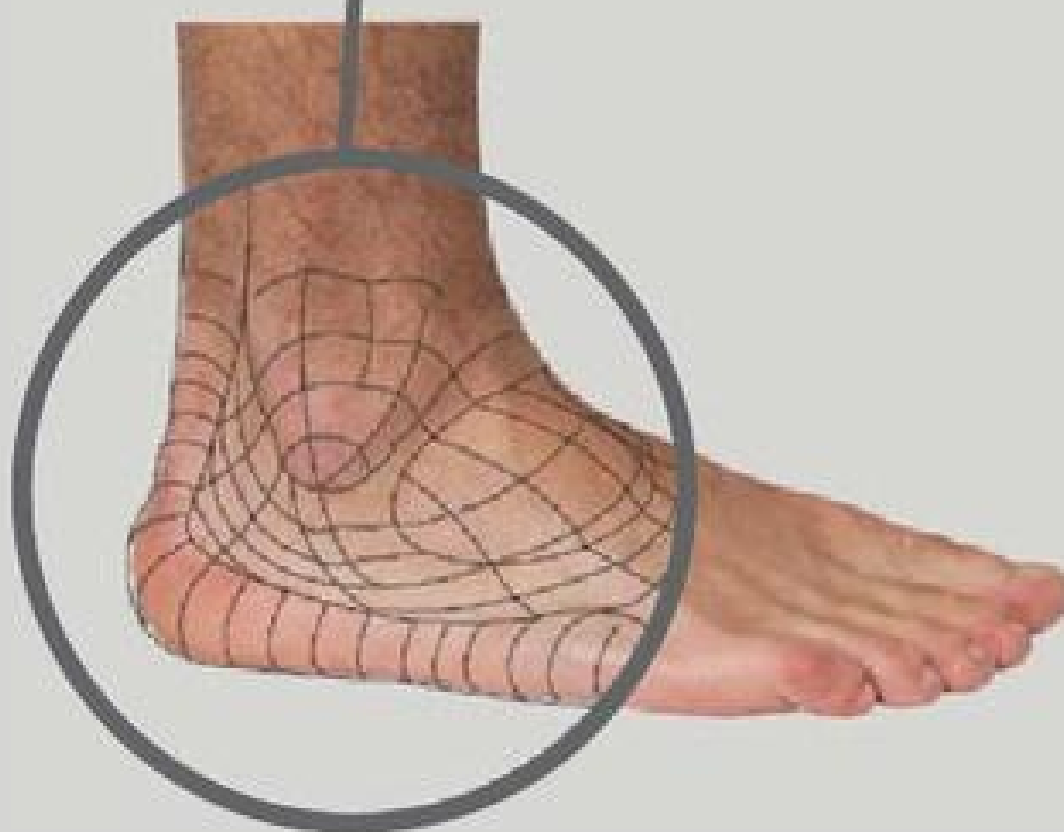

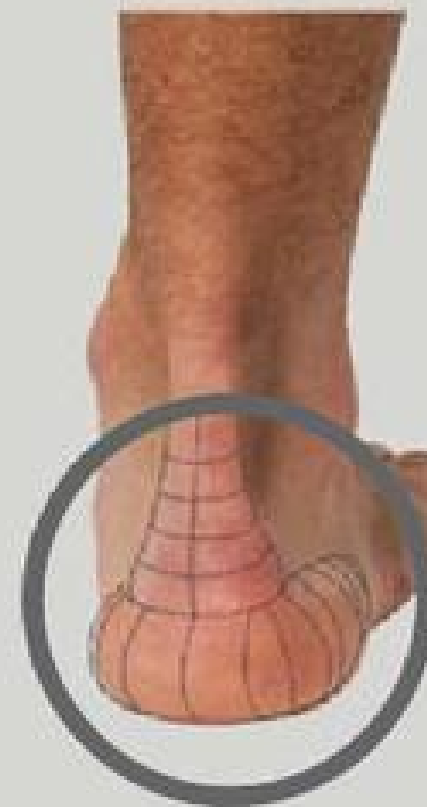

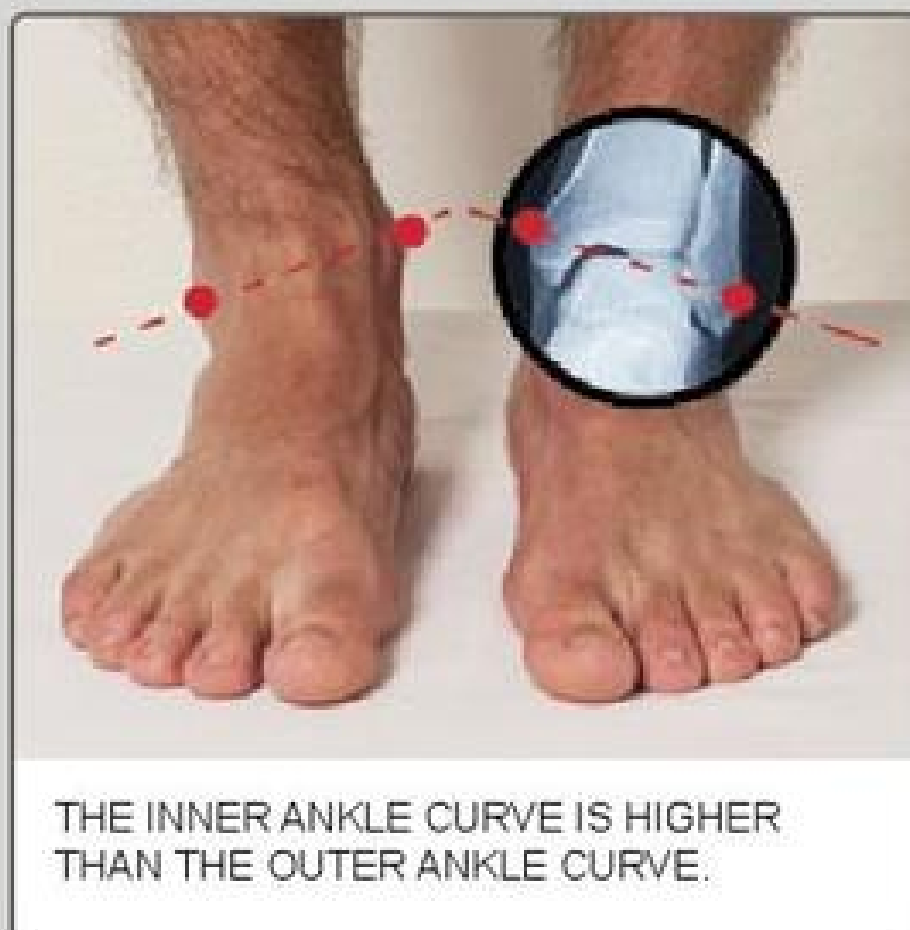

THE INNER ANKLE CURVE IS HIGHER THAN THE OUTER ANKLE CURVE.



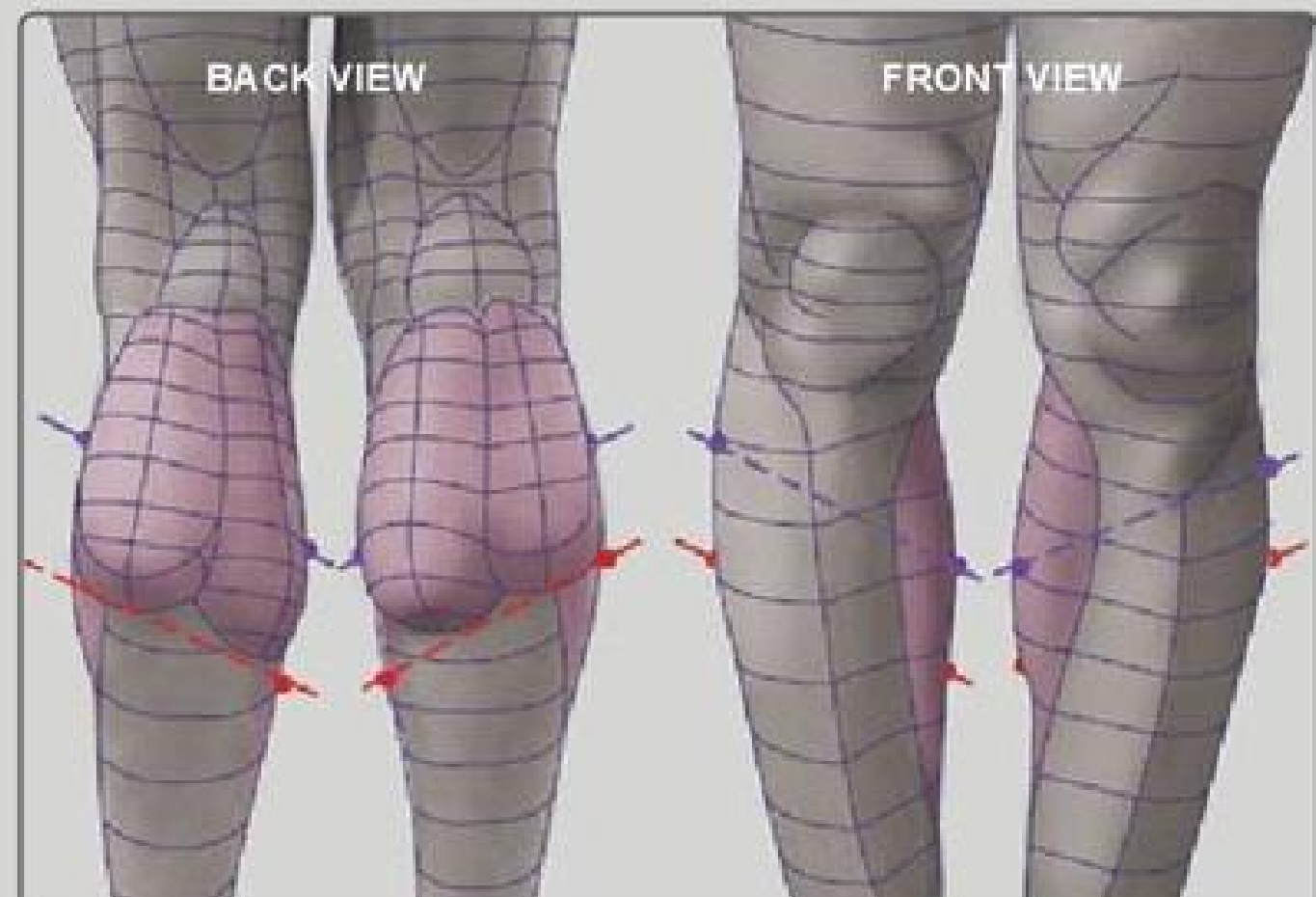

INNER PORTIONS OF THE CALF MUSCLES ARE LOCATED LOWER AND SHAPES ARE MORE ROUND AND MASSIVE THAN THE OUTER PORTION.



## FOOT MUSCLES



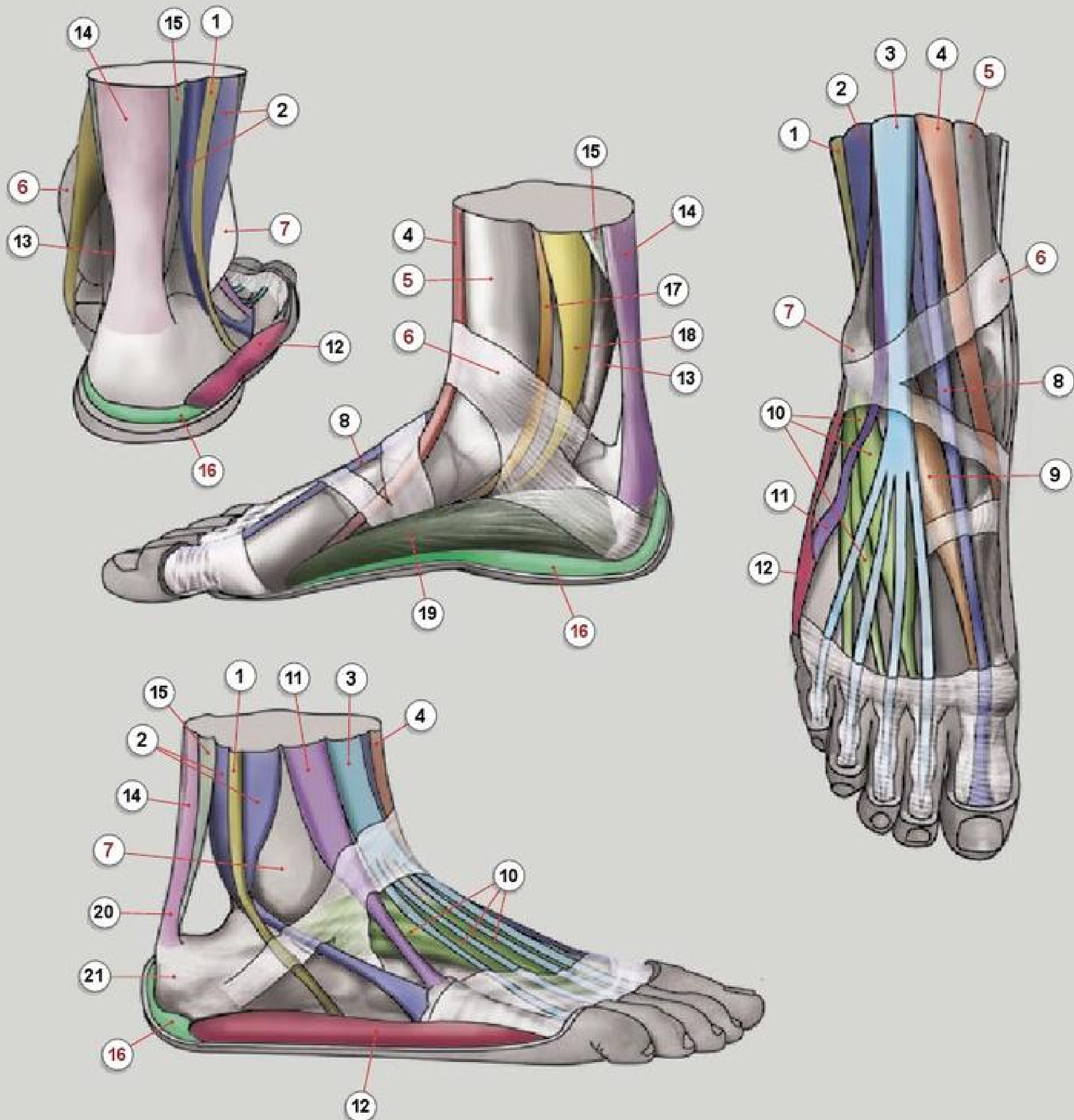

|                                |                              |                            |
|--------------------------------|------------------------------|----------------------------|
| 1 PERONEUS LONGUS              | 8 EXTENSOR HALLUCIS LONGUS   | 15 SOLEUS                  |
| 2 PERONEUS BREVIS              | 9 EXTENSOR HALLUCIS BREVIS   | 16 FAT PAD                 |
| 3 EXTENSOR DIGITORUM LONGUS    | 10 EXTENSOR DIGITORUM BREVIS | 17 TIBIALIS POSTERIOR      |
| 4 TIBIALIS ANTERIOR            | 11 PERONEUS TERTIUS          | 18 FLEXOR DIGITORUM LONGUS |
| 5 MEDIAL SURFACE OF TIBIA BONE | 12 ABDUCTOR DIGITI MINIMI    | 19 ABDUCTOR HALLUCIS       |
| 6 MEDIAL ANKLE (M. MALLEOLUS)  | 13 FLEXOR HALLUCIS LONGUS    | 20 ACHILLES TENDON         |
| 7 LATERAL ANKLE (L. MALLEOLUS) | 14 GASTROCNEMIUS             | 21 CALCANEUS BONE          |

## FOOT SHAPES

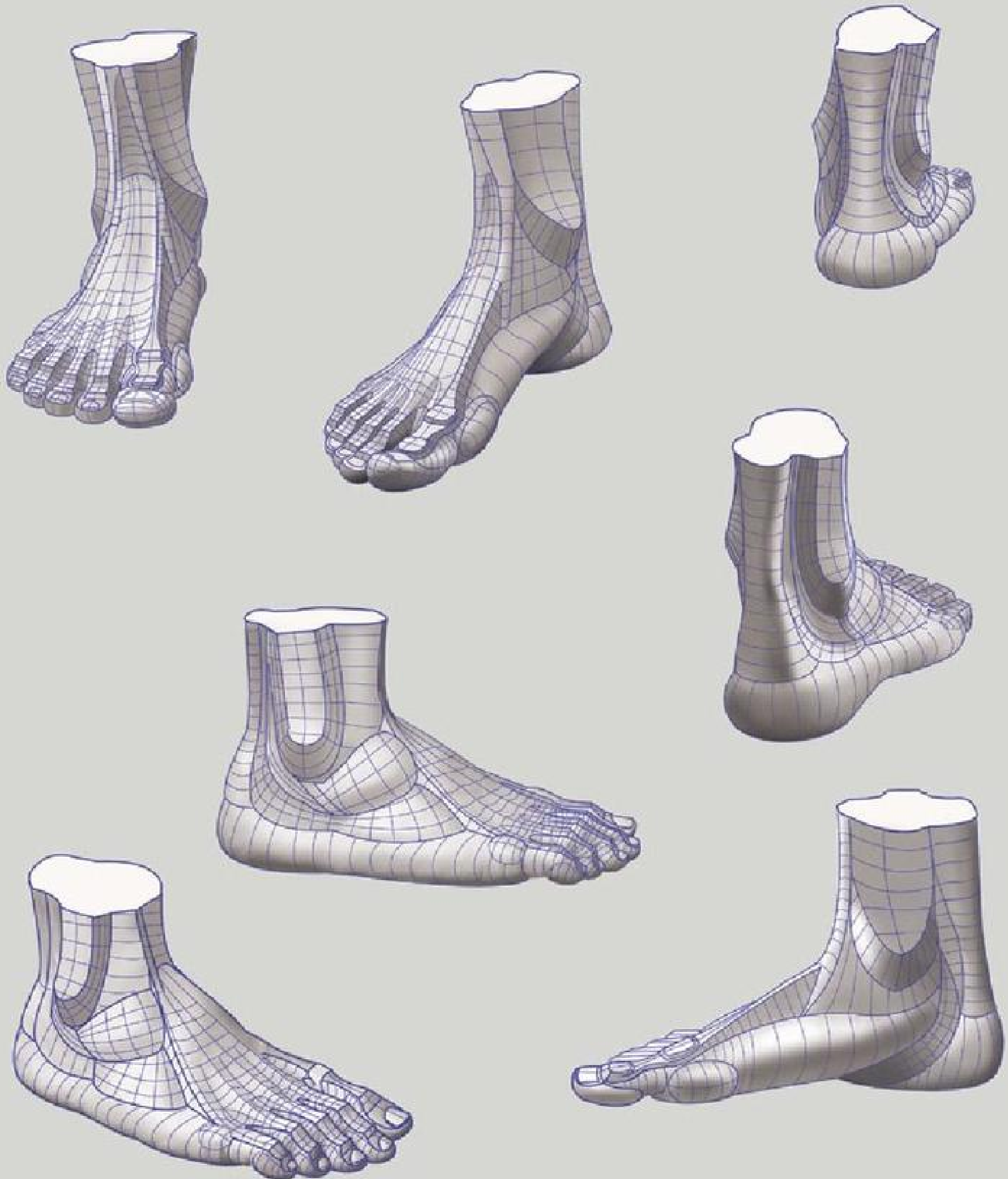

RIGHT FOOT

## FOOT SHAPES AND FORMING A FOOT

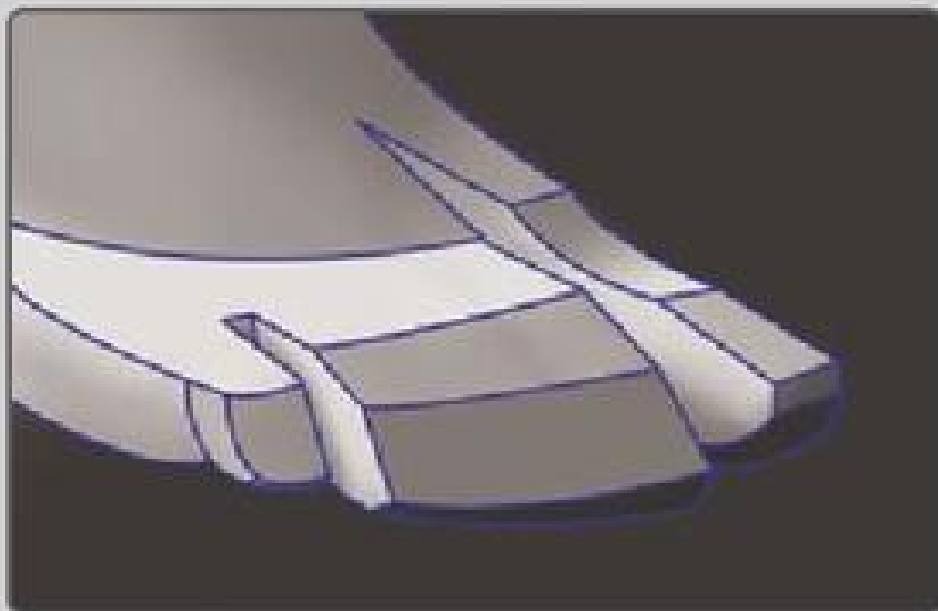

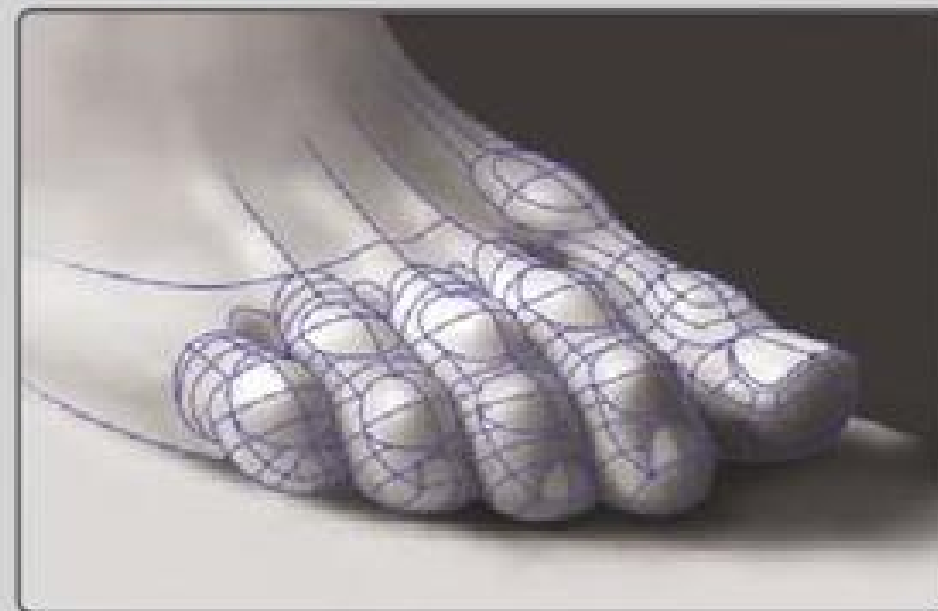

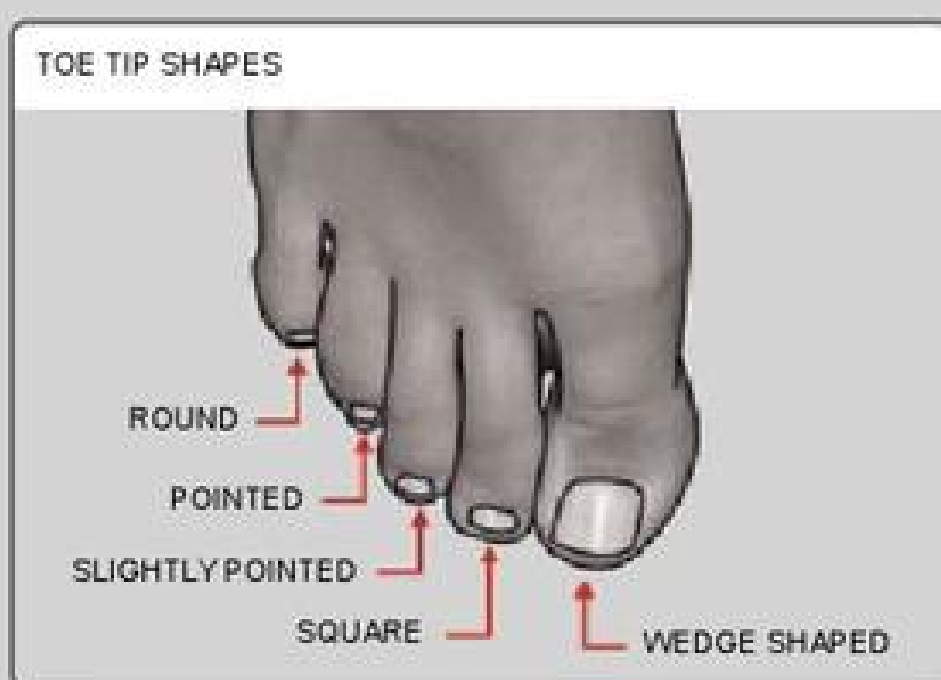

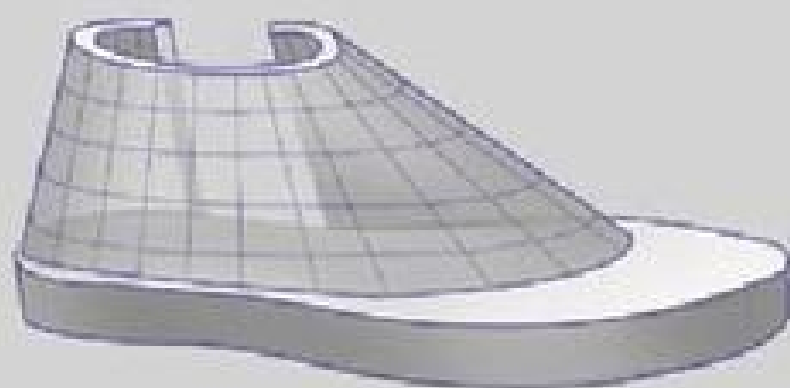

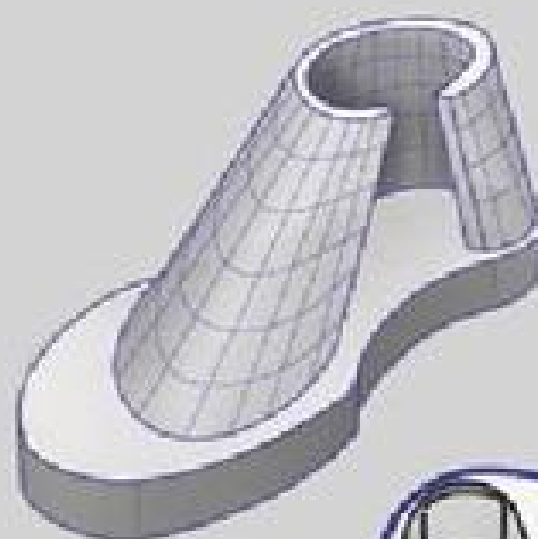

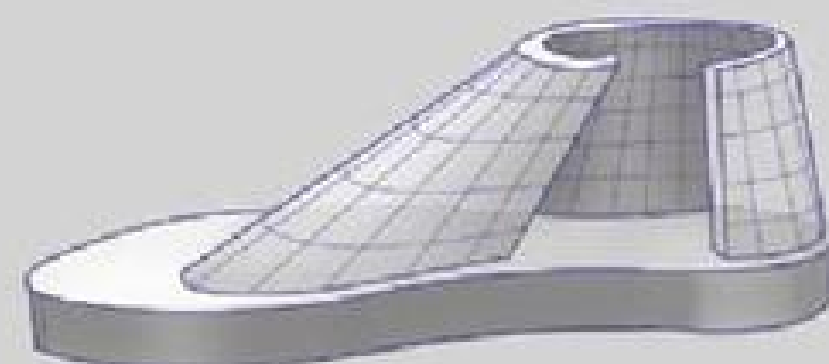

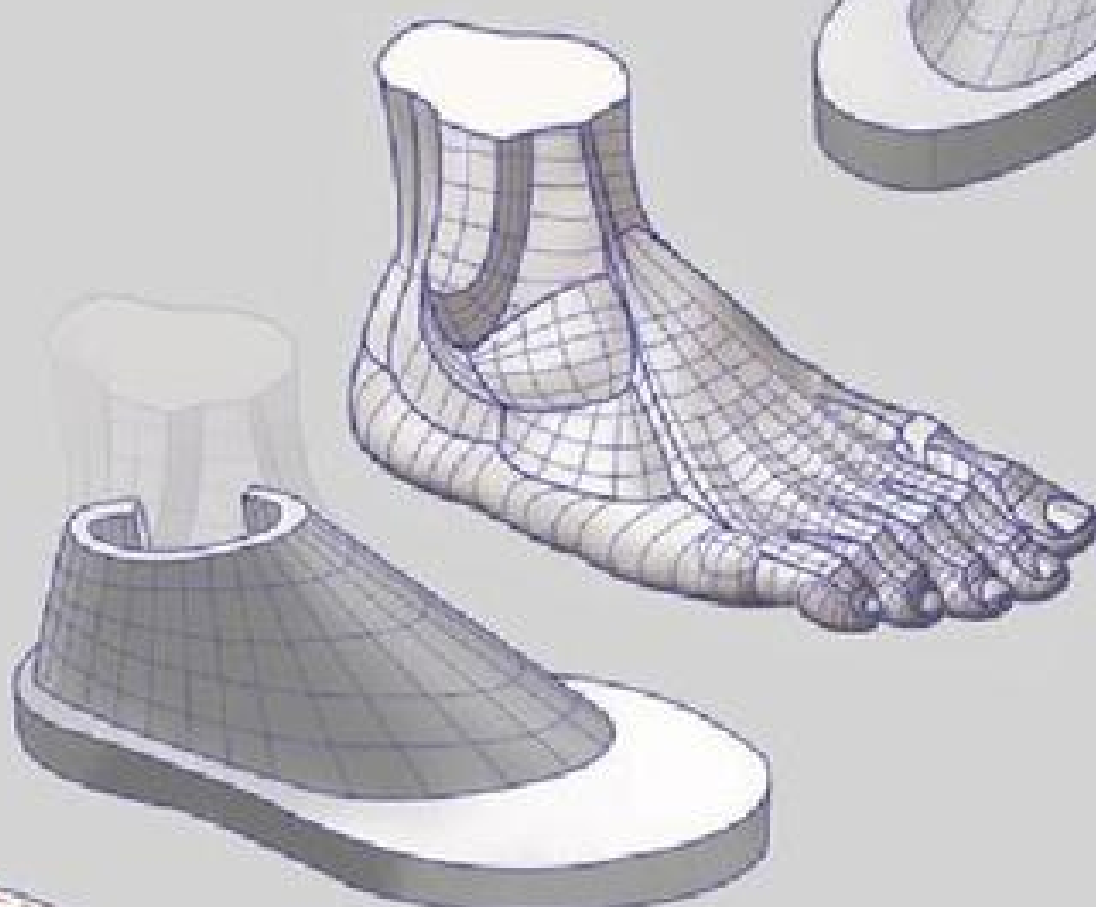

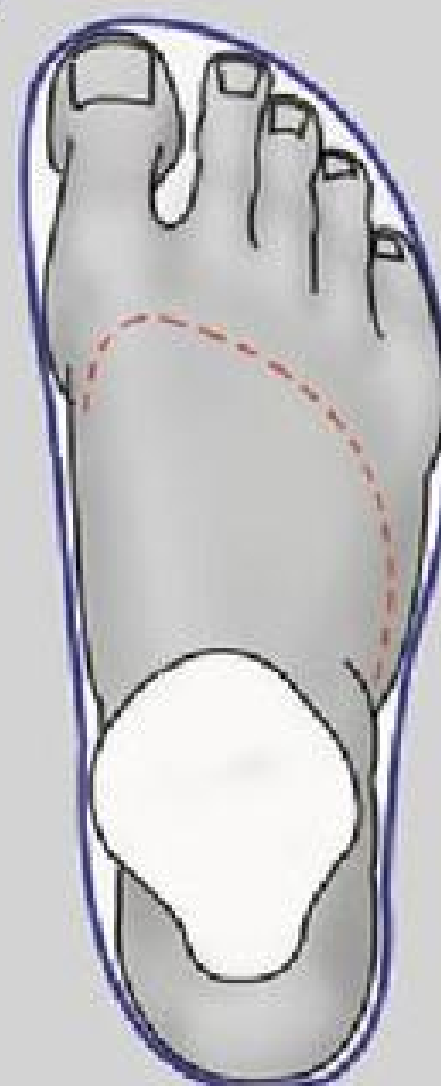

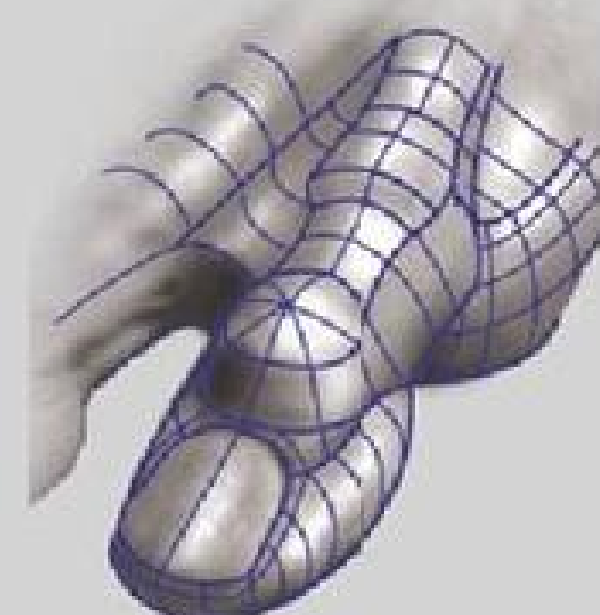

## BLOCKING OUT A FOOT

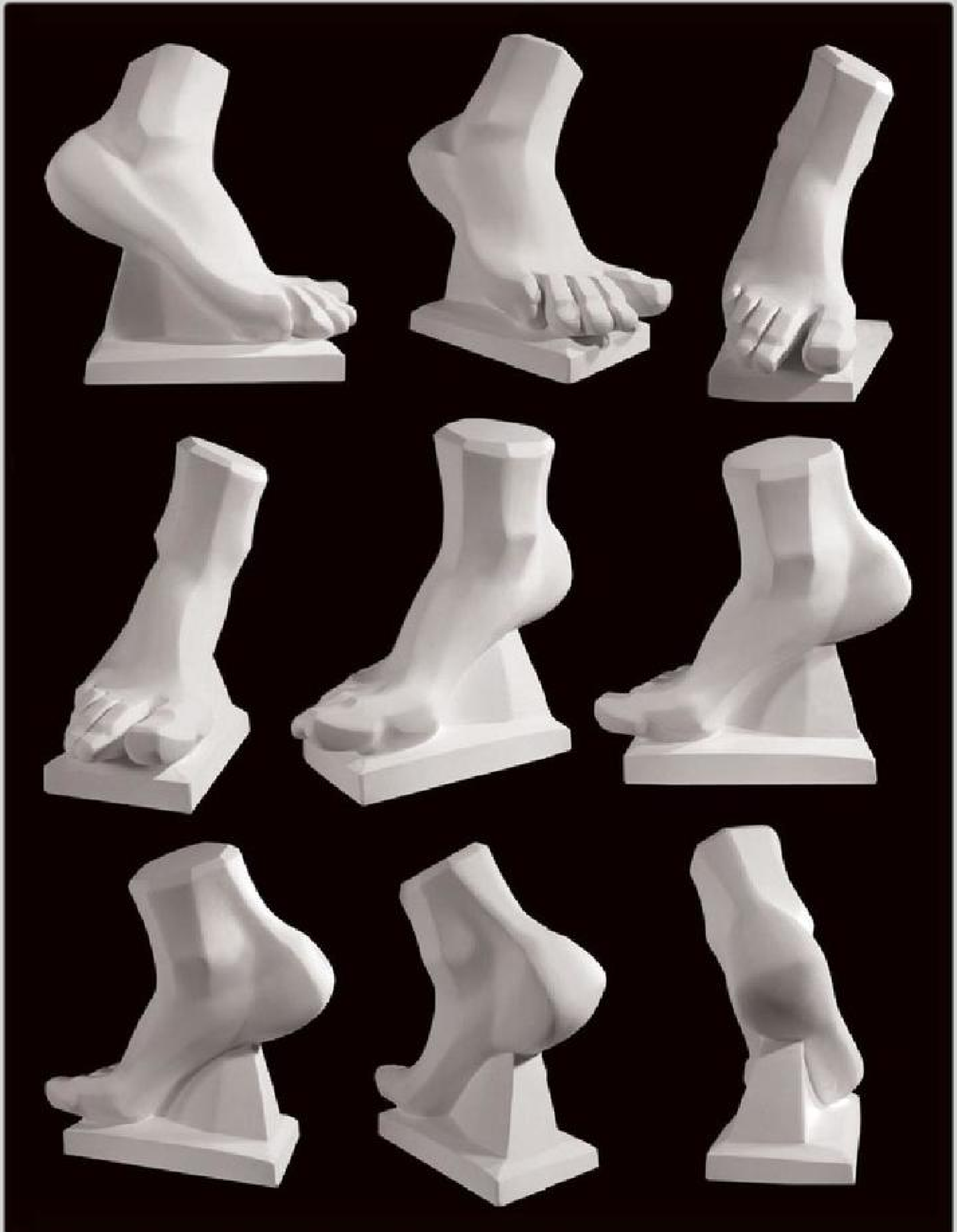

## 3D SCAN OF RIGHT FOOT



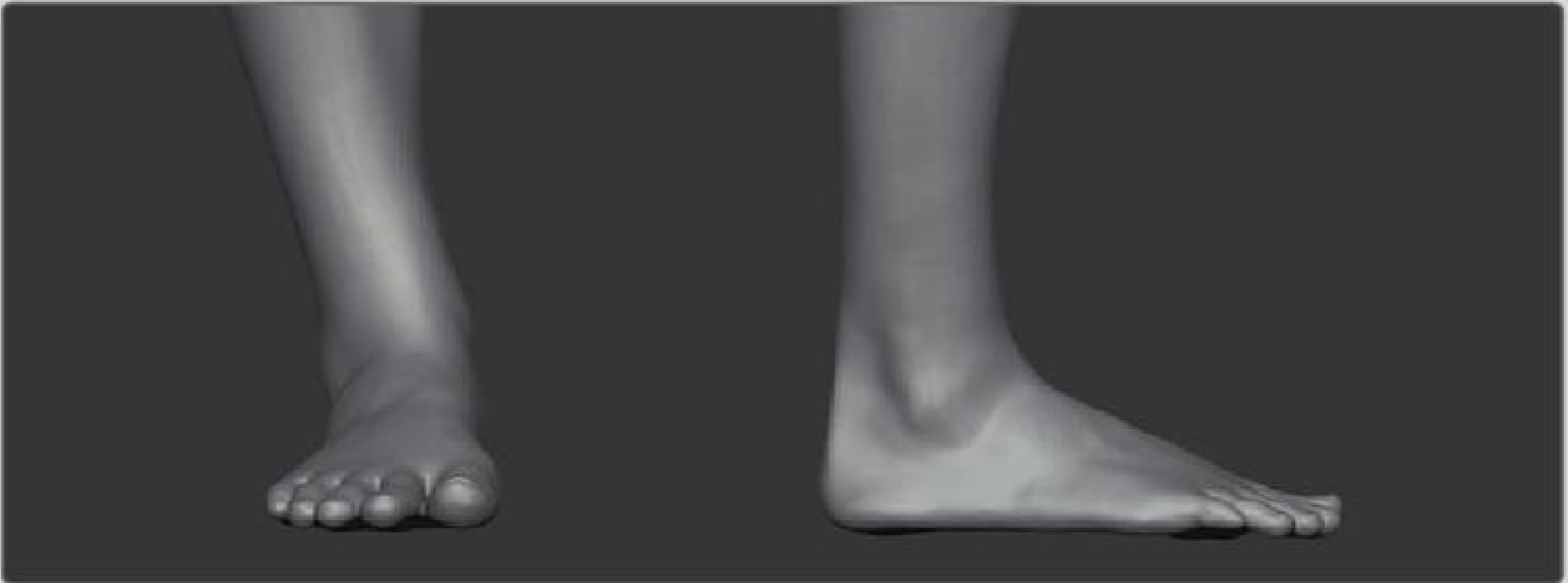

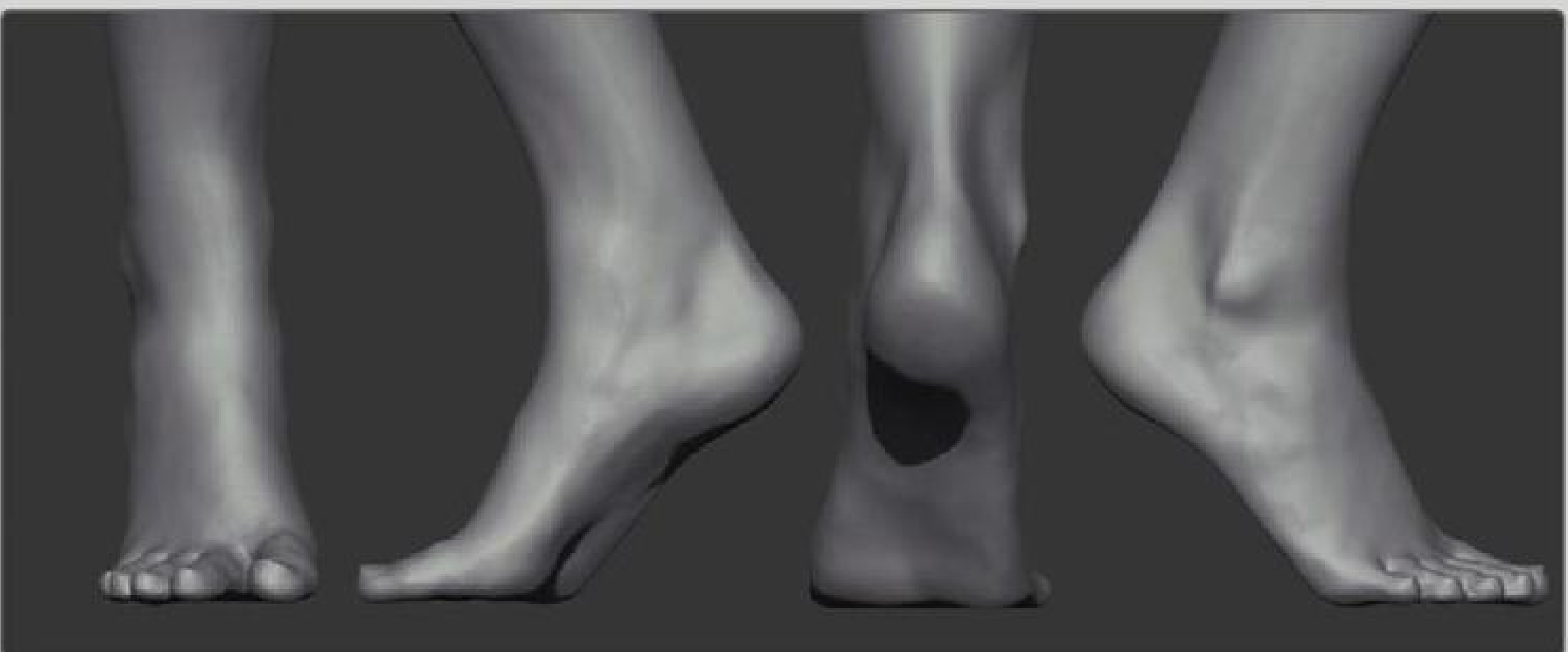

## 3D SCAN OF LEFT FOOT



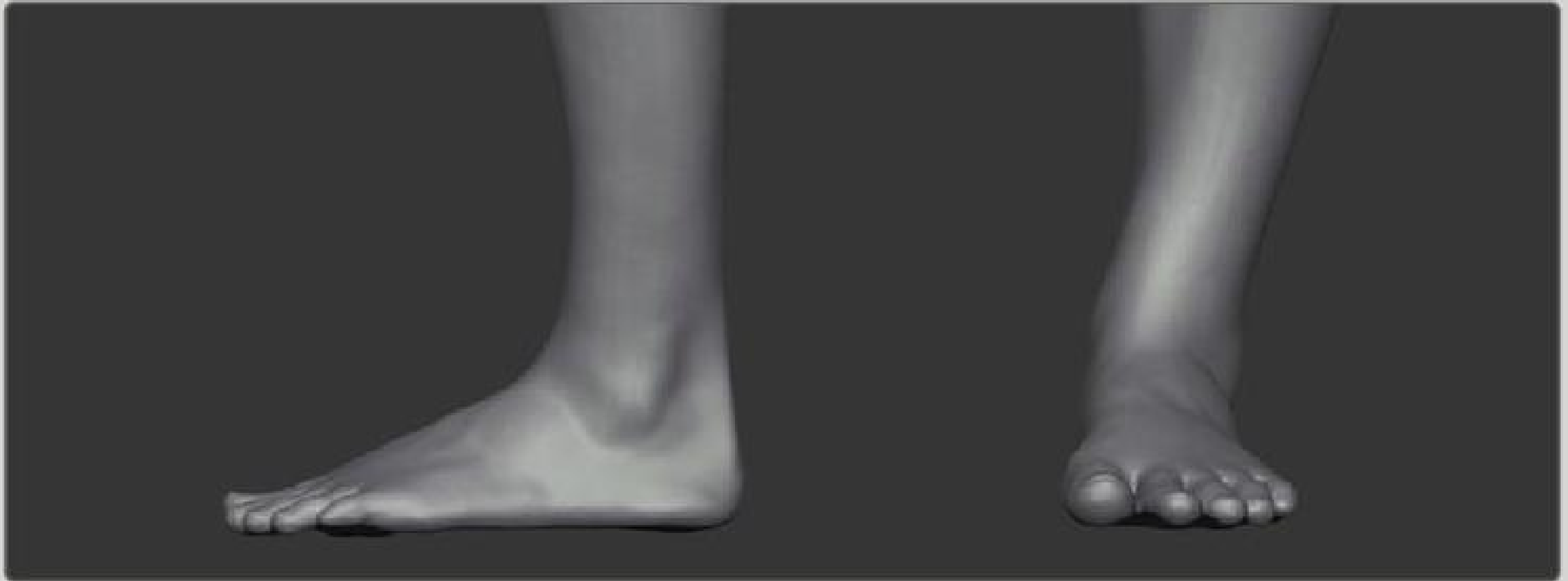

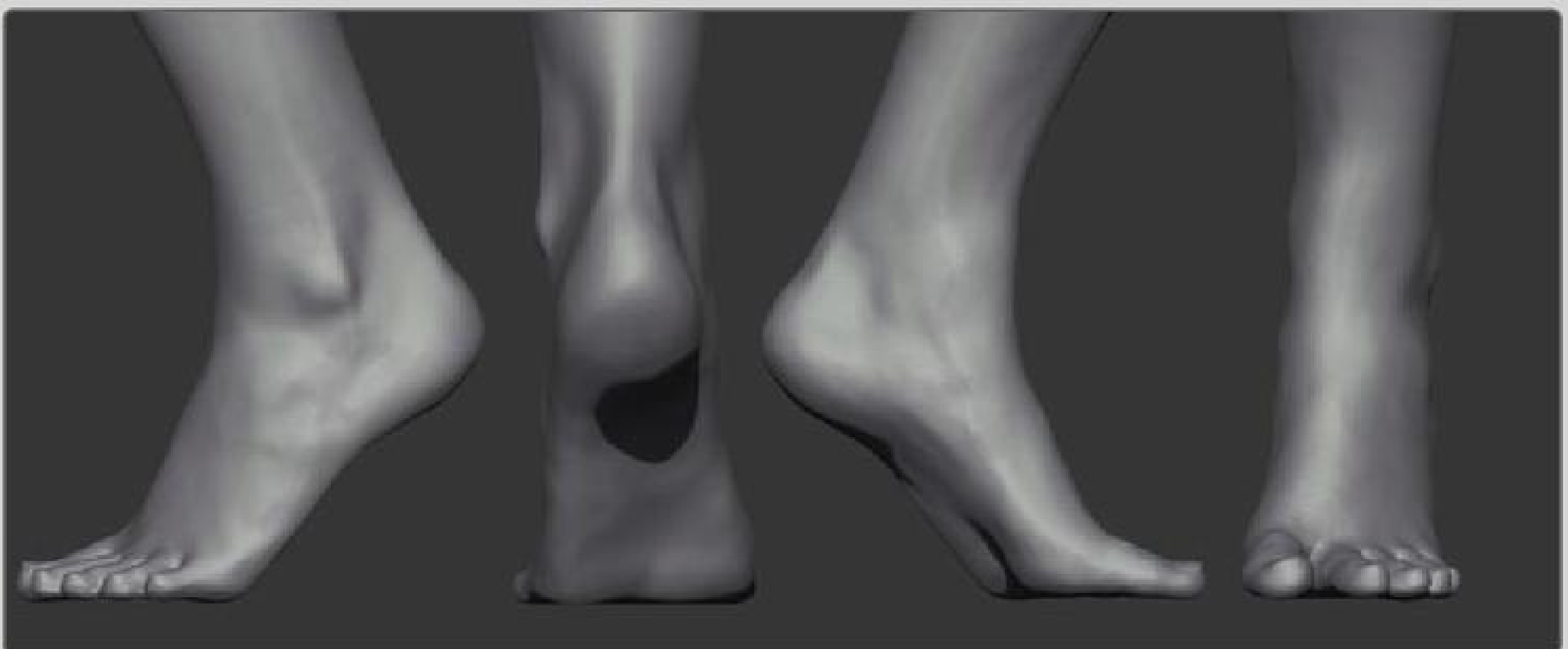

## BABY FEET



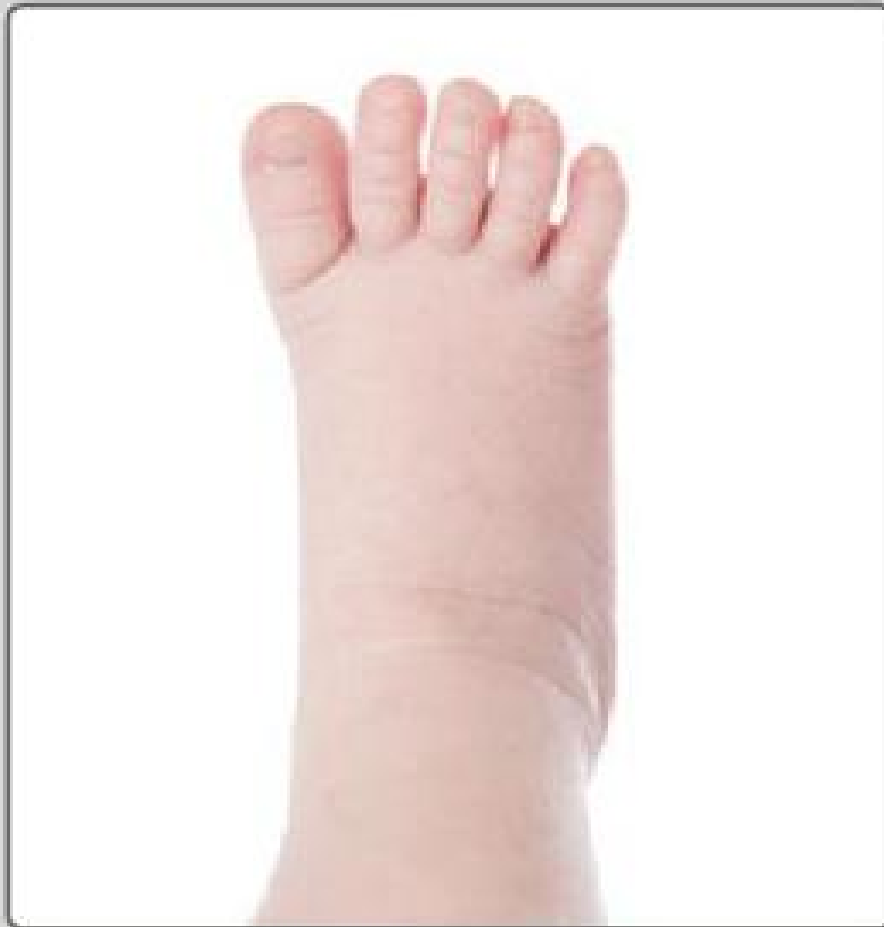

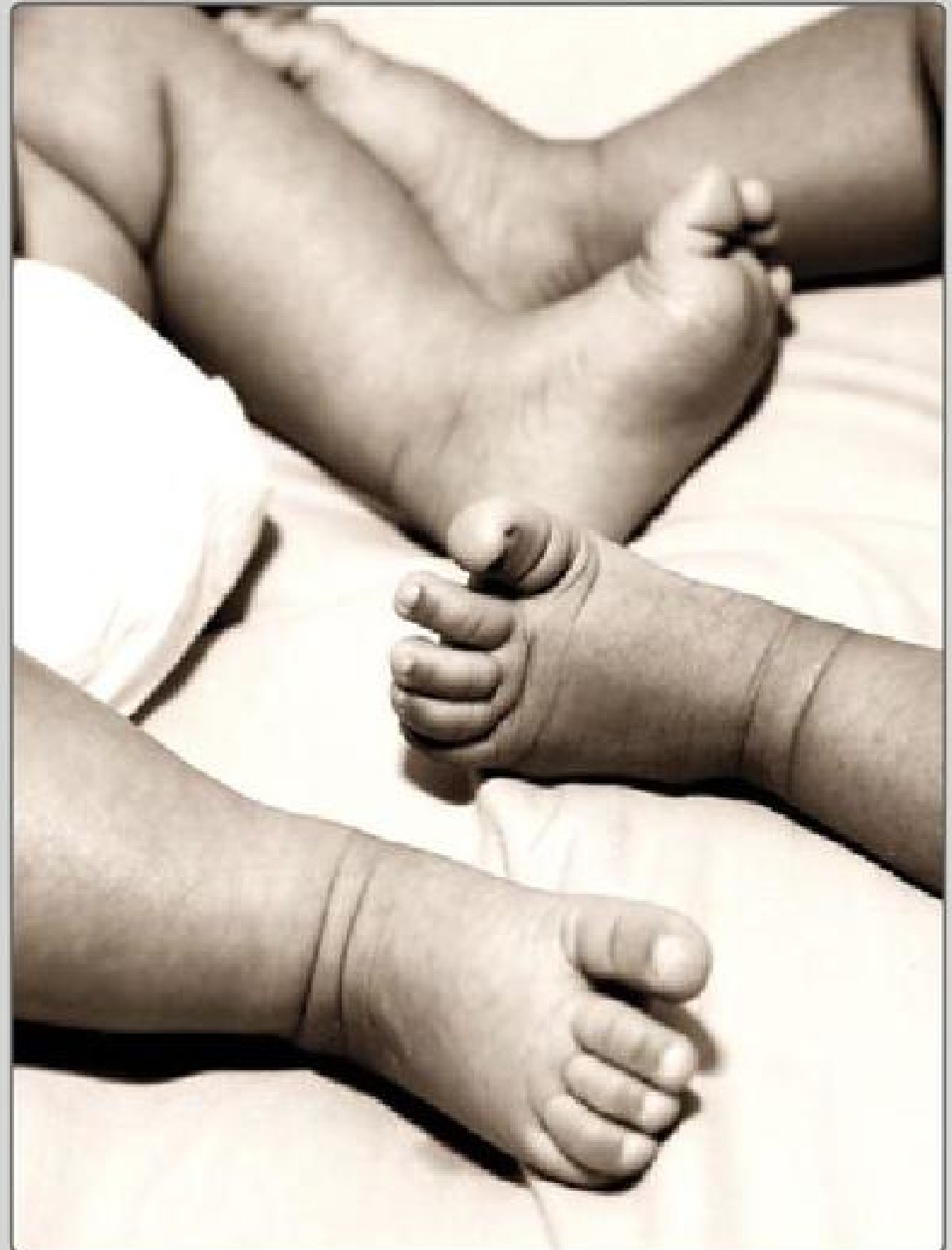

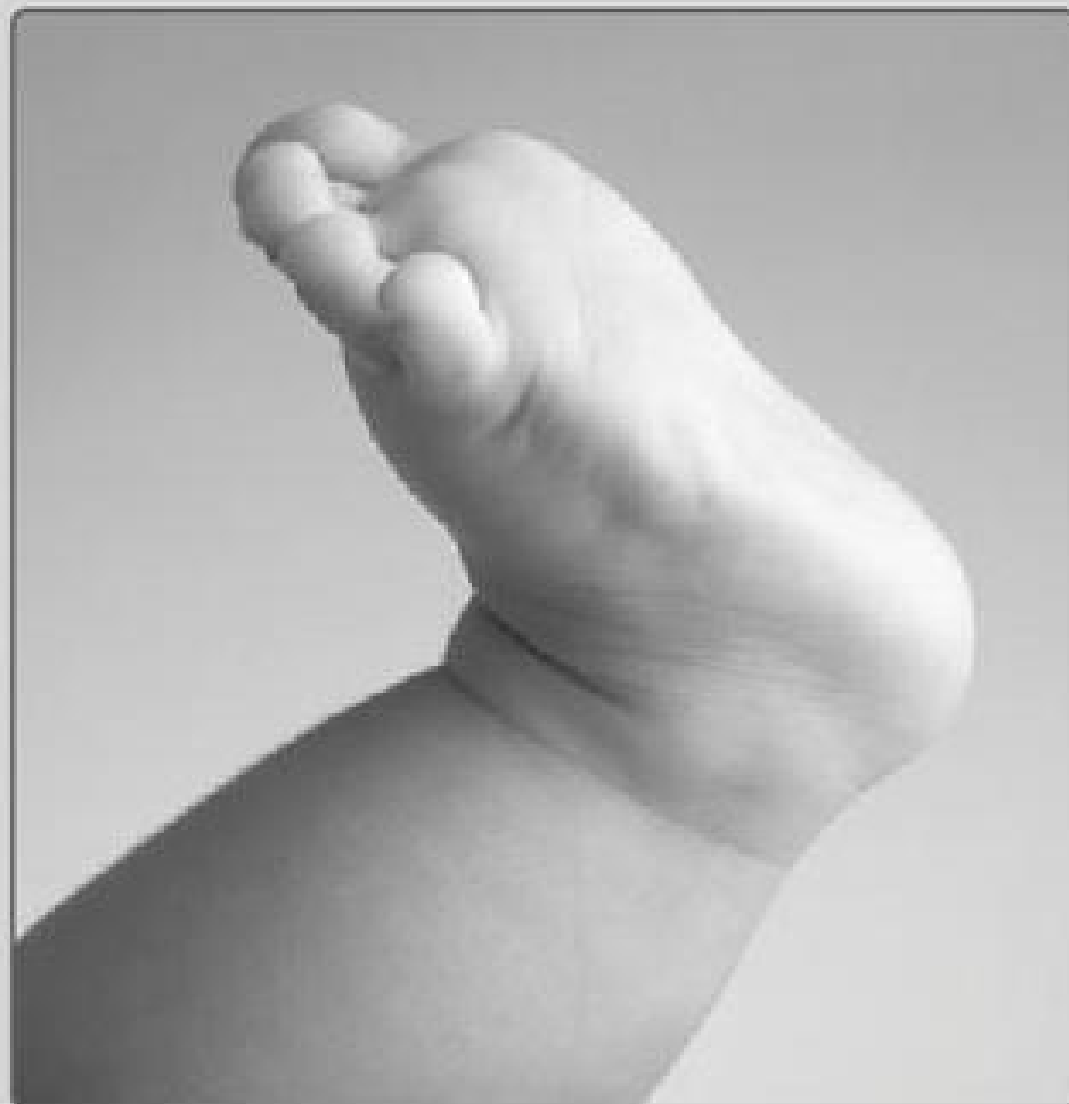

# INDEX

"Adam's apple" 97  
 "Rhombus of Michaelis" 55  
 "S"-Shape 16, 33, 53  
 A.S.I.S Anterior Superior Iliac Spine 10, 11, 26, 188, 189, 192, 193  
 Abdomen 22, 28  
 Abdominal wall fat pad 57, 58  
 Achilles tendon 188, 189, 201, 216  
 Acromion process 10,11,43  
 Adductor tubercle of femur 198  
 Anterior tibial condyle 202  
 Areola 37  
 Armpit 36  
 Arms 14  
 Bicipital aponeurosis 156  
 Block-out 20,21, 54, 101, 106, 172  
 Body shapes 13  
 Bony landmarks 9  
 Bony triangle 36  
 Breast fat pad 57, 58  
 Breasts 13, 37,38, 39,40  
 Buttocks 13  
 Chest 13  
 Composition 15  
 Contrapposto 16  
 Coracoid process 156, 160  
 Coronoid process of ulna 160, 166-168  
 Costal Margin 11, 29  
 Deltoid tuberosity of Humerus 43  
 Ear 121  
 Écorché 24  
 Emotions 132-142  
 Epicranial aponeurosis 95  
 Extensor retinaculum 144, 145  
 Eye 103-109  
 Eyeball 103  
 Eyebrows 103  
 Fat accumulation 62  
 Figure 25  
 Flank fat pad 56, 57, 58, 59  
 Foot 14, 216-222  
 Forced pronation 153  
 Forehead 12  
 Glenohumeral joint 160  
 Gluteal band 56, 59  
 Greater trochanter 188, 189, 192, 194  
 Hand 14  
 Head 14  
 Head of fibula 207  
 Head units 19  
 Hips 14,16,54  
 Iliac crest 10,11,28, 53,54  
 Iliac crest line 22  
 Iliotibial band 188, 189  
 Ilium 196  
 Inferior gluteal fat extension 56, 58, 59  
 Infraclavicular fossa 36  
 Infraclavicular triangle 36  
 Infraglenoid tubercle of scapula 158  
 Infrapatellar fat pad 56, 57, 58, 207  
 Inner thigh fat pad 57, 59  
 ischial tuberosity 199  
 Ishiopubic ramus 198  
 Jawline 102, 110  
 Jaws 12, 110

Landmarks 9  
 Laryngeal prominence 97  
 Lateral epicondyle of femur 192, 207  
 Lateral epicondyle of humerus 164  
 Lateral gluteal fat pad 56, 58, 59  
 Lateral malleolus (lateral ankle) 188, 189, 192, 215, 216  
 Lateral tibial condyle 188, 189, 192, 207  
 Lazy-"S" 17  
 Legs 14,16  
 Linea aspera 198, 199  
 Lobules 37  
 Lower anterior thigh fat pad 57, 58  
 Lower back 55  
 Mastoid process 94  
 Medial epicondyle of femur 192  
 Medial malleolus (medial ankle) 188, 189, 192, 205, 215, 216  
 Medial tibial condyle 188, 189, 192  
 Mouth 111-116  
 Movable masses 18,19, 22  
 Nail 145, 178, 179  
 Navel 13  
 Nipple 37,38,39  
 Node 113  
 Nose 122, 123  
 Nostril 123  
 Olecranon process of Ulna 158, 164  
 Outer thigh fat pad 57, 58, 59  
 P.S.I.S Posterior Superior Iliac Spine 10,11, 27, 189, 192, 193  
 Palmar aponeurosis 166-168  
 Parotid gland 97, 110  
 Patellar ligament 188, 189, 207  
 Pectineal line of femur 198  
 Pectineal line of pubis 198  
 Pectoral fat pad 56  
 Pes anserinus 198, 199  
 Popliteal fat pad 56, 58, 59  
 Posterior gluteal fat pad 56, 58, 59  
 Pronation 148, 149, 152, 165  
 Proportions 19, 90-92, 126-130, 177  
 Pubic crest 198  
 Pubic fat pad 56, 57  
 Pubic symphysis 54  
 Quadriceps tendon 207  
 Radial deviation (abduction) 180  
 Radial sulcus 158  
 Radial tuberosity 156  
 Richer's band 188,189  
 Root (Radix) 123  
 Salivary gland 110  
 Semipronation 151  
 Septum 123  
 Shoulder joint 52  
 Shoulders 14  
 Silhouette 15  
 Skin 13, 37  
 Skin Fat 13  
 Subcutaneous fat pad 37,54, 55, 56, 57,58, 59, 194  
 Subcutaneous points 9  
 Supination 148, 149, 150, 165  
 Supracondylar ridge 162  
 Supraglenoid tuberosity 156

Supraorbital ridges 12  
 Symmetry 15  
 Temporal line 12, 94, 102, 103  
 Thumb 178, 179  
 Thyroid gland 97  
 Tibial tuberosity 188, 189, 192, 207  
 Torso 10,11, 20, 21  
 Trachea 97  
 Tuberosity of ischium 198  
 Ulnar deviation (adduction) 180  
 Waist 14  
 Wing (Alar) 123  
 Wing of ilium 10, 11, 28  
 Wrinkles 125

## BONES:

7th Vertebrae 27, 118  
 Bones of foot 187  
 Bones of lower limbs 186  
 Breastbone 9,11,34,96  
 Calcaneus 187, 192, 216  
 Capitate 146  
 Chest bone 9  
 Clavicle 9,10,11,26,27,33,34,35,36,45,96  
 Collarbone 9,10,11,26,27,33,34,35,36,45,96  
 Cuboid 187  
 Distal phalanges 146, 187  
 Femur 186, 196, 207  
 Fibula 186, 205, 207  
 Frontal 94  
 Glabella 12  
 Hamate 146  
 Hand and wrist bones 146  
 Head of Ulna 144, 145, 147, 180  
 Heel bone 187, 192, 216  
 Hipbone 9,10,11,12,26,27,28  
 Humerus 36,43,52, 148, 155, 156, 158, 162, 169  
 Hyoid 96, 97  
 Intermediate cuneiform 187  
 Knee cap (Patella) 186, 188, 189, 192, 196, 207  
 Lateral cuneiform 187  
 Lunate 146  
 Mandible 94,96, 110  
 Maxilla 94  
 Medial cuneiform 187  
 Medial epicondyle of Humerus 166-168  
 Metacarpals 146  
 Metatarsals 187  
 Middle phalanges 146, 187  
 Nasal 94  
 Navicular 187  
 Occipital 94  
 Orbit 12, 103  
 Parietal 94  
 Pelvis 9,10,11,12,53, 193  
 Phalanx 146  
 Pisiform 144, 146, 167, 180  
 Proximal phalanges 146, 187  
 Radius 148, 155, 156, 158, 162, 169  
 Rib cage 10,11,12,28  
 Ribs 37,48



Scapula 9,10,11,26,27,89,96, 158  
 Shoulderblade  
 Skeleton 8,9,12  
 Skull 12, 94, 98, 99  
 Sphenoid 94  
 Spine 10,11  
 Spine of scapula 27  
 Sternum 9,11,34,96  
 Talus 187  
 Temporal 94  
 Thoracic cage 10,11,12,28  
 Thorax 10,11,12,28  
 Tibia 186, 196, 202, 205, 207  
 Trapezium 146  
 Trapezoid 146  
 Triquetral 146  
 Ulna 148, 155, 156, 158, 162, 169, 170, 175  
 Zygomatic 94,95  
 Zygomatic arch 95, 110

#### MUSCLES:

Abdominal muscles 28,29  
 Abductor digiti minimi 144, 145, 216  
 Abductor hallucis 216  
 Abductor pollicis brevis 144, 145  
 Abductor pollicis longus 27, 144, 145, 147, 169  
 ABS 26, 28, 29  
 Adductor longus 188, 189, 198  
 Adductor magnus 188, 189, 198  
 Adductor pollicis 144, 145  
 Anconeus 27, 147, 164  
 Biceps brachii 26,27,147, 155, 156, 157  
 Biceps femoris 188, 189, 199  
 Brachialis 26,27, 147, 160, 161  
 Brachioradialis 26, 27, 144, 145, 147, 162, 163  
 Broadest back muscle 26,27,50  
 Buccinator 95  
 Calf 188, 189, 201, 216  
 Chest muscle 26,27,30,33,34,35,36,37,45  
 Coracobrachialis 147, 160, 161  
 Corrugator 95  
 Cricothyroid 97  
 Deltoid 26,27,30,32,33,34,36,42,43,44,45, 147  
 Depressor anguli oris 95  
 Depressor labii inferioris 95  
 Digastric 97  
 Dorsal interossei muscles 145  
 Erector spinae 50  
 Extensor carpi radialis brevis 27, 145, 147  
 Extensor carpi radialis longus 27, 145, 147, 162, 163  
 Extensor carpi ulnaris 27, 144, 145, 164  
 Extensor digiti minimi 145, 147, 164  
 Extensor digitorum 27, 145, 164  
 Extensor digitorum brevis 216  
 Extensor digitorum longus 188, 189, 202, 216  
 Extensor hallucis brevis 216  
 Extensor hallucis longus 188, 189, 216  
 External oblique 26,27, 28, 30, 31, 53

Facial muscles 124  
 Flank muscle 26, 27, 28, 30, 31, 53  
 Flexor carpi radialis 26, 144, 145, 147, 166-168  
 Flexor carpi ulnaris 27, 144, 145, 147, 166-168  
 Flexor digiti minimi brevis 144, 145  
 Flexor digitorum longus 188, 189, 216  
 Flexor digitorum superficialis 144, 145, 147  
 Flexor pollicis brevis 144,145, 147, 169  
 Frontalis 95  
 Gastrocnemius 188, 189, 201, 216  
 Gluteus maximus 27, 188, 189  
 Gluteus medius 188, 189  
 Gracilis 188, 189, 198  
 Hamstrings 199, 204  
 Hand and wrist muscles 144, 145  
 Head muscles 95  
 Hyoglossus 97  
 Iliopsoas 188, 189  
 Infraspinatus 27, 52  
 Internal abdominal oblique 28  
 Latissimus dorsi 26, 27, 50  
 Levator labii superioris 95  
 Levator scapulae 97  
 Lumbricals 144, 145  
 Masseter 95,97, 110  
 Mentalis 95  
 Muscles of lower limb 188, 189  
 Muscles of torso 26-33  
 Mylohyoid 97  
 Nasalis 95  
 Neck muscles 96, 97  
 Occipitalis 95  
 Omohyoid 97  
 Opponens pollicis 144, 145  
 Orbicularis oculi 95  
 Orbicularis oris 95  
 Otto's muscle 95  
 Palmaris brevis 144, 145  
 Palmaris longus 144, 145, 147, 166-168  
 Pectineus 188, 189, 198  
 Pectoralis major 26, 27, 30, 33, 34, 35, 36, 37, 45  
 Pectoralis minor 35, 37  
 Peroneus brevis 188, 189, 203, 216  
 Peroneus longus 188, 189, 203, 216  
 Peroneus tertius 188, 189, 216  
 Platysma 117  
 Procerus 95  
 Pronator teres 26, 147, 166-168  
 Quadriceps 188, 189, 196  
 Rectus abdominis 26, 28,29  
 Rectus abdominis 28,29  
 Rectus femoris 188, 189, 196, 207  
 Rhomboid major 27  
 Risorius 95  
 Sartorius 188, 189, 197  
 Saw muscle 26,48,49  
 Scalenus anterior 97  
 Scalenus medius 97  
 Scalenus posterior 97  
 Semimembranosus 188, 189, 199  
 Semispinalis capitis 97  
 Semitendinosus 188, 189, 199

Serratus anterior 26,48,49  
 Six-pack 28,29  
 Soleus 188, 189, 201, 216  
 Splenius capitis 97  
 Sternocleidomastoid 26,27,96,97, 118, 119, 120  
 Sternohyoid 97  
 Sternothyroid 97  
 Stylohyoid 97  
 Suprahyoid muscles 102  
 Temporalis 95, 102, 110  
 Tensor fasciae latae 188, 189  
 Teres major 27, 50, 52  
 Teres minor 27,52  
 Tibialis anterior 188, 189, 202, 216  
 Tibialis posterior 216  
 Transversus abdominis 28  
 Trapezius 26,27,30,32,33,46,96,97, 119, 120  
 Triceps brachii 26,27,41, 147, 155, 158  
 Vastus intermedius 196  
 Vastus lateralis 188, 189, 196, 207  
 Vastus medialis 188, 189, 196, 207  
 Wrist extensors 149, 165, 175  
 Wrist flexors 149, 165, 166-168, 175  
 Zygomaticus major 95  
 Zygomaticus minor 95

# IMAGES CREDITS

## (SHUTTERSTOCK)

Warren, Goldswain, 90142621,  
90098421  
Sebastian, Kaulitzki, 149985976  
149985781, 149985727,  
151423058, 130092965,  
130092941, 149985790,  
Jessmine, 117845515,  
64484938, 64481641,  
117468771, 117468276,  
117468264, 117845521  
Naturesports, 78467805  
Bayanova, Svetlana, 111461918,  
110833442  
Hein, Nouwens, 98170284  
videodoctor, 132051080  
Jonathan, Feinstein, 65878313  
Nomad, Soul, 93524935  
Warren, Goldswain, 62395870  
Vue, 40254340  
Ronald Summers, 10960006  
Aletia, 14865017  
ostill, 57462818  
Kuttlvaserova Stuchelova,  
102217774  
Piotr, Marcinski, 96205318  
Mykhaylo, Palinchak,  
135286447  
Shuravaya, 92796607,  
DJTaylor, 127760321,  
lekoej, 132107012,  
Mykhaylo, Palinchak,  
133078430  
Inga, Marchuk, 148184015  
olyy, 127373738  
doglikehorse, 82312213,  
Iaroslav, Neliubov, 87812053  
Helder, Almeida, 73550245  
MaleWitch, 48167611  
Joseph, 110880  
dreamerve, 113072752  
Kaponia, Aliaksei, 132480443  
Costazzura, 56400217  
Tatiana, Makotra, 111593462  
Sergey, Mironov, 64570630  
Denis, Pepin, 975538  
Chad, Zuber, 81691177  
Joshua, Resnick, 8330880  
George, Muresan, 85930732  
tanislav, Fridkin, 71181355  
Carlos, Caetano, 45122581  
damato, 134224493  
Lana, K, 90288790  
Alan, Bailey, 126181058  
yurek, 5410969  
windu, 68560594  
Syda, Productions, 90817505  
Dedyukhin, Dmitry, 65411122  
Subbotina, Anna, 125307737  
ARENA, Creative, 63914663  
YuriyZhuravov, 79329139  
AJP, 81447517  
marcogarrincha, 111032450  
Sofi, photo, 133387154  
William, Perugini, 91137808,  
91137808  
Xiaojiao, Wang, 94857713  
Robert, Kneschke, 46317100  
Alan, Poulsen, Photography,  
39265951  
Denis, Pepin, 50059336  
Maksym, Bondarchuk,  
85539439  
YorkBerlin, 51940567  
Alan, Bailey, 126179492  
olyy, 95054388, 98139272,  
116569987, 115103942,  
125102741, 94683946,  
93807922, 94683954,  
93808090, 94683906,  
94683975, 126009794,  
124797709, 93752809,  
125153480, 111131864  
Zdorov, Kirill, Vladimirovich,  
33974851  
marcogarrincha, 127177706  
CREATISTA, 8661902  
William, Perugini, 83391154  
Borja, Andreu, 105517841  
Creativemarc, 147231275  
Aspen, Photo, 94440007  
Sanchar, Marzin, 72845692  
Victor, Newman, 19802044  
Gorich, 17694211  
sam100, 472914, 472912,  
712065, 712062, 717898,  
717890, 717889, 717889,  
717885, 717887  
MARSIL, 5789050  
Hein, Nouwens, 98545544  
ostill, 56259355  
Nomad, Soul, 80069689  
Warren, Goldswain, 90142603  
Aaron, Amat, 99071393  
NinaMalyna, 93202033  
Nomad, Soul, 102945767,  
144129199  
Yeko, Photo, Studio, 128487181  
Bevan, Goldswain, 123900769

Dan, Kosmayer, 124890325,  
124912316, 124898842,  
124925690  
Warren, Goldswain, 62323036,  
62371285, 62444041  
Dan, Kosmayer, 124326916,  
124320918, 124321279,  
124317997  
schankz, 86468725  
KULISH, VIKTORIJA,  
123856489, 123856489  
Aleksandr, Markin, 85582952  
Marcell, Mizik, 125010791  
Elena, Kharichkina, 52284313  
Bky, Studio, 60572491,  
54317071  
Vladimir, Wrangel, 12441757  
Janna, Bantan, 97383932  
vishstudio, 54725859  
iofoto, 3160102  
O.L.J., Studio, 45681366  
Oleg, Mt, 68238201  
Valua, Vtaly, 6010287  
bikeriderlondon, 122458650,  
122458653, 122458641,  
122458647, 122458638  
steve, estvanik, 90487690  
Robert, Kneschke, 46430419  
sezer66, 135003521  
inxi, 95080585  
Steve, Heap, 110911558  
Vikacita, 102467513  
eAlisa, 105596630, 105596633  
Kalcutta, 140991940  
carlo, dapino, 16832836  
Louis, W, 19489767  
Piotr, Marcinski, 90142303  
Aaron, Amat, 66987235  
Dmitry, Lobanov, 145526410  
Serev, 143200728, 143200708  
item, 110345522  
Vadym, Zaitsev, 117927676  
juliasv, 142584653  
Oleksii, Sagitov, 81786204  
Praisaeang, 117990130  
Dmitry, Naumov, 24836097  
Stanislav, Popov, 62523448  
nrt, 112947632  
Zurijeta, 112947532  
inxi, 95080585  
schankz, 127089758  
Praisaeang, 123171661  
Sementer, 134986943  
Hannamariah, 76297324  
Dmitry, Naumov, 27592462  
Olga, Nikonova, 126697919  
Alexey, Losevich, 133365359  
Nomad, Soul, 98375687  
Photobac, 135501539  
szefei, 112430531  
Nate, Alfred, 55656739  
Thorsten, Schmitt, 89107843  
Quan, Yin, 16798718  
Vitalinka, 100348361  
Phase4Studios, 10037467  
SvetlanaFedoseyeva, 46941928  
Flashon, Studio, 83828884  
Giuseppe, R, 63399670  
Khamidulin, Sergey, 67382611  
Koroleva, Katerina, 59773162  
Mike, Tan, 66141739  
Hannamariah, 112791160  
nikkos, 128463791  
Oksana, Kuzmina, 124726813  
Surachai, 90262190  
Flashon, Studio, 103998410  
Luis, Louro, 78481036  
In, Green, 136475681  
Oleksii, Khmyz, 69582219  
postolit, 82399513  
Inga, Marchuk, 57254398  
aslysun, 100483398  
szefei, 98595605  
serg, dibrova, 106133648,  
129193622  
Aaron, Amat, 93831046,  
86359478  
bikeriderlondon, 144916292,  
144914482  
AJP, 63097115  
doglikehorse, 49778341,  
49778338, 49778398  
Timothy, Boomer, 74689868  
Refit, 148408208, 52914331,  
38227024, 38442484,  
77810734  
Zastavskiy, Victor, 40597964  
Daniel, Gale, 13940824  
Dundanim, 44083488

Alexander, Mak, 86350783  
luxorphoto, 68239188  
Elena, Ray, 661392  
Zurijeta, 69116677  
Kuttlvaserova, Stuchelova,  
107349326  
iodrakon, 38128294  
Warren, Goldswain, 62371270,  
62323000  
Anna, Lurye, 62395894  
Sergey, Telesh, 62395804  
Aleksandar, Todorovic,  
61064692  
AJP, 55389220  
Forster, Forest, 33255931  
Kuzma, 38378068, 63929794  
ChameleonsEye, 115577692  
Oleg, Golovnev, 147241340  
SandraMatic, 126019715  
Khamidulin, Sergey, 116857471  
AYakovlev, 4949932  
Maksim, Shmel'ov, 86482771  
Zhernosek, FFMstudio.com,  
103060244  
iofoto, 3228404  
Piotr, Marcinski, 31948714  
44205058, 38194312,  
98473775, 84629041  
AXL, 31948714  
Tedd, Kuhns, 59770881,  
59770870, 59770884  
ArtFamily, 124432360  
Lana, K, 93898561, 98120972,  
100152506, 93898381,  
93898378, 98120948,  
93813823, 93813832,  
98120945  
Nomad, Soul, 113083900,  
114014082  
Ase, 99025928  
iofoto, 3160808  
Andrei, Shumskiy, 88876774  
Jochen, Schoenfeld, 94676488  
AstafarovE, 88688050,  
88688056, 88650279,  
67821814, 67741342  
George, Allen, Pentan, 3257724  
valdis, torms, 80885117  
Sergieiev, 84811939  
Oleg, Mt, 76138873  
Hermann, Danzmayr, 310347  
jecka, 40329715  
Shots, Studio, 116683300  
vta, khorzhevskia, 121731133  
120882262, 120882310,  
144977963  
Elena, Kharichkina, 90098173  
Iablonskiy, Mykola, 110840702,  
125974517, 91203764  
O.L.J., Studio, 70157020  
leolintang, 108579308  
Kozachenko, Olexandr,  
114875779, 114875749,  
114875752  
matka, Wariatia, 34116832  
nanka, 13903318  
Geo, Martinez, 274127  
vishstudio, 69574723  
stihii, 119687539, 141240855  
Dundanim, 47032852  
Cleomir, 17588670  
MAKENBOLUO, 148822124  
David, Davis, 2098801  
Kokhanchikov, 38159932  
hartphotography, 49547803  
Timur, Kulgarin, 34385119  
Hugo, Felix, 136090493  
Alan, Bailey, 126968855  
Lana, Langlois, 65826652  
nanka, 17785402  
Christo, 59119813, 59119819,  
59119807  
Suzanne, Tucker, 1321449  
Warren, Goldswain, 62371354  
62323048, 62395789,  
62443999  
Deklofenak, 121368263  
rangizzz, 125047749  
Volanda, 134275850  
Dan, Kosmayer, 124784074,  
124782820, 122024002,  
122024002  
olyy, 98507627, 101007885,  
98139272  
Photobac, 76018261  
Isantilli, 126522221  
Jessmine, 96225569, 98198590  
Fatseyeva, 98680858  
Olinchuk, 148247585  
Kiparpeter, 85487289  
violetblue, 78869944,  
131827208  
Juriah, Mosin, 958664  
somchai, 62892903  
iko, 75874852, 76814590,  
75874867, 76814865,  
80068443  
hartphotography, 51858520

Horst, Petzold, 94209688  
Sergieiev, 82780317  
ArturNyk, 131505737,  
132891266  
upthebanner, 59227513  
Kletr, 88913938  
bikeriderlondon, 122049238,  
110933405, 147841897  
Kletr, 129612107  
Luis, Louro, 78226891  
Kokhanchikov, 38159935  
29712238, 51129436,  
66129568, 30315178,  
31617010  
eelnoiva, 138749075  
ZouZou, 72063973  
MaxFX, 42114472, 22119046  
Kzenon, 129838039  
Alan, Bailey, 126174785  
postolit, 106193234, 93084466,  
95135101  
Boonsom, 92987964  
Victor, V.Hoguns, Zhugin,  
57337156, 56069317  
Warren, Goldswain, 62326027  
Hasloo, Group, Production,  
Studio, 84060625  
Kaponia, Aliaksei, 130919744  
rtamas, 63709325  
Elena, Kharichkina, 108923715  
Valua, Vtaly, 115993456,  
463400393, 21003097  
David, Davis, 2077001,  
2077089, 2076672, 2076667,  
2076748, 2077331  
Mikhail, Vorotnikov, 2429207  
Bernhard, Richter, 28722796  
simpleman, 95740441  
Sergey, Telesh, 79815684,  
79836525, 79271062  
Maxim, Kalmykov, 28977712  
28977721, 70652293,  
70606951, 71060272,  
28977718  
iko, 77772673, 97302827  
William, Perugini, 84814474  
bikeriderlondon, 149428529  
Serhiy, Kobayakov, 71001646  
icnaps, 147768557, 147768070  
Eugenio, Marongiu, 126027672  
tommaso, lizzul, 106845431  
ArtFamily, 124432360,  
134849492  
YanLev, 65835514  
Sebastian, Kaulitzki, 130094879  
vishstudio, 113680927  
Deklofenak, 67174966  
tommaso, lizzul, 76189454,  
75189451, 134739695,  
103418333, 68948965  
Dmitry, Bruskov, 125408218  
Dmitry, Bruskov, 126070703,  
127487615, 127487612,  
127487627  
Sasharijeka, 52336364  
vishstudio, 101070697,  
58260025, 79555699  
olyy, 105117029, 123005791,  
91811378, 123005701,  
89863132, 95544481,  
71358556  
Louis, W, 13940698  
Igor, Kireev, 71429899,  
71430885  
FXQuadro, 73134109  
luxora, 35682727  
wang, song, 124547809  
CURAphotography, 104513321  
In, Green, 126681200  
Mayer, George, 135668174,  
140504588  
Belovodchenko, Anton,  
124849435  
Dundanim, 27003112  
Aaron, Amat, 83175736  
alessandro0770, 75884934  
Sebastian, Kaulitzki, 133427262  
R. O. M. A, 100985506  
BRAGONFLY, STUDIO,  
90702166  
Draw05, 136054685  
Vladimir, Korostyshevskiy,  
110612435  
bikeriderlondon, 144403021,  
144570687  
Alexander, Image, 149135501  
Uros, Jonic, 131892440  
Belovodchenko, Anton,  
130980335  
Robert, Kneschke, 46446019  
margo, black, 104257925  
CURAphotography, 128052461  
Sergey, Dubrov, 73394230  
Lucky, Business, 94820398  
Levichev, Dmitry, 52367506  
Guryanov, Andrey, 121658866  
Daniel, M., Nagy, 81994739  
Vibrant, Image, Studio,

68242369  
Iablonskiy, Mykola, 68606581  
Artgo, 69883086  
Malakhova, Ganna, 132921032  
Oksana, Kuzmina, 131219351,  
124726813  
greiss, design, 146514278  
aniad, 66312775  
Ocskay, Bence, 44899549  
Kletr, 67947757, 76760608,  
76166060  
Eric, Isselee, 3567765  
Luis, Louro, 73300603  
sunabesyou, 138970757  
eelnoiva, 138607854  
Chris, Harvey, 1773480  
Andreas, Meyer, 31321123  
Tinydevil, 94287730, 94287712  
Spectral, Design, 66526930  
CURAphotography, 79745983  
Anetta, 41354335  
Iriska, 62809045  
Tatyana, Vye, 35406931  
Ronald, van, der, Beek, 5825719  
Mihai, Simonia, 15643963  
SH, Vector, 137517479  
vishstudio, 130182258,  
72123028, 76555699,  
127668369  
holbox, 123446350  
Aleksey, Klints, 46925731  
conde, 47773348  
Kamira, 62796635, 62796641  
PerseoMedusa, 86306503  
Chanclos, 90928370, 93048880  
javerman, 46340962  
goghy73, 148497206  
conde, 46361215  
Kletr, 76760611  
irakle, 32486428  
Malgorzata, Kistiry, 148988921  
rebirth3d, 72389452  
abyry, 130948268  
voyledyon, 44557759  
ndphoto, 137194166, 137194163  
Gleb Stock, 129528308  
Katrina, Elena, 148677214  
aastock, 132065747  
Lolo Stock, 129093899,  
129728291  
paffy, 100371149  
lenetstan, 84442258  
damato, 128977808  
cristovao, 135674684  
Fesus, Robert, 17154814  
Baloncici, 58064404  
tadijasavic, 981586  
Photobac, 106285127  
Willem, Havenaar, 110823767  
Sergieiev, 113493250  
Sebastian, Kaulitzki, 126579557  
Sementer, 144883762,  
144883771  
Dundanim, 25353145  
Vasilchenko, Nikta, 95523337  
vishstudio, 130300763,  
142746520, 108875295,  
127668369, 95061493,  
95061445, 127668372  
Philp, Date, 190015  
Hein, Nouwens, 98170281  
Sebastian, Kaulitzki, 128019521,  
130084843  
percom, 115599847  
alexwhite, 125790008,  
125789990, 144606533,  
125789936, 127036865,  
126343718, 127726292  
Alexandr, Shebanov, 920178  
Piotr, Marcinski, 74535925,  
76353238, 49915099  
Eldad, Carin, 135662680  
Sergieiev, 104872387  
Sebastian, Kaulitzki, 128575907,  
128575973, 128575865,  
128575888  
leo, ello, calvetti, 89966491  
decade3d, 128700983,  
128697350  
CLIPAREA, I, Custom, media,  
130713542, 130713533  
Sebastian, Kaulitzki, 128575268,  
128575384, 130095269,  
130095167, 128573051  
Potapov, Alexander, 131849297,  
Mariya, Ermolaeva, 118737772  
grexi, 94395274  
mexrix, 73744534  
v.s.amandhakrishna, 116582779  
Samuel, Mout, 93085095  
pisaphotography, 107117204  
Praisaeang, 120761945  
imagedb.com, 144366610  
wonderisland, 116574748,  
116574772, 140630465,  
143865949  
Michal, Vttek, 144872160  
Nomad, Sou, 80397598

Mayer, George, 15244612  
samodelkin8, 98968017,  
75700972  
Anton, Zabeleskiy, 25114882,  
25114888  
Alexei, Tacu, 115821382,  
115821376, 115821376,  
115821379  
Piotr, Marcinski, 84909585,  
105628688, 38194330,  
38194315, 85844866  
AleX, Studio, Z, 132903422  
Maslov, Dmitry, 53316211  
iofoto, 3154664  
gregg, Cerenzio, 183867  
Serg, Zastavkin, 113626030  
Sean, Nel, 145249483  
Jeff, Thrower, 112401821,  
Pavel, L, Photo, and, Video,  
120235651  
salajeau, 147467383  
Bairachnyi, Dmitry, 70276338,  
72068845, 69233110,  
89447340  
AXL, 98208959, 95739112  
Maksim, Shmel'ov, 52107052,  
62671336, 63029314,  
63747613  
Piotr, Marcinski, 118532797,  
118532794, 38194330,  
38194315  
Jeff, Thrower, 114156708,  
114156715  
Action, Sports, Photography,  
56848460  
Iablonskiy, Mykola, 111343364,  
111343376  
Igor, Kireev, 92182354  
Falcona, 107724905  
vishstudio, 113504449,  
142746520, 142746523,  
142746520  
AleX, Studio, Z, 128654051,  
128654021  
O.L.J., Studio, 65187949,  
83170411, 54332437  
Anetta, 48991999  
InnervisionArt, 112247789,  
140418397  
Sergieiev, 138036872  
FXQuadro, 138191587,  
90394481  
Petrenko, Andriy, 130468996  
Andriy, Solov'yev, 3601689  
matka, Wariatia, 9685190  
Pressmaster, 42560929  
42560938, 42560932  
vishstudio, 42119887, 42119857,  
105197265  
Jessmine, 117804604  
Anetta, 41354320, 48819108,  
41421901, 48819091  
Iakov, Filimonov, 44014663  
Iablonskiy, Mykola, 64748125  
Igor, Kireev, 76388302,  
82353619, 82353637  
Pressmaster, 78236884  
Catalin, Petolea, 9867686  
olyy, 89963132  
T, Anderson, 93698323  
CURAphotography, 104513321  
Stefanie, Mohr, Photography,  
105197265  
Martin, Valigursky, 109132289  
Vladimir, Wrangel, 115857282  
Solov'yev, Lyudmyla,  
122970343  
Luca, Elvira, 123978450  
Hank, Shiffman, 129511613  
138099461, 138699452,  
138699491, 138622731  
Anetta, 41421910  
Dave, Kotinsky, 135050138  
Ase, 99901398, 98901398  
cristovao, 140158585  
AlienD, 141052573  
rangizzz, 141067915  
Undrey, 140709025  
Guryanov, Andrey, 140540572  
Hank, Shiffman, 141854813,  
141654019  
Kruglov, Orda, 143090630,  
144070909  
Kiselev, Andrey, Valerovich,  
143238061  
sassystock, 143635854  
hemail, 144680255, 144680264,  
145542805, 145542811,  
145542817  
Guryanov, Andrey, 145681400  
Vibrant, Image, Studio,  
145034443  
PublichD, 144048916,  
144048889  
Kiselev, Andrey, Valerovich,  
144438340  
Syda, Productions, 144887487



Anatomy for Sculptors  
is a product of Exonicus LLC,  
a multi-talented international team of  
sculptors, graphic designers, photographers,  
programmers, and artists of all backgrounds.

Our expertise spans from small-scale single projects to  
multiple large-scale public events and corporate clients.

We develop, organize and execute projects of our own.

We also partner with companies to provide them with services which  
include illustration, web coding, photography, and graphic design for  
trade shows, retail promotions, marketing campaigns, conferences,  
festivals and fairs, movie premiers, grand openings, and corporate  
team-building events.

For more information, visit our website:  
[www.exonicus.com](http://www.exonicus.com)

ULDIS ZARINS  
WITH  
SANDIS KONDRATS

# ANATOMY FOR SCULPTORS

UNDERSTANDING THE HUMAN FIGURE

Knowing all the muscles doesn't mean understanding its form!

Are you searching for an anatomy book with clear images and little text?

Do you have trouble beginning to model figures? Are you looking for clear reference images and are fed up with browsing the web? Do you want to learn the shapes and apply the know-how immediately to your project rather than reading endless texts about muscles and bones?

” THIS IS THE MOST EASY-TO-USE  
HUMAN ANATOMY GUIDE FOR ARTISTS,  
EXPLAINING THE HUMAN BODY  
IN A SIMPLE MANNER.

The book contains keys to figuring out construction in a direct, easy-to-follow, and highly visual manner. Art students, 3D sculptors and illustrators alike will find this manual a practical foundation upon which to build their knowledge of anatomy – an essential background for anyone wishing to draw or sculpt easily and with confidence!

In this book you will find the most the important muscles, functions and actions of the human body. Over 1000 drawings illustrate the range from simple anatomy studies to more complex tutorials. More than 250 photos have been drawn over, revealing the muscles.

The author is award-winning professional sculptor with real life experience.